

Tehran University of Medical Sciences Publication http:// tums.ac.ir

Iranian J Parasitol

Open access Journal at http:// ijpa.tums.ac.ir



Iranian Society of Parasitology http:// isp.tums.ac.ir

Short Communication

An Insight into the Behavior, Course and Kinetics of Acute Infection of *Toxoplasma gondii* Human RH Strain in Experimentally Infected Murine Model

*Vikrant SUDAN¹, A K TEWARI², Harkirat SINGH³

1. College of Veterinary Sciences & Animal Husbandry, U. P. Pandit Deen Dayal Upadhyaya Pashu Chikitsa

Vigyan Vishwavidyalaya Evam Go Anusandhan Sansthan (DUVASU), Mathura, India

2. Division of Parasitology, Indian Veterinary Research Institute (IVRI), India

3. Division of Parasitology, GADVASU, Ludhiana

Received 22 Sep 2013 Accepted 09 Jan 2013

Keywords

Behavior alterations, Experimental toxoplasmosis, Kinetics, Murine model, RH strain.

*Correspondence Email:

viks.sudan@gmail.com

Abstract

Background: Toxoplasma gondii, an apicomplexan parasite, is capable of infecting a broad range of intermediate warm-blooded hosts including humans. The parasite seems to be capable of altering the natural behavior of the host to favor its transmission in the environment. The aim of this study was to evaluate the course, alterations in behavior along with normal kinetics of the abnormally induced experimental acute toxoplasmosis in murine models.

Methods: Ten Swiss albino mice were intraperitoneally inoculated with 100 virulent RH strain tachyzoites and finally, the alterations in behavior were described and compared with other known alterations in humans and animals.

Results: The behavior and the other symptoms of the acute toxoplasmosis were recorded. Such mice showed typical symptoms like normal coat, severe ascites with pendulous abdomen and tachypnoea exhibited by resting fore legs either on walls of the cage, or nozzle of water bottle or other resting mice and yielded a creamy colored cloudy natured peritoneal fluid on aspiration.

Conclusions: Finally the alterations in behavior were described and compared with other known alterations in humans and animals. The study has generated some important data related to possible causes of behavioral alterations and generation of suitable strategies for control of these alterations in behavior vis-à-vis better understanding of the effect of acute infection of parasite on normal behavior of infected intermediate host.

Introduction

the unique ability of Toxoplasma gondii to multiply in virtually all the nucle-_ ated cells of the host body and its subsequent encystment in the various tissues, coupled with its wide host range consisting of all the warm blooded animals including humans, makes the parasite a matter of serious concern for both animal and human health in the modern times. In humans, the parasite is known to cause births with congenital anomalies (1, 2) coupled with ocular involvement (3, 3)4), acute encephalitis (5) particularly in immunocompromised individuals suffering from AIDS, transplant recipients and those under cancer therapy (6) while in animals particularly small ruminants, the parasite accounts encephalitis (7), abortions (8), neonatal infections (1, 2) coupled with weight loss, hepatomegaly and enlarged kidneys (9).

The human RH strain, originally isolated from a boy with his name initials RH (10), is considered as the referral virulent strain of the parasite. The inability of this strain to form either oocysts in definitive host or bradyzoites in intermediate hosts (11) due to its prolonged passage in the mice (12) further compels the researchers to opt for this as the referral strain for various immunological and molecular biological studies. Rats and mice are routinely used as biological models for isolation, passage and diagnosis of *T. gondii* across the globe (12).

Therefore, an attempt was made to study the behavior, course of toxoplasmosis and its actual kinetics in mice using the standard RH strain.

Materials and Methods

Selection of the parent stock and experimental model

Ten Inbred Swiss albino mice of either sex, 6-12 weeks of age and weighing about 25-30

grams were obtained from the Laboratory of Animal Resource Section, Indian Veterinary Research Institute (IVRI), India. Animals were kept in polypropylene cages and acclimatized for a period of 15 days prior to experimentation under standard temperature, humidity and light cycle conditions. Animals were fed on a balanced diet *ad libitum*, consisting of crushed 62% wheat, 30% maize, 7% wheat bran and 1% common salt. Fresh potable water was made available *ad libitum*.

Preparation of parasitic strain

Tachyzoites of *T. gondii* (RH strain) were obtained from the cryopreserved stock maintained at the divisional laboratory, Indian Veterinary Research Institute. The parasite strain had been maintained in the divisional laboratory in the cryopreserved form for over a decade by continuous serial passage in murine models since time over and over again.

Inoculation of cryopreserved stock strain into mice

The cryopreserved stock of the RH strain was firstly inoculated into the mice through intraperitoneal route. The infected mice were later euthanized by chloroform anaesthesia upon the development of symptoms of toxoplasmosis. After cutting the abdominal skin aseptically, 7-10 ml of Phosphate buffered saline (pH 7.2) was inoculated slowly into the peritoneal cavity and the peritoneal lavage was aspirated without causing any damage to the other organs. The process was repeated till the lavage became clear. Enumeration was carried out as per the standard protocol (13).

Experimental set up of infection in mice

After adjusting the live cell count, ten healthy mice of were injected intrapertitoneally with 100 virulent tachyzoites. Behavior of mice along with their feeding pattern and general body condition coupled with symptoms of acute toxoplasmosis were regularly monitored and recorded. Similarly, ten mice were intraperitoneally injected with sterile PBS and served as uninfected negative control.

The experiments to the laboratory animal were done as per the approval of University Ethical Committee.

Results

The infected mice appeared more or less same as before infection up to 36-48 hours. Thereafter, symptoms like dullness reduced feed and water intake suggestive of anorexia, disinclination to move on their own and moved only when excited through external stimuli and raising of hair coat started to appear by day 3 post infection (PI) (Fig. 1).

They got hurdled at the centre of the cage with closed eyes, tucked-up abdomen and arched back. From day 3 PI ascities resulting from pendulous abdomen began to appear and by day 4 PI all the mice developed signs of ascities and were seen having large pendulous abdomen resulting into respiratory distress as suggested by tachypnoea and gasping movement was seen (Fig. 1, 2). Some of the mice with pendulous abdomen were found resting or hanging by keeping one or both the forelegs on the walls of animal cage or on the nozzle of the water bottle or on other lying mouse. By the end of day 4 PI few of the mice begin to die and by day 6 PI all the mice were dead because of acute toxoplasmosis. The pertioneal lavage collected from mice revealed creamy, cloudy, watery liquid which upon Giemsa staining revealed a large number of crescent shaped tachyzoites (Fig. 3). Few of the macrophages were also seen which were filled by tachyzoites from inside, in some of the peritoneal lavages.

While the uninfected mice remained healthy and did not show any of these abnormal signs and remained fully alert and active throughout the experiment. None of the uninfected mice died during the study period.



Fig. 1: Experimentally infected mice showing dullness, closed eyes, timid behavior, raised hair coat and pendulous abdomen (Original)



Fig. 2: Experimentally infected mice clubbed together at the periphery of cage showing altered behavior (Original)

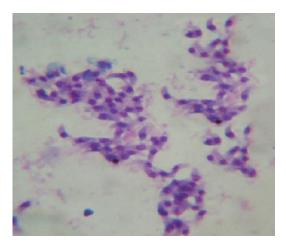

Fig. 3: Giemsa stained peritoneal lavage showing numerous tachyzoites (Original)

Discussion

Toxoplasmosis is one of the most common zoonotic parasitic invasions worldwide, caused by the intracellular protozoan parasite T. gondii. The acute invasion of the parasite is a transient stage which is usually followed by chronic invasion when the parasites resides within tissue cysts localized mainly in the central nervous system, muscle, and eye tissues (14). It has proven that T. gondii invasion may alter the indefinite host natural defensive behavior in order to increase the risk of rodent predation by cats, the definite parasite hosts (15, 16). This could be attributed to the presence of the parasite in the specified regions of the brain in rodents affects its physiological functions often results in such behavioral changes which are supposed to favor the spread of the parasite to the definite host (17). These behavioral changes are highly specific as parasite invasion blocks rodent aversion toward cat predator odor (18, 19) but do not affect recognition of the nonfeline predator scent (20). RH strain of was isolated in USA (21) and has since been passaged continuously in laboratories either in vitro or in vivo throughout the world. Researchers prefer to use it as a standard referral stain mainly due to its inability to form bradyzoite stage (11), lethal effects on mice and good yield of tachyzoites in short time intervals.

In the present study as all the mice experimentally infected with acute toxoplasmosis showed increased body size and pendulous abdomen. This could be explained because of significant increase in brain, spleen and body weight gain during acute phase of toxoplasmosis (22). The increase in brain mass can further be explained on the grounds of induction of inflammatory processes, which is further driven by many pro-inflammatory cytokines like IL-1ß and IL-6 produced in brain during acute infection (23) coupled with accumulation of inflammatory cells into the brain tissue (24). Spleen is involved with the development of specific immunological response against the parasite antigens owing to its role as the predominant secondary lymphoid organ. This leads to intense accumulation of inflammatory cells, which is further reflected by pronounced increase in spleen weight (22).

Some of the mice, particularly those with huge pendulous abdomen, were found resting or hanging by keeping one or both the forelegs on the walls of animal cage or on the nozzle of the water bottle or on other lying mouse. Initially all the infected mice showed exploratory behavior but as the symptoms of acute toxoplasmosis developed infected animals exhibited decreased climbing and rearing especially in the central part of the arena and usually remained confined to the periphery of cage in the later stages. It is a matter of common observation that in unfamiliar surroundings mice first explore the peripheral parts and then they move to the central, open part of the arena (25) as this is the most basic means of gathering information about the environment used by nocturnal species with poor vision (26). The change in behavior might be attributed to T. gondii infection that inhibited the natural course of exploration (22, 27). This further strengthens the manipulation theory stating that the parasite alters the behavior of the intermediate host to increase a chance of predation by the definitive host. Noteworthy, most of these behavioral changes were mostly pronounced during acute invasion (22, 27). Nevertheless the exact mechanism involved in behavior changes is yet to be fully understand; nevertheless factors like disturbance in the level of neurotransmitters in the brain (28, 29) can prove to be vital plot in this regard. Likewise behavioral changes are also observed in humans like differences personality features between Toxoplasma infected (30), associations with schizophrenia (31), Parkinson disease (32), epilepsy (33), or psychosis (34).

Conclusions

The study has generated some important data related to behavioral alterations because of the effect of acute infection of parasite on normal behavior of infected intermediate host. A lot of research is still warranted to be done regarding behavioral alterations and to investigate through well planned studies the extent and true nature of behavioral alterations in toxoplasmosis and hence fortifying the research to adopt suitable strategies for coping up these alterations in infected individual at the behavioral level for animals in general and humans in particular.

Acknowledgements

The authors are thankful to the Director, IVRI for providing the facilities and to the ICAR for the fellowship awarded to the first author during the perusal of his master's programme. The authors declare that there is no conflict of interest.

References

- Rorman E, Zamir CS, Rilkis I, Ben-David H. Congenital toxoplasmosis—prenatal aspects of *Toxoplasma gondii* infection. Reprod Toxicol. 2006, 21: 458–472.
- 2. Zhou P, Chen Z, Li H, Zheng H, He S, Lin R, Zhu X. *Toxoplasma gondii* infection in humans in China. Parasit Vectors. 2011, 4:165.
- Grigg ME, Ganatra J, Boothroyd JC, Margolis TP. Unusual abundance of atypical strains associated with human ocular toxoplasmosis. J Infec Dis. 2000, 184: 633-639.
- 4. Balasundaram MB, Andavar R, Palaniswamy M, Venkatapathy N. Outbreak of acquired ocular toxoplasmosis involving 248 patients. Archives Ophthalmol. 2010, 128(1): 28-32.
- Alapatt JP, Kutty RK, Jose B, Gopi P. A case of cerebral toxoplasmosis in a pregnant non-immunocompromised patient. Neurol Neurochir Pol. 2009, 43(4): 391–395.
- Angel SO, Matrajt M, Margarit J, Nigro M, Illescas E, Pszenny V, Amendoeiva MRR, Guavnera E, Garberi JC. Screening of active *Toxoplasma* in patients by DNA hy-

bridization with ABGTg7 probe in blood samples. J Clin Microbiol. 1997, 35: 591-595.

- 7. Fatzer R. Diffuse Toxoplasmose-Encephalitis in der rechten Grosshirnhalfteeiner Ziege. Schweiz Arch Tierheilkd. 1974, 116: 219.
- 8. Dubey JP. Prevention of abortion and neonatal death due to toxoplasmosis by vaccination of goats with the nonpathogenic coccidium *Hammonida hammondi*. Am J Vet Res. 1981, 42: 2155.
- 9. Hartley WJ, Seaman JT. Suspected *Toxo-plasma* infection in an adult goat. Vet Pathol. 1981, 19: 210.
- Sabin AB. Toxoplasmic encephalitis in children. J Am Med Assoc. 1941, 116:801–807.
- 11. Frenkel JK, Dubey JP, Hoff RL. Loss of stages after continuous passage of *Toxoplasma gondii* and *Besnoitia jellisoni*. J Protozool. 1976, 23: 421-424.
- 12. Dubey JP. The History of *Toxoplasma* gondii—The First 100 Years. J Eukaryotic Microbiol. 2008, 55(6), 467–475.
- 13. Dubey JP. Duration of immunity to shedding to *Toxoplasma gondii* oocysts by cats. J Parasitol. 1995, 81: 410- 415.
- Innes EA. A brief history and overview of *Toxoplasma gondii*. Zoon Pub Hlth. 2010, 57:1–7.
- 15. da Silva RC, Langoni H. *Toxoplasma gondii*: host–parasite interaction and behavior manipulation. Parasitol Res. 2009, 105: 893–898.
- 16. Holliman RE. Toxoplasmosis, behavior and personality. J Inf. 1997, 35:105–110.
- 17. Webster JP Rats, cats, people and parasites: the impact of latent toxoplasmosis on behavior. Microbes Inf. 2001, 3:1037– 1045.
- Vyas A, Kim SK, Giacomini N, Boothroyd JC, Sapolsky RM. Behavioral changes induced by *Toxoplasma* infection of rodents are highly specific to aversion of cat odors. Proc Nat Acad Sci. 2007, 104:6442–6447.
- 19. Berdoy M, Webster JP, Macdonald DW Fatal attraction in rats infected with *Toxoplasma gondii*. Proc Biol Sci. 2000, 267:1591–1594.

- 20. Lamberton PH, Donnelly CA, Webster JP. Specificity of the *Toxoplasma gondii*altered behavior to definitive versus non definitive host predation risk. Parasitol. 2008, 135:1143–1150.
- 21. Sabin AB. Toxoplasmosis. A recently recognized disease of human beings. Adv Pediatr. 1942, 1:1–53.
- 22. Gatkowska J, Wieczorek M, Dziadek B, Dzitko K, Dlugonska H. Behavioral changes in mice caused by *Toxoplasma gondii* invasion of brain. Parasitol Res. 2011, DOI 10.1007/s00436-011-2800-y
- 23. Carruthers VB, Suzuki Y. Effects of *Toxoplasma gondii* infection on the brain. Schizophrenia Bull. 2007, 33:745–751.
- 24. Ferguson DJ, Hutchison WM. An ultrastructural study of the early development and tissue cyst formation of *Toxoplasma gondii* in the brains of mice. Parasitol Res. 1987, 73:483–491.
- 25. Holliman RE. Toxoplasmosis, behavior and personality. J Infect. 1997, 35:105– 110.
- 26. Gulinello M, Acquarone M, Kim JH, Spray DC, Barbosa HS, Sellers R, Tanowitz HB, Weiss LM. Acquired infection with *Toxoplasma gondii* in adult mice results in sensorimotor deficits but normal cognitive behavior despite widespread brain pathology. Microbes Inf. 2010, 12:528–537.

- 27. Hay J, Aitken PP, Graham DI. Toxoplasma infection and response to novelty in mice. Parasitol Res. 1984, 70:575–588.
- 28. Prandovszky E, Gaskell E, Martin H, Dubey JP, Webster JP, McConkey GA. The neurotropic parasite *Toxoplasma gondii* increases dopamine metabolism. PLoS One. 2011, 6:e23866.
- 29. Stibbs HH. Changes in brain concentrations of catecholamines and indoleamines in *Toxoplasma gondii* infected mice. Ann Trop Med Parasitol. 1985, 79:153–157.
- 30. Flegr J. Effects of toxoplasma on human behavior. Schizophrenia Bull. 2007, 33: 757–760.
- Yolken RH, Dickerson FB, Fuller Torrey E. *Toxoplasma* and schizophrenia. Parasit Imm. 2009, 31:706–715.
- Miman O, Kusbeci OY, Aktepe OC, Cetinkaya Z. The probable relation between *Toxoplasma gondii* and Parkinson's disease. Neurosci Let. 2010, 475:129–131.
- Stommel EW, Seguin R, Thadani VM, Schwartzman JD, Gilbert K, Ryan KA, Tosteson TD, Kasper LH. Cryptogenic epilepsy: an infectious etiology? Epilep.2001, 42:436–438.
- Zhu S. Psychosis may be associated with toxoplasmosis. Med Hyp. 2009, 73:799– 801.