## **Images in Clinical Tropical Medicine**

## A Case of Loxoscelism in Southern France

Thomas Hubiche,\* Pascal Delaunay, and Pascal del Giudice

Unité de Dermatologie–Infectiologie, Centre Hospitalier Intercommunal Fréjus Saint Raphaël, Fréjus, France; Service de Parasitologie-Mycologie, Hôpital de l'Archet, Centre Hospitalier Universitaire de Nice, Nice, France; Institut National de la Santé et de la Recherche Médicale, Unite 895/Université de Nice-Sophia Antipolis, Nice, France

An 80-year-old man living in Fréjus in southern France had a cellulitis on the right arm (Figure 1). The patient had no fever, chills, systemic symptoms, or other clinical signs. He felt a slight pain in his arm during the night and while folding his arm, he crushed a spider. The spider's body was immediately recovered and then identified by an entomologist (Figure 2). This typical skin lesion and the spider identification defined this spider bite as an envenomation by a *Loxosceles* sp. spider. The outcome was good after only antalgic treatment.

Infections with herpes zoster virus, herpes simplex virus, and Panton-Valentine toxin-positive *Staphylococcus aureus* can be misdiagnosed as necrotic arachnidism.<sup>1</sup> Nevertheless, the characteristic red, white, and blue sign visible for the first few days (Figure 1) has been associated with loxoscelism. This sign is a consequence of erythema, ischemia, and thrombosis observed from the periphery to the center of the lesion. *Loxosceles rufescens* was suspected because it is endemic to Mediterranean regions (*L. reclusa* is not endemic to this region).<sup>2</sup>

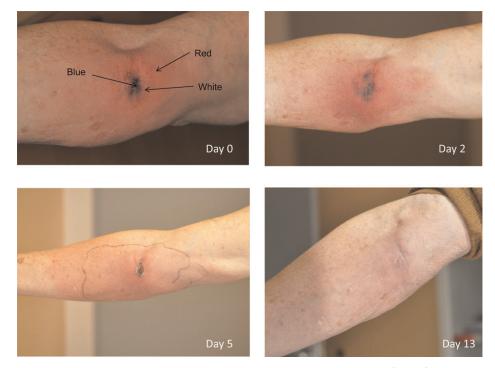

FIGURE 1. Skin reaction after a Loxosceles sp. spider bite, showing the red, white, and blue sign (arrows), day 0-13, southern France.

<sup>\*</sup>Address correspondence to Thomas Hubiche, Unité de Dermatologie—Infectiologie, Centre Hospitalier Intercommunal Fréjus Saint Raphaël, 240 Avenue de Saint Lambert, 83600 Fréjus, France. E-mail: hubiche-t@chi-frejus-saint-raphael.fr

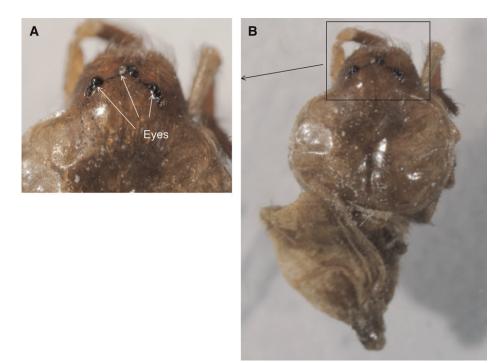

FIGURE 2. **A**, Enlargement of the head and eyes of the spider in **B**. Identification of the genus *Loxosceles* was based on six eyes in a curved row on the upper part of the body (prosoma). The species *L. rufescens* can be suspected because of the geographic location (southern France).

Received May 25, 2012. Accepted for publication October 7, 2012.

Acknowledgment: We thank Christine Rollard (Département de Systématique et Evolution, Unité de Taxonomie Collection, Section Arthropodes, Muséum National d'Histoire Naturelle, Paris, France) for help in identification of the spider.

Authors' addresses: Thomas Hubiche and Pascal del Giudice, Unité de Dermatologie-Infectiologie, Centre Hospitalier Intercommunal Fréjus Saint Raphaël, Fréjus, France, E-mails: hubiche-t@chi-frejus-saint-raphael.fr and del-giudice-p@chi-frejus-saint-raphael.fr. Pascal Delaunay, Service de Parasitologie-Mycologie, Hôpital de l'Archet, Centre Hospitalier Universitaire de Nice, Nice, France, and Institut National de la Santé et de la Recherche Médicale,

Unite 895/Université de Nice-Sophia Antipolis, Nice, France, E-mail: delaunay.p@chu-nice.fr.

## **REFERENCES**

- 1. Swanson DL, Vetter RS, 2005. Bites of brown recluse spiders and suspected necrotic arachnidism. *N Engl J Med* 352: 700–707.
- Yigit N, Bayram A, Ulasoglu D, Danisman T, Corakocal I, Sabcak Z, 2008. Loxosceles spider bite in Turkey (Loxisceles rufescens, Sicariidae, Araneae). J Venom Anim Toxins Incl Trop Dis 14: 178–187.