A mixed FSH and TSH pituitary adenoma

# An FSH and TSH pituitary adenoma, presenting with precocious puberty and central hyperthyroidism

Guadalupe Vargas<sup>1</sup>, Lourdes-Josefina Balcazar-Hernandez<sup>1</sup>, Virgilio Melgar<sup>2</sup>, Roser-Montserrat Magriña-Mercado<sup>1</sup>, Baldomero Gonzalez<sup>1</sup>, Javier Baquera<sup>3</sup> and Moisés Mercado<sup>1,2</sup>

<sup>1</sup>Endocrinology Service and Experimental Endocrinology Unit, Hospital de Especialidades, Centro Médico Nacional Siglo XXI, IMSS, Mexico City, Mexico, <sup>2</sup>Neurological Center, and <sup>3</sup>Pathology Department, American British Cowdray Hospital, Mexico City, Mexico Correspondence should be addressed to M Mercado **Email** mmercadoa@yahoo.com

# Summary

A 19-year-old woman with a history of isosexual precocious puberty and bilateral oophorectomy at age 10 years because of giant ovarian cysts, presents with headaches and mild symptoms and signs of hyperthyroidism. Hormonal evaluation revealed elevated FSH and LH levels in the postmenopausal range and free hyperthyroxinemia with an inappropriately normal TSH. Pituitary MRI showed a 2-cm macroadenoma with suprasellar extension. She underwent successful surgical resection of the pituitary tumor, which proved to be composed of two distinct populations of cells, each of them strongly immunoreactive for FSH and TSH, respectively. This mixed adenoma resulted in two different hormonal hypersecretion syndromes: the first one during childhood and consisting of central precocious puberty and ovarian hyperstimulation due to the excessive secretion of biologically active FSH and which was not investigated in detail and 10 years later, central hyperthyroidism due to inappropriate secretion of biologically active FSH secreted by a pituitary adenoma have been previously reported in the literature. However, this is the first reported case of a mixed adenoma capable of secreting both, biologically active FSH and TSH.

# Learning points:

- Although functioning gonadotrophinomas are infrequent, they should be included in the differential diagnosis of isosexual central precocious puberty.
- Some functioning gonadotrophinomas are mixed adenomas, secreting other biologically active hormones besides FSH, such as TSH.
- Early recognition and appropriate treatment of these tumors by transsphenoidal surgery is crucial in order to avoid unnecessary therapeutic interventions that may irreversibly compromise gonadal function.

# Background

The vast majority of nonfunctioning pituitary adenomas (NFPAs) are either diagnosed incidentally on imaging studies performed for unrelated reasons or present with symptoms and signs of mass effect such as headache

and visual field abnormalities (1, 2). Over 50% of NFPA are of gonadotrope differentiation since they immunostain for  $\beta$ LH (luteinizing hormone),  $\beta$ FSH (follicle stimulating hormone) or  $\alpha$ -subunit, as well as for

© 2017 The authors



SF-1 (steroidogenic factor-1), while they are non-reactive to Pit-1 (pituitary transcription factor 1) (2). However, gonadotrophinomas seldom result in a hormonal hypersecretion syndrome because the peptides they synthesize are either not secreted or constitute hormone fragments devoid of biological activity (1, 2). A few of these gonadotrophinomas do secrete biologically active hormones, usually FSH, and are known as functioning gonadotrophin-producing adenomas (FGA) (3). These FGA can result in isosexual central precocious puberty in children of both sexes, menstrual irregularities and ovarian hyperstimulation in premenopausal women and testicular enlargement in males (3).

We hereby present the case of a young woman with a history of isosexual, central precocious puberty during childhood, who 10 years later was found to have a mixed FSH- and TSH-producing adenoma resulting in central hyperthyroidism.

## **Case presentation**

19-year-old woman was referred to the А Neuroendocrinology Clinic because of headaches and abnormal thyroid function tests. A throbbing, frontoparietal headache developed approximately one year before and had become progressively worse over the 2 months prior to presentation, occurring daily and being partially relieved by non-narcotic analgesics; it was not associated with nausea, vomiting or visual abnormalities. She also complained of anxiety, insomnia and occasional palpitations for about 6 months, but specifically denied acral changes and galactorrhea. She did not smoke or abuse alcohol or recreational drugs; her family history was unremarkable.

Her medical history was notable for central precocious puberty diagnosed at 7 years of age when she had the onset of secondary sexual characteristics, including the development of mammary glands and the appearance of axillary and pubic hair, which was followed by the initiation of menses. At 10 years of age, she presented to another hospital with acute lower abdominal pain and ultrasound examination revealed the presence of large, bilateral ovarian cysts, measuring over 15 cm in their largest diameter. She underwent surgical exploration and was subjected to bilateral oophorectomy. The pathological diagnosis was that of giant follicular cysts. Thereafter, she was intermittently treated with oral contraceptives until age 15 years, when they were stopped because of recurrent mastitis. She remained amenorrheic, except for the periods of time when she received oral contraceptives.

On physical examination, her blood pressure was 120/70 mmHg, pulse 96 and regular, temperature 36.5°C, height 1.49 m, weight 54 kg (body mass index of 24). Optic fundi was normal, with no papilledema, as was the examination of visual fields by confrontation (later confirmed by Goldmann perimetry), and there was no evidence of oculomotor abnormalities. Her thyroid gland was palpable but normal in size and consistency, with no evidence of nodules or goiter. She had mild fine distal tremor and deep tendon reflexes were increased, but no focal neurological signs were found. Her breasts were asymmetric in size (left larger than right); axillary and pubic hair were present but scant.

## Investigations

Basic laboratory examination showed a normal cell blood count, and blood chemistries with normal glucose, as well as renal and hepatic function. Hormonal determinations revealed markedly elevated FSH and LH, along with a low estradiol concentration (Table 1). Serum prolactin (PRL), morning cortisol and insulin-like growth factor 1 (IGF-1) concentrations were all within normal limits (Table 1). Thyroid function tests performed in two different laboratories and on three different occasions revealed a mildly elevated free thyroxine with an inappropriately normal TSH level (precipitation of potentially interfering human anti-mouse heterophilic antibodies was performed prior to TSH immunoassay) (Table 1). A T3 suppression test (300µg) resulted in a 69% reduction in TSH levels from baseline. Head magnetic resonance imaging (MRI) demonstrated the presence of a  $20 \times 14 \times 13$  mm (cephalocaudal, transversal and anterior-posterior diameters) hyperintense PITUITARY lesion on T1-weighted images,

Table 1	Hormonal levels before and 3 months after		
transsphenoidal surgery.			

Parameters	Pre-operation	3 months post-operation	Reference range
TSH (IU/mL)	2.6	1.9	0.3–3
Free T4 (ng/dL)	1.9	1.04	0.6–1.3
LH (IU/mL)	36.39	22.3	2–10
FSH (IU/mL)	59.23	30.4	2–12
Estradiol (pg/mL)	10	<5	50-300
Prolactin (ng/mL)*	16.6	9.8	3–24
Cortisol (µg/dL)	17.7	14.54	14–25
IGF-1 (ng/mL)**	453	408	150–450

\*1:100 dilution; \*\*reference range for age.



A mixed FSH and TSH pituitary adenoma

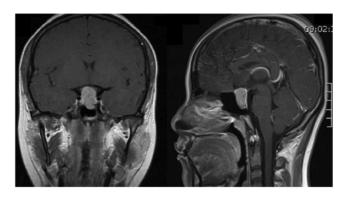

#### Figure 1

Gadolinium-enhanced, sagittal and coronal views of T1-weighted MRI scans showing a  $20 \times 14 \times 13$  mm (cephalo-caudal, transversal and anterior–posterior diameters) hyperintense pituitary lesion with suprasellar and infrasellar extension.

with significant suprasellar extension and in close contact with the optic chiasm (Fig. 1).

#### **Treatment and follow-up**

She underwent transsphenoidal resection of the pituitary macroadenoma successfully. Three months after surgery, the patient's headaches had resolved and the anxiety, insomnia and palpitations were much improved. LH and FSH levels had decreased considerably compared to preoperative values but remained in the postmenopausal range; free T4 concentrations had decreased to within the normal range and both, the somatotrophic and corticotrophic axes remained intact (Table 1). Postoperative MRI revealed a complete resection of the lesion and a partial empty sella. She was started on daily oral estradiol along with medroxyprogesterone the last 10 days of the month.

#### Pathology and immunohistochemistry

Pathological examination of the surgical specimen reported a chromophobe adenoma on hematoxylin and eosin staining, with a predominantly trabecular pattern and occasional pseudorosette formation (Fig. 2). Immunohistochemistry for growth hormone (GH), PRL and adrenocorticotrophin hormone (ACTH) was negative, whereas there was strong immunostaining for both FSH $\beta$ and TSH $\beta$ . Double immunostaining with anti-FSH $\beta$  and anti-TSH $\beta$  antibodies revealed that these hormones were produced by two different populations of cells. Cam 5.2 immunostaining showed a diffuse cytoplasmic pattern, compatible with a densely granulated adenoma, and the Ki-67 proliferative index was 1–2% and restricted to TSH-positive cells (Fig. 2).

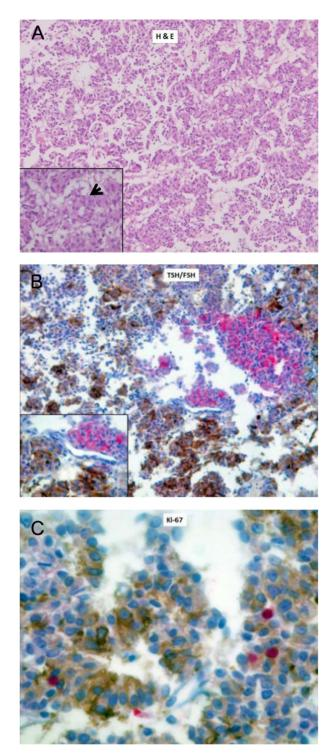

#### Figure 2

Histopathology and immunohistochemistry of the excised tumor. (A) H & E staining (40×, 100× in the inset) of the tumor showing a trabecular pattern and occasional pseudorosette formation (black arrow). (B) Double immunostaining with anti-TSH (brown) and anti-FSH (red) antibodies, labeled with diaminobenzidine and alkaline phosphatase, respectively, showing two distinct populations of cells (40×, 100× in the inset). (C) Ki-67 proliferative index (MIB-1) of 1–2% (positive nuclei are stained in red), mainly restricted to TSH-positive cells (400×).

A mixed FSH and TSH pituitary adenoma

## Discussion

This young woman presented clinically with headache and mild symptoms of thyrotoxicosis as well as with biochemical evidence of inappropriate TSH secretion, suggestive of a thyrotropinoma. MRI demonstrated the presence of a pituitary macroadenoma with suprasellar extension, which was successfully resected and proved to be a densely granulated, bihormonal FSH- and TSHproducing adenoma. Symptoms of hyperthyroidism and those resulting from the mass effect of the lesion resolved upon removal of the adenoma. Several aspects of this case are noteworthy:

Perhaps the most striking feature is the history of precocious puberty during childhood that resulted in ovarian hyperstimulation and the development of giant ovarian cysts. She underwent bilateral oophorectomy and was started on oral contraceptives that she used intermittently. The fact that she was diagnosed more than 10 years later with a FSH-producing pituitary adenoma makes us speculate that her central precocious puberty and ovarian hyperstimulation could have been due to the excessive secretion of biologically active FSH.

Ovarian hyperstimulation leading to the formation of giant ovarian cysts has been recognized to occur in the context of functioning FSH-secreting adenomas in premenopausal women (3). It was first described by Djerassi and coworkers in 1995 in a 39-year-old woman who presented with galactorrhea and menstrual abnormalities, along with an elevated serum FSH and estradiol concentrations and very low LH levels, occurring in the context of a large and recurrent pituitary macroadenoma (4); upon TRH administration, her LH concentrations increased by almost 70%, whereas her FSH levels did not change (4). She was subjected to transsphenoidal resection of her pituitary tumor, which upon detailed immunohistochemical evaluation, was found to be composed of nests and sheets of epithelial cells with a pale eosinophilic cytoplasm, strongly immunoreactive for  $\alpha$ -subunit and focally for  $\beta$ FSH and with negative  $\beta$ LH immunostaining (4). Twenty-six similar cases have since been reported in the English literature (3). Since central precocious puberty in girls is usually regarded as being idiopathic, once it is biochemically documented, many of these patients do not undergo brain-imaging evaluation (5). This was probably the case in our patient and the reason why her pituitary adenoma was not discovered at an earlier stage. The differential diagnosis of central precocious puberty includes arachnoid cysts, ependymomas, germ cell tumors,

low-grade gliomas, craniopharyngiomas, hypothalamic hamartomas, hydrocephalus, radiation to the CNS, primary hypothyroidism and genetic causes such as gainof-function mutations of the kisspeptin gene as well as lossof-function mutations of the MKRN3 gene (5). Pituitary adenomas in general and FGA in particular are very rare in childhood (6). Although still very infrequent, isosexual central precocious puberty due to FGA is somewhat more frequent in males than in females (3). In a series of 15 children diagnosed with pituitary microadenomas, Di Rocco and coworkers described the cases of two girls aged 9 and 10 years who presented with precocious puberty; formal documentation that their respective microadenomas were in fact gonadotropin producing is lacking, because this occurred prior to the emergence of immunohistochemistry (7). Tashiro and coworkers reported the case of a 10-year-old girl with a FSH-secreting adenoma and prominent ovarian enlargement due to giant cysts (8) and Gryngarten and coworkers described a very similar case occurring in an early pubertal 13-year-old girl (9). In both of these last two cases, the timely diagnosis and surgical treatment of the pituitary adenoma resulted in resolution of the giant ovarian cysts (8, 9). In contrast, the lack of an adequate and precise diagnostic work-up in our patient when she presented with the giant ovarian cysts unfortunately resulted in her being subjected to a bilateral oophorectomy.

TSH-producing tumors are frequently plurihormonal, usually co-secreting GH and to a lesser extent PRL (10). GH and PRL co-secretion by thyrotropinomas has been reported to occur in 25–50% of the patients (11, 12). This is in line with the fact that thyrotropes, somatotrophs and lactotropes share the same Pit-1-dependent differentiation lineage (10). Although gonadotrope cell differentiation is not Pit-1 but SF-1 dependent, there are a few reports of patients with thyrotrophinomas whose tumors co-secrete FSH, most of them being bimorphic (13). In fact, this seems to be the case in our patient, whose tumor's immunohistochemical analysis revealed that it was composed of two distinct population of cells, one that immunostained for TSH and another one for FSH.

**Declaration of interest** 

The authors declare that there is no conflict of interest that could be perceived as prejudicing the impartiality of the research reported.

#### Funding

This research did not receive any specific grants from any funding agency be it in the public, private or non-for profit sector.



#### Patient consent

Written informed consent was obtained from the patient.

#### Author contribution statement

Guadalupe Vargas and Virgilio Melgar were, respectively the treating endocrinologist and endocrine fellow in charge of the clinical and biochemical evaluation of the patient; Lourdes Balcazar and Montserrat Magriña, both current endocrine fellows collected and organized the clinical material and reviewed the literature; Javier Baquera was the pathologist in charge of the histopathological and immunohistochemical study of the excised pituitary tumor; Moisés Mercado and Baldomero Gonzalez analyzed the clinical, biochemical, imaging and pathological material, reviewed the literature and prepared the manuscript.

#### References

- Molitch ME 2008 Nonfunctioning pituitary tumors and pituitary incidentalomas. *Endocrinology and Metabolism Clinics of North America* 37 151–171. (doi:10.1016/j.ecl.2007.10.011)
- 2 Vargas G, Gonzalez B, Ramirez C, Ferreira A, Espinosa E, Mendoza V, Guinto G, López-Félix B, Zepeda E & Mercado M 2015 Clinical characteristics and treatment outcome of 485 patients with nonfunctioning pituitary macroadenomas. *International Journal of Endocrinology* **2015** 756069. (doi:10.1155/2015/756069)
- 3 Ntali G, Capatina C, Grossman A & Karavitaki N 2014 Functioning gonadotroph adenomas. *Journal of Clinical Endocrinology and Metabolism* 99 4423–4433. (doi:10.1210/jc.2014-2362)
- 4 Djerassi A, Coutifaris C, West VA, Kapoor SC, Pavlou SN & Snyder PK 1995 Gonadotroph adenoma in a premenopausal woman secreting follicle-stimulating hormone and causing ovarian hyperstimulation.

*Journal of Clinical Endocrinology and Metabolism* **80** 591–594. (doi:10.1210/jc.80.2.591)

- 5 Carel JC & Léger J 2008 Clinical practice. Precocious puberty. New England Journal of Medicine 80 2366–2377. (doi:10.1056/ NEJMcp0800459)
- 6 Guaraldi F, Storr H, Ghizzoni L, Ghigo E & Savage MO 2014 Pediatric pituitary adenomas: a decade of change. *Hormone Research in Paediatrics* 81 145–155. (doi:10.1159/000357673)
- 7 Di Rocco C, Maira G & Borelli P 1982 Pituitary microadenomas in children. *Child's Brain* **9** 165–178. (doi:10.1159/000120052)
- 8 Tashiro H, Katabuchi H, Ohtake H, Kaku T, Ushio Y & Okamura H 1999 A follicle-stimulating hormone-secreting gonadotroph adenoma with ovarian enlargement in a 10-year old girl. *Fertility and Sterility* **72** 158–160. (doi:10.1016/S0015-0282(99)00197-1)
- 9 Gryngarten MG, Braslavsky D, Ballerini MG, Ledesma J, Ropelato MG & Escobar ME 2010 Spontaneous ovarian hyperstimulation syndrome caused by a follicle-stimulating hormone-secreting pituitary macroadenoma in an early pubertal girl. *Hormone Research in Paediatrics* **73** 293–298. (doi:10.1159/000284395)
- 10 Osamura R, Kajiya H, Takei M, Egashira N, Tobita M & Takekoshi S 2008 Pathology of the human pituitary adenomas. *Histochemistry and Cell Biology* **130** 495–507. (doi:10.1007/s00418-008-0472-1)
- 11 Yamada S, Fukuhara N, Hariguchi K, Yamaguchi-Okada M, Nishioka H, Takeshita A, Takeuchi Y, Ito J & Inoshita N 2014 Clinicopathological characteristics and therapeutic outcomes in thyrotropin-secreting pituitary adenomas: a single center study of 90 cases. *Journal of Neurosurgery* **121** 1462–1473. (doi:10.3171/2014.7.JNS1471)
- 12 Azzalin A, Appin CL, Schniederjan MJ, Constantin T, Ritchie JC, Veledar E, Oyesiku NM & Ioachimescu AG 2016 Comprehensive evaluation of thyrotropinomas: single-center 20-year experience. *Pituitary* **19** 183–193. (doi:10.1007/s11102-015-0697-7)
- 13 Tritos N, Eppakayula S, Swearingen B, Hedley-Whyte ET, Miller KK, Nachtingall LB, Grinspoon SK, Billem BMK & Klibanski A 2013 Pathological and clinical features of pituitary adenomas showing TSH immunoreactivity. *Pituitary* 16 287–293. (doi:10.1007/s11102-012-0419-3)

Received in final form 23 April 2017 Accepted 6 June 2017