



# Corrigendum: Perforating Arteries of the Lemniscal Trigone: A Microsurgical Neuroanatomic Description

Santino Ottavio Tomasi<sup>1,2,3\*</sup>, Giuseppe Emmanuele Umana<sup>4</sup>, Gianluca Scalia<sup>5</sup>, Roberto Luis Rubio-Rodriguez<sup>6,7,8</sup>, Giuseppe Raudino<sup>9</sup>, Julian Rechberger<sup>2</sup>, Philipp Geiger<sup>2</sup>, Bipin Chaurasia<sup>10</sup>, Kaan Yagmurlu<sup>11</sup>, Michael T. Lawton<sup>12†</sup> and Peter A. Winkler<sup>1,2,3†</sup>

<sup>1</sup> Department of Neurological Surgery - Christian Doppler Klinik, Salzburg, Austria, <sup>2</sup> Department of Neurosurgery, Paracelsus Medical University Salzburg, Salzburg, Austria, <sup>3</sup> Laboratory for Microsurgical Neuroanatomy - Christian Doppler Klinik, Salzburg, Austria, <sup>4</sup> Department of Neurosurgery, Cannizzaro Hospital, Trauma Center, Gamma Knife Center, Catania, Italy, <sup>5</sup> Neurosurgery Unit, Highly Specialized Hospital and of National Importance "Garibaldi", Catania, Italy, <sup>6</sup> Skull Base and Cerebrovascular Laboratory, University of California, San Francisco, San Francisco, CA, United States, <sup>7</sup> Department of Neurological Surgery, University of California, San Francisco, San Francisco, CA, United States, <sup>8</sup> Department of Otolaryngology - Head and Neck Surgery, University of California, San Francisco, San Francisco, CA, United States, <sup>9</sup> Department of Neurosurgery - Humanitas, Istituto Clinico Catanese, Catania, Italy, <sup>10</sup> Department of Neurosurgery, Neurosurgery Clinic, Birgunj, Nepal, <sup>11</sup> Department of Neurosurgery, University of Virginia, Charlottesville, VA, United States, <sup>12</sup> Department of Neurosurgery, Barrow Neurological Institute, St. Joseph's Hospital and Medical Center, Phoenix, AZ, United States

## OPEN ACCESS

**Approved by:**  
Frontiers Editorial Office,  
Frontiers Media SA, Switzerland

**\*Correspondence:**  
Santino Ottavio Tomasi  
tomasi.brainandspinesurgery@  
gmail.com;  
s.tomasi@salk.at

<sup>†</sup>These authors have contributed  
equally to this work and share senior  
authorship

**Received:** 14 December 2021

**Accepted:** 15 December 2021

**Published:** 05 January 2022

**Citation:**  
Tomasi SO, Umana GE, Scalia G,  
Rubio-Rodriguez RL, Raudino G,  
Rechberger J, Geiger P, Chaurasia B,  
Yagmurlu K, Lawton MT and  
Winkler PA (2022) Corrigendum:  
Perforating Arteries of the Lemniscal  
Trigone: A Microsurgical  
Neuroanatomic Description.  
*Front. Neuroanat.* 15:835799.  
doi: 10.3389/fnana.2021.835799

**Keywords:** lemniscal trigone, dorsolateral midbrain perforating zone, microsurgical anatomy, arterial capillary network, perforating arteries, anatomical variability

## A Corrigendum on

**Perforating Arteries of the Lemniscal Trigone: A Microsurgical Neuroanatomic Description**  
by Tomasi, S. O., Umana, G. E., Scalia, G., Rubio-Rodriguez, R. L., Raudino, G., Rechberger, J., Geiger, P., Chaurasia, B., Yagmurlu, K., Lawton, M. T., and Winkler, P. A. (2021). *Front. Neuroanat.* 15:675313. doi: 10.3389/fnana.2021.675313

In the original article, there was a mistake in **Figure 1** as published. The word trigone (in purple type) was misspelled ("trigon"). The corrected **Figure 1** appears below.

The authors apologize for this error and state that this does not change the scientific conclusions of the article in any way. The original article has been updated.

**Publisher's Note:** All claims expressed in this article are solely those of the authors and do not necessarily represent those of their affiliated organizations, or those of the publisher, the editors and the reviewers. Any product that may be evaluated in this article, or claim that may be made by its manufacturer, is not guaranteed or endorsed by the publisher.

Copyright © 2022 Tomasi, Umana, Scalia, Rubio-Rodriguez, Raudino, Rechberger, Geiger, Chaurasia, Yagmurlu, Lawton and Winkler. This is an open-access article distributed under the terms of the Creative Commons Attribution License (CC BY). The use, distribution or reproduction in other forums is permitted, provided the original author(s) and the copyright owner(s) are credited and that the original publication in this journal is cited, in accordance with accepted academic practice. No use, distribution or reproduction is permitted which does not comply with these terms.



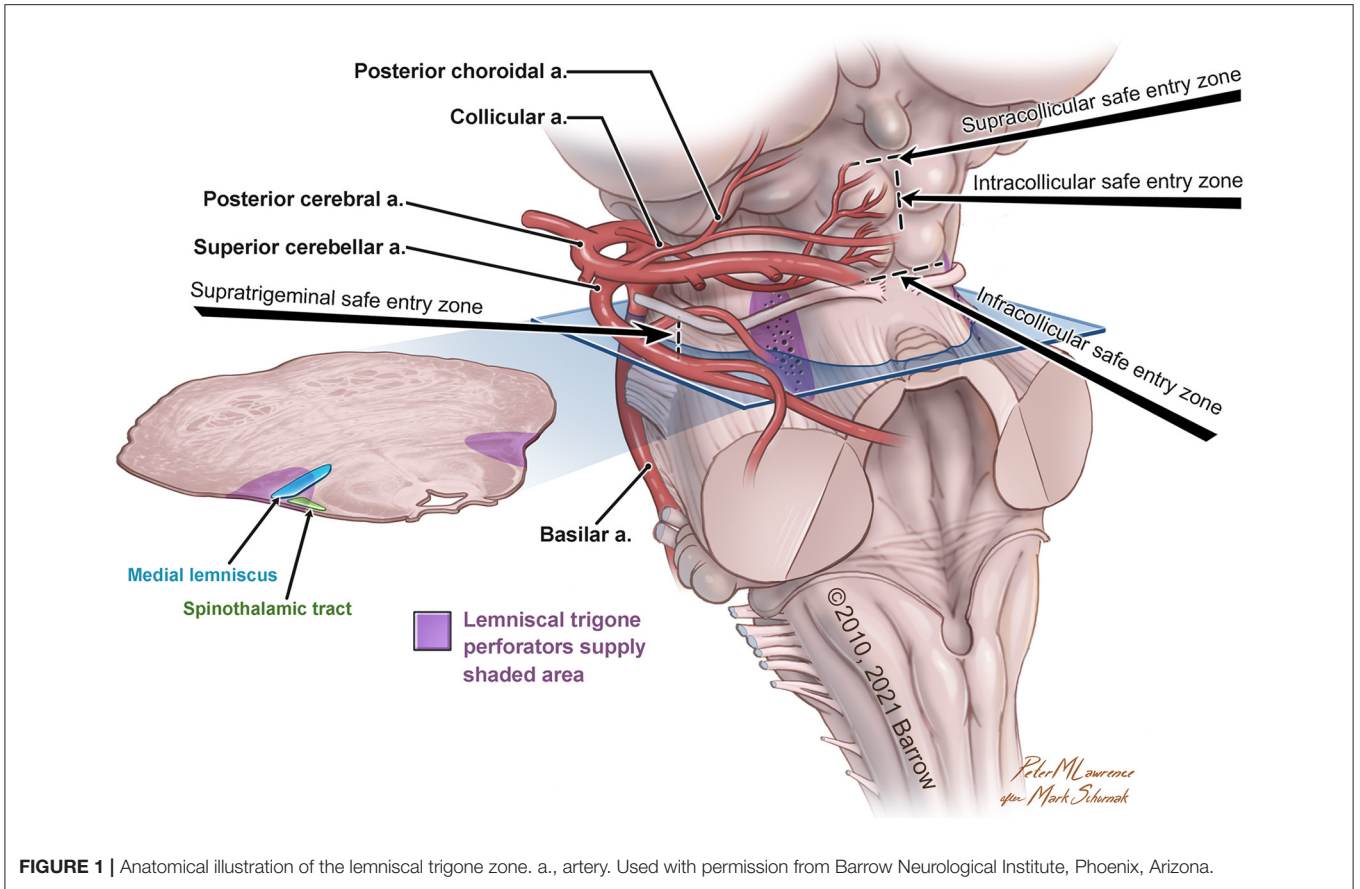

**FIGURE 1** | Anatomical illustration of the lemniscal trigone zone. a., artery. Used with permission from Barrow Neurological Institute, Phoenix, Arizona.