

Since January 2020 Elsevier has created a COVID-19 resource centre with free information in English and Mandarin on the novel coronavirus COVID-19. The COVID-19 resource centre is hosted on Elsevier Connect, the company's public news and information website.

Elsevier hereby grants permission to make all its COVID-19-related research that is available on the COVID-19 resource centre - including this research content - immediately available in PubMed Central and other publicly funded repositories, such as the WHO COVID database with rights for unrestricted research re-use and analyses in any form or by any means with acknowledgement of the original source. These permissions are granted for free by Elsevier for as long as the COVID-19 resource centre remains active.

SUPPLEMENTARY MATERIAL

Supplementary File (PDF)

Figure S1. IgAN with minor histomorphologic alterations on light microscopy. (A) Representative glomerulus showing mild mesangial matrix expansion without mesangial hypercellularity on periodic acid-Schiff stain, original magnification \times 40. (B) Immunofluorescence microscopy with 3+ granular mesangial reactivity for IqA, original magnification $\times 10$. Bar = 20 μ m (A) and 50 µm (B).

Figure S2. IgAN with cellular glomerular crescents. (A) Moderate interstitial fibrosis is evident on the trichrome stain. (B) The glomerulus on the left shows a segmental cellular crescent, and the glomerulus on the right shows segmental mesangial hypercellularity with mild mesangial matrix expansion on periodic acid-Schiff stain. (C) Immunofluorescence staining shows 2+ granular mesangial staining for IgA. (D) Electron microscopy shows electron-dense deposits in mesangium. Bar = 600 μ m (A), 60 μ m (**B**,**C**), and 1 μm (**D**).

- 1. Rahim SEG, Lin JT, Wang JC. A case of gross hematuria and IgA nephropathy flare-up following SARS-CoV-2 vaccination. Kidney Int. 2021:100:238.
- 2. Negrea L, Rovin BH. Gross hematuria following vaccination for severe acute respiratory syndrome coronavirus 2 in 2 patients with IqA nephropathy. Kidney Int. 2021;99:1487.
- 3. Perrin P, Bassand X, Benotmane I, Bouvier N. Gross hematuria following SARS-CoV-2 vaccination in patients with IgA nephropathy. Kidney Int. 2021:100:466-468.
- Tan HZ, Tan RY, Choo JCJ, et al. Is COVID-19 vaccination unmasking 4. glomerulonephritis? Kidney Int. 2021;100:469-471.

Christian Hanna¹, Loren P. Herrera Hernandez², Lihong Bu³, Sarah Kizilbash⁴, Lydia Najera⁴, Michelle N. Rheault⁴, Jan Czyzyk³ and Anne M. Kouri⁴

¹Division of Pediatric Nephrology and Hypertension, Mayo Clinic, Rochester, Minnesota, USA; ²Department of Laboratory Medicine and Pathology, Mayo Clinic, Rochester, Minnesota, USA; ³Department of Laboratory Medicine and Pathology, University of Minnesota, Minneapolis, Minnesota, USA; and ⁴Division of Pediatric Nephrology, University of Minnesota, Minneapolis, Minnesota, USA

Correspondence: Anne M. Kouri, 2450 Riverside Ave, Corporate Blda, Minneapolis, Minnesota 55454, USA. E-mail: akouri@umn.edu

Kidney International (2021) 100, 705-706; https://doi.org/10.1016/ j.kint.2021.06.032

Copyright © 2021, International Society of Nephrology. Published by Elsevier Inc. All rights reserved.

Granulomatous vasculitis after the AstraZeneca anti-SARS-CoV-2 vaccine



To the editor: Several reports of newly diagnosed or relapses of immune-mediated renal diseases following vaccination with anti-severe acute respiratory syndrome coronavirus 2 (SARS-CoV-2) mRNA and AstraZeneca vaccines recently emerged in the litterature.^{1,2}

We report the case of a 77-year-old man who developed an acute granulomatous nephritis associated with vasculitis after the first dose of the AstraZeneca vaccine. The patient had no

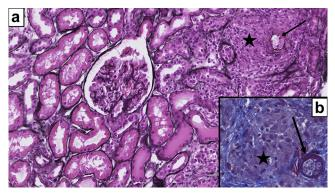

Figure 1 | (a,b) On light microscopy, the renal parenchyma is infiltrated by chronic interstitial inflammatory cells and poorly formed granulomas (stars). Some of these granulomas surrounded small vessels, which rarely showed segmental fibrinoid necrosis (arrows). Glomeruli are normal. (a) Jones silver stain, original magnification \times 20; (**b**) Masson trichrome stain, original magnification \times 40.

significant medical history, and serum creatinine (SCr) was 1.2 mg/dl a month before vaccination with a protein-tocreatinine ratio at 0.07 g/g (N = 0.15) of creatinine. Four weeks after injection, the patient presented with fever, night sweating, and anorexia. He was not taking any medication. Laboratory tests revealed acute kidney injury (SCr, 2.7 mg/dl), normal proteinuria, no hematuria, and a C-reactive protein (CRP) level of 200 mg/L. Nasopharyngeal swab for SARS-CoV-2 was negative by polymerase chain reaction, as were anti-SARS-CoV-2 and anti-neutrophil cytoplasmic antibodies (repeated twice 15 days apart). Fluorine-18fluorodeoxyglucose positron emission tomography scan showed diffuse hypermetabolism of medium vessels, suggesting vasculitis. The kidney biopsy revealed diffuse interstitial edema with noncaseating nonnecrotizing granulomas around small vessels (Figure 1); one showed fibrinoid necrosis. There were no immune deposits. Serum Quanti-FERON for tuberculosis was negative, and there were no radiological or biological findings suggestive of sarcoidosis. The patient was started on methylprednisolone, with normalization of SCr and CRP levels within 4 weeks. Interestingly, the patient eventually mounted a humoral response 8 weeks after vaccination.

The association of vasculitis with influenza and pertussis vaccines has already been described but without granulomatous pattern.³ Although causality between the renal lesions and the AstraZeneca vaccine cannot be definitively proven, the timing-and the absence of other causes-makes the link between the 2 plausible.⁴

- 1. Morlidge C, El-Kateb S, Jeevaratnam P, Thompson B. Relapse of minimal change disease following the AstraZeneca COVID-19 vaccine. Kidney Int. 2021:100:459.
- 2. Masset C, Kervella D, Kandel-Aznar C, et al. Relapse of IgG4-related nephritis following mRNA COVID-19 vaccine. Kidney Int. 2021;100: 465-466
- 3. Patel C, Shah HH. Vaccine-associated kidney diseases: a narrative review of the literature. Saudi J Kidney Dis Transpl. 2019;30:1002-1009.

 Shah S, Carter-Monroe N, Atta MG. Granulomatous interstitial nephritis. Clin Kidney J. 2015;8:516–523.

Valentine Gillion¹, Michel Jadoul¹, Nathalie Demoulin¹, Selda Aydin² and Arnaud Devresse¹

¹Department of Nephrology, Saint Luc University Clinics, Brussels, Belgium; and ²Department of Pathology, Saint Luc University Clinics, Brussels, Belgium

Correspondence: Arnaud Devresse, Department of Nephrology, Saint Luc University Clinics, Brussels, Belgium. E-mail: arnaud.devresse@uclouvain.be

Kidney International (2021) **100,** 706–707; https://doi.org/10.1016/ j.kint.2021.06.033

Copyright o 2021, International Society of Nephrology. Published by Elsevier Inc. All rights reserved.

Fumarate in membranous nephropathy: more questions than answers



To the editor: A recent metabolomics study of urine in membranous nephropathy (MN) reports significant changes in 14 of 71 metabolites quantified by nuclear magnetic resonance, including 2-fold higher urinary fumarate in phospholipase A2 receptor-associated MN versus healthy controls.¹ This increase in urinary fumarate is attributed to the downregulation in podocytes of fumarate hydrase-the enzyme converting fumarate to malate-followed by a buildup in fumarate levels. However, alternative interpretations are possible. Supporting evidence from patients is limited to decreased fumarate hydrase staining in glomeruli from phospholipase A2 receptor-associated MN. However, net changes in fumarate levels also depend on other reactions producing or consuming this metabolite, not investigated in this study. Fumarate reacts with cysteine residues via Michael addition, forming a covalent adduct, 2-succinocysteine, that can be detected immunohistochemically. Aberrant protein succination provides a robust biomarker for high fumarate levels in fumarate hydrase deficiency.² Immunostaining for 2-succinocysteine, which could have probed for high fumarate levels in podocytes from MN patients, was not performed.

Notwithstanding fumarate excretion by podocytes, the urine composition is fine-tuned by tubular reabsorption. The transporter responsible for fumarate uptake from the tubular filtrate is the sodium dicarboxylate cotransporter-1 (NaDC1), expressed in kidneys at the brush border of proximal tubular cells.³ NaDC1-knockout mice excrete significantly higher amounts of Krebs cycle intermediates in urine, including fumarate (see Figure 2 in the study by Ho *et al.*).⁴ Furthermore, tubular NaDC1 is downregulated after renal ischemia reperfusion injury or obstructive nephropathy.^{5,6} Excessive amounts of protein in the glomerular filtrate are also known to injure proximal tubular epithelial cells, which may likewise downregulate tubular NaDC1. In conclusion, more studies are needed to distinguish whether the increased urinary fumarate excretion is due to podocyte or tubular dysfunction

or both. Presently, it seems premature to conclude that fumarate mediates podocyte injury in phospholipase A2 receptor-associated MN.

ACKNOWLEDGEMENTS

D-BB is supported by a pilot project funded by grant U54 MD0007586 from the National Institute of Minority Health and Health Disparities and by award LR190150 from the Lupus Research Program of the Department of Defense, United States.

- 1. Jo HA, Hyeon JS, Yang SH, et al. Fumarate modulates phospholipase A2 receptor autoimmunity-induced podocyte injury in membranous nephropathy. *Kidney Int.* 2021;99:443–455.
- Bardella C, El-Bahrawy M, Frizzell N, et al. Aberrant succination of proteins in fumarate hydratase-deficient mice and HLRCC patients is a robust biomarker of mutation status. J Pathol. 2011;225:4–11.
- Pajor AM. Sodium-coupled dicarboxylate and citrate transporters from the SLC13 family. *Pflugers Arch.* 2014;466:119–130.
- Ho HT, Ko BC, Cheung AK, et al. Generation and characterization of sodium-dicarboxylate cotransporter-deficient mice. *Kidney Int.* 2007;72: 63–71.
- Di Giusto G, Anzai N, Endou H, et al. Oat5 and NaDC1 protein abundance in kidney and urine after renal ischemic reperfusion injury. J Histochem Cytochem. 2009;57:17–27.
- Campagno RV, Severin MJ, Nosetto EC, et al. Renal expression and urinary excretion of Na(+)/dicarboxylate cotransporter 1 (NaDC1) in obstructive nephropathy: a candidate biomarker for this pathology. *Pflugers Arch*. 2018;470:1777–1786.

Dorin-Bogdan Borza

¹Department of Microbiology, Immunology and Physiology, Meharry Medical College, Nashville, Tennessee, USA

Correspondence: Dorin-Bogdan Borza, Department of Microbiology, Immunology and Physiology, Meharry Medical College, 1005 Dr. D.B. Todd, Jr. Blvd, Nashville, TN 37208, USA. E-mail: dborza@mmc.edu

Kidney International (2021) **100,** 707; https://doi.org/10.1016/j.kint.2021.03.035 Copyright © 2021, International Society of Nephrology. Published by Elsevier Inc. All rights reserved.

The authors reply: We appreciate the thoughtful letter from Dr. Borza.¹ We agree with the critique that 2-succinocysteine staining would be informative to identify the source of the increased urinary



fumarate in patients with phospholipase A2 receptor (PLA2R)associated membranous nephropathy (MN). We also speculate that this increase might not entirely originate from the podocytes. However, we showed that the fumarate hydratase (FH) expression in the podocytes of patients with PLA2R-associated MN was attenuated compared with that of healthy and disease controls.² We also demonstrated that treatment of podocytes in vitro with purified IgG from MN patients attenuated FH expression, accompanied by an increase in fumarate levels. These changes were coupled with an increase in podocyte injury markers. Furthermore, FH overexpression ameliorated these alterations, whereas FH knockdown exhibited synergistic effects with IgG from MN patients.² In our study, we did not aim to elucidate the origin of increased urinary fumarate. We intended to evaluate the clinical usefulness of urinary fumarate as a predictive biomarker and its role in podocyte injury following PLA2R autoimmunity.