



Could Chronic Idiopatic Intestinal Pseudo-Obstruction Be Related to Viral Infections?

Emanuele Sinagra ^{1,2,*,†}, Gaia Pellegatta ^{3,†}, Marcello Maida ⁴, Francesca Rossi ¹, Giuseppe Conoscenti ¹, Socrate Pallio ⁵, Rita Alloro ⁶, Dario Raimondo ¹ and Andrea Anderloni ³

- ¹ Gastroenterology and Endoscopy Unit, Fondazione Istituto San Raffaele-Giuseppe Giglio, Contrada Pietra Pollastra Pisciotto, 90015 Cefalù, Italy; fraross76@hotmail.com (F.R.); dottgconoscenti@gmail.com (G.C.); dario.raimondo@hsrgiglio.it (D.R.)
- ² Euro-Mediterranean Institute of Science and Technology (IEMEST), 90139 Palermo, Italy
- ³ Digestive Endoscopy Unit, Division of Gastroenterology, Humanitas Clinical and Research Center (IRCCS), 20089 Rozzano, Italy; gaia.pellegatta@gmail.com (G.P.); andrea_anderloni@hotmail.com (A.A.)
- ⁴ Gastroenterology and Endoscopy Unit, S. Elia-Raimondi Hospital, 93100 Caltanissetta, Italy; marcello.maida@hotmail.it
- ⁵ Endoscopy Unit, University Hospital Policlinic G. Martino, 98125 Messina, Italy; socratep@tin.it
- ⁶ Division of General and Oncologic Surgery, Department of Surgical, Oncological and Oral Sciences (DICHIRONS), University of Palermo, 90133 Palermo, Italy; ritalloro@hotmail.it
- Correspondence: emanuelesinagra83@googlemail.com; Tel.: +39-921-920-712
- + Equal contribution.

Abstract: Chronic idiopathic intestinal pseudo-obstruction (CIIPO) is a disease characterized by symptoms and signs of small bowel obstruction in the absence of displayable mechanical obstruction. Due to the known neuropathic capacity of several viruses, and their localization in the intestine, it has been hypothesized that such viruses could be involved in the pathogenesis of CIIPO. The most frequently involved viruses are John Cunningham virus, Herpesviridae, Flaviviruses, Epstein–Barr virus and Citomegalovirus. Therefore, the present narrative review aims to sum up some new perspectives in the etiology and pathophysiology of CIIPO.

Keywords: virus; chronic idiopathic intestinal pseudo-obstruction; gastrointestinal motility disorders

1. Introduction

Chronic idiopathic intestinal pseudo-obstruction (CIIPO) is a disease characterized by symptoms and signs of small bowel obstruction in the absence of displayable mechanical obstruction [1–3].

In a Japanese survey, the prevalence of CIIPO was estimated to be 0.80 to 1.00 per 100,000, with an incidence of 0.21 to 0.24 per 100,000 [4].

It represents one of the most frequent reasons of chronic intestinal failure both in children (15%) and adults (20%) [3,5–8]. In particular, patients affected by CIIPO are unable to continue with enteric nutrition and consequently to maintain their body weight.

CIIPO is an idiopathic condition in almost fifty percent of cases [4]. However, affected patients need to be investigated by further diagnostic procedures (imaging, endoscopic, laboratory testing, etc.) just to exclude secondary causes of CIIPO. Among these, all the diseases affecting the control mechanisms of intestinal working at different levels (muscular, and intrinsic and extrinsic neural) could be responsible for secondary CIIPO [2]. In fact, the extrinsic autonomic nervous system can be affected both centrally (for example, Parkinson's disease, vascular stroke, encephalitis, neoplasms and diseases affecting the encephalic autonomous centers) and peripherally (for example, diabetic neuropathy, or further neuropathies involving the enteric nervous system such as Hirschsprung Disease and Chagas Disease) [2,9]. This also includes paraneoplastic syndromes [10–12],



Citation: Sinagra, E.; Pellegatta, G.; Maida, M.; Rossi, F.; Conoscenti, G.; Pallio, S.; Alloro, R.; Raimondo, D.; Anderloni, A. Could Chronic Idiopatic Intestinal Pseudo-Obstruction Be Related to Viral Infections? *J. Clin. Med.* **2021**, *10*, 268. https://doi.org/10.3390/ jcm10020268

Received: 30 November 2020 Accepted: 11 January 2021 Published: 13 January 2021

Publisher's Note: MDPI stays neutral with regard to jurisdictional claims in published maps and institutional affiliations.



Copyright: © 2021 by the authors. Licensee MDPI, Basel, Switzerland. This article is an open access article distributed under the terms and conditions of the Creative Commons Attribution (CC BY) license (https://creativecommons.org/licenses/by/4.0/). immune-mediated [13,14] and collagen diseases, and viral infections. Furthermore, radiation enteritis, collagenosis, jejunal diverticulosis, and Ehlers-Danlos syndrome could cause neuronal and myogenic dysfunction [2].

CIIPO is usually sporadic, even if familial forms have also been described [2,3,15,16].

The most common clinical features of CIIPO are represented by bloating, abdominal pain and distension, which may be acute, recurrent, or chronic [3,5].

The diagnosis of CIIPO is usually based on the finding of longstanding symptoms of mechanical obstruction in the absence of an anatomic cause on radiologic examination and endoscopy, and evidence of impaired motility [2]. We can distinguish CIIPO from other causes of mechanical obstruction or further acute functional causes of obstruction based on the time course, location of dilation, symptom progression, and findings on imaging [17,18].

Manometry is expected to represent the gold standard for diagnosis [19], even if wireless motility capsule or the SmartPill methodology [20], through the assessment of both the gastric and colonic function, represents an important adjunct.

Full-thickness small bowel biopsies, acquired in surgical specimens, could help in identifying the site of damage and in guiding therapy [2,19].

In the diagnostic work-up of suspected CIIPO, laboratory tests can help to find secondary causes: complete blood count, electrolytes, liver tests, vitamin B12, folate, celiac serologies, thyrotropin, serologic test for herpes simplex virus (HSV), cytomegalovirus (CMV), Epstein–Barr virus (EBV), markers of inflammation (e.g., erythrocyte sedimentation rate-ESR, C-reactive protein-CRP).

In particular, searching for the aforementioned viral infections is mandatory because several systemic viral infections could involve the enteric nervous system with the consequence of an alterated peristaltic activity [1]. The most involved viruses are John Cunningham virus (JCV), HSV, EBV, CMV, varicella zoster virus (VZV) and Flaviviruses.

Therefore, the present narrative review aims to sum up some new perspectives in the etiology and pathophysiology of CIIPO.

2. JC Virus

JCV belongs to human polyomaviruses and to the Papovaviridae family and is a non-enveloped, small (45 nm) virus with a circular double-stranded DNA genome [21,22].

JCV was firstly identified in 1952 in a patient (with initials "J.C.") affected by Hodgkin's lymphoma and progressive multifocal leukoencephalopathy (PML) [21,23]. It can be transmitted through fecal–oral and respiratory routes [24,25], blood transfusions, organ transplantation, trans-placentally and seminal fluid [21,26,27]. After acute infection, JCV enters a latent phase in several human tissues. For example, JCV can be detected in tonsilar tissues of 39% of healthy individuals [21,22,28].

JCV is most commonly known as being associated with PML in immunosuppressed patients [29] and in particular in 5% of patients affected by Acquired Immune Deficiency Syndrome (AIDS) [21,30].

In fact, in literature, two possible mechanisms of cell infection by JCV are described [29]. The pathogenic mechanism described in cells capable to replicate viral DNA is a lytic infection with viral amplification such as PML [29]. In non-permissive cells that do not permit viral replication, the mechanism is an abortive infection or cell malignant transformation [30,31], as reported for colon and lung cancer [31–36]. However, a potential role of a chronic JCV infection in CIIPO pathogenesis has been hypothesized in observational studies [37,38].

Selgrad et al., performed a case-control study comparing specimens from 10 patients with CIIPO with 61 control specimens. In this study, JCV proteins (TAg and VP1) were identified in glial cells of the myenteric plexus in seven out of 10 adult patients with idiopathic CIIPO and in none of the control specimens [37].

TAg and VP1 were identified in the myenteric plexuses, indicating a lytic infection, potentially destroying the host cell; therefore, virus detection in enteroglial cells leads to a possible pathological role for JCV in enteric neuropathy.

Our group also reported two cases of CIIPO associated with JCV infection [38] and virus DNA was detected by polymerase chain reaction (PCR) amplifications in duodenal and jejunal samples [38].

3. Herpes Virus

Herpes viruses belong to a large family of viruses which present similar structural characteristics such as a linear double stranded DNA genome, envelope, capsid and tegument.

Herpes viruses are divided into three subgroups: α (alfa) which includes herpes simplex virus 1 (HSV-1), herpes simplex virus 2 (HSV-2) and varicella zoster virus (VZV); β (beta) cytomegalovirus (CMV), human herpes type 6 (HHV-6) and human herpesvirus type 7 (HHV-7) and γ (gamma) Epstein-Barr virus (EBV) and human herpes type 8 (HHV-8) [39,40].

All herpes viruses are neurotropic and are able to cause motility disorders. However, to date, cases of colonic and ileal pseudo-obstruction have been reported in the literature only associated with VZV, CMV and EBV infection.

4. VZV

Primary infection with VZV causes chickenpox which occurs with fever and diffuse pruritic rash usually affecting children.

After the acute infection, the virus enters a latent phase in nerves, specifically in the dorsal ganglion cells of sensory nerves, the cranial nerves and in the enteric nervous system (ENS) ganglia [41,42]. This is called the life-long latency period.

VZV can reach the ENS through transport by T lymphocytes during the acute infectious phase or with a retrograde transport from the epidermal projections of infected dorsal-root ganglion neurons to ENS [41,42].

Endogenous viral re-activation with VZV replication and ganglion inflammation occurs in about 30% of subjects also many years after the primary infection [41]. Factors predisposing to virus reactivation are advanced age, malnutrition, stress, neoplasms, menstruation, chemotherapy.

During this phase, the virus moves antegrade from the ganglia along the axons of the neurons to the skin causing the so-called Herpes Zoster. In addition, in about 5% of subjects the virus reactivation can lead to peripheral somatic and visceral motor neuropathies. Moreover, based on the location of virus infection (i.e., diaphragm, upper and lower limb muscles, trunk, bladder and gut), patients can present variable clinical manifestations [43–45].

Gastrointestinal symptoms associated with VZV reactivation are very rare; however, some case reports have demonstrated the coexistence of VZV and colonic pseudoobstruction [46–61]. Colonic pseudo-obstruction caused by VZV was first reported in a 1950 case report.

On the contrary, only a few cases are reported of paralytic ileus (PI) following VZV infection [49,62–66].

Typical symptoms of ileal and colonic pseudo-obstruction (abdominal pain, distension, constipation) usually occur a few days or weeks before the rash, making a correct diagnosis very difficult. The most accurate test for the diagnosis of Herpes Zoster is PCR for VZV DNA in colonic mucosal biopsy samples [46]. Only two studies reported the presence of VZV in small bowel muscle specimens in patients affected by paralytic ileus [46,67] and only one study reported the presence of VZV in the myenteric plexus [65].

Different hypotheses on pathogenesis of ileal and colonic pseudo-obstruction due to VZV have been formulated: (1) direct viral injury to colonic ENS and muscularis propria; (2) direct infection of celiac plexus ganglion and colonic autonomic nervous system (ANS) [67]; (3) viral involvement of the parasympathetic nerves (e.g., thoracolumbar or sacral lateral columns) causing intestinal hypomotility [68]; (4) hemorrhagic infarction of

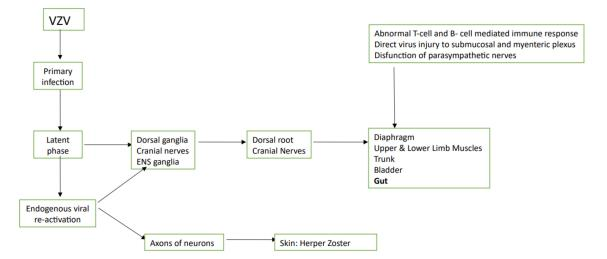

abdominal sympathetic celiac ganglia [67]; (5) peritoneal inflammation due to vescicular eruptions [56]; (6) injury of afferent C-fibers leading to intestinal pseudo-obstruction [69]. Figure 1 shows the pathogenesis of VZV infection.

Figure 1. Pathogenesis if varicella-zoster infection is present. ENS: enteric nervous system; VZV: varicella-zoster virus.

5. CMV

Cytomegalovirus (CMV) is a member of herpes virus family and is widespread in the world population.

CMV infection of the digestive tract is usually seen in immunodeficient patients and are characterized by ulcerations, erosions, and mucosal hemorrhage. A case of CIIPO was reported in an immunocompromised patient who had previously undergone a cardiac transplant [70]. CMV inclusions have also been identified in the myenteric plexus of the intestine and colon of patients who have previously undergone renal transplantation [71].

However, since 1964, several studies have reported GI disease due to CMV in patients without detectable immunodeficiency [72]. To date, some case reports and a miniseries of cases in which CIIPO has been attributed to congenital and infant CMV infection have been published.

Dèchelotte et al. reported three cases of paralytic ileus in fetuses caused by CMV infection. In these cases, CMV had been identified in the ganglion cells or in the myenteric and submucosal plexuses of the small bowel and colon.

In one patient, paralytic ileus was transient and associated with a mild CMV infection not even identified at autopsy. In the two other cases reported, paralytic ileus persisted and was associated with severe CMV infection with inflammatory reaction and cell necrosis [73].

Foucaud et al. reported a case of a 2-month-old boy affected by abdominal distension and inappetence leading to total parenteral feeding. Viruria and specific IgM and IgG antibodies confirmed CMV infection. The patient also underwent rectal biopsy with detection of hypoganglionosis, nerve thickening and CMV intranuclear inclusions [74].

Moreover, a case of a 2-month-old girl affected by CMV-related CIIPO with abdominal distension and vomiting has been reported. At the small bowel biopsy, CMV was identified. Moreover, the patient's trend of IgM and IgG and the absence of maternal IgG were indicative of infection within the first few weeks of life [75].

Debinsky et al. evaluated the evidence of viral DNA in samples from 13 adult patients affected by CIIPO and 12 controls. Among CIIPO patients, three were positive; in particular, one patient, who presented visceral neuropathy and myopathy, had small bowel biopsies positive for CMV DNA. In control tissue, any virus was detected [76].

5 of 13

6. EBV

Epstein-Barr virus (EBV) infection, the so-called infectious mononucleosis, frequently involves the nervous system [77] with cases of acute pandysautonomia and CIIPO described in literature [78].

Two pathogenetic mechanisms have been hypothesized: (1) viral injury of autonomic ganglia or postganglionic neurons [78,79]; (2) abnormal T-cell- and B-cell-mediated immune response with damage to neuronal tissue cross-reacting with a viral antigen [80].

Vassallo et al. reported the first case of selective cholinergic dysautonomia that occurred following acute infectious mononucleosis. In particular, they reported the case of a young woman affected by nausea, vomiting, severe abdominal distention and constipation, insurgents about 3 years after an episode of EBV acute infection. Also, pupils, sweat glands, lacrimal and salivary glands, and urinary bladder were affected. Injury of sympathetic and parasympathetic postganglionic cholinergic nerves with the preservation of sympathetic adrenergic functions was identified at autonomic function tests. In addition, the ganglion cells of the myenteric plexus were normal at morphological and immunohistochemical evaluation and therefore the selective cholinergic dysnfuction was identified as the most likely cause of CIIPO [81].

Besnard et al. published the case of a little boy affected by pharyngitis who subsequently developed intestinal obstruction, pandysautonomia and encephalomyelitis. After 3 months from the first onset of symptoms, the patient has undergone resection appendix and sigmoidoscopy and the tissue samples showed hypoganglionosis and a mononuclear inflammatory infiltrate in the myenteric neural plexus. EBV-RNA was detected in the blood and cerebrospinal fluid, and EBV-RNA was identified in myenteric appendix cells, in a mesenteric lymph nodeand in gastric biopsies. The serology for EBV showed previous infection but anti-early antigen antibodies were present [82].

Two of the three CIIPO patients who tested positive in the Debinsky et al., series presented EBV DNA. Specifically, in a patient with visceral neuropathy, EBV DNA was isolated in the small intestine, while the other patient with visceral myopathy had EBV DNA in both the colon and the small bowel [76].

Finally, De Giorgio et al., performed a PCR-based study of 13 patients with CIIPO diagnosticated clinically and manometrically. The study revealed an incidence of 31% of positive patients, with two affected by HSV-1 and two by EBV infections [1].

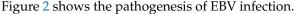

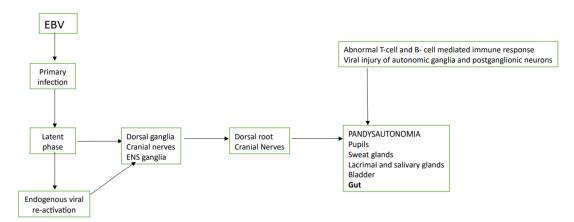

Figure 2. Pathogenesis if Epstein-Barr virus is present. ENS: enteric nervous system; EBV: Epstein-Barr virus.

7. Flavivirus

Flavivirus belongs to a group of RNA virus that include the West Nile virus (WNV), Zika virus (ZIKV), Powassan virus (POWV), dengue virus, tick-borne encephalitis virus, yellow fever virus, and several other viruses. These viruses have some similar characteristics: size (40–65 nm), an icosahedralnucleocapsid, positive-sense, single-stranded RNA, and similar appearance in the electron microscope.

In particular, WNV is a Flavivirus that is transmitted via mosquitoes and causes an acute fever [83]. It is a neurotropic virus which leads to injury in the cerebral cortex, brain stem and spinal cord causing meningitis, encephalitis and even death in infected subjects [84].

ZIKV is another virus belonging to this genus and mostly causes congenital malformations in fetuses during the period of pregnancy [85].

To date, there has been a lack of data published in literature regarding the infection of Flavivirus on ENS neurons and consequent gastrointestinal symptoms.

Some studies have been conducted on mice and have shown that mice infected can develop gastrointestinal pathology [86,87]. In confirmation of this, viral antigens, RNA, lesions of the myenteric plexus and necrosis of enterocytes have been identified in the intestinal tissue isolated in infected rodents [86,87].

A recently published study showed that mice infected with WNV or Kunjin virus, during the acute phase, present elevated levels of viral RNA associated with intestinal dilation, damage of ENS neurons and CD8⁺T cell intestinal infiltration. The gradual clearance of viral RNA corresponds to an improvement of intestinal transit and an inflammatory infiltrate reduction [88].

Moreover, mice with persistence of WNV or KUNVRNA in the intestine suffer from chronic GI transit delay that can last for weeks and months after the acute phase and are prone to GI symptom exacerbations [89].

To date, the few data in humans are case reports of patients affected by Flavivirus acute infection and GI symptoms (e.g., vomiting, diarrhea and abdominal pain) [89,90]. The virus was also identified in the intestinal tissue of patients with WNV acute infection [91].

8. Discussion

The management of individuals affected by CIIPO is often challenging [92].

In its management, the most relevant diagnostic step is to exclude secondary causes susceptible to treatment.

Due to the known neuropathic ability of the aforementioned virus, and their frequent identification in the intestine, it has been hypothesized that such viruses could be identifiable in tissues of patients with CIIPO, and be involved in the etiology of this condition. The studies reported in this review, although represented by case reports or case series, suggest that CIIPO may be caused by a viral infection through the alteration of the integrity of the ENS.

In Table 1, the evidence regarding the interlacing between CIIPO and viral infections is summarized.

Table 1. Summary of the evidence regarding the interlacing between chronic idiopatic intestinal pseudo-obstruction and viral infections.

Reference	Author	Year of Publication and Study Protocol	Virus Involved and Technique of Its Detection	Suspected Mechanism of Action
[37]	Selgrad, et al.	2009, case-control study	John Cunningham Virus. DNA was extracted from the myenteric plexuses of colonic and ileal specimens, and JCV T antigen (TAg) DNA and the viral regulatory region were detected by PCR and sequencing	The John Cunningham Virus localization in enteroglial cells suggests a possible pathological role for this virus in enteric neuropathy

Reference	Author	Year of Publication and Study Protocol	Virus Involved and Technique of Its Detection	Suspected Mechanism of Action
[38]	Sinagra, et al.	2020, case report on 2 patients	John Cunningham Virus. PCR amplifications were performed using gene-specific primers for T antigen; PCR for the only JCV was positive in duodenal and jejunal samples in both the patients	The John Cunningham localization in small bowel suggested a possible pathological role for this virus in enteric neuropathy not otherwise classified
[62]	Johnson, et al.	1977, case report	Varicella Zoster Virus. Detection through PCR in ileocolonic samples	Direct viral injury to colonic enteric nervous system and muscularispropria
[46]	Carrascosa, et al.	2014, case report	Varicella Zoster Virus. Detection through PCR in colonic samples	Direct viral injury to colonic enteric nervous system and muscularispropria
[63]	Cane, et al.	1959, case report	Varicella Zoster Virus. First detection in ileal samples	Direct viral injury to colonic enteric nervous system and muscularispropria
[64]	Hiramatsu, et al.	2013, case report	Varicella Zoster Virus. Detection through PCR in ileal samples	Direct viral injury to colonic enteric nervous system and muscularispropria
[65]	Chang, et al.	1978, case report	Varicella Zoster Virus. Detection through PCR in ileal samples	Direct viral injury to colonic enteric nervous system and muscularispropria
[66]	Anaya-Prado, et al.	2018, case report	Varicella Zoster Virus. Detection through PCR in ileocolonic samples	Direct viral injury to colonic enteric nervous system and muscularispropria
[67]	Pui, et al.	2001, case report	Varicella Zoster Virus. Detection through PCR in ileocolonic samples	Direct infection of celiac plexus ganglion and colonic autonomic nervous system (ANS) and hemorrhagic infarction of abdominal sympathetic celiac ganglia
[68]	Tribble, et al.	1993, case report	Varicella Zoster Virus. Detection through PCR in ileocolonic samples	Viral involvement of the thoracolumbar or sacral lateral columns causing parasympathetic nerves disfunction and intestinal hypomotility
[56]	Nomdedéu, et al.	1995, case report	Varicella Zoster Virus. Detection through PCR in ileocolonic samples	Peritoneal inflammation due to vescicular eruptions
[70]	Hosoe, et al.	2010, case report	Varicella Zoster Virus. Detection through PCR in colonic samples	Injury of afferent C-fibers leading to intestinal pseudo-obstruction
[74]	Dèchelotte, et al.	1992, case report on 3 patients	Cytomegalovirus. Virus had been identified through PCR in the ganglion cells or in the myenteric and submucosal plexuses of the small bowel and colon	Antenatal paralytic ileus caused by cytomegalovirus infection
[75]	Foucaud, et al.	1985, case report	Cytomegalovirus. Viruria and specific IgM and IgG antibodies confirmed cytomegalovirus infection. The patient underwent also rectal biopsy with detection of hypoganglionosis, nerve thickening and cytomegalovirusintranuclear inclusions	Paralytic ileus caused by cytomegalovirus infection

Table 1. Cont.

Reference	Author	Year of Publication	Virus Involved and Technique of	Suspected Mechanism of
[77]	Debinsky, et al.	and Study Protocol 1992, case control study	Its Detection Cytomegalovirus. One patient, who presented visceral neuropathy and myopathy, had small intestine samples positive for cytomegalovirus DNA. No control tissue was positive for any virus	Action Visceral neuropathy and myopathy caused by cytomegalovirus
[76]	Ategbo, et al.	1996, case report	Cytomegalovirus. At the small bowel biopsy, cytomegalovirus was identified. Moreover, the patient's trend of IgM and IgG and the absence of maternal IgG were indicative of infection within the first few weeks of life	Visceral neuropathy caused by cytomegalovirus
[82]	Vassallo, et al.	1991, case report	Epstein–Barr virus. The ganglion cells of the myenteric plexus were normal at morphological and immunohistochemical evaluation and therefore the selective cholinergic dysautonomia was identified as the most likely pathophysiologic process responsible for the symptoms	Selective cholinergic dysautonomia that occurred following acute infectious mononucleosis
[83]	Besnard, et al.	2000, case report	Epstein–Barr virus. The patient has undergone resection appendix and sigmoidoscopy and the tissue samples showed hypoganglionosis and a mononuclear inflammatory infiltrate in the myenteric neural plexus. EBV-PCR was positive in the blood and cerebrospinal fluid, and EBV-RNA was identified in myenteric appendix cells, in a mesenteric lymph node, and in gastric biopsies	Viral direct invasion of autonomic ganglia or postganglionic neurons
[1]	De Giorgio, et al.	2010, case control study	Epstein–Barr virus. PCR-based study of 13 clinically and manometrically characterized patients with chronic idiopatic intestinal pseudo-obstruction (2 patients positive for Epstein–Barr virus infection)	Viral direct invasion of autonomic ganglia or postganglionic neurons
[92]	Armah, et al.	2007, post-mortem study	West Nile Virus, Flavivirus acute infection affected by GI symptoms and located in the intestine	Viral antigens, RNA, lesions of the myenteric plexus and necrosis of enterocytes have been identified in the intestinal tissue isolated also in infected rodents

Table 1. Cont.

Despite the fact that serology could be helpful for diagnosis as it shows a predictive negative value, only full-thickness biopsy of the intestine, as shown for VZV [46,47], CMV [74–76], EBV [76,81], JCV [37,38], together with the help of PCR-based studies may orient the diagnosis of a direct effect of a viral infection on intestine.

However, we should also consider that sequencing viral nucleic acids, whether from cultures or directly from clinical specimens, is complicated by the presence of contaminating

host DNA [93]. Therefore, sometimes the detection of viral DNA or RNA (a fragment of genome in most cases) is not correlated with viral expression.

Currently, genome sequencing of viruses can be achieved by ultra-deep sequencing or through the enrichment for viral nucleic acids before sequencing, either directly or by concentrating virus particles, but these approaches have their own costs and complexities [93].

Finally, the pivotal action of the ENS in certain diseases of the gastrointestinal tract, and the identification of receptors on the enteric neuron for hormones and transmitters, suggests the rational basis for current and future targeted therapies potentially helping patients suffering from a broad range of gastrointestinal disorders [94].

Some reports showed that immunomodulatory/immunosuppressive therapies were effective in CIIPO with an inflammatory neuropathy, if antineuronal antibodies are detected (ANNA-1 or anti-Hu), or in autoimmune-induced CIIPO [19,95,96].

Therefore, therapies promoting gastric and colonic motility will be the future optimal therapies to promote gut and small bowel transit. For example, neurotrophins could help to treat enteric neuronal degeneration, since these proteins stimulate the growth of nerve cells [19]. In fact, as a potential therapy in the event of proven viral involvement, neurotrophins have been shown to improve colonic transit and resolve constipation; they are also involved in maintenance programs in adult enteric neurons through a role in antioxidant defense [97]. In this setting, as previously suggested [19], BCL-2 could potentially be employed as a marker for neuronal survival in patients with a presumed degenerative enteric neuropathy [19].

In spite of the fact that good evidence is scanty, it is intriguing to consider that CIIPO could be the consequence of an interaction with the several luminal microorganisms that populate the gut wall [98].

Author Contributions: E.S. designed the study; E.S., G.P., F.R., G.C., M.M. and R.A. wrote the paper; D.R., A.A. and S.P. supervised the work. All authors have read and agreed to the published version of the manuscript.

Funding: This research received no external funding.

Conflicts of Interest: The authors declare no conflict of interest.

References

- 1. De Giorgio, R.; Ricciardiello, L.; Naponelli, V.; Selgrad, M.; Piazzi, G.; Felicani, C.; Serra, M.; Fronzoni, L.; Antonucci, A.; Cogliandro, R.F.; et al. Chronicintestinal pseudo-obstructionrelated to viralinfections. *Transpl. Proc.* 2010, 42, 9–14. [CrossRef] [PubMed]
- Antonucci, A.; Fronzoni, L.; Cogliandro, L.; Cogliandro, R.F.; Caputo, C.; De Giorgio, R.; Pallotti, F.; Barbara, G.; Corinaldesi, R.; Stanghellini, V. Chronic intestinal pseudo-obstruction. *World J. Gastroenterol.* 2008, 14, 2953–2961. [CrossRef] [PubMed]
- Stanghellini, V.; Camilleri, M.; Malagelada, J.R. Chronic idiopathic intestinal pseudo-obstruction: Clinical and intestinal manometric findings. *Gut* 1987, 28, 5–12. [CrossRef] [PubMed]
- 4. Iida, H.; Ohkubo, H.; Inamori, M.; Nakajima, A.; Sato, H. Epidemiology and Clinical Experience of Chronic Intestinal Pseudo-Obstruction in Japan: A Nationwide Epidemiologic Survey. *J. Epidemiol.* **2013**, *23*, 288–294. [CrossRef] [PubMed]
- Stanghellini, V.; Cogliandro, R.F.; De Giorgio, R.; Barbara, G.; Morselli-Labate, A.M.; Cogliandro, L.; Corinaldesi, R. Natural History of Chronic Idiopathic Intestinal Pseudo-Obstruction in Adults: A Single Center Study. *Clin. Gastroenterol. Hepatol.* 2005, 3, 449–458. [CrossRef]
- Cogliandro, R.F.; De Giorgio, R.; Barbara, G.; Cogliandro, L.; Concordia, A.; Corinaldesi, R.; Stanghellini, V. Chronicintestinal pseudo-obstruction. *Best Pract. Res. Clin. Gastroenterol.* 2007, 21, 657–669. [CrossRef] [PubMed]
- Stanghellini, V.; Cogliandro, R.F.; De Giorgio, R.; Barbara, G.; Salvioli, B.; Corinaldesi, R. Chronic intestinal pseudo-obstruction: Manifestations, natural history and management. *Neurogastroenterol. Motil.* 2007, 19, 440–452. [CrossRef]
- 8. Di Lorenzo, C. Pseudo-obstruction: Current approaches. Gastroenterology 1999, 116, 980–987. [CrossRef]
- Hall, K.E.; Wiley, J.W.I. New insights into neuronal injury: A cautionary tale. Am. J. Physiol. Liver Physiol. 1998, 274, G978–G983. [CrossRef] [PubMed]
- 10. Sodhi, N.; Camilleri, M.; Camoriano, J.K.; Low, P.A.; Fealey, R.D.; Perry, M.C. Autonomic function and motility in intestinal pseudoobstruction caused by paraneoplastic syndrome. *Dig. Dis. Sci.* **1989**, *34*, 1937–1942. [CrossRef]
- Kidher, E.S.; Briceno, N.; Taghi, A.; Chukwuemeka, A. An interesting collection of paraneoplastic syndromes in a patient with a malignant thymoma. *BMJ Case Rep.* 2012, 2012. [CrossRef]

- Cerra-Franco, J.A.; Fernandez-Cruz, C.; Estremera-Marcial, R.; Pagan-Torres, H.; Martinez-Souss, J.; Toro, D.H. Anti–Hu-Mediated Paraneoplastic Chronic Intestinal Pseudo-Obstruction Arising from Small Cell Prostate Cancer. ACG Case Rep. J. 2019, 6, e00105-3. [CrossRef] [PubMed]
- Khairullah, S.; Jasmin, R.; Yahya, F.; Cheah, T.; Ng, C.-T.; Sockalingam, S. Chronic intestinal pseudo-obstruction: A rare first manifestation of systemic lupus erythematosus. *Lupus* 2013, 22, 957–960. [CrossRef] [PubMed]
- Jäkel, J.; Heise, J.W.; Gässler, N.; Dietrich, C.G. Raising Awareness about Chronic Intestinal Pseudo-Obstruction (CIPO): A Case Report Showing CIPO as Initial Manifestation of Atypical Seronegative Systemic Sclerosis. Z. Gastroenterol. 2012, 50, 1100–1103. [CrossRef] [PubMed]
- 15. De Giorgio, R.; Camilleri, M. Human enteric neuropathies: Morphology and molecular pathology. *Neurogastroenterol. Motil.* **2004**, *16*, 515–531. [CrossRef] [PubMed]
- 16. De Giorgio, R.; Sarnelli, G.; Corinaldesi, R.; Stanghellini, V. Advances in our understanding of the pathology of chronic intestinal pseudo-obstruction. *Gut* 2004, *53*, 1549–1552. [CrossRef] [PubMed]
- Ohkubo, H.; Kessoku, T.; Fuyuki, A.; Iida, H.; Inamori, M.; Fujii, T.; Kawamura, H.; Hata, Y.; Manabe, N.; Chiba, T.; et al. Assessment of Small Bowel Motility in Patients With Chronic Intestinal Pseudo-Obstruction Using Cine-MRI. *Am. J. Gastroenterol.* 2013, 108, 1130–1139. [CrossRef] [PubMed]
- Fuyuki, A.; Ohkubo, H.; Higurashi, T.; Iida, H.; Inoh, Y.; Inamori, M.; Nakajima, A. Clinical importance of cine-MRI assessment of small bowel motility in patients with chronic intestinal pseudo-obstruction: A retrospective study of 33 patients. *J. Gastroenterol.* 2016, 52, 577–584. [CrossRef] [PubMed]
- 19. Gonzalez, Z.; McCallum, R.W. Small Bowel Dysmotility, Pseudoobstruction, and Functional Correlation with Histopathology: Lessons Learned. *Curr. Gastroenterol. Rep.* **2020**, *22*, 1–16. [CrossRef] [PubMed]
- Kuo, B.; Maneerattanaporn, M.; Lee, A.A.; Baker, J.R.; Wiener, S.M.; Chey, W.D.; Wilding, G.E.; Hasler, W.L. Generalized Transit Delay on Wireless Motility Capsule Testing in Patients with Clinical Suspicion of Gastroparesis, Small Intestinal Dysmotility, or Slow Transit Constipation. *Dig. Dis. Sci.* 2011, *56*, 2928–2938. [CrossRef]
- 21. Pinto, M.; Dobson, S. BK and JC virus: A review. J. Infect. 2014, 68, S2–S8. [CrossRef] [PubMed]
- 22. Tan, C.S.; Koralnik, I.J. JC, BK, and other polyomaviruses: Progressive multifocal leukoencephalopathy. In *Principles and Practices* of *Infectious Diseases*, 10th ed.; Mandell, G.L., Ed.; Churchill Livingstone: Philadelphia, PA, USA, 2009.
- 23. Padgett, B.L.; Walker, D.L.; ZuRhein, G.M.; Eckroade, R.J.; Dessel, B.H. Cultivation of papova-like virus from human brain with pro-gressive multifocal leucoencephalopathy. *Lancet* **1971**, *1*, 1257–1260. [CrossRef]
- 24. Bofill-Mas, S.; Formiga-Cruz, M.; Clemente-Casares, P.; Calafell, F.; Girones, R. Potential Transmission of Human Polyomaviruses through the Gastrointestinal Tract after Exposure to Virions or Viral DNA. J. Virol. 2001, 75, 10290–10299. [CrossRef] [PubMed]
- 25. Monaco, M.C.G.; Jensen, P.N.; Hou, J.; Durham, L.C.; Major, E.O. Detection of JC Virus DNA in Human Tonsil Tissue: Evidence for Site of Initial Viral Infection. *J. Virol.* **1998**, *72*, 9918–9923. [CrossRef] [PubMed]
- Taguchi, F.; Nagaki, D.; Saito, M.; Haruyama, C.; Iwasaki, K. Trans- plancental transmission of BK virus in human. *Jpn. J. Microbiol.* 1975, 19, 395–398. [CrossRef] [PubMed]
- Bohl, D.L.; Storch, G.A.; Ryschkewitsch, C.; Gaudreault-Keener, M.; Schnitzler, M.A.; Major, E.O.; Brennan, D.C. Donor Origin of BK Virus in Renal Transplantation and Role of HLA C7 in Susceptibility to Sustained BK Viremia. *Arab. Archaeol. Epigr.* 2005, *5*, 2213–2221. [CrossRef] [PubMed]
- Tan, C.S.; Dezube, B.J.; Bhargava, P.; Autissier, P.; Wüthrich, C.; Miller, J.; Koralnik, I.J. Detection of JC Virus DNA and Proteins in the Bone Marrow of HIV-Positive and HIV-Negative Patients: Implications for Viral Latency and Neurotropic Transformation. *J. Infect. Dis.* 2009, 199, 881–888. [CrossRef]
- 29. Power, C.; Gladden, J.G.B.; Halliday, W.; Del Bigio, M.R.; Nath, A.; Ni, W.; Major, E.O.; Blanchard, J.; Mowat, M. AIDS- and non-AIDS-related PML association with distinct p53 polymorphism. *Neurology* **2000**, *54*, 743. [CrossRef]
- Berger, J.R.; Kaszovitz, B.; Post, M.J.; Dickenson, G. Progressive multifocal leukoencephalopathy associated with human immunodeficiency virus infection. A review of the literature with report of sixteen cases. *Ann. Intern. Med.* 1987, 107, 78–87. [CrossRef]
- 31. Sinagra, E.; Raimondo, D.; Gallo, E.; Stella, M.; Cottone, M.; Rossi, F.; Messina, M.; Spada, M.; Tomasello, G.; Ferrara, G.; et al. JC Virus and Lung Adenocarcinoma: Fact or Myth? *Anticancer Res.* **2017**, *37*, 3311–3314. [CrossRef]
- 32. White, M.K.; Khalili, K. Polyomaviruses and human cancer: Molecular mechanisms underlying patterns of tumorigenesis. *Virology* **2004**, 324, 1–16. [CrossRef] [PubMed]
- 33. Sinagra, E.; Raimondo, D.; Gallo, E.; Stella, M.; Cottone, M.; Orlando, A.; Rossi, F.; Orlando, E.; Messina, M.; Tomasello, G.; et al. Could JC virus provoke metastasis in colon cancer? *World J. Gastroenterol.* **2014**, *20*, 15745–15749. [CrossRef]
- 34. Maginnis, M.S.; Atwood, W.J. JC Virus: An oncogenic virus in animals and humans? *Semin. Cancer Biol.* 2009, 19, 261–269. [CrossRef] [PubMed]
- 35. Niv, Y.; Goel, A.; Boland, C.R. JC virus and colorectal cancer: A possible trigger in the chromosomal instability pathways. *Curr. Opin. Gastroenterol.* **2005**, *21*, 85–89.
- 36. Shavaleh, R.; Kamandi, M.; Disfani, H.F.; Mansori, K.; Naseri, S.N.; Rahmani, K.; Kanrash, F.A. Association between JC virus and colorectal cancer: Systematic review and meta-analysis. *Infect. Dis.* **2019**, *52*, 152–160. [CrossRef] [PubMed]
- Ricciardiello, L.; De Giorgio, R.; Fini, L.; Cogliandro, R.F.; Williams, S.; Stanghellini, V.; Barbara, G.; Tonini, M.; Corinaldesi, R.; Genta, R.M.; et al. JC virus infects the enteric glia of patients with chronic idiopathic intestinal pseudo-obstruction. *Gut* 2008, *58*, 25–32. [CrossRef]

- Sinagra, E.; Raimondo, D.; Gallo, E.; Calvaruso, M.; Lentini, V.L.; Cannizzaro, A.; Linea, C.; Giunta, M.; Montalbano, L.M.; D'Amico, G.; et al. Could JC virus be linked to chronic idiopathic intestinal pseudo-obstruction? *Clin. J. Gastroenterol.* 2019, 13, 377–381. [CrossRef]
- 39. Wagner, E.K.; Hewlett, M.J. Basic Virology, 2nd ed.; Wiley-Blackwell: Malden, MA, USA, 2004; p. 311.
- 40. Mettenleiter, T.C. Pathogenesis of neurotropic herpesviruses: Role of viral glycoproteins in neuroinvasion and transneuronal spread. *Virus Res.* 2003, *92*, 197–206. [CrossRef]
- 41. Chen, J.J.; Gershon, A.A.; Li, Z.; Cowles, R.A.; Gershon, M.D. Varicella zoster virus (VZV) infects and establishes latency in enteric neurons. *J. Neurovirol.* **2011**, *17*, 578–589. [CrossRef]
- 42. Gershon, A.A.; Chen, J.; Davis, L.; Krinsky, C.; Cowles, R.; Reichard, R.; Gershon, M. Latency of Varicella Zoster Virus in Dorsal Root, Cranial, and Enteric Ganglia in Vaccinated Children. *Trans. Am. Clin. Clim. Assoc.* **2012**, *123*, 17–35.
- 43. Gupta, S.K.; Helal, B.H.; Kiely, P. THE PROGNOSIS IN ZOSTER PARALYSIS. J. Bone Jt. Surg. Br. Vol. 1969, 593–603. [CrossRef]
- 44. Yamagami, H.; Yuda, Y.; Shioya, M. Motor paralysis of abdominal muscles due to herpes zoster. Pain Clin. 1987, 8, 637–642.
- 45. Bahadir, C.; Kalpakcioglu, A.B.; Kurtulus, D. Unilateral diaphragmatic paralysis and segmental motor paresis following herpes zoster. *Muscle Nerve* **2008**, *38*, 1070–1073. [CrossRef]
- 46. Carrascosa, M.F.; Salcines-Caviedes, J.R.; Román, J.G.; Cano-Hoz, M.; Fernández-Ayala, M.; Casuso-Sáenz, E.; Abascal-Carrera, I.; Campo-Ruiz, A.; Martín, M.C.; Díaz-Pérez, A.; et al. Varicella-zoster virus (VZV) infection as a possible cause of Ogilvie's syndrome in an immunocompromised host. *J. Clin. Microbiol.* 2014, 52, 2718–2721. [CrossRef]
- 47. Tanida, E.; Izumi, M.; Abe, T.; Tsuchiya, I.; Okuma, K.; Uchida, E.; Hidaka, A.; Hayashi, E.; Noguchi, M.; Masui, Y.; et al. [Disseminated varicella-zoster virus infection complicated with severe abdominal pain and colonic pseudo-obstruction]. *Nihon Shokakibyo Gakkai Zasshi* **2013**, *110*, 839–845. [CrossRef] [PubMed]
- 48. Jucgla, A.; Badell, A.; Ballesta, C.; Arbizu, T. Colonic pseudo-obstruction: A complication of herpes zoster. *Br. J. Dermatol.* **1996**, 134, 788–790. [CrossRef]
- 49. Batke, M.; Cappell, M.S. Adynamic Ileus and Acute Colonic Pseudo-Obstruction. *Med. Clin. N. Am.* 2008, 92, 649–670. [CrossRef] [PubMed]
- 50. Menuck, L.; Brahme, F.; Amberg, J.; Sherr, H. Colonic changes of herpes zoster. Am. J. Roentgenol. 1976, 127, 273–276. [CrossRef]
- 51. Walsh, T.N.; Lane, D. Pseudo obstruction of the colon associated with varicella- zoster infection. *Ir. J. Med. Sci.* **1982**, 151, 318–319. [CrossRef]
- 52. Maeda, K.; Furukawa, K.; Sanada, M.; Kawai, H.; Yasuda, H. Constipation and Segmental Abdominal Paresis Followed by Herpes Zoster. *Intern. Med.* 2007, *46*, 1487–1488. [CrossRef]
- 53. Caccese, W.J.; Bronzo, R.L.; Wadler, G.; McKinley, M.J. Ogilvie's Syndrome Associated with Herpes Zoster Infection. J. Clin. Gastroenterol. 1985, 7, 309–313. [CrossRef]
- 54. Pai, N.B.; Murthy, R.S.; Kumar, H.T.; Gerst, P.H. Association of acute colonic pseudo-obstruction (Ogilvie's syndrome) with herpes zoster. *Am. Surg.* **1990**, *56*, 691–694. [PubMed]
- 55. Alpay, K.; Yandt, M. Herpes zoster and Ogilvie's syndrome. Dermatology 1994, 189, 312. [CrossRef] [PubMed]
- Nomdedéu, J.F.; Nomdedéu, J.; Martino, R.; Bordes, R.; Portorreal, R.; Sureda, A.; Domingo-Albós, A.; Rutllant, M.; Soler, J. Ogilvie's syndrome from disseminated varicella-zoster infection and infarcted celiac ganglia. *J. Clin. Gastroenterol.* 1995, 20, 157–159. [CrossRef]
- 57. Wright, F.J. Glossopharyngeal zoster followed by varicella in two contacts. Lancet 1947, 2, 946. [CrossRef]
- 58. Herath, P.; Gunawardana, S. Acute colonic pseudo-obstruction associated with varicella zoster infection and acyclovir therapy. *Ceylon Med. J.* **1997**, *42*, 36–37. [PubMed]
- 59. Giunta, R.; Marfella, M.; Maffei, A.; Lucivero, G. Herpes zoster infection and Ogilvie's syndrome in non-Hodgkin's lymphoma with hypogammaglobulinemia. *Ann. Ital. Med. Int.* **2001**, *16*, 50–53.
- Braude, M.R.; Trubiano, J.A.; Heriot, A.; Dickinson, M.; Carney, D.; Seymour, J.F.; Tam, C.S. Disseminated visceral varicella zoster virus presenting with the constellation of colonic pseudo-obstruction, acalculous cholecystitis and syndrome of inappropriate ADH secretion. *Intern. Med. J.* 2016, 46, 238–239. [CrossRef]
- 61. Masood, I.; Majid, Z.; Rind, W.; Zia, A.; Riaz, H.; Raza, S. Herpes Zoster-Induced Ogilvie's Syndrome. *Case Rep. Surg.* 2015, 2015, 563659. [CrossRef] [PubMed]
- 62. Johnson, J.N.; Sells, R.A. Herpes zoster and paralytic ileus: A case report. BJS 1977, 64, 143–144. [CrossRef]
- 63. Cane, H. Herpes Zoster and Paralytic Ileus. Br. Med. J. 1959, 2, 887. [CrossRef]
- 64. Hiramatsu, S.; Nebiki, H.; Ueno, A.; Wakahara, Y.; Maruyama, H.; Suekane, T.; Yamasaki, T.; Sasaki, E.; Sano, K.; Sato, H.; et al. [A case of paralytic ileus associated with varicella zoster virus infection]. *Nihon Shokakibyo Gakkai Zasshi* 2013, *110*, 1007–1013. [PubMed]
- Chang, A.; Young, N.; Reddick, R.L.; Orenstein, J.M.; Hosea, S.W.; Katz, P.; Brennan, M.F. Small bowel obstruction as a complication of disseminated varicella-zoster infection. *Surgery* 1978, *83*, 371–374. [PubMed]
- Anaya-Prado, R.; Pérez-Navarro, J.V.; Corona-Nakamura, A.; Anaya-Fernández, M.M.; Anaya-Fernández, R.; Izaguirre-Pérez, M.E. Intestinal pseudo-obstruction caused by herpes zoster: Case report and pathophysiology. World J. Clin. Cases 2018, 6, 132– 138. [CrossRef]
- 67. Pui, J.C.; Furth, E.E.; Minda, J.; Montone, K.T. Demonstration of varicella-zoster virus infection in the muscularispropria and myentericplexi of the colon in an HIV-positive patient with herpes zoster and small bowel pseudo-obstruction (Ogilvie's syn-drome). *Am. J. Gastroenterol.* **2001**, *96*, 1627–1630. [CrossRef]

- Tribble, D.R.; Church, P.; Frame, J.N. Gastrointestinal Visceral Motor Complications of Dermatomal Herpes Zoster: Report of Two Cases and Review. *Clin. Infect. Dis.* 1993, 17, 431–436. [CrossRef]
- 69. Hosoe, N.; Sakakibara, R.; Yoshida, M.; Wakabayashi, T.; Kikuchi, H.; Yamada, T.; Kawahara, K.; Kishi, M. Acute, severe constipation in a 58-year-old Japanese patient. *Gut* 2010, *60*, 1059. [CrossRef]
- 70. Mathias, J.R.; Baskin, G.S.; Reeves-Darby, V.G.; Clench, M.H.; Smith, L.L.; Calhoon, J.H. Chronic intestinal pseudoobstruction in a patient with heart-lung transplant therapeutic effect of leuprolide acetate. *Dig. Dis. Sci.* **1992**, *37*, 1761–1768. [CrossRef]
- 71. Press, M.F.; Riddell, R.H.; Ringus, J. Cytomegalovirus inclusion disease. Its occurrence in the myenteric plexus of a renal transplant patient. *Arch. Pathol. Lab. Med.* **1980**, *104*, 580–583.
- 72. Levine, R.; Warnker, N.; Johnson, C. Cytomegalovirus inclusion disease in the gastrointestinal tract of adults. *Ann. Surg.* **1964**, 159, 37–48. [CrossRef]
- 73. Déchelotte, P.J.; Mulliez, N.M.; Bouvier, R.J.; Vanlieféringhen, P.C.; Lemery, D.J. Pseudo-Meconium Ileus Due to Cytomegalovirus Infection: A Report of Three Cases. *Pediatr. Pathol.* **1992**, *12*, 73–82. [CrossRef] [PubMed]
- Foucaud, P.; Sonsino, E.; Mouy, R.; Aigrain, Y.; Cezard, J.P.; Navarro, J. Pseudo-obstruction intestinale et infection à cytomégalovirus des plexus myentériques [Intestinal pseudo-obstruction and cytomegalovirus infection of myenteric plexuses]. *Arch. Fr. Pediatr.* 1985, 42, 713–715. [PubMed]
- 75. Ategbo, S.; Turck, D.; Gottrand, F.; Bonnevalle, M.; Wattre, P.; Lecomte-Houcke, M.; Farriaux, J.P. Chronic Intestinal Pseudo-Obstruction Associated with Cytomegalovirus Infection in an Infant. *J. Pediatr. Gastroenterol. Nutr.* **1996**, *23*, 457–460. [CrossRef] [PubMed]
- 76. Debinski, H.S.; Kamm, M.; Talbot, I.C.; Khan, G.; Kangro, H.; Jeffries, D.J. DNA viruses in the pathogenesis of sporadic chronic idiopathic intestinal pseudo-obstruction. *Gut* **1997**, *41*, 100–106. [CrossRef] [PubMed]
- 77. Silverstein, A.; Steinberg, G.; Nathanson, M. Nervous System Involvement in Infectious Mononucleosis. *Arch. Neurol.* **1972**, *26*, 353–358. [CrossRef]
- 78. Yahr, M.D.; Frontera, A.T. Acute autonomic neuropathy. Its occurrence in infectious mononucleosis. *Arch. Neurol.* **1975**, *32*, 132–133. [CrossRef]
- 79. Fujii, N.; Tabira, T.; Shibasaki, H.; Kuroiwa, Y.; Ohnishi, A.; Nagaki, J. Acute autonomic and sensory neuropathy elevated Ep-stein-Barr virus antibody titre. *Psychiatry* **1982**, *45*, 656–658.
- Appenzeller, O.; Arnason, B.G.; Adams, R.D. Experimental autonomic neuropathy: An immunologically induced disorders of reflex vasomotor function. J. Neurol. Neurosurg. Psychiatry 1965, 8, 510–515. [CrossRef]
- 81. Vassallo, M.; Camilleri, M.; Caron, B.; Low, P.A. Gastrointestinal motor dysfunction in acquired selective cholinergic dysautonomia associated with infectious mononucleosis. *Gastroenterology* **1991**, *100*, 252–258. [CrossRef]
- Besnard, M.; Faure, C.; Fromont-Hankard, G.; Ansart-Pirenne, H.; Peuchmaur, M.; Cezard, J.; Navarro, J. Intestinal pseudoobstruction and acute pandysautonomia associated with epstein-barr virus infection. *Am. J. Gastroenterol.* 2000, 95, 280– 284. [CrossRef]
- 83. Suthar, M.S.; Diamond, M.S.; Gale, M., Jr. West Nile virus infection and immunity. *Nat. Rev. Genet.* 2013, *11*, 115–128. [CrossRef] [PubMed]
- Samuel, M.A.; Wang, H.; Siddharthan, V.; Morrey, J.D.; Diamond, M.S. Axonal transport mediates West Nile virus entry into the central nervous system and induces acute flaccid paralysis. *Proc. Natl. Acad. Sci. USA* 2007, 104, 17140–17145. [CrossRef] [PubMed]
- 85. Miner, J.J.; Cao, B.; Govero, J.; Smith, A.M.; Fernandez, E.; Cabrera, O.H.; Garber, C.; Noll, M.; Klein, R.S.; Noguchi, K.K.; et al. Zika Virus Infection during Pregnancy in Mice Causes Placental Damage and Fetal Demise. *Cell* **2016**, *165*, 1081–1091. [CrossRef]
- Kimura, T.; Sasaki, M.; Okumura, M.; Kim, E.; Sawa, H. Flavivirus encephalitis: Pathological aspects of mouse and other animal models. *Vet. Pathol.* 2010, 47, 806–818. [CrossRef] [PubMed]
- Nagata, N.; Iwata-Yoshikawa, N.; Hayasaka, D.; Sato, Y.; Kojima, A.; Kariwa, H.; Takashima, I.; Takasaki, T.; Kurane, I.; Sata, T.; et al. The Pathogenesis of 3 Neurotropic Flaviviruses in a Mouse Model Depends on the Route of Neuroinvasion After Viremia. J. Neuropathol. Exp. Neurol. 2015, 74, 250–260. [CrossRef] [PubMed]
- White, J.P.; Xiong, S.; Malvin, N.P.; Khoury-Hanold, W.; Heuckeroth, R.O.; Stappenbeck, T.; Diamond, M.S. Intestinal Dysmotility Syndromes following Systemic Infection by Flaviviruses. *Cell* 2018, 175, 1198–1212.e12. [CrossRef]
- Chowers, Y.; Lang, R.; Nassar, F.; Ben-David, D.; Giladi, M.; Rubinshtein, E.; Itzhaki, A.; Al, M.Y.C.E.; Siegman-Igra, Y.; Kitzes, R.; et al. Clinical Characteristics of the West Nile Fever Outbreak, Israel, 2000. *Emerg. Infect. Dis.* 2001, 7, 675–678. [CrossRef] [PubMed]
- Weiss, D.; Carr, D.; Kellachan, J.; Tan, C.; Phillips, M.S.; Bresnitz, E.; Layton, M.; West Nile Virus Outbreak Response Working Group. Clinical Findings of West Nile Virus Infection in Hospitalized Patients, New York and New Jersey, 2000. *Emerg. Infect. Dis.* 2001, 7, 654–658. [CrossRef]
- Armah, H.B.; Wang, G.; Omalu, B.I.; Tesh, R.B.; Gyure, K.A.; Chute, D.J.; Smith, R.D.; Dulai, P.; Vinters, H.V.; Kleinschmidt-DeMasters, B.K.; et al. Systemic Distribution of West Nile Virus Infection: Postmortem Immunohistochemical Study of Six Cases. *Brain Pathol.* 2007, 17, 354–362. [CrossRef]
- 92. Pironi, L.; Sasdelli, A.S. Management of the Patient with Chronic Intestinal Pseudo-Obstruction and Intestinal Failure. *Gastroenterol. Clin. N. Am.* 2019, 48, 513–524. [CrossRef]
- 93. Houldcroft, C.J.; Beale, M.A.; Breuer, J. Clinical and biological insights from viral genome sequencing. *Nat. Rev. Genet.* 2017, 15, 183–192. [CrossRef]

- 94. Fleming, M.A.; Ehsan, L.; Moore, S.R.; Levin, D.E. The Enteric Nervous System and Its Emerging Role as a Therapeutic Target. *Gastroenterol. Res. Pract.* 2020, 2020, 1–13. [CrossRef] [PubMed]
- 95. Rao, S.S.C.; Parkman, H.; McCallum, R. Handbook of Gastrointestinal Motility and Functional Disorders; SLACK Incorporated: Thorofare, NJ, USA, 2015.
- Uchida, K.; Otake, K.; Inoue, M.; Koike, Y.; Matsushita, K.; Araki, T.; Okita, Y.; Tanaka, K.; Uchida, K.; Yodoya, N.; et al. Chronic intestinal pseudo-obstruction due to lymphocytic intestinal leiomyositis: Case report and literature review. *Intractable Rare Dis. Res.* 2012, *1*, 35–39. [CrossRef]
- 97. Camilleri, M.; Cowen, T.; Koch, T.R. Enteric neurodegeneration in ageing. Neurogastroenterol. Motil. 2008, 20, 418-429. [CrossRef]
- 98. Lindberg, G. Chronic intestinal pseudo-obstruction: How important is JC virus infection? Gut 2008, 58, 2–3. [CrossRef] [PubMed]