

# **Images in Infectious Diseases**

# Invasive Aspergillus rhinosinusitis complicated with cerebral abscess

Vee Vian Wang<sup>[1]</sup>, Chee Yik Chang<sup>[1]</sup> and Anuradha P. Radhakrishnan<sup>[1]</sup>

[1]. Department of General Medicine, Hospital Selayang, Malaysia.

A 66-year-old woman with poorly controlled insulin-dependent diabetes mellitus and rheumatoid arthritis and was on 10-mg oral methotrexate once-weekly had intermittent rhinorrhea-associated swelling in the right eye and cheek for four days. The symptoms started one week ago after thorough house cleaning. Computed tomography (CT) of the paranasal sinuses and orbits showed mucosal thickening of the bilateral frontal, ethmoid, sphenoid, and maxillary sinuses, suggesting sinusitis. Nasal endoscopy revealed right septal wall perforations and a fungal mass in the right maxillary cavity (Figure 1). Histopathological examination of the biopsied inferior turbinate revealed broad septate fungal hyphae (Figure 2); pan-fungal polymerase chain reaction showed Aspergillus fumigatus. Therefore, oral voriconazole was administered. She had decreased consciousness after three-week antifungal therapy. Urgent contrast-enhanced CT brain showed left frontal lobe abscess measuring 4.1×1.8×3.2 cm with a slight midline shift (Figure 3). However, her family refused neurosurgical intervention. Her condition deteriorated further and died one month later.

*Aspergillus*, a mold, causes various diseases including pulmonary aspergillosis, rhinosinusitis, central nervous system (CNS) aspergillosis, endocarditis, osteomyelitis, and endophthalmitis. *Aspergillus fumigatus*, the primary causative agent of aspergillosis, accounts for 90% of human infections<sup>1</sup>. Risk factors for invasive aspergillosis include prolonged neutropenia, transplantation, prolonged and high-dose corticosteroid therapy, hematological malignancy, chemotherapy, and advanced acquired immunodeficiency syndrome<sup>2</sup>. CNS aspergillosis is rare *and* may manifest as single or multiple cerebral abscesses, meningitis, epidural abscess, or subarachnoid hemorrhage. Despite antifungal therapy, CNS aspergillosis has a poor prognosis, with mortality rates exceeding 90% owing to poor penetration of antifungal drugs into the CNS<sup>3</sup>.

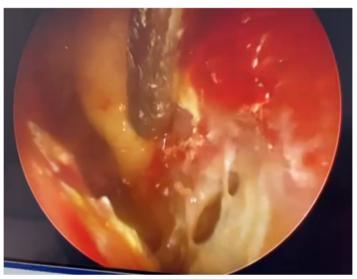

FIGURE 1: Nasal endoscopic image revealing right nasal septal wall perforations.

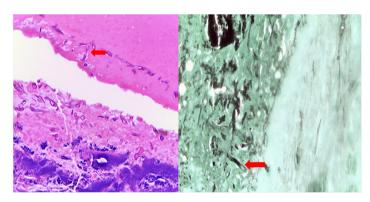

**FIGURE 2**: Histopathologic examination of the biopsied inferior turbinate showing broad septate fungal hyphae (arrow).

Corresponding author: Dr. Vee Vian Wang. e-mail: vvián0818@gmail.com https://orcid.org/0000-0002-3104-8168 Received 23 May 2021 Accepted 15 June 2021

# ACKNOWLEDGMENTS

We express our deepest gratitude to the staff at Hospital Selayang who were involved in the care of the patient.



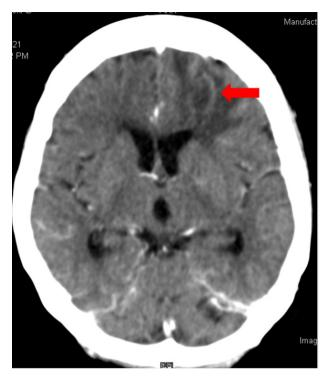

FIGURE 3: Computed tomographic scan of the brain showing abscess in the left frontal lobe (arrow).

# **AUTHORS' CONTRIBUTION**

WVV: Conception and design of the study, acquisition of data, drafting the article, final approval of the version to be submitted;

CYC: Conception and design of the study, drafting and revision of the article, final approval of the version to be submitted; APR: Proofreading and final approval of the version to be submitted.

#### **CONFLICT OF INTEREST**

The authors declare that there is no conflict of interest.

#### FINANCIAL SUPPORT

None.

### ORCID

Vee Vian Wang: 0000-0002-9836-5117 Chee Yik Chang: 0000-0002-3104-8168 Anuradha P. Radhakrishnan: 0000-0003-0187-2735

# REFERENCES

- 1. Latgé JP. Aspergillus fumigatus and aspergillosis. Clin Microbiol Rev. 1999;12(2):310-50.
- 2. Kousha M, Tadi R, Soubani AO. Pulmonary aspergillosis: a clinical review. Eur Respir Rev. 2011;20(121):156-74.
- Schwartz S, Ruhnke M, Ribaud P, Corey L, Driscoll T, Cornely OA, et al. Improved outcome in central nervous system aspergillosis, using voriconazole treatment. Blood. 2005;106(8):2641-5.

