CASE REPORT

Open Access



An unusual combined thymic carcinoma composed of squamous cell carcinoma and type AB thymoma: a rare case report

Yufeng Jiang^{1,2}, Yang Liu¹, Xiuying Shi¹, Xiaoyun Mao³, Yang Zhao⁴ and Chuifeng Fan^{1*}

Abstract

Background: Combined thymic carcinoma is a malignant neoplasm of the thymus recently added to the 4th edition of the World Health Organization (WHO) classification of tumors of the lung, pleura, thymus and heart. It involves at least one type of thymic carcinoma and another thymic epithelial tumor. The previously used term "combined thymic epithelial tumor" has been abandoned.

Case presentation: Here, we present an unusual case of combined thymic carcinoma of the thymus in a 44-yearold male who had suffered from fever, chest pain, chest tightness and shortness of breath. Magnetic resonance imaging (MRI) detected a mass approximately 6.4 cm \times 4.2 cm in the anterior mediastinum, and a nonencapsulated tumor approximately 5.0 cm \times 3.5 cm \times 2.5 cm with an irregular shape was resected. The morphological features and the immunostaining pattern of the tumor revealed it to be an unusual combined thymic carcinoma consisting of type AB thymoma and squamous cell carcinoma. There were cysts of various sizes, some of which had crack-like structures, in the type AB thymoma area. A gradual transition could be seen between these structures and the squamous cell carcinoma, indicating that the carcinoma portion may have originated from the composition of the thymoma.

Conclusions: Combined thymic carcinoma composed of type AB thymoma and squamous cell carcinoma is rare, and the carcinoma portion may have originated from epithelial structures in the type AB thymoma.

Keywords: Combined thymic carcinoma, Mediastinum, Squamous cell carcinoma, Type AB thymoma

Background

Combined thymic carcinomas are tumors composed of at least one type of thymic carcinoma and another thymic epithelial tumor of any type of thymoma or thymic carcinoma, excluding small cell carcinoma and large cell neuroendocrine carcinoma [1]. It was proposed that the previously recommended term "combined thymoma" be abandoned because thymomas of different histological types within the same tumor are very common, according to the 4th edition of the World Health Organization (WHO) classification of tumors of the lung, pleura, thymus and heart [1]. Instead, the WHO suggested that all the histological types present be listed in the diagnosis [1]. For heterogeneous tumors that consist of a thymic carcinoma and a thymoma, the organization proposes the new term "combined thymic carcinoma." The most common combinations are thymic squamous cell carcinoma and type B3 thymoma and papillary adenocarcinoma or sarcomatoid carcinoma associated with type A thymoma [1-4]. The different components of the tumors may show a gradual transition or be sharply separated from each other [1]. Thymic carcinoma occasionally arises in type A thymoma, but combined thymic carcinoma composed of squamous cell carcinoma and type AB thymoma is extremely rare. Here, we present a case of combined thymic carcinoma composed of type AB thymoma and squamous cell carcinoma using the diagnostic criteria of the 4th edition of the WHO classification of tumors of the lung, pleura, thymus and heart.



© The Author(s). 2017 **Open Access** This article is distributed under the terms of the Creative Commons Attribution 4.0 International License (http://creativecommons.org/licenses/by/4.0/), which permits unrestricted use, distribution, and reproduction in any medium, provided you give appropriate credit to the original author(s) and the source, provide a link to the Creative Commons license, and indicate if changes were made. The Creative Commons Public Domain Dedication waiver (http://creativecommons.org/publicdomain/zero/1.0/) applies to the data made available in this article, unless otherwise stated.

^{*} Correspondence: cffan@cmu.edu.cn

¹Department of Pathology, First Affiliated Hospital and College of Basic Medical Sciences of China Medical University, 110001 Shenyang, China Full list of author information is available at the end of the article

Case presentation

Clinical history

A 44-year-old man was referred to our hospital with a 1month history of fever without an obvious cause. In that period, after he had taken anti-inflammatory agents the fever subsided to some extent. However, in the week before presenting to the hospital for diagnosis and treatment, he experienced chest pain, chest tightness, shortness of breath, severe cough and blood in phlegm accompanied by vomiting after tiredness. In examination at the hospital, he reported no muscle weakness. Blood tests showed neuron-specific enolase (NSE) (19.71 ng/ ml), CA125 (49.61 μ /ml) and Cyfra21-1 (8.42 ng/ml) levels slightly higher than normal, whereas his CEA and CA199 levels were normal. The patient underwent surgery, and the tumor was found to have invaded the local pericardium. No lymph node metastasis or distant metastasis was detected. The patient showed no recurrence 6 months after the surgery.

Materials and methods

The resected samples of the tumor were embedded in paraffin blocks. The blocks were cut into sections and stained with alum hematoxylin and eosin for morphological examination under light microscope. The immunohistochemistry was examined using an SP-kit (Maixin Biotechnology, Fuzhou, Fujian, China) according to the instruction manual of the developer. The sections were incubated overnight at 4 °C with the following primary antibodies: CD1 α (1:100, DAKO), CD3 (1:100, DAKO), CD5 (1:200, DAKO), CD20 (1:100, DAKO), CD99 (1:200, DAKO), CK (Pan) (1:200, DAKO), CK19 (1:200, DAKO), CK20 (1:100, DAKO), Ki-67 (1:200, DAKO), p63 (1:100, DAKO) and TdT (1:100, DAKO). This study was prospectively performed and approved by the institutional ethics committees of China Medical University and conducted in accordance with the ethical guidelines of the Declaration of Helsinki.

Results

Imaging and gross features

Figure 1 shows the X-ray and MRI findings. The X-ray showed a widened mediastinum without displacement (A, B). The lung field was clear and the size of the heart was normal. MRI detected a mass approximately 6.4 cm \times 4.2 cm in the anterior mediastinum beside the right part of the heart (C, D). The margins between the mass and the pericardium were not clear. The surgical records indicated that the tumor was located on the right side of the anterior mediastinal and was

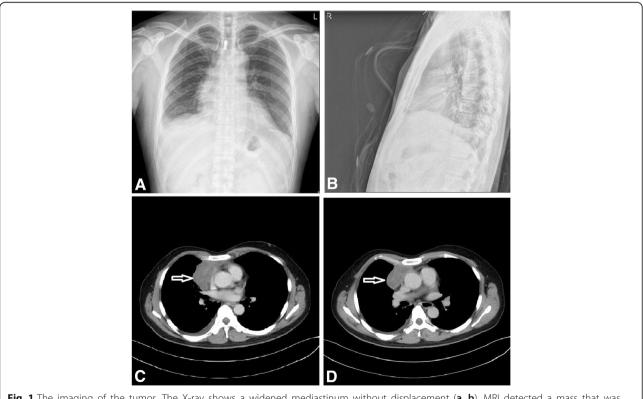

Fig. 1 The imaging of the tumor. The X-ray shows a widened mediastinum without displacement (\mathbf{a} , \mathbf{b}). MRI detected a mass that was approximately 6.4 cm \times 4.2 cm in the anterior mediastinum beside the right part of the heart (\mathbf{c} , \mathbf{d}). The margins between the mass and the pericardium were not clear

closely attached to part of the right lung, the superior vena cava and the ascending aorta. The resected tumor was approximately $5.0 \text{ cm} \times 3.5 \text{ cm} \times 2.5 \text{ cm}$. It was nonencapsulated with an irregular shape. The cut surface of the mass was gray and firm. Hemorrhage, necrosis and cyst formation were observed in some areas.

Microscopic features

Figure 2 shows that thymoma accounted for approximately 50% of the tumor tissue. Panel A shows that the histological type of the thymoma was AB thymoma. Panel B shows that the type A region of the thymoma consisted mainly of oval tumor cells arranged in nests with a few dispersed lymphocytes. The tumor cells had bland nuclei, dispersed chromatin and inconspicuous nucleoli. Panels C and D show that the type B area consisted mainly of lymphocytes with a few small polygonal epithelial cells with bland nuclei. As shown in Fig. 3, another part of the tumor was keratinizing squamous cell carcinoma, accounting for approximately 50% of the tumor tissue (A, B). There was marked necrosis and hemorrhage in this region of the tumor (B). Fig. 4 shows that in the area of the AB thymoma, there were cysts of various sizes, some of which had crack-like structures (A, B). There was a gradual transition between these structures in the thymoma and squamous cell carcinoma (A, B), which indicates that the squamous cell carcinoma may have originated in the thymoma rather than being a metastatic tumor.

Immunophenotype

Figure 5 shows the immunostaining pattern of the tumor. CD1 α was positive mainly in the type B area in type AB thymoma (Fig. 5a). Cells positive for CD3 (Fig. 5b) and CD5 (Fig. 5c) were also seen mainly in the type B area in type AB thymoma. There were very few CD20-positive cells in the tumor tissue (Fig. 5d). The pattern of CD99 (Fig. 5e) and TdT (Fig. 5f) immunostaining was similar to that of CD1 α , CD3 and CD5 in type AB thymoma and squamous cell carcinoma. These results indicate that the immature T lymphocytes were found mainly in the type B area in type AB thymoma. CK (Fig. 5g) and CK19 (Fig. 5h) were positive both in the type A and B areas of type AB thymoma, but the immunostaining was stronger and more diffuse in the type A area than in the type B area. CK20 was negative (Fig. 5i). p63 was positive in both type AB thymoma and squamous cell carcinoma (Fig. 5j). CD5 and CD117 were negative in squamous cell carcinoma. The Ki67 index in squamous cell carcinoma was approximately 50% (Fig. 5k). It was nearly 100% in lymphocytes in the type B area in type AB thymoma but was very low (approximately 3%) in epithelial cells in the type A area (Fig. 5l). We also examined the genetic profile of the tumor via immunohistochemistry. Figure 6 shows that the immunostaining patterns of EGFR, c-erbB-2 and p53 in type AB thymoma and thymic carcinoma were similar, but there was greater MLH1 and MSH2 loss in thymic carcinoma (>10%) than in type AB thymoma (<10%), which indicates the presence of microsatellite instability in thymic carcinoma but not type AB thymoma.

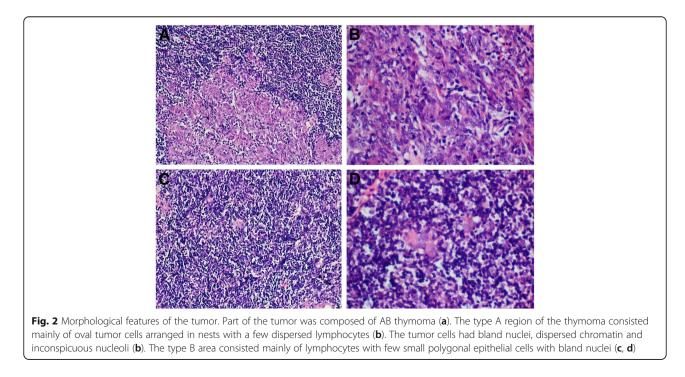

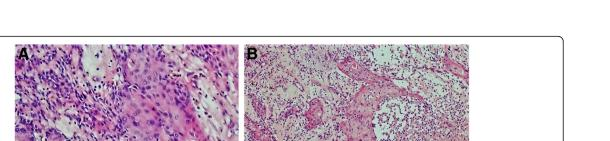

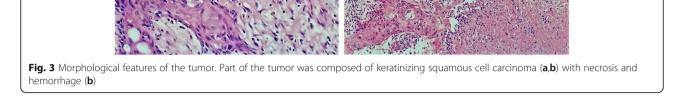

Discussion

Primary thymic carcinomas are rare malignant neoplasms of the mediastinum, and combined thymic carcinomas are even less common [1-4]. Almost all reported cases of combined thymic carcinomas were located in the anterior mediastinum [1]. The clinical features of the tumors are the same as those of thymic epithelial tumors of a single histological type [1, 5, 6]. Most components of carcinoma in combined thymic carcinomas are squamous cell carcinomas, and type B2 and B3 thymomas account for most of these components [1-4]. Thymic carcinoma combined with type A thymoma is rare, but combined thymic carcinoma composed of squamous cell carcinoma and type AB thymoma is even less common. The macroscopic features of combined thymic carcinoma are the same as those of tumors of a single histological type [1-4]. The case reported here was diagnosed as an unusual combined thymic carcinoma composed of type AB thymoma and squamous cell carcinoma according to the 4th edition of the WHO classification of tumors of the lung, pleura, thymus and heart. This type of thymic tumor is new to this edition, and it is suggested that the formerly used term "combined thymic epithelial tumor" not be used anymore because thymomas showing different histological types in the same tumor are very common.

In the current case, histological and immunohistochemical findings revealed a combination of type AB thymoma and squamous cell carcinoma. There were cysts of various sizes, some of which had crack-like structures in the type AB area of thymoma, with a gradual transition between these structures and the squamous cell carcinoma. This indicates that the squamous cell carcinoma may have originated from the composition of the thymoma tissue. However, whether the carcinoma components originated from the epithelial cells in the thymomas and what mechanisms are involved remain unclear. Here, we found that CD5 and CD117 were negative in thymic carcinoma. Metastatic carcinoma needed to be ruled out. According to the 4th edition of the WHO classification of tumors of the lung, pleura, thymus and heart, the positive rates of CD5 and CD117 in thymic

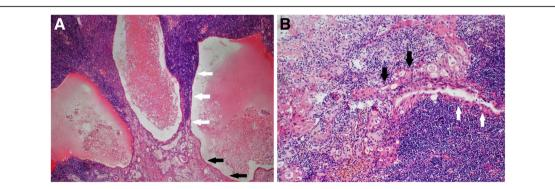

Fig. 4 Morphological features of the tumor. There were cysts of various sizes, some of which had crack-like structures, in the area of the AB thymoma (**a**, **b**). A gradual transition was found between these structures in the thymoma and squamous cell carcinoma. The white arrows indicate the epithelial cells of the cystic structures in the thymic thymoma and the black arrows indicate the carcinoma cells of the squamous cell carcinoma

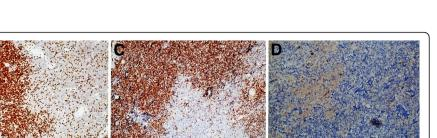

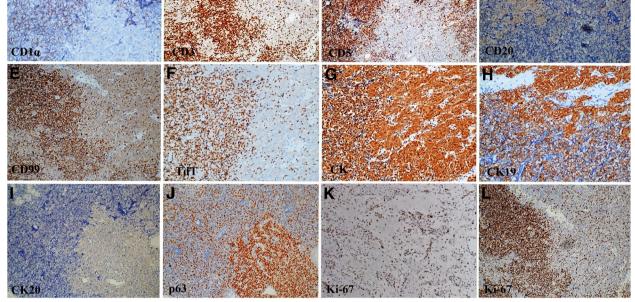

Fig. 5 Immunostaining pattern of the tumor. CD1a was positive mainly in the cytoplasm of the T lymphocyte cells in the type B area in type AB thymoma (a). The immunostaining patterns of CD3, CD5, CD99 and TdT were similar to that of CD1a, which indicates immature T lymphocyte cells in these areas (b, c, e, f). There were very few CD20-positive cells in the tumor tissue (d). CK and CK19 were positive in the cytoplasm of the epithelial cells in both the type A and B areas of type AB thymoma, but the immunostaining was stronger and more diffuse in the type A area than in the type B area (g, h). CK20 was negative (i). P63 was positive mainly in the nucleus of the epithelial cells in both type AB thymoma and squamous cell carcinoma (j). The Ki67 index in squamous cell carcinoma was approximately 50% (k). It was nearly 100% in the lymphocytes in the type B area in type AB thymoma but was very low at (approximately 3%) in the epithelial cells in the type A area (l)

squamous cell carcinoma are 74% and 84%, respectively [1]. The physical examination of the patient did not indicate the presence of tumor in other part of the body other than the anterior mediastinum. The pathological findings indicated a transition between the squamous cell carcinoma and the cysts in the type AB thymoma. These findings suggest that the squamous cell carcinoma was originally part of a combined thymic tumor rather than a metastatic tumor. Thymic carcinoma can arise from thymic cysts. In this case, we found numerous structures of cysts in the portion of the type AB thymoma in the tumor tissue. There was a transition between this section and the squamous cell carcinoma. It indicated that there was a close relationship between these different tumor parts and that the portion of carcinoma

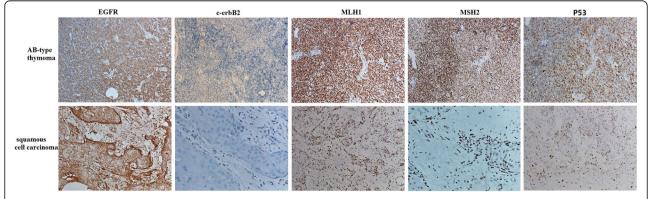

Fig. 6 Genetic profile of the tumor via immunohistochemistry. The immunostaining patterns of EGFR, c-erbB-2 and P53 in type AB thymoma and thymic carcinoma were similar, but there was greater MLH1 and MSH2 loss in thymic carcinoma (>10%) than in type AB thymoma (<10%)

may have originated in the thymoma. However, it does not entirely exclude the possibility that the carcinoma may have originated from a thymic cyst because the cyst might also have come from the structures of the cysts in the thymoma. Actually, in this case, the squamous cell carcinoma showed cystic change and hemorrhage, although we did not find a clear lesion involving a thymic cvst. Interestingly, CD5 and CD117 were both negative in the squamous cell carcinoma, which is often positive for these two markers. Whether there are different features of these two markers in the squamous cell carcinoma that originated from a thymic cyst compared with that in thymic squamous carcinoma needs to be further clarified. Moreover, the origination and oncogenesis of thymic squamous carcinoma are not fully understood. No systematic study has been done on the genetic changes in the components of combined thymic carcinoma to provide clues and evidence to answer these questions. Some studies have shown that the genetic alterations found in thymic squamous carcinomas of the thymus are distinctive from those in tumors of the lung, head, and neck, although their morphological features are similar [7-9].

Conclusion

Combined thymic carcinomas are epithelial thymic tumors that consist of at least one type of thymic carcinoma and another thymic epithelial tumor. Although most of these tumors are composed of squamous cell carcinoma with type B2 or B3 thymomas, our study indicates that type AB thymoma can also be combined with squamous cell carcinoma in the anterior mediastinum. The gradual transition of the cystic structures in type AB thymoma with squamous cell carcinoma points to the possible origin of the malignant part of the thymoma, although systematic genetic analysis is needed to understand the etiology and carcinogenesis of these tumors.

Abbreviations

MRI: Magnetic resonance imaging; WHO: World Health Organization

Acknowledgements

None.

Funding

This work was supported by the National Natural Science Foundation of China (no. 81472599 to Chuifeng Fan, MD).

Availability of data and materials

All data generated or analyzed during this study are included in this published article.

Authors' contributions

YF J, Y L, and CF F participated in the histopathological evaluation, performed the literature review, acquired the photomicrographs and drafted the manuscript. YF J, XY S and CF F performed the immunohistochemical stain evaluation. YF J, Y Z and XY M conceptualized and designed the study. YF J, Y L and CF F provided the final histopathological diagnoses, and CF F revised the manuscript. All the authors read and approved the final manuscript.

Competing interests

The authors declare that they have no competing interests.

Consent for publication

Written informed consent was obtained from the patient for publication of this case report and the accompanying images.

Ethics approval and consent to participate

The institutional ethics committees of China Medical University approved the study.

Author details

¹Department of Pathology, First Affiliated Hospital and College of Basic Medical Sciences of China Medical University, 110001 Shenyang, China. ²97K Seven-year Program of Medicine, China Medical University, 110001 Shenyang, China. ³Department of Breast Surgery, Department of Surgical Oncology, Research Unit of General Surgery, the First Affiliated Hospital of China Medical University, 110001 Shenyang, China. ⁴Department of Hepatobiliary and Spleenary Surgery, The Affiliated Shengjing Hospital, China Medical University, 110004 Shenyang, China.

Received: 6 June 2016 Accepted: 7 December 2016 Published online: 17 January 2017

References

- Travis WD, Brambilla E, Burke AP, Marx A, Nicholson AG. WHO classification of tumors of the lung, pleura, thymus and heart. 4th ed. Lyon: IRAC; 2015. p. 242.
- Suster S, Moran CA. Primary thymic epithelial neoplasms showing combined features of thymoma and thymic carcinoma. A clinicopathologic study of 22 cases. Am J Surg Pathol. 1996;20(12):1469–80.
- Matsuno Y, Rosai J, Shimosato Y. Papillary adenocarcinoma. WHO classification of tumors. Pathology and genetics of tumors of the lung, pleura, thymus and heart. 3rd ed. Lyon: IRAC; 2004. p. 183.
- Weissferdt A, Moran CA. Thymic carcinoma, part 1: a clinicopathologic and immunohistochemical study of 65 cases. Am J Clin Pathol. 2012; 138(1):103–14.
- Okamoto T, Miyazaki Y, Sakakibara Y, Tamaoka M, Sumi Y, Inase N. Successful diagnosis of a combined thymic epithelial tumor by endobronchial ultrasound-guided transbronchial needle aspiration. J Med Dent Sci. 2011;58(4):123–6.
- Weissferdt A, Moran CA. Thymic carcinoma, part 2: a clinicopathologic correlation of 33 cases with a proposed staging system. Am J Clin Pathol. 2012;138(1):115–21.
- Travis WD, Brambilla E, Müller-Hermelink HK, Haris CC. World Health Organization Classification of Tumours. Pathology and Genetics of Tumours of the Lung, Thymus and Heart. Lyon: IARC Press; 2004. p. 247.
- Girard N, Shen R, Guo T, et al. Comprehensive genomic analysis reveals clinically relevant molecular distinctions between thymic carcinomas and thymomas. Clin Cancer Res. 2009;15:6790–9.
- Ströbel P, Hohenberger P, Marx A. Thymoma and thymic carcinoma: molecular pathology and targeted therapy. J Thorac Oncol. 2010;5(10 Suppl 4):S286–90.

Submit your next manuscript to BioMed Central and we will help you at every step:

- We accept pre-submission inquiries
- Our selector tool helps you to find the most relevant journal
- We provide round the clock customer support
- Convenient online submission
- Thorough peer review
- Inclusion in PubMed and all major indexing services
- Maximum visibility for your research

Submit your manuscript at www.biomedcentral.com/submit

