



Clinical, Imaging, and Pathological Suppression of Synovitis in Rheumatoid Arthritis: Is the Disease Curable?

Serena Bugatti, Garifallia Sakellariou, Terenzj Luvaro, Maria Immacolata Greco and Antonio Manzo*

Division of Rheumatology, Rheumatology and Translational Immunology Research Laboratories (LaRIT), IRCCS Policlinico San Matteo Foundation and University of Pavia, Pavia, Italy

OPEN ACCESS

Edited by:

Frances Claire Humby, William Harvey Research Institute, Barts and The London School of Medicine and Dentistry, Queen Mary University of London, United Kingdom

Reviewed by:

Alessia Alunno, University of Perugia, Italy Javier Rodríguez-Carrio, Universidad de Oviedo Mieres, Spain

*Correspondence:

Antonio Manzo antonio.manzo@unipv.it

Specialty section:

This article was submitted to Rheumatology, a section of the journal Frontiers in Medicine

Received: 28 February 2018 Accepted: 24 April 2018 Published: 15 May 2018

Citation:

Bugatti S, Sakellariou G, Luvaro T, Greco MI and Manzo A (2018) Clinical, Imaging, and Pathological Suppression of Synovitis in Rheumatoid Arthritis: Is the Disease Curable? Front. Med. 5:140. doi: 10.3389/fmed.2018.00140 The management of patients with rheumatoid arthritis (RA) has witnessed a dramatic revolution in recent years, and disease remission has become an increasingly achievable outcome. Rheumatologists are now facing the urgent question of whether, once remission has been achieved and stably maintained, drugs can be tapered, and even discontinued. The concept of disease remission however encompasses progressive layers of complexity, all of which need to be disentangled before considering RA as a "curable" condition. As the synovial membrane represents the ultimate target of the pathological process of RA, a critical issue remains whether disease remission coincides with true suppression of inflammation and definitive tissue "healing." In this short review, we will provide a critical summary of recent studies investigating the possibility of controlling RA synovitis at the clinical, imaging or pathological level. Potential advantages and limitations of these perspectives in the definition of remission are also discussed.

Keywords: Rheumatoid arthritis, remission, drug-free remission, synovitis, ultrasonography

Disease remission has become an increasingly achievable outcome in patients with rheumatoid arthritis (RA). Modern trials in early RA report remission rates of up 50-60% with methotrexate (MTX) combined with glucocorticoids (1–3), and real-life data on early RA cohorts managed according to the principles of early diagnosis and goal-steered treatment strategies confirm remission in 30-50% of the cases at 1 year (4–6).

Stringent control of disease activity minimizes the risk of joint destruction, functional disability and overall mortality in patients with RA (7). Furthermore, aiming for remission undoubtedly represents the pre-requisite for an ambitious outcome in the modern management of the disease, that is tapering and eventual discontinuation of therapies. Accordingly, the latest American (8) and European (9) recommendations include cautious indications on de-escalation of biological (b) and conventional synthetic (cs) disease modifying anti-rheumatic drugs (DMARDs). However, discontinuation of therapies exposes to an increased risk of relapse in up 50% of the cases (10, 11). The identification of patients in whom de-escalation of DMARDs is more appropriate remains an area of uncertainty, but presence of "deep" remission, although not sufficient, appears reasonably associated with higher chances of maintaining remission once drugs have been stopped (10). In that sense, the persistence of "deep" remission off-therapies might truly coincide with definitive cure of RA.

1

At present, the definition of "deep" remission in RA remains uncertain. It is well established that clinical instruments detecting signs and symptoms of inflammation may allow the persistence of residual sub-clinical disease activity at imaging, and further analyses at the tissue level may reveal additional layers of complexity. In this short review, we will summarize recent data on the prevalence and significance of progressive layers of disease remission in RA, with focus on suppression of synovitis from a clinical, imaging, and pathologic perspective.

LESSONS FROM INFLAMMATORY BOWEL DISEASES

The complexity of the assessment of inflammation and disease activity, with the existence of multiple progressive layers, is well established in other immune-mediated diseases such as Crohn's disease (CD). Similarly to RA, clinical indexes such as the Crohn's disease activity index (CDAI) have been developed with the aim of making clinical assessment quantifiable and reproducible (12). However, clinical symptoms in CD are not very specific and hence do not always correlate with objective signs of disease activity (13). In particular, the CDAI cut-off of remission of <150 allows the persistence of some degree of endoscopic disease activity in about half of the patients (13). For a better definition of disease activity, clinical assessment might be usefully integrated with imaging techniques such as computed tomography- or magnetic resonance imaging (MRI)-enterography, which have been shown to correlate well with endoscopic findings and to be highly predictive for long-term outcomes (14). At present, the gold-standard for assessing disease activity in CD remains however endoscopy, and the ultimate therapeutic target is consistently recognized as mucosal healing (15). The definition of mucosal healing is still debated but, interestingly enough, the cut-off values for remission of the main endoscopic disease activity indexes all allow a certain degree of inflammation and/or damage to persist (16). Furthermore, persistent histological inflammation occurs in 25% of patients with clinically and endoscopically quiescent CD (17). This opens the question on whether more stringent definitions of remission should be pursued, and whether definitive histologic healing of intestinal inflammation might be obtained. From a pathophysiological perspective, mechanisms of mucosal restitution and repair have been characterized, and include suppression of inflammation and enhanced barrier function (18). These complex processes are controlled by regulatory growth factors, cytokines and bacterial products, which induce specific intracellular signaling cascades leading to activation of master transcription factors in epithelial cells (18, 19). Histological parametres of disease resolution include absence of epithelial damage, resolution of infiltration of the epitelium, and the lamina propria, absence of erosions/ulcers and granulomas (20). If achievable, "complete" remission would imply full concordance between clinical, endoscopic, and histological remission. Whether this ambitious outcome guarantees drug-free survival and abrogates long-term complications in patients with CD remains however to be demonstrated.

CLINICAL REMISSION

From a clinical perspective, suppression of disease activity in RA ideally implies the absence of any detectable swollen and tender joint for a prolonged period of time, as well as abrogation of any sign of systemic inflammation. In practice, there is no definitive answer on how often clinical remission could be achieved due to lack of standardization of several aspects including (i) the clinical index used to define remission; (ii) the duration of remission; (iii) whether remission is intended in course of treatment or rather after drug tapering/suspension.

It is well established that all the clinical indexes currently used to define disease remission may allow some degree of residual inflammation at the patient level. The loosest definition of remission is attributed to the 28-joint disease activity score (DAS28) criterion (21), although, when DAS28 remission is also sustained, only a minority of patients have clinically detectable joint involvement (22, 23). By definition, remission according to the simplified and the clinical disease activity index (SDAI, CDAI) allows a maximum of 2 clinically active joints (24), whilst Boolean remission is very close to full suppression of synovitis by allowing no more than 1 swollen and tender joint (25). More ambitious definitions require a tender joint count of 0, a swollen joint count of 0 and an erythrocyte sedimentation rate <10 mm/1 h (OMERACT 7) (26). In keeping with such progressive stringency, remission in early RA is quite common according to the DAS28 criterion, and relatively rarer for the SDAI and the Boolean cut-offs (27 - 30).

Unfortunately, clinical control of disease activity is not protective for disease recurrence over time. Irrespective of whether therapy remains unchanged, sustained remission is indeed much rarer than point remission in both clinical trials and routine care. In the treatment in the Rotterdam Early Arthritis Cohort (tREACH) trial, 53-59% of the patients were able to sustain DAS remission for two consecutive visits (31). Real-life data, however, consistently report much lower rates, irrespective of the remission criterion adopted. In the Nijmegen early RA inception cohort, DAS remission was sustained in 19% of the cases (32). Similarly, in the Canadian early ArThritis CoHort (CATCH) study, sustained SDAI remission was observed in 23% of the patients, and Boolean remission in <19% (33). Even in patients experiencing full suppression of synovitis (i.e., no swollen and tender joints), remission at follow-up is maintained only in a minority of the cases (34), so that no more than 10% of the patients in different cohorts experience disease recovery while treated (22, 34, 35).

When suppression of synovitis persists after drug discontinuation, the disease might be virtually considered as "cured." Observational studies and controlled trials have shown that sustained drug-free remission is actually possible in RA, although its achievement appears restricted to a minority of the patients. The Dutch Behandel-Strategieën (BeSt) randomized controlled trial initially showed that, irrespective of the treatment arm, just 15% of the patients were in drug-free remission after

10 years (36). More recently, in the Induction therapy with MTX and Prednisone in Rheumatoid Or Very Early arthritic Disease (IMPROVED) study, approximately 20% of the patients were in drug-free remission after 2 years of remission-steered treatment (37). In the large observational inception cohorts from the Leiden Early Arthritis Clinic, The Netherlands, and the British Early Rheumatoid Arthritis Study, sustained DMARD-free remission, defined as a sustained absence of clinical synovitis for at least 1 year after cessation of DMARDs, was achieved in 9-15% of patients during follow up (38). Collectively, drugfree remission is more probable if DMARDs are commenced early, if remission is achieved early in course of disease and if treatment is steered at the target (39). Furthermore, irrespective of how deeply inflammation is controlled, autoantibody-positive patients less frequently sustain remission (10, 39), raising the possibility that "cure" of seropositive RA might require full recovery of immune abnormalities beyond suppression of disease activity.

In summary, evaluating remission exclusively from a clinical perspective (even through most stringent criteria) appears unsuitable to capture RA patho-biology in its full complexity, pointing at the existence of further stratification levels, and the requirement of complementary analytical tools (**Table 1**).

IMAGING REMISSION

According to this concept, in patients achieving clinical remission, imaging can capture both structural damage and inflammatory lesions. While structural damage could be the result of previous phases of disease activity, inflammatory lesions, which can be detected by modern approaches such as MRI and ultrasonography (US), may allow description of relevant signs of residual disease activity.

In particular, despite more selective criteria (notably SDAI and Boolean definitions of remission) are associated with lower prevalence of US abnormalities, both in cross-sectional (40) and longitudinal studies (41), US gray-scale (GS) synovitis has been reported in up to 79% of patients meeting Boolean remission and PD positivity in up to 32% (42). As GS abnormalities are frequently detected in healthy subjects, it can be questioned whether these reflect true disease activity, although PD is less commonly seen in healthy joints and might be a truthful indicator of residual inflammation. In keeping with this consideration, a study analysing 55 patients in DAS28 remission demonstrated that patients with residual PD had higher levels of angiogenetic biomarkers (43), supporting the concurrent validity also of subclinical PD. Moreover, synovial samples obtained from patients in DAS28 remission with residual PD showed

Approach	Advantages	Limitations
Clinical perspective	1- Offers a definition of remission according to validated thresholds	
	2- applicable in routine clinical practice	
		3- does not allow to measure sub-clinical inflammatory activity
		4- does not allow to measure synovial stroma pathology
	 5- allows to measure disease activity according to a systemic perspective 6- allows to define remission stability in longitudinal 	
	terms based on serial assessments	
US and MRI perspective		1- does not (yet) offer a definition of remission according to validated thresholds
		2- requires equipment and experienced operators
	 allows to measure sub-clinical inflammatory activity (according to surrogate markers) 	
		4- does not allow to measure directly synovial stroma pathology
	5- allows to measure inflammatory activity according to a multi-site perspective (US)	
	6- allows to measure inflammation stability in longitudinal terms based on serial assessments	
Pathological perspective		 does not (yet) offer a definition of remission according to validated thresholds
		2- limited applicability in routine clinical practice (requires <i>ad-hoc</i> facilities)
	 allows to measure sub-clinical inflammatory activity (according to direct markers) 	
	4- allows to measure synovial stroma pathology	
		5- does not allow to measure inflammatory activity according to a systemic or multi-site perspective
		6- does not (routinely) allow to measure inflammation stability in longitudinal terms based on serial assessments

significantly more vascularisation compared to those of patients without arthritis and a similar degree of macrophage infiltration compared to active RA (44). The persistence of subclinical synovitis in clinically silent joints seems to be a long-lasting phenomenon, which however might tend to attenuate over time, although only indirect evidence supports the latter hypothesis (45). Residual joint inflammation in patients in remission can be demonstrated also by other imaging techniques. An MRI study showed that residual synovitis and bone marrow edema (BME) persisted in 90 and 31% at the wrists (46). Similarly, a small pilot study using positron emission tomography (PET) with a specific technique tracing macrophages showed that, in a population of 25 patients in minimal disease activity (DAS < 1.6, no swollen or tender joints), 44% had enhanced tracer uptake in at least one joint at hand and wrists (47).

A number of US studies has underlined the relevance of the persistence of imaging-detectable inflammation over longitudinal outcomes. In many independent cohorts, in fact, the presence of PD synovitis has been shown to be an independent predictor of disease flare (48, 49), especially in patients with early disease, while this effect was less pronounced in long-standing disease (50). In this scenario, also tenosynovial PD has been related to self-perceived unstable remission (51). Interestingly, residual joint inflammation visible at PET was more frequent in patients with subsequent flare, while MRI was unable to detect differences among patient groups (47). Persistent inflammation at imaging may also explain the possible, albeit small, joint damage progression described in patients in clinical remission (52). In a population of patients in clinical remission as defined by the treating rheumatologist, a significant proportion of patients showed subclinical US and MRI activity (53), and PD and MRI synovitis were the only significant predictors of radiographic progression at follow-up in univariate analysis (54). Damage progression at MRI, which has a greater sensitivity to change compared to conventional radiography, has also been used as a measure of outcome in patients in clinical remission, in which a continuous structural deterioration has been shown. This continuous progression was associated with the persistence of synovial and tenosynovial inflammation (55).

Given the prognostic relevance of subclinical inflammation, interest has raised in using imaging remission as a therapeutic target. So far, two studies compared clinical and US treatto-target strategies in patients with active RA, however both trials failed to detect significant differences between the two arms in medium-term outcomes (56, 57). A randomized controlled trial aiming at suppression of MRI BME has been completed, although results are still not available (NCT01656278). These trials enrolled patients with active disease, while strategic trials in which imaging is integrated in the clinical management of patients in clinical remission are still lacking. Nevertheless, these negative results highlight a gap in our knowledge about the relevance of imagingdetected inflammation. A part of this gap might be explained by the absence of consistent definitions of imaging-detected abnormalities. While thresholds of inflammatory activity which have no impact over relevant outcomes have been defined for MRI (58), US thresholds for GS and PD that reliably identify true disease activity and can distinguish healthy subjects from RA patients have yet to be individuated. In addition, the optimal US scanning protocol has not been clarified yet, with a great heterogeneity regarding the sites and the number of joints to be assessed among studies (59, 60).

Notwithstanding these limitations, the frequent detection of imaging inflammation in patients supposed to do well lends further support to the incapacity of any of the conventional definitions of remission to identify a full and complete control of the disease. Whilst imaging findings appear related to poorer outcomes, their full relevance and broad applicability has however to be better clarified through strategic trials and optimization of valid cut-offs able to translate the concept of remission in quantitative terms (**Table 1**).

PATHOLOGICAL REMISSION

Altogether, the above described findings indicate that clinical synovitis can be persistently suppressed in a small but significant proportion of RA patients (39). Although rarer, imaging signs of synovial inflammation may also disappear, particularly in joints with longer periods of clinical inactivity (45). This raises the question of whether the injured synovial tissue may ever return to normalcy in patients experiencing sustained and deep remission.

Synovial pathologic changes in course of RA encompass alterations of the stromal scaffold as well as infiltration by circulating leukocytes (61). Both the components are required to regress in order to define the synovium as "healed." From a biological perspective, resolution of tissue inflammation is actively mediated by endogenous mediators such as autacoids, polypeptides, and proteins (62). In vitro studies and experimental arthritis models have shown that a number of pro-resolving factors are effective at inhibiting tissue infiltration and fibroblast pathologic behaviors. Galectins -1 and -9 shift T lymphocyte polarization toward type 2 helper and regulatory cells (63, 64), and induce apoptosis of fibroblast-like synoviocytes (FLS) (65). Melanocortins such as ACTH control cytokine release and macrophage phagocytosis and inhibit inflammation in experimental arthritis (66). Regulatory T cell production of adenosine, a nucleoside capable of reducing the accumulation and function of leukocytes, is significantly increased by MTX (67). Also, synovial macrophages, endothelial cells, and FLS express lipid pro-resolving mediators such as lipoxygenase, able to activate resolution circuits through cognate receptors (68). Recently, a novel cytokine pathway involved in resolution of inflammation, characterized by interleukin-9 production by type 2 innate lymphoid cells, has been described (69). In addition to the possible expression of pro-resolving mediators and cytokines, there is also experimental evidence indicating that cells and fluids can be actively drained from the inflamed synovium through the lymphatic vascular network (70, 71).

Altogether, these data indicate that, potentially, pro-resolving mechanisms might be operating in the inflamed synovium. However, the expression profiles of lipid mediators, proteins and their receptors, as well as lymphatic egress, have not been routinely measured across different phases of disease activity in patients with RA. As such, it is currently unknown whether disease remission coincides with the activation of pro-resolving pathways within the synovium.

Despite the mechanisms effectively operating in tissue healing in course of RA remain to be demonstrated, recent evidences are starting to suggest that, at least histologically, the infiltrating component of the synovial lesion may be significantly modulated in course of clinical remission. In RA patients with no evidence of swollen and tender joints but persistence of PD-positive synovitis, the density of infiltrating lymphocytes appears reduced compared to active RA (44). However, some degree of histological inflammation persists, event in joints with no signs of imaging activity (72). In particular, clinical and PD inactive joints have been shown to exhibit similar amounts of T and B lymphocytes as compared with joints from patients in low disease activity (72). Relevantly, the level of residual leukocyte infiltration, particularly of B cells, appears predictive of clinical flare in the short-term (44). Subclinical inflammation not even detected by imaging would thus underlie episodes of clinical recurrence.

Data on the possible reversal of stromal pathological changes are even more scarce. Although the density of hsp47+ FLS was significantly reduced in RA patients in remission compared to active RA (44), collagen deposition in the synovial lining and sublining was found to be increased in inactive joints (72). This latter finding may indirectly suggest that resolution of inflammation is histologically characterized by progressive fibrosis, and that suppression of clinical and imaging synovitis does not coincide with restoration of the normal synovial architecture. Full proof of this concept is lacking, but the

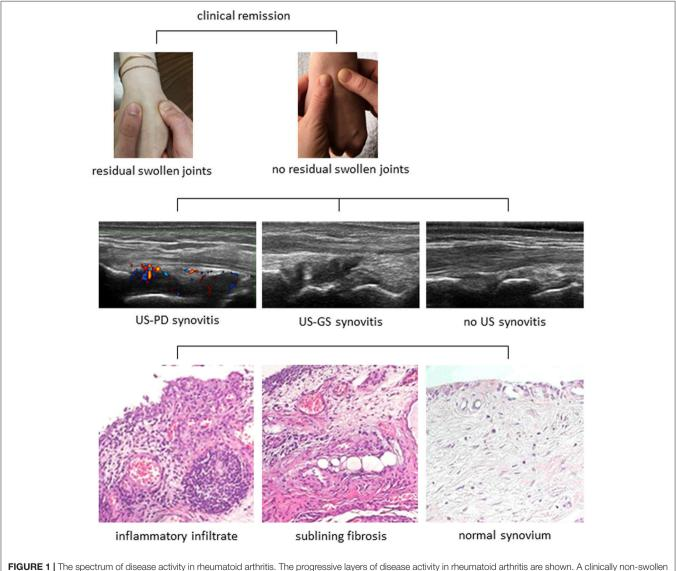

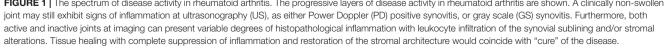

persistence of GS synovitis in the vast majority of RA patients despite stringent clinical remission (42) lends support to histological findings. Interestingly, the observation that synovial hyperthrophy by US is associated with recurrence of disease in patients with psoriatic arthritis upon drug discontinuation (73) raises the possibility that tissue damage in arthritis cannot be effectively controlled, and that joints remain "primed" despite resolution of clinical, imaging, and histological inflammation.

In conclusion, despite the applicability of synovial tissue analysis in the assessment of remission may face practical limitations, mostly related to the polyarticular, and systemic nature of RA (74) (**Table 1**), the data summarized in this paragraph emphasize the existence of relevant pathologic aspects of the disease that may fail to translate into conventional clinical or imaging signs. Further advancements in the histological and molecular characterization of the synovium at sub-clinical and sub-inflammatory level, might thus turn out as relevant steps for full comprehension of remission and residual disease.

CONCLUSIONS

The remarkable advancements in disease diagnosis and treatment over the past decade have dramatically improved the outcomes

REFERENCES

- Bakker MF, Jacobs JW, Welsing PM, Verstappen SM, Tekstra J, Ton E, et al. Low-dose prednisone inclusion in a methotrexate-based, tight control strategy for early rheumatoid arthritis: a randomized trial. *Ann Intern Med.* (2012) 156:329–39. doi: 10.7326/0003-4819-156-5-201203060-00004
- de Jong PH, Hazes JM, Han HK, Huisman M, van Zeben D, van der Lubbe PA, et al. Randomised comparison of initial triple DMARD therapy with methotrexate monotherapy in combination with low-dose glucocorticoid bridging therapy; 1-year data of the tREACH trial. *Ann Rheum Dis.* (2014) 73:1331–9. doi: 10.1136/annrheumdis-2013-204788
- Verschueren P, De Cock D, Corluy L, Joos R, Langenaken C, Taelman V, et al. Effectiveness of methotrexate with step-down glucocorticoid remission induction (COBRA Slim) versus other intensive treatment strategies for early rheumatoid arthritis in a treat-to-target approach: 1-year results of CareRA, a randomised pragmatic open-label superiority trial. *Ann Rheum Dis.* (2017) 76:511–20. doi: 10.1136/annrheumdis-2016-209212
- Gremese E, Salaffi F, Bosello SL, Ciapetti A, Bobbio-Pallavicini F, Caporali R, et al. Very early rheumatoid arthritis as a predictor of remission: a multicentre real life prospective study. *Ann Rheum Dis.* (2013) 72:858–62. doi: 10.1136/annrheumdis-2012-201456
- Montecucco C, Todoerti M, Sakellariou G, Scirè CA, Caporali R. Arthritis Res Ther. (2012) 14:R112. doi: 10.1186/ar3838
- Gaujoux-Viala C, Rincheval N, Dougados M, Combe B, Fautrel B. Optimal methotrexate dose is associated with better clinical outcomes than nonoptimal dose in daily practice: results from the ESPOIR early arthritis cohort. *Ann Rheum Dis.* (2017) **76**:2054–60. doi: 10.1136/annrheumdis-2017-211268
- van Tuyl LH, Felson DT, Wells G, Smolen J, Zhang B, Boers M. Evidence for predictive validity of remission on long-term outcome in rheumatoid arthritis: a systematic review. *Arthritis Care Res.* (2010) 62:108– 17. doi: 10.1002/acr.20021
- Singh JA, Saag KG, Bridges SL Jr, Akl EA, Bannuru RR, Sullivan MC, et al. (2015) American college of rheumatology guideline for the treatment of rheumatoid arthritis. *Arthritis Rheumatol.* (2016) 68:1–26. doi: 10.1002/art.39480
- 9. Smolen JS, Landewé R, Bijlsma J, Burmester G, Chatzidionysiou K, Dougados M, et al. EULAR recommendations for the management

and expectations of patients with RA. Albeit numerically small, a proportion of patients may even experience sustained drugfree remission. Collectively, this opens the important question of whether synovitis can be fully and stably suppressed, with return to normalcy. Currently available data however demonstrate that only a minority of RA patients in remission have clinically inactive joints. Furthermore, despite the absence of clinical signs of inflammation, sensitive imaging techniques can still reveal a certain amount of subclinical disease activity (Figure 1). Also, recent data is starting to indicate that joint inactivity at imaging does not necessarily coincide with resolution of inflammation at the histological level (Figure 1). Finally, disappearance of the synovial inflammatory infiltrate wouldn't per se be synonymous of complete "healing," as the stromal scaffold might remain "injured" and eventually more subjective to disease recurrence upon minor stimuli (Figure 1). More detailed understanding of the mechanisms of tissue inflammation and repair is thus needed before considering RA as a "curable" disease.

AUTHOR CONTRIBUTIONS

SB, GS, TL, MG, and AM contributed to literature review and preparation of the manuscript.

of rheumatoid arthritis with synthetic and biological disease-modifying antirheumatic drugs: 2016 update. *Ann Rheum Dis.* (2017) **76**:960–77. doi: 10.1136/annrheumdis-2016-210715

- Schett G, Emery P, Tanaka Y, Burmester G, Pisetsky DS, Naredo E, et al. Tapering biologic and conventional DMARD therapy in rheumatoid arthritis: current evidence and future directions. *Ann Rheum Dis.* (2016) 75:1428–37. doi: 10.1136/annrheumdis-2016-209201
- Henaux S, Ruyssen-Witrand A, Cantagrel A, Barnetche T, Fautrel B, Filippi N, et al. Risk of losing remission, low disease activity or radiographic progression in case of bDMARD discontinuation or tapering in rheumatoid arthritis: systematic analysis of the literature and meta-analysis. *Ann Rheum Dis.* (2018) 77:515–22. doi: 10.1136/annrheumdis-2017-212423
- Best WR, Becktel JM, Singleton JW, Kern F Jr. Development of a Crohn's disease activity index. National cooperative Crohn's disease study. *Gastroenterology* (1976) 70:439–44.
- Peyrin-Biroulet L, Reinisch W, Colombel JF, Mantzaris GJ, Kornbluth A, Diamond R, et al. Clinical disease activity, C-reactive protein normalisation and mucosal healing in Crohn's disease in the SONIC trial. *Gut* (2014) 63:88–95. doi: 10.1136/gutjnl-2013-304984
- Deepak P, Fletcher JG, Fidler JL, Barlow JM, Sheedy SP, Kolbe AB, et al. Radiological response is associated with better long-term outcomes and is a potential treatment target in patients with small bowel Crohn's disease. *Am J Gastroenterol.* (2016) 111:997–1006. doi: 10.1038/ajg.201 6.177
- Peyrin-Biroulet L, Sandborn W, Sands BE, Reinisch W, Bemelman W, Bryant RV, et al. Selecting Therapeutic Targets in Inflammatory Bowel Disease (STRIDE): determining therapeutic goals for treat-to-target. Am J Gastroenterol. (2015) 110:1324–38. doi: 10.1038/ajg.2015.233
- Christensen B, Rubin DT. Understanding Endoscopic Disease Activity in IBD: How to incorporate it into practice. *Curr Gastroenterol Rep.* (2016) 18:5. doi: 10.1007/s11894-015-0477-6
- Molander P, Sipponen T, Kemppainen H, Jussila A, Blomster T, Koskela R, et al. Achievement of deep remission during scheduled maintenance therapy with TNFα-blocking agents in IBD. J Crohns Colitis (2013) 7:730–5. doi: 10.1016/j.crohns.2012.10.018
- Neurath MF, Travis SP. Mucosal healing in inflammatory bowel diseases: a systematic review. *Gut* (2012) 61:1619–35. doi: 10.1136/gutjnl-2012-302830

- Sturm A, Dignass AU. Epithelial restitution and wound healing in inflammatory bowel disease. World J Gastroenterol. (2008) 14:348–53. doi: 10.3748/wjg.14.348
- Mojtahed A, Khanna R, Sandborn WJ, D'Haens GR, Feagan BG, Shackelton LM, et al. Assessment of histologic disease activity in Crohn's disease: a systematic review. *Inflamm Bowel Dis.* (2014) 20:2092–103. doi: 10.1097/MIB.00000000000155
- Aletaha D, Ward MM, Machold KP, Nell VP, Stamm T, Smolen JS. Remission and active disease in rheumatoid arthritis: defining criteria for disease activity states. *Arthritis Rheum.* (2005) 52:2625–36. doi: 10.1002/art.21235
- 22. Aletaha D, Smolen JS. Joint damage in rheumatoid arthritis progresses in remission according to the disease activity score in 28 joints and is driven by residual swollen joints. *Arthritis Rheum.* (2011) **63**:3702-11. doi: 10.1002/art.30634
- 23. Svensson B, Andersson ML, Bala SV, Forslind K, Hafström I; BARFOT study group. Long-term sustained remission in a cohort study of patients with rheumatoid arthritis: choice of remission criteria. *BMJ Open* (2013) 3:e003554. doi: 10.1136/bmjopen-2013-003554
- Smolen JS, Aletaha D. Scores for all seasons: SDAI and CDAI. Clin Exp Rheumatol. (2014) 32(5 Suppl. 85), 75–9.
- 25. Felson DT, Smolen JS, Wells G, Zhang B, van Tuyl LH, Funovits J, et al. American College of Rheumatology/European League against rheumatism provisional definition of remission in rheumatoid arthritis for clinical trials. *Ann Rheum Dis.* (2011) **70**:404–13. doi: 10.1136/ard.2011.149765
- Wells GA, Boers M, Shea B, Brooks PM, Simon LS, Strand CV, et al. Minimal disease activity for rheumatoid arthritis: a preliminary definition. *J Rheumatol.* (2005) 32:2016-24.
- 27. Rannio T, Asikainen J, Hannonen P, Yli-Kerttula T, Ekman P, Pirilä L, et al. Three out of four disease-modifying anti-rheumatic drug-naïve rheumatoid arthritis patients meet 28-joint disease activity score remission at 12 months: results from the FIN-ERA cohort. *Scand J Rheumatol.* (2017) **46**:425–31. doi: 10.1080/03009742.2016.1266029
- 28. Balduzzi S, Scirè CA, Sakellariou G, Benaglio F, Bugatti S, Montecucco C, et al. In early inflammatory polyarthritis more intensive management according to the 2010 ACR/EULAR criteria leads to higher rates of clinical remission: comparison of two cohorts treated according to different treat-to-target protocols. *Clin Exp Rheumatol.* (2017) **35**:401-5.
- Hmamouchi I, Combe B, Fautrel B, Rincheval N, Lukas C. Prevalence and concordance of early and sustained remission assessed by various validated indices in the early arthritis "ESPOIR" cohort. *Joint Bone Spine* (2014) 81:409–15. doi: 10.1016/j.jbspin.2014.0 2.007
- 30. Mack ME, Hsia E, Aletaha D. Comparative Assessment of the Different American College of Rheumatology/European league against rheumatism remission definitions for rheumatoid arthritis for their use as clinical trial end points. *Arthritis Rheumatol.* (2017) 69:518–28. doi: 10.1002/art.39945
- Kuijper TM, Luime JJ, de Jong PH, Gerards AH, van Zeben D, Tchetverikov I, et al. Tapering conventional synthetic DMARDs in patients with early arthritis in sustained remission: 2-year follow-up of the tREACH trial. *Ann Rheum Dis.* (2016) 75:2119–23. doi: 10.1136/annrheumdis-2016-209272
- Schipper LG, Fransen J, den Broeder AA, Van Riel PL. Time to achieve remission determines time to be in remission. *Arthritis Res Ther.* (2010) 12:R97. doi: 10.1186/ar3027
- 33. Kuriya B, Xiong J, Boire G, Haraoui B, Hitchon C, Pope J, et al. Earlier time to remission predicts sustained clinical remission in early rheumatoid arthritisresults from the Canadian Early Arthritis Cohort (CATCH). J Rheumatol. (2014) 41:2161–6. doi: 10.3899/jrheum.140137
- 34. Cook MJ, Diffin J, Scirè CA, Lunt M, MacGregor AJ, Symmons DP, et al. Predictors and outcomes of sustained, intermittent or never achieving remission in patients with recent onset inflammatory polyarthritis: results from the Norfolk arthritis register. *Rheumatology* (2016) 55:1601–9. doi: 10.1093/rheumatology/kew210
- 35. Jawaheer D, Messing S, Reed G, Ranganath VK, Kremer JM, Louie JS, et al. Significance of sex in achieving sustained remission in the consortium of rheumatology researchers of North America cohort of rheumatoid arthritis patients. *Arthritis Care Res.* (2012) **64**:1811–8. doi: 10.1002/acr.21762
- 36. Klarenbeek NB, Güler-Yüksel M, van der Kooij SM, Han KH, Ronday HK, Kerstens PJ, et al. The impact of four dynamic, goal-steered treatment

strategies on the 5-year outcomes of rheumatoid arthritis patients in the BeSt study. *Ann Rheum Dis.* (2011) **70**:1039–46. doi: 10.1136/ard.2010.141234

- 37. Akdemir G, Heimans L, Bergstra SA, Goekoop RJ, van Oosterhout M, van Groenendael JHLM, et al. Clinical and radiological outcomes of 5-year drug-free remission-steered treatment in patients with early arthritis: improved study. *Ann Rheum Dis.* (2018) 77:111–8. doi: 10.1136/annrheumdis-2017-211375
- 38. van der Woude D, Young A, Jayakumar K, Mertens BJ, Toes RE, van der Heijde D, et al. Prevalence of and predictive factors for sustained diseasemodifying antirheumatic drug-free remission in rheumatoid arthritis: results from two large early arthritis cohorts. Arthritis Rheum (2009) 60:2262–71. doi: 10.1002/art.24661
- Ajeganova S, Huizinga T. Sustained remission in rheumatoid arthritis: latest evidence and clinical considerations. *Ther Adv Musculoskel Dis.* (2017) 9:249– 62. doi: 10.1177/1759720X17720366
- Balsa A, de Miguel E, Castillo C, Peiteado D, Martín-Mola E. Superiority of SDAI over DAS-28 in assessment of remission in rheumatoid arthritis patients using power Doppler ultrasonography as a gold standard. *Rheumatology* (2010) 49:683–90. doi: 10.1093/rheumatology/kep442
- Sakellariou G, Scirè CA, Verstappen SMM, Montecucco C, Caporali R. In patients with early rheumatoid arthritis, the new ACR/EULAR definition of remission identifies patients with persistent absence of functional disability and suppression of ultrasonographic synovitis. *Ann Rheum Dis.* (2013) 72:245–9. doi: 10.1136/annrheumdis-2012-201817
- 42. Zufferey P, Möller B, Brulhart L, Tamborrini G, Scherer A, Finckh A, et al. Persistence of ultrasound synovitis in patients with rheumatoid arthritis fulfilling the DAS28 and/or the new ACR/EULAR RA remission definitions: results of an observational cohort study. *Joint Bone Spine* (2014) **81**:426–32. doi: 10.1016/j.jbspin.2014.04.014
- 43. Ramírez J, Ruíz-Esquide V, Pomés I, Celis R, Cuervo A, Hernández MV, et al. Patients with rheumatoid arthritis in clinical remission and ultrasound-defined active synovitis exhibit higher disease activity and increased serum levels of angiogenic biomarkers. *Arthritis Res Ther.* (2014) 16:R5. doi: 10.1186/ar4431
- Ramírez J, Celis R, Usategui A, Ruiz-Esquide V, Faré R, Cuervo A, et al. Immunopathologic characterization of ultrasound-defined synovitis in rheumatoid arthritis patients in clinical remission. *Arthritis Res Ther.* (2016) 18:74. doi: 10.1186/s13075-016-0970-9
- 45. Gärtner M, Alasti F, Supp G, Mandl P, Smolen JS, Aletaha D. Persistence of subclinical sonographic joint activity in rheumatoid arthritis in sustained clinical remission. *Ann Rheum Dis.* (2015) **74**:2050–3. doi: 10.1136/annrheumdis-2014-207212
- 46. Gandjbakhch F, Conaghan PG, Ejbjerg B, Haavardsholm EA, Foltz V, Brown AK, et al. Synovitis and osteitis are very frequent in rheumatoid arthritis clinical remission: results from an MRI study of 294 patients in clinical remission or low disease activity state. *J Rheumatol.* (2011) 38:2039-44. doi: 10.3899/jrheum.110421
- 47. Gent YYJ, Ter Wee MM, Voskuyl AE, den Uyl D, Ahmadi N, Dowling C, et al. Subclinical synovitis detected by macrophage PET, but not MRI, is related to short-term flare of clinical disease activity in early RA patients: an exploratory study. *Arthritis Res Ther.* (2015) 17:266. doi: 10.1186/s13075-015-0770-7
- 48. Saleem B, Brown AK, Keen H, Nizam S, Freeston J, Wakefield R, et al. Should imaging be a component of rheumatoid arthritis remission criteria? A comparison between traditional and modified composite remission scores and imaging assessments. *Ann Rheum Dis.* (2011) **70**:792–8. doi: 10.1136/ard.2010.134445
- Scirè CA, Montecucco C, Codullo V, Epis O, Todoerti M, Caporali R. Ultrasonographic evaluation of joint involvement in early rheumatoid arthritis in clinical remission: power Doppler signal predicts short-term relapse. *Rheumatology* (2009) 48:1092–7. doi: 10.1093/rheumatology/kep171
- Peluso G, Michelutti A, Bosello S, Gremese E, Tolusso B, Ferraccioli G. Clinical and ultrasonographic remission determines different chances of relapse in early and long standing rheumatoid arthritis. *Ann Rheum Dis.* (2011) **70**:172–5. doi: 10.1136/ard.2010.129924
- 51. Bellis E, Scirè CA, Carrara G, Adinolfi A, Batticciotto A, Bortoluzzi A, et al. Ultrasound-detected tenosynovitis independently associates with patient-reported flare in patients with rheumatoid arthritis in clinical remission: results from the observational study STARTER of

the Italian Society for Rheumatology. *Rheumatology* (2016) 55:1826–36. doi: 10.1093/rheumatology/kew258

- Molenaar ETH, Voskuyl AE, Dinant HJ, Bezemer PD, Boers M, Dijkmans BAC. Progression of radiologic damage in patients with rheumatoid arthritis in clinical remission. *Arthritis Rheum*. (2004) 50:36–42. doi: 10.1002/art.11481
- Brown AK, Quinn MA, Karim Z, Conaghan PG, Peterfy CG, Hensor E, et al. Presence of significant synovitis in rheumatoid arthritis patients with diseasemodifying antirheumatic drug-induced clinical remission: evidence from an imaging study may explain structural progression. *Arthritis Rheum.* (2006) 54:3761–73. doi: 10.1002/art.22190
- Brown AK, Conaghan PG, Karim Z, Quinn MA, Ikeda K, Peterfy CG, et al. An explanation for the apparent dissociation between clinical remission and continued structural deterioration in rheumatoid arthritis. *Arthritis Rheum.* (2008) 58:2958–67. doi: 10.1002/art.23945
- Forslind K, Svensson B. MRI evidence of persistent joint inflammation and progressive joint damage despite clinical remission during treatment of early rheumatoid arthritis. *Scand J Rheumatol.* (2016) 45:99–102. doi: 10.3109/03009742.2015.1070902
- Haavardsholm EA, Aga A-B, Olsen IC, Lillegraven S, Hammer HB, Uhlig T, et al. Ultrasound in management of rheumatoid arthritis: ARCTIC randomised controlled strategy trial. *BMJ* (2016) 354:i4205. doi: 10.1136/bmj.i4205
- Dale J, Stirling A, Zhang R, Purves D, Foley J, Sambrook M, et al. Targeting ultrasound remission in early rheumatoid arthritis: the results of the TaSER study, a randomised clinical trial. Ann Rheum Dis (2016) 75:1043–50. doi: 10.1136/annrheumdis-2015-208941
- Baker JF, Østergaard M, Emery P, Baker DG, Conaghan PG. Development and validation of rheumatoid arthritis magnetic resonance imaging inflammation thresholds associated with lack of damage progression. *Clin Exp Rheumatol.* (2017) 35:607-13.
- Backhaus M, Ohrndorf S, Kellner H, Strunk J, Backhaus TM, Hartung W, et al. Evaluation of a novel 7-joint ultrasound score in daily rheumatologic practice: a pilot project. Arthritis Rheum (2009) 61:1194–201. doi: 10.1002/art.24646
- 60. Alcalde M, D'Agostino MA, Bruyn GAW, Möller I, Iagnocco A, Wakefield RJ, et al. A systematic literature review of US definitions, scoring systems and validity according to the OMERACT filter for tendon lesion in RA and other inflammatory joint diseases. *Rheumatology* (2012) 51:1246–60. doi: 10.1093/rheumatology/kes018
- Orr C, Vieira-Sousa E, Boyle DL, Buch MH, Buckley CD, Ca-ete JD, et al. Synovial tissue research: a state-of-the-art review. *Nat Rev Rheumatol.* (2017) 13:463–75. doi: 10.1038/nrrheum.2017.115
- Perretti M, Cooper D, Dalli J, Norling LV. Immune resolution mechanisms in inflammatory arthritis. *Nat Rev Rheumatol.* (2017) 13:87–99. doi: 10.1038/nrrheum.2016.193
- Rabinovich GA, Daly G, Dreja H, Tailor H, Riera CM, Hirabayashi J, et al. Recombinant galectin-1 and its genetic delivery suppress collageninduced arthritis via T cell apoptosis. J Exp Med. (1999) 190:385–98. doi: 10.1084/jem.190.3.385
- 64. Seki M, Oomizu S, Sakata KM, Sakata A, Arikawa T, Watanabe K, et al. Galectin-9 suppresses the generation of Th17, promotes the induction of regulatory T cells, and regulates experimental autoimmune arthritis. *Clin Immunol.* (2008) 127:78–88. doi: 10.1016/j.clim.2008.01.006

- Seki M1, Sakata KM, Oomizu S, Arikawa T, Sakata A, Ueno M, et al. Beneficial effect of galectin 9 on rheumatoid arthritis by induction of apoptosis of synovial fibroblasts. *Arthritis Rheum.* (2007) 56:3968–76. doi: 10.1002/art.23076
- Böhm M, Grässel S. Role of proopiomelanocortin-derived peptides and their receptors in the osteoarticular system: from basic to translational research. *Endocr Rev.* (2012) 33:623–51. doi: 10.1210/er.2011-1016
- Brown PM, Pratt AG, Isaacs JD. Mechanism of action of methotrexate in rheumatoid arthritis, and the search for biomarkers. *Nat Rev Rheumatol.* (2016) 12:731–42. doi: 10.1038/nrrheum.2016.175
- Gheorghe KR, Korotkova M, Catrina AI, Backman L, af Klint E, Claesson HE, et al. Expression of 5-lipoxygenase and 15-lipoxygenase in rheumatoid arthritis synovium and effects of intraarticular glucocorticoids. *Arthritis Res Ther.* (2009) 11:R83. doi: 10.1186/ar2717
- Rauber S, Luber M, Weber S, Maul L, Soare A, Wohlfahrt T, et al. Resolution of inflammation by interleukin-9-producing type 2 innate lymphoid cells. *Nat Med.* (2017) 23:938–44. doi: 10.1038/nm.4373
- Benaglio F, Vitolo B, Scarabelli M, Binda E, Bugatti S, Caporali R, et al. The draining lymph node in rheumatoid arthritis: current concepts and research perspectives. *Biomed Res Int.* (2015) 2015:420251. doi: 10.1155/2015/ 420251
- Bouta EM, Bell RD, Rahimi H, Xing L, Wood RW, Bingham CO 3rd, et al. Targeting lymphatic function as a novel therapeutic intervention for rheumatoid arthritis. Nat Rev Rheumatol (2018) 14:94–106. doi: 10.1038/nrrheum.2017.205
- Alivernini S, Tolusso B, Petricca L, Bui L, Di Sante G, Peluso G, et al. Synovial features of patients with rheumatoid arthritis and psoriatic arthritis in clinical and ultrasound remission differ under anti-TNF therapy: a clue to interpret different chances of relapse after clinical remission? *Ann Rheum Dis.* (2017) 76:1228–36. doi: 10.1136/annrheumdis-2016-210424
- 73. Araujo EG, Finzel S, Englbrecht M, Schreiber DA, Faustini F, Hueber A, et al. High incidence of disease recurrence after discontinuation of disease-modifying antirheumatic drug treatment in patients with psoriatic arthritis in remission. *Ann Rheum Dis.* (2015) **74**:655–60. doi: 10.1136/annrheumdis-2013-204229
- 74. de Hair MJ, van de Sande MG, Ramwadhdoebe TH, Hansson M, Landewé R, van der Leij C, et al. Features of the synovium of individuals at risk of developing rheumatoid arthritis: implications for understanding preclinical rheumatoid arthritis. *Arthritis Rheumatol.* (2014) 66:513–22. doi: 10.1002/art.38273

Conflict of Interest Statement: The authors declare that the research was conducted in the absence of any commercial or financial relationships that could be construed as a potential conflict of interest.

Copyright © 2018 Bugatti, Sakellariou, Luvaro, Greco and Manzo. This is an openaccess article distributed under the terms of the Creative Commons Attribution License (CC BY). The use, distribution or reproduction in other forums is permitted, provided the original author(s) and the copyright owner are credited and that the original publication in this journal is cited, in accordance with accepted academic practice. No use, distribution or reproduction is permitted which does not comply with these terms.