

ORAL PRESENTATION



T2*-weighted MRI technique for visualization of RF ablation lesions

Eugene Kholmovski^{1,2*}, Ravi Ranjan², Nathan Angel², Nassir F Marrouche²

From 19th Annual SCMR Scientific Sessions Los Angeles, CA, USA. 27-30 January 2016

Background

LGE-MRI is widely used to assess cardiac RF ablation lesions. However, LGE-MRI requires contrast injection and the appearance, dimensions and visibility of lesions in LGE-MRI noticeably change with time after ablation and time after contrast injection. Recently proposed non-contrast T1-weighted (T1w) technique is only applicable to visualize acute (< 3 days) RF lesions. The main goal of this study was to develop and validate a non-contrast MRI technique for assessment of sub-acute (> 3 days) RF ablations.

Methods

Non-contrast T2*-weighted (T2*w) MRI technique for RF lesion visualization has been implemented. This technique exploits the difference in T2* relaxation between normal and ablated myocardium. Reduction in T2* relaxation time of ablated myocardial tissues is caused by the transformation of hemoglobin into hemosiderin from ruptured and obstructed blood vessels as a result of RF ablation. To validate this technique, RF ablations were performed in 6 canines using ThermoCool catheter (Biosense Webster) at 30 Watts for 30 seconds. Imaging studies were performed on a 3T scanner (Verio, Siemens HealthCare) at 0, 1, 4, and 8 weeks post-ablation. Study protocol included T1w, T2*w, and LGE scans with a resolution of $1.25 \times 1.25 \times 2.5$ mm and T1, T2 and T2* mapping.

Results

Dependence of T2* relaxation time of ablated and normal myocardium on time after ablation is shown in Fig. 1. T2* of normal myocardium was similar for all postablation studies (p = N.S.). For acute (0 week) studies, T2* relaxation time of ablated regions (42.0 ± 8.8 ms) was

¹UCAIR, Department of Radiology, University of Utah, Salt Lake City, UT, USA Full list of author information is available at the end of the article significantly higher (p < 0.001) than T2* for normal myocardium (27.4 ± 3.7 ms). This observation may be explained by the presence of severe edema at the ablated regions. T2* time of RF ablations significantly reduced with time after ablation (p < 0.05) and it was significantly lower than T2* of normal myocardium at 1, 4, and 8 weeks after ablation (p < 0.001).

Representative T1w, T2*w, and LGE images are shown in Fig. 2, top panel. All RF lesions (n = 28) were detectable on non-contrast T1w images acquired acutely. Lesion visibility in non-contrast T1w MRI was considerably reduced 1 week post-ablation. Visibility of lesions in T2*w images improves with time after ablation. Lesions have hypointense boundaries in T2*w images acquired 1 and 4 weeks post-ablation. Whole lesions are hypointense in T2*w images acquired 8 weeks postablation.

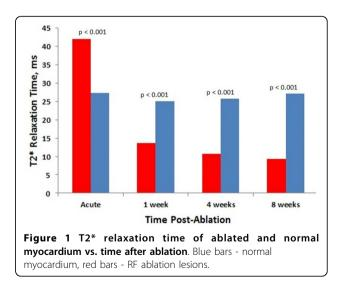



© 2016 Kholmovski et al. This is an Open Access article distributed under the terms of the Creative Commons Attribution License (http://creativecommons.org/licenses/by/4.0), which permits unrestricted use, distribution, and reproduction in any medium, provided the original work is properly cited. The Creative Commons Public Domain Dedication waiver (http://creativecommons.org/ publicdomain/zero/1.0/) applies to the data made available in this article, unless otherwise stated.

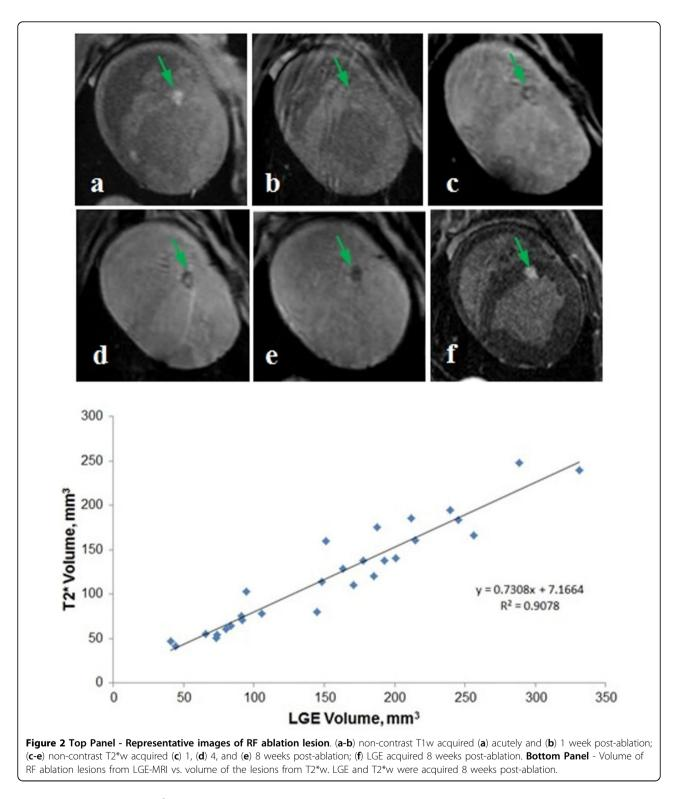

Strong correlation ($\mathbb{R}^2 = 0.908$) between lesions volumes estimated from LGE and T2*w images acquired 8 weeks post-ablation was found (Fig. 2, bottom panel). Lesion volume from T2*w scans was about 27% smaller than lesion volume from LGE scans.

Conclusions

T2* relaxation time of cardiac RF ablation lesions significantly reduces with time after ablation. Non-contrast T2*w technique can be used to visualize sub-acute RF ablations as early as a week post-ablation. Visibility of the lesions in $T2^*w$ image considerably improves with time after ablation as $T2^*$ relaxation time of the lesions becomes shorter.

Authors' details

¹UCAIR, Department of Radiology, University of Utah, Salt Lake City, UT, USA. ²CARMA Center, University of Utah, Salt Lake City, UT, USA.

Published: 27 January 2016

doi:10.1186/1532-429X-18-S1-O128

Cite this article as: Kholmovski *et al.*: **T2*-weighted MRI technique for visualization of RF ablation lesions.** *Journal of Cardiovascular Magnetic Resonance* 2016 **18**(Suppl 1):O128.

Submit your next manuscript to BioMed Central and take full advantage of:

- Convenient online submission
- Thorough peer review
- No space constraints or color figure charges
- Immediate publication on acceptance
- Inclusion in PubMed, CAS, Scopus and Google Scholar
- Research which is freely available for redistribution

BioMed Central

Submit your manuscript at www.biomedcentral.com/submit