



# Elemental Analysis of Aging Human Pituitary Glands Implicates Mercury as a Contributor to the Somatopause

Roger Pamphlett<sup>1,2\*</sup>, Stephen Kum Jew<sup>1</sup>, Philip A. Doble<sup>3</sup> and David P. Bishop<sup>3</sup>

<sup>1</sup> Discipline of Pathology, Brain and Mind Centre, Sydney Medical School, The University of Sydney, Sydney, NSW, Australia, <sup>2</sup> Department of Neuropathology, Royal Prince Alfred Hospital, Sydney, NSW, Australia, <sup>3</sup> The Atomic Medicine Initiative, University of Technology, Sydney, NSW, Australia

**Background:** Growth hormone levels often decline on aging, and this "somatopause" is associated with muscle and bone loss, visceral adiposity and impaired cardiovascular function. Mercury has been detected in human pituitary glands, so to see if mercury could play a part in the somatopause we measured the proportion of people at different ages who had mercury in their anterior pituitary cells.

#### **OPEN ACCESS**

#### Edited by:

Andrzej Bartke, Southern Illinois University School of Medicine, United States

#### Reviewed by:

Jørgen Rungby, Bispebjerg Hospital, Denmark Xinran Ma, East China Normal University, China

> \*Correspondence: Roger Pamphlett roger.pamphlett@sydney.edu.au

#### Specialty section:

This article was submitted to Endocrinology of Aging, a section of the journal Frontiers in Endocrinology

**Received:** 04 May 2019 **Accepted:** 12 June 2019 **Published:** 26 June 2019

#### Citation:

Pamphlett R, Kum Jew S, Doble PA and Bishop DP (2019) Elemental Analysis of Aging Human Pituitary Glands Implicates Mercury as a Contributor to the Somatopause. Front. Endocrinol. 10:419. doi: 10.3389/fendo.2019.00419 **Materials and methods:** Paraffin sections of pituitary glands taken at autopsy from 94 people between the ages of 2 and 99 years were stained for inorganic mercury using autometallography. Pituitary mercury content was classified as none, low (<30% of cells) or high (>30% of cells) in increasing two-decade age groups. Autometallography combined with immunohistochemistry determined which hormone-producing cells contained mercury. Laser ablation-inductively coupled plasma-mass spectrometry was used to confirm the presence of mercury.

# **Results:** The proportion of people with low-content pituitary mercury remained between 33 and 42% at all ages. The proportion of people with high-content mercury increased with increasing age, from 0% of people in the 2–20 year group to a peak of 50% of people in the 61–80 years group, followed by a fall to 35% of people in the 81–99 years group. Mercury, when present, was found always in somatotrophs, occasionally in corticotrophs, rarely in thyrotrophs and gonadotrophs, and never in lactotrophs. Laser ablation-inductively coupled plasma-mass spectrometry detected mercury in regions of pituitaries that stained with autometallography.

**Conclusions:** The proportion of people with mercury in their anterior pituitary cells, mostly somatotrophs, increases with aging, suggesting that mercury toxicity could be one factor contributing to the decline in growth hormone levels found in advancing age.

Keywords: mercury, pituitary gland, aging, growth hormone, somatopause, somatotroph

# INTRODUCTION

In many people growth hormone levels decline with increasing age, a phenomenon termed the somatopause (1-8). Although average growth hormone levels decrease on aging, values for individuals at the same ages vary, so that 45% of people aged over 69 years still release growth hormone normally (3). Obesity plays some role in the somatopause, but most factors behind the

1

variability of growth hormone levels in aging remain unknown (3). The somatopause is linked to several conditions associated with aging, such as decreases in muscle mass, bone density, and skin thickness, as well as cognitive and cardiovascular dysfunction, frailty and falls, and visceral adiposity (9, 10). Growth hormone replacement in older men ameliorates some of these changes (4), but the value of growth hormone replacement in the somatopause remains controversial (11–15). Finding some of the factors underlying the somatopause could, however, be of value in developing ways to prevent or treat declining levels of growth hormone.

The rodent anterior pituitary readily takes up organic mercury, which localizes to lysosomes and secretory granules of somatotrophs (16). The primate anterior pituitary takes up mercury vapor from exposure to as few as three dental mercurycontaining amalgam fillings, with the mercury again seen in lysosomes and secretory granules of somatotrophs (17). In humans, the anterior pituitary is a preferred organ for mercury deposition (18), since mercury has been found in the anterior pituitary by several workers (19–23), but which hormoneproducing pituitary cells contained the mercury was not able to be established in these studies. Pituitary mercury levels correlate with numbers of dental amalgam fillings (24–27), but the small numbers and limited age ranges of people studied here did not allow for age-related analyses.

To determine whether age-related accumulation of mercury within the pituitary could play a part in causing the somatopause, we examined pituitary glands from people over a wide range of ages, using a histochemical technique that detects intracellular mercury, and combined this with hormone immunohistochemistry to see if human somatotrophs preferentially take up mercury.

#### MATERIALS AND METHODS

#### **Study Design**

Autopsy reports between 1997 and 2014 from the New South Wales Department of Forensic Medicine were filtered to include a variety of clinicopathological conditions, such as cancer, neurodegenerative diseases, and psychiatric disorders, as well as people who died from sudden non-medical causes of death such as drowning, suicide or trauma. Horizontally-sectioned pituitary samples taken from 94 of these individuals (62 male and 32 female) (**Table 1**) were studied.

#### **Ethics**

The study was approved by the Human Research Committee, Sydney Local Health District RPAH Zone, and by the Office of the New South Wales Coroner. The institutional review board waived the need for written informed consent from relatives of individuals studied since this was a de-identified retrospective study of autopsy tissue.

#### Autometallography

Seven-micron paraffin sections of the pituitary were stained for inorganic mercury bound to sulfide or selenide using silver nitrate autometallography, which represents the presence of  
 TABLE 1 | Ages, genders, major diagnoses, and causes of death in people with no, low, or high-content pituitary mercury.

Age (year)	Gender	Clinicopathology	Cause of death	Pituitary mercury content		
2–20	Male	None	Drowning	None		
2–20	Male	None	Drowning	None		
2–20	Male	None	Drug OD	None		
2–20	Female	None	Trauma	None		
2–20	Female	None	Trauma	None		
2–20	Male	None	Drowning	Low		
2–20	Male	Depression	Suicide	Low		
2–20	Male	None	Suicide	Low		
2–20	Male	None	Suicide	None		
21–40	Female	None	Suicide	High		
21–40	Male	None	Suicide	High		
21–40	Male	None	Suicide	High		
21-40	Male	None	Cardiovascular	None		
21-40	Male	None	Drowning	None		
21-40	Male	Schizophrenia	Drug OD	None		
21-40	Male	Schizophrenia	Drug OD	None		
21-40	Female	Epilepsy	SUDEP	None		
21-40	Male	Schizophrenia	Unknown	None		
21-40	Male	Obesity	Cerebrovascular			
21-40	Female	None	Drowning	Low		
21-40	Male	None	Drowning	Low		
21-40	Male	None	Drowning	Low		
21-40	Male	None	Drug OD	Low		
21-40	Male	None	Suicide	Low		
21-40	Male		Suicide	Low		
21-40	Female	Depression Schizophrenia	Suicide	Low		
21-40	Female	Anorexia nervosa	Undernutrition	Low		
21-40	Female	None				
	Male		Drowning	High		
21-40	Male	Schizophrenia	SUDEP	High		
21–40 21–40		Schizophrenia	Suicide Suicide	Low		
	Male	None		Low		
21-40	Male	None	Suicide	None		
21-40	Male	None	Suicide	None		
21-40	Male	None	Suicide	None		
21–40	Male	None	Suicide	None		
41–60	Male	None	Suicide	High		
41–60	Male	None	Suicide	High		
41–60	Female	None	Suicide	High		
41–60	Male	None	Suicide	High		
41–60	Male	None	Suicide	Low		
41–60	Male	Obesity	Cardiovascular	None		
41–60	Male	Schizophrenia	Drug OD	None		
41–60	Male	Schizophrenia	Drug OD	None		
41–60	Male	Schizophrenia	Respiratory	None		
41–60	Female	Schizophrenia	Suicide	Low		
41–60	Male	Bipolar	Trauma	None		
41–60	Male	None	Cancer	Low		
41–60	Female	Schizophrenia	Cirrhosis	Low		
41–60	Male	None	Drowning	Low		

(Continued)

#### TABLE 1 | Continued

Age (year)	Gender	Clinicopathology	Cause of death	Pituitary mercury content	
41–60	Male	None	Drug OD	Low	
41–60	Male	Schizophrenia	Drug OD	Low	
41–60	Male	None	Trauma	Low	
41–60	Female	None	Trauma	Low	
41–60	Male	Schizophrenia	Unknown	Low	
41–60	Female	None	Drowning	High	
41–60	Female	None	Drowning	High	
41–60	Female	Bipolar	Drug OD	High	
41–60	Male	Obesity	Drug OD	High	
41–60	Male	MSA	Unknown	High	
41–60	Male	None	Suicide	None	
41–60	Male	None	Suicide	None	
61–80	Male	Depression	Suicide	Low	
61–80	Male	None	Suicide	Low	
61–80	Male	Alzheimer	Drowning	None	
61–80	Female	Alzheimer	Infection	None	
61–80	Female	Parkinson	Asphyxia	Low	
61–80	Male	Parkinson	Cardiovascular	Low	
61–80	Male	MSA	Choking	Low	
61–80	Male	Obesity	Trauma	Low	
61–80	Female	Parkinson	Cardiovascular	High	
61–80	Male	MSA	Choking	High	
61–80	Female	None	Drowning	High	
61–80	Male	None	Drowning	High	
61–80	Female	Parkinson	Infection	High	
61–80	Female	Parkinson	Trauma	High	
61–80	Female	None	Trauma	High	
61–80	Male	None	Trauma	High	
81–99	Female	None	Cardiovascular	None	
81–99	Female	Alzheimer	Cardiovascular	None	
81–99	Male	Dementia NOS	Cardiovascular	None	
81–99	Female	Lewy body disease	Infection	None	
81–99	Male	None	Trauma	None	
81–99	Female	None	Cardiovascular	Low	
81–99	Female	None	Cardiovascular	Low	
81–99	Male	None	Cardiovascular	Low	
81–99	Female	Alzheimer	Cardiovascular	Low	
81–99	Male	Parkinson	Infection	Low	
81–99	Male	Alzheimer	Trauma	Low	
81–99	Female	None	Cardiovascular	High	
81–99	Female	Parkinson	Cardiovascular	High	
81–99	Male	PSP	Cardiovascular	High	
81–99	Male	Lewy body disease	Cerebrovascular	0	
81–99	Female	Alzheimer	Infection	High	
		Alzheimer	Infection		

OD, overdose; MSA, multiple system atrophy; NOS, not otherwise specified; PSP, progressive supranuclear palsy; SUDEP, sudden unexpected death in epilepsy.

mercury as black grains (28). Autometallography is a sensitive photographic technique that can detect as few as 10 mercury sulfide/selenide molecules in a cell (29). Briefly, sections were

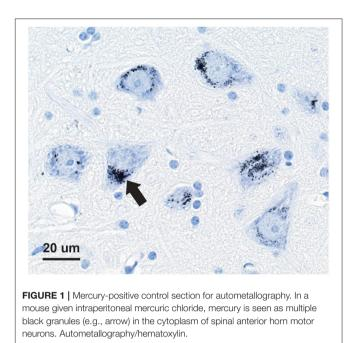

placed in physical developer containing 50% gum arabic, citrate buffer, hydroquinone, and silver nitrate at 26°C for 80 min in the dark then washed in 5% sodium thiosulphate to remove unbound silver. Sections were counterstained with mercuryfree hematoxylin and viewed with bright-field microscopy. Each staining run included a control section of mouse spinal cord where motor neuron cell bodies contained mercury (**Figure 1**) following an intraperitoneal injection of mercuric chloride (30). Sections were also stained with hematoxylin only to act as a control, and hematoxylin and eosin to assess histopathology. Of note, the semi-quantitative use of autometallography (modified to detect zinc) has been used previously in relation to endocrine studies of insulin and glucose levels (31).

#### Mercury Content of the Pituitary

The proportion of pituitary cells containing mercury was estimated by counting the number of cells containing mercury (defined as cells with two or more cytoplasmic autometallography grains) within a  $10 \times 10$  eyepiece grid viewed at a magnification of  $200 \times$ , covering an area of  $1 \times 1$  mm, which was stepped through the pituitary. Mercury content within the anterior pituitary was categorized as being "none" if no mercury-containing cells were seen, "low" if mercury was present in fewer than 30% of cells throughout the pituitary, and "high" if, in at least four regions, mercury was present in more than 30% of cells.

#### **Pituitary Hormone Immunostaining**

To find which particular hormone-producing pituitary cells contained mercury, after autometallography staining 11 pituitaries known to contain mercury were immunostained with mouse anti-human antibodies to growth hormone 1:2,000 (polyclonal, Dako), adrenocorticotropic hormone 1:250 (clone 02A3, Dako), thyroid stimulating hormone 1:100 (clone 42, Dako), prolactin 1:500 (polyclonal, Cell Marque), luteinising hormone 1:20,000 (polyclonal, Dako), and follicle stimulating hormone 1:200 (clone C10, Dako). Visualization was with Bond Polymer Refine Red Detection (Leica) so as not to obscure the black mercury grains. The proportion of each type of hormone-containing pituitary cell that contained mercury was graded into four categories as: none (0%), rare (1–5%), occasional (6–30%), and common (>30%).

### Laser Ablation-Inductively Coupled Plasma-Mass Spectrometry (LA-ICP-MS)

In addition to inorganic mercury, autometallography can stain inorganic silver, bismuth, and gold (28, 32). Therefore, to confirm that autometallography staining in pituitary cells was due to mercury, seven-micron paraffin sections of selected pituitaries, in which regional differences in autometallography staining were marked, were deparaffinised and subjected to LA-ICP-MS for mercury, silver, bismuth, and gold. In two pituitaries LA-ICP-MS was used to look for aluminum, cadmium and lead, as well as the above metals. An NWR193 excimer laser (Kenelec Scientific) was hyphenated to an Agilent Technologies 7700 ICP-MS fitted with "s" lenses for enhanced sensitivity, with argon used as the carrier gas. LA-ICP-MS conditions were optimized on NIST 612 Trace Element in Glass CRM and the sample was ablated with a  $55\,\mu\text{m}$  spot size and a scan speed of  $220\,\mu\text{m}$  s<sup>-1</sup> at a frequency of 20 Hz. The data were collated into a single image file using in-house developed software and visualized using FIJI. Limits of detection using LA-ICP-MS were estimated to be between 0.05 and 0.81  $\mu$ g g<sup>-1</sup> (33).

#### **Statistics**

GraphPad Prism 8 software was used for chi-square tests for trend to analyse the proportion of people with any mercury in their pituitary in relation to age. Significance was assessed at the 0.05 level.

# RESULTS

# **Mercury in Pituitary Cells**

Mercury-positive autometallography staining of pituitary cells was seen as multiple small round black grains of varying size within the cytoplasm (**Figure 2**). The distribution of mercurycontaining cells within the pituitary could be widespread or regional, often with preference for the lateral lobes. The percentage of pituitary samples in each mercury-content category (**Figure 3**) was 32% for no mercury, 38% for low mercury, and 30% for high mercury. No autometallography staining was seen in the posterior pituitary, no black grains were seen in sections stained with hematoxylin alone, and no incidental pathology was present in any of the pituitary samples.

# Proportion of People at Different Ages With Mercury in Their Pituitary Glands

Mercury (either low or high content) was seen in the anterior pituitary in 33% of people in the 2–20 years group (N = 9), 62% in the 21–40 years group (N = 26), 73% in the 41–60 years group (N

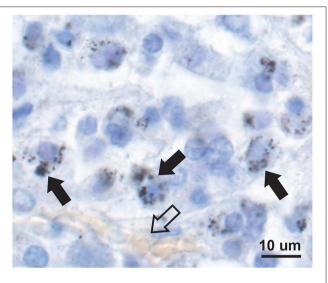

**FIGURE 2** | Mercury in anterior pituitary cells. Mercury is seen as multiple small black autometallography-stained foci of varying size within the pale cytoplasm of cells (e.g., solid arrows), surrounding the blue-stained nuclei. A small blood vessel with pale yellow erythrocytes is present (open arrow). Autometallography/hematoxylin.

= 26), 88% in the 61–80 years group (N = 16), and 71% of people in the 81–99 years group (N = 17) (**Figure 3**). The proportion of people with low-content pituitary mercury remained between 33 and 42% at all ages. The proportion of people with high-content mercury increased with increasing age, from 0% of people in the 2–20 years group to a peak of 50% of people in the 61–80 years group, followed by a fall to 35% of people in the 81–99 years group (**Figure 4**). The overall increase in the proportion of people on aging who had any mercury in their pituitaries was significant (chi-square trend for aging 4.5, p = 0.034). The youngest person to have pituitary mercury was aged 16 years.

The 32 females in the study had a greater proportion (78%) of mercury in their pituitaries than the 62 males (55%), probably because females were older on average (mean age 63 years, age range 2–99 years, SD 28 years) than males (mean age 47 years, age range 2–96 years, SD 23 years). The numbers of people with mercury in their pituitary cells did not appear to be markedly higher for any individual clinicopathological condition or cause of death (**Table 1**), though numbers in each diagnostic group within two-decade age ranges were too small for statistical comparisons.

# Combined Autometallography and Pituitary Hormone Immunostaining

The usual geographic predominance of the different pituitary hormone-containing cells was found in the 11 pituitaries studied with immunostaining, i.e., somatotrophs in the lateral lobes, corticotrophs in the central area, thyrotrophs in the central anterior area, lactotrophs in the posterolateral areas, and gonadotrophs widely dispersed. In the eight people with high-content pituitary mercury, the mercury was seen

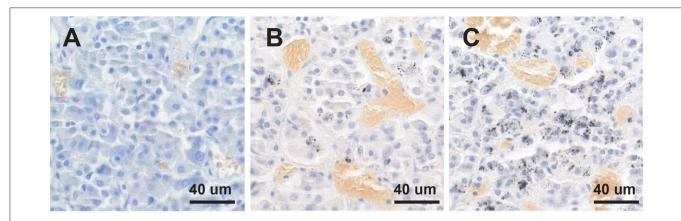

FIGURE 3 | No, low or high mercury content in the anterior pituitary. (A) No mercury (i.e., no autometallography staining) is present in this pituitary. (B) Low mercury content (autometallography grains in fewer than 30% of cells) of the pituitary is seen in this pituitary. (C) High mercury content (more than 30% of cells containing autometallography grains) is present in this pituitary. Numerous small blood vessels (with yellow-colored erythrocytes) are present in all pituitaries. Autometallography/hematoxylin.

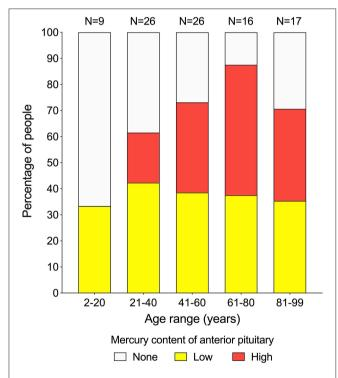

**FIGURE 4** Proportion of people at increasing ages with pituitaries containing mercury. Low-content mercury (yellow bars) is present in similar proportions of people (between 33 and 42%) over all age ranges. High-content mercury (red bars) starts appearing in the 21–40 years group, then increases with advancing age to reach a peak of 50% of people in the 61–80 years group, before dropping back in the final 81–99 years group. Numbers of people in each group are given above the bars.

in many growth hormone-immunostained somatotrophs (Figure 5), in occasional immunostained corticotrophs and thyrotrophs, in rare immunostained gonadotrophs, but not

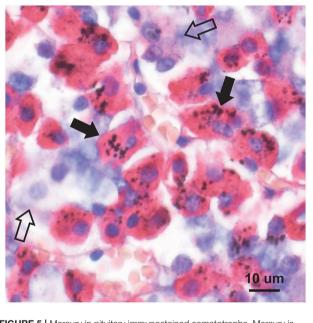

FIGURE 5 | Mercury in pituitary immunostained somatotrophs. Mercury is seen as clusters of round black grains in the red-immunostained cytoplasm of somatotrophs (e.g., closed arrows). Cells not containing growth hormone (e.g., open arrows) do not contain mercury. Autometallography/hematoxylin combined with growth hormone immunostaining.

in immunostained lactotrophs (**Table 2**). In the three people with low-content pituitary mercury, the mercury was seen in occasional somatotrophs, in rare corticotrophs, but not in thyrotrophs, gonadotrophs, or lactotrophs. The intensity of immunostaining was similar in cells with and without mercury, indicating that the autometallography process itself did not interfere with the immunostaining.

Age (year)	Pituitary mercury content	GH	ACTH	TSH	LH	FSH	PROL
30	High	+++	+	+	+	0	0
44	High	+ + +	+	0	+	+	0
46	High	+ + +	+	+	0	0	0
48	High	+ + +	++	+	0	0	0
49	High	+ + +	+	0	0	0	0
59	High	+ + +	+	0	0	0	0
72	High	+ + +	++	+	+	0	0
95	High	+ + +	++	0	0	0	0
29	Low	++	0	0	0	0	0
36	Low	++	+	0	0	0	0
38	Low	++	0	0	0	0	0

TABLE 2 | Proportion of pituitary hormone-immunostained cells containing mercury.

0, 0% (none); +, 1–5% (rare); ++, 6–30% (occasional); +++, >30% (common).

#### Correlation of Autometallography With Laser Ablation-Inductively Coupled Plasma-Mass Spectrometry (LA-ICP-MS)

LA-ICP-MS of the pituitaries of a 16 years-old male with lowcontent autometallography mercury, and a 75 years-old male and a 44 years-old female both with high-content autometallography mercury, confirmed that autometallography staining in different regions of the pituitary was due to the presence of mercury (**Figure 6**). No significant amounts of the other metals that can be detected with autometallography, i.e., inorganic silver, bismuth, and gold, were seen on LA-ICP-MS. No LA-ICP-MS mercury was found in a 78 years-old woman with no autometallography staining of the pituitary. No significant accumulation of pituitary aluminum, cadmium, or lead was seen.

#### DISCUSSION

Key findings of this study were that mercury accumulates over time in human pituitary cells, and that the cells that predominantly contain mercury are the growth hormonecontaining somatotrophs. Up to fifty percent of older adults have pituitaries with a high content of mercury, which is approximately the same proportion of older adults who have reduced secretion of growth hormone (3). These findings indicate that mercury is a candidate for an environmental toxin that causes the reduced growth hormone levels of the somatopause.

The major physical forms of mercury are mercury vapor, methylmercury, and mercuric ions, the latter being the proximate toxic intracellular form of the metal (34). Exposure to all these three forms of mercury results in detectable levels of mercury in the pituitary (16, 27, 35). Humans are usually exposed to mercury either as methylmercury from eating mercurycontaining fish, or mercury vapor from occupational exposures or dental amalgam restorations.

The reason somatotrophs preferentially take up mercury is not clear. The pituitary may be predisposed to taking up circulating toxins such as mercury because of its rich blood supply, and because, unlike the brain, it does not have endothelial tight junctions to prevent the entry of these metals. Mercury vapor crosses cell membranes readily and is oxidized to ionic mercury by the intracellular catalase-hydrogen peroxide pathway, so that cells rich in these enzymes are more likely to trap mercuric ions within the cell (34). Methylmercury crosses cell membranes and is then slowly demethylated in the cell into mercuric ions. Mercury is transported actively into cells of the kidney, liver, intestine, and placenta (36), and somatotrophs may have similar as-yet unknown active transport mechanisms for mercury. Corticotrophs, thyrotrophs, and gonadotrophs in our study that occasionally contained mercury are cells known to co-express growth hormone (37), so the presence of some growth hormone in a cell may be a clue that it is susceptible to the entry of mercury.

Mercury damages cells via the generation of oxygen radicals, binding to membranous organelles such as mitochondria, sulfhydryl-containing proteins, binding promoting to autoimmunity, and causing genetic or epigenetic changes (18, 38). The extensive immunostaining of growth hormone in cells that contained large amount of mercury indicate that growth hormone production in these somatotrophs appears intact, so a deleterious effect of mercury on growth hormone secretion, rather than production, appears likely. Lysosomes store intracellular toxicants such as mercury, and mercury is located within lysosomes in the pituitary cells of rats exposed to mercury as seen on electron microscopy (16, 35, 39). The distribution of mercury in our human pituitary cells suggests that mercury is also within lysosomes, though this could not be confirmed using electron microscopy because of the method of tissue processing. Mercury accumulation in rodent somatotrophs causes vacuolation of lysosomes, indicating disruption to their structure (16). A build-up of mercury within lysosomes could disturb their many functions, which, as well as autophagy, include cell signaling and metabolic roles (40). Although lysosomal damage seems a likely cause of decreased growth hormone secretion in mercury-containing somatotrophs, mercury also binds to pituitary cell secretory granules (16, 35, 39), another way in which mercury could inhibit growth hormone secretion.

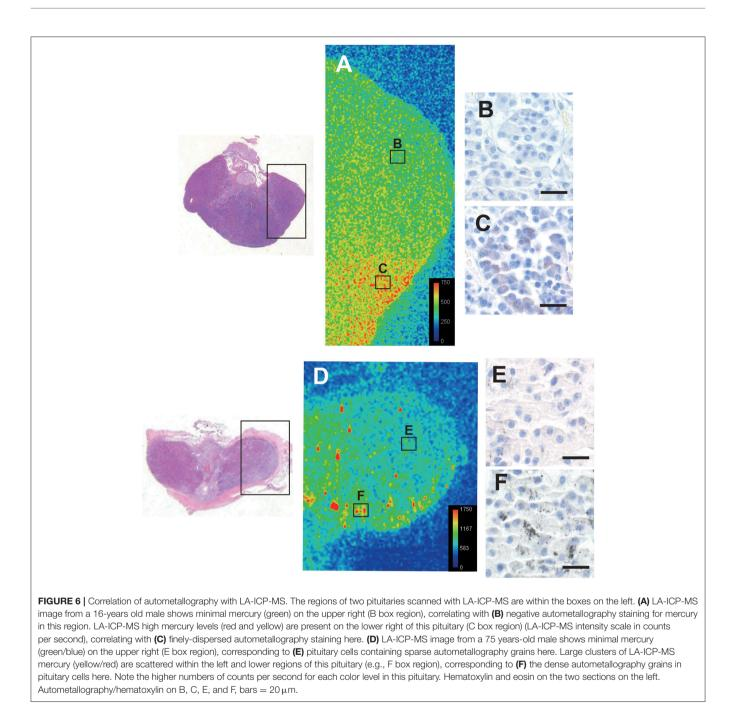

The physiological effects of mercury on human growth hormone secretion is not yet known. A variety of pituitary hormones have been measured in different groups of people occupationally exposed to mercury (41), but none of these included growth hormone levels, probably because of the challenges in analyzing the diurnal and nocturnal fluctuations in growth hormone secretion (3). Analyses of growth hormone secretion in experimental animals exposed to mercury may cast light on this issue.

Growth hormone causes an increase in lean body mass and a decrease in adipose mass, and visceral adiposity is a key feature

of the somatopause (42). The amount of visceral adipose tissue is associated with blood mercury concentration (43), but the reason for this is not known. Our findings suggest the link could be mercury in somatotrophs decreasing the secretion of growth hormone, with consequent re-partitioning of adipose tissue to the visceral compartment.

The increase in the proportion of people with high-content pituitary mercury peaked in the 61–80 years group, but then fell back in the oldest 81–99 years group. We found a similar decrease in the proportion of people who had toxic metals in their locus ceruleus in the oldest age group (44). These findings

could be due to a "survivor" effect, in which people who live to advanced ages are less likely to have been exposed to high levels of environmental toxins, with consequent deleterious effects on health. This survivor effect has been suggested to be a reason for the reduced incidence in advanced age of Alzheimer disease, Parkinson disease, and amyotrophic lateral sclerosis, disorders that have been associated with exposure to toxic metals, as well as for the plateau of mortality in later life (44).

This study has several limitations (1) This was a retrospective study of pituitaries sampled at coronial autopsy, so we do not have details of possible mercury exposure during life, e.g., frequency and type of fish consumption, numbers of occlusal amalgam restorations, and lifetime occupations. (2) It is difficult to obtain enough human pituitary autopsy samples, together with detailed clinical data and biochemical analyses of growth hormone secretion, to allow a comprehensive examination of the effects of mercury on growth hormone levels throughout life. Ideally, an ambulant population in whom pituitary mercury could be estimated by a future non-invasive technique, and in whom growth hormone levels could be measured, would be studied. (3) Pituitaries were not sampled at the same horizontal level, and mercury distribution in pituitaries was often patchy, so no formal quantification of total numbers of pituitary cells containing mercury was attempted. (4) LA-ICP-MS was unable to be undertaken on all pituitaries, so we cannot say with certainty that autometallography demonstrated mercury in all individuals. However, a previous study using LA-ICP-MS indicated that autometallography in human tissue most likely shows the presence of mercury (44). (5) The youngest age at which pituitary mercury was found in our study was 16 years, but we were not able to accurately determine at what age pituitary mercury first starts to appear, since numbers in the 2-20 years group were relatively small, and the three people with pituitary mercury were all in the second decade of life. (6) Autometallography demonstrates inorganic mercury that is bound to sulfides and selenides, but not organic mercury. However, inorganic mercury is considered to be the proximate toxic form of the metal in tissues (34) and is therefore the most important type to measure. (7) Post mortem intervals are seldom able to be determined accurately in coronial autopsies. We did not therefore attempt to detect types of cell damage or death, such as apoptosis or free radical generation, that have been described in mercury toxicity. However, these mechanisms could be sought in rodent models since mercury accumulation in the rat pituitary is well described (16).

#### REFERENCES

- Carlson HE, Gillin JC, Gorden P, Snyder F. Abscence of sleep-related growth hormone peaks in aged normal subjects and in acromegaly. *J Clin Endocrinol Metab.* (1972) 34:1102–5. doi: 10.1210/jcem-34-6-1102
- 2. Finkelstein JW, Roffwarg HP, Boyar RM, Kream J, Hellman L. Agerelated change in the twenty-four-hour spontaneous secretion of growth

In conclusion, we propose that mercury in pituitary somatotrophs plays a part in the age-related decline of growth hormone that is found in many people. The amount of mercury in the atmosphere is increasing steadily, due mostly to the burning of fossil fuels (45), and this mercury enters the global atmosphere-water-soil cycle. Therefore, if mercury exposure does cause decreased growth hormone secretion, the numbers of people suffering from effects of the somatopause can be expected to increase in future years. Although there is as yet no unequivocal link between mercury in the somatopause, it would seem prudent to limit consumption of high-mercury predatory fish such as shark and swordfish, maintain strict workplace protections against mercury exposure, consider alternatives to the placement of mercury-containing amalgam fillings, and ensure that the diet contains enough selenium to help counteract any toxic effects of mercury (46).

### DATA AVAILABILITY

All datasets generated for this study are included in the manuscript and/or the supplementary files.

# ETHICS STATEMENT

The study was approved by the Human Research Committee, Sydney Local Health District RPAH Zone, and by the Office of the New South Wales Coroner. The institutional review board waived the need for written informed consent from relatives of individuals studied since this was a de-identified retrospective study of autopsy tissue.

# **AUTHOR CONTRIBUTIONS**

RP conceived and planned the study and drafted the manuscript. RP, SK, DB, and PD performed the experiments and analyzed the data. All authors revised and approved the article.

#### FUNDING

RP is supported by the Aimee Stacy Memorial and Ignacy Burnett bequests. DB is supported by an Australian Research Council Discovery Early Career Researcher Award DE180100194. PD is supported by Australian Research Council Discovery Project Grants DP170100036 and DP190102361. Mr. Ki Lam performed the immunostaining in the Department of Tissue Pathology and Diagnostic Oncology, Royal Prince Alfred Hospital, Sydney.

hormone. J Clin Endocrinol Metab. (1972) 35:665–70. doi: 10.1210/jcem-35-5-665

- Rudman D, Kutner MH, Rogers CM, Lubin MF, Fleming GA, Bain RP. Impaired growth hormone secretion in the adult population: relation to age and adiposity. J Clin Invest. (1981) 67:1361–9. doi: 10.1172/JCI110164
- Rudman D, Feller AG, Nagraj HS, Gergans GA, Lalitha PY, Goldberg AF, et al. Effects of human growth hormone in men over 60 years old. N Engl J Med. (1990) 323:1–6. doi: 10.1056/NEJM199007053230101

- Iranmanesh A, Lizarralde G, Veldhuis JD. Age and relative adiposity are specific negative determinants of the frequency and amplitude of growth hormone (GH) secretory bursts and the half-life of endogenous GH in healthy men. J Clin Endocrinol Metab. (1991) 73:1081–8. doi: 10.1210/jcem-73-5-1081
- Veldhuis JD, Liem AY, South S, Weltman A, Weltman J, Clemmons DA, et al. Differential impact of age, sex steroid hormones, and obesity on basal versus pulsatile growth hormone secretion in men as assessed in an ultrasensitive chemiluminescence assay. *J Clin Endocrinol Metab.* (1995) 80:3209–22. doi: 10.1210/jcem.80.11.7593428
- Veldhuis JD, Iranmanesh A, Lizarralde G, Urban RJ. Combined deficits in the somatotropic and gonadotropic axes in healthy aging men: an appraisal of neuroendocrine mechanisms by deconvolution analysis. *Neurobiol Aging*. (1994) 15:509–17. doi: 10.1016/0197-4580(94)90089-2
- Giustina A, Veldhuis JD. Pathophysiology of the neuroregulation of growth hormone secretion in experimental animals and the human. *Endocr Rev.* (1998) 19:717–97. doi: 10.1210/er.19.6.717
- Rudman D. Growth hormone, body composition, and aging. J Am Geriatr Soc. (1985) 33:800–7. doi: 10.1111/j.1532-5415.1985.tb0 4195.x
- Carroll PV, Christ ER, Bengtsson BA, Carlsson L, Christiansen JS, Clemmons D, et al. Growth hormone deficiency in adulthood and the effects of growth hormone replacement: a review. Growth Hormone Research Society Scientific Committee. J Clin Endocrinol Metab. (1998) 83:382–95. doi: 10.1210/jcem.83.2.4594
- Molitch ME, Clemmons DR, Malozowski S, Merriam GR, Vance ML. Evaluation and treatment of adult growth hormone deficiency: an Endocrine Society clinical practice guideline. *J Clin Endocrinol Metab.* (2011) 96:1587– 609. doi: 10.1210/jc.2011-0179
- Sattler FR. Growth hormone in the aging male. Best Pract Res Clin Endocrinol Metab. (2013) 27:541–55. doi: 10.1016/j.beem.2013. 05.003
- Sonksen P. Idiopathic growth hormone deficiency in adults, Ben Johnson and the somatopause. J Clin Endocrinol Metab. (2013) 98:2270–3. doi: 10.1210/jc.2013-2025
- Bartke A, Darcy J. GH and ageing: pitfalls and new insights. Best Pract Res Clin Endocrinol Metab. (2017) 31:113-25. doi: 10.1016/j.beem.2017. 02.005
- Grimberg A, Allen DB. Growth hormone treatment for growth hormone deficiency and idiopathic short stature: new guidelines shaped by the presence and absence of evidence. *Curr Opin Pediatr.* (2017) 29:466–71. doi: 10.1097/MOP.000000000 000505
- Moller-Madsen B, Thorlacius-Ussing O. Accumulation of mercury in the anterior pituitary of rats following oral or intraperitoneal administration of methyl mercury. *Virchows Arch B Cell Pathol Incl Mol Pathol.* (1986) 51:303–11. doi: 10.1007/BF028 99039
- Danscher G, Horsted-Bindslev P, Rungby J. Traces of mercury in organs from primates with amalgam fillings. *Exp Mol Pathol.* (1990) 52:291–9. doi: 10.1016/0014-4800(90)90070-T
- Rice KM, Walker EM Jr., Wu M, Gillette C, Blough ER. Environmental mercury and its toxic effects. J Prev Med Public Health. (2014) 47:74–83. doi: 10.3961/jpmph.2014.47.2.74
- Ahlmark A. Poisoning by methyl mercury compounds. Br J Ind Med. (1948) 5:117–9. doi: 10.1136/oem.5.3.117
- Kosta L, Byrne AR, Zelenko V. Correlation between selenium and mercury in man following exposure to inorganic mercury. *Nature*. (1975) 254:238–9. doi: 10.1038/254238a0
- 21. Nylander M. Mercury in pituitary glands of dentists. *Lancet.* (1986) 1:442. doi: 10.1016/S0140-6736(86)92395-0
- Nylander M, Weiner J. Mercury and selenium concentrations and their interrelations in organs from dental staff and the general population. *Br J Ind Med.* (1991) 48:729–34. doi: 10.1136/oem.48.11.729
- Cornett CR, Ehmann WD, Wekstein DR, Markesbery WR. Trace elements in Alzheimer's disease pituitary glands. *Biol Trace Elem Res.* (1998) 62:107–14. doi: 10.1007/BF02820026

- Nylander M, Friberg L, Eggleston D, Bjorkman L. Mercury accumulation in tissues from dental staff and controls in relation to exposure. *Swed Dent J.* (1989) 13:235–43.
- Weiner JA, Nylander M. The relationship between mercury concentration in human organs and different predictor variables. *Sci Total Environ.* (1993) 138:101–15. doi: 10.1016/0048-9697(93)9 0408-X
- 26. Guzzi G, Grandi M, Cattaneo C, Calza S, Minoia C, Ronchi A, et al. Dental amalgam and mercury levels in autopsy tissues: food for thought. Am J Forensic Med Pathol. (2006) 27:42–5. doi: 10.1097/01.paf.0000201177.62921.c8
- 27. Bjorkman L, Lundekvam BF, Laegreid T, Bertelsen BI, Morild I, Lilleng P, et al. Mercury in human brain, blood, muscle and toenails in relation to exposure: an autopsy study. *Environ Health*. (2007) 6:30. doi: 10.1186/1476-06 9X-6-30
- Danscher G, Stoltenberg M, Juhl S. How to detect gold, silver and mercury in human brain and other tissues by autometallographic silver amplification. *Neuropathol Appl Neurobiol.* (1994) 20:454–67. doi: 10.1111/j.1365-2990.1994.tb0 0996.x
- Danscher G, Rungby J. Differentiation of histochemically visualized mercury and silver. *Histochem J.* (1986) 18:109–14. doi: 10.1007/BF016 75364
- Pamphlett R, Png FY. Shrinkage of motor axons following systemic exposure to inorganic mercury. J Neuropathol Exp Neurol. (1998) 57:360–6. doi: 10.1097/00005072-199804000-00009
- Sondergaard LG, Brock B, Stoltenberg M, Flyvbjerg A, Schmitz O, Smidt K, et al. Zinc fluxes during acute and chronic exposure of INS-1E cells to increasing glucose levels. *Horm Metab Res.* (2005) 37:133–9. doi: 10.1055/s-2005-8 61290
- Danscher G, Stoltenberg M, Kemp K, Pamphlett R. Bismuth autometallography: protocol, specificity, and differentiation. J Histochem Cytochem. (2000) 48:1503–10. doi: 10.1177/0022155400048 01107
- Nunes MA, Voss M, Corazza G, Flores EM, Dressler VL. External calibration strategy for trace element quantification in botanical samples by LA-ICP-MS using filter paper. *Anal Chim Acta.* (2016) 905:51–7. doi: 10.1016/j.aca.2015.11.049
- 34. Clarkson TW. The toxicology of mercury. Crit Rev Clin Lab Sci. (1997) 34:369–403. doi: 10.3109/104083697089 98098
- Thorlacius-Ussing O, Moller-Madsen B, Danscher G. Intracellular accumulation of mercury in the anterior pituitary of rats exposed to mercuric chloride. *Exp Mol Pathol.* (1985) 42:278–86. doi: 10.1016/0014-4800(85) 90034-6
- Bridges CC, Zalups RK. Mechanisms involved in the transport of mercuric ions in target tissues. *Arch Toxicol.* (2017) 91:63–81. doi: 10.1007/s00204-016-1803-y
- Mitrofanova LB, Konovalov PV, Krylova JS, Polyakova VO, Kvetnoy IM. Plurihormonal cells of normal anterior pituitary: facts and conclusions. *Oncotarget.* (2017) 8:29282–99. doi: 10.18632/oncotarget. 16502
- Bernhoft RA. Mercury toxicity and treatment: a review of the literature. *J Environ Public Health.* (2012) 2012:460508. doi: 10.1155/2012/ 460508
- Thorlacius-Ussing O, Moller Graabaek P. Simultaneous ultrastructural demonstration of heavy metals (silver, mercury) and acid phosphatase. *Histochem J.* (1986) 18:639–46. doi: 10.1007/BF016 75299
- Lawrence RE, Zoncu R. The lysosome as a cellular centre for signalling, metabolism and quality control. *Nat Cell Biol.* (2019) 21:133–42. doi: 10.1038/s41556-018-0244-7
- Zhu X, Kusaka Y, Sato K, Zhang Q. The endocrine disruptive effects of mercury. *Environ Health Prev Med.* (2000) 4:174–83. doi: 10.1007/BF02931255

- Rudman D, Feller AG, Cohn L, Shetty KR, Rudman IW, Draper MW. Effects of human growth hormone on body composition in elderly men. *Horm Res.* (1991) 36(Suppl. 1):73–81. doi: 10.1159/0001 82193
- Park JS, Ha KH, He K, Kim DJ. Association between blood mercury level and visceral adiposity in adults. *Diabetes Metab J.* (2017) 41:113–20. doi: 10.4093/dmj.2017. 41.2.113
- 44. Pamphlett R, Bishop DP, Kum Jew S, Doble PA. Age-related accumulation of toxic metals in the human locus ceruleus. *PLoS ONE.* (2018) 13:e0203627. doi: 10.1371/journal.pone.02 03627
- Streets DG, Devane MK, Lu Z, Bond TC, Sunderland EM, Jacob DJ. All-time releases of mercury to the atmosphere from human activities. *Environ Sci Technol.* (2011) 45:10485–91. doi: 10.1021/es202765m

 Ralston NV, Raymond LJ. Dietary selenium's protective effects against methylmercury toxicity. *Toxicology*. (2010) 278:112–23. doi: 10.1016/j.tox.2010.06.004

**Conflict of Interest Statement:** The authors declare that the research was conducted in the absence of any commercial or financial relationships that could be construed as a potential conflict of interest.

Copyright © 2019 Pamphlett, Kum Jew, Doble and Bishop. This is an open-access article distributed under the terms of the Creative Commons Attribution License (CC BY). The use, distribution or reproduction in other forums is permitted, provided the original author(s) and the copyright owner(s) are credited and that the original publication in this journal is cited, in accordance with accepted academic practice. No use, distribution or reproduction is permitted which does not comply with these terms.