REVIEW

Cardiac tumors: echo assessment

Rekha Mankad MD and Joerg Herrmann MD

Department of Cardiovascular Diseases, Mayo Clinic, Rochester, Minnesota, USA

Abstract

Cardiac tumors are exceedingly rare (0.001–0.03% in most autopsy series). They can be present anywhere within the heart and can be attached to any surface or be embedded in the myocardium or pericardial space. Signs and symptoms are nonspecific and highly variable related to the localization, size and composition of the cardiac mass. Echocardiography, typically performed for another indication, may be the first imaging modality alerting the clinician to the presence of a cardiac mass. Although echocardiography cannot give the histopathology, certain imaging features and adjunctive tools such as contrast imaging may aid in the differential diagnosis as do the adjunctive clinical data and the following principles: (1) thrombus or vegetations are the most likely etiology, (2) cardiac tumors are mostly secondary and (3) primary cardiac tumors are mostly benign. Although the finding of a cardiac mass on echocardiography may generate confusion, a stepwise approach may serve well practically. Herein, we will review such an approach and the role of echocardiography in the assessment of cardiac masses. Correspondence should be addressed to J Herrmann **Email** herrmann.joerg@mayo.edu

Key Words

- ventricular mass
- atrial mass
- cancer
- echocardiography

Introduction

Cardiac masses have captured the attention since the beginning of echocardiography. A key reason lies in the fact that the overall prevalence of primary cardiac tumors is exceedingly rare, less than 0.1% in large autopsy series (1, 2). Accordingly, most cardiac tumors are found incidentally during routine cardiac imaging. Most commonly, as widely available and applicable, echocardiography is the imaging technique of choice. It can delineate multiple cardiac structures and characteristics of a mass such as its mobility, attachment and potential hemodynamic consequences. It also allows for serial imaging over time without the need for radiation, iodine or gadolinium contrast agents.

However, echo contrast agents are useful to confirm the presence of an intracardiac mass and to characterize it further by virtue of the extent of contrast enhancement, which is a marker of vascularity (Fig. 1). Accordingly, malignant and highly vascular tumors demonstrate hyper-enhancement with contrast, whereas thrombi do not appear to enhance at all; myxomas tend to be partially enhanced (3, 4). Attachment of a mass to an area of abnormal wall motion, typically akinesis or dyskinesis, makes the diagnosis of thrombus more likely than that of a tumor. Similarly, a valvular mass should raise greater concerns in a thrombotic (sterile) or infectious vegetation than a benign or malignant mass.

Transesophageal echocardiography (TEE), commonly used when a valvular lesion is suspected, may also become necessary to better characterize a cardiac tumor in terms of size, morphology, attachment site, extension and hemodynamic affects. However, not infrequently, this role is taken by cardiac magnetic resonance imaging (MRI) or cardiac computed tomography (CT). Echocardiography has a narrower field of view than MRI or CT in general and can be limited further by poor acoustic windows. Artifacts can be mistaken for true pathology, and echocardiography is unable to give a definite tissue histology, which is a general limitation.

The use of 3-dimensional (3-D) echocardiography is the newest approach in the assessment of intracardiac



© 2016 The authors

R Mankad and J Herrmann

echoresearch

ID: 16-0035; December 2016 DOI: 10.1530/ERP-16-0035

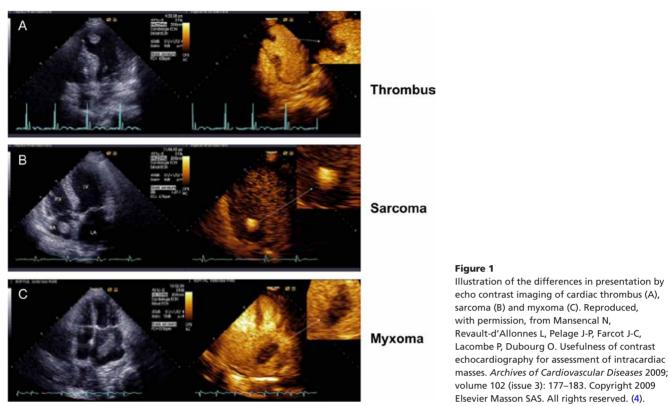

masses. Three-dimensional echocardiography allows for a volumetric assessment of a mass over a linear measurement as it is obtained with 2-dimensional imaging. With the cropping techniques available with 3D, various aspects of the mass can be better visualized including point of attachment, homogenity, vascularity, and calcification (5).

The symptoms a cardiac tumor causes are usually related to its cardiac location, although some may produce systemic complaints. Embolic phenomena are an example of the latter and may be the clinical first presentation

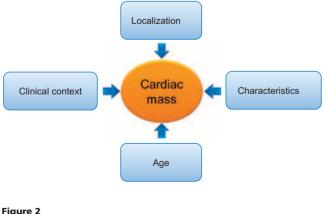

Conceptual initial approach to evaluate a cardiac mass.

of the tumor. Most commonly, these are noted in the systemic circulation as tumors on the left side of the heart are associated with a greater risk of embolization (e.g. myxoma), but tumor embolism into the pulmonary circulation has been described as well (e.g. lymphoma) (6, 7). Hemodynamically, tumors reduce cardiac output (stroke volume) y causing intra-cavity obstruction or valvular dysfunction. Malignant tumors may invade the myocardium and pericardiam resulting in arrhythmias, heart failure and pericardial effusions. Sudden death may also occur, and although infrequent, it can unfortunately be the initial and final manifestation of the tumor (8). In general, early identification of a cardiac tumor is ideal for treatment considerations and prognosis.

In clinical practice, whenever a cardiac mass is encountered on echocardiography, a pragmatic approach is to focus on the location first, and then on the imaging characteristics and subsequently the clinical context and presentation to reach the correct conclusions (Fig. 2). For instance, a mass on the aortic valve, pedunculated with sea anemone appearance in an asymptomatic adult patient most likely represents a fibroelastoma. A 'site differential' is provided in Fig. 3, and details of the specific entities by type of cardiac tumor will be provided in the following sections with particular attention given to the echocardiographic imaging characteristics (1, 9, 10).

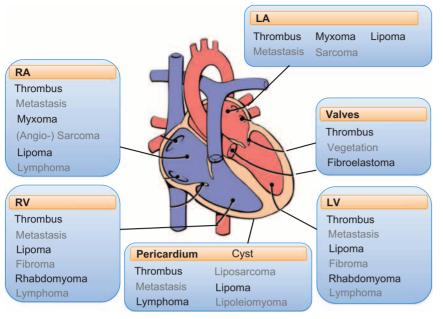

Figure 3 Outline o

Outline of the distribution of subtypes of cardiac masses by anatomic location. Reprinted from *Journal of the American Society of Echocardiography*, Vol 13 issue 12, Dujardin KS, Click RL & Oh TK, The role of intraoperative transesophageal echocardiography in patients undergoing cardiac mass removal, Pages 1080–1083, Copyright (2000), with permission from Elsevier. (61).

Benign primary cardiac tumors

The majority of primary cardiac tumors are benign in nature (11, 12, 13). Of these benign cardiac tumors, cardiac myxomas by far are the most common entities in adults and rhabdomyomas in the pediatric population.

Myxoma

Cardiac myxomas are the most common primary cardiac tumor in adults, typically presenting between

the ages of 30 and 60 years and more commonly in women (14, 15, 16). The majority (75–80%) are located within the left atrium, characteristically originating from the mid-portion of the atrial septum by a narrow stalk; 15–20% originate within the right atrium (Fig. 4) (17). It is exceedingly rare to find a myxoma on the cardiac valves or within the left or right ventricle (Fig. 5) (18).

On echocardiogram, a myxoma presents as a heterogeneous mobile mass with one of the two basic appearances (Figs 4 and 5). Polypoid myxomas are larger with a smooth surface and a rough core including

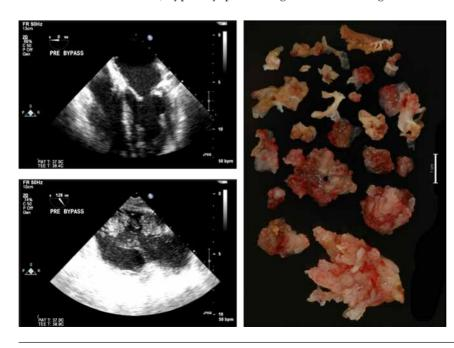

Figure 4

Atrial myxoma diagnosed in a 69-year-old female presenting with recurrent stroke, history of paroxysmal atrial fibrillation, on therapeutic doses of warfarin. Typical echocardiography images and their surgical pathology correlate on the left- and right-sided panels.

ID: 16-0035; December 2016 DOI: 10.1530/ERP-16-0035

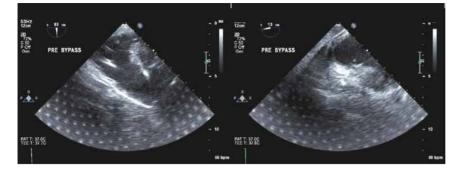

lucencies and cystic areas due to hemorrhage and necrosis. Papillary myxomas tend to be smaller and have a stretched appearance with multiple villi. The latter subtype is associated with embolic phenomena, whereas the former subtype tends to obstruct the blood flow with possible heart failure symptoms (19). These cardiovascular symptoms are seen more frequently than the embolic phenomena (16). Patients with myxomas may report constitutional symptoms, such as fever and weight loss, and these patients tend to exhibit laboratory abnormalities such as anemia and elevations in inflammatory markers (16, 17).

There are a few myxoma syndromes in which a genetic disorder is present, resulting in multiple tumors. The Carney complex is one such syndrome, inherited in an autosomal dominant pattern, in which atrial and noncardiac myxomas, schwannomas and various endocrine tumors are present, along with various skin pigmentation abnormalities (20). The myxomas in this syndrome occur at an earlier age and tend to recur more frequently (21). Screening first-degree relatives with

Figure 5 Right ventricular myxoma diagnosed in a 79-year-old woman who presented with nonexertional chest pain that was worse when supine. Remote history of breast cancer treated with radiation to the left chest.

echocardiography is appropriate when a familial myxoma syndrome is identified.

The diagnosis of an atrial myxoma warrants resection due to the risk of embolization, cardiovascular complications and sudden death. Surgical resection is associated with a low operative mortality and good long-term outcome (22, 23, 24). A small percentage of patients (up to 5%), typically those with a family history, smaller tumors or ventricular locations, are at risk of recurrent or new myxomas, which underscores the importance of serial follow-up (16, 24, 25).

Papillary fibroelastoma

Papillary fibroelastomas (PFE) rank third in the prevalence of benign cardiac tumors in adults based on autopsy series (26) but may be more common based on echocardiographic studies and referral patterns (27). PFE can arise from any endocardial surface with a highly mobile stalk and are singular more often than multiple.

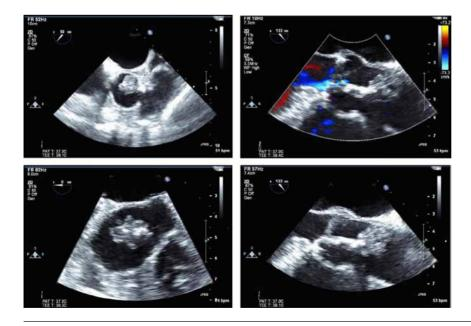

Figure 6

Multiple frames of a fibroelastoma diagnosed in an 84-year-old woman who underwent echocardiography because of a heart murmur and a history of dizziness and imbalance but no strokes or TIAs.

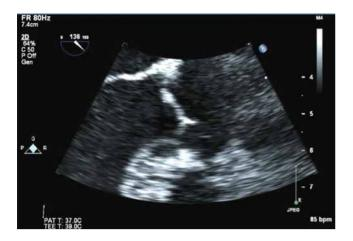

Figure 7

TEE image of a Lambl's in a 70-year-old male who presented with dysarthria and mild left-sided weakness, which resolved within an hour.

They are most commonly on the valves, primarily the aortic valve followed by the mitral valve, mainly in the downstream side, and most commonly 2 to 40 mm in size. Larger PFEs are seen when they occur on the right-sided valves.

Echocardiographic features of a PFE are small size, with independent motion and attachment to an endocardial surface (Fig. 6). Especially on TEE, the borders appear stippled or shimmering, which is due to the vibration at the tumor-blood interface due to the finger-like projections (28). The latter has been likened to a 'sea anemone' due to the frond-like arms attached to a central pedicle, best seen when the tumor is viewed under water. Distinguishing a PFE from a Lambl's excrescence may be difficult, but the latter is typically smaller and more linear (Fig. 7). TEE detects more PFEs than transthoracic echocardiography due to the typical small size of these tumors, thus reinforcing the role of TEE in the evaluation of an embolic event (27).

A significant association is seen between a clinically diagnosed PFE and a thromboembolic event (27, 29, 30). Either the tumor itself or thrombi that have formed on the tumor embolize, most commonly causing a transient ischemic attack or stroke (29, 30). These tumors are more common in women and older patients (27, 29, 30). Although these tumors arise from the valvular endocardium, valvular dysfunction is rare (28).

Surgical excision is recommended for larger $(\geq 1 \text{ cm})$, left-sided PFEs in patients who are deemed appropriate surgical candidates (young age, low surgical risk) or at the time of cardiac surgery for another cardiovascular condition (31). Right-sided PFEs should be removed only if large or mobile and associated with hemodynamically significant obstruction or risk of embolism such as can be seen with a patent foramen ovale with right-to-left shunting. Excision dramatically decreases the risk of stroke from a PFE (27). This approach may be prudent even for the incidental finding of a PFE in an asymptomatic patient unless they are small, without a stalk and thus non-mobile. In this case, and if surgery is not undertaken due to patient preference or high surgical risk, treatment with antiplatelet agents is recommendable despite limited supporting data (27).

Rhabdomyoma

Rhabdomyomas are the most common primary cardiac tumor in children, typically appearing before the first year. The majority are associated with tuberous sclerosis (32) and tend to be multiple. Rarely are these tumors

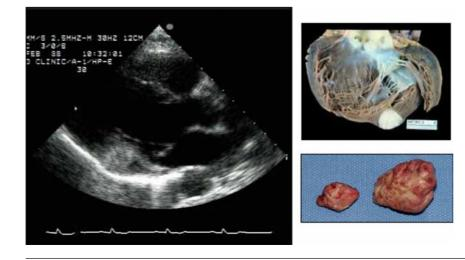

Figure 8 Echocardiographic images of a fibroma of a 47-year-old female with recent episode of chest pain and a history of possible tuberous sclerosis.

ID: 16-0035; December 2016 DOI: 10.1530/ERP-16-0035

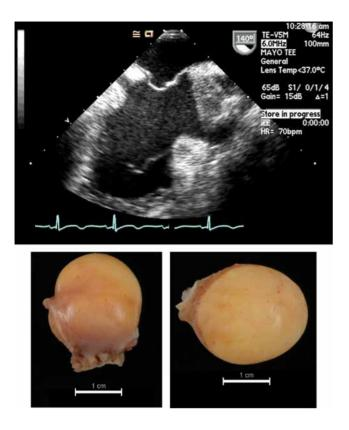

Figure 9

Lipoma diagnosed in a 47-year-old female presenting with chest pain and history of possible tuberous sclerosis. The echocardiographic image and its surgical specimen and cut section are presented in the top and the bottom left and right panel, respectively. seen in adults. The rhabdomyomas are usually seen on the ventricular walls (left ventricle or ventricular septum) or on the atrioventricular valves. On the echocardiogram, they may appear as small, well-circumscribed (multiple) nodules or a pedunculated mass in a cardiac cavity. Myocardial embedding is possible, emerging as a lobulated, homogeneous and hyperechogenic mass (often brighter than the surrounding myocardium). Extensive growth and shrinkage are seen, and most of these tumors regress spontaneously (33). Thus, serial echocardiographic follow-up is key and often sufficient. Resection may be required if the cardiac mass causes obstructive symptoms or arrhythmias (33, 34).

Fibroma

Cardiac fibromas are rare, though still the second most common benign cardiac tumor in the pediatric population (35). On the echocardiogram, they usually appear as a distinct, well-demarcated, non-contractile and solid, highly echogenic mass within the myocardium; calcification is possible (Fig. 8). The most common locations are the left ventricular free wall, anterior free wall or ventricular septum. Extension into the cavity is not infrequent, which can lead to obstruction and heart failure symptoms. Otherwise, the myocardial location can lead to arrhythmias. These tumors do not spontaneously

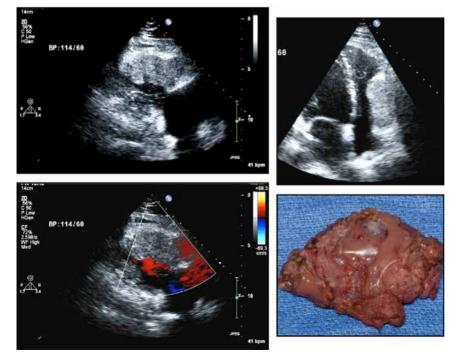

Figure 10

Hemangioma found accidentally in a 46-year-old male presenting with palpitations. The two upper panel images illustrate the echocardiographic presentation, the left lower panel illustrates the color Doppler mode indicating vascularity; the corresponding surgical specimen is presented in the lower right panel.

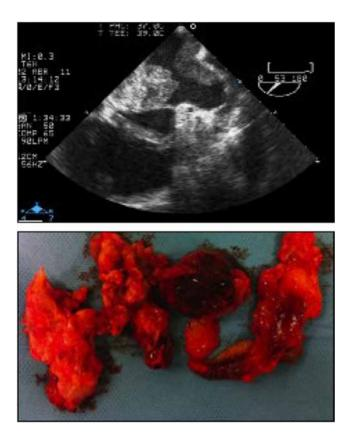

Figure 11

Typical echocardiographic presentation and surgical correlate (upper and lower panels) of a cardiac sarcoma. Reproduced with permission of the Publisher. Original source: Solla-Ruiz I, Villanueva-Benito I, Begoña Iglesias-Rodriguez M, Asorey-Veiga V, Yas SR, Pereira-Loureiro MA. Hemoptysis as the presenting symptom in cardiac sarcoma. *Revista Portuguesa de Cardiologia* 2012; 31: 463–464. Copyright 2012 Sociedade Portuguesa de Cardiologia. Published by Elsevier España, S.L. All rights reserved. (62). regress and frequently require resection. Patients with multiple basal cell carcinomas should be screened for cardiac fibromas (Gorlin syndrome).

Lipoma

Lipomas are composed of benign adipose tissue. Within the heart, the majority of these arise in the subendocardium, but they can also occur in the pericardium and on the cardiac valves. Tumor size can range from a few to several centimeters. On echocardiography, lipomas tend to be broad based, immobile, without a pedicle and well circumscribed (Fig. 9). They are homogenous without evidence of calcification, hyperechoic in the cavity but hypoechoic in the pericardium. Typically lipomas are asymptomatic, but may cause arrhythmias or valvular dysfunction. Subepicardial lipomas may cause compression of the coronary arteries, leading to ischemic chest pain. Due to the progressive growth of lipomas along with the potential symptom profile, excision may be required.

Lipomatous hypertrophy of the interatrial septum is due to fatty infiltration of the proximal and distal portions of the atrial septum, generally with sparing of the fossa ovalis and most commonly seen in the elderly and obese (36). It is not a true tumor, although it can be mistaken for one, namely a myxoma or lipoma. The characteristic appearance and location aids in the differentiation. Resection is not required unless extremely rare symptoms related to it, such as atrial arrhythmias, heart block or caval obstruction, need to be addressed (37, 38).

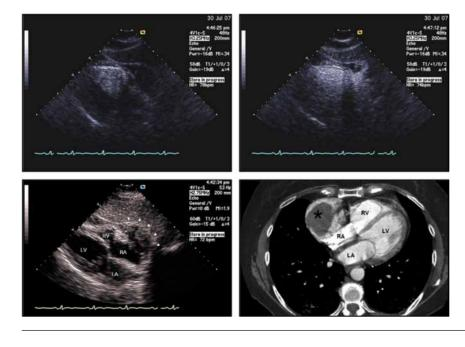

Figure 12

Example of an angiosarcoma diagnosed in a 63-year-old woman presenting with syncope and atypical chest pain. Reproduced, with permission, from Yang HS, Lee KS, Chaliki HP, Tazelaar HD, Lusk JL, Chandrasekaran K & Tajik AJ, Anomalous insertion of the papillary muscle causing left ventricular outflow obstruction: visualization by real-time three-dimensional echocardiography, European Heart Journal: Cardiovascular Imaging, 2008, volume 9, pages 733–738, by permission of Oxford University Press. (63). echoresearch

ID: 16-0035; December 2016 DOI: 10.1530/ERP-16-0035

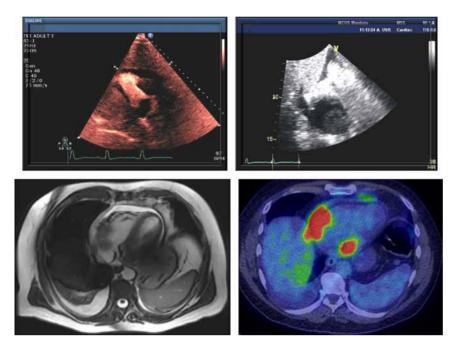

Figure 13

Cardiac lymphoma in a 55-year-old male presenting with RUQ abdominal pain. Echocardiogram, especially with echo contrast, shows a mass in the right ventricle (upper left panel) and right atrium (upper right panel), close to the lateral tricuspid valve, confirmed by cardiac MRI (lower left panel) and with high metabolic uptake on FTG-PET (lower right panel).

Other benign primary cardiac tumors

Hemangiomas, atrioventricular node tumors and teratomas are even rarer benign tumors that may occur within the heart. Hemangiomas are made up of dilated vascular channels; thus, their echocardiographic appearance is one of an echogenic mass with echolucencies (Fig. 10). They can be located within the endocardium, myocardium, epicardium or pericardium, and are commonly seen in the right ventricular free wall or the left ventricular lateral wall. Teratomas, which are extremely rare in adults, arise in the pericardium and can cause tamponade or extrinsic compression of the heart. on the right side of the heart has an almost 50% chance of being a malignant primary cardiac tumor (39). It is very rare for a malignant cardiac tumor to occur exclusively in places other than those within the cardiac chambers. Evidence of rapid growth, local invasion and hemorrhagic pericardial effusion are all additional signs of malignancies. A pericardial tumor is more commonly malignant as well (39). As with benign cardiac tumors, the clinical presentation can vary but typically is related to the location of the tumor. Precordial pain usually indicates a malignant rather than a benign process.

Malignant primary cardiac tumors

Malignant cardiac tumors constitute 15% of primary cardiac tumors (12). However, a tumor present only

Sarcomas

Sarcomas are the most common of the malignant cardiac tumors typically diagnosed in individuals in their mid-40s (40). Undifferentiated sarcomas appear as a broad-based

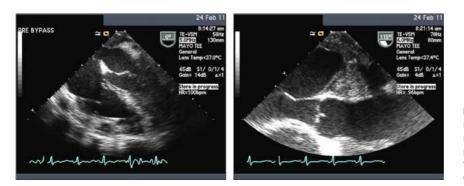

Figure 14

Pericardial mesothelioma in a 41-year-old female referred to cardiology due to concerns about pericardial constriction and a six-month history of fevers, night sweats, weight loss, profound dyspnea, edema and cough.

ID: 16-0035; December 2016 DOI: 10.1530/ERP-16-0035

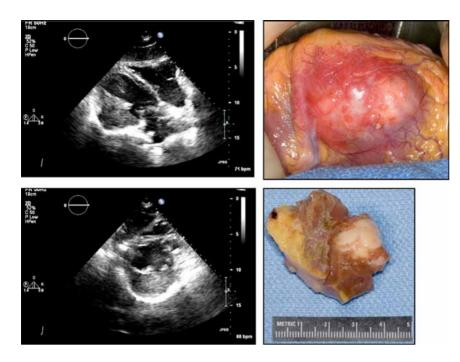

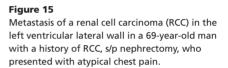

mass on an echocardiogram, typically in the left atrium (differential diagnosis is a myxoma) with heterogeneous echogenicity; hypoechogenic areas may indicate tumor necrosis (Fig. 11).

echoresearch

Any type of sarcoma may develop in the heart (41), but the most common is the angiosarcoma. The predilection site is the right side of the heart, particularly the right atrium. Echocardiographically they emerge as lobulated masses, distinctly heterogeneous with an area of necrosis or hemorrhage (Fig. 12). They have no stalk, differentiating them from myxomas or PFEs. Even though vascular, contrast echocardiography may not always reveal significant enhancement, which may be due to the

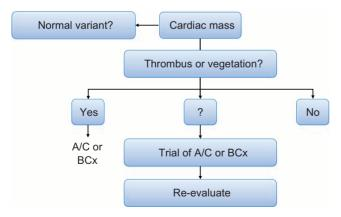

Figure 16

Illustration of the differential diagnostic algorithm for the diagnosis of a cardiac mass and principle #1 that thrombus or vegetation is often most likely. Reproduced from *Heart*, Bruce CJ, volume 97, pages 151–160, copyright 2011; with permission from BMJ Publishing Group Ltd. (31).

slit-like vascular channels and the solid spindle cell areas (42). These tumors tend to have direct involvement with the pericardium, resulting in pericardial effusions, with or without tamponade. Interestingly, however, cytology on the pericardial fluid is frequently unrevealing (42). Angiosarcomas also tend to replace the right atrial wall and fill the cardiac chamber. In addition, as they develop near the right atrioventricular groove, the function of the tricuspid valve can be affected as well (42, 43). The signs and symptoms related to a cardiac angiosarcoma therefore often include pericardial chest pain, obstruction, congestion, dyspnea and fatigue (44). Unfortunately, metastatic disease (often to the lungs) is common at the

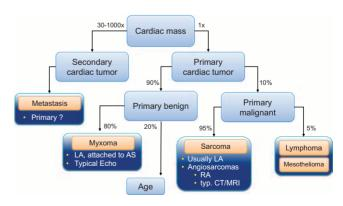

Figure 17

Illustration of the differential diagnostic algorithm for the diagnosis of a cardiac mass and principle #2 that cardiac tumors are most secondary and principle #3 that primary cardiac tumors are mostly benign. Reproduced from *Heart*, Bruce CJ, volume 97, pages 151–160, copyright 2011; with permission from BMJ Publishing Group Ltd. (31).

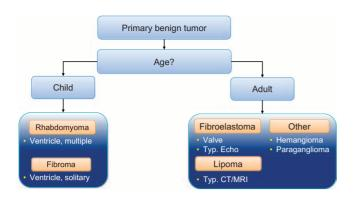

Figure 18

Illustration of the differential diagnoses for primary cardiac tumors by age. Reproduced from *Heart*, Bruce CJ, volume 97, pages 151–160, copyright 2011; with permission from BMJ Publishing Group Ltd. (31).

time of diagnosis in the majority of patients (45, 46). The prognosis is poor, and without resection, 90% of patients die within one year of diagnosis (47). Improved survival is seen with left-sided tumors that have not metastasized at the time of diagnosis (48). Even with metastatic disease, surgical debulking does have a survival advantage (42).

Rhabdomyosarcomas in some series are the second most common primary cardiac sarcoma and can arise from any cardiac structure; they do not seem to have a preference for any particular location (26). These tumors tend to occur in multiple sites within the heart and can cause obstruction at multiple levels (49). They grow rapidly and invade the pericardium early in their course resulting in a poor prognosis (48).

Leimyosarcomas, osteosarcomas, fibrosarcomas and undifferentiated sarcomas are other rare primary cardiac sarcomas. Fibrosarcomas and undifferentiated sarcomas tend to be white fleshy tumors that have prominent

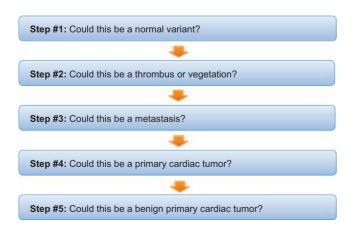

Figure 19

Pragmatic steps to be taken with the finding of a cardiac mass on echocardiogram.

areas of necrosis and hemorrhage (50). Leimyosarcomas and osteosarcomas tend to occur more commonly in the left atrium.

Sarcomas in general grow rapidly, extensively and metastasize early. Complete resection is the most ideal option; however, metastatic disease and recurrence limit long-term survival even with complete excision (51, 52). Adjuvant chemotherapy and radiation have been attempted to improve the poor overall survival; however, no randomized trials have been undertaken (40). Radiation typically is used for metastatic disease (53).

Lymphoma

Cardiac lymphomas are less common than sarcomas. On autopsy, 16% of patients with Hodgkin disease and 18% of patients with non-Hodgkin lymphoma had notable cardiac involvement at a median of 20 months after initial diagnosis (54). Primary cardiac lymphomas on the other hand have been seen with increasing frequency in the immunocompromised host (55, 56), such as post-transplant or HIV patients. These tumors are most commonly diffuse large B-cell lymphomas. On echocardiography, they can appear as homogeneous, infiltrating masses leading to 'wall thickening' and restrictive hemodynamics or as nodular masses intruding into the heart chambers, preferentially the right heart chambers and especially the right atrium (Fig. 13). The AV groove can be affected as well, encasing the right coronary artery, as well as the pericardium with effusion or enfacement. TEE is the superior imaging technique and should be pursued when there is a need to identify these tumors (56). Depending on the location of the mass, signs and symptoms of inflow obstruction can be noted ranging from cava syndromes to constriction/restriction, heart failure and arrhythmias such as AV nodal block, and phenomena of embolism. Diagnosis can be made with cytology testing of pericardial fluid or by transvenous biopsy under echocardiographic guidance (56). This is a key step as the prognosis of lymphomas is generally much better than that of other primary cardiac masses if patients are eligible for suitable chemotherapy. Radiation therapy is less favorable, and surgical resection of the entire tumor is extremely difficult (56).

Mesothelioma

Malignant mesotheliomas account for half of the primary pericardial tumors. The other half of primary pericardial

ID: 16-0035; December 2016 DOI: 10.1530/ERP-16-0035

tumors is benign (teratomas, fibromas and lipomas). Symptoms from a pericardial mesothelioma include chest pain, cough and palpitations (57). These tumors form bulky nodules within the pericardial cavity, encircling the heart, mimicking pericarditis, tamponade or pericardial constriction (57). Echocardiography typically reveals a pericardial effusion and a tumor encasing the heart; a discrete mass may not be seen (Fig. 14). Prognosis is poor, although surgery plus radiation can provide some palliative benefit (57).

Metastatic cardiac tumors

Metastatic involvement of the heart is not an uncommon occurrence. In autopsy series, metastasis to the heart occurs at a frequency of 0.7–3.5% in the general population, but increases to an average of 7.1% in persons with known malignancies (58). Metastases may occur through direct invasion of a nearby tumor, hematogenous spread, transvenous extension through the inferior vena cava or lymphatic spread. The most common tumors with metastatic potential to the heart are lung carcinoma, breast carcinoma, esophageal carcinoma, malignant lymphoma, leukemia and malignant melanoma. Malignant melanoma, due to its hematogenous spread, has the highest propensity to have cardiac involvement (59). The pericardium tends to be most commonly involved with metastases (60) and typically presents with a pericardial effusion, which may be asymptomatic. Renal cell carcinoma reaches the heart by extension through the inferior vena cava, but hematogenous metastases can also be seen (Fig. 15). Cardiac involvement should be suspected or sought in any patient with a known malignancy, who develops new cardiovascular signs or symptoms. Echocardiography should then be undertaken as the initial diagnostic test to evaluate for the presence of cardiac metastatic disease. However, other imaging modalities are frequently used to provide additional information and characterization of potential metastatic disease. Unfortunately, the presence of cardiac metastases occurs in patients with disseminated disease burden. Therefore, prognosis is typically poor when cardiac metastases are identified.

Conclusion

Cardiac tumors, both primary and metastatic, are frequently first found and/or evaluated by transthoracic echocardiography. Thrombus (Fig. 16) and vegetation are

the two most common entities. Most true cardiac tumors are secondary, i.e. metastatic, whereby malignant melanoma has the highest propensity to metastasize to the heart. Primary cardiac tumors are mostly benign and have a good prognosis, whereas malignant primary cardiac tumors are most commonly sarcomas and have a poor prognosis. Echocardiography is a readily available, portable, lowcost imaging modality, which gives the first clue as to the etiology of a cardiac mass; characteristics of a mass such as location, mobility, attachment and appearance can help determine whether a mass is benign or malignant. New techniques such as contrast echocardiography and threedimensional echocardiography may further enhance the ability to determine with confidence the etiology of a cardiac mass. At the end, entertaining all possibilities, a stepwise approach may serve well in clinical practice Figs. 16, 17, 18, 19).

Declaration of interest

The authors declare that there is no conflict of interest that could be perceived as prejudicing the impartiality of this review.

Funding

This research did not receive any specific grant from any funding agency in the public, commercial or not-for-profit sector.

References

- 1 Lam KY, Dickens P & Chan AC 1993 Tumors of the heart. A 20-year experience with a review of 12,485 consecutive autopsies. *Archives of Pathology and Laboratory Medicine* **117** 1027–1031.
- 2 Reynen K 1996 Frequency of primary tumors of the heart. American Journal of Cardiology **77** 107. (doi:10.1016/S0002-9149(97)89149-7)
- 3 Kirkpatrick JN, Wong T, Bednarz JE, Spencer KT, Sugeng L, Ward RP, DeCara JM, Weinert L, Krausz T & Lang RM 2004 Differential diagnosis of cardiac masses using contrast echocardiographic perfusion imaging. *Journal of the American College of Cardiology* **43** 1412–1419. (doi:10.1016/j.jacc.2003.09.065)
- 4 Mansencal N, Revault-d'Allonnes L, Pelage JP, Farcot JC, Lacombe P & Dubourg O 2009 Usefulness of contrast echocardiography for assessment of intracardiac masses. *Archives of Cardiovascular Diseases* **102** 177–183. (doi:10.1016/j.acvd.2008.12.007)
- 5 Zaragoza-Macias E, Chen MA & Gill EA 2012 Real time threedimensional echocardiography evaluation of intracardiac masses. *Echocardiography* 29 207–219. (doi:10.1111/j.1540-8175.2011.01627.x)
- 6 Elbardissi AW, Dearani JA, Daly RC, Mullany CJ, Orszulak TA, Puga FJ & Schaff HV 2009 Embolic potential of cardiac tumors and outcome after resection: a case-control study. *Stroke* 40 156–162. (doi:10.1161/ STROKEAHA.108.525709)
- 7 Perez Baztarrica G, Nieva N, Gariglio L, Salvaggio F & Porcile R 2010 Images in cardiovascular medicine. Primary cardiac lymphoma: a rare case of pulmonary tumor embolism. *Circulation* **121** 2249–2250. (doi:10.1161/CIRCULATIONAHA.109.863126)
- 8 Cina SJ, Smialek JE, Burke AP, Virmani R & Hutchins GM 1996 Primary cardiac tumors causing sudden death: a review of the literature. *American Journal of Forensic Medicine and Pathology* **17** 271–281. (doi:10.1097/00000433-199612000-00001)

- and practice R
- 9 Salcedo EE, Cohen GI, White RD & Davison MB 1992 Cardiac tumors: diagnosis and management. *Current Problems in Cardiology* **17** 73–137. (doi:10.1016/0146-2806(92)90025-J)
- 10 Silvestri F, Bussani R, Pavletic N & Mannone T 1997 Metastases of the heart and pericardium. *Giornale Italiano di Cardiologia* **27** 1252–1255.
- 11 Larrieu AJ, Jamieson WR, Tyers GF, Burr LH, Munro AI, Miyagishima RT, Gerein AN & Allen P 1982 Primary cardiac tumors: experience with 25 cases. *Journal of Thoracic and Cardiovascular Surgery* **83** 339–348.
- 12 Molina JE, Edwards JE & Ward HB 1990 Primary cardiac tumors: experience at the University of Minnesota. *Thoracic and Cardiovascular Surgeon* 38 (Supplement 2) 183–191. (doi:10.1055/s-2007-1014064)
- 13 Tazelaar HD, Locke TJ & McGregor CG 1992 Pathology of surgically excised primary cardiac tumors. *Mayo Clinic Proceedings* **67** 957–965. (doi:10.1016/S0025-6196(12)60926-4)
- 14 Sarjeant JM, Butany J & Cusimano RJ 2003 Cancer of the heart: epidemiology and management of primary tumors and metastases. *American Journal of Cardiovascular Drugs* **3** 407–421. (doi:10.2165/00129784-200303060-00004)
- 15 St John Sutton MG, Mercier LA, Giuliani ER & Lie JT 1980 Atrial myxomas: a review of clinical experience in 40 patients. *Mayo Clinic Proceedings* **55** 371–376.
- 16 Pinede L, Duhaut P & Loire R 2001 Clinical presentation of left atrial cardiac myxoma. A series of 112 consecutive cases. *Medicine* 80 159–172. (doi:10.1097/00005792-200105000-00002)
- 17 Reynen K 1995 Cardiac myxomas. *New England Journal of Medicine* **333** 1610–1617.
- 18 Javed A, Zalawadiya S, Kovach J & Afonso L 2014 Aortic valve myxoma at the extreme age: a review of literature. *BMJ Case Reports* 2014 bcr2013202689. (doi:10.1136/bcr-2013-202689)
- 19 Lee VH, Connolly HM & Brown RD Jr 2007 Central nervous system manifestations of cardiac myxoma. *Archives of Neurology* 64 1115–1120. (doi:10.1001/archneur.64.8.1115)
- 20 Carney JA, Gordon H, Carpenter PC, Shenoy BV & Go VL 1985 The complex of myxomas, spotty pigmentation, and endocrine overactivity. *Medicine* **64** 270–283. (doi:10.1097/00005792-198507000-00007)
- 21 Vidaillet HJ Jr, Seward JB, Fyke FE 3rd, Su WP & Tajik AJ 1987 'Syndrome myxoma': a subset of patients with cardiac myxoma associated with pigmented skin lesions and peripheral and endocrine neoplasms. *British Heart Journal* **57** 247–255. (doi:10.1136/hrt.57.3.247)
- 22 Keeling IM, Oberwalder P, Anelli-Monti M, Schuchlenz H, Demel U, Tilz GP, Rehak P & Rigler B 2002 Cardiac myxomas: 24 years of experience in 49 patients. *European Journal of Cardio-Thoracic Surgery* 22 971–977. (doi:10.1016/S1010-7940(02)00592-4)
- 23 D'Alfonso A, Catania S, Pierri MD, Matteucci SL, Rescigno G, Münch C, Staine J, Iacobone G & Piccoli GP 2008 Atrial myxoma: a 25-year single-institutional follow-up study. *Journal of Cardiovascular Medicine* **9** 178–181. (doi:10.2459/jcm.0b013e3281ac22cb)
- 24 Shah IK, Dearani JA, Daly RC, Suri RM, Park SJ, Joyce LD, Li Z & Schaff HV 2015 Cardiac myxomas: a 50-year experience with resection and analysis of risk factors for recurrence. *Annals of Thoracic Surgery* **100** 495–499. (doi:10.1016/j.athoracsur.2015.03.007)
- 25 Bhan A, Mehrotra R, Choudhary SK, Sharma R, Prabhakar D, Airan B, Kumar AS & Venugopal P 1998 Surgical experience with intracardiac myxomas: long-term follow-up. *Annals of Thoracic Surgery* 66 810–813. (doi:10.1016/S0003-4975(98)00591-8)
- 26 McAllister HA Jr, Hall RJ & Cooley DA 1999 Tumors of the heart and pericardium. *Current Problems in Cardiology* **24** 57–116. (doi:10.1016/ S0146-2806(99)80001-2)
- 27 Tamin SS, Maleszewski JJ, Scott CG, Khan SK, Edwards WD, Bruce CJ, Oh JK, Pellikka PA & Klarich KW 2015 Prognostic and bioepidemiologic implications of papillary fibroelastomas. *Journal of the American College* of Cardiology 65 2420–2429. (doi:10.1016/j.jacc.2015.03.569)

- 28 Klarich KW, Enriquez-Sarano M, Gura GM, Edwards WD, Tajik AJ & Seward JB 1997 Papillary fibroelastoma: echocardiographic characteristics for diagnosis and pathologic correlation. *Journal of the American College of Cardiology* **30** 784–790. (doi:10.1016/S0735-1097(97)00211-8)
- 29 Gowda RM, Khan IA, Nair CK, Mehta NJ, Vasavada BC & Sacchi TJ 2003 Cardiac papillary fibroelastoma: a comprehensive analysis of 725 cases. *American Heart Journal* **146** 404–410. (doi:10.1016/S0002-8703(03)00249-7)
- 30 Sun JP, Asher CR, Yang XS, Cheng GG, Scalia GM, Massed AG, Griffin BP, Ratliff NB, Stewart WJ & Thomas JD 2001 Clinical and echocardiographic characteristics of papillary fibroelastomas: a retrospective and prospective study in 162 patients. *Circulation* **103** 2687–2693. (doi:10.1161/01.CIR.103.22.2687)
- 31 Bruce CJ 2011 Cardiac tumours: diagnosis and management. *Heart* **97** 151–160. (doi:10.1136/hrt.2009.186320)
- 32 Beghetti M, Gow RM, Haney I, Mawson J, Williams WG & Freedom RM 1997 Pediatric primary benign cardiac tumors: a 15-year review. American Heart Journal 134 1107–1114. (doi:10.1016/S0002-8703(97)70032-2)
- 33 Smythe JF, Dyck JD, Smallhorn JF & Freedom RM 1990 Natural history of cardiac rhabdomyoma in infancy and childhood. *Amerian Journal of Cardiology* **66** 1247–1249. (doi:10.1016/0002-9149(90)91109-J)
- 34 Jacobs JP, Konstantakos AK, Holland FW 2nd, Herskowitz K, Ferrer PL & Perryman RA 1994 Surgical treatment for cardiac rhabdomyomas in children. *Annals of Thoracic Surgery* **58** 1552–1555. (doi:10.1016/0003-4975(94)91963-1)
- 35 Elbardissi AW, Dearani JA, Daly RC, Mullany CJ, Orszulak TA, Puga FJ & Schaff HV 2008 Survival after resection of primary cardiac tumors: a 48-year experience. *Circulation* **118** (Supplement 14) S7–S15. (doi:10.1161/CIRCULATIONAHA.107.783126)
- 36 Basu S, Morshuis W, Heijmen R & Jaarsma W 1994 Lipomatous hypertrophy of the interatrial septum. *Cardiovascular Surgery* **2** 229–231.
- 37 Zeebregts CJ, Hensens AG, Timmermans J, Pruszczynski MS & Lacquet LK 1997 Lipomatous hypertrophy of the interatrial septum: indication for surgery? *European Journal of Cardio-Thoracic Surgery* 11 785–787. (doi:10.1016/S1010-7940(96)01078-0)
- 38 Cale R, Andrade MJ, Canada M, Hernandez-Estefania R, Lima S, Abecasis M, Vitorino E, Gouveia R, Gouveia R & Silva JA 2009 Lipomatous hypertrophy of the interatrial septum: report of two cases where histological examination and surgical intervention were unavoidable. *European Journal of Echocardiography* **10** 876–879. (doi:10.1093/ejechocard/jep080)
- 39 Meng Q, Qian Y, Lai H, Lai S, Lima J & Tong W 2002 Echocardiographic and pathologic characteristics of primary cardiac tumors: a study of 149 cases. *International Journal of Cardiology* 84 69–75. (doi:10.1016/S0167-5273(02)00136-5)
- 40 Simpson L, Kumar SK, Okuno SH, Schaff HV, Porrata LF, Buckner JC & Moynihan TJ 2008 Malignant primary cardiac tumors. *Cancer* **112** 2440–2446. (doi:10.1002/cncr.23459)
- 41 Vander Salm TJ 2000 Unusual primary tumors of the heart. *Seminars in Thoracic and Cardiovascular Surgery* **12** 89–100. (doi:10.1053/ ct.2000.5080)
- 42 Kupsky DF, Newman DB, Kumar G, Maleszewski JJ, Edwards WD & Klarich KW 2016 Echocardiographic features of cardiac angiosarcomas: the mayo clinic experience (1976–2013). *Echocardiography* **33** 186–192. (doi:10.1111/echo.13060)
- 43 Neragi-Miandoab S, Kim J & Vlahakes GJ 2007 Malignant tumours of the heart: a review of tumour type, diagnosis and therapy. *Clinical Oncology* **19** 748–756. (doi:10.1016/j.clon.2007.06.009)
- 44 Burnside N & MacGowan SW 2012 Malignant primary cardiac tumours. *Interactive Cardiovascular and Thoracic Surgery* **15** 1004–1006. (doi:10.1093/icvts/ivs350)

- 45 Bear PA & Moodie DS 1987 Malignant primary cardiac tumors. The Cleveland Clinic experience, 1956 to 1986. *Chest* **92** 860–862. (doi:10.1378/chest.92.5.860)
- 46 Butany J & Yu W 2000 Cardiac angiosarcoma: two cases and a review of the literature. *Canadian Journal of Cardiology* **16** 197–205.
- 47 Truong PT, Jones SO, Martens B, Alexander C, Paquette M, Joe H, Hart J & Allan SJ 2009 Treatment and outcomes in adult patients with primary cardiac sarcoma: the British Columbia Cancer Agency experience. *Annals of Surgical Oncology* **16** 3358–3365. (doi:10.1245/ s10434-009-0734-8)
- 48 Burke AP, Cowan D & Virmani R 1992 Primary sarcomas of the heart. *Cancer* **69** 387–395. (doi:10.1002/1097-0142(19920115)69:2<387::AID-CNCR2820690219>3.0.CO;2-N)
- 49 Roberts WC 1997 Primary and secondary neoplasms of the heart. American Journal of Cardiology **80** 671–682. (doi:10.1016/S0002-9149(97)00587-0)
- 50 Okamoto K, Kato S, Katsuki S, Wada Y, Toyozumi Y, Morimatsu M, Aoyagi S & Imaizumi T 2001 Malignant fibrous histiocytoma of the heart: case report and review of 46 cases in the literature. *Internal Medicine* **40** 1222–1226. (doi:10.2169/internalmedicine.40.1222)
- 51 Centofanti P, Di Rosa E, Deorsola L, Dato GM, Patanè F, La Torre M, Barbato L, Verzini A, Fortunato G & di Summa M 1999 Primary cardiac tumors: early and late results of surgical treatment in 91 patients. *Annals* of Thoracic Surgery 68 1236–1241. (doi:10.1016/S0003-4975(99)00700-6)
- 52 Bakaeen FG, Michael JR, Joseph SC, Charles CM, Jimmy FH, Gerald ML, Rafael E, Mahesh KR, George PN, Donald GW, *et al.* 2003 Surgical outcome in 85 patients with primary cardiac tumors. *American Journal of Surgery* **186** 641–647; discussion 647. (doi:10.1016/j.amjsurg.2003.08.004)
- 53 Bakaeen FG, Jaroszewski DE, Rice DC, Walsh GL, Vaporciyan AA, Swisher SS, Benjamin R, Blackmon S & Reardon MJ 2009 Outcomes after surgical resection of cardiac sarcoma in the multimodality treatment era. *Journal of Thoracic and Cardiovascular Surgery* 137 1454–1460. (doi:10.1016/j.jtcvs.2008.11.026)

- 54 Petersen CD, Robinson WA & Kurnick JE 1976 Involvement of the heart and pericardium in the malignant lymphomas. *American Journal of the Medical Sciences* **272** 161–165. (doi:10.1097/00000441-197609000-00005)
- 55 Ragland MM & Tak T 2006 The role of echocardiography in diagnosing space-occupying lesions of the heart. *Clinical Medicine Research* 4 22–32. (doi:10.3121/cmr.4.1.22)
- 56 Miguel CE & Bestetti RB 2011 Primary cardiac lymphoma. International Journal of Cardiology 149 358–363. (doi:10.1016/j.ijcard.2010.02.016)
- 57 Grebenc ML, Rosado de Christenson ML, Burke AP, Green CE & Galvin JR 2000 Primary cardiac and pericardial neoplasms: radiologicpathologic correlation. *Radiographics* **20** 1073–1103; quiz 1110–1111, 1112. (doi:10.1148/radiographics.20.4.g00jl081073)
- 58 Al-Mamgani A, Baartman L, Baaijens M, de Pree I, Incrocci L & Levendag PC 2008 Cardiac metastases. *International Journal of Clinical Oncology* **13** 369–372. (doi:10.1007/s10147-007-0749-8)
- 59 Reynen K, Kockeritz U & Strasser RH 2004 Metastases to the heart. Annals of Oncology **15** 375–381. (doi:10.1093/annonc/mdh086)
- 60 Goldberg AD, Blankstein R & Padera RF 2013 Tumors metastatic to the heart. *Circulation* **128** 1790–1794. (doi:10.1161/ circulationaha.112.000790)
- 61 Dujardin KS, Click RL & Oh TK 2000 The role of intraoperative transesophageal echocardiography in patients undergoing cardiac mass removal. *Journal of the American Society of Echocardiography* **13** 1080–1083.
- 62 Solla-Ruiz I, Villanueva-Benito I, Begoña Iglesias-Rodriguez M, Asorey-Veiga V, Yas SR & Pereira-Loureiro MA 2012 Hemoptysis as the presenting symptom in cardiac sarcoma. *Revista Portuguesa de Cardiologia* **31** 463–464.
- 63 Yang HS, Lee KS, Chaliki HP, Tazelaar HD, Lusk JL, Chandrasekaran K, & Tajik AJ 2008 Anomalous insertion of the papillary muscle causing left ventricular outflow obstruction: visualization by real-time threedimensional echocardiography. *European Heart Journal: Cardiovascular Imaging* **9** 733–738.

Received in final form 1 September 2016 Accepted 2 September 2016 Accepted Preprint published online 6 September 2016