Since January 2020 Elsevier has created a COVID-19 resource centre with free information in English and Mandarin on the novel coronavirus COVID-19. The COVID-19 resource centre is hosted on Elsevier Connect, the company's public news and information website.

Elsevier hereby grants permission to make all its COVID-19-related research that is available on the COVID-19 resource centre - including this research content - immediately available in PubMed Central and other publicly funded repositories, such as the WHO COVID database with rights for unrestricted research re-use and analyses in any form or by any means with acknowledgement of the original source. These permissions are granted for free by Elsevier for as long as the COVID-19 resource centre remains active.

FIGURE 7
Coalescent B-lines (white lung)



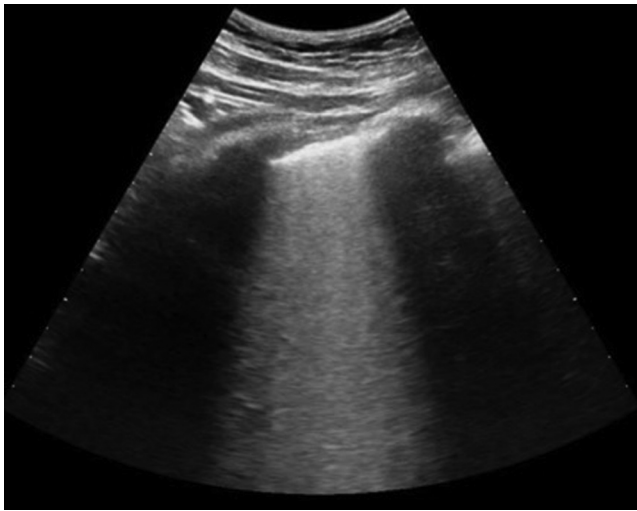

Youssef. Lung ultrasound in the coronavirus disease 2019 pandemic. *Am J Obstet Gynecol* 2020.

FIGURE 8
Lung consolidation with air bronchogram



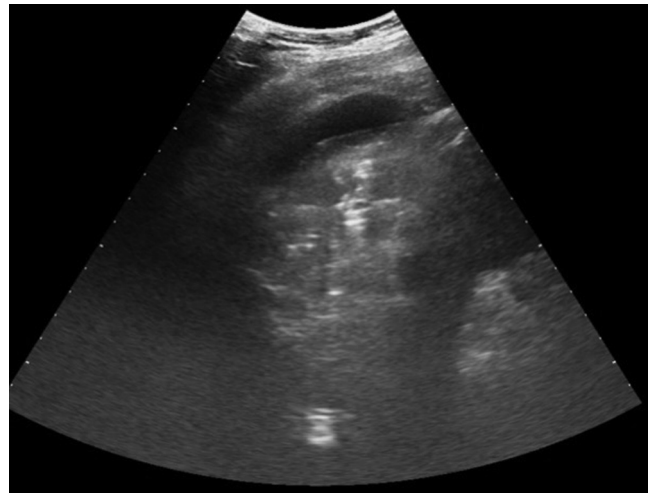

Youssef. Lung ultrasound in the coronavirus disease 2019 pandemic. *Am J Obstet Gynecol* 2020.

thinning and only some thin B-lines. The woman was discharged. She is now at 29 weeks' gestation, asymptomatic, with normally progressing pregnancy.

We believe that extensive training of physicians may be considerably helpful in case of an unfortunate but likely continuing increase in the number of COVID-19 cases. ■

Aly Youssef, MD, PhD
Department of Obstetrics and Gynecology
Sant'Orsola Malpighi University Hospital
University of Bologna
Via Massarenti 13
40138 Bologna, Italy
aly.youssef78@gmail.com

Carla Serra, MD, PhD
Department of Organ Failure and Transplantation
Sant'Orsola Malpighi Hospital
University of Bologna
Bologna, Italy

Gianluigi Pilu, MD, PhD
Department of Obstetrics and Gynecology
Sant'Orsola Malpighi University Hospital
University of Bologna
Bologna, Italy

The authors report no conflict of interest.

 Click [Video](#) under article title in Contents at [ajog.org](#)

REFERENCES

1. Dashraath P, Wong JLJ, Lim MXK, et al. Coronavirus disease 2019 (COVID-19) pandemic and pregnancy. *Am J Obstet Gynecol* 2020. [Epub ahead of print].
2. Ye X, Xiao H, Chen B, Zhang S. Accuracy of lung ultrasonography versus chest radiography for the diagnosis of adult community-acquired pneumonia: review of the literature and meta-analysis. *PLoS One* 2015;10:e0130066.
3. Moro F, Buonsenso D, Moruzzi MC, et al. How to perform lung ultrasound in pregnant women with suspected COVID-19. *Ultrasound Obstet Gynecol* 2020;55:593–8.

© 2020 Elsevier Inc. All rights reserved. <https://doi.org/10.1016/j.ajog.2020.05.014>

Severe acute respiratory syndrome coronavirus 2 detection in the female lower genital tract



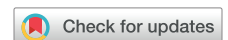

OBJECTIVE: Severe acute respiratory syndrome coronavirus 2 (SARS-CoV-2) has infected more than 2 million people, caused thousands of deaths, and become a worldwide pandemic. To effectively block its transmission, all possible transmission routes must be determined. SARS-CoV-2 has been identified previously in throat and anal swabs, urine,

and tears.¹ However, little has been reported about SARS-CoV-2 in the female genital tract, which may provide direct evidence on sexual and mother-to-child transmission. This study aimed to determine whether SARS-CoV-2 exists in the lower female genital tract (including vaginal fluid and cervical exfoliated cells).

TABLE
SARS-CoV-2 test by RT-PCR for vaginal fluid, cervical exfoliated cells, and anal swab samples

Patient no.	Age, y	Menopause	Days from first symptoms to sampling	Throat swab	Vaginal fluid	Cervical exfoliated cells	Anal swab
1	74	Yes	24	+	–	–	–
2	60	Yes	27	+	–	–	–
3	59	Yes	36	+	–	–	–
4	64	Yes	31	+	–	–	–
5	60	Yes	21	–	–	–	–
6	75	Yes	23	+	–	–	–
7	88	Yes	26	+	–	–	–
8	46	No	26	+	–	–	–
9	56	Yes	27	+	–	–	–
10	69	Yes	26	+	–	–	–
11	56	Yes	25	+	–	–	–
12	55	Yes	25	–	–	–	–
13	70	Yes	31	+	–	–	–
14	48	No	28	+	–	–	–
15	37	Postpartum	28	–	–	–	–
16	71	Yes	31	+	–	–	–
17	71	Yes	41	–	–	–	–
18	56	Yes	20	+	–	–	–
19	41	No	23	+	–	–	–
20	73	Yes	22	+	–	–	–
21	63	Yes	14	–	–	–	–
22	67	Yes	21	–	–	–	–
23	51	No	24	–	–	–	–
24	44	No	21	–	–	–	–
25	76	Yes	22	+	–	–	–
26	63	Yes	13	+	–	–	–
27	69	Yes	9	+	–	–	–
28	65	Yes	11	+	–	–	–
29	44	No	14	+	–	–	–
30	64	Yes	8	+	–	–	+
31	53	Yes	15	+	–	–	–
32	66	Yes	26	+	–	–	–
33	67	Yes	29	+	–	–	–
34	67	Yes	26	+	–	–	–
35	66	Yes	26	+	–	–	–

The "+" symbol stands for positive results, and "–" symbol stands for negative results.

RT-PCR, reverse transcription polymerase chain reaction; SARS-CoV-2, severe acute respiratory syndrome coronavirus 2.

Cui. Severe acute respiratory syndrome coronavirus 2 detection in the female lower genital tract. *Am J Obstet Gynecol* 2020.

STUDY DESIGN: In this study, we recruited 35 women with coronavirus disease 2019 (COVID-19) from Jan. 28, 2020, to Feb. 18, 2020, in 3 branches of the Tongji Hospital: Sino-French New City Branch (16 cases), Optical Valley Branch (16 cases), and Hankou Main Campus (3 cases). Patients received a diagnosis of COVID-19 based on the New Coronavirus Pneumonia Prevention and Control Program (5th edition) published by the National Health Commission of China (NHCC).² Written informed consent was obtained from each enrolled patient.

A total of 27 patients had a positive result for SARS-CoV-2 by reverse transcription polymerase chain reaction (RT-PCR) analysis on samples from the respiratory tract, which were consistent with the interim guidelines of the World Health Organization (WHO).³ Eight patients received a clinical diagnosis of COVID-19 based on the NHCC guidelines, as mentioned previously.² It was a special situation in Wuhan, China, that many patients received a clinical diagnosis of COVID-19 and were admitted to COVID-19–specific hospitals based on the NHCC guidelines.² Patients had typical epidemiologic histories, symptoms, and computed tomography scans but lacked throat swabs with positive results. These patients were included to investigate if SARS-CoV-2 could be found in the genital tract considering that it was difficult to detect in the upper respiratory tract.

To avoid false-negative results, 3 different types of samples were obtained from each patient, including vaginal fluid, exfoliated cell, and anal swab. Each type of sample was collected twice and tested at 2 separate laboratories. Vaginal fluid samples were obtained from the posterior vagina fornix using a speculum. Swabs were rotated for 5 seconds and extracted while rotating (sampling kit from Yocon, Beijing, China). Exfoliated cell samples were collected from the cervix (or vaginal residue of patients who had undergone hysterectomy) according to the protocol of the ThinPrep cytologic test (Hologic, Marlborough, MA). The anal swab was inserted 3 cm into the anal canal and rotated for 5 seconds (sampling kit from Yocon, Beijing, China). None of the patients were admitted to the intensive care, and none had invasive ventilation; all had the ability to cooperate completely and to assume a lithotomy position, to follow the standard gynecologic examination protocol during sampling. Following the WHO guidelines for real-time RT-PCR, all samples were tested for SARS-CoV-2 using the recommended Chinese Center for Disease Control and Prevention kit (Daan Gene, Guangzhou, China, or BioPerfectus Technologies, Jiangsu, China). All the samples were processed separately and simultaneously at Tongji Hospital, Department of Clinical Laboratory, Wuhan, China, and Wuhan KDWS Biological Technology Co, Ltd, Wuhan, China. Sample collection, processing, and laboratory testing followed WHO guidelines. Positive cases were defined as patients with a positive test result from either laboratory.

RESULTS: The age range of the 35 patients was 37–88 years. Most patients were natives of Wuhan, China. More than 50% of patients had chronic diseases. The interval from

the first symptoms of COVID-19 to the time of taking the samples varied between 8 and 41 days. Twenty-eight patients had entered the menopause stage. One patient was postpartum and had just undergone a cesarean delivery. As a consequence, the sampling covered women who were postpartum and postmenopausal and women of reproductive age (Table).

Results from all samples of vaginal fluid, cervical exfoliated cells, and anal swab are presented in the Table. One anal swab sample was positive for SARS-CoV-2, which is consistent with previous research, and indicated that the digestive tract was a possible transmission route.¹ All samples from the lower genital tract were negative for SARS-CoV-2. This negative result might be explained by the negative expression of angiotensin-converting enzyme 2, the receptor of SARS-CoV-2, in the vagina and cervix.⁴

We obtained breast milk from the 1 postpartum patient on the third day after delivery. A neonatologist helped to obtain neonatal throat swab samples. All the samples were negative for SARS-CoV-2, consistent with a previous study in which no SARS-CoV-2 was found in amniotic fluid, umbilical cord blood, and neonatal throat swabs.⁵

The strengths of our study include that both reproductive-age and postmenopausal women were included, multiple sites of the vagina were sampled, and all samples were double tested. Similar results were reported recently in a smaller study ($n=10$) in which no SARS-CoV-2 was detected in vaginal fluid.⁶ Our study was limited largely by sample size. Larger studies including many young patients and the mildly or moderately ill are needed to confirm the results. Furthermore, because samples from sex partners of the patients enrolled were missing, including anal swabs, semen, and urethral orifice swabs, we could not study whether sexual activity is a mode for transmission.

CONCLUSION: SARS-CoV-2 was not found in vaginal fluid and cervical exfoliated cells. Our results showed that the lower female genital tract may not be a transmission route for SARS-CoV-2. These results may help in the selection of the method of delivery for pregnant women with SARS-CoV-2 infection. ■

ACKNOWLEDGMENTS

The authors thank all patients involved in the study.

Pengfei Cui, MD, PhD¹

Zhe Chen, MD¹

Tian Wang, MD, PhD¹

Jun Dai, MD, PhD¹

Jinjin Zhang, MD, PhD

Ting Ding, MD, PhD

Jingjing Jiang, MS

Jia Liu, MD, PhD

Cong Zhang, MD

Wanying Shan, MD

Sheng Wang, MD, PhD

Department of Obstetrics and Gynecology

Tongji Hospital, Tongji Medical College
Huazhong University of Science and Technology
Wuhan, China

Yueguang Rong, PhD
Department of Pathogen Biology
School of Basic Medicine
Huazhong University of Science and Technology
Wuhan, China

Jiang Chang, PhD
Xiaoping Miao, PhD
Department of Epidemiology and Biostatistics
Key Laboratory for Environment and Health
School of Public Health, Tongji Medical College
Huazhong University of Sciences and Technology
Wuhan, China

Xiangyi Ma, MD, PhD²
Shixuan Wang, MD, PhD²
Department of Obstetrics and Gynecology
Tongji Hospital, Tongji Medical College
Huazhong University of Science and Technology
No. 1095 Jie Fang Ave., Hankou
Wuhan 430030, China
shixuanwang@tjh.tjmu.edu.cn

¹These authors contributed equally to this work.

²These authors contributed equally to this work.

The authors report no conflict of interest.

This study was supported by the Clinical Research Pilot Project of Tongji Hospital, Huazhong University of Science and Technology (grant no. 2019CR205). The funding source was not involved in this study.

This study was reviewed and approved by the Medical Ethical Committee of Tongji Hospital of Huazhong University of Science and Technology (TJ-IRB20200208). The trial has been registered in Chinese Clinical Trial Registry (ChiCTR2000029981). Written informed consent was obtained from each enrolled patient.

We have put our work on the preprint website medRxiv.doi: <https://doi.org/10.1101/2020.02.26.20028225>.

REFERENCES

1. Wang L, Wang Y, Ye D, Liu Q. Review of the 2019 novel coronavirus (SARS-CoV-2) based on current evidence. *Int J Antimicrob Agents* 2020;55:105948.
2. National Health Commission of China. New coronavirus pneumonia prevention and control program. 5th ed (in Chinese). Available at: <http://www.nhc.gov.cn/yzygj/s7653p/202002/d4b895337e19445f8d728fcaf1e3e13a/files/ab6bec7f93e64e7f998d802991203cd6.pdf>. Accessed February 8, 2020.
3. World Health Organization. Clinical management of severe acute respiratory infection (SARI) when COVID-19 disease is suspected. Interim Guidance. Available at: <https://www.who.int/docs/default-source/coronaviruse/clinical-management-of-novel-cov.pdf>. Accessed April 14, 2020.
4. Uhlén M, Fagerberg L, Hallström BM, et al. Proteomics. Tissue-based map of the human proteome. *Science* 2015;347:1260419.
5. Chen H, Guo J, Wang C, et al. Clinical characteristics and intrauterine vertical transmission potential of COVID-19 infection in nine pregnant women: a retrospective review of medical records. *Lancet* 2020;395:809–15.
6. Qiu L, Liu X, Xiao M, et al. SARS-CoV-2 is not detectable in the vaginal fluid of women with severe COVID-19 infection. *Clin Infect Dis* 2020. [Epub ahead of print].

© 2020 Elsevier Inc. All rights reserved. <https://doi.org/10.1016/j.ajog.2020.04.038>