#### **REVIEW ARTICLE**

# Gnathic osteosarcomas: Review of literature and report of two cases in maxilla

#### Antony George, Varghese Mani

Department of Oral and Maxillofacial Pathology, Mar Baselios Dental College, Kothamangalam, Ernakulum, Kerala, India

#### Address for correspondence:

Dr. Antony George, Department of Oral and Maxillofacial Pathology, Mar Baselios Dental College, Kothamangalam - 686 691, Ernakulum, Kerala, India E-mail: drantgeo@gmail.com

#### ABSTRACT

Primary neoplasms of the skeleton are rare, accounting for 0.2% of overall human tumor burden. Osteosarcoma (OS) accounts for 15-35% of all primary bone tumors, while gnathic osteosarcomas (GOS) represent 4-8% of all osteosarcomas. GOS shows a predilection for men, a peak incidence of 33 years, and affects the mandible more than the maxilla. We review the scientific literature for a better understanding of the clinical, radiographic, and histopathological features of GOS, along with its etiology, staging, treatment protocol, prognosis, and survival. Evidence from molecular research suggests that it is a differentiation disease that disrupts osteoblasts differentiation from mesenchymal stem cells. The classical radiographic finding of a "sunburst" appearance is appreciated only in 50% of GOS. The universally accepted staging system is not commonly used due to the rarity with which they metastasize to the regional lymph nodes. A number of distinct histopathological subtypes have been described, of which osteoblastic GOS are most common. The treatment protocol is multimodal consisting of preoperative chemotherapy followed by surgery and postoperative chemotherapy, and has a 60-70% fiveyear survival rate. We present two case reports of osteosarcoma involving the maxillary that were initially misdiagnosed as peripheral giant cell granuloma and osteoma of the maxilla, respectively. These case reports demonstrate the diverse clinical, radiographic, and histopathological features that can be encountered in GOS.

Key words: Bone tumor, gnathic, jaw, maxilla, metastasis, osteogenic sarcoma, osteosarcoma, prognosis, recurrence, staging, treatment

#### INTRODUCTION

Osteosarcoma (synonym: osteogenic sarcoma) is a primary malignant bone tumor characterized by direct formation of disorganized immature woven bone from mesenchymal tumor cells.<sup>[1-6]</sup> Osteosarcomas (OS) accounts for 15–35% of all primary bone tumors and is the most common nonhemopoietic primary malignant bone tumor of children and adolescence. Gnathic osteosarcomas (GOS) are relatively rare and represent 4–8% of all the OS.<sup>[1,2,4-8]</sup>

The age-specific frequencies and incidence rates of OS are bimodal; 75% occur between 15 and 25 years, with the

Acce	ess this article online
Quick Response Code:	Website: www.jomfp.in
	DOI: 10.4103/0973-029X.84476

characteristic site for its development being the metaphyseal growth plates of long tubular bones of the lower limbs (femur, tibia, and humerus).<sup>[5,6]</sup> The second peak is observed in adults above 50 years, with the tumor developing in the axial skeleton and flat bones (vertebrae and pelvic bone).<sup>[1,5]</sup> More rarely extraskeletal OS arise in soft tissues, commonly the thigh, upper extremity, and retroperitoneum.<sup>[9]</sup> Men develop OS more frequently than women (ratio 1.5:1)<sup>[4-6,10]</sup>; 60% of GOS occur in males and the peak incidence is observed in the third to fourth decade (33 years). They show a predilection for mandible; however, some studies found that it affects the mandible and maxilla almost equally.<sup>[1,4,5,10,11]</sup> Mandibular tumors arise more frequently in the horizontal ramus, while the maxillary lesions are commonly discovered in the alveolar ridge, sinus floor, and palate.<sup>[5,12]</sup>

Majority of this primary bone malignancy arise de novo, but some apparently develop in association with Paget's disease, fibrous dysplasia, bone infarcts, chronic osteomyelitis, trauma, viral infection, or on exposure to high-dose radiation.<sup>[1,6,7,10]</sup> It has also been associated with metallic implants, joint prostheses, and in genetic syndromes such as Li–Fraumeni syndrome, hereditary retinoblastoma, and Rothmund–Thomson syndrome.<sup>[1,7,9-12]</sup> Emerging evidence from molecular research suggests that OS is a differentiation disease caused by genetic and epigenetic changes that disrupt osteoblast differentiation from mesenchymal stem cells. Nearly 70% of OS display a multitude of cytogenetic abnormalities including haploidy in chromosomes 1p11-p13, 1q11-q12, 1q21-q22, 11p14-p15, 14p11-p13, 15p11-p13, 17p, and 19q13; gain of chromosome 1; loss of chromosomes 9, 10, 13, and 17; and amplification in chromosomes 6p12-p21, 17p11, and 12q13-q14.<sup>[13]</sup>

Swelling, gnawing pain, and general discomfort are the usual nonspecific clinical findings.<sup>[2,5,10,12]</sup> Radiographic findings vary from dense sclerotic to mixed (moth-eaten or cumulus cloud) to radiolucent lesion.<sup>[1,5,10]</sup> The classical radiographic finding is that of a "sunray" or "sunburst" appearance, due to rapid osteophytic bone formation creating small radiating streaks from the bone surface. But this appearance is appreciated in only 50% of GOS and is best observed in occlusal radiographs and computerized tomography (CT) scans.<sup>[2,5,7,10,12]</sup> Codman's triangle may be identified, formed due to elevation of periosteum over the expanding tumor mass in a tent-like fashion.<sup>[10]</sup> Ortho pantograph (OPG) may show Garrington's sign that represents widening of the periodontal ligament space around the affected teeth due to tumor infiltration, along with tapered resorption of the root apex.[2,5,7,10]

Staging a tumor helps estimate the prognosis of the patient, and it incorporates the degree of differentiation and distant metastasis.<sup>[1]</sup> The universally accepted TNM staging system is not commonly used for sarcomas because of the rarity with which they metastasize to the regional lymph nodes. The Musculoskeletal Tumor Society Staging System [Table 1] and the American Joint Committee on Cancer (AJCC) Staging System [Table 2] have gained acceptance for OS staging.<sup>[1,6,14]</sup> AJCC 2006 staging system is based on tumor size (T), regional lymph node (N), distant metastasis (M), and histopathological grade (G). The anatomic extent of the tumor is subdivided into intracompartmental (A) and extracompartmental (B), depending on whether the tumor is confined within the cortex or is invading beyond the cortex.<sup>[1,6,14]</sup>

OS show a broad spectrum of histopathological features, with common characteristics of sarcomatous stroma having atypical neoplastic osteoblasts that produce tumor osteoid arranged in a disorderly irregular fashion, sometimes in solid sheets, along with varying degree of anaplastic fibroblast, cartilage, and myxomatous tissues.<sup>[1,4,5,10,12]</sup> A number of distinct histopathological subtypes of OS have been described [Table 3].<sup>[1,6,10,12]</sup> Osteoblastic OS is the most common subtype reported in the long bones of children. Nearly 60% of GOS are osteoblastic, 34% fibroblastic,

Table 1: Musculoskeletal Tumor Society staging system

		-	
Stage IA:	Low grade	Intracompartmental	No metastasis
Stage IB:	Low grade	Extracompartmental	No metastasis
Stage IIA:	High grade	Intracompartmental	No metastasis
Stage IIB:	High grade	Extracompartmental	No metastasis
Stage III:	Any grade	Any site	Metastasis

# Table 2: American Joint Committee on Cancer Staging System (2006)

TX:	Primary tumor cannot be assessed	
T0:	No evidence of primary tumor	
T1:	Tumor <8 cm in greatest dimension	
T2:	Tumor >8 cm in greatest dimension	
T3:	Discontinuous tumors in the primary bone site	
NX:	Regional lymph nodes cannot be assessed	
N0:	No regional lymph node metastasis	
N1:	Regional lymph node metastasis	
MX:	Distant metastasis cannot be assessed	
M0:	No distant metastasis	
M1a:	Distant metastasis to lung	
M1b:	Distant metastasis to other distant sites	
GX:	Grade cannot be assessed	
G1:	Well differentiated—low grade	
G2:	Moderately differentiated—low grade	
G3:	Poorly differentiated—high grade	
G4:	Undifferentiated—high grade	
Stage IA:	T1 N0 M0 G1,2	
Stage IB:	T2 N0 M0 G1,2	
Stage IIA:	T1 N0 M0 G3,4	
Stage IIB:	T2 N0 M0 G3,4	
Stage III:	T3 N0 M0 Any G	
Stage IVA:	Any T N0 M1a Any G	
Stage IVB:	Any T N1 Any M Any G	
	Any T Any N M1b Any G	

#### Table 3: Histopathological subtypes of osteosarcomas

· · · · · · · · · · · · · · · · · · ·
Central (Medullary)
Conventional osteosarcoma
Chondroblastic
Fibroblastic
Osteoblastic
Telangiectatic osteosarcoma
Intraosseous well-differentiated osteosarcoma
Small cell osteosarcoma
Low-grade central osteosarcoma
High-grade central osteosarcoma
Secondary osteosarcoma
Surface (Peripheral)
Parosteal (juxtacortical) well-differentiated osteosarcoma
Periosteal osteosarcoma
High-grade surface osteosarcoma

and less than 10% chondroblastic.<sup>[1,5,7,10,12]</sup> Most authorities currently believe that even if a malignant bone tumor is chiefly composed of malignant cartilage, it should be designated as OS if significant malignant tumor osteoid can

be identified, because the clinical course of the lesion will be that of OS rather than that of a chondrosarcoma that has a better prognosis.<sup>[4,5,10,12]</sup>

The modern treatment protocol for OS is multimodal, consisting of preoperative chemotherapy followed by extensive surgery and postoperative chemotherapy.<sup>[3,12,15]</sup> Drugs commonly used for chemotherapy are high-dose combinations of methotrexate, cisplatin, adriamycin, doxorubicin, and ifosfamide. Unfortunately, 40% develop multidrug resistance, and drugs such as vincristine, bleomycin, and dactinomycin are found to be ineffective.<sup>[6,12]</sup> The tumor is radio-resistant at standard doses, and radiotherapy plays no significant role.<sup>[6,10]</sup> Due to the high frequency of local micrometastases, the survival rate of OS patients is 12–20% with surgery alone, while it improves to 60–70% when combined with chemotherapy. Recurrence rate is as high as 25% if adequate clear surgical margins are not achieved.<sup>[6]</sup>

The prognosis is more favorable for mandibular OS in comparison to those arising in the maxilla, with the maxillary antral tumors having the worst prognosis. Chondroblastic subtype is associated with a better prognosis than other histopathological variants.<sup>[5,10,15]</sup> Patients with nonmetastatic OS have 70% five-year survival rate, while patients with metastasis or recurrence have a poorer prognosis with only 20% surviving at 5 years.<sup>[3,12,15]</sup> The average survival after recurrence is less than 1 year.<sup>[12]</sup> The most common site for metastasis is the lungs where they appear as small pulmonary nodules.<sup>[6,12]</sup> Achieving complete surgical resection of metastatic pulmonary nodules improves 5-year survival to 45%.<sup>[6]</sup>

We present two diverse case reports of OS involving the maxillary jaw in a 54-year male and a 43-year female who were clinically and radiographically misdiagnosed. They were reported histopathologically after wide surgical excision as chondroblastic OS and osteoblastic OS, respectively.

#### **CASE REPORTS**

#### Case 1

#### Clinical details

A 54-year-old otherwise healthy businessman reported to a dental practitioner with mobility of upper right teeth and pain on chewing since 2 weeks. On intraoral examination, he was clinically diagnosed to have localized periodontitis with gingival swelling and grade II mobility of 14 (right maxillary first premolar). OPG showed localized alveolar bone loss and widening of the periodontal ligament space in relation to 14 [Figure 1a]. Extraction of 14 along with excision of the gingival swelling was done under local anesthesia and antibiotic coverage. Excised gingival lesion on histopathological examination was reported as peripheral giant cell granuloma. Recurrence of the lesion occurred at the same site within 10–12 days, and he was advised reexcision. After 1 month, he reported to our primary health care center for surgical excision of the said gingival lesion. Clinical examination revealed a  $4 \times 5$  cm well-defined firm sessile asymptomatic gingival swelling in 13–15 regions (right maxillary canine to second premolar), overhanging the 14 extraction socket and covering the cervical third of 13 and 15. The surface was smooth, interspersed with erosive areas, having grayish white to pale pink mucosa [Figure 1b]; 13 and 15 were caries free and had grade I mobility. Regional lymph nodes were not palpable.

#### Biopsy

A wide surgical excision with extraction of 13 and 15 along with interdental alveolar bone septal osteotomy was performed under general anesthesia. No perforation to maxillary sinus or erosion of palatal bone was noted. Primary closure of surgical site was done using buccal flap.

#### Histopathological report

The hematoxylin and eosin (H and E) sections showed lobular areas of chondroblastic differentiation with atypical chondrocytes and chondroblasts, and actively proliferating fibroblast showing nuclear and cellular pleomorphism [Figure 1c]. Peripheral areas of few of these lobular areas showed formation of disorganized woven immature bone [Figure 1d]. Focal areas of atypical haphazardly arranged spindle-shaped cells with myxomatous areas and few diffuse bizarre multinucleated giant cells were seen. Based on these varied histopathological findings, a diagnosis of chondroblastic OS was given. Previous histopathological slides could not be reviewed.

#### Treatment

No characteristic bone changes could be detected on CT examination. Chest X-ray was reviewed for metastatic lesions in the lungs and none was detected.

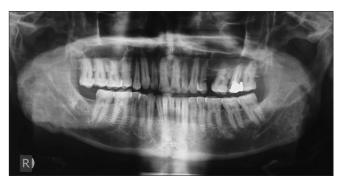

Figure 1a: Ortho pantograph

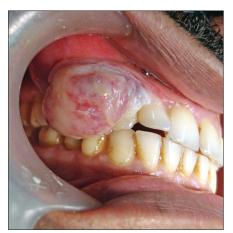

Figure 1b: Clinical appearance

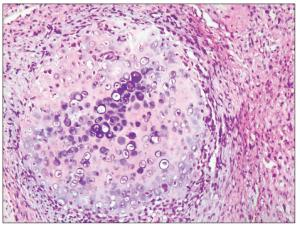

**Figure 1c:** Photomicrograph (×10) showing lobular areas of neoplastic cartilage (H and E section)

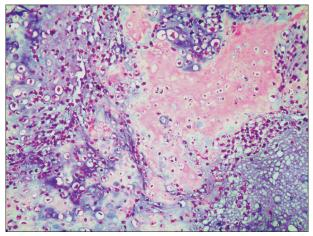

Figure 1d: Photomicrograph (10×) showing tumor osteoid in neoplastic cartilage (H and E section)

Case was referred to higher oncology center where partial maxillectomy and adjuvant chemotherapy were performed. After 1.6 years, the patient is doing well with no reported recurrence.

### Case 2

#### Clinical details

A 43-year-old otherwise healthy housewife reported to a head and neck surgeon with a chief complaint of right nasal obstruction since 1 month. Routine paranasal sinus x-ray showed a dense sclerotic radiopaque mass obliterating the right maxillary sinus with deviated nasal septum. On clinical reevaluation at our primary health care center, a mild facial swelling along with mild proptosis of right eye with no apparent restriction of eye movements or vision was noted. Intraoral examination showed obliteration of the entire right buccal sulcus by a diffuse bony hard mass covered by a normal appearing oral mucosa; 16 (right maxillary first molar) had deep mesial class II carious lesion, with extrusion of 16 and 18 (right maxillary third molar). Grade I painless mobility of 16 and 15 was noted; 46 and 48 (right mandibular first and third molar) were missing with a history of extraction after carious exposure 6-8 years ago. Regional lymph nodes were not palpable. OPG showed dense to mixed sclerotic radiopaque mass of the right maxillary sinus along with widening of the periodontal ligament space of 15-18 [Figure 2a]. CT scan showed mixed sclerotic mass involving the right maxilla and nasal cavity with involvement of infraorbital floor, nasal cavity, frontal, sphenoidal, and ethemoidal sinuses and was reported as osteoma of maxilla [Figure 2b].

# Biopsy

The patient underwent excision and curettage of the mass through a Fergusons incision under general anesthesia. One single large mass of bone within the maxillary sinus and multiple bits of bony tissue were curetted piecemeal. The inferior orbital floor was involved and was reconstructed using mandibular cortical bone graft to prevent eyeball intrusion into surgical defect.

#### Histopathological report

Given (H and E) sections showed sheets of disorganized woven immature bone and round cells having large vesicular nucleus and scanty cytoplasm [Figure 2c]. Focal areas of few bizarre multinucleated giant cells were seen. Few areas of irregular calcified spicules along with many areas of disorganized darkly stained immature bone with irregular margins having an acid-etched-glass appearance were present [Figure 2d]. A diagnosis of osteoblastic OS was given.

#### Treatment

No metastatic lesions were identified on a chest x-ray. Case was referred to higher oncology center where extensive surgery with adjuvant chemotherapy was done. After 1 year, the patient is doing reasonably well (under treatment for severe mental depression) and no recurrence or distant metastasis has been identified.

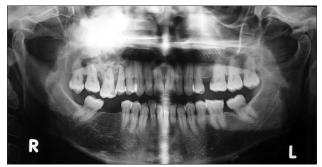

Figure 2a: Ortho pantograph

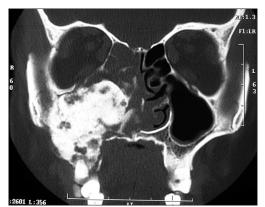

Figure 2b: Computerized tomography

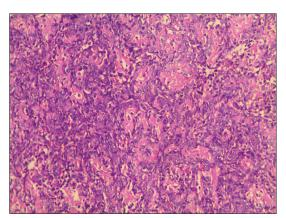

Figure 2c: Photomicrograph (10×) showing disorganized woven bone and neoplastic osteoblasts

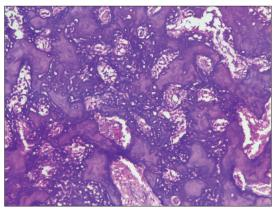

Figure 2d: Photomicrograph (10×) showing immature bone having an acid-etched-glass appearance

# CONCLUSION

OS is the second most common malignant bone tumor after multiple myeloma.<sup>[1,2]</sup> These case reports demonstrate the diverse clinical, radiographic, and histopathological features of GOS and the difficulties encountered during diagnosis. The reasons for the first case being initially misdiagnosed as peripheral giant cell granuloma could be rarity of OS clinically presenting as a well-defined sessile gingival swelling, OPG findings being ignored as no classical features were observed, and sampling error during histopathological examination. The second case reported with a chief complaint of nasal obstruction, which on CT imaging was suggestive of osteoma of maxilla possibly because of large solitary radiopaque mass with no classic OS features.

Identifying the genes and signal transduction pathways responsible for the development of OS through more molecular research may help in the development of newer diagnostic markers and help improve therapeutics, leading to better prognosis and patient survival in the future.

#### ACKNOWLEDGEMENT

Dr. Krishnan Pisharodi, Anesthetist, prepared and managed the patients. Dr. Arun Kumar, ENT Surgeon, assisted in managing the second patient.

### REFERENCES

- Raymond AK, Ayala AG, Knuutila S. Conventional osteosarcoma. In: Fletcher CD, Unni KK, Mertens F, editors. Pathology and Genetics of Tumors of Soft Tissue and Bone. 1<sup>st</sup> ed. Lyon: IARC Press; 2002. p. 264-70.
- Fernandes R, Nikitakis NG, Pazoki A, Ord RA. Osteogenic Sarcoma of the Jaws: A 10 year experience. J Oral Maxillofac Surg 2007;65:1286-91.
- 3. Amaral MB, Buchholz I, Freire-Maia B, Reher P, deSouza PE, Marigo HA, *et al*. Advanced osteosarcoma of the maxilla: A case report. Med Oral Pathol Oral Cir Bucal 2008;13:492-5.
- Warnock G. Malignant Neoplasms of the Gnathic Bones. In: Thompson LD, Goldblum JR, editors. Head and Neck Pathology. 1<sup>st</sup> ed. Amsterdam: Elsevier; 2006. p. 492-7.
- Angela C. Bone Pathology. In: Neville BW, Damm DD, Allen CM, Bouquot JE, editors. Oral and Maxillofacial Pathology. 3rd ed. Philadelphia: Saunders; 2009. p. 660-4..
- Picci P. Osteosarcoma (Osteogenic sarcoma). Orphanet J Rare Dis 2007;2:6-10.
- Ogunlewe MO, Ajayi OF, Adeyemo WL, Ladeinde AL, James O. Osteogenic sarcoma of the jaw bones: A single institution experience over a 21-year period. Oral Surg Oral Med Oral Pathol Oral Radiol Endo 2006;101:76-81.
- August M, Magennis P, Dewitt D. Osteogenic sarcoma of the jaws: Factors influencing prognosis. Int J Oral Maxillofac Surg 1997;26:198-204.
- 9. Bane BL, Evans HL, Ro JY, Carrasco CH, Grignon DJ, Benjamin RS, *et al.* Extraskeletal osteosarcoma. Cancer 1990;66:2762-70.
- 10. Rajendran R. Benign and malignant tumors of the oral cavity. In: Rajendran R, Sivapathasundaram B, editors. Shafer's Textbook

Journal of Oral and Maxillofacial Pathology: Vol. 15 Issue 2 May - Aug 2011

of Oral Pathology. 6th ed. Amsterdam: Elsevier; 2009. p. 169-73.

- 11. McGuff HS, Heim-Hall J, Holsinger FC, Jones AA, O'Dell DS, Hafemeister AC. Maxillary osteosarcoma associated with a dental implant. Am Dent Assoc 2008;139:1052-9.
- Zarbo RJ, Carlson ER. Malignancies of the Jaws. In: Regezi JA, Sciubba JJ, Jordan RK, editors. Oral Pathology. 5th ed. St. Louis: Saunders; 2008. p. 315-21.
- Tang N, Song W, Luo J, Haydon RC, He TC. Osteosarcoma development and stem cell differentiation. Clin Orthop Relat Res 2008;466:2114-30.
- Greene FL, Compton CC, Fritz AG, Shah JP, Winchester DP. AJCC Cancer Staging Atlas. New York: Springer; 2006. p. 185-9.
- 15. Nielsen GP, Rosenberg AE. Update on bone forming tumors of the head and neck. Head Neck Pathol 2007;1:87-93.

How to cite this article: George A, Mani V. Gnathic osteosarcomas: Review of literature and report of two cases in maxilla. J Oral Maxillofac Pathol 2011;15:138-43.

Source of Support: Nil. Conflict of Interest: None declared.