

IMAGES IN CLINICAL RADIOLOGY

The Tree That Hides the Forest

Sammy Tawk and Benoît Ghaye

Keywords: Chest radiography; mediastinal lines; spondylitis; atypical presentation

A 22-year-old previously healthy male patient presented to the emergency department with a two-month history of fatigue, low-grade fever and progressive dyspnea. Chest radiography showed a large left pleural effusion with subtle bilateral enlargement of the superior mediastinum (**Figure 1**, arrows). Thoracentesis was performed for therapeutic and diagnostic purposes. Pleural fluid analysis was consistent with lymphocyte-rich exudate.

Computed tomography (CT) of the chest revealed a pre-vertebral sub-ligamentous collection, extending bilaterally, and predominantly on the left (**Figure 2**, arrows) with an associated pleural effusion. Sagittal reformatted CT image in bone window showed extensive lysis of T4, T5, and T6 vertebral bodies, with some peripheral sclerosis and mild decrease in T5–T6 and T6–T7 disk height (**Figure 3**, arrows).

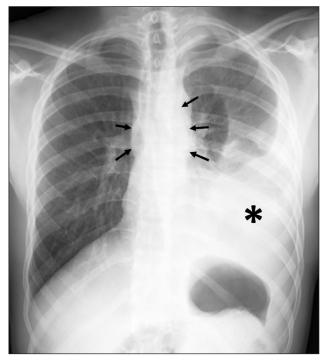

Figure 1: Postero-anterior (PA) chest radiograph showing large left pleural effusion (asterisk) and bilateral bulging of paraspinal lines (arrows).

Cliniques Univeristaires Saint-Luc, BE Corresponding author: Sammy Tawk (tawk.sammy@gmail.com)

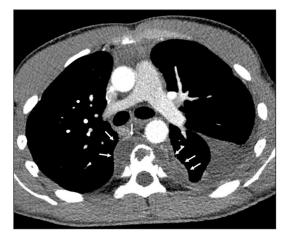

Figure 2: Contrast medium-enhanced axial CT scan of the chest (mediastinal window) at the pulmonary artery bifurcation level, showing the left pleural effusion (asterisk) as well as the pre-vertebral collections (arrows).

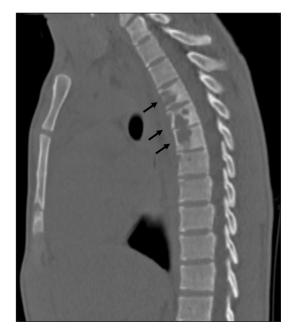

Figure 3: Reformatted sagittal CT scan image of the chest (bone window), showing extensive erosion involving the anterior aspect of three mid thoracic vertebral bodies (arrows). Note the subtle interrupted sclerotic margins as well as slight loss of height of the intervertebral disks in the affected segments.

Imaging findings were consistent with tuberculous spondylodiscitis (confirmed by microbiological studies), an associated prevertebral collection and reactive left pleural effusion.

Tuberculous spondylodiscitis, also known as Pott's disease, refers a to spinal infection caused by mycobacterium tuberculosis. It is characterized by an insidious onset and gradual progression of the disease compared to pyogenic spondylodiscitis. Although the final diagnosis can only be made by direct analysis of the infected tissue, constellation of radiological findings, clinical manifestations and blood tests results can suggest the diagnosis with high degree of confidence [1].

Competing Interests

The authors have no competing interests to declare.

Reference

 Lee, KY. Comparison of pyogenic spondylitis and tuberculous spondylitis. *Asian Spine Journal.* 2014 Apr 1; 8(2): 216–23. DOI: https://doi.org/10.4184/ asj.2014.8.2.216

How to cite this article: Tawk, S and Ghaye, B. The Tree That Hides the Forest. *Journal of the Belgian Society of Radiology*. 2018; 102(1): 38, pp. 1–2. DOI: https://doi.org/10.5334/jbsr.1539

Submitted: 15 March 2018

Accepted: 25 March 2018 Publish

Published: 19 April 2018

Copyright: © 2018 The Author(s). This is an open-access article distributed under the terms of the Creative Commons Attribution 4.0 International License (CC-BY 4.0), which permits unrestricted use, distribution, and reproduction in any medium, provided the original author and source are credited. See http://creativecommons.org/licenses/by/4.0/.

]u[Journal of the Belgian Society of Radiology is a peer-reviewed open access journal published by Ubiquity Press.

