



Since January 2020 Elsevier has created a COVID-19 resource centre with free information in English and Mandarin on the novel coronavirus COVID-19. The COVID-19 resource centre is hosted on Elsevier Connect, the company's public news and information website.

Elsevier hereby grants permission to make all its COVID-19-related research that is available on the COVID-19 resource centre - including this research content - immediately available in PubMed Central and other publicly funded repositories, such as the WHO COVID database with rights for unrestricted research re-use and analyses in any form or by any means with acknowledgement of the original source. These permissions are granted for free by Elsevier for as long as the COVID-19 resource centre remains active.



## Multiple myelomas in cats

**Fikry Hanna** BVSc, MRCVS, CERT SAO

3 Rosebery Avenue, Eastbourne,  
East Sussex BN22 9QA,  
United Kingdom

Multiple myelomas are uncommon neoplasms of the bone marrow of cats [Weber NA, Tebeau CS (1998) An unusual presentation of multiple myeloma in two cats. *Journal of the American Animal Hospital Association* 34 (6), 477–483]. Nine cats diagnosed with multiple myelomas were retrospectively identified over a 16-year period (1986–2002). Cats with multiple myelomas were older than 7 years (mean age 11.7 years); six males and three females were affected (2.1), but no breed predisposition was evident. Treatment of multiple myelomas consisted of supportive management in the nine cats and anti-neoplastic therapy in eight cats. Supportive treatment consisted of maintaining hydration, renal function and antimicrobial therapy even when there was no sign of infection. Anti-neoplastic therapy with melphalan and prednisolone was carried out in eight cats. Three failed to respond to treatment and five responded to treatment, but the response was only partial and temporary in one cat. The five cats that responded were improved clinically and had reduced serum protein levels. Five out of eight cats (63%) responded to chemotherapy, and it appeared to be complete in four cats and partial in one cat. Survival time in those cats was 15, 4, 17 and 24 months.

Date accepted: 13 December 2004

© 2005 ESFM and AAEP. Published by Elsevier Ltd. All rights reserved.

**M**ultiple myelomas are plasma cell neoplasms of the bone marrow (Osborne et al 1968). Reports of multiple myeloma in cats are infrequent; there are 34 reported cases with no series describing more than six cats (MacEwen and Hurvitz 1977). Multiple myeloma accounts for less than 1% of feline haematopoietic neoplasm and plasmacytomas are rarer than multiple myelomas (Eastman 1996, Jacobs 1994).

Plasma cell tumours originating in the bone marrow and involving other organs are multiple myelomas, while solitary plasma cell tumours in organs other than bone marrow are plasmacytomas. They usually occur in aged cats, with no breed or sex predisposition (Jacobs 1994, Eastman 1996, Vail 2000). Neoplastic plasma cells secrete large amounts of paraproteins that appear as a monoclonal spike in serum protein electrophoresis commonly in the gamma globulin region (Weber and Tebeau 1998). There appears to be no relationship with feline leukaemia virus (FeLV) or feline immunodeficiency virus (FIV) (Jacobs 1994, Weber and Tebeau 1998, Vail 2000).

Presenting signs tend to be insidious in onset and non-specific, including depression, anorexia and weight loss. There have also been isolated

cases with hindlimb paresis, ataxia or lameness (Mills et al 1982, Jacobs 1994, Weber and Tebeau 1998, Bienzle et al 2000).

There is little information on the responsiveness of multiple myeloma to chemotherapy; these patients are severely immunocompromised (Vail 2000). This, combined with administration of immunosuppressive drugs, indicates the need for concurrent administration of antibiotics at the beginning of therapy to prevent opportunistic bacterial infection (Eastman 1996, Weber and Tebeau 1998). The disease is usually progressive and fatal (Eastman 1996).

Complications of multiple myelomas seen in this cat study were similar to those seen by Hammer and Couto (1994) in the dog. They included renal failure, haemostatic abnormalities, infection and spinal cord compression.

Diagnosis of multiple myelomas requires meeting at least two of the following criteria:

1. Paraproteinaemia or monoclonal gammopathy.
2. Radiographic evidence of osteolytic bone lesions.
3. Bence Jones proteinuria.

4. Greater than 5% neoplastic plasma cells in the bone marrow.

These criteria were originally developed for use in the dog by MacEwen and Hurvitz (1977), although they have also been applied to the cat.

The purpose of this study was to describe nine cases of multiple myelomas in the cat, to show that multiple myelomas can co-exist with other conditions, and with polyclonal gammopathy, and to classify multiple myelomas to establish prognostic criteria.

## Material and methods

A retrospective medical records search based on the diagnosis of myelomas was performed for nine cats between 1986 and 2002; all nine cats were referred and treated by the author.

Parameters abstracted from each cat's medical record: age, breed, sex, complete blood haematological and biochemical analysis results, feline leukaemia, feline immune deficiency and coronavirus (FIP) antibody titre test results, relative serum viscosity readings, serum protein electrophoresis and agar gel immunoelectrophoresis results, radiological findings, bone marrow aspiration cytologies or biopsy findings, routine urinalysis, urine electrophoresis and urine heat precipitation test results.

The owners were questioned about the medical history of the animal. Each cat underwent a full clinical, orthopaedic and neurological examination.

Haemoglobin and total white cell count were measured on a Sysmex 520 impedance counter (Vet Lab), packed cell volume (PCV) was measured by microhaematocrit, and MCV and MCHC derived arithmetically. Differential white cell counting was performed by microscopy.

All biochemistry analyses were performed by standard methods on a I lab 600 clinical chemistry system (Instrumentation Laboratories, Vet Lab). This included creatinine, and blood urea nitrogen calcium values (including ionised calcium). Serum electrophoresis was performed in all cats using the technique described by Kerr (1991): protein fractions were separated on a polyacrylamide gel at pH 8.4. The dried and stained gel was then scanned by a densitometer to produce the typical electrophoretic trace. This was compared to the normal patterns for the species.

Immunoelectrophoresis to determine the class of paraprotein using the technique by Schultz and Adams (1978) was performed in three cats.

Following electrophoretic separation of serum proteins, troughs were cut into the agarose gel parallel to the separated serum proteins. Antisera specific for each of the major Ig classes were loaded into the troughs and the gel was incubated for 24 h. The antiserum diffused from the trough and formed an arc of precipitation where it encountered specific antigen.

Urine was analysed in all cats using Nephur-6 test chemical strips (Roche-Vet Lab), specific gravity was measured by refractometry. Bacteriology was carried out by standard bacteriological culture methods.

Urine was also evaluated for the presence of light chains of myeloma proteins (Bence Jones) by heat precipitation methods described by Terry et al (1973).

Urine was heated to 40–60°C. If Bence Jones proteins are present a protein precipitation is observed which redissolves on boiling at 100°C and reprecipitates on cooling again from 85 to 60°C. Light chains appear electrophoretically as homogeneous band. Relative serum viscosity was determined by the RBC pipette method as described by Wright and Jenkins (1970).

The red cell pipette was filled by suction of 1 ml of plasma from a standard tube. The time flow between the lines immediately above and below the bulb reservoir was recorded, the flow time of the plasma in seconds was divided by the flow time for water in seconds, this gave the relative viscosity of the plasma carried at room temperature. The normal flow of water is 90 s, 2–3 min for normal plasma.

Thoracic and abdominal radiography was performed in all cats and survey bone radiography was performed in all cats to evaluate the presence of osteolytic bone lesions. Contrast myelography was performed in two cats.

Ante-mortem surgical bone marrow aspirates were collected in eight cats (cases 1, 3, 4, 5, 6, 7, 8 and 9) with a Jamshidi bone marrow biopsy needle. The anatomical sites that were aspirated differed in different cats were: case 1 (L4/L5), case 3 (L6/L7), case 6 (C2/C3/C4), case 8 (left proximal tibia), case 9 (L5 and left and right stifles). The anatomical site of aspiration was based on the suspected sites of multiple myelomas noted on the radiographs (as in the five cases described above) or the most accessible site for bone aspiration as in cases 4, 5 and 7 where the proximal humerus was aspirated.

A post-mortem section of the affected bone was sampled for histopathology in cases 1, 2, 4, 8 and 9. They were fixed in 10% neutral buffered

formalin, decalcified in 20% formic acid, embedded in paraffin wax and sections were stained with haematoxylin and eosin.

Initial treatment included intravenous administration of sodium chloride 0.9% or lactated Ringer's solution, to correct dehydration if present and improve renal perfusion. Supportive treatments including antibiotics, diuretics and vasodilators were prescribed in individual cases as follows. Nitroglycerine ointment (1 cm topically every 6 h) to help heart conditions if present. Methylprednisolone sodium succinate (30 mg/kg body weight, IV) initially, followed by two treatments of 15 mg/kg body weight, IV every 6 h. Therapy was used to relieve spinal cord compression if present. Therapy for hypercalcaemia, if present, consisted of rehydration with intravenous saline. Cage immobilisation to induce rest was employed if pathological fractures were present.

### **Anti-neoplastic therapy**

Therapy included melphalan (Alkeran; Wellcome) at a dose of (0.1 mg/kg) 0.5 mg (¼ tablet) melphalan 2 mg, once daily for 14 days, then every other day until clinical improvement or leukopenia developed. This was followed by a continuous maintenance therapy of (0.1 mg/kg) 0.5 mg (¼ tablet) melphalan 2 mg once every 7 days.

Melphalan therapy was combined with prednisolone (Prednicare; Animalcare) given at a dose of 0.5 mg/kg of body weight orally once daily. To cats which presented with leukopenia in addition to anaemia, melphalan was given at a dose of 0.1 mg/kg of body weight orally (¼ tablet) melphalan 2 mg, every 3 days.

If severe leukopenia developed melphalan was discontinued, but prednisolone continued. When WBC counts returned to normal the cats recommenced melphalan at a maintenance dose ¼ of a tablet weekly.

Patients were seen initially at weekly intervals for 4 weeks, and monthly thereafter, when no more improvement could be achieved the frequency of assessment was usually reduced to every 2–3 months.

Owners were questioned at each consultation on the degree and duration of the clinical signs after starting the treatment (eg, anorexia, lameness, weakness, lethargy).

An initial complete blood cell count and serum protein were repeated at weekly intervals for 4 weeks, then monthly for 3 months and 6 monthly

thereafter. Liver enzymes were measured in order to evaluate hepatotoxicity before starting the treatment, then at the same time as testing for cell count and serum protein.

A good response to therapy was based on:

- (a) Clinical reduction in the presenting signs (ie, lameness, weakness, anorexia, dyspnoea, melena, haematuria and bone pain).
- (b) Laboratory evidence of response to therapy (ie, reduction in serum total protein).
- (c) Radiographic evidence of response to therapy (ie, reduction or complete absence of lucent lesions).

Cats were classified into those with more aggressive disease and those with less aggressive disease on the basis of the system proposed by Matus *et al* 1986. These criteria were originally developed for use in the dog.

Prognostic criteria were based on:

1. Clinical stage of multiple myeloma (ie, PCV value, serum calcium level, extent of radiographic evidence of boneless, light chains of myeloma protein (Bence Jones) in the urine, changes in the serum protein level and renal abnormalities).
2. Response to therapy (ie, marked improvement, temporary or little improvement and no improvement).

Our criteria for complete remission are transient or absence of clinical signs, insignificant or complete absence of lucency on the radiographs of the effected bone and return of serum protein level to normal when re-measured 8 weeks after treatment and partial when the above mentioned criteria were not achieved.

## **Results**

In the nine cats, clinical signs included lethargy and anorexia (7/9, 78%); polyuria and polydypsia (4/9, 44%); lameness (1/9, 11%); paresis/paralysis and/or pain (4/9, 44%). CNS deficits (dementia with concurrent deficiency in mid brain or brainstem) were documented in three out of nine cats (33%) (Table 1).

Common metabolic abnormalities included hyperglobulinaemia (globulin > 50 g/l) in all cats, renal azotaemia (creatinine > 110 µmol/l) in four out of nine (44%) cats, hypercalcaemia (calcium > 3.00 mmol/l) in three out of nine (33%) cats. Ionised calcium (> 5.7 mg/dl) in

**Table 1.** Summary of clinical findings radiographic findings and ante mortem needle aspirate findings

Case	Breed	Age	Sex	Presenting signs	Radiographic signs	Bone marrow aspirate
1	Domestic shorthair	11 yrs	m	Lethargy, anorexia intraocular haemorrhage and extensor rigidity of the hindlimbs	Multiple lucent lesions L4, L5 and L6.	Plasma cell infiltration
2	Domestic shorthair	10 yrs 6 mo	f	Lethargy, anorexia respiratory dysnoea muffled heart sounds, melena, haematuria ataxia / paresis of the hindlimbs for 2 weeks which progressed to complete paralysis at the time of presentation	General loss of contrast, linear and nodular densities in the lungs, blurring of the pulmonary vasculature, distended bladder, lucent lesions at the lumbar spine, oblique fracture through the lucent defect at L4 vertebra	Not performed
3	Domestic shorthair	8 yrs 6 mo	m	Anorexia, weight loss, depression and posterior paraparesis ataxia	Multiple focal lucency L6 and L7, myelography showed interruption of the dye columns over L6 and L7 vertebrae.	Plasma cell infiltration
4	Siamese	9 yrs	m	Weight loss, intraocular haemorrhage seizures (papillary reflexes normal) pacing and aggression	No abnormalities	Plasma cell infiltration
5	Siamese	7 yrs 6 mo	m	Anorexia, weight loss, cervical rigidity mental depression, disorientation and blindness.	No abnormalities	Plasma cell infiltration
6	Domestic shorthair	8 yrs	f	Chronic diarrhoea for 3 months anorexia and quadraparesis	Lucent defects C2/C3/C4 vertebrae- myelography showed elevation of the dye column over C2/C3/C4	Plasma cell infiltration
7	Burmese	9 yrs 6 mo	m	Anorexia weight loss, cervical rigidity, head nodding disorientation and dilated pupils	No abnormalities	Plasma cell infiltration
8	Domestic shorthair	14 yrs	m	Lethargy, weakness vomiting, melena cat started eating the litter from the litter tray, and marked lameness in the hindlimbs.	Lateral radiograph of the left proximal tibia showed multiple focal lucencies and oblique fracture through the proximal tibia	Plasma cell infiltration
9	Domestic shorthair	8 yrs	f	Acute onset of paraplegia, incontinence with flaccid bladder, partial anorexia, depressed local reflexes with absent pain sensation in the rear limbs	Oblique fracture through the lucent defect at L5, multiple focal lucencies at the distal femur and proximal tibia of both stifles	Plasma cell infiltration

M = male, F = female, Mo = months, Yrs = years.

three out of nine (33%) cats and hypoalbuminaemia (albumin < 25 g/l) in six out of nine (67%) cats (Table 2).

Initial pretreatment leukocyte counts were variable ranging from 2.4 to 19.4 ( $\times 10^3/l$ ) (mean,  $8 \times 10^3/l$ ; range 5–18  $\times 10^3/l$ ). Leukopenia was noted in cases 1, 4, 8 and 9. The leukocyte count

was within normal range in cases 3, 5 and 7. Leukocytosis was noted in cases 2 and 6 (Table 2).

Non-regenerative anaemia was found in cases 1, 2, 4, 8 and 9. Routine urinalysis revealed proteinuria (protein > 30 mg/dl) in (7/9, 78%) cases 2 and 9 recorded 21 and 19 mg/dl protein

**Table 2.** Summary of laboratory findings of multiple myelomas in nine cats

Parameter	Summary of laboratory findings of multiple myelomas in nine cats								
	1	2	3	4	5	6	7	8	9
Blood analysis									
WBCs ( $\times 10^9/l$ ); range 4.5–16.5	3.8	19.4	10.4	4.2	7.5	16.9	13.5	2.4	3.6
Segmented neutrophils ( $\times 10^9/l$ ); range 3–13	2.4	16.8	8.5	2.6	5.4	15.2	11.9	1.8	2.2
PCV (LIL, range 0.03–0.5)	0.15	0.19	0.35	0.25	0.34	0.45	0.43	0.22	0.23
Total protein (g/l; range 60–80)	83	91.3	89.5	112	86	93	102	85	129
Albumin (g/l; range 25–50)	18	30.8	22.4	24	24	14	33	24	43
Globulin (g/l; range 25–50)	65	60.5	67.1	88	62	79	69	61	86
BUN (mmol/l; range 3–15)	19.7	21.8	6.5	5.2	7.1	6.9	8.1	23.1	8.1
Creatinine (mol/l; range < 180)	195	189	95	65	93	79	110	199	79
Total calcium (mmol/l; range 2.0–3.0)	4.2	2.2	2.5	2.6	2.3	2.2	2.4	3.8	4.6
Ionised calcium (mg/dl; range 4.3–5.7)	8.12	4.6	4.9	5.1	4.8	4.5	4.8	7.34	8.91
Monoclonal	Yes	No	No	Yes	Yes	Yes	Yes	Yes	Not done
Polyclonal	No	Yes	Yes	No	No	No	No	No	Not done
Immunoglobulin class	Not done	Not done	IgA	Not done	Not done	Not done	IgG	IgG	Not done
Urine analysis									
Specific gravity (Reference range 1.035–1.060)	1.006	1.004	1.04	1.055	1.06	1.035	1.045	1.001	1.025
Urine sediment	Degenerative stage of tubular cellular cast	Degenerative stage of tubular cellular cast	No sediment	Occasional epithelial cells	No sediment	No sediment	No sediment	Degenerative stage of tubular cellular cast	Occasional epithelial cells
Bence-Jones proteins	Positive	Not done	Positive	Positive	Negative	Negative	Positive	Positive	Not done

in the urine, respectively (reference range, 0). Abnormalities in urinalysis included changes in specific gravity and deposition of urine sediment (see Table 2).

Electrophoresis of blood samples revealed monoclonal gammopathy in seven out of nine cats (Fig 1) and polyclonal gammopathy in two out of nine cats (cases 2 and 3). Electrophoresis of urine samples revealed polyclonal gammopathy in case 4, while blood electrophoresis revealed monoclonal gammopathy.

Light-chain protein (Bence Jones protein) was found in five out of nine (56%) cats. Serum immunoelectrophoresis to determine the immunoglobulin class was performed in three cats and found to be associated with IgG (cases 7 and 8) and IgA (case 4). Attempts to identify this protein were not made in other cases (Table 2).

Plain radiography of the thorax and abdomen performed in all cats revealed no soft tissue organ abnormalities in eight cats, but in case 2, thoracic radiography showed blurring of the pulmonary vasculature, linear and nodular densities in the lungs and general loss of contrast, typical of interstitial pulmonary pattern and cardiomegally. Abdominal radiograph showed a distended bladder. Routine thoracic and abdominal radiograph were not sufficiently diagnostic of the lytic bone lesions, therefore, close-up bone surveys are essential to detect the bone lesions.



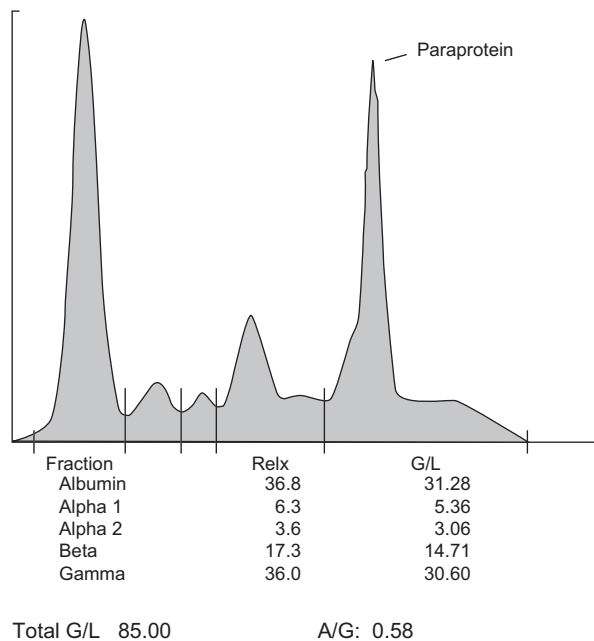

**Fig 1.** Case 8, serum protein electrophoresis. Note the narrow monoclonal spike in the gamma region.

Radiographically, skeletal lesions characterised by well-circumscribed osteolytic bone lesions were seen in the cervical spine, (case 6), the lumbar spine, (cases 1, 2, 3 and 9), the left stifle, (case 8) (Fig 2) and the left and right stifles (case 9) (Fig 3).

Contrast myelography was performed in two of the cats and revealed extradural compressive lesion caused by tissue expansion from the bone marrow in cases 6 and 3 (Fig 4).

All eight cats that had ante-mortem surgical bone biopsies exhibited plasma cell infiltration (>20% plasma cell population in bone marrow aspirate) (Table 1).

Post-mortem microscopic examination of sections of neoplasms exhibited abundant (>20%) plasma cells in the bone marrow. These cells were larger, pleomorphic and contain two or more nuclei (Fig 5).

In case 2, post-mortem histopathology of the bone biopsy exhibited abundant (>40%) plasma cells in the bone marrow, with many features of malignancy (multinucleated cells and immature nuclear features). No neoplasia was found within organs of the abdomen and/or the thorax, instead granulomatous lesions, which appeared as white foci on cut surfaces, were found in the liver, kidney, abdominal lymph nodes and spleen (Table 3). The cat also had pulmonary haemorrhage/oedema, myocardial necrosis and blood filled bladder.

Bleeding or haemorrhagic disease was observed in four cats in this study. In case 1 retinal vessels were dilated and tortuous, and intraocular haemorrhage was detected on ophthalmoscopic examination. In case 2, on clinical examination



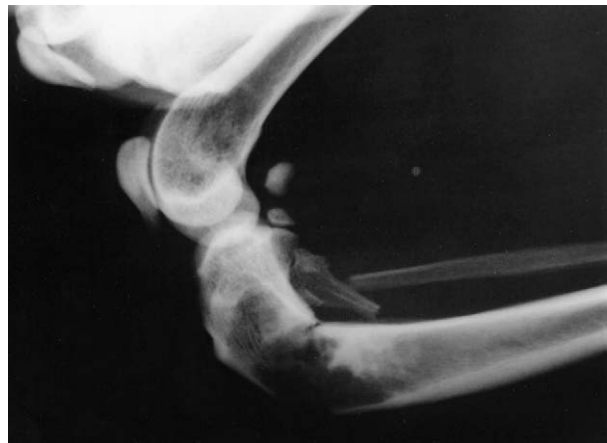

**Fig 2.** Lateral radiograph of the left stifle, showing multiple focal lucencies at the left stifle and oblique fracture through the diseased bone in the proximal tibia.



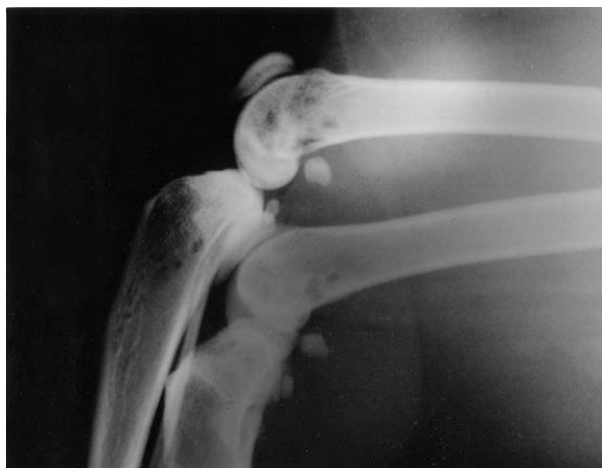

Fig 3. Lateral radiograph of the left and right stifles showing multiple focal lucencies at the left and right stifles.

there was melena and haematuria, and on post-mortem examination there was approximately 25 ml of serosanguinous fluid, mixed with clots of blood in the thoracic cavity, pulmonary haemorrhage and bladder haemorrhage. In case 4, focal areas of perivascular haemorrhage were detected in the retinas of both eyes on ophthalmoscopic examination. In case 8, melena was detected on clinical examination.

Relative serum viscosity which was determined by the RBC pipette method was in case 1, 4.51; case 2, 3.65; case 4, 5.46; and case 8, 6.18. Relative serum viscosity in clinically normal cats is reported to be <1.40.

An estimate of overall improvement was made based on all the data collected from the owners, related to clinical improvement or deterioration (eg, degree and duration of morning stiffness and stiffness related to activity, increased appetite, resolution of melena and haematuria) and our own assessment related to disease severity (eg, the degree of clinical signs (neurological, cardiac or ocular abnormalities), the degree of lucency seen on the radiographs, haematological parameters (serum protein level, liver enzymes measurement) and functional activity, eg, ability of the animal to move).

Little or no improvement was noted in cases 1, 2, 8 and 9. Temporary improvement was noted in case 4 and marked improvement in cases 3, 5, 6, and 7. Cases 3, 5, 6 and 7 were judged to be in complete remission.

In those cats with complete remission, transient or absence of the clinical signs were seen in cases 3, 5, 6 and 7, insignificant or complete absence of lucency on radiographs of the affected bone in cases 3 and 6, and return of serum protein level to

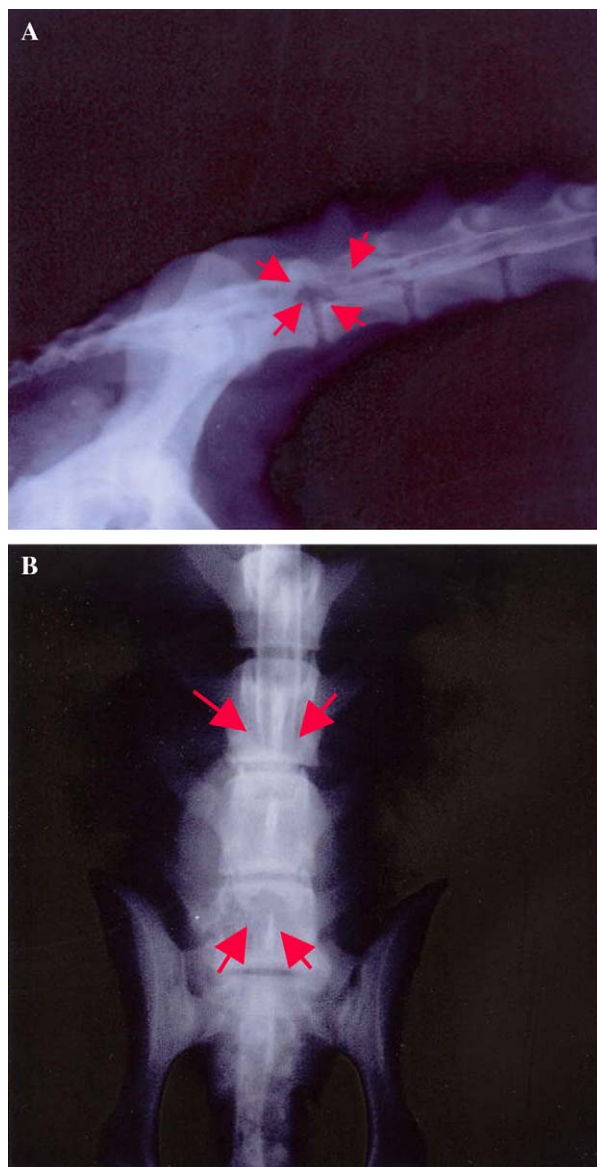

Fig 4. (A and B) Lateral and ventrodorsal contrast myelogram of the lumbosacral spine showing interruption of dye columns over L6/L7 vertebrae.

normal in cases 3, 5, 6 and 7 when serum proteins were re-measured 8 weeks after treatment.

At the onset of therapy ALT, ALP and bile acids were found to be within normal limits. A mild elevation of ALT (average 90 IU/l) and ALP (average 115 IU/l) occurred in five cats (cases 3, 4, 5, 6 and 7) 4 weeks after treatment, but returned to normal when liver enzymes were re-measured 4 weeks later (cases 3, 4, 6 and 7) and 8 weeks later (case 5). During that time cats were fed a balanced diet with moderate to high levels of high biological value protein and vitamin supplementation.



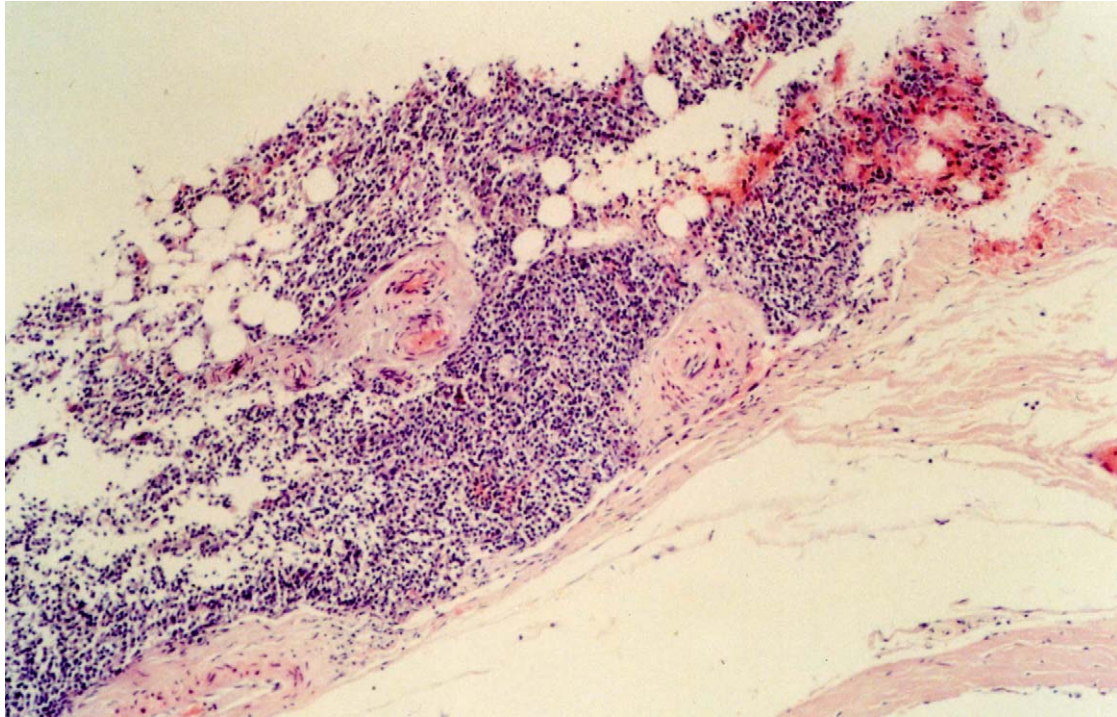

Fig 5. Case 2, histological section of bone marrow showing extradural infiltration of cells in the ventral aspect of the cord, these cells were medium sized oval cells with eccentric oval nuclei having the appearance of plasma cell neoplasia.

Lethargy after starting treatment increased in all cats, but returned to normal 4 weeks later.

All animals presented in this study with the exception of case 2 have definite classic ante-mortem multiple myelomas by following the criteria described originally by MacEwen and Hurvitz (1977) in dogs. Case 2 also satisfied these criteria but only after a post-mortem examination was performed.

Haematological and radiological signs that were repeatedly noted in cases which had less favourable outcome were listed in the aggressive group, and other haematological and radiological signs which had favourable outcomes were listed in the less aggressive group (Table 4). The survival time of the four cats in the aggressive group (cases 1, 2, 8 and 9) was 2, 5, 14 and 7 days, with a median survival time of 5 days. The survival time of the five cats in the less aggressive group (cases 3, 4, 5, 6 and 7) was 450, 120, 135, 510 and 720 days, with a median survival time of 387 days. There was significant difference between survival time and mean survival time in the aggressive and less aggressive groups. This may be helpful to assess the tumour burden and outcome of treatment in the future.

## Discussion

Cats in this study manifested clinical signs associated with the proliferation of plasma cells in the bone marrow and other soft tissues; these findings agree with other investigators' findings (Osborne et al 1968, Martinson et al 1973, Matus et al 1983), and the production of immunoglobulin (Ig) A or IgG. Immunoglobulins have been identified as IgA, IgD, IgM, or IgE by Binta et al (1995) and IgA or IgG by Bienzle et al (2000).

Myeloma light-chain protein (Bence Jones proteins) in this study developed in five cats (56%) and was associated with the development of renal insufficiency in four cats (44%). The relationship between the development of renal disease and the presence of Bence Jones proteins may be related to the fact that Bence Jones proteins are nephrotoxic (Hurvitz et al 1971) or the production of light-chain protein metabolic degradation by renal tubular cells causing direct tubular damage and kidney dysfunction (Levi et al 1968, Fer et al 1981). Cases 1, 8 and 9 had increased total calcium and ionised calcium concentrations. Measurement of ionised concentration is essential as increased serum protein concentration may result in 'falsely' increased

**Table 3.** Summary of response to treatment, follow-up and necropsy findings in nine cats with multiple myeloma

Case	Response to treatment	Neuroscopy findings
1	Cat died 2 days post diagnosis	Greater than 20% immature nucleated and multinucleated plasma cells were present in the bone marrow of L4/L5 L6 vertebra
2	Euthanasia was advised 5 days post presentation because of the rapid deterioration	Greater than 40% of the bone marrow was replaced with medium sized oval cells with eccentric oval nuclei having the appearance of neoplastic plasma cells at L4. Granulomatous tissue was found in the liver, kidneys, abdominal lymph nodes and spleen, and the bladder was distended, with blood in the abdomen. Intrapulmonary haemorrhage/oedema and myocardial necrosis in the chest.
3	In remission 15 months post diagnosis	Not applicable
4	Euthanasia was elected 4 months post diagnosis	Greater than 30% of the bone marrow was replaced by multilineucleated plasma cells
5	In remission 4½ months post diagnosis	Not applicable
6	In remission 19 months post diagnosis	Not applicable
7	In remission 24 months post diagnosis	Not applicable
8	Euthanasia was elected on humane grounds 2 weeks post diagnosis.	50% replacement of bone marrow with multinucleated plasma cells.
9	Euthanasia was elected 1 week post treatment	The whole bone marrow was replaced with immature plasma cells

total serum calcium concentrations as more calcium is bound to the proteins in the blood. Two of these cats (cases 1 and 8) had evidence of renal disease. Possible causes of renal insufficiency that occurs with multiple myelomas are first, hypercalcaemia can cause renal mineralisation (Kruger and Osborne 1994); second, myeloma cells can infiltrate the kidney (Osserman et al 1987); third, paraproteins can infiltrate the kidney (Osserman et al 1987, Alexanian and Dimopoulos 1994).

Hypercalcaemia may develop as a result of direct osteolysis by the infiltrative plasma cells (Sheofor et al 1996) or the production of parathyroid hormone (PTH) like substances, parathyroid hormone related peptide (PTHrP) (Rosol and Capen 1992). In cases 1, 8 and 9, increased total and ionised calcium concentration may be consistent with PTH-like effect from the tumour. Explanation of how hypercalcaemia develops in these cats would require quantification of PTH related protein.

Renal failure in multiple myelomas is rarely reversible and a poor prognostic sign. Management is directed primarily towards control of the myelomas with anti-neoplastic therapy (Fer et al 1981).

Immunophenotyping was performed in three cats in this study. Of these three cats only one cat

with IgG is still in remission 24 months after treatment. This may highlight the potential prognostic value of immunophenotyping and support the findings of Bienzle et al (2000). The prognosis of cats with IgG myeloma may be better than that of cats with IgA myeloma.

Survey radiographs showed osteolytic bone lesions in six cats and myeloma light-chain protein was found in five cats. The frequent findings of bony lesions and Bence Jones proteins in this study have not been observed by other investigators, this may be because other studies have not performed the required investigations or because the diagnosis requires high quality radiographs.

#### **Haemorrhagic disease and ocular disease**

Bleeding or haemorrhagic disease was observed in four cats in this study (cases 1, 2, 4 and 8).

Although various mechanisms that might cause prolonged bleeding in patients with multiple myelomas have been proposed, the exact mechanism is unknown. In our study cases 1, 2, 4 and 8 all had adequate platelet number. Bleeding could have resulted from decreased platelet adhesiveness after being coated by the myeloma proteins, overloading of the blood vessels with thickened blood causing it to

rupture or precipitation of plasma cells in the blood vessel wall causing its weakening and rupture (Hendrix et al 1998).

Although serum HVS is diagnosed infrequently in cats, it should be considered in cats with monoclonal gammopathy, especially if the cat has CNS neurological deficits, cardiac and ocular abnormalities (eg, perivascular haemorrhage, vessels tortuosity, retinal detachment or intraocular haemorrhage).

Although plasmapheresis has not been used in this study, its use may have been beneficial in reducing plasma protein concentration and serum viscosity and render neoplastic cells more susceptible to chemotherapy.

### ***Multiple myeloma associated with polyclonal gammopathy***

Not all cases of multiple myelomas revealed monoclonal gammopathy on serum electrophoresis. In case 2, abnormalities in the blood analysis included elevated serum total proteins, globulin and urea. The cat had hypochromic non-regenerative anaemia (PCV 00.19 or 19%, Hb, 74 g/100 ml, RBC 4.63/0 l). The cat was leukothrophic (total WBC 19.4/0 l) with neutrophilia (neutrophils 16.8/0 l).

The cat tested negative for feline leukaemia and feline immune deficiency but coronavirus (FIP) antibody titre was 1/1280. The cat had a polyclonal gammopathy with elevated gamma globulin that is consistent with chronic inflammation.

Urine protein electrophoresis and Bence Jones protein test could not be run as an inadequate amount of protein was present in the urine (21 mg/dl), the laboratory needed at least 25 mg/dl.

Although osteolytic lesions in the lumbar spine and pathological fracture at the fourth lumbar (L4) vertebra were seen on the radiographs, no permission was given for needle aspiration of the osteolytic lesions. Blood samples were suggestive of feline infectious peritonitis and the only evidence that multiple myeloma might be present was the presence of osteolytic bone lesions on radiographs of the lumbar spine and relative serum viscosity was 3.65 which may suggest hyperviscosity syndrome.

In this cat final confirmation of the diagnosis was only made on post-mortem histopathology of the bone biopsy where abundant (>40%) plasma cells were present in the bone marrow, most with features of malignancy (ie, multinu-

cleated cells with eccentric nuclei and immature nuclear features), compatible with the diagnosis of multiple myelomas. No neoplasia was found within organs of the abdomen and/or the thorax. Instead granulomatous lesions, which appeared as white foci on cut surfaces were found in the liver, kidneys, abdominal lymph nodes and spleen, confirming feline infectious peritonitis. The cat also had pulmonary haemorrhage, oedema, myocardial necrosis and blood filled bladder indicating that this cat is likely to have had hyperviscosity syndrome secondary to its elevated globulins, which probably led to cardiac hypoxia, pulmonary haemorrhage, oedema and bladder haemorrhage. The cat did not have classic monoclonal gammopathy; rather, it had a polyclonal gammopathy. A possible explanation for the absence of monoclonal gammopathy is the presence of feline infectious peritonitis. The virus could have been present subclinically before the development of the plasma cell neoplasia, and feline infectious peritonitis became clinically apparent when normal immunoglobulin levels became severely depressed.

Decreased immunoglobulin synthesis may be caused by proliferating B-cells that release an inhibitory factor which may block proliferation of normal B-cells. This cat was initially treated for spinal cord compression because of the history, clinical signs, results of the neurological examination and results of the radiological examination. However, the intravenous steroids were not sufficient to reduce the neurological signs. Effort to alleviate respiratory distress using frusemide (Lasilacton: Lasix 2 mg/kg IV every 4–6 h) while maintaining hydration status and electrolyte balance with lactated Ringer solution was unsuccessful.

The cat was given anabolic steroid Nandrolone (Laurabolin; Intervet at a dose of 5 mg/kg SC every 21 days) to stimulate appetite and prophylactic amoxicillin clavulanic acid (Synlux; Pfizer 20 mg/kg body weight, PO every 12 h) but the haematuria did not resolve within the 5 days. This may be because the cause of haematuria was hyperviscosity syndrome rather than infection. In our experience one of the main differential diagnoses of multiple myelomas in cats is feline infectious peritonitis. Both may be presented with a similar clinical and haematological picture. The main differences were the identification of high levels of coronavirus titre; absence of Bence Jones protein in the urine and

**Table 4.** Classification of multiple myelomas

Aggressive	Hypocalcaemia, presence of bony lesions with pathological fracture, low PCV value, presence of light-chain Bence Jones protein in the urine, azotaemia hypercreatininaemia, persistence of high level in serum protein level when measured 8 weeks after treatment, little or no clinical improvement.
Less aggressive	Normal calcium levels, normal creatinine levels, normal BUN levels, presence of bony lesions without pathological fractures, normal PCV value, absence of light-chain Bence Jones protein in the urine, return of serum protein level to normal when re-measured 8 weeks after treatment.

electrophoresis consistently produced polyclonal gammopathy in both blood and urine in feline infectious peritonitis.

To the author's knowledge this is the first reported case where multiple myeloma existed at the same time as feline infectious peritonitis, and illustrates the need for caution when interpreting the results of serological tests for FIP and multiple myelomas and the danger of relying on serology alone for making a diagnosis.

Polyclonal gammopathy, which is rare in multiple myeloma, was also found in case 3 in the present study. Possible explanations for the absence of monoclonal gammopathy in case 3 are the presence of a secondary infection the tumour was non-secretory, the paraprotein had broken before electrophoresis was performed, or multiple plasma cell types involved in the neoplasm that secreted different paraproteins (Kato et al 1995).

This finding shows that other pathological changes can be present at the same time as multiple myeloma and great care should be taken when reading the radiographs and interpreting haematological and urinalysis; the presence of feline infectious peritonitis in case 2 had a great effect on treatment and prognosis. This can confirm that multiple myelomas can be associated with polyclonal gammopathy.

In case 4 monoclonal gammopathy was present in the blood, but polyclonal gammopathy was present in the urine. This may confirm that monoclonal gammopathy can be present in the blood and polyclonal gammopathy in the urine or vice versa in the same cat.

In this study neutropenia developed after starting the treatment in cases 3, 4, 5, 6 and 7 at 3, 2, 3, 4 and 1 week after treatment, respectively. In these cats melphalan treatment was discontinued but prednisolone treatment continued. WBC counts were repeated weekly until returned to normal. Once WBC counts returned to normal, melphalan was recom-

menced (2 mg) at a maintenance dose of X of a tablet weekly.

Initial melphalan therapy can cause profound neutropenia, this may be related to:

- Overdosing, because the pill size (2 mg) is inconvenient to divide in cats.
- Individual sensitivity in different cats.
- Profound neutropenia was present initially.

Infections are a common cause of death in animals with multiple myeloma and must be treated promptly. Antibiotic therapy is highly recommended, even if there is no obvious sign of infection, especially during the diagnostic work up (MacEwen and Hurvitz 1977).

One reason for an increased infection rate may be that normal immunoglobulin levels are usually severely depressed. Proposed mechanisms that might cause infection are: decreased immunoglobulin synthesis seems to be caused by proliferating B-cells which release an inhibitory factor which may block the proliferation of normal B-cells and another reason is that severe bone marrow infiltration and replacement by neoplastic cells results in granulocytopenia (MacEwen and Hurvitz 1977).

Although radio responsiveness of multiple myeloma has not been evaluated in the nine cats in this study, one cat had an exceptional response to a combination of surgery, radiation and alkylating therapy and survived nearly 2 years (Bienzle et al 2000). Therefore, radiotherapy may have been beneficial in the treatment of the nine cats in the study. Radiotherapy can be used in the treatment of focal myeloma lesions (Bienzle et al 2000).

Genetic predisposition may have been a possible aetiological factor in cases 8 and 9 as they were siblings. Genetic predisposition was an important factor in the development of plasmacytomas in mice as these neoplasms occur only in a few mice strains (Dunn 1957, Potter and Robertson 1960).

Further studies are requested to support this hypothesis.

Relapse of the clinical signs and therefore the tumour in case 4, could be due to the presence of multiple cell types in the tumour and the response of one type but not the other or due to the development of resistance of the neoplasm to the chemotherapy drugs, or a combination of the two (Weber and Tebeau 1998).

Finally, although multiple myelomas may progress to fatal termination it has been classified into aggressive and less aggressive to help decide the prognosis. Characteristic clinical, radiological and laboratory findings were associated with the four cats in the aggressive group; they may be considered a poor prognostic indicator because they were associated by short survival and mean survival time.

## Conclusion

Multiple myeloma should be suspected when the total protein and globulins are shown to be elevated, early diagnosis and treatment is paramount for a rapid early response, all coming together in a strategy of total therapy for the disease.

What has become apparent is that patients can now be put into complete remission, a state where using ordinary laboratory methods and radiography, the disease can be detected and the patient treated early. It is in this state that the patients are able to come back to a normal quality of life.

Be vigilant for any additional conditions that may co-exist with multiple myeloma because this will have a direct effect on treatment and prognosis, and in multiple myelomas can be associated with polyclonal gammopathy.

## Acknowledgements

The author is grateful to Mr Hamish Denny for reading the manuscript and to those veterinary surgeons who referred cases, which have been included in this study.

## References

- Alexanian R, Dimopoulos M (1994) The treatment of multiple myeloma. *New England Journal of Medicine* **330**, 484–489.
- Bienzle D, Silverstein DC, Chaffin K (2000) Multiple myeloma in cats: variable presentation with different immunoglobulin isotypes in two cats. *Veterinary Pathology* **37** (4), 364–369.
- Binta MG, Obwolo MJ, Ndikuwera J, Mushi EZ, Hill FWG, Rogers SE (1995) Multiple myeloma associated with paraproteinuria and hyperviscosity syndrome: a case report. *Zimbabwe Veterinary Journal* **26** (3–4), 102, 20 ref.
- Dunn TB (1957) Plasma cell neoplasms beginning in the ileocecal area in strain C34 mice. *Journal of the National Cancer Institute* **19**, 371–391.
- Eastman CA (1996) Plasma cell tumours in a cat. *Feline Practice* **24**, 26.
- Fer MT, McKinney TD, Richardson RL (1981) Cancer and the kidney: renal complications of neoplasms. *American Journal of Medicine* **71**, 704–718.
- Hammer AS, Couto CG (1994) Complications of multiple myeloma. *Journal of the American Animal Hospital Association* **30**, 9–14.
- Hendrix DVH, Gelatt KN, Smith PJ, Brooks DE, Whittaker CJG, Chmielewski NT (1998) Ophthalmic disease as the presenting complaint in five dogs with multiple myeloma. *Journal of the American Animal Hospital Association* **34** (2), 121–128.
- Hurvitz AI, Kehoe JM, Caper JD, Prata R (1971) Bence-Jones proteinemia and proteinuria in a dog. *Journal of the American Veterinary Medical Association* **159**, 111–112.
- Jacobs T (1994) Multiple myeloma in a cat with paraparesis. *Feline Practice* **22**, 28.
- Kato H, Homoi Y, Omori K, Youn H, Youn T, Yamada T, Goto N, Ono K, Watari T, Tsujimoto H, Hasegawa A (1995) Gammopathy with two M components in a dog with IgA – type multiple myeloma. *Veterinary Immunology and Immunopathology* **49** (1–2), 161–168, 14 ref.
- Kerr MG (1991). *Veterinary laboratory medicine: clinical biochemistry and haematology* (2nd edn). Blackwell Scientific publications. p. 69.
- Kruger JM, Osborne CA (1994) Canine and feline hypercalcemic nephropathy: causes and consequences. *Compendium of Continuing Education for the Practicing Veterinarian* **16**, 1299–1310.
- Levi DF, Williams Jr RC, Lindstrom FD (1968) Immunofluorescent studies of the myeloma kidney with special reference to light chain disease. *American Journal of Medicine* **44**, 922–933.
- MacEwen, Hurvitz. (1977) Diagnosis and management of monoclonal gammopathies. *Veterinary Clinics of North America* **7**, 119–131.
- Martinson K, Jonsson L, Johansson HE (1973) Multiple myeloma of IgA type in a dog. *Zentralblatt fur Veterinarmedizin* **20**, 826–835.
- Matus RE, Leifer CE, Gordons BR, et al (1983) Plasmapheresis and chemotherapy of hyperviscosity syndrome associated with monoclonal gammopathy in the dog. *Journal of the American Veterinary Medical Association* **183** (859), 215–218.
- Matus RE, Leifer CE, MacEwen EG, Hurvitz AI (1986) Prognostic factors for multiple myeloma in the dog. *Journal of the American Veterinary Medical Association* **188**, 1288–1292.
- Mills JN, Eger CE, Robinson WF, Penhale WJ, McKenna RP (1982) A case of multiple myeloma in a cat. *Journal of the American Animal Hospital Association* **18**, 79.
- Osborne CA, Sautter JH, Stevens JB, Hanlon GF (1968) Multiple myeloma in the dog. *Journal of the American Animal Hospital Association* **153**, 1300–1319.
- Osserman EF, Merlini G, Buttler VP (1987) Multiple myeloma and related plasma cell dyscrasias. *Journal of the American Medical Association* **258**, 2930–2937.

- Potter M, Robertson CL (1960) Development of plasma cell neoplasms in BALB/C mice after intraperitoneal injection of paraffin oil adjuvant, heat-killed staphylococcus mixtures. *Journal of the National Cancer Institute* **25**, 847–861.
- Rosol TJ, Capen CC (1992) Biology of disease mechanisms of cancer-induced hypercalcaemia. *Laboratory Investigations* **67**, 680–702.
- Schultz RD, Adams LS (1978) Immunologic methods for the detection of humoral and cellular immunity. *Veterinary Clinics of North America* **8**, 721–753.
- Sheofor SE, Gamblin RM, Couto CG (1996) Hypercalcaemia in two cats with multiple myeloma. *Journal of the American Animal Hospital Association* **32** (6), 503–508.
- Terry WD, et al (1973) Structural identity of Bence Jones and amyloid fibril proteins in a patient with plasma cell dyscrasia and amyloidosis. *Journal of Clinical Investigations* **52**, 1276.
- Vail DM (2000) Textbook of veterinary internal medicine. In: Ettinger, Feldman (eds), (5th edn). Philadelphia: WB Saunders. p. 516.
- Weber NA, Tebeau CS (1998) An unusual presentation of multiple myeloma in two cats. *Journal of the American Animal Hospital Association* **34** (6), 477–483.
- Wright DJ, Jenkins DE (1970) Simplified method for estimation of serum and plasma viscosity in multiple myeloma and related disorders. *Blood* **36**, 516–522.

Available online at [www.sciencedirect.com](http://www.sciencedirect.com)

