Postoperative pathological complete response in a patient with PD-L1-negative stage IIIB lung squamous cell carcinoma following neoadjuvant tislelizumab treatment combined with chemotherapy: A case report and literature review

GUANGHUA CUI, DI QU, YUN BAI, XIAOKE SUN, YINGJUE LI and YU YANG

Department of Medical Oncology, The Second Affiliated Hospital of Harbin Medical University, Harbin, Heilongjiang 1500811, P.R. China

Received April 7, 2023; Accepted June 21, 2023

DOI: 10.3892/ol.2023.13974

Abstract. The utilization of immune checkpoint inhibitors in oncological treatment has increased in recent years. The therapeutic strategy of targeting the programmed death-1 (PD-1)/programmed death-ligand 1 (PD-L1) pathway has altered the management of advanced non-small cell lung carcinoma (NSCLC). Tislelizumab, a novel anti-PD-1 monoclonal antibody developed in China, has demonstrated efficacy in treating advanced NSCLC. However, its potential role as a neoadjuvant therapy for locally advanced NSCLC has not been definitively established. Current guidelines do not specify which patient populations may gain the most benefit from neoadjuvant immunotherapy coupled with chemotherapy, nor do they indicate the optimal timing, dose or duration of adjuvant maintenance therapy post-NSCLC surgery. Similarly, data concerning the safety and practicability of surgical resection following neoadjuvant tislelizumab treatment for NSCLC remain limited. The present study describes the case of a patient diagnosed with stage IIIB NSCLC, which was initially deemed unresectable. A preoperative biopsy of the tumor mass revealed squamous cell carcinoma and a negative PD-L1 gene test. Notably, after two cycles of neoadjuvant tislelizumab treatment coupled with chemotherapy, the tumor exhibited marked shrinkage. This permitted the patient to undergo thoracoscopic radical lung cancer resection, which resulted in a pathological complete response. Postoperative pathology identified a large infiltration of lymphoplasmacytic cells and foamy histiocytes. The patient experienced grade 2 myelosuppression, a condition that was successfully addressed with the administration

E-mail: yangyu13836125585@163.com

of recombinant human granulocyte colony-stimulating factor. The present case indicates the safety and feasibility of neoadjuvant immunotherapy integrated with chemotherapy for patients with locally advanced, PD-L1-negative NSCLC prior to surgical intervention. Moreover, the case suggests the potential of this therapeutic combination to alter the tumor microenvironment. However, the generalization of these findings necessitates further validation through randomized multicenter trials.

Introduction

Globally, lung cancer ranks as the second most prevalent type of cancer and is the leading cause of cancer-related mortality. Non-small cell lung carcinoma (NSCLC) is responsible for ~85% of these cases, thus indicating its substantial contribution to the global cancer burden (1,2). In accordance with the Comprehensive Cancer Network guidelines, surgery is upheld as the primary and most effective therapeutic modality for resectable stage IA-IIIA NSCLC (3). However, enhancing overall survival duration and minimizing postoperative recurrence pose complex challenges in clinical practice. While perioperative management can marginally extend survival, the cumulative benefit remains restricted (4-6).

A number of studies have indicated that immunotherapy can markedly enhance the therapeutic outcome for patients with advanced NSCLC (7,8). The application of immunotherapy in advanced NSCLC provides a new therapeutic strategy for neoadjuvant treatment of resectable NSCLC. Additionally, a study on nivolumab (9) demonstrated that preoperative nivolumab induction therapy can lead to the expansion of T-cell clones, which may be an advantage of neoadjuvant immunotherapy in combating tumors. Currently, numerous clinical trials (10-12) are investigating neoadjuvant immune checkpoint inhibitor (ICI) therapy for stage IB-IIIA NSCLC. For patients with unresectable locally advanced lung cancer, the prevailing standard of care is concurrent chemoradiotherapy (13); however, a subset of patients still succumb due to disease progression or tumor metastasis (14). The demonstrated efficacy of immunotherapy in advanced NSCLC has generated renewed optimism for patients with unresectable

Correspondence to: Professor Yu Yang, Department of Medical Oncology, The Second Hospital of Harbin Medical University, 246 Xuefu Road, Nangang, Harbin, Heilongjiang 1500811, P.R. China

Key words: neoadjuvant immunotherapy, unresectable non-small cell lung cancer, tislelizumab, case report, PD-L1-negative

NSCLC. Furthermore, no definitive biomarkers predictive of the effectiveness of neoadjuvant immunotherapy have been identified. Research has proposed programmed death-ligand 1 (PD-L1) expression levels and tumor mutation burden as two concurrent and potentially predictive indicators of efficacy in neoadjuvant immunotherapy. However, the predictive value of these markers remains contentious, with different studies yielding disparate conclusions (9,15,16).

Tislelizumab is a novel humanized IgG4 monoclonal antibody that acts as an ICI targeting programmed death-1 (PD-1). It exhibits distinct binding epitopes from other PD-1 monoclonal antibodies to enhance its antitumor activity (17). Tislelizumab was approved by the National Medical Products Administration (NMPA) on December 27, 2019, for the treatment of relapsed or refractory classical Hodgkin lymphoma following at least second-line systemic therapy (18). Subsequently, in January and June 2021, it was approved for first-line treatment of metastatic NSCLC of both squamous and non-squamous histology (19,20).

The present case report suggested tislelizumab as neoadjuvant immunotherapy, which may provide significant benefits to patients with PD-L1-negative, potentially resectable stage IIIB NSCLC (21). Furthermore, neoadjuvant immunotherapy has the potential to modulate the immune microenvironment of the tumor without compromising surgical outcomes, thus providing a favorable immune microenvironment for subsequent immunotherapy.

Case report

In August 2022, a 64-year-old Chinese male patient presented for a medical consultation at The Second Affiliated Hospital of Harbin Medical University (Harbin, China). The visit was prompted by the discovery of a pulmonary mass during a physical examination conducted 10 days prior. The patient was asymptomatic, demonstrating no symptoms such as sputum production, hemoptysis, chest pain, hot flushes or night sweats. Additionally, they had neither a history of smoking nor any prior medical issues, and there was no known familial history of cancer. An enhanced computed tomography (CT) scan of the chest and a positron emission tomography-CT (PET-CT) scan of the chest revealed a subpleural mass, measuring 70x59x56 mm, situated in the posterior lateral basal segment of the lower lobe of the right lung. Mediastinal lymph nodes (~20 mm in diameter) and right hilar lymph nodes (~23 mm in diameter) showed enlargement and increased radiological uptake, suggestive of metastases (Fig. 1). However, no notable metastases were detected elsewhere based on the brain magnetic resonance imaging and whole-body PET-CT scans.

A pathological biopsy from the right lung confirmed the presence of squamous cell carcinoma with necrosis in the lower lobe of the right lung (Fig. 2A and B). The patient's blood was analyzed for tumor markers using chemiluminescent immunoassay methods, and the results revealed elevated levels of squamous cell carcinoma antigen at 2.5 ng/ml, surpassing the reference value of ≤ 2.0 ng/ml. Notably, tests for cytokeratin (CK)19 fragment, neuron-specific enolase, serum carbohydrate antigen 125 and carcinoembryonic antigen returned negative results.

Immunohistochemical staining was also performed. Briefly, tissue was fixed in 4% paraformaldehyde solution at room temperature for 24 h. Subsequently, the tissue was dehydrated in a gradient alcohol series, embedded in paraffin and sectioned (4 μ m). Paraffin-embedded sections were then dewaxed, and hydrated in xylene, anhydrous ethanol, gradient alcohol and distilled water. The tissue sections were then placed in citric acid antigen repair buffer (pH 6.0) for antigen repair in a water bath at 100°C for 15 min; after cooling, the sections were washed three times with PBS (5 min/wash). Sections were blocked for endogenous peroxidase by placing them in 3% hydrogen peroxide solution for at 37°C for 25 min, and then washed three times with PBS (5 min/wash). The sections were then blocked using 3% BSA (Beijing Coolaber Technology Co., Ltd.) for 30 min at 37°C and incubated with the following primary antibodies (all antibodies were ready-to-use and supplied by Fuzhou Maixin Biotech Co., Ltd.) for 1 h at 37°C: CK5/6 (cat. no. MAB-0744; clone no. MX040), P40 [cat. no. RMA-1006; clone no. MXR010], TTF-1 (cat. no. MAB-0599; clone no. SPT24), CD38 (cat. no. MAB-0755; clone no. MX044) and CD68 (cat. no. KIT-0026; clone no. KPI). The sections were washed three times with PBS (5 min/wash). Subsequently, the appropriate secondary antibody (Elivision plus mouse/rabbit; ready-to-use; cat. no. KIT-9902; Fuzhou Maixin Biotech Co., Ltd.) was added dropwise to the section and incubated for 20 min at room temperature. The sections were washed three times with PBS (5 min/wash) and were slowly rinsed with tap water to terminate the color development. Finally, the nuclei were stained with hematoxylin for 3 min, the sections were rinsed with running tap water, dehydrated and sealed. Images were captured under a light microscope.

PD-L1 expression was assessed by immunohistochemistry, as aforementioned. After antibody incubation, the sections were placed on a specific detection platform for 3 h to get the final results and the sections were then detected under a light microscope. Ready-to-use rabbit monoclonal anti-PD-L1 antibodies (cat. no. 8.17.0002; clone no. E1L3N; Amoy Diagnostics Co., Ltd.) were used. The testing platform was Leica Bond-MAx (supplied by Leica Microsystems GmbH). PD-LI protein expression was assessed according to the tumor proportion score (TPS), where TPS is the percentage of live tumor cells that are partially or completely membrane-stained at any intensity. TPS <1% indicates no PD-LI expression, TPS $\geq 1\%$ indicates PD-L1 expression, and TPS $\geq 50\%$ indicates high PD-L1 expression. Immunohistochemical staining demonstrated positive staining for CK5/6 and P40 (Fig. 2C and D), whereas TTF-1and PD-LI staining were negative (Fig. 3A and B). The patient's biopsy tissue was subjected to whole-genome sequencing, and the results revealed the absence of mutations in target genes, such as EGFR, ALK or ROS1. In light of the chest-enhanced CT, PET-CT and pathological findings, the patient was diagnosed with locally advanced NSCLC at TNM stage cT3N2M0, stage IIIB. Despite the patient's preference for surgical intervention, a thoracic surgery consultation determined that R0 resection was unfeasible using current surgical techniques. Following a multidisciplinary diagnosis and treatment (MDT) approach, the patient was advised to undertake two cycles of neoadjuvant therapy. Should the tumor decrease in size, the patient could

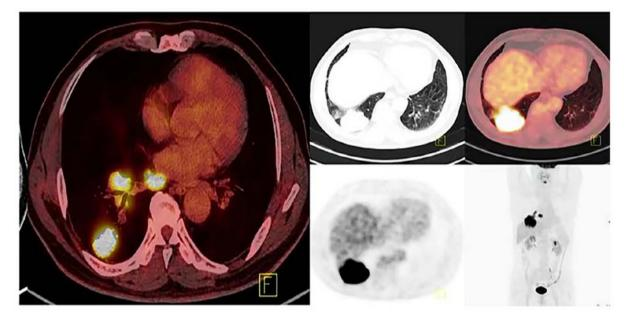

Figure 1. Positron emission tomography-computed tomography image of the patient showing a right lung mass (70x59x56 mm) and enlarged mediastinal lymph nodes before neoadjuvant therapy.

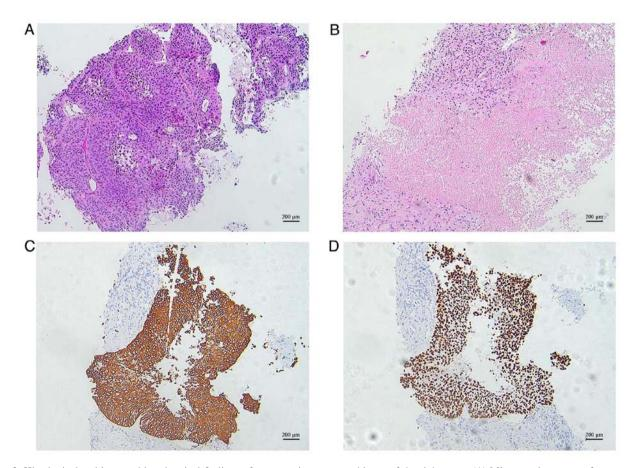

Figure 2. Histological and immunohistochemical findings of preoperative puncture biopsy of the right mass. (A) Microscopic pattern of squamous cell carcinoma in the right side of the lung mass(hematoxylin and eosin; magnification, x100). (B) Necrotic tissue in the lung lesion (hematoxylin and eosin; magnification, x100). (C) Positive immunohistochemical CK5/6 staining (magnification, x100). (D) Positive immunohistochemical P40 staining (magnification, x100). (C) Positive immunohistochemical CK5/6 staining (magnification, x100). (D) Positive immunohistochemical P40 staining (magnification, x100). (C) Positive immunohistochemical CK5/6 staining (magnification, x100). (D) Positive immunohistochemical P40 staining (magnification)

be considered suitable for NSCLC resection. Conversely, if the tumor and lymph nodes remained unchanged, radical chemo-radiotherapy would be the recommended course.

From August to October 2022, the patient underwent two cycles of neoadjuvant chemotherapy [carboplatin 500 mg (area under the curve, 5) and albumin-bound paclitaxel 300 mg]

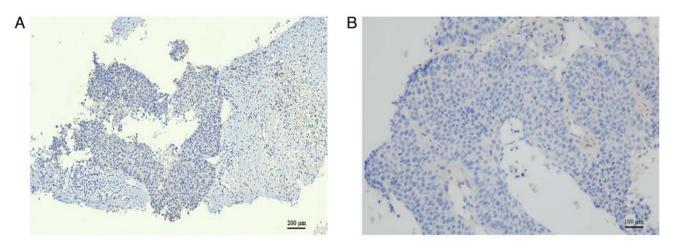

Figure 3. Preoperative pathological microscopic immunohistochemical staining. (A) Negative immunohistochemical TTF-1 staining (magnification, x100). (B) Tissue section staining showed a tumor proportion score of <1%, indicating negative PD-L1 expression (magnification, x200). PD-L1, programmed death-ligand 1.

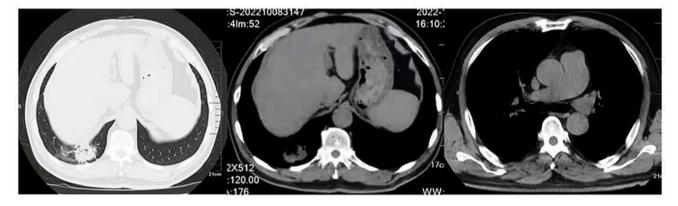

Figure 4. Computed tomography scan of the patient after two cycles of neoadjuvant therapy with immune combination chemotherapy showed a significant reduction in the right lung mass and mediastinal lymph nodes compared with the pre-treatment period.

combined with immunotherapy (tislelizumab 200 mg). After two cycles of neoadjuvant chemotherapy combined with immunotherapy, the patient underwent a follow-up chest contrast-enhanced CT scan in October 2022. The results showed a significant therapeutic effect. In comparison to before the treatment, the tumor in the lower lobe of the right lung was reduced to ~31x27 mm, and there was also a noticeable decrease in the size of the mediastinal lymph nodes (Fig. 4). Following an MDT discussion, surgical intervention was recommended. A total of 6 days after treatment was completed, after ruling out contraindications, the patient underwent radical thoracoscopic lung cancer surgery. Intraoperative cryopathology revealed no metastasis in the lymph nodes of the 7th group (the lymph nodes situated below the tracheal prominence). Postoperative pathology revealed the following: Resected specimen of squamous cell carcinoma of the right lower lobe (below the tracheal prominence) of the lung after chemotherapy; no residual cancer observed in the tumor bed area. Patchy necrosis, fibrosis, and extensive lymphoplasmacytic and foamy histiocytic infiltration were noted. The localized presence of cholesterol crystals and a multinucleated giant cell reaction (~4x2.5 cm) were observed. Bronchial stumps (-) and visceral pleura (-) were unaffected. Lymph nodes in groups 2, 4, 7, 9, 10 and 11 were uninvolved (0/1, 0/2, 0/12, 0/1, 0/3 and 0/6, respectively). Immunohistochemistry results of the postoperative tissue showed CD38 (+) and CD68 (+) expression, predominantly in plasma cells and histiocytes, respectively. CD38 is a surface molecule expressed on plasma cells, whereas CD68 is a reliable marker for macrophages. These findings indicated the infiltration of plasma cells and macrophages in the surgical tissue of the patient (Fig. 5). The patient had an uneventful recovery and was discharged on postoperative day 7. In November 2022, 1 month post-surgery, the patient underwent two further cycles of the pre-surgery chemotherapy and immunotherapy regimen. Subsequently, the patient received maintenance therapy of tislelizumab 200 mg every 21 days. The patient had grade II myelosuppression during tislelizumab treatment, which was controlled by subcutaneous administration of recombinant human granulocyte growth factor and did not prevent the use of tislelizumab. Initial follow-up results were encouraging; however, long-term outcomes are yet to be assessed.

Discussion

Lung cancer is the second most prevalent type of cancer and the leading cause of cancer-related mortality worldwide. In 2020, ~1.8 million fatalities were attributed to lung cancer, with NSCLC responsible for ~85% of these deaths (1,22). Squamous lung cancer represents the most prevalent subtype

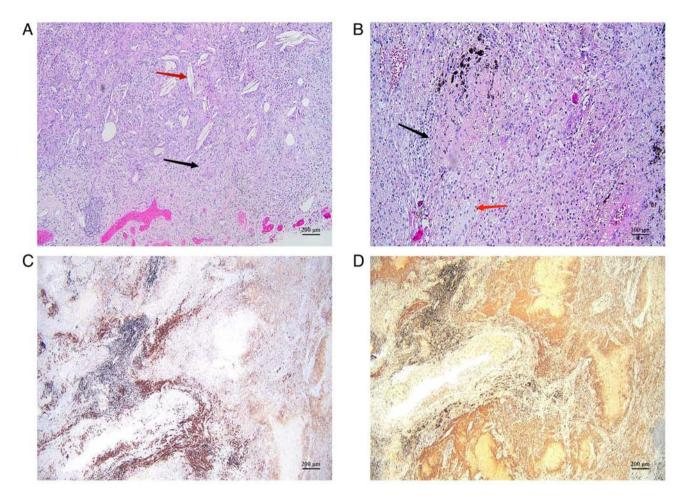

Figure 5. Histological and immunohistochemical findings of postoperative tissues. (A) Red arrows show cholesterol crystals in postoperative tissues and black arrows show multinucleated giant cell infiltration (magnification, x100). (B) Black arrows show plasma cell and lymphocyte infiltration in postoperative tissues and red arrows show foam-like cell infiltration (magnification, x200). (C) Immunohistochemical CD38 positivity in postoperative tissues (magnification, x100). (D) Postoperative tissue immunohistochemical CD68 staining (positive for histiocytes) (magnification, x100).

of NSCLC. The occurrence rate of common driver gene mutations, such as EGFR mutations and ALK gene rearrangements, in lung squamous cell carcinoma is generally low, ~2.7 and 1.5-2.5%, respectively (23-25). Therefore, only a small proportion of patients with squamous cell carcinoma have the opportunity to receive treatment with EGFR-tyrosine kinase inhibitors or ALK inhibitors. Chemotherapy continues to be the main treatment of advanced lung squamous cell carcinoma. Furthermore, several trials on the development of new targets for lung squamous cancer have been terminated due to a lack of efficacy of the drugs or drug toxicity (26,27), thus hampering the advancement of targeted therapies for this disease (28). Immunotherapy has successfully altered the clinical guidelines for advanced lung cancer, including squamous lung cancer. Neoadjuvant immunotherapy, albeit still in the early stages of development, may allow for enhanced activation of antigenic immune activity, control of distant metastases and reduction of disease recurrence, dependent on the preoperative antigens of the patient, an intact lymphatic system and a robust physical condition (29). Previous research has demonstrated that during the initial phase of ICI treatment, patients with NSCLC exhibit a substantial increase in tumor-specific cytotoxic T cells in their blood; this is accompanied by a significant increase in regulatory T cells, and a decrease in natural killer cells and dendritic cells (30,31). Initial findings from prior phase I/II studies have suggested that the combination of immunotherapy and neoadjuvant chemotherapy can yield major pathological response rates ranging from 50-80% in resectable NSCLC (32). Table I provides a summary of several neoadjuvant immunotherapy trials, for which data are currently available.

In recent years, the adverse impacts of coronavirus disease 2019 have limited patient access to care, and subsequently, the diagnosis and treatment of lung cancer. This has led to an increase in patients presenting with unresectable NSCLC and advanced lung cancer (33). NSCLC is a complex disease with diverse clinical treatment modalities, including surgery, chemotherapy, radiation therapy, targeted therapy and immunotherapy. The selection of treatment strategies is closely related to tumor staging. For patients with stage IIIA or IIIB NSCLC without N2 lymph node metastasis, surgical intervention is the preferred approach; however, for patients with positive N2 lymph node metastasis, surgical resection can still be considered following chemotherapy or radiation therapy (34); however, complete microsurgical resection (R0) combined with adjuvant chemotherapy only enhances survival by ~5% (35). Given the demonstrated benefits of immunotherapy in lung cancer, the preferred treatment for temporarily unresectable but potentially

are available.
data
which
es for
otherapie
immunc
neoadjuvant
f several
results o
and
. Trials
Table I. Trials

A, Immunotherapy

A, Immunotherapy								
						R0 res	R0 resection	
Trial	Phase	Patient population	Z	Treatment regimen	Initial findings	Z	Rate, %	(Refs.)
CheckMate159	П	Stage I-IIIA NSCLC	22	Nivolumab	MPR 45% (9/20)	20	100	(6)
LCMC3	Π	Stage IB-IIIB (T3N2) NSCLC	181	Atezolizumab	MPR 21% (30/144); pCR 7% (10/144)	145	80.1	(45)
ChiCTR-OIC- 17013726	Г	Stage IA-IIIB NSCLC	49	Sintilimab	MPR 40.5% (15/37); pCR 16.2% (6/37)	37	92.5	(46)
B, Immunotherapy + ChT	. ChT							
						R0 res	R0 resection	
Trial	Phase	Patient population	Z	Treatment regimen	Initial findings	Z	Rate, %	(Refs.)
NCT02987998	П	Stage IIIA NSCI C	6	ChT + nembrolizumah	pCR 67% (4/6)	9	66.7	(31)
NCT04326153	Ш	Stage IIIA/IIIB NSCLC	20	Sintilimab + ChT	MPR 62.5% (10/16); pCR 31.25% (5/16)	16	80	(47)
NADIM	П	Stage IIIA (N2) NSCL	46	ChT + nivolumab	MPR 83%; pCR 63%	41	89.1	(48)
NCT02716038	Π	Stage IB-IIIA NSCLC	14	ChT + atezolizumab	MPR 50% (7/14); pCR 21% (3/14)	11	78.6	(49)
CheckMate 816	Η	Stage IB-IIIA NSCLC	358	Arm A: ChT + nivolumab Arm B: ChT	Arm A: MPR 36.9%; pCR 24% Arm B: MPR 8.9%; pCR 2.2%	Arm A: 124 Arm B: 105	Arm A: Arm B: 83 75	(32)
SAKK16/14	П	Stage IIIIA NSCLC	67	Docetaxel combined with cisplatin + durvalumab	MPR 62%; pCR 18%	55	83	(50)

ed.	
ntinu	
I. Co	
able]	

C, Double Immunotherapy	otherapy				
Trial	Phase	Patient population	Z	Treatment regimen	Initial findings
NEOSTAR	Π	Stage I-IIIA NSCLC	44	Arm A: Nivolumab arm Arm B: Nivolumab+	Arm A: MPR 22%; pCR 9% Arm B: MPR 38%;

(Refs.)

8

Rate, '

z

R0 resection

(15)

Arm A: 24

Arm A:

 $\overline{21}$

Arm B: 50

Arm B:

16

pCR 29%

ipilimumab

ChT, chemotherapy treatment; NSCLC, non-small cell lung cancer; MPR, major pathological response; pCR, pathological complete response.

resectable patients now lies in surgical intervention following tumor load reduction via neoadjuvant immunotherapy. However, current trials of neoadjuvant immunotherapy combined with chemotherapy for NSCLC have included only a limited number of patients with stage IIIB cancer.

The present case details a patient with stage IIIB squamous cell carcinoma of the lung, characterized by considerable hilar lymph node enlargement. In this scenario, complete microsurgical resection (R0) may not be feasible and a direct surgical approach might not yield optimal long-term survival benefits. After MDT discussions, and considering the successful application and good accessibility of tislelizumab, the present case employed a neoadjuvant regimen of tislelizumab in combination with liposomal paclitaxel and carboplatin in a patient with stage IIIB squamous cell NSCLC. Despite preoperative genetic testing yielding negative results for PD-L1 expression, the patient achieved a favorable outcome. The procedure was successful and pathological complete response was attained postoperatively. Tislelizumab is an innovative anti-programmed death-1 (PD-1) antibody independently developed by BeiGene (17). The Fc segment of tislelizumab has been engineered to diminish antibody-dependent cellular phagocytosis, T-cell depletion and the potential risk associated with resistance to anti-PD-1 therapy. The RATIONALE307 study (36), which was announced at the 2020 American Society of Clinical Oncology conference, confirmed the effectiveness and safety of tislelizumab in combination with either paclitaxel + carboplatin or albumin-bound paclitaxel + carboplatin, compared with paclitaxel + carboplatin alone, as first-line treatment for advanced squamous NSCLC. Based on the excellent data from the RATIONALE307 study, tislelizumab officially received approval from the NMPA on January 12, 2021, for use as first-line treatment for advanced squamous NSCLC (20); this treatment was revealed to significantly prolong progression-free survival in patients. Relevant investigations regarding the perioperative use of tislelizumab in NSCLC are currently in progress. The RATIONALE 315 (NCT04379635) study (37), which holds the distinction of being the largest perioperative phase III clinical study involving a predominantly Chinese NSCLC patient population, is actively comparing tislelizumab (or placebo) in tandem with platinum-based doublet chemotherapy. This is employed as a neoadjuvant therapy in patients exhibiting resectable stage II or IIIA NSCLC. In May 2023, it was officially announced that the study yielded positive results, with specific data yet to be released. However, it is noteworthy that patients with stage IIIB lung squamous carcinoma were not included in the study.

It is widely acknowledged that the expression level of PD-L1 serves as a critical biomarker for predicting the effectiveness of PD-1 inhibitors. Generally, enhanced PD-L1 expression is considered to correspond to greater efficacy of PD-1 inhibitors; however, emerging evidence in recent years has suggested that the association between the effectiveness of immunotherapy and PD-L1 expression in patients with lung squamous carcinoma is not as robust as in those with non-squamous carcinoma (38). The following potential reasons have been suggested: i) The inherent bias of the assay may be a factor, owing to the absence of a uniform standard for the detection of PD-L1 expression; ii) biological attributes of PD-L1 itself could contribute, such as the non-uniform distribution of PD-L1 within the tumor; iii) the instability of

PD-L1 expression in tumor tissues may serve a role. PD-L1 expression can be influenced by various molecular signals and may change dynamically. Consequently, the PD-L1 expression level determined during a particular sampling may not accurately represent the overall PD-L1 expression level within tumor tissues. Additionally, the efficacy of immunotherapy is deeply intertwined with the molecular pathological characteristics of tumors. Lung squamous cell carcinoma, being a highly mutated and immunogenic type of cancer, tends to exhibit a reduced dependency on PD-L1 expression (39). In the present case report, a pathological assessment of the patient's postoperative specimen revealed that the tissue, after neoadjuvant immunotherapy combined with chemotherapy treatment, exhibited patchy necrosis, fibrosis, and significant lymphoplasmacytic and foamy histiocytic infiltration. Furthermore, local observations of cholesterol crystals and multinucleated giant cell reactions were noted. These findings are consistent with the immune-related pathological response characteristics reported in a previous study (40). The emergence of this response is primarily related to the mechanism of action of immunotherapeutic drugs (41). Neoadjuvant immunotherapy kills tumor cells indirectly by activating tumor-specific T cells, and the stroma that provides nutrients to tumor cells is destroyed, thus leading to the sudden death of the entire tumor cell nest; subsequently, tumor cell debris is rapidly phagocytosed by macrophages to form granulomas, and consequently, a lower proportion of necrosis is pathologically evaluated after neoadjuvant chemotherapy alone (29).

With the continuous emergence of immunotherapy resistance, determining the interaction between immunotherapy and the tumor microenvironment may represent a critical breakthrough to address tumor resistance to immunotherapy. Recently, Hu et al (42) performed single-cell sequencing of primary tumor samples from 15 patients with stage IIIA NSCLC, taken before and after neoadjuvant immunotherapy, in order to characterize alterations in the tumor microenvironment during the course of immunotherapy. The study suggested that the presence of FCRL4⁺ FCRL5⁺ B cells, CD16⁺ CX3CR1⁺ monocytes and alterations in plasma estrogen signatures could serve as novel biomarkers. These findings were further corroborated through validation with independent and publicly available transcriptome data, providing valuable insights for subsequent studies focusing on the interaction between immunotherapy and the tumor microenvironment. According to the imaging assessment, the patient still had lesions after two cycles of neoadjuvant therapy. However, postoperative pathological findings showed complete remission of the tumor and lymph nodes. These results suggested that the conventional criteria (The Response Evaluation Criteria In Solid Tumors) used to evaluate the efficacy of cytotoxic chemotherapy might not be applicable to ICIs (43). Previous research has suggested that pronounced fibrosis, which is typically induced by an effective immunotherapy response, may potentially complicate surgical procedures (44). This can, in some instances, necessitate a transition from thoracoscopy to a more invasive thoracotomy (44); however, such a scenario did not transpire in the current case report. It is important to note that the follow-up period for this case has been relatively brief, necessitating an extended follow-up duration to accurately evaluate long-term efficacy. This finding presents a contrast to previous studies that have suggested PD-L1 positivity as a potential predictor of a favorable response to immunotherapy. Therefore, it is necessary to continue to identify specific predictors of response to neoadjuvant immunotherapy.

In conclusion, the present case report indicated that using tislelizumab in tandem with chemotherapy as a neoadjuvant treatment may serve as an effective therapeutic strategy for patients with stage IIIB lung squamous cell carcinoma who are PD-L1-negative. However, this conclusion warrants further validation through an expanded study with a larger sample size to provide more robust evidence.

Acknowledgements

Not applicable.

Funding

No funding was received.

Availability of data and materials

All data generated or analyzed during this study are included in this published article.

Authors' contributions

GHC and DQ are the primary physicians who performed the diagnosis and treatment of the patient. GHC, YB, XKS and YJL collected and analyzed clinical data. YJL collected and processed the images. GHC and YY wrote the manuscript. DQ and YY conceived and designed the study. GHC, DQ and YY confirm the authenticity of all the raw data. All authors have read and approved the final version of the manuscript.

Ethics approval and consent to participate

Not applicable.

Patient consent for publication

Written informed consent for publication of their clinical details and clinical images was obtained from the patient.

Competing interests

The authors declare that they have no competing interests.

References

- Sung H, Ferlay J, Siegel RL, Laversanne M, Soerjomataram I, Jemal A and Bray F: Global cancer statistics 2020: GLOBOCAN estimates of incidence and mortality worldwide for 36 cancers in 185 countries. CA Cancer J Clin 71: 209-249, 2021.
- Siegel RL, Miller KD, Fuchs HE and Jemal A: Cancer statistics, 2021. CA Cancer J Clin 71: 7-33, 2021.
- Ettinger DS, Wood DE, Aisner DL, Akerley W, Bauman JR, Bharat A, Bruno DS, Chang JY, Chirieac LR, D'Amico TA, *et al*: NCCN guidelines insights: Non-small cell lung cancer, version 2.2021. J Natl Compr Canc Netw 19: 254-266, 2021.

- 4. NSCLC Meta-analyses Collaborative Group; Arriagada R, Auperin A, Burdett S, Higgins JP, Johnson DH, Le Chevalier T, Le Pechoux C, Parmar MK, Pignon JP, *et al*: Adjuvant chemotherapy, with or without postoperative radiotherapy, in operable non-small-cell lung cancer: two meta-analyses of individual patient data. Lancet 375: 1267-1277, 2010.
- NSCLC Meta-analysis Collaborative Group: Preoperative chemotherapy for non-small-cell lung cancer: A systematic review and meta-analysis of individual participant data. Lancet 383: 1561-1571, 2014.
- Hirsch FR, Scagliotti GV, Mulshine JL, Kwon R, Curran WJ Jr, Wu YL and Paz-Ares L: Lung cancer: Current therapies and new targeted treatments. Lancet 389: 299-311, 2017.
- Reck M, Rodríguez-Abreu D, Robinson AG, Hui R, Csőszi T, Fülöp A, Gottfried M, Peled N, Tafreshi A, Cuffe S, *et al*: Pembrolizumab versus chemotherapy for PD-L1-positive non-small-cell lung cancer. N Engl J Med 375: 1823-1833, 2016.
 Rizvi NA, Cho BC, Reinmuth N, Lee KH, Luft A, Ahn MJ, van den Heuvel MM, Cobo M, Vicente D, Smolin A, *et al*:
- 8. Rizvi NA, Cho BC, Reinmuth N, Lee KH, Luft A, Ahn MJ, van den Heuvel MM, Cobo M, Vicente D, Smolin A, et al: Durvalumab with or without tremelimumab vs standard chemo-therapy in first-line treatment of metastatic non-small cell lung cancer: The MYSTIC phase 3 randomized clinical trial. JAMA Oncol 6: 661-674, 2020.
- Forde PM, Chaft JE, Smith KN, Anagnostou V, Cottrell TR, Hellmann MD, Zahurak M, Yang SC, Jones DR, Broderick S, *et al*: Neoadjuvant PD-1 blockade in resectable lung cancer. N Engl J Med 378: 1976-1986, 2018.
- 10. Provencio M, Nadal E, Insa A, García-Campelo MR, Casal-Rubio J, Dómine M, Majem M, Rodríguez-Abreu D, Martínez-Martí A, De Castro Carpeño J, *et al*: Neoadjuvant chemotherapy and nivolumab in resectable non-small-cell lung cancer (NADIM): An open-label, multicentre, single-arm, phase 2 trial. Lancet Oncol 21: 1413-1422, 2020.
- Eichhorn F, Klotz LV, Kriegsmann M, Bischoff H, Schneider MA, Muley T, Kriegsmann K, Haberkorn U, Heussel CP, Savai R, *et al*: Neoadjuvant anti-programmed death-1 immunotherapy by pembrolizumab in resectable non-small cell lung cancer: First clinical experience. Lung Cancer 153: 150-157, 2021.
 Tong BC, Gu L, Wang X, Wigle DA, Phillips JD, Harpole DH Jr,
- Tong BC, Gu L, Wang X, Wigle DA, Phillips JD, Harpole DH Jr, Klapper JA, Sporn T, Ready NE and D'Amico TA: Perioperative outcomes of pulmonary resection after neoadjuvant pembrolizumab in patients with non-small cell lung cancer. J Thorac Cardiovasc Surg 163: 427-436, 2022.
 Mok TSK, Wu YL, Kudaba I, Kowalski DM, Cho BC, Turna HZ,
- Mok TSK, Wu YL, Kudaba I, Kowalski DM, Cho BC, Turna HZ, Castro G Jr, Srimuninnimit V, Laktionov KK, Bondarenko I, *et al*: Pembrolizumab versus chemotherapy for previously untreated, PD-L1-expressing, locally advanced or metastatic non-small-cell lung cancer (KEYNOTE-042): A randomised, open-label, controlled, phase 3 trial. Lancet 393: 1819-1830, 2019.
- Schuchert MJ, Normolle DP, Awais O, Pennathur A, Wilson DO, Luketich JD and Landreneau RJ: Factors influencing recurrence following anatomic lung resection for clinical stage I non-small cell lung cancer. Lung Cancer 128: 145-151, 2019.
- 15. Cascone T, William WN Jr, Weissferdt A, Leung CH, Lin HY, Pataer A, Godoy MCB, Carter BW, Federico L, Reuben A, et al: Neoadjuvant nivolumab or nivolumab plus ipilimumab in operable non-small cell lung cancer: The phase 2 randomized NEOSTAR trial. Nat Med 27: 504-514, 2021.
- 16. William WN Jr, Pataer A, Kalhor N, Correa AM, Rice DC, Wistuba II, Heymach J, Lee JJ, Kim ES, Munden R, *et al*: Computed tomography RECIST assessment of histopathologic response and prediction of survival in patients with resectable non-small-cell lung cancer after neoadjuvant chemotherapy. J Thorac Oncol 8: 222-228, 2013.
- Zhang T, Song X, Xu L, Ma J, Zhang Y, Gong W, Zhang Y, Zhou X, Wang Z, Wang Y, et al: The binding of an anti-PD-1 antibody to FcγRI has a profound impact on its biological functions. Cancer Immunol Immunother 67: 1079-1090, 2018.
- 18. Lee A and Keam SJ: Tislelizumab: First approval. Drugs 80: 617-624, 2020.
- Lu S, Wang J, Yu Y, Yu X, Hu Y, Ai X, Ma Z, Li X, Zhuang W, Liu Y, *et al*: Tislelizumab plus chemotherapy as first-line treatment for locally advanced or metastatic nonsquamous NSCLC (RATIONALE 304): A randomized phase 3 trial. J Thorac Oncol 16: 1512-1522, 2021.
- 20. Wang J, Lu S, Yu X, Hu Y, Sun Y, Wang Z, Zhao J, Yu Y, Hu C, Yang K, *et al*: Tislelizumab plus chemotherapy vs chemotherapy alone as first-line treatment for advanced squamous non-small-cell lung cancer: A phase 3 randomized clinical trial. JAMA Oncol 7: 709-717, 2021.

- 21. Kutob L and Schneider F: Lung cancer staging. Surg Pathol Clin 13: 57-71, 2020.
- 22. Siegel RL, Miller KD, Fuchs HE and Jemal A: Cancer statistics, 2022. CA Cancer J Clin 72: 7-33, 2022.
- 23. Wang J, Shen Q, Shi Q, Yu B, Wang X, Cheng K, Lu G and Zhou X: Detection of ALK protein expression in lung squamous cell carcinomas by immunohistochemistry. J Exp Clin Cancer Res 33: 109, 2014.
- 24. Forbes SA, Bhamra G, Bamford S, Dawson E, Kok C, Clements J, Menzies A, Teague JW, Futreal PA and Stratton MR: The catalogue of somatic mutations in cancer (COSMIC). Curr Protoc Hum Genet Chapter 10: Unit 10.11, 2008.
- 25. Lei Y, Lei Y, Shi X and Wang J: EML4-ALK fusion gene in non-small cell lung cancer. Oncol Lett 24: 277, 2022.
- 26. Chae YK, Hong F, Vaklavas C, Cheng HH, Hammerman P, Mitchell EP, Zwiebel JA, Ivy SP, Gray RJ, Li S, *et al*: Phase II study of AZD4547 in patients with tumors harboring aberrations in the FGFR pathway: results from the NCI-MATCH trial (EAY131) subprotocol W. J Clin Oncol 38: 2407-2417, 2020.
- 27. Brunner AM, Costa DB, Heist RS, Garcia E, Lindeman NI, Sholl LM, Oxnard GR, Johnson BE and Hammerman PS: Treatment-related toxicities in a phase II trial of dasatinib in patients with squamous cell carcinoma of the lung. J Thorac Oncol 8: 1434-1437, 2013.
- 28. Thatcher N, Hirsch FR, Luft AV, Szczesna A, Ciuleanu TE, Dediu M, Ramlau R, Galiulin RK, Bálint B, Losonczy G, et al: Necitumumab plus gemcitabine and cisplatin versus gemcitabine and cisplatin alone as first-line therapy in patients with stage IV squamous non-small-cell lung cancer (SQUIRE): An open-label, randomised, controlled phase 3 trial. Lancet Oncol 16: 763-774, 2015.
- Topalian SL, Taube JM and Pardoll DM: Neoadjuvant checkpoint blockade for cancer immunotherapy. Science 367: eaax0182, 2020.
- Broderick SR and Bott MJ: Neoadjuvant immunotherapy in patients with resectable non-small cell lung cancer. J Thorac Cardiovasc Surg 158: 1471-1474, 2019.
- 31. Lavin Y, Kobayashi S, Leader A, Amir ED, Elefant N, Bigenwald C, Remark R, Sweeney R, Becker CD, Levine JH, *et al*: Innate immune landscape in early lung adenocarcinoma by paired single-cell analyses. Cell 169: 750-765.e17, 2017.
- 32. Forde PM, Spicer J, Lu S, Provencio M, Mitsudomi T, Awad MM, Felip E, Broderick SR, Brahmer JR, Swanson SJ, et al: Neoadjuvant nivolumab plus chemotherapy in resectable lung cancer. N Engl J Med 386: 1973-1985, 2022.
- Williams PA, Zaidi SK and Sengupta R: AACR report on the impact of COVID-19 on cancer research and patient care. Clin Cancer Res 28: 609-610, 2022.
- 34. Ettinger DS, Wood DE, Aisner DL, Akerley W, Bauman JR, Bharat A, Bruno DS, Chang JY, Chirieac LR, DeCamp M, et al: NCCN guidelines[®] insights: Non-small cell lung cancer, version 2.2023. J Natl Compr Canc Netw 21: 340-350, 2023.
- Arriagada R, Dunant A, Pignon JP, Bergman B, Chabowski M, Grunenwald D, Kozlowski M, Le Péchoux C, Pirker R, Pinel MI, *et al*: Long-term results of the international adjuvant lung cancer trial evaluating adjuvant Cisplatin-based chemotherapy in resected lung cancer. J Clin Oncol 28: 35-42, 2010.
 Wang J, Yu X, Lu S, Hu Y, Sun Y, Wang Z, Zhao J, Yu Y, Hu C,
- 36. Wang J, Yu X, Lu S, Hu Y, Sun Y, Wang Z, Zhao J, Yu Y, Hu C, Yang K, *et al*: Phase III study of tislelizumab plus chemotherapy vs chemotherapy alone as first-line (1L) treatment for advanced squamous non-small cell lung cancer (sq NSCLC). J Clin Oncol 38 (Suppl): S9554, 2020.
- 37. BeiGene: Comparing the efficacy and safety of a new additional treatment with tislelizumab in non-small cell lung cancer (NSCLC). U.S. National Library of Medicine, 2023. Available from: https://clinicaltrials.gov/ct2/show/NCT04379635.
- 38. Hu X, Hu C, Liu X, Ma F, Xie J, Zhong P, Tang C, Fan D, Gao Y, Feng X, *et al*: Tumor regression rate, PD-L1 expression, pembrolizumab/nab-paclitaxel-based regimens, squamous cell carcinoma, and comorbidities were independently associated with efficacy of neoadjuvant chemoimmunotherapy in non-small cell lung cancer. Front Oncol 12: 1057646, 2023.
- 39. La Fleur L, Falk-Sörqvist E, Smeds P, Berglund A, Sundström M, Mattsson JS, Brandén E, Koyi H, Isaksson J, Brunnström H, *et al*: Mutation patterns in a population-based non-small cell lung cancer cohort and prognostic impact of concomitant mutations in KRAS and TP53 or STK11. Lung Cancer 130: 50-58, 2019.

- 40. Travis WD, Dacic S, Sholl LM and Wistuba II: Pathologic assessment of lung squamous cell carcinoma after neoadjuvant immunotherapy. J Thorac Oncol 16: e9-e10, 2021.
- Szeto GL and Finley SD: Integrative approaches to cancer immunotherapy. Trends Cancer 5: 400-410, 2019.
- 42. Hu J, Zhang L, Xia H, Yan Y, Zhu X, Sun F, Sun L, Li S, Li D, Wang J, et al: Tumor microenvironment remodeling after neoadjuvant immunotherapy in non-small cell lung cancer revealed by single-cell RNA sequencing. Genome Med 15: 14, 2023.
- 43. Wolchok JD, Hoos A, O'Day S, Weber JS, Hamid O, Lebbé C, Maio M, Binder M, Bohnsack O, Nichol G, *et al*: Guidelines for the evaluation of immune therapy activity in solid tumors: Immune-related response criteria. Clin Cancer Res 15: 7412-7420, 2009.
- 44. Bott MJ, Yang SC, Park BJ, Adusumilli PS, Rusch VW, Isbell JM, Downey RJ, Brahmer JR, Battafarano R, Bush E, *et al*: Initial results of pulmonary resection after neoadjuvant nivolumab in patients with resectable non-small cell lung cancer. J Thorac Cardiovasc Surg 158: 269-276, 2019.
- 45. Lee J, Chaft J, Nicholas A, Patterson G, Waqar S, Toloza E, Haura E, Raz D, Reckamp K, Merritt R, *et al*: P2.04-88 surgical outcomes of a multicenter phase II trial of neoadjuvant atezolizumab in resectable stages Ib-IIIb NSCLC: Update on LCMC3 clinical trial. J Thorac Oncol 14 (Suppl): S744, 2019.
- 46. Gao S, Li N, Gao S, Xue Q, Ying J, Wang S, Tao X, Zhao J, Mao Y, Wang B, *et al*: Neoadjuvant PD-1 inhibitor (Sintilimab) in NSCLC. J Thorac Oncol 15: 816-826, 2020.

- 47. Sun C, Liu Y, Zhang P, Wang X, Xu Y, Lin X, Ma X, Guo Y, Qiu S, Shao G, *et al*: Interim analysis of the efficiency and safety of neoadjuvant PD-1 inhibitor (sintilimab) combined with chemotherapy (nab-paclitaxel and carboplatin) in potentially resectable stage IIIA/IIIB non-small cell lung cancer: A single-arm, phase 2 trial. J Cancer Res Clin Oncol 149: 819-831, 2023.
- 48. Provencio-Pulla M, Nadal-Alforja E, Cobo M, Insa A, Costa Rivas M, Majem M, Rodriguez-Abreu D, Lopez-Vivanco G, Domine M, Del Barco Morillo E, *et al*: Neoadjuvant chemo/immunotherapy for the treatment of stages IIIA resectable non-small cell lung cancer (NSCLC): A phase II multicenter exploratory study-NADIM study-SLCG. J Clin Oncol 36 (Suppl): S8521, 2018.
- 49. Shu CA, Gainor JF, Awad MM, Chiuzan C, Grigg CM, Pabani A, Garofano RF, Stoopler MB, Cheng SK, White A, *et al*: Neoadjuvant atezolizumab and chemotherapy in patients with resectable non-small-cell lung cancer: An open-label, multicentre, single-arm, phase 2 trial. Lancet Oncol 21: 786-795, 2020.
- Goldstraw P, Ball D, Jett JR, Le Chevalier T, Lim E, Nicholson AG and Shepherd FA: Non-small-cell lung cancer. Lancet 378: 1727-1740, 2011.



Copyright © 2023 Cui et al. This work is licensed under a Creative Commons Attribution-NonCommercial-NoDerivatives 4.0 International (CC BY-NC-ND 4.0) License.