Endoscopic Tenolysis of Flexor Hallucis Longus Tendon: Surgical Technique



Theresa Rebecca Olden, Dr., and Jacques Vallotton, M.D.

Abstract: Flexor hallucis longus tendon release for surgical treatment of functional hallux limitus—associated conditions is described. This release is obtained by arthroscopic correction of the tendon's blockage, which is located at the retrotalar pulley. The procedure restores the ability for dorsiflexion of the first toe in ankle dorsiflexion (positive stretch test result). Such movement was not possible before, causing a modified gait pattern and affecting the biomechanics of the foot and leg. This explains why the procedure creates favorable changes concerning foot dynamics by restoration not only of the normal tendon glide but also of the normal mobility of the subtalar joint.

Flexor hallucis longus (FHL) tendon release for surgical treatment of functional hallux limitus—associated conditions¹ is described in this technical note. The diagnostic test of functional hallux limitus is called the "stretch test" (Fig 1). A positive test result identifies the tendon's blockage, which is located at the retrotalar pulley^{2,3} (Fig 2).

To relieve this impingement, we use the technique described in this article. It restores the ability for dorsiflexion of the first toe in ankle dorsiflexion. Because this movement was not possible before, it caused a modified gait pattern and affected the biomechanics of the foot and leg.⁴⁻⁷ This explains why the procedure creates favorable changes concerning foot dynamics by restoration not only of the normal tendon glide but also of the normal mobility of the subtalar joint.³ Our minimally invasive approach was tested on more than 700 feet and allows for early mobilization with minor complications.⁸

2212-6287/20346

https://doi.org/10.1016/j.eats.2020.05.006

Surgical Technique

Surgery is performed with the patient in the prone position under general or epidural anesthesia by 1 surgeon and 1 assistant. The feet should extend just beyond the operating table, and the operative foot is elevated slightly. Standard arthroscopic equipment is used, including low-pressure, low-flow pump systems and a Synergy 5.5-mm endoscope (Arthrex, Naples, FL) with a 30° angle.

We work with a classic 2-portal endoscopic approach: 1 posterolateral portal for the camera and 1 posteromedial portal for the instruments^{9,10} (Fig 3). Performing dissection using the ArthroCare Super Turbovac 90 wand handpiece (Smith & Nephew Endoscopy, Andover, MA), we visualize the posterolateral tubercle of the talus and the subtalar joint. Then, starting from a central position, we move upward, medial, and anterior against the medial talar wall, until the first fibers of the pulley are identified by their pearly color. When the pulley is moved forward, the FHL tendon can be seen and its inability to glide properly can be assessed.

Good visualization is mandatory but is sometimes difficult to achieve. Fluoroscopy can help to visualize the subtalar joint in difficult cases, especially when the posterolateral tubercle is prominent. A single sagittal view with the probe in contact with bone is enough to obtain the landmarks. Dissection is guided by the talar wall and has to start from lateral to medial to minimize the risk of neurovascular lesions. The ArthroCare device has to be continuously in contact with the bone. To assess nerve stimulation, the assistant holds the foot on its plantar surface.

Resection of the pulley is achieved using the Arthro-Care device, directing it from anterior to posterior and

From Medicol Centre Orthopédique d'Ouchy, Lausanne, Switzerland.

The authors report no conflicts of interest in the authorship and publication of this article. Full ICMJE author disclosure forms are available for this article online, as supplementary material.

Received March 10, 2020; accepted May 11, 2020.

Address correspondence to Theresa Rebecca Olden, Dr., Medicol Centre Orthopédique d'Ouchy, Av d'Ouchy 41, CH-1006 Lausanne, Switzerland. E-mail: theresa.olden@medicol.ch

^{© 2020} by the Arthroscopy Association of North America. Published by Elsevier. This is an open access article under the CC BY-NC-ND license (http:// creativecommons.org/licenses/by-nc-nd/4.0/).

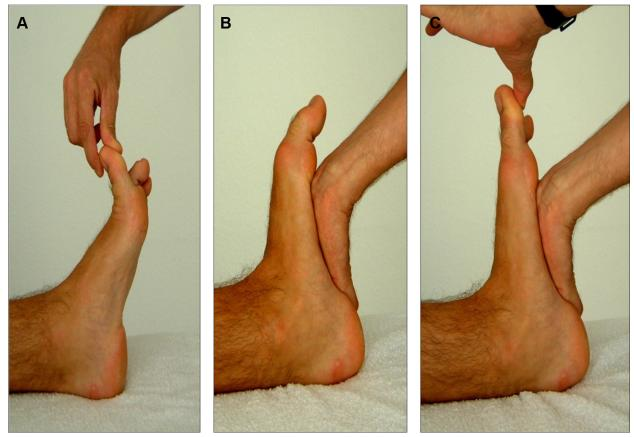

Fig 1. Flexor hallucis longus stretch test. The patient is in the prone position. (A) Sagittal clinical view of medial side of left ankle and foot. The ankle is in plantar flexion. Full range of motion of the first metatarsophalangeal joint is verified. (B) The ankle is maintained in dorsiflexion by applying pressure at the metatarsal heads. (C) When the ankle is forced into passive dorsiflexion and there is an inability to dorsiflex the first metatarsophalangeal joint, the test result is positive.

from upward to downward. This release concerns only the retrotalar pulley and not the retinaculum of the calcaneal tunnel.

The restoration of the normal tendon glide is then assessed clinically while dorsiflexing the great toe in ankle dorsiflexion. Surgically, the result of the release can be assessed by pulling the tendon backward with the probe. This manipulation allows visualization of the tunnel in front of the tendon and the space created by the release (Fig 4). Synovial remnants situated at the lower part of the retrotalar tunnel are excised if deemed necessary. In case of a posterior bony overgrowth adding to the conflict by limitation of the tendon glide or the presence of an os trigonum, resection using the Synergy Shaver handpiece (Arthrex) with a 3.8-mm blade might follow to a certain degree depending on the preoperative clinical and imaging assessment. Finally, the subtalar joint is examined for normal and unrestricted motion.

A distal location of the musculotendinous junction or a hypertrophic muscular belly predisposes to impingement in the tunnel and needs special care. Therefore, in some cases, it is not sufficient to release the pulley to obtain a free glide of the tendon. If a bony bump at the medial side of the posterolateral tubercle prevents the glide of the muscle backward, bony resection is mandatory. The arthroscopic view will then confirm the improvement in the tendon glide. This anatomic condition was present in 25% of cases in our series.⁴

After completion of the procedure, the portals are closed with sutures. Special care is needed to avoid incorporating the nervous branches in the sutures. Finally, a compression dressing is applied around the ankle joint.

Table 1 summarizes the pearls and pitfalls of this procedure, and Table 2 outlines its advantages and disadvantages. Video 1 shows and explains the whole intervention.

Discussion

Our minimally invasive approach entails a minimal tissue detachment and a focused and limited dissection of the hindfoot anatomic area, thus minimizing the potential complications that could arise. The most common complication is nerve injury to the sural and saphenous nerves. This can lead to neuroma formation, requiring a subsequent intervention.⁸ Another complication can be

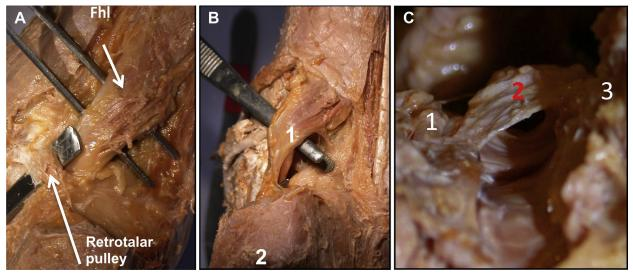

Fig 2. Anatomic location of impingement in retrotalar tunnel. An anatomic sample of the right foot in the prone position is shown from a sagittal view. (A) Posterior view of flexor hallucis longus (FHL) muscle and tendon with pulley. (B) Posterior view of FHL muscle and tendon without pulley. (1, FHL tendon; 2, calcaneus.) (C) Retrotalar tunnel with pulley visualized from below (FHL tendon removed). (1, posterior medial tubercle; 2, retrotalar pulley; 3, posterior lateral tubercle.)

deep or superficial wound infection; treatment is conducted nonoperatively.¹¹⁻¹³

Tissue attachments are preserved, and bony resection is as minimized as possible. Therefore, we use repetitive controls of the tendon's ability to glide. Excessive resection could lead to muscle weakness or a fracture of the lateral rim.¹⁴ However, this procedure's safety is easily warranted if the surgical steps are thoroughly followed, and the overall complication rate is very low.¹¹⁻¹⁴ Furthermore, this technique provides a good alternative to the already existing open surgical approaches for FHL release and represents the first technique described to address the issue of FHL conflict during its passage through the

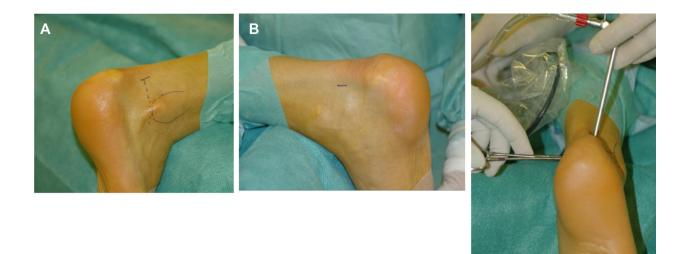

Fig 3. Classic 2-portal endoscopic approach. The patient is in the prone position, and the right foot is exposed. (A) Creation of posterolateral portal at level of tip of lateral malleolus, just lateral to Achilles tendon. Following the initial 0.5-cm skin incision, a mosquito clamp is used to split the subcutaneous tissue in a way that prevents injury to the adjacent sural nerve branches. The clamp should be directed toward the interdigital space between the first 2 toes. The bone surface is palpated with the tip of the clamp, which is subsequently removed and replaced by the scope obturator in the same direction. (B, C) The posteromedial portal is created at the mid distance between the medial malleolus and the Achilles tendon border. Following the skin incision, a mosquito clamp is introduced and directed toward the obturator and forward to the Achilles tendon. When the mosquito clamp touches the shaft of the obturator, it has to be opened to create a space at the posterior aspect of the talus that is needed for the outflow.

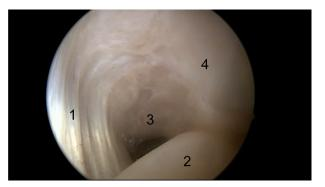

Fig 4. Visualization of retrotalar space: arthroscopic superiorinferior view of medial side of ankle. The patient is in the prone position during the intervention. Assessment of the space created by resection of the pulley is performed, and the possible need to excise synovial remnants or bony overgrowth to maximize the space is evaluated. (1, retrotalar pulley; 2, flexor hallucis longus tendon; 3, retrotalar tunnel; 4, talus.)

retrotalar tunnel.¹⁵⁻¹⁹ It not only addresses a local tendon problem but also restores the normal functional anatomy of the foot by drastically improving local and remote biomechanics.⁵

The arthroscopically assisted section of the retrotalar pulley and the subsequent re-establishment of the tendon glide restore the subtalar mobility and allow the kinetic chain of the lower extremity to regain its natural dynamic balance, as we observed in our series. Our technique has been validated by using a gait-analysis assessment preoperatively, as well as postoperatively. Our results have clearly illustrated substantial favorable changes concerning foot dynamics in gait, thus highlighting the efficacy and consistency of our technique.⁴ We have also shown that this technique results not only in restoration of the normal tendon glide but also in restoration of the normal mobility of the subtalar joint.^{3,8} In today's world with an ongoing demand for better surgical results, especially in patients who

 Table 1. Pearls and Pitfalls

The surgeon should ensure a good outflow.

Radiologic landmarks can be obtained by fluoroscopy if necessary. Dissection should be carried out step by step in contact with bone. The surgeon should work laterally to the FHL tendon (the nerve

- bundle is medial). Nerve stimulation is checked by holding the foot (assistant).
- The surgeon should ensure that the pulley is completely released (lower part).
- The surgeon should check whether a bony bump is involved in impingement; excessive resection should be avoided.

The skin must be sutured very carefully to preserve the nerve branches.

NOTE. A summary of essential information based on experience or observation is provided. The items listed are helpful to deal with problems that could be encountered while carrying out the described arthroscopic technique and to be aware of its risk-benefit balance.

FHL, flexor hallucis longus.

Table 2. Advantages and Disadvantages

The procedure has a short duration and there is no need of a tourniquet. Since the biomechanical chain of the lower limb is restored, the benefits are not limited to the operative area alone.

The procedure allows quick rehabilitation of patients, notably athletes. There is a minimal risk of complications and residual pain. An experienced surgeon is needed to limit complications and to carry out an efficient arthroscopic intervention.

NOTE. A summary of essential information based on experience or observation is provided. The items listed are helpful to deal with problems that could be encountered while carrying out the described arthroscopic technique and to be aware of its risk-benefit balance.

practice sports activities, this technique constitutes a safe and efficacious treatment option that ensures high patient satisfaction.

Acknowledgment

The authors acknowledge Lucien Delapraz, Human Resources business partner, Centre Orthopédique d'Ouchy, Lausanne.

References

- 1. Durrant B, Chockalingam N. Functional hallux limitus: A review. J Am Podiatr Med Assoc 2009;99:236-243.
- 2. Tzioupis C, Oliveto A, Grabherr S, Vallotton J, Riederer B. Identification of the retrotalar pulley of the flexor hallucis longus tendon. *J Anat* 2019;235:757-764.
- **3.** Vallotton J, Echeverri S, Dobbelaere-Nicolas V. Functional hallux limitus or rigidus caused by a tenodesis effect at the retrotalar pulley: Description of the functional stretch test and the simple hoover cord maneuver that releases this tenodesis. *J Am Podiatr Med Assoc* 2010;100:220-229.
- 4. Tzioupis CC, Diehl S, Boulos K, Aminian K, Rouhani H, Vallotton J. multi-segment model study to evaluate the sagittal plane blockade in patients with functional hallux limitus (FHL): Results after endoscopic tenolysis of the flexor hallucis longus at the retrotallar pulley. Presented at the 14th Congress of the European Federation of National Associations of Orthopaedics and Traumatology, Istanbul, Turkey, June 5-8, 2013.
- 5. Dananberg HJ. Sagittal plane biomechanics. *American Diabetes Association*. J Am Podiatr Med Assoc 2000;90:47-50.
- 6. Dananberg HJ. Gait style as an etiology to chronic postural pain. Part I. Functional hallux limitus. *J Am Podiatr Med Assoc* 1993;83:433-441.
- Dananberg HJ. Gait style as an etiology to chronic postural pain. Part II. Postural compensatory process. J Am Podiatr Med Assoc 1993;83:615-624.
- 8. Vallotton J. [Functional hallux limitus (FHL): A new explanation for overuse pathologies]. *Rev Med Suisse* 2014;10:2333-2337 [in French].
- 9. van Dijk CN, Scholten PE, Krips R. A 2-portal endoscopic approach for diagnosis and treatment of posterior ankle pathology. *Arthroscopy* 2000;16:871-876.
- Scheibling B, Koch G, Clavert P. Cadaver study of anatomic landmark identification for placing ankle arthroscopy portals. *Orthop Traumatol Surg Res* 2017;103:387-391.

- **11.** Deng DF, Hamilton GA, Lee M, et al. Complications associated with foot and ankle arthroscopy. *J Foot Ankle Surg* 2012;51:281-284.
- **12.** Miyamoto W, Takao M, Matsushita T. Hindfoot endoscopy for posterior ankle impingement syndrome and flexor hallucis longus tendon disorders. *Foot Ankle Clin* 2015;20:139-147.
- **13.** Galla M, Lobenhoffer P. Technique and results of arthroscopic treatment of posterior ankle impingement. *Foot Ankle Surg* 2011;17:79-84.
- 14. Pereira H, Vuurberg G, Stone J, Lui TH. Ankle tendoscopy: State of the art. *J ISAKOS* 2017;2:332-338.
- **15.** Monteagudo M, Maceira E, Martinez de Albornoz P. Foot and ankle tendoscopies: Current concepts review. *EFORT Open Rev* 2017;1:440-447.

- **16.** Kennedy JG, van Dijk PA, Murawski CD, et al. Functional outcomes after peroneal tendoscopy in the treatment of peroneal tendon disorders. *Knee Surg Sports Traumatol Arthrosc* 2016;24:1148-1154.
- 17. Vega J, Redo D, Savin G, Malagelada F, Dalmau-Pastor M. Anatomical variations of flexor hallucis longus tendon increase safety in hindfoot endoscopy. *Knee Surg Sports Traumatol Arthrosc* 2017;25:1929-1935.
- **18.** Spennacchio P, Cucchi D, Randelli PS, van Dijk NC. Evidence-based indications for hindfoot endoscopy. *Knee Surg Sports Traumatol Arthrosc* 2016;24:1386-1395.
- 19. Rungprai C, Tennant JN, Phisitkul P. Disorders of the flexor hallucis longus and os trigonum. *Clin Sports Med* 2015;34:741-759.