Check for updates

OPEN ACCESS

EDITED BY Jenq-Lin Yang, Kaohsiung Chang Gung Memorial Hospital, Taiwan

REVIEWED BY

Mehmet Akif Topçuoğu, Hacettepe University, Turkey Siu-Lung Chan, Boston Children's Hospital and Harvard Medical School, United States

*CORRESPONDENCE Chengyan Chu dychuchengyan@hotmail.com

SPECIALTY SECTION

This article was submitted to Neuroinflammation and Neuropathy, a section of the journal Frontiers in Aging Neuroscience

RECEIVED 05 June 2022 ACCEPTED 29 July 2022 PUBLISHED 12 August 2022

CITATION

Gao Y, Li D, Lin J, Thomas AM, Miao J, Chen D, Li S and Chu C (2022) Cerebral small vessel disease: Pathological mechanisms and potential therapeutic targets. *Front. Aging Neurosci.* 14:961661. doi: 10.3389/fnagi.2022.961661

COPYRIGHT

© 2022 Gao, Li, Lin, Thomas, Miao, Chen, Li and Chu. This is an open-access article distributed under the terms of the Creative Commons Attribution License (CC BY). The use, distribution or reproduction in other forums is permitted, provided the original author(s) and the copyright owner(s) are credited and that the original publication in this journal is cited, in accordance with accepted academic practice. No use, distribution or reproduction is permitted which does not comply with these terms.

Cerebral small vessel disease: Pathological mechanisms and potential therapeutic targets

Yue Gao¹, Di Li¹, Jianwen Lin², Aline M. Thomas³, Jianyu Miao², Dong Chen⁴, Shen Li⁵ and Chengyan Chu²*

¹Department of Neurointervention and Neurological Intensive Care, Dalian Municipal Central Hospital, Dalian, China, ²Department of Neurology, Dalian Municipal Central Hospital, Dalian, China, ³F. M. Kirby Research Center for Functional Brain Imaging, Kennedy Krieger Institution, Baltimore, MD, United States, ⁴Department of Neurosurgery, Dalian Municipal Central Hospital, Dalian, China, ⁵Department of Neurology and Psychiatry, Beijing Shijitan Hospital, Capital Medical University, Beijing, China

Cerebral small vessel disease (CSVD) represents a diverse cluster of cerebrovascular diseases primarily affecting small arteries, capillaries, arterioles and venules. The diagnosis of CSVD relies on the identification of small subcortical infarcts, lacunes, white matter hyperintensities, perivascular spaces, and microbleeds using neuroimaging. CSVD is observed in 25% of strokes worldwide and is the most common pathology of cognitive decline and dementia in the elderly. Still, due to the poor understanding of pathophysiology in CSVD, there is not an effective preventative or therapeutic approach for CSVD. The most widely accepted approach to CSVD treatment is to mitigate vascular risk factors and adopt a healthier lifestyle. Thus, a deeper understanding of pathogenesis may foster more specific therapies. Here, we review the underlying mechanisms of pathological characteristics in CSVD development, with a focus on endothelial dysfunction, blood-brain barrier impairment and white matter change. We also describe inflammation in CSVD, whose role in contributing to CSVD pathology is gaining interest. Finally, we update the current treatments and preventative measures of CSVD, as well as discuss potential targets and novel strategies for CSVD treatment.

KEYWORDS

cerebral small vessel disease, cognitive impairment, endothelial dysfunction, bloodbrain barrier breakdown, white matter change, inflammation

Introduction

Cerebral small vessel disease (CSVD) refers to a disorder of perforating cerebral arterioles, capillaries, and venules (Wardlaw et al., 2013b). Typical magnetic resonance imaging (MRI) markers of CSVD in the brain include white matter hyperintensities (WMHs), lacunes, microbleeds, enlarged perivascular spaces, and subcortical infarcts (Wardlaw et al., 2013c). CSVD was once thought to be innocuous with clinically silent

01

manifestations, but is now recognized as a major risk factor for stroke, present in about a quarter of ischemic strokes and most hemorrhagic strokes (Kapasi et al., 2017; Wardlaw et al., 2019). CSVD is also associated with gait problems and mood disturbances in older people (Choi et al., 2012; Wardlaw et al., 2013c). Furthermore, CSVD has become the leading vascular contributor to cognitive impairment and dementia worldwide, posing a massive burden to societies and health-care systems world-wide facing increased life expectancies and a more aged population (Gorelick et al., 2011).

Although the importance of and concern regarding CSVD is clearly recognized, there is a lack of effective prophylactic or therapeutic regimens. The current approach is management of vascular risk factors associated with CSVD including hypertension, smoking, diabetes, and hypercholesterolemia (Wardlaw et al., 2014, 2019). In fact, the failure in achieving a breakthrough for CSVD treatment is primarily due to a poor understanding of its etiology. Initially, a compromised blood-brain barrier (BBB) integrity was postulated to create both microbleeds and reduced blood flow distally that would induce ischemia and the subcortical infarcts (Wardlaw et al., 2003). These ischemic changes may in turn lead to the loss of oligodendrocytes, contributing to the impaired myelination in CSVD (Peters, 2007), which corresponds to the WMHs on MR images. However, a subsequent study suggested that endothelial dysfunction is the key initiator for CSVD and its pathogenesis, predating BBB breakdown (Rajani et al., 2018). Recently, the contribution of inflammation to CSVD has attracted increasing attention and an emerging concept of "inflammaging" referring to the chronic, sterile, low-grade inflammation observed in older organisms and humans, and brain inflammaging was proposed as an etiological factor for CSVD (Li T. et al., 2020).

Given the multifactorial and complex nature of CSVD, a better understanding of its pathogenesis would aid in the successful development of specific and effective interventions for CSVD. Hence, in this review we will integrate the pathophysiological events of the endothelium, smooth muscle cells, BBB, neural cells and inflammation and provide their possible linkages for more insight into CSVD pathogenesis. In addition, we will discuss the current treatments as well as potential targets to prevent and repair or even reverse the brain damage in CSVD.

Mechanistic insights into pathological alterations in cerebral small vessel disease

Endothelial dysfunction

Endothelial cells (ECs) serve as a functional and structural barrier between tissue and blood, modulating

blood flow, regulating transport of circulating components and participating in inflammatory processes. In the brain tissue, ECs have an additional role as a vital part of the BBB and the neurovascular unit (NVU) (Figure 1). Therefore, the alteration of ECs in function or quantity was initially believed to be an etiological contributor to CSVD. Several studies have revealed that brain ECs remain microscopically intact and that cellular loss is not observed even in cases with severe CSVD (Lammie, 2002; Craggs et al., 2013; Hainsworth et al., 2015). More recently, increasing evidence has emerged suggesting that endothelial dysfunction may initiate pathological changes, both in genetic and sporadic CSVD (Quick et al., 2021).

Endothelial dysfunction-induced brain damage manifests in several ways via different mechanisms (Figure 2). In CSVD patients, both impairment and autoregulation of cerebral blood flow (CBF) were observed using positron emission tomography (PET) and MRI, respectively (Poggesi et al., 2016). ECs are undeniably involved in this pathological change as one of the primary roles of ECs is to regulate the vascular tone of the vessel wall in cerebral arteries and microvessels. EC-derived nitric oxide (NO) is an important signaling molecule for local CBF regulation that mediates vessel dilation in response to external stimuli (Katusic and Austin, 2014; Hu et al., 2017; De Silva and Faraci, 2020). Reduced release of NO is an established metric for detecting endothelial dysfunction, as its occurrence has been reported to result in pathological vasoconstriction, compromised CBF, and ultimately, tissue ischemia (Gunarathne et al., 2009; Quick et al., 2021). The bioavailability of NO can be experimentally measured using the Griess reaction; however, a clinically relevant version of this method is not yet available. In patients, the relative change in reflective index (Δ RI%) upon administration of an NO-releasing \u03b32-andrenergic receptor stimulant agent such as Salbutamol can be used to evaluate endothelial function (Gunarathne et al., 2009). The level of endothelial NO synthase (eNOS), an enzyme that converts

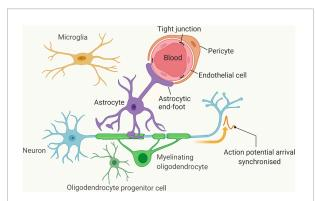

FIGURE 1

The Neurovascular Unit (NVU). Vascular (endothelial cells and pericytes) and brain (astrocytes, oligodendrocytes, and neurons) cells interact and function as a unit, millions of which reside in the brain. Figure created using **BioRender.com**.

L-arginine to NO, can be used to evaluate the production of NO as well. Studies in CSVD animal models and of the cerebrospinal fluid (CSF) of CSVD patients have reported reduced eNOS, indicating EC dysfunction (Quick et al., 2021). Additionally, vascular risk factors such as aging and hypertension, can raise the level of reactive oxygen species, driving eNOS to produce the destructive superoxide anion (O_2^-) , which in turn further degrades bioavailability of NO (Villamor et al., 2003; De Silva and Faraci, 2020). Endothelin-1 (ET1) is an important regulating factor for maintaining homeostasis in the vessel, which can act on smooth muscle cells to cause vasoconstriction, but also can stimulate adjacent ECs to produce NO to cause vasodilation (Houde et al., 2016). EC dysfunction results in elevated ET1 in plasma and disrupts the balance between NO and ET1, making ET1 another contributor to the pathological vasoconstriction (Galatius et al., 1999; Quick et al., 2021).

Semaphorin 3G, a recently characterized member of the class 3 secreted semaphorin subfamily, is heavily expressed in ECs, but not in neuronal or glial cells. It has been shown that Semaphorin 3G is an endothelium-derived synaptic organizer, whose loss in ECs resulted in behavioral and memory deficits (Zhang et al., 2014; Tan et al., 2019). This study demonstrated a critical role for semaphorin 3G in regulating synaptic function in the hippocampus via the Nrp2/PlexinA4 signaling cascade as well (Tan et al., 2019). Thus, it is speculated that ECs dysfunction may promote cognitive decline in CSVD via non-vascular effects on synaptic organization, in addition to vascular effects on CBF. When these effects are considered with its roles in maintaining the integrity of BBB and myelin (described in detail in the subsequent section), the magnitude of the potential impact of cerebral ECs on the pathological aetiology of CSVD can be fully appreciated. As for the causes of endothelial dysfunction, aging is the greatest risk factor for CSVD and a major contributor to endothelial dysfunction through several pathways involving adaptor protein p66^{Shc}, oxidative stress described more thoroughly elsewhere (De Silva and Faraci, 2020). Additionally, the linkage between endothelial dysfunction and another important risk factor for CSVD, hypertension, is also established (Dharmashankar and Widlansky, 2010), involving excessive vascular oxidative stress, vascular inflammation and reduced prostaglandins productions (Dharmashankar and Widlansky, 2010; Cipolla et al., 2018).

Blood-brain barrier breakdown

The BBB is primarily composed of ECs, the TJs between ECs, the basement membrane, astrocytic end-foot processes, and pericytes. It tightly regulates the movement of ions, molecules and cells to and from the circulating blood and the CSF or brain parenchyma, ensuring proper neuronal function as well as protecting the brain from harmful substances and pathogens. A breakdown of the BBB permits the

extravasation of fluids and other plasma constituents, causing an enlargement of the perivascular space, localized damage to brain parenchyma such as cerebral microbleeds, and white matter changes (Hartz et al., 2012; Wardlaw et al., 2013b; Ihara and Yamamoto, 2016). Furthermore, the impairment might also increase the interstitial fluid volume and thicken and/or stiffen arteriole walls, exacerbating their vasodilatation and further compromising transport of oxygen and nutrient (Wardlaw et al., 2019). Evidence that impairment of BBB is a key contributing component of CSVD pathogenesis is accumulating (Wardlaw, 2010). In autopsy studies oedemas were observed in white matter lesions, indicating fluid leakage due to impaired BBB (Feigin and Popoff, 1963; Black et al., 2009). This result was corroborated by a study that used albumin extravasation to evaluate BBB integrity, wherein widespread leakage was found in the aging brain and accumulated in severe white-matter lesions (Simpson et al., 2007). Recently, dynamic contrast-enhanced (DCE)-MRI has emerged as a novel tool to quantitatively evaluate BBB permeability in patients. Using the DCE-MRI method, multiple studies revealed that BBB integrity was disrupted in CSVD patients and that the extent of increased BBB permeability was associated with a higher white matter hyperintensity burden as well as cognitive decline (Munoz Maniega et al., 2017; Zhang et al., 2017; Li Y. et al., 2018; Walsh et al., 2021). Similarly, a longitudinal study investigated by Wardlaw et al. (2013a) revealed a significant correlation between poor functional outcome and increased BBB permeability in CSVD patients.

With regard to possible causes of BBB disruption in CSVD, several potential mechanisms have been proposed (Figure 2). The formation and maintenance of TJ proteins claudin-5 and occludin, which are expressed by ECs, are vital to the integrity of the BBB. An in vitro study showed ECs dysfunction resulted in a reduction of claudin-5 expression and in animal models and patients with CSVD, and EC dysfunction corresponded to BBB breaches (Nitta et al., 2003; Bailey et al., 2011; Rajani et al., 2018). ECs dysfunction may also promote the degradation of the TJ proteins by releasing MMP such as MMP-2 and MMP-9 (Yong et al., 2001; Gheissari et al., 2018; Loso et al., 2018). Using rat models of CSVD, one study found an increase in expression of MMP-2 and MMP-9, and consequently, a decrease in claudin-5 and occludin, which was mitigated with treatment of MMP inhibitors (Yang et al., 2007). In addition, oxidative stress (i.e., increased reactive oxygen species) due to aging and hypertension in CSVD are considered major risk factors of BBB failure as it reduces NO bioavailability, resulting in a loss of TJ proteins (De Silva and Miller, 2016). Recent studies have presented other potential mechanisms that give rise to BBB dysfunction with aging. Acid sphingomyelinase (ASM) is a sphingolipid metabolizing enzyme, primarily derived from ECs in brain. Park et al. (2018) found increased ASM is a critical factor for BBB disruption. Genetic inhibition and endothelial-specific

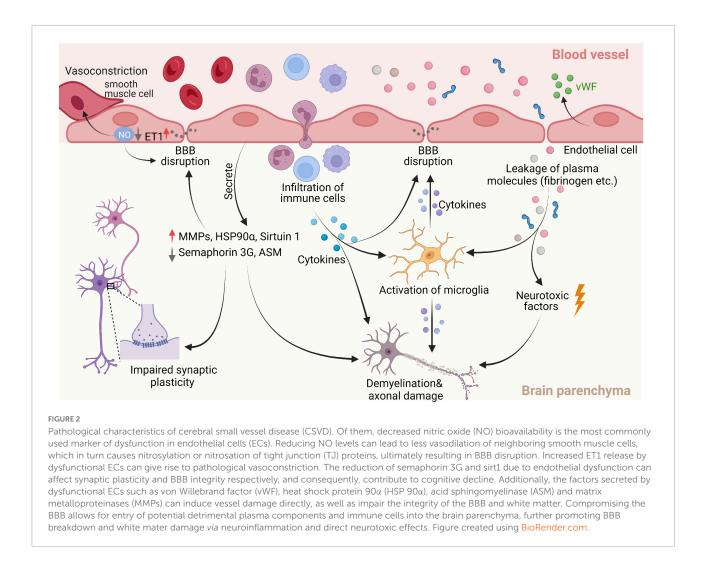

knockdown of ASM in mice ameliorated BBB breakdown. In contrast, overexpress of ASM in brain ECs accelerated BBB impairment and neurodegenerative change, suggesting a novel role for ASM in neurovascular function in aging (Park et al., 2018). The study also revealed that the increased permeability of the BBB associated with ASM expression is due to increased caveolae-mediated transcytosis, without detectable change in TJ proteins (Park et al., 2018). Transcriptional regulator sirtuin 1 is associated with endothelial dysfunction in aging. The declined expression of sirtuin 1 is linked to changes in permeability of the BBB in a study reported by Stamatovic et al. (Stamatovic et al., 2019). Conversely, the increased expression of sirtuin 1 protects against BBB impairment in aged transgenic mice (Stamatovic et al., 2019). The mechanism underlying sirtuin 1meaiated BBB integrity is associated with stabilization claudin-5/ZO-1 interactions and the level of claudin-5 expression (Stamatovic et al., 2019). More recently, in a rat model of chronic cerebral hypoperfusion representing CSVD, Sun et al. found pericyte loss in the brain associated with the BBB impairment (Sun et al., 2021).

White matter damage

WMH is a hallmark feature of human CSVD, predominantly observed around the ventricles and subcortically. The prevalence of WMH in MR images increases from about 5% for people aged 50 years to nearly 100% for people aged 90 years (Wardlaw, 2001). WMH is a well-established marker for predicting gait dysfunction via disruption of network and cortical thinning (de Laat et al., 2011; Kim et al., 2016). A wide range of evidence revealed WMH is associated with worse cognitive performance in CSVD (Debette and Markus, 2010; van der Holst et al., 2018; Jiang J. et al., 2022) and is due to disrupted structural and functional connectivity, as well as changes in cortical thickness at multiple cognitive domains (Righart et al., 2013; Tuladhar et al., 2015; Ter Telgte et al., 2018). Pathological changes of WMH are associated with several aspects of white matter damage including demyelination, loss of oligodendrocytes and axonal damage (Gouw et al., 2011). Both hypoperfusion and BBB impairment have been suggested as causes of WMH.

Compelling studies have observed hypoperfusion in the WMH using PET and MRI, likely resulting from vascular pathology involving multiple small arterioles (Moody et al., 1997; Markus et al., 2000; Thal et al., 2003; Makedonov et al., 2013; Wong et al., 2019). Interestingly, a comparative study found low CBF in normal-appearing white matter as well, to a lesser extent than that in the regions of WMH (O'Sullivan et al., 2002). Consistent with these findings, Promjunyakul et al. (2018) recently reported normal-appearing white matter with low CBF becoming abnormal at follow-up. The investigation also used diffusion tensor imaging (DTI) to evaluate the structural integrity of white matter. They concluded that CBF and DTI metrics were able to independently predict WMH growth and that WMH progression is likely due to demyelinating injury, secondary to insufficient perfusion (Promjunyakul et al., 2018). Although the etiology of impaired CBF in white matter still remains incomplete and unclear, ECs dysfunction-mediated pathological vasodilation is considered a pivotal contributor as we discussed earlier. More recently, a study using stroke-prone spontaneously hypertensive rat (SHR-SP) as a CSVD model showed that dysfunctional ECs secrete HSP 90a, which impeded oligodendroglial differentiation, thereby impairing myelination and myelin repair (Rajani et al., 2018). The authors also revealed that restoring EC function was able to reverse the oligodendroglia pathologies. Thus, this evidence supports EC dysfunction as one of the determinant contributors to white matter damage via vascular and nonvascular effects.

A compromised BBB is another pathology linked to the development of WMH (Figure 2). In an MRI study, BBB breakdown in the WMH was worse than that in the normalappearing white matter and gray matter, evidenced by higher leakage rates and volumes (Wong et al., 2019). BBB impairment was aggravated in proximity to WMH. This finding supports previous studies in which an increase in BBB permeability near the WMH was found, implying that the BBB in normal appearing white matter is increasingly impaired in proximity to WMH (Huisa et al., 2015; Wardlaw et al., 2016; Munoz Maniega et al., 2017). Furthermore, it has been reported that MRI diffusivity is able to discriminate WMH from normal-appearing white matter, including mild WMH (Ihara and Yamamoto, 2016). Thus, BBB impairment might be an early predictor of white matter damage, occurring prior to the formation of WMH. Several hypotheses have been raised concerning the white matter damage resulting from leaky BBB. The impaired BBB may cause an increase in interstitial fluid and the resulting perivascular edema can intoxicate brain cells (Li Q. et al., 2018). Additionally, BBB breakdown allows for the entry of potentially harmful toxins and immune cells into the brain, which may directly cause deleterious effects (Sweeney et al., 2018). The leaky constituents can indirectly cause brain injury as well. For instance, the extravasated fibrinogen obstructs the maturation of oligodendrocyte precursor cells, thereby inhibiting myelin

maintenance and repair (Wardlaw et al., 2019). Fibrin cleaved from fibrinogen is able to trigger local neuroinflammation by activating microglia and recruiting peripheral macrophages, cells known to contribute to the progression of demyelination (Petersen et al., 2018; Sweeney et al., 2018). Although evidence supports BBB breakdown playing a pivotal role in WMH formation, it is important to note that the BBB can remain intact in patients with WMHs, as exemplified by Rajani et al. (2019). Likewise, Hainsworth et al. (2017) corroborated a lack of direct association of BBB dysfunction with white matter abnormalities. Therefore, further research in this area is required to elucidate this important relationship.

Inflammation

There is growing interest in exploring the relationship between inflammation and CSVD. Based on circulating biomarkers, CSVD inflammation is classified as either systemic inflammation (e.g., C-reactive protein, interleukin-6) or vascular inflammation (e.g., homocysteine, vWF) (Poggesi et al., 2016; Low et al., 2019). Interestingly, regional analysis showed vascular and systemic inflammation appears to correspond to two subtypes of CSVD with different site preferences (Low et al., 2019). Vascular inflammation is associated with the formation of CSVD in brain regions supplied by deep perforator arteriopathy (DPA) (e.g., basal ganglia) (Low et al., 2019; Li T. et al., 2020), while systemic inflammation is often linked to cerebral amyloid angiopathy (CAA)-related vascular injury in brain regions supplied by cortical and leptomeningeal vessels (Low et al., 2019; Li T. et al., 2020). One possible explanation for the differential vulnerability to vascular damage is due to distinct features of the cerebrovascular network in certain regions (Low et al., 2019). Although the link between CSVD subtype and inflammation classification is unclear, evidence supports inflammation's involvement in critical pathophysiological mechanisms of endothelial dysfunction and BBB disruption. In the spontaneously hypertensive rat (SHR) CSVD animal model, Kaiser et al. (2014) showed peripheral immune cell (e.g., T cells, NK cells) migration and microglial activation (e.g., IL-1 β secretion), in conjunction with inflammation, endothelial dysfunction and BBB disruption. In the same CSVD model, Zhang et al. (2019). observed cognitive function of the SHR animals concomitantly with a high expression of Toll-like receptor 4 (TLR4) in the hippocampus, which is a key signal transduce to trigger inflammatory responses. Consistently, Gao et al. (2019) not only confirmed the high expression of TLR4 in hippocampus but also glial (microglia and astrocyte) activation and evaluated level of IL-1 β and TNF- α . The study also found white matter degeneration in corpus callosum and external capsule of SHR. In the SHR-SP model, Jalal et al. (2015) reported infiltrating T cells and neutrophils appeared around endothelial cells and BBB leakage was observed subsequently.

The animals exhibited extensive white matter abnormalities and behavioral decline, which were effectively restored by treatment with anti-inflammatory agent minocycline. Brain-gut axis refers to the bidirectional signaling between the gastrointestinal tract, or gut microbiota, and the brain (Dinan and Cryan, 2017). The axis has gained growing interest in recent years for its role in maintaining homeostasis. Accumulating evidence suggest a link between the gut microbiome and the development of cardiovascular diseases and neurodegenerative disorders (Karlsson et al., 2012; Friedland, 2015; Durgan et al., 2019; Sanchez-Rodriguez et al., 2020). Using SHR-SP model, James et al. (Nelson et al., 2021). provided direct evidence that the gut microbiome involved in the onset or progression of CSVD via influencing the integrity of BBB. The possible mechanism is that microbiome enhanced inflammation in the gut, which may become systemic, eventually inducing neuroinflammation via the brain-gut axis. A medical research council cognitive function and aging study also revealed the elevation of inflammatory markers in close proximity to diseased arteries accompanied by BBB dysfunction (Wharton et al., 2015). A more recent clinical study found an association between neutrophil count and CSVD, especially in enlarged perivascular spaces within the basal ganglia and in lacunes, supporting its value for predicting the presence of CSVD (Jiang L. et al., 2022). Possible mechanisms of inflammation in CSVD development include in endothelial dysfunction, white matter lesions and BBB disruption (Jiang L. et al., 2022). The relationship between inflammation and BBB impairment is well-documented; however, the direction of causality remains debatable. Several studies suggest that BBB damage precedes inflammation, enabling entry of detrimental plasma components and immune cells (Petersen et al., 2018; Sweeney et al., 2018). Others believe that inflammation compromises BBB integrity, which can be preserved by pharmacologically blocking the inflammation (Abbott, 2000; Yenari et al., 2006; Rouhl et al., 2012; Kerkhofs et al., 2020). More recently, Walsh et al. (2021), using PET imaging of the translocator protein ¹¹C-PK11195, found both microglial activation and increased BBB permeability occurred in sporadic CSVD, but they were spatially distinct processes. A possible explanation for this finding is that these two processes might occur independently of each other (Edison, 2021). Thus, to reveal the sequence of BBB and inflammation in CSVD, longitudinal studies with multiple time points would be valuable.

Other potential risk factors of CSVD inflammation have gained attention as well (**Figure 3**). Hypertension and advanced age are well-known epidemiologic risk factors for CSVD (Schreiber et al., 2020). They are the major contributors to the pathologic changes of cerebral small vessels, characterized by loss of smooth muscle cells from the tunica media, deposits of fibro-hyaline material, narrowing of the lumen, and thickening of the vessel wall (Pantoni, 2010). Ultimately, the vascular remodeling/injury led to impaired CBF regulation and

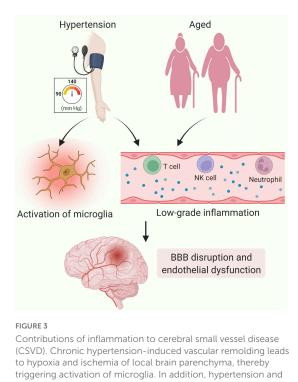

to hypoxia and ischemia of local brain parenchyma, thereby triggering activation of microglia. In addition, hypertension and aging can generate chronic, low-grade inflammation. The inflammatory molecules generated and immune cells recruited as a result contribute to BBB impairment and endothelial dysfunction. Figure created using BioRender.com.

subsequent hypoxia and ischemia of local brain parenchyma (Evans et al., 2021). These histopathological changes are recognized features of CSVD development. In addition to inducing vascular alterations, hypertension and aging can also cause endothelial dysfunction, BBB breakdown in CSVD as described in previous sections. Recently, hypertension has been proposed to trigger low grade systemic and vascular inflammation as well as activation of microglia, both which are also associated with CSVD (Petrie et al., 2018; Evans et al., 2021). Age-related inflammation, termed inflammaging, is an emerging concept that refers to the status of chronic, sterile, lowgrade inflammation in older organisms, resulting from cellular senescence, immunosenescence, mitochondrial dysfunction, defective autophagy, and metaflammation (Franceschi et al., 2000; Vitale et al., 2013). Inflammaging is increasingly considered a risk factor for CSVD, especially for age-related CSVD. A recent review from Li T. et al. (2020) proposed inflammaging might contribute to CSVD progression by inducing systemic and vascular inflammation. They suggested multiple inflammatory mediators such as tumor necrosis factor (TNF), caspase-1, IL-1β, and NOD-like receptor family pyrin domain containing 3 (NLRP3) inflammasome are produced during inflammaging, thereby resulting in BBB leakage and endothelial dysfunction.

Degeneration of smooth muscle cells

In CSVD, progressive degeneration and loss of smooth muscle cells are characteristic alterations that contribute to the vascular remodeling and the subsequently impaired regulation of CBF (Frosen and Joutel, 2018; Evans et al., 2021). Remodeling is often coupled with infiltration of plasma components or lipids in the vessel wall, which may further exacerbate vascular alteration and dysfunction. It has been reported that macrophages infiltrating vascular walls produce reactive oxygen species, provoke the hypertrophy of smooth muscle cells, and secrete MMPs (Virdis et al., 2004). Additionally, the infiltrating fibrinogen is able to inhibit the expression of peroxisome proliferators-activated receptors in smooth muscle cells, resulting in an increased expression of C-reactive protein and MMP-9 and an accelerated progression of atherosclerotic plaques (Wang et al., 2015). In mature arteries, smooth muscle cells maintain contractile phenotype with a low synthetic activity. In response to local environmental changes from injury or hypertension, the cells can convert to synthetic phenotype with decreased contractility and increased proliferation. This phenotypic conversion of smooth muscle cells was recently considered another pathological character of vascular remodeling in CSVD. Liu et al. (2021) using the SHR CSVD model revealed that smooth muscle cells in cerebral small arteries shifted from the contractile phenotype to synthetic phenotype during the chronic process of hypertension and aging. Li C. C. et al. (2020) successfully established a mouse CSVD model using angiotensin II, wherein BBB dysfunction, white matter damage and cerebral vascular remodeling (e.g., thickening of vascular wall) were found. The study also observed low expression of the contractile type marker α -smooth muscle actin ($\alpha\text{-}SMA)$ and high expression of high expression of the synthetic phenotype marker proliferating cell nuclear antigen (PCNA), indicating the phenotypic conversion of smooth muscle cells. The exact mechanism of smooth muscle cells degeneration is not yet well understood. It has been showed that amyloid ß (Aß) peptide deposition might be responsible in CAA (Frosen and Joutel, 2018). Interestingly, in SHR-SP, impaired Aß clearance was observed as well (Held et al., 2017), implicating a role in smooth muscle cells degeneration in non-amyloid CSVD. Nevertheless, future studies are required to elucidate the mechanisms of smooth muscle cells degeneration at in CSVD.

Prevention and treatment for cerebral small vessel disease

Prevention and treatment of CSVD include lifestyle modifications such as smoking and pharmacologic interventions. Antiplatelet, anti-hypertensive and statin therapies are standard pharmacologic treatments (Cannistraro et al., 2019). Anti-platelets are generally used for ischemia

stroke. A pooled analysis of randomized trials has shown that antiplatelet therapy such as aspirin after acute subcortical infarction reduces the risk of recurrent stroke by 30% (Kwok et al., 2015). A meta-analysis of four trials (ACCORD-MIND, PRoFESS, PROGRESS, and SCOPE) showed that intensive antihypertensive medication resulted in significantly less progression of WMH compared to guidelines for blood pressure reduction (van Middelaar et al., 2018). Statins are another evidence-based therapy for CSVD. Less WMH progression in patients who took low dose rosuvastatin than in control, suggesting statin might delay WMH progression (Ji et al., 2018). Another randomized controlled trial found low-dose statins before stroke reduced post-stroke WMH progression (Xiong et al., 2014). However, data from Prevention of Decline in Cognition after Stroke Trial (PODCAST) showed that neither intensive lipid-lowering nor blood pressure ameliorated the cognitive decline after stroke delay (Bath et al., 2017). Apparently, standard pharmacologic treatments are beneficial for CSVD treatment, but their efficacy is limited. Encouragingly, with improved understanding of the pathogenesis of CSVD, novel therapeutic interventions have been proposed. In an animal study, cilostazol, a phosphodiesterase inhibitor, reduced cognitive decline and ameliorated gliovascular damage via endothelial stabilization (Kitamura et al., 2017). The lacunar intervention (LACI-1 and LACI-2) Trials testing cilostazol for CSVD are ongoing (Blair et al., 2019; Wardlaw et al., 2020). Minocycline is an anti-inflammatory drug with multiple immune-modulating properties with promising clinical data for multiple sclerosis (Brundula et al., 2002; Metz et al., 2017). In CSVD models, Jalal et al. (2012, 2015) showed minocycline decreased neuroinflammation, alleviated white matter damage, improved behavioral performance, and prolonged life expectancy. Several other anti-inflammatory drugs including fingolimod, natalizumab and rituximab have been utilized to treat neuroinflammatory diseases and they are expected to be potent candidates for CSVD treatment (Fu and Yan, 2018).

Cell therapy is widely viewed as a promising strategy for treatment of neurological disorders. Currently, there is a considerable interest in stem-cell therapy for CSVD treatment. Nakazaki et al. (2019) reported the first study investigating the therapeutic potential of mesenchymal stem cells (MSCs) for improving cognitive impairment in a CSVD model of SHR. The study revealed that intravenously infused MSCs restored BBB function by remodeling the microvasculature and inhibited progressive brain atrophy by reducing Aß accumulation. As a result, improved cognitive function was achieved in the animals. Transplantation of MSCs was also found to increase the density of the pial microvascular network in the SHR brain, reaching a similar level as young Wistar-Kyoto rats (Sokolova et al., 2017). This finding implies that MSCs may have the potential to improve hypoperfusion resulting from the low CBF in CSVD. Given the above-mentioned contributions of white matter damage to CSVD development, white matter might be a compelling therapeutic target. In fact, several stem cell populations capable of differentiating into oligodendrocytes, e.g., oligodendrocyte progenitor cells and glial-restricted progenitors (GRPs), have been found to myelinate in the adult brain, resulting in both structural repair and functional restoration of damaged white matter (Piao et al., 2015; Li S. et al., 2019; Wang et al., 2021). Thus, transplantation of myelinated stem cells for CSVD treatment is worth evaluation in future research.

Conclusion

Cerebral small vessel disease is an important pathology of stroke, age-related cognitive decline, accounting for about half of all dementias. Controlling traditional risk factors via pharmacologic treatments and lifestyle modification are the current approaches for prevention and therapy of CSVD, particularly for patients with clinical presentations. Covert cerebral small vessel disease (ccSVD) is detectable on neuroimages lacking overt neurological manifestations, is highly prevalent in aging population and increases the risk of future stroke, dementia or death (Wardlaw et al., 2021; Bordes et al., 2022). A recent guideline released from European Stroke Organization (ESO) suggested that antiplatelet drugs such as aspirin are not recommended and little evidence is found for lipid lowering in ccSVD (Wardlaw et al., 2021). Thus, there is an urgent need to explore novel avenues to stop the development and clinical diseases resulting from ccSVD. The incomplete understanding of pathogenesis is a major reason for the lack of more specific preventive and therapeutic strategies for CSVD. Encouragingly, accumulating evidence supports pathophysiological changes such as endothelial dysfunction, white matter abnormality, and BBB impairment, as well as inflammation, are responsible for CSVD etiology. Such advancements in the understanding of CSVD has provided targets for potential CSVD remedies. Studies targeting endothelia and inflammation have obtained positive results in experimental studies. For exploring more potential targets and hastening their clinical translation, many questions

References

Abbott, N. J. (2000). Inflammatory mediators and modulation of bloodbrain barrier permeability. *Cell Mol. Neurobiol.* 20, 131–147. doi: 10.1023/A: 1007074420772 remain to be addressed in future studies, for instance the order of and interactions between these pathological changes. Additionally, the initiator of CSVD presence is still unclear, whose identification might allow the possibility for a reversal in the earliest stages.

Author contributions

YG, DL, DC, JL, JM, SL, and CC conceived and designed the manuscript. YG, AT, and CC wrote the main manuscript and revised the manuscript. All authors reviewed the manuscript, read and approved the final manuscript.

Funding

This work was supported by the Fund Project of Central Government for Guiding Development of the Local Science and Technology (Free exploration for basic research), Dalian Municipal Medicine and Science Planning Project (2011005), and Dalian Municipal Medical Key Specialty Climbing Project (2022ZZ215).

Conflict of interest

The authors declare that the research was conducted in the absence of any commercial or financial relationships that could be construed as a potential conflict of interest.

Publisher's note

All claims expressed in this article are solely those of the authors and do not necessarily represent those of their affiliated organizations, or those of the publisher, the editors and the reviewers. Any product that may be evaluated in this article, or claim that may be made by its manufacturer, is not guaranteed or endorsed by the publisher.

Bailey, E. L., Wardlaw, J. M., Graham, D., Dominiczak, A. F., Sudlow, C. L., and Smith, C. (2011). Cerebral small vessel endothelial structural changes predate hypertension in stroke-prone spontaneously hypertensive rats: A blinded, controlled immunohistochemical study of 5- to 21-week-old rats. *Neuropathol. Appl. Neurobiol.* 37, 711–726. doi: 10.1111/j.1365-2990.2011.01170.x

Bath, P. M., Scutt, P., Blackburn, D. J., Ankolekar, S., Krishnan, K., Ballard, C., et al. (2017). Intensive versus guideline blood pressure and lipid lowering in patients with previous stroke: main results from the pilot 'prevention of decline in cognition after stroke trial' (PODCAST) Randomised controlled trial. *PLoS One* 12:e0164608. doi: 10.1371/journal.pone.0164608

Black, S., Gao, F., and Bilbao, J. (2009). Understanding white matter disease: Imaging-pathological correlations in vascular cognitive impairment. *Stroke* 40, S48–52. doi: 10.1161/STROKEAHA.108.537704

Blair, G. W., Appleton, J. P., Flaherty, K., Doubal, F., Sprigg, N., Dooley, R., et al. (2019). Tolerability, safety and intermediary pharmacological effects of cilostazol and isosorbide mononitrate, alone and combined, in patients with lacunar ischaemic stroke: The LACunar Intervention-1 (LACI-1) trial, a randomised clinical trial. *EClinicalMedicine* 11, 34–43. doi: 10.1016/j.eclinm.2019.04.001

Bordes, C., Sargurupremraj, M., Mishra, A., and Debette, S. (2022). Genetics of common cerebral small vessel disease. *Nat. Rev. Neurol.* 18, 84–101. doi: 10.1038/ s41582-021-00592-8

Brundula, V., Rewcastle, N. B., Metz, L. M., Bernard, C. C., and Yong, V. W. (2002). Targeting leukocyte MMPs and transmigration: Minocycline as a potential therapy for multiple sclerosis. *Brain* 125, 1297–1308. doi: 10.1093/brain/awf133

Cannistraro, R. J., Badi, M., Eidelman, B. H., Dickson, D. W., Middlebrooks, E. H., and Meschia, J. F. (2019). CNS small vessel disease: A clinical review. *Neurology* 92, 1146–1156. doi: 10.1212/WNL.000000000007654

Choi, P., Ren, M., Phan, T. G., Callisaya, M., Ly, J. V., Beare, R., et al. (2012). Silent infarcts and cerebral microbleeds modify the associations of white matter lesions with gait and postural stability: Population-based study. *Stroke* 43, 1505–1510. doi: 10.1161/STROKEAHA.111.647271

Cipolla, M. J., Liebeskind, D. S., and Chan, S. L. (2018). The importance of comorbidities in ischemic stroke: Impact of hypertension on the cerebral circulation. *J. Cereb. Blood Flow Metab.* 38, 2129–2149. doi: 10.1177/0271678X18800589

Craggs, L. J., Hagel, C., Kuhlenbaeumer, G., Borjesson-Hanson, A., Andersen, O., Viitanen, M., et al. (2013). Quantitative vascular pathology and phenotyping familial and sporadic cerebral small vessel diseases. *Brain Pathol.* 23, 547–557. doi: 10.1111/bpa.12041

de Laat, K. F., Tuladhar, A. M., van Norden, A. G., Norris, D. G., Zwiers, M. P., and de Leeuw, F. E. (2011). Loss of white matter integrity is associated with gait disorders in cerebral small vessel disease. *Brain* 134, 73–83. doi: 10.1093/brain/awq343

De Silva, T. M., and Faraci, F. M. (2020). Contributions of aging to cerebral small vessel disease. *Annu. Rev. Physiol.* 82, 275–295. doi: 10.1146/annurev-physiol-021119-034338

De Silva, T. M., and Miller, A. A. (2016). Cerebral small vessel disease: Targeting oxidative stress as a novel therapeutic strategy?. *Front. Pharmacol.* 7:61. doi: 10. 3389/fphar.2016.00061

Debette, S., and Markus, H. S. (2010). The clinical importance of white matter hyperintensities on brain magnetic resonance imaging: Systematic review and meta-analysis. *BMJ* 341:c3666. doi: 10.1136/bmj.c3666

Dharmashankar, K., and Widlansky, M. E. (2010). Vascular endothelial function and hypertension: Insights and directions. *Curr. Hypertens. Rep.* 12, 448–455. doi: 10.1007/s11906-010-0150-2

Dinan, T. G., and Cryan, J. F. (2017). Gut instincts: Microbiota as a key regulator of brain development, ageing and neurodegeneration. *J. Physiol.* 595, 489–503. doi: 10.1113/JP273106

Durgan, D. J., Lee, J., McCullough, L. D., and Bryan, R. M. Jr. (2019). Examining the role of the microbiota-gut-brain axis in stroke. *Stroke* 50, 2270–2277. doi: 10.1161/STROKEAHA.119.025140

Edison, P. (2021). Microglial activation and blood-brain barrier leakage: Chicken and egg?. Brain 144, 1284–1285. doi: 10.1093/brain/awab149

Evans, L. E., Taylor, J. L., Smith, C. J., Pritchard, H. A. T., Greenstein, A. S., and Allan, S. M. (2021). Cardiovascular comorbidities, inflammation, and cerebral small vessel disease. *Cardiovasc. Res.* 117, 2575–2588. doi: 10.1093/cvr/cvab284

Feigin, I., and Popoff, N. (1963). Neuropathological changes late in cerebral edema: The relationship to trauma, hypertensive disease and binswanger's encephalopathy. *J. Neuropathol. Exp. Neurol.* 22, 500–511. doi: 10.1097/00005072-196307000-00011

Franceschi, C., Bonafe, M., Valensin, S., Olivieri, F., De Luca, M., Ottaviani, E., et al. (2000). Inflamm-aging. An evolutionary perspective on immunosenescence. *Ann. N. Y. Acad. Sci.* 908, 244–254. doi: 10.1111/j.1749-6632.2000.tb06651.x

Friedland, R. P. (2015). Mechanisms of molecular mimicry involving the microbiota in neurodegeneration. J. Alzheimers Dis. 45, 349–362. doi: 10.3233/ JAD-142841

Frosen, J., and Joutel, A. (2018). Smooth muscle cells of intracranial vessels: From development to disease. *Cardiovasc. Res.* 114, 501–512. doi: 10.1093/cvr/ cvv002

Fu, Y., and Yan, Y. (2018). Emerging role of immunity in cerebral small vessel disease. *Front. Immunol.* 9:67. doi: 10.3389/fimmu.2018.00067

Galatius, S., Wroblewski, H., Sorensen, V. B., Bie, P., Parving, H. H., and Kastrup, J. (1999). Endothelin and von willebrand factor as parameters of endothelial function in idiopathic dilated cardiomyopathy: Different stimuli for

release before and after heart transplantation?. Am. Heart J. 137, 549-554. doi: 10.1016/S0002-8703(99)70505-3

Gao, F., Jing, Y., Zang, P., Hu, X., Gu, C., Wu, R., et al. (2019). Vascular cognitive impairment caused by cerebral small vessel disease is associated with the TLR4 in the hippocampus. *J. Alzheimers Dis.* 70, 563–572. doi: 10.3233/JAD-190240

Gheissari, A., Meamar, R., Abedini, A., Roomizadeh, P., Shafiei, M., Samaninobandegani, Z., et al. (2018). Association of matrix metalloproteinase-2 and matrix metalloproteinase-9 with endothelial dysfunction, cardiovascular disease risk factors and thrombotic events in children with end-stage renal disease. *Iran. J. Kidney Dis.* 12, 169–177.

Gorelick, P. B., Scuteri, A., Black, S. E., Decarli, C., Greenberg, S. M., Iadecola, C., et al. (2011). Vascular contributions to cognitive impairment and dementia: A statement for healthcare professionals from the American heart association/American stroke association. *Stroke* 42, 2672–2713. doi: 10.1161/STR. 0b013e3182299496

Gouw, A. A., Seewann, A., van der Flier, W. M., Barkhof, F., Rozemuller, A. M., Scheltens, P., et al. (2011). Heterogeneity of small vessel disease: A systematic review of MRI and histopathology correlations. *J. Neurol. Neurosurg. Psychiatry* 82, 126–135. doi: 10.1136/jnnp.2009.204685

Gunarathne, A., Patel, J. V., Kausar, S., Gammon, B., Hughes, E. A., and Lip, G. Y. (2009). Glycemic status underlies increased arterial stiffness and impaired endothelial function in migrant South Asian stroke survivors compared to European Caucasians: Pathophysiological insights from the West Birmingham Stroke Project. *Stroke* 40, 2298–2306. doi: 10.1161/STROKEAHA.109.548388

Hainsworth, A. H., Minett, T., Andoh, J., Forster, G., Bhide, I., Barrick, T. R., et al. (2017). Neuropathology of white matter lesions, blood-brain barrier dysfunction, and dementia. *Stroke* 48, 2799–2804. doi: 10.1161/STROKEAHA.117. 018101

Hainsworth, A. H., Oommen, A. T., and Bridges, L. R. (2015). Endothelial cells and human cerebral small vessel disease. *Brain Pathol.* 25, 44–50. doi: 10.1111/bpa. 12224

Hartz, A. M., Bauer, B., Soldner, E. L., Wolf, A., Boy, S., Backhaus, R., et al. (2012). Amyloid-beta contributes to blood-brain barrier leakage in transgenic human amyloid precursor protein mice and in humans with cerebral amyloid angiopathy. *Stroke* 43, 514–523. doi: 10.1161/STROKEAHA.111.627562

Held, F., Morris, A. W. J., Pirici, D., Niklass, S., Sharp, M. M. G., Garz, C., et al. (2017). Vascular basement membrane alterations and beta-amyloid accumulations in an animal model of cerebral small vessel disease. *Clin. Sci.* 131, 1001–1013. doi: 10.1042/CS20170004

Houde, M., Desbiens, L., and D'Orleans-Juste, P. (2016). Endothelin-1: Biosynthesis, signaling and vasoreactivity. *Adv. Pharmacol.* 77, 143–175. doi: 10. 1016/bs.apha.2016.05.002

Hu, X., De Silva, T. M., Chen, J., and Faraci, F. M. (2017). Cerebral vascular disease and neurovascular injury in ischemic stroke. *Circ. Res.* 120, 449–471. doi: 10.1161/CIRCRESAHA.116.308427

Huisa, B. N., Caprihan, A., Thompson, J., Prestopnik, J., Qualls, C. R., and Rosenberg, G. A. (2015). Long-term blood-brain barrier permeability changes in binswanger disease. *Stroke* 46, 2413–2418. doi: 10.1161/STROKEAHA.115.009589

Ihara, M., and Yamamoto, Y. (2016). Emerging evidence for pathogenesis of sporadic cerebral small vessel disease. *Stroke* 47, 554–560. doi: 10.1161/STROKEAHA.115.009627

Jalal, F. Y., Yang, Y., Thompson, J., Lopez, A. C., and Rosenberg, G. A. (2012). Myelin loss associated with neuroinflammation in hypertensive rats. *Stroke* 43, 1115–1122. doi: 10.1161/STROKEAHA.111.643080

Jalal, F. Y., Yang, Y., Thompson, J. F., Roitbak, T., and Rosenberg, G. A. (2015). Hypoxia-induced neuroinflammatory white-matter injury reduced by minocycline in SHR/SP. *J. Cereb. Blood Flow Metab.* 35, 1145–1153. doi: 10.1038/jcbfm.2015.21

Ji, T., Zhao, Y., Wang, J., Cui, Y., Duan, D., Chai, Q., et al. (2018). Effect of low-dose statins and apolipoprotein E genotype on cerebral small vessel disease in older hypertensive patients: A subgroup analysis of a randomized clinical trial. J. Am. Med. Dir. Assoc. 19, 995–1002.e4. doi: 10.1016/j.jamda.2018.05.025

Jiang, J., Yao, K., Huang, X., Zhang, Y., Shen, F., and Weng, S. (2022). Longitudinal white matter hyperintensity changes and cognitive decline in patients with minor stroke. *Aging Clin. Exp. Res.* 34, 1047–1054. doi: 10.1007/ s40520-021-02024-5

Jiang, L., Cai, X., Yao, D., Jing, J., Mei, L., Yang, Y., et al. (2022). Association of inflammatory markers with cerebral small vessel disease in community-based population. *J. Neuroinflammation* 19:106. doi: 10.1186/s12974-022-02468-0

Kaiser, D., Weise, G., Moller, K., Scheibe, J., Posel, C., Baasch, S., et al. (2014). Spontaneous white matter damage, cognitive decline and neuroinflammation in middle-aged hypertensive rats: An animal model of early-stage cerebral small vessel disease. Acta Neuropathol. Commun. 2:169. doi: 10.1186/s40478-014-0 169-8

Kapasi, A., DeCarli, C., and Schneider, J. A. (2017). Impact of multiple pathologies on the threshold for clinically overt dementia. *Acta Neuropathol.* 134, 171–186. doi: 10.1007/s00401-017-1717-7

Karlsson, F. H., Fak, F., Nookaew, I., Tremaroli, V., Fagerberg, B., Petranovic, D., et al. (2012). Symptomatic atherosclerosis is associated with an altered gut metagenome. *Nat. Commun.* 3:1245. doi: 10.1038/ncomms2266

Katusic, Z. S., and Austin, S. A. (2014). Endothelial nitric oxide: Protector of a healthy mind. *Eur. Heart J.* 35, 888–894. doi: 10.1093/eurheartj/eht544

Kerkhofs, D., van Hagen, B. T., Milanova, I. V., Schell, K. J., van Essen, H., Wijnands, E., et al. (2020). Pharmacological depletion of microglia and perivascular macrophages prevents Vascular Cognitive Impairment in Ang II-induced hypertension. *Theranostics* 10, 9512–9527. doi: 10.7150/thno.44394

Kim, Y. J., Kwon, H. K., Lee, J. M., Cho, H., Kim, H. J., Park, H. K., et al. (2016). Gray and white matter changes linking cerebral small vessel disease to gait disturbances. *Neurology* 86, 1199–1207. doi: 10.1212/WNL.000000000002516

Kitamura, A., Manso, Y., Duncombe, J., Searcy, J., Koudelka, J., Binnie, M., et al. (2017). Long-term cilostazol treatment reduces gliovascular damage and memory impairment in a mouse model of chronic cerebral hypoperfusion. *Sci. Rep.* 7:4299. doi: 10.1038/s41598-017-04082-0

Kwok, C. S., Shoamanesh, A., Copley, H. C., Myint, P. K., Loke, Y. K., and Benavente, O. R. (2015). Efficacy of antiplatelet therapy in secondary prevention following lacunar stroke: Pooled analysis of randomized trials. *Stroke* 46, 1014– 1023. doi: 10.1161/STROKEAHA.114.008422

Lammie, G. A. (2002). Hypertensive cerebral small vessel disease and stroke. *Brain Pathol.* 12, 358–370. doi: 10.1111/j.1750-3639.2002.tb00450.x

Li, C. C., Chen, W. X., Wang, J., Xia, M., Jia, Z. C., Guo, C., et al. (2020). Nicotinamide riboside rescues angiotensin II-induced cerebral small vessel disease in mice. *CNS Neurosci. Ther.* 26, 438–447. doi: 10.1111/cns.13276

Li, Q., Yang, Y., Reis, C., Tao, T., Li, W., Li, X., et al. (2018). Cerebral small vessel disease. *Cell Transplant.* 27, 1711–1722. doi: 10.1177/0963689718795148

Li, S., Oh, B. C., Chu, C., Arnold, A., Jablonska, A., Furtmuller, G. J., et al. (2019). Induction of immunological tolerance to myelinogenic glial-restricted progenitor allografts. *Brain* 142, 3456–3472. doi: 10.1093/brain/awz275

Li, T., Huang, Y., Cai, W., Chen, X., Men, X., Lu, T., et al. (2020). Agerelated cerebral small vessel disease and inflammaging. *Cell Death Dis.* 11:932. doi: 10.1038/s41419-020-03137-x

Li, Y., Li, M., Zuo, L., Shi, Q., Qin, W., Yang, L., et al. (2018). Compromised blood-brain barrier integrity is associated with total magnetic resonance imaging burden of cerebral small vessel disease. *Front. Neurol.* 9:221. doi: 10.3389/fneur. 2018.00221

Liu, N., Xue, Y., Tang, J., Zhang, M., Ren, X., and Fu, J. (2021). The dynamic change of phenotypic markers of smooth muscle cells in an animal model of cerebral small vessel disease. *Microvasc. Res.* 133:104061. doi: 10.1016/j.mvr.2020. 104061

Loso, J., Lund, N., Avanesov, M., Muschol, N., Lezius, S., Cordts, K., et al. (2018). Serum biomarkers of endothelial dysfunction in fabry associated cardiomyopathy. *Front. Cardiovasc. Med.* 5:108. doi: 10.3389/fcvm.2018.00108

Low, A., Mak, E., Rowe, J. B., Markus, H. S., and O'Brien, J. T. (2019). Inflammation and cerebral small vessel disease: A systematic review. *Ageing Res. Rev.* 53:100916. doi: 10.1016/j.arr.2019.100916

Makedonov, I., Black, S. E., and MacIntosh, B. J. (2013). Cerebral small vessel disease in aging and Alzheimer's disease: A comparative study using MRI and SPECT. *Eur. J. Neurol.* 20, 243–250. doi: 10.1111/j.1468-1331.2012.03785.x

Markus, H. S., Lythgoe, D. J., Ostegaard, L., O'Sullivan, M., and Williams, S. C. (2000). Reduced cerebral blood flow in white matter in ischaemic leukoaraiosis demonstrated using quantitative exogenous contrast based perfusion MRI. *J. Neurol. Neurosurg. Psychiatry* 69, 48–53. doi: 10.1136/jnnp.69.1.48

Metz, L. M., Li, D. K. B., Traboulsee, A. L., Duquette, P., Eliasziw, M., Cerchiaro, G., et al. (2017). Trial of minocycline in a clinically isolated syndrome of multiple sclerosis. *N. Engl. J. Med.* 376, 2122–2133. doi: 10.1056/NEJMoa1608889

Moody, D. M., Brown, W. R., Challa, V. R., Ghazi-Birry, H. S., and Reboussin, D. M. (1997). Cerebral microvascular alterations in aging, leukoaraiosis, and Alzheimer's disease. *Ann. N. Y. Acad. Sci.* 826, 103–116. doi: 10.1111/j.1749-6632. 1997.tb48464.x

Munoz Maniega, S., Chappell, F. M., Valdes Hernandez, M. C., Armitage, P. A., Makin, S. D., Heye, A. K., et al. (2017). Integrity of normal-appearing white matter: Influence of age, visible lesion burden and hypertension in patients with small-vessel disease. *J. Cereb. Blood Flow Metab.* 37, 644–656. doi: 10.1177/ 0271678X16635657 Nakazaki, M., Sasaki, M., Kataoka-Sasaki, Y., Oka, S., Suzuki, J., Sasaki, Y., et al. (2019). Intravenous infusion of mesenchymal stem cells improves impaired cognitive function in a cerebral small vessel disease model. *Neuroscience* 408, 361–377. doi: 10.1016/j.neuroscience.2019.04.018

Nelson, J. W., Phillips, S. C., Ganesh, B. P., Petrosino, J. F., Durgan, D. J., and Bryan, R. M. (2021). The gut microbiome contributes to blood-brain barrier disruption in spontaneously hypertensive stroke prone rats. *FASEB J.* 35:e21201. doi: 10.1096/fj.202001117R

Nitta, T., Hata, M., Gotoh, S., Seo, Y., Sasaki, H., Hashimoto, N., et al. (2003). Size-selective loosening of the blood-brain barrier in claudin-5-deficient mice. *J. Cell Biol.* 161, 653–660. doi: 10.1083/jcb.200302070

O'Sullivan, M., Lythgoe, D. J., Pereira, A. C., Summers, P. E., Jarosz, J. M., Williams, S. C., et al. (2002). Patterns of cerebral blood flow reduction in patients with ischemic leukoaraiosis. *Neurology* 59, 321–326. doi: 10.1212/WNL.59.3.321

Pantoni, L. (2010). Cerebral small vessel disease: From pathogenesis and clinical characteristics to therapeutic challenges. *Lancet Neurol.* 9, 689–701. doi: 10.1016/S1474-4422(10)70104-6

Park, M. H., Lee, J. Y., Park, K. H., Jung, I. K., Kim, K. T., Lee, Y. S., et al. (2018). Vascular and neurogenic rejuvenation in aging mice by modulation of ASM. *Neuron* 100, 167–182.e9. doi: 10.1016/j.neuron.2018.09.010

Peters, A. (2007). "The effects of normal aging on nerve fibers and neuroglia in the central nervous system," in *Brain Aging: Models, Methods, and Mechanisms*, ed. D. R. Riddle (Boca Raton, FL: CRC Press). doi: 10.1201/9781420005523-5

Petersen, M. A., Ryu, J. K., and Akassoglou, K. (2018). Fibrinogen in neurological diseases: Mechanisms, imaging and therapeutics. *Nat. Rev. Neurosci.* 19, 283–301. doi: 10.1038/nrn.2018.13

Petrie, J. R., Guzik, T. J., and Touyz, R. M. (2018). Diabetes, hypertension, and cardiovascular disease: clinical insights and vascular mechanisms. *Can. J. Cardiol.* 34, 575–584. doi: 10.1016/j.cjca.2017.12.005

Piao, J., Major, T., Auyeung, G., Policarpio, E., Menon, J., Droms, L., et al. (2015). Human embryonic stem cell-derived oligodendrocyte progenitors remyelinate the brain and rescue behavioral deficits following radiation. *Cell Stem Cell* 16, 198–210. doi: 10.1016/j.stem.2015.01.004

Poggesi, A., Pasi, M., Pescini, F., Pantoni, L., and Inzitari, D. (2016). Circulating biologic markers of endothelial dysfunction in cerebral small vessel disease: A review. *J. Cereb. Blood Flow Metab.* 36, 72–94. doi: 10.1038/jcbfm.2015.116

Promjunyakul, N. O., Dodge, H. H., Lahna, D., Boespflug, E. L., Kaye, J. A., Rooney, W. D., et al. (2018). Baseline NAWM structural integrity and CBF predict periventricular WMH expansion over time. *Neurology* 90, e2119–e2126. doi: 10.1212/WNL.000000000005684

Quick, S., Moss, J., Rajani, R. M., and Williams, A. (2021). A vessel for change: endothelial dysfunction in cerebral small vessel disease. *Trends Neurosci.* 44, 289–305. doi: 10.1016/j.tins.2020.11.003

Rajani, R. M., Quick, S., Ruigrok, S. R., Graham, D., Harris, S. E., Verhaaren, B. F. J., et al. (2018). Reversal of endothelial dysfunction reduces white matter vulnerability in cerebral small vessel disease in rats. *Sci. Transl. Med.* 10:eaam9507. doi: 10.1126/scitranslmed.aam9507

Rajani, R. M., Ratelade, J., Domenga-Denier, V., Hase, Y., Kalimo, H., Kalaria, R. N., et al. (2019). Blood brain barrier leakage is not a consistent feature of white matter lesions in CADASIL. Acta Neuropathol. Commun. 7:187. doi: 10.1186/ s40478-019-0844-x

Righart, R., Duering, M., Gonik, M., Jouvent, E., Reyes, S., Herve, D., et al. (2013). Impact of regional cortical and subcortical changes on processing speed in cerebral small vessel disease. *Neuroimage Clin.* 2, 854–861. doi: 10.1016/j.nicl. 2013.06.006

Rouhl, R. P., Damoiseaux, J. G., Lodder, J., Theunissen, R. O., Knottnerus, I. L., Staals, J., et al. (2012). Vascular inflammation in cerebral small vessel disease. *Neurobiol. Aging* 33, 1800–1806. doi: 10.1016/j.neurobiolaging.2011.0 4.008

Sanchez-Rodriguez, E., Egea-Zorrilla, A., Plaza-Diaz, J., Aragon-Vela, J., Munoz-Quezada, S., Tercedor-Sanchez, L., et al. (2020). The gut microbiota and its implication in the development of atherosclerosis and related cardiovascular diseases. *Nutrients* 12:605. doi: 10.3390/nu12030605

Schreiber, S., Wilisch-Neumann, A., Schreiber, F., Assmann, A., Scheumann, V., Perosa, V., et al. (2020). Invited review: The spectrum of age-related small vessel diseases: Potential overlap and interactions of amyloid and nonamyloid vasculopathies. *Neuropathol. Appl. Neurobiol.* 46, 219–239. doi: 10.1111/nan. 12576

Simpson, J. E., Fernando, M. S., Clark, L., Ince, P. G., Matthews, F., Forster, G., et al. (2007). White matter lesions in an unselected cohort of the elderly: Astrocytic, microglial and oligodendrocyte precursor cell responses. *Neuropathol. Appl. Neurobiol.* 33, 410–419. doi: 10.1111/j.1365-2990.2007.00828.x

Sokolova, I. B., Sergeev, I. V., Skorobogataya, E. V., Ufimtseva, A. N., Polyntsev, D. G., and Dvoretskii, D. P. (2017). Effect of transplantation of mesenchymal stem cells on the density of pial microvascular network in spontaneously hypertensive rats of different age. *Bull. Exp. Biol. Med.* 163, 129–132. doi: 10.1007/s10517-017-3752-8

Stamatovic, S. M., Martinez-Revollar, G., Hu, A., Choi, J., Keep, R. F., and Andjelkovic, A. V. (2019). Decline in Sirtuin-1 expression and activity plays a critical role in blood-brain barrier permeability in aging. *Neurobiol. Dis.* 126, 105–116. doi: 10.1016/j.nbd.2018.09.006

Sun, Z., Gao, C., Gao, D., Sun, R., Li, W., Wang, F., et al. (2021). Reduction in pericyte coverage leads to blood-brain barrier dysfunction via endothelial transcytosis following chronic cerebral hypoperfusion. *Fluids Barriers CNS* 18:21. doi: 10.1186/s12987-021-00255-2

Sweeney, M. D., Sagare, A. P., and Zlokovic, B. V. (2018). Blood-brain barrier breakdown in Alzheimer disease and other neurodegenerative disorders. *Nat. Rev. Neurol.* 14, 133–150. doi: 10.1038/nrneurol.2017.188

Tan, C., Lu, N. N., Wang, C. K., Chen, D. Y., Sun, N. H., Lyu, H., et al. (2019). Endothelium-derived semaphorin 3G regulates hippocampal synaptic structure and plasticity via neuropilin-2/plexinA4. *Neuron* 101, 920–937.e13. doi: 10.1016/ j.neuron.2018.12.036

Ter Telgte, A., van Leijsen, E. M. C., Wiegertjes, K., Klijn, C. J. M., Tuladhar, A. M., and de Leeuw, F. E. (2018). Cerebral small vessel disease: From a focal to a global perspective. *Nat. Rev. Neurol.* 14, 387–398. doi: 10.1038/s41582-018-0014-y

Thal, D. R., Ghebremedhin, E., Orantes, M., and Wiestler, O. D. (2003). Vascular pathology in Alzheimer disease: Correlation of cerebral amyloid angiopathy and arteriosclerosis/lipohyalinosis with cognitive decline. *J. Neuropathol. Exp. Neurol.* 62, 1287–1301. doi: 10.1093/jnen/62.12.1287

Tuladhar, A. M., Reid, A. T., Shumskaya, E., de Laat, K. F., van Norden, A. G., van Dijk, E. J., et al. (2015). Relationship between white matter hyperintensities, cortical thickness, and cognition. *Stroke* 46, 425–432. doi: 10.1161/STROKEAHA. 114.007146

van der Holst, H. M., Tuladhar, A. M., Zerbi, V., van Uden, I. W. M., de Laat, K. F., van Leijsen, E. M. C., et al. (2018). White matter changes and gait decline in cerebral small vessel disease. *Neuroimage Clin.* 17, 731–738. doi: 10.1016/j.nicl. 2017.12.007

van Middelaar, T., Argillander, T. E., Schreuder, F., Deinum, J., Richard, E., and Klijn, C. J. M. (2018). Effect of antihypertensive medication on cerebral small vessel disease: A systematic review and meta-analysis. *Stroke* 49, 1531–1533. doi: 10.1161/STROKEAHA.118.021160

Villamor, E., Kessels, C. G., Fischer, M. A., Bast, A., de Mey, J. G., and Blanco, C. E. (2003). Role of superoxide anion on basal and stimulated nitric oxide activity in neonatal piglet pulmonary vessels. *Pediatr. Res.* 54, 372–381. doi: 10.1203/01. PDR.0000077481.15081.C8

Virdis, A., Neves, M. F., Amiri, F., Touyz, R. M., and Schiffrin, E. L. (2004). Role of NAD(P)H oxidase on vascular alterations in angiotensin II-infused mice. *J. Hypertens.* 22, 535–542. doi: 10.1097/00004872-200403000-00016

Vitale, G., Salvioli, S., and Franceschi, C. (2013). Oxidative stress and the ageing endocrine system. *Nat. Rev. Endocrinol.* 9, 228–240. doi: 10.1038/nrendo.2013.29

Walsh, J., Tozer, D. J., Sari, H., Hong, Y. T., Drazyk, A., Williams, G., et al. (2021). Microglial activation and blood-brain barrier permeability in cerebral small vessel disease. *Brain* 144, 1361–1371. doi: 10.1093/brain/awab003

Wang, R., Chu, C., Wei, Z., Chen, L., Xu, J., Liang, Y., et al. (2021). Traumatic brain injury does not disrupt costimulatory blockade-induced immunological tolerance to glial-restricted progenitor allografts. *J. Neuroinflammation* 18:104. doi: 10.1186/s12974-021-02152-9

Wang, S., Liu, J., Wu, D. I., Pang, X., Zhao, J., and Zhang, X. (2015). Proinflammatory effect of fibrinogen on vascular smooth muscle cells by regulating the expression of PPARalpha, PPARgamma and MMP-9. *Biomed. Rep.* 3, 513–518. doi: 10.3892/br.2015.459

Wardlaw, J., Bath, P. M. W., Doubal, F., Heye, A., Sprigg, N., Woodhouse, L. J., et al. (2020). Protocol: The Lacunar Intervention Trial 2 (LACI-2). A trial of two repurposed licenced drugs to prevent progression of cerebral small vessel disease. *Eur. Stroke J.* 5, 297–308. doi: 10.1177/2396987320920110

Wardlaw, J. M. (2001). Prevalence of cerebral white matter lesions in elderly people: A population based magnetic resonance imaging study: The rotterdam scan study. *J. Neurol. Neurosurg. Psychiatry* 70, 2–3. doi: 10.1136/jnnp.70.1.2

Wardlaw, J. M. (2010). Blood-brain barrier and cerebral small vessel disease. J. Neurol. Sci. 299, 66-71. doi: 10.1016/j.jns.2010.08.042

Wardlaw, J. M., Allerhand, M., Doubal, F. N., Valdes Hernandez, M., Morris, Z., Gow, A. J., et al. (2014). Vascular risk factors, large-artery atheroma, and brain white matter hyperintensities. *Neurology* 82, 1331–1338. doi: 10.1212/WNL. 00000000000312

Wardlaw, J. M., Debette, S., Jokinen, H., De Leeuw, F. E., Pantoni, L., Chabriat, H., et al. (2021). ESO Guideline on covert cerebral small vessel disease. *Eur. Stroke J.* 6:IV. doi: 10.1177/23969873211027002

Wardlaw, J. M., Doubal, F. N., Valdes-Hernandez, M., Wang, X., Chappell, F. M., Shuler, K., et al. (2013a). Blood-brain barrier permeability and long-term clinical and imaging outcomes in cerebral small vessel disease. *Stroke* 44, 525–527. doi: 10.1161/STROKEAHA.112.66 9994

Wardlaw, J. M., Smith, C., and Dichgans, M. (2013b). Mechanisms of sporadic cerebral small vessel disease: Insights from neuroimaging. *Lancet Neurol.* 12, 483–497. doi: 10.1016/S1474-4422(13)70060-7

Wardlaw, J. M., Smith, E. E., Biessels, G. J., Cordonnier, C., Fazekas, F., Frayne, R., et al. (2013c). Neuroimaging standards for research into small vessel disease and its contribution to ageing and neurodegeneration. *Lancet Neurol.* 12, 822–838. doi: 10.1016/S1474-4422(13)70124-8

Wardlaw, J. M., Makin, S. J., Valdés Hernández, M. C., Armitage, P. A., Heye, A. K., Chappell, F. M., et al. (2016). Blood-brain barrier failure as a core mechanism in cerebral small vessel disease and dementia: Evidence from a cohort study. *Alzheimers Dement.* 13, 634–643. doi: 10.1016/j.jalz.2016.0 9.006

Wardlaw, J. M., Sandercock, P. A., Dennis, M. S., and Starr, J. (2003). Is breakdown of the blood-brain barrier responsible for lacunar stroke, leukoaraiosis, and dementia?. *Stroke* 34, 806–812. doi: 10.1161/01.STR.0000058480.77236.B3

Wardlaw, J. M., Smith, C., and Dichgans, M. (2019). Small vessel disease: Mechanisms and clinical implications. *Lancet Neurol.* 18, 684–696. doi: 10.1016/ S1474-4422(19)30079-1

Wharton, S. B., Simpson, J. E., Brayne, C., and Ince, P. G. (2015). Age-associated white matter lesions: The MRC cognitive function and ageing study. *Brain Pathol.* 25, 35–43. doi: 10.1111/bpa.12219

Wong, S. M., Jansen, J. F. A., Zhang, C. E., Hoff, E. I., Staals, J., van Oostenbrugge, R. J., et al. (2019). Blood-brain barrier impairment and hypoperfusion are linked in cerebral small vessel disease. *Neurology* 92, e1669-e1677. doi: 10.1212/WNL.000000000007263

Xiong, Y., Wong, A., Cavalieri, M., Schmidt, R., Chu, W. W., Liu, X., et al. (2014). Prestroke statins, progression of white matter hyperintensities, and cognitive decline in stroke patients with confluent white matter hyperintensities. *Neurotherapeutics* 11, 606–611. doi: 10.1007/s13311-014-0270-5

Yang, Y., Estrada, E. Y., Thompson, J. F., Liu, W., and Rosenberg, G. A. (2007). Matrix metalloproteinase-mediated disruption of tight junction proteins in cerebral vessels is reversed by synthetic matrix metalloproteinase inhibitor in focal ischemia in rat. *J. Cereb. Blood Flow Metab.* 27, 697–709. doi: 10.1038/sj. jcbfm.9600375

Yenari, M. A., Xu, L., Tang, X. N., Qiao, Y., and Giffard, R. G. (2006). Microglia potentiate damage to blood-brain barrier constituents: Improvement by minocycline in vivo and in vitro. *Stroke* 37, 1087–1093. doi: 10.1161/01.STR. 0000206281.77178.ac

Yong, V. W., Power, C., Forsyth, P., and Edwards, D. R. (2001). Metalloproteinases in biology and pathology of the nervous system. *Nat. Rev. Neurosci.* 2, 502–511. doi: 10.1038/35081571

Zhang, C. E., Wong, S. M., van de Haar, H. J., Staals, J., Jansen, J. F., Jeukens, C. R., et al. (2017). Blood-brain barrier leakage is more widespread in patients with cerebral small vessel disease. *Neurology* 88, 426–432. doi: 10.1212/WNL. 00000000003556

Zhang, Y., Chen, K., Sloan, S. A., Bennett, M. L., Scholze, A. R., O'Keeffe, S., et al. (2014). An RNA-sequencing transcriptome and splicing database of glia, neurons, and vascular cells of the cerebral cortex. *J. Neurosci.* 34, 11929–11947. doi: 10.1523/JNEUROSCI.1860-14.2014

Zhang, Y., Zhang, Y., Wu, R., Gao, F., Zang, P., Hu, X., et al. (2019). Effect of cerebral small vessel disease on cognitive function and TLR4 expression in hippocampus. *J. Clin. Neurosci.* 67, 210–214. doi: 10.1016/j.jocn.2019.0 6.038