

## Surgical film

## Primary diaphragmatic closure following diaphragmatic resection and cardiophrenic lymph node dissection during interval debulking surgery for advanced ovarian malignancy

Susan Addley<sup>a</sup>, De-Sheng Yao<sup>b</sup>, Hooman Soleymani majd<sup>a,\*</sup>

<sup>a</sup> Oxford University Hospitals NHS Foundation Trust, United Kingdom

<sup>b</sup> Affiliated Cancer Hospital of Guangxi Medical University, China

## Video 1.



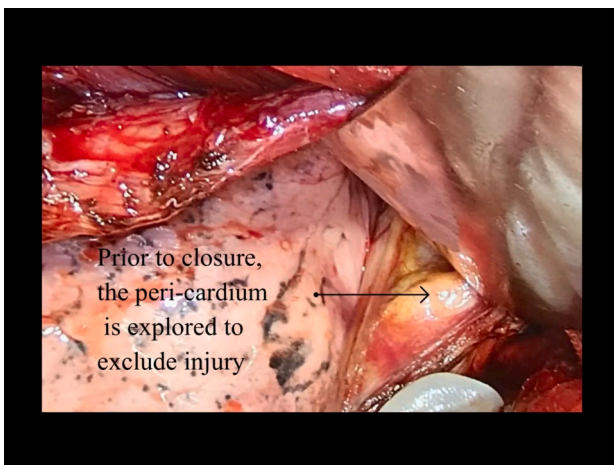

Video 1.

## Authors contribution

All authors were directly involved in producing the work – Mr Soleymani majd and Professor Yao being the operating surgeons; and Dr. Addley editing and narrating the surgical film. All authors agreed on the

final film for submission.

## CRediT authorship contribution statement

**Susan Addley:** Drafting the article, Final approval of version to be published. **De-Sheng Yao:** Critical revision of the article, Final approval of version to be published. **Hooman Soleymani majd:** Critical revision of the article, Final approval of version to be published.

## Declaration of Competing Interest

The authors declare that they have no known competing financial interests or personal relationships that could have appeared to influence the work reported in this paper.

## References

- Pinelli, C., Morotti, M., Casarin, J., Tozzi, R., Alazzam, M., Mavroeidis, V., Soleymani majd, H., 2019. The feasibility of cardio-phrenic lymph node assessment and removal in patients requiring diaphragmatic resection during interval debulking surgery for ovarian cancer. *J. Surg.* 6, 1–7.
- Soleymani majd, H., Ferrari, F., Manek, S., Gubbala, K., Garruto Campanile, R., Hardern, K., Tozzi, R., 2016. Diaphragmatic peritonectomy vs. full thickness resection with pleurectomy during Visceral-Peritoneal Debulking (VPD) in 100 consecutive patients with stage IIIc-IV ovarian cancer: a surgical-histological analysis. *Gynecol. Oncol.* 140 (3), 430–435.

\* Corresponding author at: Department of Gynae-Oncology, Churchill Hospital, Old Road, Headington OX3 7LE, United Kingdom.

E-mail address: [hooman\\_sm@yahoo.com](mailto:hooman_sm@yahoo.com) (H. Soleymani majd).

<https://doi.org/10.1016/j.gore.2021.100744>

Received 16 November 2020; Received in revised form 15 February 2021; Accepted 1 March 2021

Available online 9 March 2021

2352-5789/© 2021 The Authors.

Published by Elsevier Inc.

This is an open access article under the CC BY-NC-ND license

(<http://creativecommons.org/licenses/by-nc-nd/4.0/>).