

ORIGINAL ARTICLE - BREAST ONCOLOGY

What to Do with Non-visualized Sentinel Nodes? A Dutch Nationwide Survey Study

Nicole C. Verheuvel, MSc, MD¹, Adri C. Voogd, PhD^{2,3,4}, Vivianne C. G. Tjan-Heijnen, MD, PhD², and Rudi M. H. Roumen, MD, PhD^{1,2}

¹Department of Surgery, Máxima Medical Center, Veldhoven, The Netherlands; ²Department of Medical Oncology, School for Oncology and Developmental Biology (GROW), Maastricht University Medical Center, Maastricht, The Netherlands; ³Department of Epidemiology, School for Oncology and Developmental Biology (GROW), Maastricht University Medical Center, Maastricht, The Netherlands; ⁴Department of Research, Netherlands Comprehensive Cancer Organisation (IKNL), Utrecht, The Netherlands

ABSTRACT

Introduction. International guidelines differ regarding their recommendations on axillary treatment of patients with non-visualized sentinel lymph nodes (non-vSLN). Therefore, we distributed a survey among Dutch oncological surgeons to determine their routine practice and opinion regarding axillary treatment in case of a nonvSLN, with the emphasis on whether these practices and opinions have changed since publication of the Z0011 trial. Methods. A Dutch nationwide survey containing 10 questions regarding clinical routine during the sentinel node procedure and axillary treatment of non-vSLN patients was distributed among 510 oncological surgeons. **Results.** The survey was completed by 122 (24%) oncological surgeons, of whom 116 (95%) were registered as specialized breast surgeons. These surgeons had, on average, 13 years of experience. The majority of respondents used both lymphoscintigraphy and Patent Blue during the sentinel node procedure, and 39% estimated the prevalence of a non-vSLN to be 1-2%. Most surgeons are currently more reserved when considering whether to perform an axillary lymph node dissection (ALND) than prior to

Electronic supplementary material The online version of this article (doi:10.1245/s10434-017-5824-4) contains supplementary material, which is available to authorized users.

© The Author(s) 2017. This article is published with open access at Springerlink.com

First Received: 13 December 2016; Published Online: 3 March 2017

N. C. Verheuvel, MSc, MD e-mail: n.verheuvel@mmc.nl

publication of the Z0011 trial (15 vs. 80%, respectively). Sixty percent base their decision on various clinicopathological characteristics. Twenty-three respondents (20%) opted for an alternative axillary treatment.

Conclusion. This study shows that, in daily practice, most specialized breast surgeons think that a non-vSLN is rare. If so, most currently opt not to perform an ALND, whereas a small proportion consider an alternative axillary treatment. These decisions differ than in the period prior to the Z0011 trial. More research is needed to provide optimal treatment recommendations in case of a non-vSLN.

Since its introduction in the 1990s, the sentinel lymph node (SLN) procedure has become a standard element in the axillary work-up. Prior to introduction of the SLN procedure, every patient with invasive breast cancer underwent an axillary lymph node dissection (ALND). The SLN procedure has made it possible to select patients without axillary metastases, in whom the ALND could then be omitted. More recently, studies such as the Z0011 trial also showed that the ALND could be omitted in selected SLN-positive patients. However, in 2–4% of SLN procedures, the sentinel node cannot be visualized and retrieved (non-vSLN), after which an ALND should still be performed according to the current Dutch guideline. 5–7

Scientific studies are scarce and international guidelines differ in their recommendations on whether or not an ALND should be performed in case of a non-vSLN. ^{6,8–10} The lack of scientific evidence may lead to different axillary treatment regimens between hospitals and surgeons. Therefore, we distributed a survey among certified oncological surgeons in The Netherlands in order to gain some

N. C. Verheuvel et al.

insight into their routines during the SLN procedure, and to gauge respondents' opinions regarding axillary treatment options in case of a non-vSLN. Do they perform an immediate ALND in all patients with non-vSLN or do they differentiate between patients based on indicative factors? Did they change their routine practice after publication of the Z0011 trial?

METHODS

The survey was developed by the authors and distributed, through mail, among certified surgeons registered with the Dutch Association of Surgical Oncologists (NVCO), a subdivision of the Dutch Association of Surgery (NVVH). The survey was distributed among 510 oncological surgeons, of whom 116 were registered as specialized breast cancer surgeons. Because publication of the Z0011 trial caused a paradigm shift in the axillary management of node-positive patients, questions were designed to assess practice patterns both before and after publication of the Z0011 trial. The final question of the survey was to gauge the respondents' perceptions on the current Dutch guideline regarding the axillary management of patients with a non-vSLN (see Supplementary Material Appendix 1 for the complete survey).

RESULTS

Respondents

Of the 510 distributed surveys, a total of 122 (24%) were returned by surgical oncologists, which represented 95% of all registered specialized breast surgeons. The median number of years working as an oncological surgeon was 13, ranging from 1 to 35 years. Twenty-six (21%) respondents had up to 5 years' experience as a surgeon, 24 (20%) had 5–10 years' experience, 23 (19%) had 10–15 years' experience, 18 (15%) had 25–20 years' experience, 7 (6%) had 20–25 years' experience, 10 (9%) had 25–30 years' experience, and one respondent had over 30 years of experience.

Sentinel Node Procedure

During the SLN procedure, 87% (106/122) reported using both the lymphoscintigraphy and Patent Blue technique, while 13% (16/122) used the lymphoscintigraphy technique only. None of the respondents used Patent Blue only. When asked to estimate how many times the sentinel node could not be visualized, 35% (43/122) answered <1%, 39% (48/122) answered between 1 and 2%, 25% (30/122) answered between 2 and 5%, and one respondent estimated the sentinel node could not be

visualized in more than 5% of cases. The estimated prevalence of non-vSLNs was not significantly different between surgeons who only used the lymphoscintigraphy technique versus those who combined lymphoscintigraphy with Patent Blue. When asked to estimate the prevalence of any lymph node metastases in patients with a non-vSLN, 26% (30/117) of respondents estimated it to be <25%, 38% (44/117) estimated it to be between 25 and 30%, and 37% (43/117) estimated it to be more than 30%.

Axillary Treatment

Table 1 shows additional responses to the survey. What stands out is that in all scenarios of an unsuccessful SLN harvesting, neither with lymphoscintigraphy nor with Patent Blue, axillary treatment has changed substantially after publication of the Z0011 trial. Prior to the Z0011 trial, the majority (approximately 80%) of respondents answered they would always perform an ALND in case of a nonvSLN. After publication of the Z0011 trial, this number has dropped to approximately 15%. At present, the majority of respondents (60%) declared they only perform an ALND when they expect an increased risk of nodal involvement based on various clinicopathological characteristics, as illustrated in Fig. 1. In the past, only 10-15% of breast surgeons based their decision on such clinical factors. Moreover, 23 (19%) respondents answered they would opt for an alternative axillary treatment instead of a complete ALND in case of a non-vSLN; two respondents indicated they would not perform an ALND at all, 11 respondents indicated they would perform an incomplete ALND, seven respondents would opt for 4-node sampling, two respondents would redo the SLN procedure, and one respondent would consult a multidisciplinary team for further treatment recommendations.

Subanalyses differentiating between years of experience as a surgeon (less than 10 vs. 10 or more years) showed no significant differences in the methodology of the SLN procedure or in preferences for axillary treatment in case of a non-vSLN, prior to or after the Z0011 trial. What did differ was that the experienced surgeons (10 or more years of experience) more often expected the ALND to be redundant in the future, and they thought that the guideline should be revised for patients with a non-vSLN.

Additional Comments

At the end of the survey, respondents could add supplementary comments and opinions. The comment most frequently made was that an ALND should not be performed on patients with a low risk of axillary disease, depending on tumor characteristics and the age of the patient, as shown in Fig. 1. Some respondents

TABLE 1 Responses on questions asked in the survey regarding routines of axillary treatment in case of a non-vSLN, prior to versus after the Z0011 trial

Questions	Prior to the Z0011 trial	Currently
I(A+B)	N = 120	N = 122
What do/did you do when the sentinel node could not be visualized after lymphoscintigraphy and the use of a gamma probe?		
I will perform an immediate axillary lymph node dissection (ALND)	35 (30.3%)	1 (0.8%)
I will refrain from further axillary treatment	0	5 (4.1%)
I will attempt to find the sentinel node by means of Patent Blue (see question 2)	79 (64.8%)	92 (75.4%
Whether I will perform an immediate ALND depends on patient and tumor characteristics, such as	6 (4.9%)	22 (18%)
Never happened	0	2 (16%)
2(A+B)	N = 115	N = 118
If in the previous question you chose to attempt to find the sentinel node by means of Patent Blue (option C), what do/did you do in case the sentinel node could not be visualized during this procedure?		
I will perform an immediate ALND	94 (81.7%)	17 (14.4%)
I will refrain from further axillary treatment	4 (3.5%)	27 (22.9%)
Whether I will perform an immediate ALND depends on patient and tumor characteristics, such as	13 (11.3%)	71 (60.2%)
Never happened	4 (3.5%)	3 (2.5%)
3(A+B)	N = 118	N = 119
What do/did you do in case the sentinel node could be visualized during the lymphoscintigraphy, but not during the operation, after using Patent Blue?		
I will perform an immediate ALND	94 (79.7%)	19 (16%)
I will refrain from further axillary treatment	1 (0.8)	25 (21%)
Whether I will perform an immediate ALND depends on patient and tumor characteristics, such as	1 (14.4%)	67 (56.3%
Never happened	6 (51%)	8 (6.7%)
	No	Yes
4		
I still execute the Dutch guideline of 2012 regarding the axillary work-up and treatment ($n = 117$)	63 (54%)	54 (46%)
Currently, the guideline regarding axillary work-up is clear-cut ($n = 120$)	85 (71%)	35 (29%)
I always perform a sentinel node procedure $(n = 121)$	11 (9%)	110 (91%)
Sometimes, in case of a negative axillary ultrasound, I omit further axillary diagnostics, including the sentinel node procedure $(n = 120)$	114 (95%)	6 (5%)
In addition to the axillary ultrasound, I apply additional imaging techniques to evaluate axillary nodal status, such as PET, PET/CT, MRI, etc. $(n = 119)$	63 (53%)	56 (47)
The confusion on the axillary work-up has increased $(n = 120)$	34 (28%)	86 (72%)
In my opinion, the sentinel node procedure will be obsolete and will disappear within the next few years $(n = 120)$	80 (67%)	40 (33%)
Surgical treatment of the axilla is, or will be, redundant $(n = 119)$	94 (79%)	25 (21%)
The guideline should be revised regarding further		
axillary treatment in case of a non-visualized sentinel node. If so, which aspect? $(n = 113)$	24 (21%)	89 (79%)

non-vSLN non-visualized sentinel lymph node, PET positron emission tomography, CT computed tomography, MRI magnetic resonance imaging

recommended administering adjuvant axillary radiotherapy or performing a partial, instead of a complete, ALND, especially if there is an indication for adjuvant systemic therapy.

Many respondents indicated that the upcoming revised Dutch guideline regarding axillary treatment in case of a non-vSLN should not only differentiate between patients with low risk of axillary disease versus patients with high

FIG. 1 Clinicopathological factors influencing decision making on whether or not to perform an immediate ALND in case of a non-vSLN, with percentage of respondents mentioning these factors. ALND axillary lymph node dissection, non-vSLN non-visualized sentinel lymph node

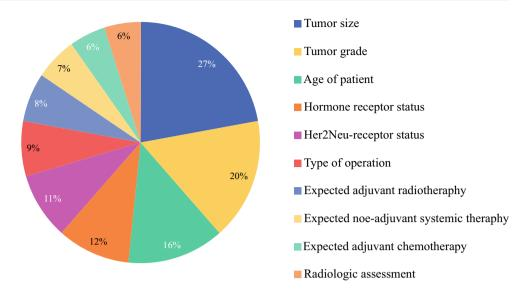

risk but should also be more specific on the best axillary treatment options, such as partial ALND or axillary radiotherapy.

DISCUSSION

The present study shows the results of a nationwide survey, which was distributed among certified oncological (breast) surgeons in The Netherlands, regarding routine practice during the SLN procedure and the axillary treatment in case of a non-visualized and non-retrieved SLN. The data show that respondents are currently more reserved in performing a complete ALND in case of a non-vSLN compared with the period prior to publication of the Z0011 trial. Moreover, the indication to perform an ALND nowadays mostly depends on clinicopathological factors.

The Z0011 trial caused a paradigm shift in the axillary treatment of clinically node-negative but SLN-positive patients. This trial compared the effects of ALND after SLNB versus SLNB alone on (disease-free) survival and concluded that omitting the ALND in some of these patients did not negatively affect (disease-free) survival. Patients in whom the ALND could be omitted can be selected by using the so-called 'Z0011 criteria': (i) invasive breast cancer; (ii) clinical tumor size <5 cm (T1-2); (iii) no palpable lymphadenopathy; (iv) one or two positive sentinel nodes; and (v) treated with lumpectomy. In addition, the European Organization for Research and Treatment of Cancer (EORTC) AMAROS (After Mapping of the Axilla: Radiotherapy or Surgery) trial showed that in SLN positive patients with T1-2 invasive breast cancer without lymphadenopathy, administering axillary radiotherapy was not inferior to an ALND in providing locoregional disease control.² Next to these two studies, numerous other studies have shown that the ALND is no longer absolutely necessary in every breast cancer patient and, consequently, various prediction models and scoring systems have been developed to select patients in whom the ALND could be omitted. 11-15 Although these studies provide a promising perspective for breast cancer patients, as the ALND can cause significant morbidity, they only included patients with a positive SLN, thereby disregarding clinically node-negative patients in whom the SLN could not be retrieved.

This scarcity of studies has also caused some ambiguity between international guidelines in axillary treatment recommendations in case of a non-vSLN, provided that treatment options are mentioned at all. The current Dutch NABON guideline states that in case of a non-vSLN, an ALND should be performed for locoregional control. The recommendations in the American Society of Clinical Oncology (ASCO) guideline, as well as the Australian guideline, are identical to the Dutch guideline. The National Comprehensive Cancer Network (NCCN) guideline also concurs; however, a footnote has been added which states that in case of clinically negative axillary lymph nodes and treatment with mastectomy and radiation therapy, an extended radiation field to the axilla may also be sufficient.^{8,9,16} Currently, only the NCCN guideline has implemented the Z0011 criteria in its recommendations. 1,9

Both the European Society for Medical Oncology (ESMO) and British National Institute for Health and Care Excellence (NICE) guidelines do not mention the possibility of a non-vSLN, or its implications for treatment. 10,17

Therefore, the question remains as to what the optimal axillary treatment is in case of a non-vSLN. Studies have shown that older age, a high body weight, larger tumor size, and a high number of positive lymph nodes and macrometastases can decrease the success rate of the SLN procedure. ^{5,18–23} Therefore, perioperative palpation of the

axilla remains important, especially in case of a non-vSLN. to locate any suspicious nodes that are not identified by Patent Blue or lymphoscintigraphy. Although we did not explicitly ask this in our survey, in The Netherlands this is common practice. In a previous study, which has yet to be published, we examined potential differences in patient characteristics and prognosis between patients with a nonvSLN versus those in whom SLN was successfully harvested (vSLN). This study showed that older patients, patients diagnosed prior to 2006, and patients with a large tumor were more likely to have an unsuccessful SLN procedure. Moreover, non-vSLN patients had a significantly worse survival compared with patients in whom the SLN could be retrieved. However, performing an ALND in nonvSLN patients did not significantly improve prognosis. This supports the tendency of many surgeons to not (unconditionally) perform a complete ALND in case of a non-vSLN.

The present survey is the first to assess current clinical practice among Dutch oncological surgeons in case of a non-vSLN. Although this survey is limited and not validated yet, its high response by Dutch breast surgeons makes it quite representative. The results provide relevant and important insights into the diversity in axillary treatment given by Dutch breast surgeons in case of a non-vSLN. Moreover, this survey has shown that decisions on whether or not to perform an ALND in case of a non-vSLN has changed after publication of the Z0011 trial, irrespective of the surgeon's years of experience. A more extensive and validated international survey is warranted for more scientifically-based conclusions on the diversity of given axillary treatments.

CONCLUSIONS

The results of this survey show that Dutch breast surgeons are more reserved to perform an ALND in patients with a non-visualized sentinel node, especially after publication of the Z0011 trial. According to the answers given in this survey, the decision on whether or not to perform an ALND nowadays mostly depends on multiple clinicopathological characteristics. More research is warranted to determine the optimal axillary treatment in patients with non-vSLN to be able to provide evidence-based recommendations in international guidelines.

DISCLOSURES Nicole C. Verheuvel, Adri C. Voogd, Vivianne C.G. Tjan-Heijnen, and Rudi M.H. Roumen have no disclosures to declare.

OPEN ACCESS This article is distributed under the terms of the Creative Commons Attribution 4.0 International License (http://creativecommons.org/licenses/by/4.0/), which permits unrestricted use, distribution, and reproduction in any medium, provided you give appropriate credit to the original author(s) and the source, provide a

link to the Creative Commons license, and indicate if changes were made.

REFERENCES

- Giuliano AE, Hunt KK, Ballman KV, Beitsch PD, Whitworth PW, Blumencranz PW, et al. Axillary dissection vs no axillary dissection in women with invasive breast cancer and sentinel node metastasis: a randomized clinical trial. JAMA 2011;305(6):569-75.
- Donker M, van Tienhoven G, Straver ME, Meijnen P, van de Velde CJ, Mansel RE, et al. Radiotherapy or surgery of the axilla after a positive sentinel node in breast cancer (EORTC 10981-22023 AMAROS): a randomised, multicentre, open-label, phase 3 non-inferiority trial. Lancet Oncol 2014;15(12):1303-10.
- Krag DN, Anderson SJ, Julian TB, Brown AM, Harlow SP, Ashikaga T, et al. Technical outcomes of sentinel-lymph-node resection and conventional axillary-lymph-node dissection in patients with clinically node-negative breast cancer: results from the NSABP B-32 randomised phase III trial. Lancet Oncol 2007;8(10):881–8.
- Krag DN, Anderson SJ, Julian TB, Brown AM, Harlow SP, Costantino JP, et al. Sentinel-lymph-node resection compared with conventional axillary-lymph-node dissection in clinically node-negative patients with breast cancer: overall survival findings from the NSABP B-32 randomised phase 3 trial. Lancet Oncol 2010;11(10):927–33.
- Dordea M, Colvin H, Cox P, Pujol Nicolas A, Kanakala V, Iwuchukwu O. Clinical and histopathological factors affecting failed sentinel node localization in axillary staging for breast cancer. Surgeon 2013;11(2):63–6.
- NABON national guideline breast cancer 2.0. Comprehensive Cancer Centre Netherlands; 2012. Available at: www.oncoline.nl/ mammacacinoom. Accessed 16 Jun 2016.
- Goyal A, Newcombe RG, Chhabra A, Mansel RE; ALMANAC Trialists Group. Factors affecting failed localisation and falsenegative rates of sentinel node biopsy in breast cancer: results of the ALMANAC validation phase. Breast Cancer Res Treat 2006;99(2):203-8.
- National Breast and Ovarian Cancer Centre (NBOCC) Australia.
 Recommendations for use of Sentinel node biopsy in early (operable) breast cancer (June 2008); Cancer Australia; 2011.
 Available at: www.canceraustralia.gov.au. Accessed 15 Jun 2016.
- National Comprehensive Cancer Network. NCCN Clinical Practice Guidelines in Oncology (NCCN Guidelines): breast cancer. 2016;1.2016. Available at: www.nccn.com. Accessed 16 Jun 2016.
- Senkus E, Kyriakides S, Ohno S, Penault-Llorca F, Poortmans P, Rutgers E, et al. Primary breast cancer: ESMO Clinical Practice Guidelines for diagnosis, treatment and follow-up. Ann Oncol 2015;26 Suppl 5:v8-v30.
- 11. Chagpar AB. Predicting extensive nodal disease in women with breast cancer. Ann Surg Oncol 2006;13(1):3-4.
- Katz A, Smith BL, Golshan M, Niemierko A, Kobayashi W, Raad RA, et al. Nomogram for the prediction of having four or more involved nodes for sentinel lymph node-positive breast cancer. J Clin Oncol 2008;26(13):2093–8.
- Unal B, Gur AS, Beriwal S, Tang G, Johnson R, Ahrendt G, et al. Predicting likelihood of having four or more positive nodes in patient with sentinel lymph node-positive breast cancer: a nomogram validation study. Int J Radiat Oncol Biol Phys 2009;75(4):1035–40.
- 14. Qiu SQ, Zeng HC, Zhang F, Chen C, Huang WH, Pleijhuis RG, et al. A nomogram to predict the probability of axillary lymph

- node metastasis in early breast cancer patients with positive axillary ultrasound. Sci Rep 2016;6:21196.
- Van Zee KJ, Manasseh DM, Bevilacqua JL, Boolbol SK, Fey JV, Tan LK, et al. A nomogram for predicting the likelihood of additional nodal metastases in breast cancer patients with a positive sentinel node biopsy. Ann Surg Oncol 2003;10(10):1140-51.
- Lyman GH, Giuliano AE, Somerfield MR, Benson AB 3rd, Bodurka DC, Burstein HJ, et al. American Society of Clinical Oncology guideline recommendations for sentinel lymph node biopsy in early-stage breast cancer. J Clin Oncol 2005;23(30):7703–20.
- Murray N, Winstanley J, Bennett A, Francis K; Guideline Development Group. Diagnosis and treatment of advanced breast cancer: summary of NICE guidance. BMJ 2009;338:b509.
- Chagpar A, Middleton LP, Sahin AA, Meric-Bernstam F, Kuerer HM, Feig BW, et al. Clinical outcome of patients with lymph node-negative breast carcinoma who have sentinel lymph node micrometastases detected by immunohistochemistry. Cancer 2005;103(8):1581-6.

- Soran A, Falk J, Bonaventura M, Keenan D, Ahrendt G, Johnson R. Does failure to visualize a sentinel node on preoperative lymphoscintigraphy predict a greater likelihood of axillary lymph node positivity? J Am Coll Surg 2007;205(1):66–71.
- Goyal A, Mansel RE. Does imaging in sentinel node scintigraphic localization add value to the procedure in patients with breast cancer? Nucl Med Commun 2005;26(10):845–7.
- Brenot-Rossi I, Houvenaeghel G, Jacquemier J, Bardou VJ, Martino M, Hassan-Sebbag N, et al. Nonvisualization of axillary sentinel node during lymphoscintigraphy: is there a pathologic significance in breast cancer? J Nucl Med 2003;44(8):1232–7.
- 22. Rousseau C, Classe JM, Campion L, Curtet C, Dravet F, Pioud R, et al. The impact of nonvisualization of sentinel nodes on lymphoscintigraphy in breast cancer. Ann Surg Oncol 2005;12(7):533–8.
- Tanis PJ, Nieweg OE, Valdes Olmos RA, Peterse JL, Rutgers EJ, Hoefnagel CA, et al. Impact of non-axillary sentinel node biopsy on staging and treatment of breast cancer patients. Br J Cancer 2002;87(7):705–10.