

# Structural Deficits in the Frontotemporal Network Associated With Psychopathic Traits in Violent Offenders With Schizophrenia

Ningzhi Gou<sup>1</sup>, Juntao Lu<sup>1</sup>, Simei Zhang<sup>2</sup>, Xiaoxi Liang<sup>1</sup>, Huijuan Guo<sup>1</sup>, Qiaoling Sun<sup>1</sup>, Jiansong Zhou<sup>1\*</sup> and Xiaoping Wang<sup>1\*</sup>

<sup>1</sup> Department of Psychiatry, National Clinical Research Center for Mental Disorders, The Second Xiangya Hospital of Central South University, Changsha, China, <sup>2</sup> Shenzhen Mental Health Center, Shenzhen Kangning Hospital, Shenzhen, China

#### OPEN ACCESS

#### Edited by:

Katarina Howner, Karolinska Institutet (KI), Sweden

#### Reviewed by:

Carl Delfin, Lund University, Sweden Xiaoduo Fan, UMass Memorial Health Care, United States

#### \*Correspondence:

Jiansong Zhou zhoujs2003@csu.edu.cn Xiaoping Wang xiaop6@csu.edu.cn

#### Specialty section:

This article was submitted to Forensic Psychiatry, a section of the journal Frontiers in Psychiatry

Received: 31 December 2021 Accepted: 21 March 2022 Published: 12 April 2022

#### Citation:

Gou N, Lu J, Zhang S, Liang X, Guo H, Sun Q, Zhou J and Wang X (2022) Structural Deficits in the Frontotemporal Network Associated With Psychopathic Traits in Violent Offenders With Schizophrenia. Front. Psychiatry 13:846838. doi: 10.3389/fpsyt.2022.846838

People with schizophrenia (SZ) are at increased risk of violence compared to the general population. However, the neural mechanisms of violent behavior in patients with SZ are still unclear due to the heterogeneity of the diseased population. In this study, we aimed to examine the neural correlates of violent behavior in SZ and to determine whether the structural deficits were related to psychopathic traits. A total of 113 participants, including 31 SZ patients with violent behavior (vSZ), 39 SZ patients without violent behavior (nvSZ), and 43 healthy controls (HC), completed the T1-weighted magnetic resonance imaging (MRI) scan and were analyzed using voxel-based morphometry approach. The psychopathic traits were assessed using the Psychopathy Checklist: Screening Version (PCL:SV). The results showed decreased gray matter volume (GMV) in the vSZ group in the right temporal lobe and bilateral inferior frontal gyri compared to HCs; while reduced GMV in the inferior parietal lobe, parahippocampal and orbital frontal gyri was found in the nvSZ group compared with HCs. Correlation analyses showed that psychopathic traits were negatively associated with the GMV in the right superior temporal and left fusiform gyri in the vSZ group, indicating that psychopathic traits, as reflected by the score of antisocial factor, might be related to structural deficits in the temporal lobe, which led to a propensity to violent behavior in patients with SZ. Our findings suggest that violent behavior in patients with SZ might have a personality background associated with the frontotemporal network aberrance. In future studies, we need to take a closer look at psychopathic traits for better understanding of the mechanism of interpersonal violence in patients with SZ and to explore whether the imaging findings from this study can serve as a biomarker to predict future violent behaviors and community living.

Keywords: schizophrenia, violence, gray matter volume, psychopathic traits, frontotemporal network

# INTRODUCTION

Patients with schizophrenia (SZ) are at increased risk of engaging in violence toward others (1, 2) and account for around 10% of all homicide offenders (3, 4). A 38-year total population study in Sweden showed that 10.7% of men with SZ and related non-affective psychoses were convicted of violent offenses within 5 years from their initial diagnosis (5). Given that violence is a

1

multifaceted phenomenon (6, 7), the neurobiological basis of violent offenses in patients with SZ is still unknown. Thus, the exploration of neurobiological underpinnings of violence in patients with SZ can help inform the biological evaluation of the risk for violence as well as develop individualized disease prediction and intervention for violent behavior.

Numerous studies have reported abnormal morphological changes in violent offenders with schizophrenia (vSZ), which involved the frontal and temporal lobes, as well as subcortical nuclei (8-10) compared to non-violent patients with schizophrenia (nvSZ). For instance, studies suggested that reduced gray matter volume (GMV) in the frontal lobe, temporal lobe (10-12), and hippocampus (13-15) were associated with violent behavior in patients with SZ. Despite the above discoveries, inconsistent results were apparent. A crucial region belonging to the limbic system, the amygdala, has been involved in controversial results (9, 16), as some studies reported increased volume of the amygdala in vSZ relative to nvSZ (13, 17, 18), while others reported opposite results (19, 20). Another region exhibiting controversial findings was the orbitofrontal cortex. For instance, Hoptman et al. found that larger gray and white matter volumes were associated with higher levels of aggression in patients with SZ (21). Furthermore, a few neuroimaging studies reported no significant differences in the brain structure between vSZ and nvSZ (17, 22-24). The mixed findings might be derived from the heterogeneous sample characteristics and various definitions of violence (20, 25, 26). Regarding these issues, more study exploring the intrinsic brain structure of violence in patients with SZ is needed.

Reasons for violent behavior in SZ patients can be classified into intrinsic and external factors, such as young age, deviant personality, childhood trauma, and substance abuse (27), which may contribute to neurobiological variability of violence in SZ. An explicit viewpoint is that those domains that exist in different populations might be associated with the pathology of violence (28), suggesting that intrinsic factors, such as the deviant personality traits, were more reflective of the neurodevelopmental basis of violence. A series of previous epidemiological studies have recognized that psychopathy, which referred to a personality type characterized by emotional callousness, lack of empathy, grandiose interpersonal style, impulsivity, and persistent antisocial behaviors (29), was significantly associated with violence in patients with SZ (28, 30). For instance, Fullam et al. found that 20-30% of patients with SZ were comorbid with psychopathy in forensic psychiatric settings (31, 32). In such a context, patients with SZ who have psychopathic traits might be at higher risks for violence; thus, the exploration of the anatomical basis of psychopathic traits may help reveal the neurological basis of violence in the population with SZ.

Literatures have revealed that the anatomical basis of psychopathic traits might be more specifically associated with regions involved in emotional processing and integration of emotion into cognition, including the limbic and paralimbic regions (33–35), it supports the finding that high levels of psychopathic traits might be resulted from the dysfunction of the frontotemporal-limbic network (36). However, relevant studies

examining the neural basis of psychopathic traits in violent patients with SZ are rare, especially on a brain morphological level. A previous study on white matter (WM) integrity showed extensive reduction of WM in vSZ, which was positively associated with the level of psychopathic traits (37); another functional MRI study revealed a blunted amygdala response to fearful faces in male vSZ who had high levels of psychopathic traits (32). Some other comparative studies examining the differences in brain structure between vSZ and those patients with ASPD/psychopathy found common structural changes in these populations involving the hippocampus (13, 15), anterior cingulate cortex (22), and sensorimotor cortices (38). The previous findings demonstrated that the structural profiles underlying violent offenses in psychopathic individuals and vSZ were partly overlapped and dominantly involved in emotion processing and high-order cognition.

Based on the above evidence, we hypothesized that the vSZ might have structural deficits in the frontotemporallimbic network as compared to nvSZ; furthermore, the network abnormalities might be associated with a higher level of psychopathic traits, which lead to a propensity to violence in SZ. The aim of the present study was to investigate the neural correlates of violence in patients with SZ and their clinical characteristics, and to explore the association between the neural correlates and psychopathic traits in the vSZ group. A whole brain GMV analysis derived from the voxel-based morphology (VBM) was conducted between violent patients, non-violent patients and healthy control groups (vSZ vs. nvSZ, vSZ vs. HCs, and nvSZ vs. HCs), which was followed by a correlation analysis to further reveal whether these structural deficits were associated with high levels of psychopathic traits. Hopefully, this study would shed light on the mechanisms of violence in SZ and further facilitate early intervention against violence in patients with SZ.

# MATERIALS AND METHODS

## **Participants**

A total of 31 violent offenders with SZ were recruited from November 2011 to November 2021 from the forensic psychiatric department of the Second Xiangya Hospital of Central South University. In this study, violence was defined as having committed a homicide or other assaults that caused severe physical injury to others. Thirty-nine age-matched control patients, who had never been engaged in violence, were recruited from general inpatients or outpatients of the psychiatry department of the same hospital. All the patients met the inclusion criteria: (1) male; (2) aged between 18 and 50 years; (3) with an IQ higher than 70; and (4) meeting the diagnosis of schizophrenia based on a semi-structured interview corresponding to the International Classification of Diseases Version 10 (ICD-10). Patients meeting the following criteria were excluded: (1) with a history of alcohol or substance abuse; (2) with a history of major neurological disorders or unstable medical conditions; (3) with a history of head trauma (loss of consciousness for more than 5 min); and (4) with MRI contraindications. Forty-three age-matched healthy controls (HC) were recruited, the inclusion and exclusion criteria were the same as those for the patients, except that they and their first-degree relatives must not meet the ICD-10 criteria for any Axis-I psychiatric disorders. All participants provided written informed consent after fully informed of all the study components. The study was approved by the Ethics Board of the Second Xiangya Hospital.

# Socio-Demographic and Clinical Assessments

Socio-demographic and clinical information were collected through a self-designed standardized form, which included residence and marital status, duration of illness, medications, and the assessment of personality and psychotic symptoms.

The Brief Psychiatric Rating Scale (BPRS) (39) was used to estimate the overall psychotic symptoms. This scale included five dimensions, i.e., anxiety-depression, withdrawal, thought disturbance, activation, and hostility-suspicion, with the total score > 35 indicating an acute episode.

The Psychopathy Checklist: Screening Version (PCL:SV) (40, 41) was used to estimate personality traits. The scale has a 4-factor structure consisting of 12 items in total, with each item scored on a 3-point scale (0 = does not apply, 1 = partially applies, and 2 = definitely applies; the total score ranged from 0 to 24). The factors 1–4 reflected interpersonal deficit, emotional deficit, socially deviant lifestyle, and antisocial behavior, respectively. Trained research staff conducted in-depth semi-structured interviews with the patients and reviewed all the file records, including criminal and medical records.

## **Neuroimaging Acquisition and Processing**

Neuroimaging data were collected using a 3-tesla (3T) MRI scanner (Philips Medical Systems). High spatial resolution, 3-dimensional (3D) T1-weighted images were used for morphometric measures. The following parameters were used for the sequence: repetition time/echo time (TR/TE) = 8.2/3.8 ms, field of view (FOV) =  $256 \times 256 \text{ mm}$ , matrix size =  $256 \times 256$ , voxel size =  $1 \times 1 \times 1 \text{ mm}$ , and 188 contiguous 1-mm sagittal slices. All images were processed and analyzed using the CAT12 toolbox (C. Gaser, Structural Brain Mapping Group, Jena University Hospital, Jena, Germany; http://dbm. neuro.uni-jena.de/cat/) in SPM12 (Wellcome Trust Centre for Neuroimaging, London, UK; https://www.fil.ion.ucl.ac.uk/spm/ software/spm12/).

Data were analyzed with the following procedure: (1) registration of all images to the same template image; (2) normalization of the whole anatomic image to the same standard stereotactic space; (3) segmentation of the anatomical image with signal intensity and probable information to normalize customized template; (4) modulation for the intensity of the white matter images with the surrounding voxels compressed or expanded (modulation for non-linear effects only in case of relative changes corrected for total intracranial volume); and (5) smoothing with an 8 mm Gaussian Kernel for the group analysis. Data processing included a two-step quality assurance. Firstly, all images were visually inspected for artifacts (prior to preprocessing); secondly, all images underwent statistical quality control for inter-subject homogeneity and overall image quality

using the CAT12 toolbox ("check homogeneity" function) after segmentation. This second step also included a visual inspection procedure for newly introduced artifacts.

## **Statistical Analyses**

Statistical analyses of demographic and clinical data were performed using the IBM SPSS Statistics 25 (Armonk, NY: IBM Corp.). Categorical variables were presented as frequency (percentage), and continuous variables were presented as mean  $\pm$  standard deviation (SD). The normality of the continuous variables was tested using the Shapiro-Wilk test. For normally distributed data, parametric one-way analysis of variance (ANOVA) or two-sample *t*-test was used to analyze inter-group differences, and partial correlation was used to calculate the correlation between imaging and clinical data with age, education and duration of illness controlled. For non-normally distributed data, non-parametric Mann-Whitney U test was used to analyze inter-group differences, and spearman correlation was used to examine the correlation between imaging and clinical data. Categorical variables were analyzed using Chi-square test. The threshold of statistical significance was set at P = 0.05.

We performed statistical analysis on imaging data in the SPM12 statistical module. Differences in whole-brain GMV between the three groups were compared using voxel-wise one-way analysis of variance (ANOVA), with age, education and the total intracranial volume (TIV) controlled (P < 0.001, uncorrected). Clusters that survived in the ANCOVA analysis were saved as masks for further *post-hoc* pairwise *t*-test, the threshold was set at cluster-level P < 0.05 with family-wise error (FWE) corrected for multiple comparisons. To further verify our results, a permutation test with Threshold-Free Cluster Enhancement (TFCE) (42) for multiple comparison corrections was conducted, and *P*-values were calculated using permutation-based statistics (5,000 permutations), with FWE correction (P < 0.05); and then, pairwise comparisons were performed using the mask from the ANCOVA analysis (P < 0.05, FWE corrected).

# RESULTS

# **Demographic and Clinical Characteristics**

The demographic and clinical characteristics of vSZ, nvSZ and HCs are summarized in **Table 1**. No significant difference was found in age  $[F_{(2,110)} = 1.19, P = 0.31]$  between the three groups, and vSZ had a significantly lower level of education than the other two groups  $[F_{(2,110)} = 6.00, P = 0.003]$ . As for marital status, a slight difference ( $\chi^2 = 12.85, P = 0.045$ ) was found between the three groups, with more than 80% of the vSZ were single. With regard to medication use, more than half of the patients had used antipsychotics, but few of them was on regular medication. The types of drugs they used mainly included sulpiride, perphenazine, risperidone, quetiapine, and clozapine. The two groups of patients had similar duration of illness (P > 0.05).

As for clinical characteristics, vSZ had significantly higher PCL:SV total score (T = 4.37, P < 0.001), as well as scores of factor 2 (T = 4.22, P < 0.001), factor 3 (T = 3.50, P = 0.001), and factor 4 (T = 3.81, P < 0.001), indicating that vSZ had significant

TABLE 1 | Characteristics of demographic and clinical data of all groups.

Variables	vSZ (n = 31)	nvSZ ( <i>n</i> = 39)	HC ( <i>n</i> = 43)	$F/\chi^2/T$	P-value
Age (years) (mean $\pm$ SD)	30.64 (7.64)	29.23 (7.58)	31.77 (7.17)	1.189	0.308
Education (years) (mean $\pm$ SD)	9.97 (2.44)	11.95 (3.20)	12.23 (3.01)	6.000	0.003
≤6 (n, %)	2 (6.5)	1 (2.6)	2 (4.7)	8.184	0.085
≤12	27 (87.1)	35 (89.7)	30 (69.8)		
≥13	2 (6.5)	3 (7.7)	11 (25.6)		
Marital status (n, %)					
Single	26 (83.9)	27 (69.2)	24 (55.8)	12.851	0.045
Married	3 (9.7)	7 (17.9)	16 (37.2)		
Divorced	2 (6.5)	1 (2.6)	3 (7.0)		
Residence (n, %)					
Living alone	5 (16.1)	4 (10.3)	-	0.883	0.643
Living with family	21 (67.7)	26 (66.7)	-		
Others	5 (16.1)	9 (23.1)	-		
Medications (n, %)					
No	9 (29.0)	17 (43.6)	-	1.568	0.211
Yes	22 (71.0)	22 (56.4)	-		
Duration of illness (months)	73.26 (61.66)	54.33 (52.73)	-	1.384	0.171
BPRS total score	52.54 (9.43)	51.62 (7.31)	-	0.467	0.642
PCL:SV					
PCL:SV (total score)	5.77 (3.68)	1.97 (2.21)	-	4.365	<0.001
PCL:SV (factor 1)	0.35 (0.61)	0.38 (0.78)	-	-0.158	0.875
PCL:SV (factor 2)	1.81 (1.42)	0.47 (0.96)	-	4.219	<0.001
PCL:SV (factor 3)	2.58 (2.01)	0.94 (1.07)	-	3.504	0.001
PCL:SV (factor 4)	1.06 (1.15)	0.17 (0.46)	-	3.808	<0.001
TIV (cm <sup>3</sup> )	1,271.53	1,210.32	1,241.49	0.664	0.517
	(234.08)	(209.32)	(222.68)		

vSZ, violent offenders with schizophrenia; nvSZ, non-violent patients with schizophrenia; BPRS, Brief Psychiatric Rating Scale; PCL:SV, Psychopathy Checklist: Screening Version; TIV, total intracranial volume.

higher levels of psychopathy than nvSZ. There was no significant difference on the level of psychotic symptoms measured with the BPRS total score between the vSZ and nvSZ groups (**Table 1**).

## **VBM Analysis**

One-way ANCOVA (P < 0.001, uncorrected) revealed significant differences in GMV in widespread regions, including the right superior temporal gyrus (STG), right insula gyrus (INS), right temporal pole (superior and middle temporal gyrus [TP]), left fusiform gyrus (FFG), left parahippocampal gyrus (PHG), bilateral medial orbital frontal gyri (mOFG), bilateral orbital inferior frontal gyri (IFGorb) and left inferior parietal lobe (IPL), between the three groups. Post-hoc t-test showed that, compared to HCs, vSZ showed significantly reduced GMV in a large cluster from the right STG to the insula (INS), TP, and IFGorb. Other regions showing reduced GMV in the vSZ group were the left FFG, IFGorb, and right opercular IFG (IFGoper) (P < 0.05, FWE corrected; Table 2; Figures 1, 3). In the nvSZ group, reduced GMV was found in the left IPL, PHG, the bilateral mOFG, and the right superior TP and IFGorb, as compared to the HC group (P < 0.05, FWE corrected; Table 2; Figures 2, 3). Marked decrease was found in the GMV of the right temporal lobe and bilateral IFG in the vSZ group rather than the nvSZ group, as compared with HCs. In addition, a more pronounced decline of GMV in the left IPL was found in the nvSZ group as compared to the vSZ group, although there was no significant difference. The results obtained by using TFCE were quite similar with our original results (see **Supplementary Table 1**; **Supplementary Figures 1–3**).

# **Correlation Analyses**

In the vSZ group, significant negative correlations were found between the score of PCL:SV factor 4 (antisocial trait of psychopathy) and the GMVs in the right STG (r = -0.398, p =0.027) and the left FFG (r = -0.357, p = 0.048) (**Figures 4A,B**); a negative correlation trend was also found between the score of PCL:SV factor 4 and the GMV in the right IFGoper (r = -0.351, p = 0.053). In contrary, there was a significant positive correlation between the score of the PCL:SV factor 2 (unemotional trait of psychopathy) and the GMV in the left IPL in the vSZ group (r = 0.506, p = 0.004) (**Figure 4C**). In the nvSZ group, no significant correlation was found between the total score as well as the score of each factor of the PCL-SV scale and the GMV in regions associated with violence. Regarding the clinical symptoms, we have found no significant correlation

#### TABLE 2 | Significant differences in GMV in pairwise comparisons.

Contrast	Hemisphere	Clusters	Peak (MNI)			Number of Voxels	T-value
			х	Y	Z		
vSZ > nvSZ <sup>a</sup>							
	L	Inferior parietal lobe	-51	-39	42	16	3.32
vSZ < HC <sup>b</sup>							
	R	Superior temporal gyrus	55	3	-13	2,854	-6.28
		Temporal Pole: superior temporal gyrus					
		Temporal Pole: middle temporal gyrus					
		Insula					
		Inferior frontal gyrus, orbital					
	R	Superior temporal gyrus	57	-22	4	102	-5.43
	L	Fusiform gyrus	-34	-13	-31	237	-5.60
	L	Inferior frontal gyrus, orbital	-48	19	-7	48	-5.16
	R	Inferior frontal gyrus, opercular	47	10	3	28	-5.12
nvSZ <hc<sup>b</hc<sup>							
	L	Inferior parietal lobe	-58	-39	42	469	-5.63
	L	Parahippocampal	-18	-20	-22	192	-5.14
	R	Temporal Pole: superior temporal gyrus	49	9	-20	164	-5.46
	R	Inferior frontal gyrus, orbital	47	20	-11	333	-4.87
	L/R	Rectus, including bilateral medial orbital frontal gyrus	-1	40	-14	100	-5.11

L, Left; R, Right; vSZ, violent offenders with schizophrenia; nvSZ, non-violent patients with schizophrenia.

<sup>a</sup>P<sub>(voxel)</sub><0.001, uncorrected.

<sup>b</sup>P<sub>(cluster)</sub><0.05, FWE corrected (family-wise error-corrected).

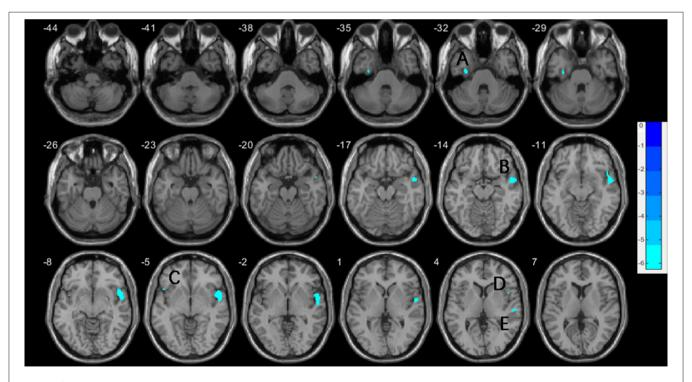

FIGURE 1 | Decreases of gray matter volume in the vSZ group compared to HCs, with age, education, and TIV controlled. (A) left fusiform gyrus; (B) right superior temporal gyrus; (C) left inferior frontal gyrus, orbital; (D) right inferior frontal gyrus, operculum; (E) right superior temporal gyrus. TIV, total intracranial volume.

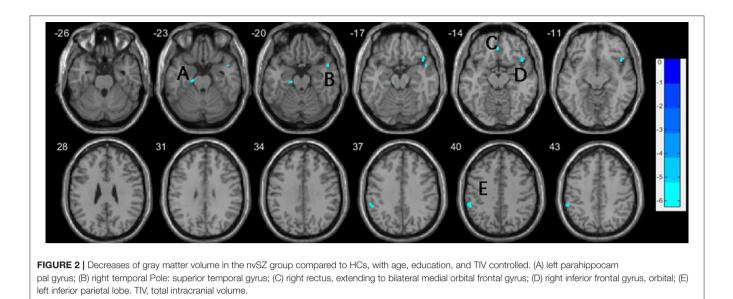

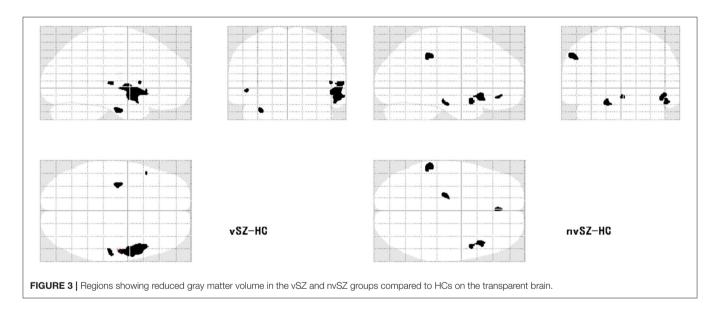

between the total score of the BPRS scale and imaging indicators in either SZ group.

# DISCUSSION

The present study found a more pronounced decrease of GMV in vSZ, which involved the right STG extending to the TP and INS, as well as the left FFG and bilateral IFG, as compared to HCs; while decreased GMV in nvSZ was specifically located in the left IPL, PHG, and bilateral mOFG compared to HCs. Furthermore, the vSZ group showed a larger GMV in the left IPL than the nvSZ group. These results suggested that structural deficits in the frontotemporal lobe, particularly the temporal lobe, might be predispositions to violent behaviors in patients with SZ. The significant correlations between psychopathic traits and temporal structural deficits in the vSZ group indicate that the neurobiological underpinnings of violence in patients with SZ might be attributed to high levels of psychopathic traits and represent more of the characteristics of violence per se. The study provided the advantage of using the whole-brain approach to detect any regions associated with violence, as specific isolated regions (ROI-based analysis) were insufficient to reveal the mechanisms of complex phenotypes, especially violence (43). Furthermore, to improve the homogeneity of data and reduce the impact of confounders on neurobiological variability in relation to violence, all the patients were free of substance abuse and were comparable for clinical symptoms and medications.

Extensive research has elucidated the involvement of the temporal gyrus in violence, not only in patients with SZ (10, 44), but also in non-psychotic criminals (45, 46). For instance, Kuroki et al. (11) found great losses in the volume of the STG and TP, Liu et al. (47) also found significantly reduced GMVs

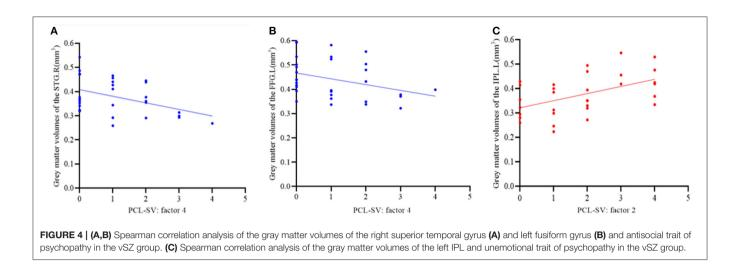

in widespread frontal, temporal, and limbic regions in vSZ compared to HCs. A recent work demonstrated that violence in male violent patients with SZ is related to reduced cortical thickness in the temporal region and FFG (48). Our findings were consistent with these studies and support that violence in SZ is associated with morphological deficits in the right STG and its surrounding areas, which are involved in the processing of emotion-related information. Similar to these findings in vSZ, abnormal GMV was also prominent in violent offenders with psychopathy from forensic facilities (46, 49, 50). These results suggested a unique role of the STG in predisposing to violence in SZ by interfering with visual information processing and higher-order cognition related to emotional processing (51). Intriguingly, correlation analysis in this study further revealed a negative correlation between psychopathic traits (reflected by the antisocial score) and structural damage in the STG in the vSZ group, suggesting that abnormal GMV of the STG might predispose to violent behavior in patients with SZ, which might be fostered by the antisocial trait of psychopathy. By investigating the effect of psychopathy on the brain structure and function in vSZ, the present study has provided primary evidence that abnormal GMV in the STG might contribute to interpersonal violence in SZ.

In addition to the STG and TP, we also found significantly decreased GMV in the FFG in vSZ rather than nvSZ. This result is accord with other studies, which supported the malfunction of the FFG in the etiology of violence in patients with SZ (8, 17, 47). For instance, Liu (47) and Del Bene (17) found reduced GMV in the right FFG in vSZ compared to HCs, as well as reduced cortical thickness of this region compared to those with nvSZ. However, no correlation was reported between the aberrance in the FFG and any clinical characteristics. It is believed that the FFG plays an important role in face perception and visual processing, especially when viewing negative faces (52). Evidence on the neurodevelopmental abnormality of the FFG in patients with SZ (53, 54) has indicated that impairments in face recognition might be a prevalent deficit in SZ. However, the present study found a volumetric reduction in the FFG in the vSZ group only, and

bridged the relationship between psychopathic traits (reflected by the antisocial score) and volumetric reduction in the FFG in the vSZ group, suggesting that a pronounced GMV reduction in the FFG might predispose to a persistent risk for violence in SZ due to deficits in emotion perception, especially for negative faces. Some functional imaging studies in individuals with psychopathy showed reduced FFG activation, which related to face processing (55, 56), supporting the association between impairments of the FFG-related face processing and violence in SZ.

In addition to the right STG and FFG, the right INS, as a hub of the emotional salience network (57), might be involved in violent behavior in patients with SZ (11) through socio-emotional information processing and experiencing other's pains and inner states (58). Furthermore, we have consistently found reduced GMV in the OFG in both patient groups. However, significantly reduced GMV in the IFG, which consists of the bilateral orbital and right opercular frontal gyri, has been found specific to violent patients. As part of the ventral prefrontal gyrus, the IFG is explicitly engaged in salient information integration and emotional regulation (59), in addition to inhibitory control (60). Previous studies have demonstrated that structural alterations of the IFG were related to aggressive behaviors in patients with SZ (61, 62). Therefore, our results further highlighted the association between the IFG and persistent violence in patients with SZ, especially a potential correlation of the IFGoper with psychopathic traits.

It is noteworthy that, on the one hand, a significant GMV reduction in the left IPL was observed in the nvSZ group only, indicating that the morphological deficits in the left IPL might be specific to the disease itself (63); on the other hand, the significant correlation between GMV in the left IPL and psychopathic traits in the present study might be explained by a more mild impairment in cognition in the vSZ group, as compared to the nvSZ group. For instance, Abu-akel et al. found that violent patients had more difficulties than non-violent patients in tasks involving empathic inference and better abilities in inferring cognitive mental states in others (64). Given the sparse findings of structural abnormality in the IPL associated with violence in SZ

in prior studies, further studies are needed to determine whether the differences in the IPL between the patient groups are resulted from the impairment in cognition.

Given that GMV is the product of both cortical thickness and surface area (65, 66), it was shown that reduced cortical volume was associated with less numbers of neuronal and glial cells as well as reduced SA, sulcal depth, and regionspecific cortical folding complexity. Our findings suggest there would be neurodevelopmental deficits in the frontotemporal network in violent patients with SZ. Inversely, increased cortical volume in the IPL might be associated with more neuronal and glial cells as well as increased microstructure of the cortical volume.

#### Limitations

Some limitations in this study should be mentioned. First, the data of this study were analyzed at the voxel level, without a specific or personalized map to measure the structural variation of subcortical regions such as the amygdala and hippocampus using volumetric method due to their morphological anomalies. However, it seems that there has been no better method to delineate these structural changes. Second, limited information was obtained about the patients' history of medication, which precluded us from estimating the influence of intervention. Third, due to the small forensic sample, making it difficult to determine whether the results would be the same for individuals who had a high tendency for violence but were not incarcerated. Finally, a criminal cohort without psychosis was not included to examine the relationship between the diagnosis and violence; furthermore, since our study has not included participants with ASPD, it was likely to exclude those with high scores on PCL:SV factor 4, and this could have an effect on our results. Currently, we are collecting more data to expand the dataset for further analyses. In view of feasibility, no objective physical examination was completed for healthy controls other than verbal inquiries, thus, we might miss some existing physical problems in these participants.

# CONCLUSION

Our results extended the evidence that the structural abnormality of the frontotemporal network, especially the temporal lobe, which was involved in the regulation of emotion recognition, response and decision-making, was related to greater risk for violence in patients with SZ [for reviews (9, 44, 51)]. Our findings also provided knowledge about the association between psychopathic personality traits and the STG and FFG in patients with SZ who had violent behavior, suggesting that psychopathic

## REFERENCES

 Fleischman A, Werbeloff N, Yoffe R, Davidson M, Weiser M. Schizophrenia and violent crime: a population-based study. *Psychol Med.* (2014) 44:3051–7. doi: 10.1017/S003329171 4000695 traits, as a risk factor of violence, might be a predisposition to violent behaviors in patients with SZ through the frontotemporal network. In future studies, we need to take a closer look at psychopathic traits for better understanding of the mechanism of interpersonal violence in patients with SZ and to explore whether the imaging findings from this study can serve as a biomarker to predict future violent behaviors and community living.

# DATA AVAILABILITY STATEMENT

The raw data supporting the conclusions of this article will be made available by the authors, without undue reservation.

# ETHICS STATEMENT

The studies involving human participants were reviewed and approved by Second Xiangya Hospital, Central South University. The patients/participants provided their written informed consent to participate in this study.

# **AUTHOR CONTRIBUTIONS**

NG and JZ designed the study. NG analyzed the data and drafted the manuscript. XW and JZ revised the manuscript. NG, SZ, JL, XL, HG, and QS collected the clinical and MRI data. All authors contributed to and have approved the final manuscript.

# FUNDING

This study was supported by the National Natural Science Foundation of China (ID: 82171509 to XW, 82071543 to JZ), the Hunan Province Innovation Province Construction Project (Grant Number: 2019SK2334 to XW and JZ), the Natural Science Foundation of Hunan Province (2019JJ40424 to JZ), and the Health Committee of Hunan (202103091470 to JZ).

# ACKNOWLEDGMENTS

The authors would like to thank Zhong He from the Department of Radiology of Second Xiangya Hospital, Central South University, for his assistance in MRI data collection. We also acknowledge the participation of all subjects in this study.

## SUPPLEMENTARY MATERIAL

The Supplementary Material for this article can be found online at: https://www.frontiersin.org/articles/10.3389/fpsyt. 2022.846838/full#supplementary-material

- Fazel S, Gulati G, Linsell L, Geddes JR, Grann M. Schizophrenia and violence: systematic review and meta-analysis. *PLoS Med.* (2009) 6:e1000120. doi: 10.1371/journal.pmed.1000120
- Sturup J, Lindqvist P. Psychosis and homicide in Sweden—a time trend analysis 1987-–2006. Int J Forensic Mental Health. (2014) 13:1– 7. doi: 10.1080/14999013.2014.885473

- Fazel S, Grann M. Psychiatric morbidity among homicide offenders: a Swedish population study. *Am J Psychiatry*. (2004) 161:2129–31. doi: 10.1176/appi.ajp.161.11.2129
- Fazel S, Wolf A, Palm C, Lichtenstein P. Violent crime, suicide, and premature mortality in patients with schizophrenia and related disorders: a 38-year total population study in Sweden. *Lancet Psychiatry*. (2014) 1:44– 54. doi: 10.1016/S2215-0366(14)70223-8
- Rosell DR, Siever LJ. The neurobiology of aggression and violence. CNS Spectr. (2015) 20:254–79. doi: 10.1017/S109285291500019X
- Wong KK-Y. Schizophrenia and crime. In: Zeigler-Hill V, Shackelford TK, editors. *Encyclopedia of Personality and Individual Differences*. Cham: Springer (2020). p. 4575–80. doi: 10.1007/978-3-319-24612-3\_2315
- Fjellvang M, Grøning L, Haukvik UK. Imaging violence in schizophrenia: a systematic review and critical discussion of the MRI literature. *Front Psychiatry*. (2018) 9:333. doi: 10.3389/fpsyt.2018.00333
- Widmayer S, Sowislo JF, Jungfer HA, Borgwardt S, Lang UE, Stieglitz RD, et al. Structural magnetic resonance imaging correlates of aggression in psychosis: a systematic review and effect size analysis. *Front Psychiatry*. (2018) 9:217. doi: 10.3389/fpsyt.2018.00217
- Richard-Devantoy S, Orsat M, Dumais A, Turecki G, Jollant F. Neurocognitive vulnerability: suicidal and homicidal behaviours in patients with schizophrenia. *Can J Psychiatry.* (2014) 59:18– 25. doi: 10.1177/070674371405900105
- Kuroki N, Kashiwagi H, Ota M, Ishikawa M, Kunugi H, Sato N, et al. Brain structure differences among male schizophrenic patients with history of serious violent acts: an MRI voxel-based morphometric study. *BMC Psychiatry*. (2017) 17:105. doi: 10.1186/s12888-017-1263-9
- Hoptman MJ, Antonius D, Mauro CJ, Parker EM, Javitt DC. Cortical thinning, functional connectivity, and mood-related impulsivity in schizophrenia: relationship to aggressive attitudes and behavior. *Am J Psychiatry.* (2014) 171:939–48. doi: 10.1176/appi.ajp.2014.13111553
- Barkataki I, Kumari V, Das M, Taylor P, Sharma T. Volumetric structural brain abnormalities in men with schizophrenia or antisocial personality disorder. *Behav Brain Res.* (2006) 169:239–47. doi: 10.1016/j.bbr.2006.01.009
- Kumari V, Barkataki I, Goswami S, Flora S, Das M, Taylor P. Dysfunctional, but not functional, impulsivity is associated with a history of seriously violent behaviour and reduced orbitofrontal and hippocampal volumes in schizophrenia. *Psychiatry Res Neuroimaging*. (2009) 173:39–44. doi: 10.1016/j.pscychresns.2008.09.003
- Yang Y, Raine A, Han C-B, Schug RA, Toga AW, Narr KL. Reduced hippocampal and parahippocampal volumes in murderers with schizophrenia. *Psychiatry Res Neuroimaging*. (2010) 182:9–13. doi: 10.1016/j.pscychresns.2009.10.013
- Whittle S, Yap MB, Yucel M, Fornito A, Simmons JG, Barrett A, et al. Prefrontal and amygdala volumes are related to adolescents' affective behaviors during parent-adolescent interactions. *Proc Natl Acad Sci USA*. (2008) 105:3652–7. doi: 10.1073/pnas.0709815105
- Del Bene VA, Foxe JJ, Ross LA, Krakowski MI, Czobor P, De Sanctis P. Neuroanatomical abnormalities in violent individuals with and without a diagnosis of schizophrenia. *PLoS ONE.* (2016) 11:e0168100. doi: 10.1371/journal.pone.0168100
- Kumari V, Gudjonsson GH, Raghuvanshi S, Barkataki I, Taylor P, Sumich A, et al. Reduced thalamic volume in men with antisocial personality disorder or schizophrenia and a history of serious violence and childhood abuse. *Eur Psychiatry*. (2013) 28:225–34. doi: 10.1016/j.eurpsy.2012.03.002
- Wong M, Fenwick P, Fenton G, Lumsden J, Maisey M, Stevens J. Repetitive and non-repetitive violent offending behaviour in male patients in a maximum security mental hospital–clinical and neuroimaging findings. *Med Sci Law.* (1997) 37:150–60. doi: 10.1177/002580249703700211
- Naudts K Hodgins S. Neurobiological correlates of violent behavior among persons with schizophrenia. *Schizophr Bull.* (2006) 32:562–72. doi: 10.1093/schbul/sbj036
- Hoptman MJ, Volavka J, Weiss EM, Czobor P, Szeszko PR, Gerig G, et al. Quantitative MRI measures of orbitofrontal cortex in patients with chronic schizophrenia or schizoaffective disorder. *Psychiatry Res Neuroimaging*. (2005) 140:133–45. doi: 10.1016/j.pscychresns.2005.07.004
- 22. Kumari V, Uddin S, Premkumar P, Young S, Gudjonsson GH, Raghuvanshi S, et al. Lower anterior cingulate volume in seriously violent men with antisocial

personality disorder or schizophrenia and a history of childhood abuse. Aust $N\,Z\,J\,Psychiatry.~(2014)$ 48:153–61. doi: 10.1177/0004867413512690

- 23. Tesli N, Westlye LT, Storvestre GB, Gurholt TP, Agartz I, Melle I, et al. White matter microstructure in schizophrenia patients with a history of violence. *Eur Arch Psychiatry Clin Neurosci.* (2021) 271:623–34. doi: 10.1007/s00406-019-00988-0
- 24. Tesli N, van der Meer D, Rokicki J, Storvestre G, Rosaeg C, Jensen A, et al. Hippocampal subfield and amygdala nuclei volumes in schizophrenia patients with a history of violence. *Eur Arch Psychiatry Clin Neurosci.* (2020) 270:771–82. doi: 10.1007/s00406-020-01098-y
- Volavka J, Citrome L. Heterogeneity of violence in schizophrenia and implications for long-term treatment. *Int J Clin Pract.* (2008) 62:1237– 45. doi: 10.1111/j.1742-1241.2008.01797.x
- Schiffer B, Leygraf N, Muller BW, Scherbaum N, Forsting M, Wiltfang J, et al. Structural brain alterations associated with schizophrenia preceded by conduct disorder: a common and distinct subtype of schizophrenia? *Schizophr Bull.* (2013) 39:1115–28. doi: 10.1093/schbul/sbs115
- Hodgins S, Klein S. New clinically relevant findings about violence by people with schizophrenia. *Can J Psychiatry.* (2017) 62:86–93. doi: 10.1177/0706743716648300
- Krakowski MI, Czobor P. Distinctive profiles of traits predisposing to violence in schizophrenia and in the general population. *Schizophr Res.* (2018) 202:267–73. doi: 10.1016/j.schres.2018.07.008
- 29. Hare RD. *The Psychopathy Checklist-Revised*. Toronto, ON: Multi-Health System (2003).
- Goethals KR, Vorstenbosch EC, van Marle HJ. Diagnostic comorbidity in psychotic offenders and their criminal history: a review of the literature. *Int J Forensic Ment Health.* (2008) 7:147–56. doi: 10.1080/14999013.2008.9914411
- Fullam R, Dolan M. The criminal and personality profile of patients with schizophrenia and comorbid psychopathic traits. *Person Indiv Diff.* (2006) 40:1591–1602. doi: 10.1016/j.paid.2006.01.003
- Dolan MC, Fullam RS. Psychopathy and functional magnetic resonance imaging blood oxygenation level-dependent responses to emotional faces in violent patients with schizophrenia. *Biol Psychiatry*. (2009) 66:570– 7. doi: 10.1016/j.biopsych.2009.03.019
- Blair RJ. The amygdala and ventromedial prefrontal cortex: functional contributions and dysfunction in psychopathy. *Philos Trans R Soc Lond B Biol Sci.* (2008) 363:2557–65. doi: 10.1098/rstb.2008.0027
- Juarez M, Kiehl KA, Calhoun VD. Intrinsic limbic and paralimbic networks are associated with criminal psychopathy. *Hum Brain Mapp*. (2013) 34:1921– 30. doi: 10.1002/hbm.22037
- Nummenmaa L, Lukkarinen L, Sun L, Putkinen V, Seppala K, Karjalainen T, et al. Brain basis of psychopathy in criminal offenders and general population. *Cereb Cortex.* (2021) 31:4104–14. doi: 10.1093/cercor/bhab072
- Pujol J, Harrison BJ, Contreras-Rodriguez O, Cardoner N. The contribution of brain imaging to the understanding of psychopathy. *Psychol Med.* (2019) 49:20–31. doi: 10.1017/S0033291718002507
- Tesli N, Rokicki J, Maximov II, Bell C, Hjell G, Gurholt T, et al. White matter matters: unraveling violence in psychosis and psychopathy. *Schizophrenia Bull Open*. (2021) 2. doi: 10.1093/schizbullopen/sgab026
- Narayan VM, Narr KL, Kumari V, Woods RP, Thompson PM, Toga AW, et al. Regional cortical thinning in subjects with violent antisocial personality disorder or schizophrenia. Am J Psychiatry. (2007) 164:1418– 27. doi: 10.1176/appi.ajp.2007.06101631
- 39. Woerner MG, Mannuzza S, Kane JM. Anchoring the BPRS: an aid to improved reliability. *Psychopharmacol Bull*. (1988) 24:112–7.
- 40. Hare R, Hart S, Cox D. *The Hare Psychopathy Checklist: Screening Version* (*PCL-SV*). Toronto: Multi-Health Systems Inc. (1995).
- Lv Y, Han C-B, Wang X-P. The reliability and validity of the Historical, Clinical, Risk management-Chinese version. *Chin J Clin Psychol.* (2013) 21:984–7.
- Chen X, Lu B, Yan CG. Reproducibility of R-fMRI metrics on the impact of different strategies for multiple comparison correction and sample sizes. *Hum Brain Mapp.* (2018) 39:300–18. doi: 10.1002/hbm.23843
- Scarpazza C, Ferracuti S, Miolla A, Sartori G. The charm of structural neuroimaging in insanity evaluations: guidelines to avoid misinterpretation of the findings. *Transl Psychiatry*. (2018) 8:227. doi: 10.1038/s41398-018-0274-8

- Hoptman MJ, Antonius D. Neuroimaging correlates of aggression in schizophrenia: an update. *Curr Opin Psychiatry.* (2011) 24:100–6. doi: 10.1097/YCO.0b013e328342c8e0
- Hofhansel L, Weidler C, Votinov M, Clemens B, Raine A, Habel U. Morphology of the criminal brain: gray matter reductions are linked to antisocial behavior in offenders. *Brain Struct Funct.* (2020) 225:2017– 28. doi: 10.1007/s00429-020-02106-6
- 46. Kolla NJ, Harenski CL, Harenski KA, Dupuis M, Crawford JJ, Kiehl KA. Brain gray matter differences among forensic psychiatric patients with psychosis and incarcerated individuals without psychosis: a source-based morphometry study. *Neuroimage Clin.* (2021) 30:102673. doi: 10.1016/j.nicl.2021.102673
- Liu F, Shao Y, Li X, Liu L, Zhao R, Xie B, et al. Volumetric abnormalities in violent schizophrenia patients on the general psychiatric ward. *Front Psychiatry*. (2020) 11:788. doi: 10.3389/fpsyt.2020.00788
- Storvestre GB, Valnes LM, Jensen A, Nerland S, Tesli N, Hymer KE, et al. A preliminary study of cortical morphology in schizophrenia patients with a history of violence. *Psychiatry Res Neuroimaging*. (2019) 288:29– 36. doi: 10.1016/j.pscychresns.2019.04.013
- Muller JL, Ganssbauer S, Sommer M, Dohnel K, Weber T, Schmidt-Wilcke T, et al. Gray matter changes in right superior temporal gyrus in criminal psychopaths. Evidence from voxel-based morphometry. *Psychiatry Res.* (2008) 163:213–22. doi: 10.1016/j.pscychresns.2007.08.010
- Bertsch K, Grothe M, Prehn K, Vohs K, Berger C, Hauenstein K, et al. Brain volumes differ between diagnostic groups of violent criminal offenders. *Eur Arch Psychiatry Clin Neurosci.* (2013) 263:593–606. doi: 10.1007/s00406-013-0391-6
- Soyka M. Neurobiology of aggression and violence in schizophrenia. Schizophr Bull. (2011) 37:913–20. doi: 10.1093/schbul/sbr103
- 52. Duchaine B Yovel G. A revised neural framework for face processing. *Annu Rev Vis Sci.* (2015) 1:393–416. doi: 10.1146/annurev-vision-082114-035518
- Takahashi T, Zhou SY, Nakamura K, Tanino R, Furuichi A, Kido M, et al. A follow-up MRI study of the fusiform gyrus and middle and inferior temporal gyri in schizophrenia spectrum. *Prog Neuropsychopharmacol Biol Psychiatry*. (2011) 35:1957–64. doi: 10.1016/j.pnpbp.2011.07.009
- Kuo SS, Pogue-Geile MF. Variation in fourteen brain structure volumes in schizophrenia: a comprehensive meta-analysis of 246 studies. *Neurosci Biobehav Rev.* (2019) 98:85–94. doi: 10.1016/j.neubiorev.2018. 12.030
- Mier D, Haddad L, Diers K, Dressing H, Meyer-Lindenberg A, Kirsch P. Reduced embodied simulation in psychopathy. World J Biol Psychiatry. (2014) 15:479–87. doi: 10.3109/15622975.2014.902541
- Decety J, Skelly L, Yoder KJ, Kiehl KA. Neural processing of dynamic emotional facial expressions in psychopaths. Soc Neurosci. (2014) 9:36– 49. doi: 10.1080/17470919.2013.866905
- Tikasz A, Potvin S, Dugre JR, Fahim C, Zaharieva V, Lipp O, et al. Violent behavior is associated with emotion salience network dysconnectivity in schizophrenia. *Front Psychiatry.* (2020) 11:143. doi: 10.3389/fpsyt.2020. 00143

- Saarela MV, Hlushchuk Y, Williams AC, Schurmann M, Kalso E, Hari R. The compassionate brain: humans detect intensity of pain from another's face. *Cereb Cortex.* (2007) 17:230–7. doi: 10.1093/cercor/bhj141
- Kohn N, Eickhoff SB, Scheller M, Laird AR, Fox PT, Habel U. Neural network of cognitive emotion regulation-an ALE meta-analysis and MACM analysis. *Neuroimage*. (2014) 87:345–55. doi: 10.1016/j.neuroimage.2013.11.001
- Hampshire A, Chamberlain SR, Monti MM, Duncan J, Owen AM. The role of the right inferior frontal gyrus: inhibition and attentional control. *Neuroimage*. (2010) 50:1313–9. doi: 10.1016/j.neuroimage.2009.12.109
- Schoretsanitis G, Stegmayer K, Razavi N, Federspiel A, Muller TJ, Horn H, et al. Inferior frontal gyrus gray matter volume is associated with aggressive behavior in schizophrenia spectrum disorders. *Psychiatry Res Neuroimaging*. (2019) 290:14–21. doi: 10.1016/j.pscychresns.2019.06.003
- Leclerc MP, Regenbogen C, Hamilton RH, Habel U. Some neuroanatomical insights to impulsive aggression in schizophrenia. *Schizophr Res.* (2018) 201:27–34. doi: 10.1016/j.schres.2018.06.016
- Torrey EF. Schizophrenia and the inferior parietal lobule. Schizophr Res. (2007) 97:215–25. doi: 10.1016/j.schres.2007.08.023
- Abu-akel A, Abushua'leh K. 'Theory of mind' in violent and nonviolent patients with paranoid schizophrenia. *Schizophr Res.* (2004) 69:45-53. doi: 10.1016/S0920-9964(03)00049-5
- Ducharme S, Albaugh MD, Nguyen T-V, Hudziak JJ, Mateos-Pérez J, Labbe A, et al. Trajectories of cortical surface area and cortical volume maturation in normal brain development. *Data Brief.* (2015) 5:929– 38. doi: 10.1016/j.dib.2015.10.044
- 66. Lyall AE, Shi F, Geng X, Woolson S, Li G, Wang L, et al. Dynamic development of regional cortical thickness and surface area in early childhood. *Cerebral Cortex.* (2015) 25:2204–12. doi: 10.1093/cerco r/bhu027

**Conflict of Interest:** The authors declare that the research was conducted in the absence of any commercial or financial relationships that could be construed as a potential conflict of interest.

**Publisher's Note:** All claims expressed in this article are solely those of the authors and do not necessarily represent those of their affiliated organizations, or those of the publisher, the editors and the reviewers. Any product that may be evaluated in this article, or claim that may be made by its manufacturer, is not guaranteed or endorsed by the publisher.

Copyright © 2022 Gou, Lu, Zhang, Liang, Guo, Sun, Zhou and Wang. This is an open-access article distributed under the terms of the Creative Commons Attribution License (CC BY). The use, distribution or reproduction in other forums is permitted, provided the original author(s) and the copyright owner(s) are credited and that the original publication in this journal is cited, in accordance with accepted academic practice. No use, distribution or reproduction is permitted which does not comply with these terms.