# Sternal reconstruction for primary sternal tumor in a post-coronary artery bypass grafting surgery patient

SAGE Open Medical Case Reports
Volume 7: I-3
© The Author(s) 2019
Article reuse guidelines:
sagepub.com/journals-permissions
DOI: 10.1177/2050313X19847801
journals.sagepub.com/home/sco



Harvey Romolo Do Bob Andinata, Dewi Aisiyah and Ati Budiluhur

#### **Abstract**

Epithelioid sarcoma is a very rare tumor, comprising less than 1% of all soft tissue sarcoma. Due to its rarity and benign presentation, it is often misdiagnosed. We present a case of epithelioid sarcoma mimicking coronary artery bypass grafting post-operative keloid. Current literature suggests the management for epithelioid sarcoma to include surgery and adjuvant radiation. In this patient, chest wall reconstruction was done using titanium mesh and muscle flaps. Post-operative radiation was given and computerized tomography scan was evaluated 3 months after reconstruction.

#### **Keywords**

Epithelioid sarcoma, keloid, coronary artery bypass graft, chest wall reconstruction, titanium mesh

Date received: 16 October 2018; accepted: 10 April 2019

# Introduction

Epithelioid sarcoma (ES) is a rare soft tissue tumor that makes up less than 1% of all soft tissue sarcoma.<sup>1–4</sup> ES on a cellular level is known to exhibit both epithelial and mesenchymal characteristics.<sup>1,2</sup> It was first described under a different name by Laskowski<sup>3</sup> in 1961 and was later popularized as epithelioid sarcoma in 1970 by Enzinger,<sup>1</sup> a term still commonly used today.

Currently, there are only few literatures on ES. Due to this, there is a need to further study their natural history, pathophysiology and management.<sup>5</sup> Superficial ES patient initially presents a lesion, wood-like in consistency.<sup>6</sup> These lesions are known to later ulcerate. Due to this initial benign appearance, ES is frequently mistaken for other non-malignant diseases such as keloids, ulcers, abscesses, or infected warts.<sup>7</sup> This diagnostic pitfall often causes management delays up to 6 months or even more.<sup>8</sup>

A study by Sakharpe et al. Preported that ES has a local recurrence rate of 22%, 16% isolated nodal metastasis rate and 41% distant metastasis rate. Once diagnosed, reports suggested that the standard of care for ES patients is surgical resection with negative margins. However, (due to its rarity) strong statistical evidences on the benefit of intraoperative surgical lymph node inspection and post-operative radiation are yet to be published.

# Case report

A 52-year-old male came to our outpatient clinic. His chief complaint was a lump on the lower sternal area. The mass was around 10 cm in length, fixated to the sternum. The patient underwent coronary artery bypass grafting (CABG) operation 5 years ago. The sternotomy wound appears as a keloid after healing. One year ago, the keloid on the lower sternum increased in size considerably (Figure 1). His initial biopsy showed the tumor as an epidermoid carcinoma.

After CABG, there was no complaint of angina pectoris or stroke. The patient has no family history of cancer, did not smoke and was not obese. We performed a thoracic and abdomen computerized tomography (CT) scan; the finding was a mass in the anterior thorax and abdomen, infiltrating both

Department of Cardiac, Vascular and Thoracic Surgery, Dharmais National Cancer Center, DKI Jakarta, Indonesia

#### **Corresponding Author:**

Harvey Romolo, Department of Cardiac, Vascular and Thoracic Surgery, Dharmais National Cancer Center, Jalan Let. Jend. S. Parman Kav. 84-86, Slipi, Palmerah, Jakarta Barat, DKI Jakarta 11420, Indonesia. Email: harvey.romolo@gmail.com

Creative Commons Non Commercial CC BY-NC: This article is distributed under the terms of the Creative Commons Attribution-NonCommercial 4.0 License (http://www.creativecommons.org/licenses/by-nc/4.0/) which permits non-commercial use, reproduction and distribution of the work without further permission provided the original work is attributed as specified on the SAGE and Open Access pages (https://us.sagepub.com/en-us/nam/open-access-at-sage).

<sup>&</sup>lt;sup>2</sup>Department of Oncologic Surgery, Dharmais National Cancer Center, DKI Jakarta, Indonesia

<sup>&</sup>lt;sup>3</sup>Department of Plastic and Reconstruction Surgery, Dharmais National Cancer Center, DKI Jakarta, Indonesia

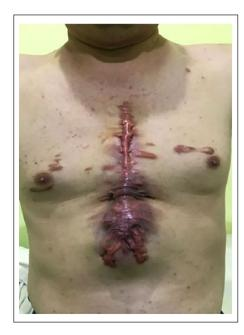

Figure 1. Sternal mass during our initial encounter.

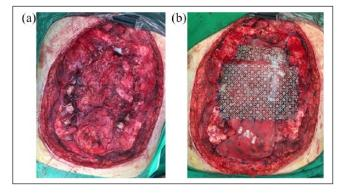

**Figure 2.** (a) Sternum was resected. (b) Reconstruction was done using polypropylene and titanium mesh. Muscle flap was added afterwards.

medial side of pectoralis major muscle and rectus abdominis muscle. The sternum was infiltrated, and other intra-abdominal organs were normal. Bone scan was normal.

The patient was then planned for surgical management immediately. Intraoperative, wide resection was performed. The sternum was carefully resected with oscillating saw. We ensure that there were no adhesions with the heart and previous CABG grafts (Figure 2). The left internal mammary artery was especially taken into account, ensuring that the reconstruction does not injure or alter the grafts' course. Sternal drain was placed. The sternum was then reconstructed first using a polypropylene mesh continued with a titanium mesh. Intraoperative frozen section showed that the resection margin is free of residual cancer. A pedicled latissimus dorsi combined with abdominal musculocutaneous flap was used to close the defect. Then, the muscle flap is covered with a split-thickness skin graft.

The patient was discharged 10 days post surgery. Immunohistochemistry showed epithelioid sarcoma. The patient's treatment was continued with post-operative radiation. The total radiation dose given was 60 Gy. Three months after reconstruction, the patient was evaluated with CT scan (Figure 3). During the 3 months follow-up, the patient does not have any complaint of dyspnea or chest pain and he is able to complete the 6 min walk test. We did not do any spirometry test in this patient. He is currently on medication to control his high blood pressure, but he is able to perform his daily activities.

## **Discussion**

There had been previous case reports misdiagnosing sarcoma for keloid scars. <sup>10</sup> In this case, previous CABG made it even more challenging. It was reported by the previous care giver that initially the tumor mimicked post CABG keloid. As previously mentioned, surgery is currently the standard of care for ES patients. However, there is an ongoing debate for lymph node inspection and post-surgical radiation. <sup>11</sup> In our case, due to previous CABG adhesion mediastinal lymph nodes were not evaluated.

Intraoperatively, wide excision and sternal resection need to be done carefully not causing iatrogenic trauma, but still adhering to the principles of surgical oncology. Furthermore, we have to ensure that our reconstruction efforts is in harmony with previously placed CABG grafts and our titanium mesh does not hinder or alter the natural course of the grafts.

Lungs, brain, bone and peritoneum are organs reported for distant metastasis. In this case, thoraco-abdominal multislice CT (MSCT), bone scan and clinical evaluation by neurologist were done before surgery to rule out distant metastases. Looking back, preoperative positron emission tomography (PET)—CT can be of value for this particular case, as it can also show mediastinal lymph node involvements better.

In regards to post-surgical radiation, most reports have a small sample size, making it difficult to assess the benefit of post-surgical radiation. In the current literature, most patients received post-operative radiation therapy. This is partly because physicians opted to manage ES using general guidelines for sarcoma. A report noted that 71% patients remained disease-free after post-operative radiation while there is a 50% rate of recurrence for patients with post-surgical chemotherapy. Other studies by Callister 2 and Livi 3 also suggest that post-operative radiation for ES provides some benefit from local recurrence.

### **Conclusion**

Benign appearance and rarity of ES contribute to diagnostic delays. Once diagnosed, surgery with post-operative radiation needs to be done in resectable early stage cases. In our case, previous CABG further obscures the initial diagnosis and makes the operation more technically difficult. During

Romolo et al. 3

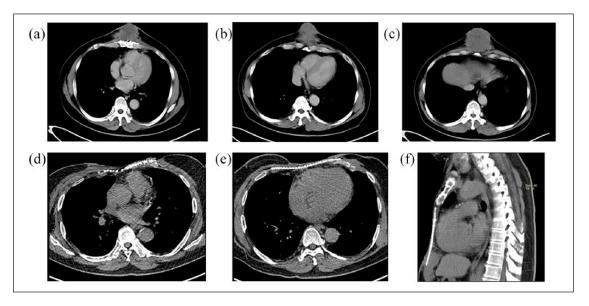

Figure 3. (a–c) Computerized tomography scan showing the extend of the sternal mass prior to reconstruction. (d–f) Computerized tomography scan 3 months after reconstruction with titanium mesh.

resection and reconstruction extra effort was needed to ensure that there was no iatrogenic trauma while still adhering to the principles of surgical oncology.

# **Declaration of conflicting interests**

The author(s) declared no potential conflicts of interest with respect to the research, authorship and/or publication of this article.

### Ethical approval

Ethical approval is not required in our institution for reporting individual cases.

### **Funding**

The author(s) received no financial support for the research, authorship and/or publication of this article.

#### Informed consent

Written informed consent was obtained from the patient for anonymized patient information to be published in this case report.

#### **ORCID iD**

Harvey Romolo (D) https://orcid.org/0000-0003-1284-2099

# References

- 1. Enzinger FM. Epithelioid sarcoma. A sarcoma simulating a granuloma or a carcinoma. *Cancer* 1970; 26: 1029–1041.
- Molenaar WM, DeJong B, Dam-Meiring A, et al. Epithelioid sarcoma or malignant rhabdoid tumor of soft tissue? Epithelioid immunophenotype and rhabdoid karyotype. *Hum Pathol* 1989; 20: 347–351.

- Laskowski J. Sarcoma aponeuroticum. Nowotory 1961; 11: 61–67.
- de Visscher SA, van Ginkel RJ, Wobbes T, et al. Epithelioid sarcoma: still an only surgically curable disease. *Cancer* 2006; 107: 606–612.
- Guzzetta AA, Montgomery EA, Lyu H, et al. Epithelioid sarcoma: one institution's experience with a rare sarcoma. *J Surg Res* 2012; 177(1): 116–122.
- Chase DR and Enzinger FM. Epithelioid sarcoma: diagnosis, prognostic indicators, and treatment. Am J Surg Pathol 1985; 9: 241–263.
- Rastrelli M, Mosconi M and Tosti G. Epithelioid sarcoma of the thumb presenting as a periungual warty lesion: case report and revision of the literature. *J Plast Reconstr Aesthet Surg* 2011; 64: e221–e222.
- 8. Bos GD, Pritchard DJ, Reiman HM, et al. Epithelioid sarcoma. An analysis of fifty-one cases. *J Bone Joint Surg Am* 1988; 70: 862–870.
- Sakharpe A, Lahat G, Gulamhusein T, et al. Epithelioid sarcoma and unclassified sarcoma with epithelioid features: clinicopathological variables, molecular markers, and a new experimental model. *Oncologist* 2011; 16(4): 512–522.
- Nicholas RS and Stodell M. An important case of misdiagnosis: keloid scar or high-grade soft-tissue sarcoma? *BMJ Case Rep.* Epub ahead of print 4 June 2014.
- 11. Pradhan A, Cheung Y, Grimer R, et al. Soft-tissue sarcomas of the hand: oncological outcome and prognostic factors. *J Bone Joint Surg Br* 2008; 90: 209–214.
- Callister MD, Ballo MT, Pisters PW, et al. Epithelioid sarcoma: results of conservative surgery and radiotherapy. *Int J Radiat Oncol Biol Phys* 2001; 51: 384–391.
- Livi L, Shah N, Paiar F, et al. Treatment of epithelioid sarcoma at the Royal Marsden hospital. Sarcoma 2003; 7: 149–152.