# Efficacy and safety of drug-coated balloons in the treatment of *de novo* coronary lesions in very small vessels: a prospective, multicenter, single-arm trial

# Mingduo Zhang<sup>1#</sup>, Jingwen Yong<sup>1#</sup>, Yuan Zhou<sup>1</sup>, Min Zhang<sup>1</sup>, Xiantao Song<sup>1</sup>, Shubin Qiao<sup>2</sup>, Lefeng Wang<sup>3</sup>, Qian Tong<sup>4</sup>, Li Zhang<sup>5</sup>, Bei Shi<sup>6</sup>

<sup>1</sup>Department of Cardiology, Beijing Anzhen Hospital, Capital Medical University, Beijing, China; <sup>2</sup>Department of Cardiology, Fuwai Hospital, Chinese Academy of Medical Sciences and Peking Union Medical College, Beijing, China; <sup>3</sup>Department of Cardiology, Beijing Chaoyang Hospital, Capital Medical University, Beijing, China; <sup>4</sup>Department of Cardiology, The First Hospital of Jilin University, Changchun, China; <sup>5</sup>Department of Cardiology, West China Hospital, Sichuan University, Chengdu, China; <sup>6</sup>Department of Cardiology, the Affiliated Hospital of Zunyi Medical College, Zunyi, China

*Contributions:* (I) Conception and design: M Zhang, X Song; (II) Administrative support: X Song, S Qiao, L Wang, Q Tong, L Zhang, B Shi; (III) Provision of study materials or patients: All authors; (IV) Collection and assembly of data: All authors; (V) Data analysis and interpretation: M Zhang, J Yong; (VI) Manuscript writing: All authors; (VII) Final approval of manuscript: All authors.

<sup>#</sup>These authors contributed equally to this work.

Correspondence to: Xiantao Song. Department of Cardiology, Beijing Anzhen Hospital, Capital Medical University, No. 2 Anzhen Road, Chaoyang District, Beijing 100029, China. Email: songxiantao0929@qq.com.

**Background:** Evidence of the use of drug-coated balloons (DCB) in *de novo* large or small coronary lesions and in-stent restenosis has accumulated over the past years. Due to their anatomical peculiarity, the treatment of very small vessels (VSV) (lumen diameter <2 mm) is still a controversial issue. Studies that examine the use of DCB in VSV are limited. We investigated the efficacy and safety of using DCBs for the *de novo* coronary lesions in VSV undergoing percutaneous coronary intervention (PCI).

**Methods:** In this prospective, single-arm study, we enrolled adult patients with coronary artery disease from six centers in China. A total of 29 patients had VSV with a target lesion stenosis  $\geq$ 70% were included. All patients were treated with DCB. The primary endpoint was late lumen loss (LLL) at 9 months of follow-up. The secondary endpoints were major adverse cardiac events including target lesion revascularization, death, or myocardial infarction at 9 months of follow-up.

**Results:** Twenty-nine eligible patients with VSV were enrolled between November 2019 to May 2020. Angiographic and clinical follow-up were completed at 9 months in 18 (56.25%) patients (7 patients refused to final angiography; 2 failed to finish DCB angioplasty; 1 patient request; 1 other causes of death). The mean diameter of the reference vessel of the target lesion was  $1.71\pm0.27$  mm, the minimum lumen diameter (MLD) of the target lesion before operation was  $0.31\pm0.24$  mm, the average LLL of the target lesion was  $0.13\pm0.28$  mm, and the MLD of the target vessel immediately after operation was  $(1.19\pm0.20 \text{ mm})$  and at the 9-month follow-up ( $1.06\pm0.31$  mm) were significantly higher than those before operation (P=0.043). One patient (5.56%) underwent revascularization. No myocardial infarction or death occurred during follow-up after treatment with DCBs.

**Conclusions:** DCB can be a safe and effective alternative in the treatment of *de novo* coronary lesions in VSV.

**Keywords:** Drug-coated balloons (DCB); percutaneous coronary intervention (PCI); small vascular lesions; coronary artery disease

Submitted Feb 21, 2022. Accepted for publication Apr 02, 2022. doi: 10.21037/atm-22-1266 **View this article at:** https://dx.doi.org/10.21037/atm-22-1266

#### Introduction

Percutaneous coronary intervention (PCI) is the current standard treatment strategy for coronary artery disease (1). PCI techniques have evolved rapidly, from the early plain old balloon angioplasty (POBA) to the later bare-metal stents (BMS), then second- and next-generation drug eluting stents (DES). The problems of elastic retraction, acute occlusion, and restenosis have been greatly reduced with DES (2-5), but late and very late stent thrombosis present new concerns (6,7).

Drug-coated balloons (DCBs) emerged as a therapeutic alternative in recent years (8). DCBs provide antiproliferative drugs that can be rapidly transferred to the vessel wall during DCBs dilation. Intimal proliferative response is avoided without the use of a durable polymer o r metal scaffold. The rate of late lumen loss (LLL) and instent restenosis (ISR) is reduced. Substantial evidence has accumulated over the past years in ISR and de novo large or small coronary lesions (8-10). Very small vessels (VSV; lumen diameter <2 mm) lesions are common in coronary arteries especially in the Asia-Pacific region. However, evidence of the use of DCB in VSV is limited. Due to the anatomical peculiarity and, especially, the lack of devices, the treatment of VSV is still a controversial issue. The aim of this study was to investigate the efficacy and safety of DCB in VSV of the coronary arteries. We present the following article in accordance with the TREND reporting checklist (available at https://atm.amegroups.com/article/ view/10.21037/atm-22-1266/rc).

#### **Methods**

#### Study design and patients

This study was a prospective, open-label, single-arm, multicenter trial conducted between November 2019 to May 2020. The sample size was set as 30. The trial registration number is ChiCTR2200056430 (Chictr.org.cn).

Adult patients with coronary artery disease were recruited from 6 centers (Beijing Anzhen Hospital, Beijing Fuwai Hospital, Beijing Chaoyang Hospital, The First Hospital of Jilin University, West China Hospital, The Affiliated Hospital of Zunyi Medical College) in China. DCB was provided by Hangzhou Revita medical technology company. Patients were included if they had VSV defined as lesion reference vessels  $\leq 2.0$  mm in diameter with a target lesion stenosis  $\geq 70\%$ . Major exclusion criteria were life expectancy of less than 1 year of the study, acute myocardial infarction within 7 days of the study, stroke within 6 months of the study, high risk of bleeding or contraindication to antiplatelet agents, severe congestive heart failure or NYHA(New York Heart Association) cardiac function class III or IV, creatinine clearance <30 mL/min, or total occlusion.

The study was conducted in accordance with the Declaration of Helsinki (as revised in 2013). This study was approved by the Ethics Committee of Beijing Anzhen Hospital, Capital Medical University of China (No. 2018-0311) and other participating hospitals also informed and approved this study. All subjects provided written informed consent.

#### Intervention

All PCI procedures complied with the management principles of the Chinese guidelines of PCI and the DCB management consensus.

Initial and long-term antithrombotic strategies in this study were as follows: aspirin (100 mg) once daily combined with clopidogrel (75 mg) once daily or ticagrelor (90 mg) twice daily for 1–3 months (for patients with stable angina) or 12 months (for patients with acute coronary syndrome). Angiographic follow-up was performed at 9 months postoperatively.

Semi-compliant balloons with a balloon/vessel diameter ratio of 0.8–1.0 were dilated with moderate pressure (8–14 atm). We performed DCB dilation after adequate predilatation and when the lesions satisfied with the following conditions: no or type A or B dissection; Thrombolysis in Myocardial Infarction (TIMI) flow class III; and residual stenosis  $\leq$ 30%. The diameter ratio between DCB and vessel is 0.8–1.0. Balloon inflation time is 30–60 seconds. The DCB worked as drug delivery vehicles and should not be used to relieve stenosis of the lesions. To avoid geographic deficit between the DCB and the target lesion, the length of DCB was 2 mm beyond the diseased segment. The DCB should be delivered to the lesion within 2 minutes.

Baseline information was collected from participants, including demographic information (gender, age), risk factors (angina pectoris, diabetes, hypertension, hyperlipidemia, smoking, alcohol consumption), medical history information (family history of coronary artery disease, history of myocardial infarction, history of PCI, history of coronary artery bypass grafting, and vital organ functions [left ventricular ejection fraction (LVEF), glomerular filtration creatinine].

#### Annals of Translational Medicine, Vol 10, No 8 April 2022

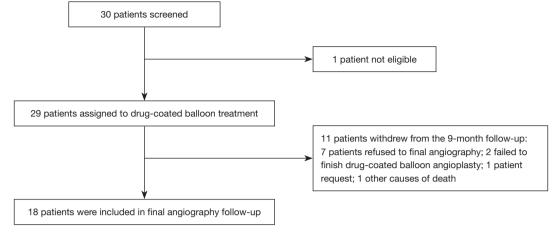

Figure 1 Patients selection flowchart.

#### Endpoint

LLL of the target lesion at the 9-month follow-up was the major clinical effectiveness endpoint. LLL was defined as the difference between the minimum lumen diameter (MLD) after the procedure and at follow-up. Baseline and follow-up quantitative coronary angiography (QCA) data were analyzed at the central laboratory. Procedural success included angiographic and clinical success. Angiographic success represented visual measurement of residual stenosis of the target lesion vessel  $\leq 30\%$  after the procedure. Clinical success meant the absence of target lesion failure (TLF) within 7 days after the procedure. Lumen restenosis meant  $\geq 50\%$  restenosis at the target lesion at follow-up. Other endpoints were major adverse cardiovascular events (MACE) including target lesion revascularization, death (cardiac death and all-cause death), or myocardial infarction at the 9-month follow-up.

#### Statistical analysis

Continuous variables were reported as mean  $\pm$  standard deviation. Categorical variables were reported as frequencies and percentages. The distribution of continuous parameters was tested for normality using the Kolmogorov-Smirnov test. The MLD of the target lesion before and after operation was compared using one-way analysis of variance (ANOVA), and Fisher's least significant difference (LSD) *t*-test was used for two-way comparisons. All statistical analyses were performed at a two-sided significance level of 0.05 with SPSS 19.0 software (SPSS Inc., Chicago, IL, USA).

## **Results**

#### **Baseline characteristics**

A total of 29 patients with a mean age of  $(60.07\pm9.87)$  years were included in this study (*Figure 1*). Among them, 19 cases (65.52%) were male, 14 cases (48.28%) had diabetes, 19 cases (65.52%) had hypertension, 22 cases (75.86%) had hyperlipidemia, and 13 cases (44.83%) had a history of smoking. A history of alcohol consumption was present in 8 cases (27.58%), 2 cases (6.90%) had a family history of previous coronary artery disease, 9 cases (31.03%) had a history of myocardial infarction, 13 cases (44.83%) had a history of PCI, 1 case (3.45%) had a history of CABG, 26 cases (89.66%) had unstable angina, mean glomerular filtration rate (GFR) was (96.63±19.03)%, and mean LVEF was (63.25±8.81)% (*Table 1*).

#### Basic lesion and DCB treatment characteristics

Of the 29 patients, 9 (31.03%) had lesions located in left anterior descending coronary artery (LAD), 15 (51.72%) in LCX, and 5 (17.24%) in right coronary artery (RCA). TIMI flow was  $\geq$  grade II in all cases. The target vessels were all moderately or less calcified. None of the target vessels had stents and restenosis, none had thrombosis, and none had severe tortuosity. Most of the lesions were pre-treated with 1 balloon (89.66%), 2 cases with 2 balloons (6.90%), and 1 case with 3 balloons (3.45%). The mean pre-dilated balloon diameter was (1.67±0.35) mm, the length was (13.48±2.72) mm, and the dilation pressure was (11.21±3.43) atm. During DCB treatment, 1 DCB was used in 28 patients (96.55%), 2 DCB were used in 1 patient (3.45%), and the mean DCB

#### Page 4 of 8

Table 1 Basic characteristics of the study population

Variables DCE	8 (n=29)
Male gender 19 (6	5.52%)
Age, years (mean ± SD) 60.0	7±9.87
Diabetes mellitus 14 (4	8.28%)
Hypertension 19 (6	5.52%)
Hyperlipidemia 22 (7	'5.86%)
Smoking history	
Current smoker 4 (13	3.79%)
Past smoker 9 (3	1.03%)
History of alcohol consumption	
Alcohol consumption 5 (1	7.24%)
Previous alcohol consumption 3 (1)	0.34%)
Family history of coronary artery disease 2 (6	6.90%)
Previous MI 9 (3	1.03%)
Previous PCI 13 (4	4.83%)
Previous CABG 1 (3	3.45%)
Unstable angina 26 (8	9.66%)
GFR (%, mean ± SD) 96.63	3±19.03
LVEF (%, mean ± SD) 63.2	5±8.81

Values are n (%). MI, myocardial infarction; PCI, percutaneous coronary intervention; CABG, coronary artery bypass grafting; GFR, glomerular filtration rate; LVEF, left ventricular ejection fraction; DCB, drug coated balloon.

balloon diameter was  $(1.68\pm0.17)$  mm, the length was  $(18.50\pm4.38)$  mm, the dilation pressure was  $(10.17\pm2.65)$  atm, and the dilation time was  $(57.83\pm7.84)$  seconds. All patients achieved procedural success and were treated with dual antiplatelet therapy and statins (*Table 2*).

#### Clinical and angiographic follow-up and QCA analysis

Eighteen of the enrolled patients completed the 9-month angiographic follow-up. The mean target lesion LLL was  $0.13\pm0.28$  mm, and the MLD of the target vessel immediately post-operation and at follow-up were both significantly larger than pre-operation (P<0.043). One patient (5.56%) underwent revascularization, and no MI or death was reported during follow-up after DCB treatment (*Table 3*).

#### Discussion

PCI with DES remains the primary strategy for treatment of coronary artery disease (1). however, DCB has many advantages, such as uniform drug delivery to the vessel wall, drug release without a polymer, inhibition of negative remodeling, inhibition of proliferation of endothelial cells, reduction of the intensity and duration of antiplatelet therapy, decrease of the incidence of post-procedure bleeding, and that there is no foreign material left in the vessel lumen (8). DCB has the potential to treat ISR and small vessel lesions, but existing research is limited. Based on data from several RCTs and registry studies, Europe had made recommendations for DCB use in PCI (1,11). However, the demographics and disease characteristics of patients in the Asia-Pacific region, where coronary arteries are relatively small and diffuse lesions are more common, differ from those of European patients (12). These characteristics may reflect the high prevalence of diabetes mellitus in the Asia-Pacific region. Small vessels have a worse prognosis than large vessels in terms of ISR because there is less room for intimal hyperplasia after small vessel stenting (13). Long-term restenosis rates remain high in DES. The SPIRIT SV study (14) indicated a target vessel failure (TVF) rate of 10.8% at more than 1-year follow-up after small vessel PCI. Converging data analysis from the SPIRIT and COMPARE studies (15) showed a significantly higher MACE rate in small-vessels than that in large-vessels (10.4% vs. 5.6%; P<0.001). Another notable difference is the higher bleeding risk (especially gastrointestinal bleeding and hemorrhagic stroke) in patients from the Asia-Pacific region in the current antithrombotic therapy (16,17). Therefore, the use of DCB in the Asian population has a greater potential benefit.

As the field rapidly evolves, considerable evidence has been accumulated in the treatment of ISR and *de novo* coronary lesions with DCB. However, there is less evidence in VSV, and this study examined the efficacy and safety of DCB in VSV of the coronary arteries.

Our study showed that the mean target lesion LLL was  $0.13\pm0.28$  mm, and the MLD of the target vessel immediately postoperative and at the 9-month follow-up was significantly larger than the pre-procedure MLD. One patient underwent revascularization, and no MI or death was reported during the follow-up. These results confirmed the safety profile and 9-month efficacy of DCB in VSV. These findings can expand the scope of DCB application,

#### Annals of Translational Medicine, Vol 10, No 8 April 2022

Table 2 Basic lesion characteristics

Table 2 Dasic lesion characteristics	
Variables	N=29
Target lesion	
LAD	31.03 (9/29)
LCX	51.72 (15/29)
RCA	17.24 (5/29)
TIMI flow	
Class 0	0.00 (0/29)
Class I	0.00 (0/29)
Class II	13.79 (4/29)
Class III	86.21 (25/29)
Degree of calcification	
None	79.31 (23/29)
Mild	13.79 (4/29)
Moderate	6.90 (2/29)
Severe	0.00 (0/29)
Previous stented	0.00 (0/29)
ISR	0.00 (0/29)
Thrombus	0.00 (0/29)
Severely tortuous	0.00 (0/29)
Bifurcation	3.45 (1/29)
Number of pre-dilated balloons used	
1	89.66 (26/29)
2	6.90 (2/29)
3	3.45 (1/29)
Pre-dilated balloon information	
Balloon diameter, mm	1.67±0.35
Balloon length, mm	13.48±2.72
Dilation pressure, atm	11.21±3.43
Duration of inflation, s	13.73±18.38
Number of DCB used	
1	96.55 (28/29)
2	3.45 (1/29)
DCB information ( $\overline{x} \pm s$ )	
DCB diameter, mm	1.68±0.17
DCB length, mm	18.50±4.38
Duration of inflation, s	57.83±7.84
DCB dilation pressure, atm	10.17±2.65
Table 2 (continued)	

Table 2 (continued)

Page 5 of 8

Tabl	e 2	(continued)
Tabl	C 2	(communea)

, ,	
Variables	N=29
Angiographic success	100.00 (29/29)
Clinical success	100.00 (29/29)
Procedural success	100.00 (29/29)
Perioperative drug use	
Dual antiplatelet therapy	100.00 (29/29)
Statins	100.00 (29/29)

Values are % (n/N) or mean ± SD. LAD, left anterior descending coronary artery; LCX, left circumflex coronary artery; RCA, right coronary artery; TIMI, Thrombolysis in Myocardial Infarction; ISR, in stent restenosis; DCB, drug coated balloon.

especially in the Asia-Pacific population and those patients with relatively small coronary arteries and more diffuse lesions.

The PICCOLETO study comparing DCB with DES in small vessels showed that the trial did not bring better results due to the use of first generation DCB (18). The subsequently improved BELLO study showed no statistical difference between DCB and DES in terms of TLR, MACE, and restenosis, but the DEB group was superior to the DES group in terms of LLL (19). The PICCOLETO II study included 232 patients from multiple centers, all subjects were randomized to the DCB group (n=118) or DES group (n=114) (20). The results demonstrated that LLL was significantly lower in the DCB group than in the DES group (0.04 vs. 0.17 mm; P<0.03), and there was no statistical difference between the two groups in MACE, MI, and intravascular thrombosis at the 12-month followup. The BASKET-SMALL2 study included the largest population, 758 patients, who were randomized into the DCB group (n=382) or the DES group (n=376) and showed there was no statistical difference between the two groups in MACE, death, MI, TVR, ISR, or major bleeding at a 3-year follow-up (21,22). The results verified the longterm effectiveness and safety of DCB in the small vessels. The RESTORE SVD study was a multicenter study from China in which a total of 230 patients were randomized to the DCB group (n=116) or the DES group (n=114), and the results at the 9-month follow-up showed a significantly lower diameter stenosis rate in the DCB group than in the DES group (24.1 vs. 29.6%; P<0.001), with no statistically significant difference in TVF between the two groups (23). The RESTORE SVD study divided a group of 32 patients

#### Page 6 of 8

Table 3 Outcomes at the 9-month angiographic follow-up

	001 1
Variables	N=18
Pre-procedure QCA	
Reference vessel diameter, mm	1.71±0.27
Minimum lumen diameter, mm	0.31±0.24
Diameter stenosis, %	88.60±6.93
Lesion length, mm	15.52±4.66
Post-procedure QCA	
Minimum lumen diameter, mm	1.19±0.20
Diameter stenosis, %	19.68±9.36
9-month follow-up QCA	
Minimum lumen diameter, mm	1.06±0.31
Late lumen loss, mm	0.13±0.28
Restenosis rate, %	22.22 (4/18)
Clinical outcomes	
Target lesion revascularization	5.56 (1/18)
Myocardial infarction	0.00 (0/18)
Death	0.00 (0/18)
Cardiac death	0.00 (0/18)
All-cause death	0.00 (0/18)
composite endpoint	5.56 (1/18)
Values are $\%$ (n/N) or mean + SC	

Values are % (n/N) or mean  $\pm$  SD. QCA, quantitative coronary angiography.

in the VSV group (2.0 mm  $\leq$  vessel diameter <2.25 mm), with a mean target lesion LLL of  $0.27\pm0.38$  mm; 2 target lesions underwent revascularization, and no death or MI occurred. LLL in this group was higher than that in our study ( $0.13\pm0.28$  mm). One patient (5.56%) underwent revascularization and no death or MI occurred at the 9-month follow-up in our study.

There are some limitations in this study. First, the sample size was small, and the angiographic follow-up rate was low, therefore an effort should be made to enlarge the sample size in the future. Second, DES could not be set as a control group because of stent size and other factors, and a head-to-head comparison needs to be performed in subsequent studies between DCBs. Third, the combination of intracoronary imaging and physiological testing is more promising to verify the effectiveness and safety of treatment with DCBs.

#### Conclusions

The VSV was special, there is no DES of this size, and when severe stenosis occurs, conservative treatment or POBA treatment is preferred. The advent of DCB provides a new idea for such lesions. The effectiveness of DCB compared with POBA or DES has been well documented, but it has been less studied in the VSV lesions included in this study. Findings show that DCB may be a safe and effective treatment for patients with small vessels, especially in Asian populations with a high proportion of diabetes.

#### **Acknowledgments**

*Funding:* This work was supported by the Beijing Lab for Cardiovascular Precision Medicine (PXM2018\_014226\_000013).

#### Footnote

*Reporting Checklist*: The authors have completed the TREND reporting checklist. Available at https://atm. amegroups.com/article/view/10.21037/atm-22-1266/rc

*Data Sharing Statement*: Available at https://atm.amegroups. com/article/view/10.21037/atm-22-1266/dss

*Conflicts of Interest*: All authors have completed the ICMJE uniform disclosure form (available at https://atm. amegroups.com/article/view/10.21037/atm-22-1266/coif). The authors have no conflicts of interest to declare.

*Ethical Statement*: The authors are accountable for all aspects of the work in ensuring that questions related to the accuracy or integrity of any part of the work are appropriately investigated and resolved. This study was conducted in accordance with the Declaration of Helsinki (as revised in 2013) and approved by the Ethical Review Committee of Beijing Anzhen Hospital, Capital Medical University of China (No. 2018-0311) and other participating hospitals also informed and approved this study. All patients were enrolled after receiving detailed explanation of the study protocol, they or their family members had provided written informed consent.

Open Access Statement: This is an Open Access article distributed in accordance with the Creative Commons

#### Annals of Translational Medicine, Vol 10, No 8 April 2022

Attribution-NonCommercial-NoDerivs 4.0 International License (CC BY-NC-ND 4.0), which permits the noncommercial replication and distribution of the article with the strict proviso that no changes or edits are made and the original work is properly cited (including links to both the formal publication through the relevant DOI and the license). See: https://creativecommons.org/licenses/by-nc-nd/4.0/.

## References

- Neumann FJ, Sousa-Uva M, Ahlsson A, et al. 2018 ESC/ EACTS Guidelines on myocardial revascularization. Eur Heart J 2019;40:87-165.
- Grüntzig AR, Senning A, Siegenthaler WE. Nonoperative dilatation of coronary-artery stenosis: percutaneous transluminal coronary angioplasty. N Engl J Med 1979;301:61-8.
- Fischman DL, Leon MB, Baim DS, et al. A randomized comparison of coronary-stent placement and balloon angioplasty in the treatment of coronary artery disease. Stent Restenosis Study Investigators. N Engl J Med 1994;331:496-501.
- Bauters C, Hubert E, Prat A, et al. Predictors of restenosis after coronary stent implantation. J Am Coll Cardiol 1998;31:1291-8.
- Moreno R, Fernández C, Alfonso F, et al. Coronary stenting versus balloon angioplasty in small vessels: a metaanalysis from 11 randomized studies. J Am Coll Cardiol 2004;43:1964-72.
- Cassese S, Byrne RA, Tada T, et al. Incidence and predictors of restenosis after coronary stenting in 10 004 patients with surveillance angiography. Heart 2014;100:153-9.
- Stefanini GG, Byrne RA, Windecker S, et al. State of the art: coronary artery stents - past, present and future. EuroIntervention 2017;13:706-16.
- Her AY, Shin ES, Bang LH, et al. Drug-coated balloon treatment in coronary artery disease: Recommendations from an Asia-Pacific Consensus Group. Cardiol J 2021;28:136-49.
- Sanz Sánchez J, Chiarito M, Cortese B, et al. Drug-Coated balloons vs drug-eluting stents for the treatment of small coronary artery disease: A meta-analysis of randomized trials. Catheter Cardiovasc Interv 2021;98:66-75.
- Lin Y, Sun X, Liu H, et al. Drug-coated balloon versus drug-eluting stent for treating de novo coronary lesions in large vessels: a meta-analysis of clinical trials. Herz 2021;46:269-76.

- Kleber FX, Rittger H, Bonaventura K, et al. Drug-coated balloons for treatment of coronary artery disease: updated recommendations from a consensus group. Clin Res Cardiol 2013;102:785-97.
- Ong PJ, Zeymer U, Waliszewski M, et al. Differences in clinical and angiographic profiles between Asian and Western patients with coronary artery disease: insights from the prospective "real world" paclitaxel-coated balloon registry. Int J Cardiol 2014;175:199-200.
- Akiyama T, Moussa I, Reimers B, et al. Angiographic and clinical outcome following coronary stenting of small vessels: a comparison with coronary stenting of large vessels. J Am Coll Cardiol 1998;32:1610-8.
- Cannon LA, Simon DI, Kereiakes D, et al. The XIENCE nano everolimus eluting coronary stent system for the treatment of small coronary arteries: the SPIRIT Small Vessel trial. Catheter Cardiovasc Interv 2012;80:546-53.
- 15. Claessen BE, Smits PC, Kereiakes DJ, et al. Impact of lesion length and vessel size on clinical outcomes after percutaneous coronary intervention with everolimusversus paclitaxel-eluting stents pooled analysis from the SPIRIT (Clinical Evaluation of the XIENCE V Everolimus Eluting Coronary Stent System) and COMPARE (Second-generation everolimus-eluting and paclitaxel-eluting stents in real-life practice) Randomized Trials. JACC Cardiovasc Interv 2011;4:1209-15.
- 16. Kohsaka S, Kimura T, Goto M, et al. Difference in patient profiles and outcomes in Japanese versus American patients undergoing coronary revascularization (collaborative study by CREDO-Kyoto and the Texas Heart Institute Research Database). Am J Cardiol 2010;105:1698-704.
- Misumida N, Ogunbayo GO, Kim SM, et al. Higher Risk of Bleeding in Asians Presenting With ST-Segment Elevation Myocardial Infarction: Analysis of the National Inpatient Sample Database. Angiology 2018;69:548-54.
- Cortese B, Micheli A, Picchi A, et al. Paclitaxel-coated balloon versus drug-eluting stent during PCI of small coronary vessels, a prospective randomised clinical trial. The PICCOLETO study. Heart 2010;96:1291-6.
- Latib A, Colombo A, Castriota F, et al. A randomized multicenter study comparing a paclitaxel drug-eluting balloon with a paclitaxel-eluting stent in small coronary vessels: the BELLO (Balloon Elution and Late Loss Optimization) study. J Am Coll Cardiol 2012;60:2473-80.
- Cortese B, Di Palma G, Guimaraes MG, et al. Drug-Coated Balloon Versus Drug-Eluting Stent for Small Coronary Vessel Disease: PICCOLETO II Randomized Clinical Trial. JACC Cardiovasc Interv 2020;13:2840-9.

#### Zhang et al. DCBs in VSV

#### Page 8 of 8

- Jeger RV, Farah A, Ohlow MA, et al. Drug-coated balloons for small coronary artery disease (BASKET-SMALL 2): an open-label randomised non-inferiority trial. Lancet 2018;392:849-56.
- 22. Jeger RV, Farah A, Ohlow MA, et al. Long-term efficacy and safety of drug-coated balloons versus drug-eluting stents for small coronary artery disease (BASKET-SMALL

**Cite this article as:** Zhang M, Yong J, Zhou Y, Zhang M, Song X, Qiao S, Wang L, Tong Q, Zhang L, Shi B. Efficacy and safety of drug-coated balloons in the treatment of *de novo* coronary lesions in very small vessels: a prospective, multicenter, single-arm trial. Ann Transl Med 2022;10(8):445. doi: 10.21037/atm-22-1266 2): 3-year follow-up of a randomised, non-inferiority trial. Lancet 2020;396:1504-10.

 Tang Y, Qiao S, Su X, et al. Drug-Coated Balloon Versus Drug-Eluting Stent for Small-Vessel Disease: The RESTORE SVD China Randomized Trial. JACC Cardiovasc Interv 2018;11:2381-92.