# On the Diagnosis of Mycotic Aortic Aneurysms

### Karl Sörelius<sup>1</sup> and Pietro G di Summa<sup>2</sup>

<sup>1</sup>Department of Surgical Sciences, Section of Vascular Surgery, Uppsala University, Uppsala, Sweden. <sup>2</sup>Department of Plastic, Reconstructive, and Hand Surgery, Centre Hospitalier Universitaire Vaudois, Lausanne, Switzerland.

Clinical Medicine Insights: Cardiology Volume 12: 1–8 © The Author(s) 2018 Reprints and permissions: sagepub.co.uk/journalsPermissions.nav DOI: 10.1177/1179546818759678



#### **ABSTRACT**

**OBJECTIVE:** There is striking paucity in consensus on the terminology, definition, and diagnostic criteria of mycotic aortic aneurysms. This literature study aims to elucidate this scientific omission, discuss its consequences, and present a proposition for reporting items on this disease

**METHODS:** A systematic literature review on PubMed and Medline using *mycotic* and *infected aortic aneurysms* between 1850 and 2017 was performed. Articles were assessed according to a protocol regarding terminology, definition, and diagnostic criteria. Case series with less than 5 patients were excluded.

**RESULTS:** A total of 49 articles were included. The most prevalent term was mycotic aortic aneurysm but there was no widely accepted definition. Most modern publications used a diagnostic workup based on a combination on clinical presentation, laboratory results, imaging findings, and intraoperative findings. How these protean variables should be balanced was unclear. A proposition of reporting items was framed and consisted of definition of disease used, basis of diagnostic workup, exclusion criteria, patient characteristics, laboratory and imaging findings, aneurysm anatomy, details on treatment, pre/postoperative antibiotic treatment, and details on follow-up.

**CONCLUSIONS:** This article emphasizes the need to standardize definition, terminology, and diagnostic criteria for mycotic aortic aneurysms and proposes reporting items enhancing comparability between studies.

KEYWORDS: Mycotic, aneurysm, infected, aorta, diagnosis, revised, terminology, criteria, reporting standards

RECEIVED: August 7, 2017. ACCEPTED: January 25, 2018.

TYPE: Original Research

**FUNDING:** The author(s) received no financial support for the research, authorship, and/or publication of this article.

**DECLARATION OF CONFLICTING INTERESTS:** The author(s) declared no potential conflicts of interest with respect to the research, authorship, and/or publication of this article

CORRESPONDING AUTHOR: Karl Sörelius, Department of Surgical Sciences, Section of Vascular Surgery, Uppsala University, Uppsala SE-751 85, Sweden. Email: karlsorelius@hotmail.com

### Introduction

A mycotic aortic aneurysm (MAA), synonymously known as infected aortic aneurysm, is an aortic aneurysm due to infection. Mycotic aortic aneurysm most commonly develops through microbial inoculation of the diseased aortic endothelium during bacteremia.<sup>1,2</sup> Once the microorganism has infected the aortic wall, a fast degradation of the intimal and medial layers may occur, with development of an aneurysm.<sup>3-6</sup> The causative infective agents are predominantly bacteria but rare cases of fungus have been reported. $^{7-9}$  The term "mycotic aneurysm" is thus a misnomer for infection, and imprecise, while implicating a fungal genesis, which is extremely rare. The term mycotic originates from 1885, when Sir William Osler, in his Gulstonian lectures, described a patient with valve vegetations and 4 aortic aneurysms with morphological fungal resemblance.<sup>10</sup> The term has since stuck, probably because of common usage. Osler was, however, not the first to describe the relationship between infective endocarditis and aneurysm development; Koch in 1851, Tufnell in 1853, and Oggle in 1866 were before him, but not for aneurysms involving the aorta. 11-13 Many have argued that a more correct term would be infected aortic aneurysm. 14-16 Throughout the past 130 years, the disease MAA has gone through significant changes; in the days of Osler, most of the aneurysms due to infections were

secondary to syphilitic aortitis engaging the adventitia, with aneurysm formation at necrotic focal points due to obliterative endarteritis,<sup>5,17</sup> or infective endocarditis with septic embolization to the aorta,<sup>5,14</sup> whereas after the 1940s and the introduction of antibiotics, bacteremia in an aged atherosclerotic aorta is the dominant pathogenetic pathway.<sup>18,19</sup>

A plethora of terms such as "mycotic aneurysm", "primary mycotic aneurysm", "suppurative arteritis", "cryptogenic mycotic aneurysm", "SAP (septic aortic pseudoaneurysm)", and "infected aneurysm" have been used<sup>14,20–24</sup> but none with broad acceptance. It is also not uncommon in the literature to mix different infectious conditions involving the aorta, such as graft infection and aorto-enteric fistula together with aortic aneurysms due to infection.<sup>25–27</sup>

There are several problems when studying MAAs such as (a) ill-defined disease, (b) variable terminology indicating fungal genesis, (c) variable or absent diagnostic criteria in the literature, and (d) mixed patient populations with different aortic infections with different natural courses, with various demands on management.

The disease is rare, with an estimated incidence of 0.6% of all aortic aneurysms in Western countries<sup>28,29</sup> and up to 13% in Taiwan.<sup>23</sup> Hence, most existing studies are underpowered and

nonattainable for statistical inference. These problems, (a) to (d), make comparisons between studies unnecessarily challenging and sometimes impossible.

This article aims to elucidate the absence of definition and classification of MAAs, to discuss the consequences of lack of standardization, and to present a suggestion for reporting items to facilitate comparability between studies.

#### Methods

A systematic literature search was performed according to the PRISMA (Preferred Reporting Items for Systematic Reviews and Meta-Analyses) statement on PubMed and Medline between January 1,1850 and January 1,2017. The search terms were *mycotic aortic aneurysm* and *infected aortic aneurysm*. Reference lists were also scrutinized to identify additional papers. The ones discussing or introducing new terminology, definitions, diagnostic criteria, and classification were selected for scrutiny. Case series of at least 5 patients were read in full to analyze the diagnostic workup of the study. Case reports were not included. Graft infection and aortoenteric fistulas were excluded. All selected studies were reviewed according to a predefined protocol regarding terminology, definition, diagnostic criteria, and classification of the disease.

Based on previous definitions, current knowledge on the disease, and present clinical needs, a proposition was framed for reporting items to account for when reporting on the disease.

Meta-analyses were not possible to perform due to the qualitative nature of the study, neither was risk of bias assessment.

### Results

A total of 49 articles were included in the literature analysis, see flowchart in Figure 1. Whether the disease is increasing is unclear, but the number of publications has doubled per decade on mycotic/infected aneurysms between 1982 and 2012.<sup>30</sup>

## Terminology and definitions

Table 1 lists different terms being used throughout history with accompanying definitions, diagnostic criteria, or significations attributed to aortic aneurysms caused by infection. The terms infective vasculitis and endovascular infection have mainly been used in the context of intracranial aneurysms due to infection. Since the 1980s, the most prevalent terms have been *mycotic* and *infected* aortic aneurysms. The most common definition was not evaluable due to too much diversity.

### Pathophysiology and subclassifications

It has been recognized that MAAs might arise from different causes, see Table 2.1-6,9 The table is a modified version of Wilson et al<sup>36</sup> from 1978. In addition to the Wilson classification, one more group has been added, ie, HIV-related aneurysms. These aneurysms are seen in young patients with advance-stage HIV infection, median age of 30 years with multiple aneurysms throughout the arterial system, and so far they

have only been reported from the province of KwaZulu-Natal in the Republic of South Africa. The precise pathogenesis is unclear but there is to date no evidence of direct viral action leading to arterial wall destruction. However, viral infection cannot be excluded as the pathogenetic pathway.

### Diagnosis

Different criteria for aneurysms due to infection have been in use (Table 1). In the past 15 years, the diagnosis MAA has been based on a various combination of the following 4 criteria: (1) clinical presentation (pain, fever, concomitant infection, elderly patient with cardiovascular disease, and/or immunosuppressive state); (2) laboratory findings (raised inflammatory parameters including C-reactive protein [CRP], leukocytosis, and positive culture); (3) radiological findings on computed tomography (CT) or magnetic resonance imaging (saccular, eccentric, or multilobular aneurysm, periaortic mass, periaortic gas, and rapid aortic expansion) (Figure 2); and (4) intraoperative findings. One of the criteria is solely not sufficient for the diagnosis. However, there is no algorithm for making the diagnosis. Whether a positive blood culture is a prerequisite for the diagnosis or not is a point of disagreement. 24,55-57,61 Argument for positive culture being requisite, either in blood or tissue, is that it is the only way to certify an infectious pathophysiologic mechanism. Arguments against a positive culture being requisite are that it is known that these aneurysms yield a positive blood or tissue culture in only approximately 50% to 75% of the cases, even if harvested from the aneurysm sac with evident infection intraoperatively. This could be explained by difficulties in obtaining anaerobic cultures or initial broad-spectrum antibiotic therapy. 43,62,63 Also, if treated endovascularly, a tissue culture may not be obtained.<sup>24</sup> Older studies have demonstrated that routine culture of abdominal aortic aneurysm wall during surgery of clinically noninfected patients may be positive in 14% to 37%, which adds further complexity to this issue.<sup>64–66</sup> The value of positron emission tomography (PET) and granulocyte scintigraphy has not been evaluated properly but could probably aid in diagnostics in uncertain cases.

Most authors make clear distinction between an aneurysm due to infection and aorto-enteric fistulas and graft infections.

### Proposition for reporting items

To facilitate comparisons between studies on MAA the following 10 essentials would preferably be accounted for:

- 1. Definition of disease and basis of diagnostic workup;
- 2. Exclusion criteria;
- 3. Patient characteristics (medical history: eg, cardiopulmonary disease, immunosuppressive states, or medication; data on presentation: symptoms, concurrent infection);
- 4. Laboratory results (inflammatory markers: CRP, levels of leukocytes, cultures from blood/tissues, results of polymerase chain reaction for bacteria identification);

Sörelius and Di Summa

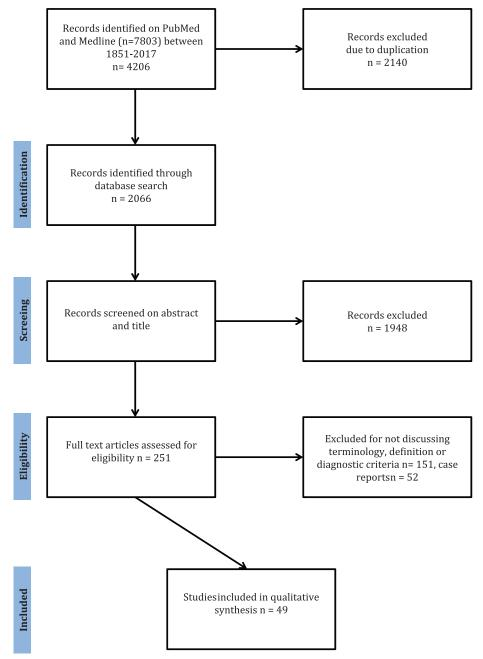

Figure 1. PRISMA (Preferred Reporting Items for Systematic Reviews and Meta-Analyses) Consort flow diagram.

- Imaging findings and imaging modality (saccular or multilobular aneurysm, rapid expansion, periaortic gas formation within the aneurysm thrombus, periaortic soft tissue mass);
- 6. Aneurysm anatomy (level of aorta engaged);
- 7. Details on treatment (open repair; in situ bypass or extraanatomic bypass and graft material: endovascular aortic repair; type of stent graft, hybrid procedure);
- 8. Preoperative antibiotic treatment time;
- 9. Postoperative treatment time (intravenous and oral);
- 10.Follow-up (time, symptoms, lab results, imaging modality, outcome, bacteriology in case of infection-related complication, reoperation—why, when, how, and result thereof).

#### Discussion

What is unclearly said, is unclearly thought

Esaias Tegnér, 1782-1846, member of the Swedish academy and professor in Greek.

Mycotic aortic aneurysms are extremely rare, making the disease difficult to study and statistical analyses problematic. Meanwhile, its management is very demanding and carries high mortality. <sup>28,29,67</sup> It is obvious that the terminology, definition, and diagnostic criteria of MAA are confusing. This confusion complicates comparisons between case series when this is necessary because collecting cases of MAA is a major undertaking and evidence-based treatment is lacking. An explicit definition with coherent terminology and

 Table 1. Account of the plethora of terminologies, definitions, diagnostic criteria, and significance attributed to aortic aneurysms due to infection.

AUTHOR (YEAR OF	TERMINOLOGY	DEFINITION (D), DIAGNOSTIC CRITERIA (DC), SIGNIFICATION, OR	
PUBLICATION)		UNDERSTANDING OF THE DISEASE	
Oggle (1866) <sup>13</sup>	_	Proposing relationship between aneurysms and endocarditis	
Osler (1885) <sup>10</sup>	Mycotic aneurysm	Aneurysm associated with infective endocarditis	
Eppinger (1887) <sup>31</sup>	Embolomycotic	Infectious and embolic etiology of aneurysm	
Wiesel (1906) <sup>32</sup>	_	Not all aneurysms due to infection are related to endocarditis, but to infection in general	
Lewis (1909) <sup>33</sup>	Embolomycotic aneurysm	D: Causes of aneurysm due to infection were not solely endocarditis but also trauma and other infection	
Stengel (1923) <sup>3</sup>	Mycotic (bacterial) aneurysms	Mycotic aneurysms may arise without endocarditis, and cultures are difficult to determine	
Crane (1937 <sup>20</sup>	Primary multiocular mycotic aneurysm of the aorta	D: Lesion developed in the aortic wall without associated intravascular focus, no intra/extravascular inflammation or endocarditis	
Barker (1954 <sup>34</sup>	Mycotic aneurysm	Recommending prompt surgery	
Parkhurst (1955) <sup>5</sup>	Mycotic (bacterial) aneurysm of the aorta	Preexisting disease of the aorta favors establishment of infection	
Sommerville (1959) <sup>1</sup>	Infected arteriosclerotic aortic aneurysm	Preexisting aneurysms may be secondarily infected	
Blum (1962) <sup>21</sup>	Cryptogenic mycotic aneurysm	Bacteria invading the endothelium at the site of atherosclerotic disease	
Sower (1962) <sup>35</sup>	Suppurative arteritis	_	
Bennett (1967) <sup>4</sup>	Bacterial infection of aortic aneurysm	_	
Jarrett (1975)14	Infected aortic aneurysm	Objecting the term mycotic since indicating a fungal genesis	
Patel (1977) <sup>22</sup>	Mycotic aneurysm	Switch of terminology. D: New classification; consider preexisting arterial status and source of infection, excluding infected preexisting aneurysms, intracranial aneurysms and infected prostheses	
Wilson (1978) <sup>36</sup>	Spontaneous arterial infections	D: Classification and subgroups: mycotic aneurysms, infected aneurysms, microbial arteritis, traumatic infected pseudoaneurysm	
Davies (1978) <sup>37</sup>	Cryptic mycotic abdominal aneurysm	DC: Combination of fever, pulsatile mass and aortography	
Johansen (1983) <sup>38</sup>	Mycotic aortic aneurysm	Recognizing a substantial part of patients suffer from immune suppression	
Oz (1989) <sup>39</sup>	Bacterial aortitis	Emphasizes that aortas of normal diameter may be infected	
Chan (1989) <sup>40</sup>	Mycotic aneurysm of the aorta	Naturally occurring aortic aneurysms that result from or are secondarily infected by bacteria arising in a distant site of infection	
Reddy (1991) <sup>18</sup>	Infected aortoiliac aneurysm	D: Retaining the Wilson classification, and adding a subgroup of aortic infection due to contiguous spread from adjacent organ	
Fichelle (1993) <sup>a,41</sup>	Infected aortic aneurysm	D: Subclassification: postembolic aneurysms, infective aortitis, infected atherosclerotic aneurysms. Including aortic fistulas	
Sessa (1997) <sup>a,16</sup>	Infected aneurysm	D: A lesion of the arterial wall due to bacterial contamination	
Nair (2000) <sup>42</sup>	HIV-related aneurysms	Description of multiple aneurysms in young patients with advanced HIV infection	
Müller (2001) <sup>43</sup>	Mycotic aneurysm	DC: Positive culture (aneurysm wall/content/surrounding tissue) and signs of infection. If negative culture, aneurysm is mycotic only if (1) intraoperatively typical aspects, (2) clinical signs of infection, and (3) treated with antibiotics before surgery	
Ihaya (2001) <sup>44</sup>	Infectious aortic aneurysm	_	

Sörelius and Di Summa 5

Table 1. (Continued)

AUTHOR (YEAR OF PUBLICATION)	TERMINOLOGY	DEFINITION (D), DIAGNOSTIC CRITERIA (DC), SIGNIFICATION, OR UNDERSTANDING OF THE DISEASE		
Oderich (2001) <sup>45</sup>	Infected aortic aneurysm and primary aortic infection	DC: Combination of operative findings, clinical infection, and positive aneurysm culture		
Luo (2003) <sup>23</sup>	Septic aortic pseudoaneurysm	D: Aortic pseudoaneurysm caused by infection with or without bacteremia, excluding fusiform aneurysms		
Jones (2004) <sup>a,25</sup>	Mycotic aortic aneurysm and infected false aneurysm	No definition. Including aorta-bronchial, aorto-esophageal and aorto- cutaneous fistulas, which had previous thoracic aortic grafts		
Kyriakides (2004) <sup>a,46</sup>	Mycotic aortic aneurysm/primarily infected aortic aneurysm	Unclear definition, however excluding prosthetic graft infections, arterial infection secondary to trauma and aneurysms with positive routine culture		
Hsu (2004) <sup>47</sup>	Primary infected aortic aneurysm	DC: Combination of clinical signs of infection, imaging findings on CT or MR, aortic aneurysm >3 cm, and positive culture		
Kuniyoshi (2005) <sup>a,48</sup>	Mycotic aortic aneurysm	DC: Aneurysm morphology or intraoperative findings		
Chen (2005) <sup>a,49</sup>	Mycotic aortic aneurysm	DC: Positive culture from the aneurysm wall or pus surrounding the aneurysm if negative culture from the aneurysm		
Tiesenhausen (2007) <sup>50</sup>	Mycotic aortic pseudoaneurysm	DC: Clinical picture of infection, positive blood culture, aortic imaging		
Razavi (2008) <sup>a,51</sup>	Mycotic aneurysm	Unclear definition and diagnostic criteria		
Hsu (2008) <sup>52</sup>	Infected aortic aneurysm	DC: Combination of clinical signs of infection, imaging findings on CT or MR, aortic aneurysm >3 cm, and positive culture		
Clough (2009) <sup>a,53</sup>	Mycotic aortic aneurysm	D: All aneurysms of infective etiology		
Sörelius (2009) <sup>24</sup>	Mycotic aortic aneurysm	DC: Combination of clinical signs of infection, hematologic tests and culture, and imaging. Positive culture not requisite.		
Dubois (2010) <sup>54</sup>	Mycotic aortic aneurysm	DC: Combination of clinical signs, imaging, intraoperative findings, positive aneurysm culture. Recent infection was also taken into account if negative culture		
Kan (2010) <sup>55</sup>	Mycotic aortic aneurysm	DC: Combination of clinical course with infectious signs, positive blood or tissue culture and aortic imaging		
Hsu (2011) <sup>56</sup>	Infected aortic aneurysm	DC: Combination of clinical signs of infection, imaging findings on CT or MR, aortic aneurysm >3 cm, and positive culture		
Kan (2011) <sup>57</sup>	Infected aortic aneurysm	Author switching terminology, but retaining diagnostic criteria: combining clinical course with infectious signs, positive blood or tissue culture, and aortic imaging		
Yu (2011) <sup>58</sup>	Mycotic aortic aneurysm	DC: Combination of clinical signs of infection, characteristic imaging, and intraoperative inflammation or purulence		
Bisdas (2011) <sup>15</sup>	Infected aneurysm	Supporting the Wilson classification, and arguing for a change of terminology		
Sedivy (2012) <sup>59</sup>	Infected aortic aneurysm	Definition according to Wilson, diagnostic criteria unclear but excluding graft infections and fistulas, and positive culture is not a requisite		
Uchida (2012) <sup>60</sup>	Mycotic aortic aneurysm	DC: Combination of clinical, imaging and pathological evidence		
Lin (2014) <sup>8</sup>	Primary infected aortic aneurysm	DC: Combination of clinical signs of infection, imaging findings on CT or MR, aortic aneurysm >3 cm, and positive culture		
Sörelius (2014) <sup>61</sup>	Mycotic aortic aneurysm	DC: Combination of clinical signs of infection, hematologic tests and culture, and imaging. Positive culture not requisite		
Sörelius (2016) <sup>29</sup>	Mycotic aortic aneurysm	DC: Combination of clinical signs of infection, hematologic tests and culture, and imaging. Positive culture not requisite		

diagnostic criteria needs to be settled. It is a fundamental process to standardize everything from definition, terminology, and methodology within science, and the discipline of vascular surgery should be of no exception. This would

facilitate research, elevate the level of knowledge, make comparative analyses simpler, and enable development of treatment guidelines. Many authors prefer the term mycotic because of common usage, but if retained, it should be made

	MYCOTIC ANEURYSM	INFECTED ANEURYSM	MICROBIAL ARTERITIS	TRAUMATIC INFECTED PSEUDOANEURYSM	HIV-RELATED ANEURYSMª
Etiology	Endocarditis	Bacteremia	Bacteremia	Trauma/punction	HIV
Sex	F>M	M	М	M or F	М
Age	30-50	More than 50	More than 50	Less than 30	Around 30
Incidence	Rare	Unusual	Common	Common	Unusual
Location	Any vessel	Distal aorta	Aortoiliac	Femoral, carotid	Any vessel
Number	Multiple	Single	Single	Multiple	Multiple
Bacteriology	Gram-positive cocci	Staphylococcus aureus, Escherichia coli	Salmonella sp.	Polymicrobial	

Table 2. Amended classification of aortic aneurysms caused by infection according to Wilson et al,36 "Spontaneous arterial infections."

The last column "HIV-related aneurysm" was added by the authors of this article.

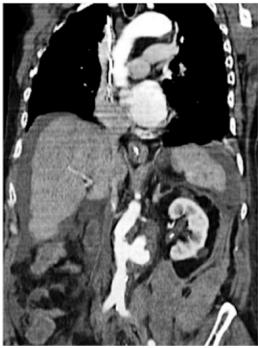

Figure 2. A mycotic abdominal aortic aneurysm.

explicit what the term alludes. Or, if both infected and mycotic could be used synonymously, that should be made

It is important to distinguish MAAs from secondary aortic infections, such as graft infections, secondary aorto-enteric fistulas, and also inflammatory aneurysms, IgG4-related inflammatory aneurysms, and penetrating aortic ulcers because of differences in natural history and demand on management.<sup>2,8,28,29,68,69</sup> A consensus document would be welcome as both the Society for Vascular Surgery (SVS) and the European Society for Vascular Surgery (ESVS) lack guidelines in treatment of MAAs. There is also a demand on evidence-based treatment guidelines because there are indications that the incidence of MAA is increasing. 30,61

However, there may be many challenges defining MAAs, for example, the morphological characteristics of the aneurysm will probably matter. Most MAAs are saccular, but what is a saccular aneurysm? There is no distinct definition of saccular aneurysm either; should the diameter matter, and how should it be measured?

The same work remains for graft infections and aortoenteric fistulas. The work by the MAGIC group is an important, encouraging step in the right direction, where a diagnostic algorithm was constructed for aortic graft infection by a multidisciplinary panel of experts.<sup>70</sup> Until similar work is done for MAAs, this paper might stimulate the classification process, making comparisons between studies more standardized.

To date, there is not *one* meta-analysis on this disease, and the explanation is part the rarity of the disease, and part that the reporting is too disparate making comprehensible meta-analysis impossible. The purpose of presenting a suggestion for reporting items is to facilitate comparisons between studies in the future.

However, a consensus document to settle these issues is warranted. Such document would desirably also contain reporting standards, as the ones proposed in this article were a mere synthesis of obvious divergent reporting, or lack thereof in the literature. Until then, the diagnostic syndromic algorithms used by the teams in Taipei, Taiwan, and Uppsala, Sweden, will have to suffice, where a combination of clinical, laboratory and imaging findings compose the basis for the diagnostic workup.8,29

#### **Conclusions**

This article puts an emphasis on the need to standardize definition, terminology, and diagnostic criteria for MAAs and proposes reporting items enhancing comparability between studies.

# **Author Contributions**

Conception and design: KS, PGdS; Analysis and interpretation: KS, PGdS; Data collection: KS; Writing the article: KS, Sörelius and Di Summa

PGdS; Critical revision of the article: KS, PGdS; Final approval of the article: KS, PGdS; Overall responsibility: KS.

#### REFERENCES

- Sommerville RL, Allen EV, Edwards JE. Bland and infected arteriosclerotic abdominal aortic aneurysms: a clinicopathologic study. *Medicine (Baltimore)*. 1959;38:207–221.
- Soravia-Dunand VA, Loo VG, Salit IE. Aortitis due to salmonella: report of 10
  cases and comprehensive review of the literature. Clin Infect Dis. 1999;29:
  862–868
- Stengel A, Wolferth CC. Mycotic (bacterial) aneurysms of intravascular origin. *Arch Intern Med.* 1923:31:527–554.
- Bennett DE. Primary mycotic aneurysms of the aorta: report of case and review of the literature. Arch Surg. 1967;94:758–765.
- Parkhurst GF, Dekcer JP. Bacterial aortitis and mycotic aneurysm of the aorta: a report of twelve cases. Am J Pathol. 1955;31:821–835.
- Miller DV, Oderich GS, Aubry MC, Panneton JM, Edwards WD. Surgical pathology of infected aneurysms of the descending thoracic and abdominal aorta: clinicopathologic correlations in 29 cases (1976 to 1999) *Hum Pathol*. 2004;35:1112–1120.
- 7. Johansen K, Devin J. Mycotic aortic aneurysm. Arch Surg. 1983;118:583-588.
- Lin CH, Hsu RB. Primary infected aortic aneurysms: clinical presentation, pathogen, and outcome. Acta Cardiol Sin. 2014;30:514–521.
- Parameswaran V. Multiple mycotic aneurysms with a rare fungus, Aspergillus niger: a complex case report. J Vasc Nurs. 2008;26:22–26.
- Osler W. The gulstonian lectures, on malignant endocarditis. BMJ. 1885;1:467–470.
- Koch L. Ueber aneurysma der arteriae mesenterichae superioris [dissertation]. Erlangen, Germany; 1851.
- Tufnell J. The incidence of vegetations on the valves of the heart in the production of secondary arterial disease. J Med Sci. 1853;15:371.
- 13. Oggle S. Med. Times Gax. 1866;1:196.
- Jarrett FR, Darling C, Mundth ED, Austen WG. Experience with infected aneurysms of the abdominal aorta. Arch Surg. 1975;110:1281–1286.
- Bisdas T, Teebken OE. Mycotic or infected aneurysm? time to change the term. Eur J Vasc Endovasc Surg. 2011;41:517.
- Sessa C, Farrah I, Voirin L, Magne J-L, Brion J-P, Guidicelli H. Infected aneurysms of the infrarenal aorta: diagnostic criteria and therapeutic strategy. *Ann Vasc Surg.* 1997;11:453–463.
- Jackman JD, Radolf JD Jr. Cardiovascular syphilis. Am J Med. 1989;87:425–433.
- Reddy DJ, Shepard AD, Evans JR, Wright DJ, Smith RF, Ernst CB. Management of infected aortoiliac aneurysms. Arch Surg. 1991;126:873–879.
- Brown SL, Busuttil RW, Baker JD, Machleder HI, Moore WS, Barker WF. Bacteriologic and surgical determinants of survival in patients with mycotic aneurysms. J Vasc Surg. 1984;1:541–547.
- Crane A. Primary multilocular mycotic aneurysm of the aorta. Arch Pathol. 1937;24:634–641.
- Blum L, Keefer EB. Cryptogenic mycotic aneurysm. Ann Surg. 1962;155: 398–405.
- 398–405.Patel S, Johnston KW. Classification and management of mycotic aneurysms.
- Surg Gynecol Obstet. 1997;144:691–694.
  23. Luo CY, Ko WC, Lee HC, Yang YJ. Relapsing melioidosis as cause of iliac mycotic aneurysm: an indigenous case in Taiwan. J Vasc Surg. 2003;37: 992–995
- Sörelius K, Mani K, Björck M, Nyman R, Wanhainen A. Endovascular repair of mycotic aortic aneurysms. J Vasc Surg. 2009;50:269–274.
- Jones KG, Bell RE, Sabharwal M, Aukett J, Reidy F, Taylor PR. Treatment of mycotic aortic aneurysms with endoluminal grafts. Eur J Vasc Endovasc Surg. 2005;29:139–144.
- Lesèche GY, Castier MD, Peti P, et al. Long-term results of cryopreserved arterial allograft reconstruction in infected prosthetic grafts and mycotic aneurysms of the abdmoninal aorta. J Vasc Surg. 2001;34:616–622.
- Teebken OE, Pichlmaier MA, Brand S, Haverich A. Cryopreserved arterial allografts for in situ reconstructions of infected arterial vessels. Eur J Vasc Endovasc Surg. 2004;27:597–602.
- Bandyk DF. Vascular infections. In: Greenfield LJ, ed. Surgery: Scientific Principles and Practice. 1st ed. Philadelphia, PA: J. B. Lippincott; 1993:1568–1579.
- Sörelius K, Wanhainen A, Furebring M, Björck M, Gillgren P, Mani K; Swedish Collaborator Group for Mycotic Abdominal Aortic Aneurysms. Nationwide study on the treatment of mycotic abdominal aortic aneurysms comparing open and endovascular repair. *Circulation*. 2016;134:1828–1832.
- Kato T. Infected aneurysm and inflammatory aorta: diagnosis and management.
   In: Aronow WS ed. Artery Bypass. London, England: In Tech; 2013.

31. Eppinger H. Pathogenesis (histogenesis undaetologie) der aneurysman ein schleisslich des aneurysma equi verminosum. *Arch Klin Vhir.* 1887;35:404.

7

- Wiesel J. Die erkrankungen arterieller getasse im verlauf akuter infectionen: II, ztschr. Heilk. 1906:7:262.
- 33. Lewis D, Schrager VL. Embolomycotic aneurisms. JAMA. 1909;53:1808–1814.
- 34. Barker WF. Mycotic aneurysms. Ann Surg. 1954;139:84-89.
- Sower ND, Whelan TJ Jr. Suppurative arteritis due to salmonella. Surgery. 1962;52:851–859.
- Wilson SE, Van Wagenen P, Passaro E Jr. Arterial infection. Curr Probl Surg. 1978;15:1–89.
- Davies OG Jr, Thorburn JD, Powell P. Cryptic mycotic abdominal aortic aneurysms: diagnosis and management. Am J Surg. 1978;136:96–101.
- Johansen K, Devin J. Mycotic aortic aneurysms: a reappraisal. Arch Surg. 1983:118:583-588.
- Oz MC, McNicholas KW, Serra AJ, Spagna PM, Lemole GM. Review of salmonella mycotic aneurysms of the thoracic aorta. *J Cardiovasc Surg (Torino)*. 1989;30:99–103.
- Chan FY, Crawford ES, Coselli JS, Safi HJ, Williams TW Jr. In situ prosthetic graft replacement for mycotic aneurysm of the aorta. *Ann Thorac Surg*. 1989;47:193–203.
- 41. Fichelle JM, Tabet G, Cormier P, et al. Infected infrarenal aortic aneurysms: when is in situ reconstruction safe? *J Vasc Surg.* 1993;17:635–645.
- Nair R, Robbs JV, Naidoo NG, Woolgar J. Clinical profile of HIV-related aneurysms. Eur J Vasc Endovasc Surg. 2000;20:235–240.
- 43. Muller BT, Wegener OR, Grabitz K, Pillny M, Thomas L, Sandmann W. Mycotic aneurysms of the thoracic and abdominal aorta and iliac arteries: experience with anatomic and extra-anatomic repair in 33 cases. *J Vasc Surg.* 2001;33:106–113.
- Ihaya A, Chiba Y, Morioka K, Uesaka T. Surgical outcome of infectious aneurysm of the abdominal aorta with or without SIRS. *Cardiovase Surg.* 2001;9:436–440.
- Oderich GS, Panneton JM, Bower TC, et al. Infected aortic aneurysms: aggressive presentation, complicated early outcome, but durable results. J Vasc Surg. 2001;34:900–908.
- Kyriakides C, Kan Y, Kerle M, Cheshire NJ, Mansfield AO, Wolfe JH. 11-year experience with anatomical and extra-anatomical repair of mycotic aortic aneurysms. *Eur J Vasc Endovasc Surg*. 2004;27:585–589.
- Hsu RB, Chen RJ, Wang SS, Chu SH. Infected aortic aneurysms: clinical outcome and risk factor analysis. J Vasc Surg. 2004;40:30–35.
- 48. Kuniyoshi Y, Koja K, Miyagi K, Uezu T, Yamashiro S, Arakaki K. Graft for mycotic thoracic aortic aneurysm: omental wrapping to prevent infection. *Asian Cardiovasc Thorac Ann.* 2005;13:11–16.
- Chen IM, Chang HH, Hsu CP, Lai ST, Shih CC. Ten-year experience with surgical repair of mycotic aortic aneurysms. J Chin Med Assoc. 2005;68: 265-271.
- Tiesenhausen K, Hessinger M, Tomka M, Portugalier H, Swandize S, Oberwalder P. Endovascular treatment of mycotic aortic pseudoaneurysms with Stent-Grafts. Cardiovasc Intervent Radiol. 2007;31:509–513.
- Razavi MK, Razavi MD. Stent-graft treatment of mycotic aneurysms: a review of the current literature. J Vasc Interv Radiol. 2008;19:S51–S56.
- Hsu RB, Lin FY. Infected aneurysm of the thoracic aorta. J Vasc Surg. 2008;47:270-276.
- Clough RE, Black SA, Lyons OT, et al. Is endovascular repair of mycotic aortic aneurysms a durable treatment option? Eur J Vasc Endovasc Surg. 2009;37: 407–412.
- Dubois M, Daenens K, Houthoofd S, Peetermans WE, Fourneau I. Treatment of mycotic aneurysms with involvement of the abdominal aorta: single-centre experience in 44 consecutive cases. Eur J Vasc Endovasc Surg. 2010;40:450–456.
- Kan CD, Lee HL, Luo CY, Yang YJ. The efficacy of aortic stent grafts in the management of mycotic abdominal aortic aneurysm-institute case management with systemic literature comparison. *Ann Vasc Surg*. 2010;24:433–440.
- Hsu RB, Chang CI, Chan CY, Wu IH. Infected aneurysms of the suprarenal abdominal aorta. J Vasc Surg. 2011;54:972–978.
- 57. Kan CD, Yen H, Kan CB, Yang Y. The feasibility of endovascular aortic repair strategy in treating infected aortic aneurysms. *J Vasc Surg*. 2012;55:55-60.
  58. Yu SY, Hsieh CH, Ko PJ, Huang YK, Chu JJ, Lee CH. Surgical outcome for
- mycotic aortic and iliac aneurysm. World J Surg. 2011;35:1671–1678.
- Sedivy P, Spacek M, El Samman K, et al. Endovascular treatment of infected aortic aneurysms. Eur J Vasc Endovasc Surg. 2012;44:385–394.
- Uchida N, Katayama A, Tamura K, Miwa S, Masatsugu K, Sueda T. In situ replacement for mycotic aneurysms on the thoracic and abdominal aorta using rifampicin-bonded grafting and omental pedicle grafting. *Ann Thorac Surg*. 2012;93:438–442.
- 61. Sörelius K, Mani K, Björck M, et al. Endovascular treatment of mycotic aortic aneurysms: a European multicentre study. *Circulation*. 2014;130: 2136–2142.

- 62. AbdelAzim TA. Infected aortic aneurysms. *Acta Chir Belg.* 2005;105:482–486.
- Fillmore AJ, Valentine RJ. Surgical mortality in patients with infected aortic aneurysms. J Am Coll Surg. 2003;196:435–441.
- Eriksson I, Forsberg O, Lundqvist B, Schwan A. Significant of positive bacterial cultures from aortic aneurysms. *Acta Chir Scand.* 1983;149:33–35.
- 65. Farkas JC, Fichelle JM, Laurian C, et al. Long-term follow-up of positive cultures in 500 abdominal aortic aneurysms. *Arch Surg.* 1993;128:284–288.
- Fourneau I, Nevelsteen A, Lacroix H, Suy R. Microbiological monitoring of aortic aneurysm sac contents during abdominal aneurysmectomy: results in 176 patients and review of the literature. *Acta Chir Belg.* 1996;96:119–122.
- Reddy DJ, Shepard AD, Evans JR, Wright DJ, Smith RF, Ernst CB. Management of infected aortoiliac aneurysms. Arch Surg. 1991;126:873–879.
- 68. Gornik HL, Creager MA. Aortitis. Circulation. 2008;117:3039–3051.
- Kakkos SK, Bicknell CD, Tsolakis IA, Bergqvist D; Hellenic Group on Aortic Surgery. Editor's choice—Management of secondary aorto-enteric and other abdominal aorto-enteric fistulas: a review and pooled data analysis. Eur J Vasc Endovasc Surg. 2016;52:770–786.
- Lyons OTA, Baguneid M, Barwick TD, et al. Diagnosis of aortic graft infection: a case definition by management of aortic graft infection collaboration (MAGIC). Eur J Vasc Endovasc Surg. 2016;52:758–763.