

RESEARCH

Open Access

The value of metabolic imaging to predict tumour response after chemoradiation in locally advanced rectal cancer

Pablo Palma^{1*}, Raquel Conde-Muñoz¹, Antonio Rodríguez-Fernández², Inmaculada Segura-Jiménez¹, Rocío Sánchez-Sánchez², Javier Martín-Cano¹, Manuel Gómez-Río², José A Ferrón¹, José M Llamas-Elvira²

Abstract

Background: We aim to investigate the possibility of using 18F-positron emission tomography/computer tomography (PET-CT) to predict the histopathologic response in locally advanced rectal cancer (LARC) treated with preoperative chemoradiation (CRT).

Methods: The study included 50 patients with LARC treated with preoperative CRT. All patients were evaluated by PET-CT before and after CRT, and results were compared to histopathologic response quantified by tumour regression grade (patients with TRG 1-2 being defined as responders and patients with grade 3-5 as non-responders). Furthermore, the predictive value of metabolic imaging for pathologic complete response (ypCR) was investigated.

Results: Responders and non-responders showed statistically significant differences according to Mandard's criteria for maximum standardized uptake value (SUV_{max}) before and after CRT with a specificity of 76,6% and a positive predictive value of 66,7%. Furthermore, SUV_{max} values after CRT were able to differentiate patients with ypCR with a sensitivity of 63% and a specificity of 74,4% (positive predictive value 41,2% and negative predictive value 87,9%); This rather low sensitivity and specificity determined that PET-CT was only able to distinguish 7 cases of ypCR from a total of 11 patients.

Conclusions: We conclude that 18-F PET-CT performed five to seven weeks after the end of CRT can visualise functional tumour response in LARC. In contrast, metabolic imaging with 18-F PET-CT is not able to predict patients with ypCR accurately.

Background

Over the past decade neoadjuvant chemo-radiotherapy (CRT) has been increasingly employed in the treatment of locally advanced rectal cancer (LARC). Clinical trials have shown a reduction in tumour size and stage, as well as a significant reduced risk of local recurrence. Tumour responses to CRT, however, vary considerably. While pathological complete response is noted in up to 30 percent of patients who undergo preoperative CRT and evidence suggests that complete response is associated with better oncologic outcomes, serious side

effects and even no response - after weeks of treatment - is observed in the remaining amount of patients [1].

The surgical approach largely depends on a valid assessment of the preoperative extent of the tumour, particularly for distally located tumours or those that have been assessed as being nonresectable during primary staging. Regarding the further treatment, some institutions raised the question whether radical surgery should be necessary for patients with clinical complete response to CRT [2,3]. Therefore, for the clinical practice, radiological prediction of the histopathological tumour response is quite attractive because it could enable response-guided modifications of the treatment protocol. Clinical assessment after CRT is known to be quite poor and conventional imaging modalities cannot

* Correspondence: pablopalma@andaluciajunta.es

¹Division of Colon & Rectal Surgery - Department of Surgery, HUVN Granada - Spain

Full list of author information is available at the end of the article

distinguish fibrosis or scar from viable tumour cells in residual masses [4].

As a result, great demands are placed on imaging modalities that provide a combination of metabolic and morphologic information. Incorporation of 2-deoxy-2-[18F]fluoro-D-glucose (18-FDG) positron emission tomography (PET) scans in the management of patients with cancer has increased with the introduction of this modality into clinical practice [5].

After our preliminary experience with this technique dealing with staging of colorectal cancer [6], in the current prospective study we aim to specifically determine whether PET-CT scans could predict histopathological response in patients with LARC after treatment with preoperative CRT.

Methods

Patients characteristics

A cohort of 50 patients diagnosed with nonmetastasized LARC was included in this study (UICC Stage II and III). Preoperative TN staging was evaluated with magnetic resonance scan (MRI) and endorectal ultrasound (US). All patients received neoadjuvant radiotherapy (28 fractions of 1.8 Gy, 5 fractions/week) with concomitant chemotherapy (capecitabine, 825 mg/m², twice daily alone or in combination with oxaliplatin 50 mg/m² once weekly), followed by surgery 8 weeks after completion of CRT. All patients underwent sequential FDG-PET-CT imaging at two different time points: once prior to neoadjuvant therapy and once just prior to surgery (Figure 1 and 2).

PET-CT imaging and processing

All PET-CT scans were performed by use of a dedicated Siemens Biograph 16, (Knoxville, Tennessee) with an axial field of view of 16.2 cm, a slice thickness of 3 mm, and a pixel spacing of 5.4 mm in both directions. The scanner is equipped with ultrafast detector electronics (Pico3D) and has a spatial resolution of approximately 6 mm at full-width at-half-maximum. PET imaging was done in three

dimensions, requiring a proper scatter correction. CT-based attenuation correction was performed. PET images were reconstructed from the acquired list mode data, using Fourier rebinning and ordered subset expectation maximization reconstruction (three dimensional) with two iterations and eight subsets (*Ordered subset expectation maximization*). After a fasting period of at least 6 hours prior to FDG injection, patients received an intravenous injection of 18-FDG, with the activity normalized for the weight of the patient, followed by an injection of physiological saline (10 ml). After an uptake period of 60 minutes, the patient was positioned on a flat tabletop, using a movable laser alignment system in a "head-first supine" position with the arm elevated over the head to avoid beam hardening artefacts as well as errors caused by truncation of the field of view. A PET-CT scan of the whole body was performed using an acquisition time of 2 to 4 (depending of the patient's weight) minutes per bed position. Additionally, all PET data were normalized for the blood glucose level measured shortly before 18-FDG administration (Glucocard G meter; Menarini Diagnostic, Florence).

PET analysis

Standardized uptake values (SUV) were calculated for each tumour (Syngo Multimodality Workplace vs2009A; Siemens Medical Solutions; Siemens AG, Berlin). SUV is a measurement of the uptake in a tumour normalized on the basis of a distribution volume. It is calculated as follows:

$$SUV_{glu} = \left[\frac{Act_{voi} \text{ (kBq / ml)}}{Act_{administered} \text{ (MBq)} / BW \text{ (Kg)}} \right] \times \left[\frac{Gluc_{plasma} \text{ (mmol / L)}}{5.0 \text{ (mmol / L)}} \right]$$

In these calculations, Act_{voi} is the activity measured in the volume of interest (this is equals the voxel with highest uptake in tumour), $Act_{administered}$ is the administered activity corrected for the physical decay of FDG to the start of acquisition, and BW is body weight. Dedicated software was used to calculate the SUV_{max} within the tumour before (SUV1) and after CRT (SUV2). Subsequently, the regression index (RI), indicating the percent reduction relative to the pre-treatment measured value, were calculated ($RI = [(SUV1 - SUV2) / SUV1] \times 100$) and correlated to the pathological tumour response. Furthermore the absolute SUV1-SUV2 difference was calculated (DSUV). If no residual metabolic activity was present on the pre-surgical PET-CT scan, the patient's tumour was classified as a metabolic complete responder, and the SUV was calculated in the same region of interest.

Pathological tumour response

For each patient, the pathological tumour response was evaluated by determining the TRG (tumour regression



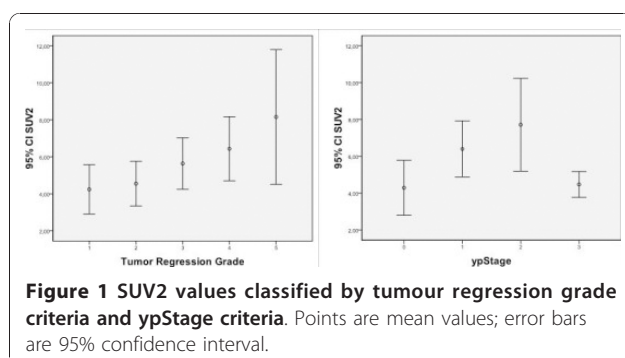

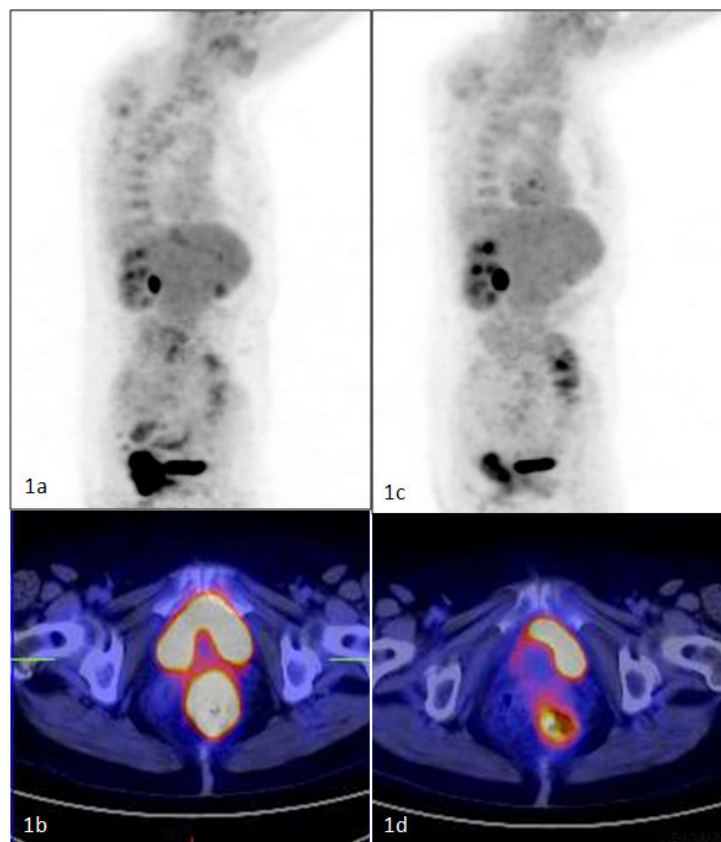

Figure 2 Partial metabolic response to CRT. 2A: Pre-CRT study - Intense rectal FDG uptake. 2B: Pre-CRT study - axial PET-CT images showing hypermetabolic rectal mass. 2C: Post-CRT study - Tumour volume is reduced but considerable tumour uptake is still present. 2D: Axial PET-CT images showing rectal mass in CT images with FDG uptake in PET images.

grade), as proposed by *Mandard et al.* [7] All tumours were prospectively classified by an experienced pathologist (JLM) who was blinded to the PET data, as follows: TRG 1, complete tumour response; TRG2, residual cancer cells scattered through fibrosis; TRG 3, an increased number of residual cancer cells, with predominant fibrosis; TRG 4, residual cancer outgrowing fibrosis; and TRG 5, no regressive changes within the tumour. Based on the TRG, the tumours were grouped into responders (TRG 1 and 2) and non-responders (TRG 3-5). Furthermore, the pathological UICC classification (ypTN), including those with complete response (ypCR), was collected from the patients' specimen pathology report.

Statistical analysis

Statistical analysis was performed using SPSS software (PASW Statistics 17.0.2). Comparison of the post-CRT SUVmax values vs. baseline was performed with the paired-samples t-test, whereas the independent-samples t-test was used to evaluate correlations between SUV, RI and DSUV values and patient's classification as

responder or non-responder. Kruskal-Wallis test was employed to evaluate correlations between SUV, RI and DSUV values and the different TRG as well as the UICC ypStage. Differences were considered to be significant when the p-value was less than 0.05. The optimal cut-off value for therapy-related decrease in SUVmax was calculated by receiver-operating characteristic (ROC) analysis. Sensitivity, specificity, and positive and negative predictive values of 18F-FDG-PET-CT were calculated using standard formulas.

Results

Patients and tumours characteristic

37 (74%) males and 13 (26%) females were included. The age of the patients ranged between 36 and 80 years (mean 60). There were 35 (70%) patients with good to moderate and 15 (30%) with poor differentiated adenocarcinoma. 6 (12%) patients revealed mucinous components. In 31 (62%) patients capecitabine was used as chemotherapy combined with radiotherapy, in further 19 (38%) patients oxaliplatin was added according to hospital guidelines.

Treatment plan was followed by all 50 patients. Tumour location ranged between 0 and 11 centimetres (cm) from the anal verge (mean 6 cm).

Surgical data

Total mesorectal excision was performed in 48 patients (96%). There was 1 patient (2%) with high anterior resection (partial mesorectal excision) and another with local resection after complete response. 15 of 50 (30%) patients were submitted to abdomino-perineal resection (APR) surgery and 33 (66%) to low anterior resection (LAR). In 9 of 33 (27%) patients submitted to LAR, a permanent colostomy was left. In all other cases with LAR, protective ileostomy was indicated for three months. Timing between CRT and surgery ranged between 45-103 days (mean 59).

Histopathological analysis

According to Mandard's criteria, the 50 patients treated with preoperative CRT and surgery were classified as TRG1 in 11 cases (22%), TRG2 in 9 (18%), TRG3 in 10 (20%), TRG4 in 12 (24%), and TRG5 in 8 (16%) (Table 1). According to the prognostic value of TRG score, they were classified into two groups: responders (TRG1-2; 20 patients [40%]) and non-responders (TRG3-5; 30 patients [60%]).

According to the UICC classification, i.e. TNM criteria, 10 patients (20%) were classified as ypStage 0 (ypCR), 15 patients (30%) as ypStage I, 11 patients (22%) as ypStage II, and another 14 patients (28%) as ypStage III (Table 2). Downstaging, no downstaging, and progression were found in 30 (60%), 19 (38%), and 1 (2%) patient, respectively.

18F-FDG-PET/CT findings

The pre-treatment (SUV1) values ranged from 4,85 to 34,56 (mean 13,67). After completion of neoadjuvant CRT, the glucose uptake (SUV2) values ranged from 2,36 to 15,85 (mean 5,73) ($p < 0.001$). DSUV and the regression index (RI) mean and SD values were 7,9 (6,2 SD) and 53,2 (23,3 SD), respectively. DSUV assumed negative value (SUV2 higher than SUV1) in 1 patient (2%). The median time between the end of CRT and the restaging PET and between PET and surgery was 42+6,3 and 17+10,7 days, respectively.

Table 1 Histopathological results: according to preoperative clinical UICC-Stage and tumor regression grade (TRG).

Stage n (%)	TRG1	TRG2	TRG3	TRG4	TRG 5	Total
cStage II	3 (6)	1 (2)	4 (8)	7 (14)	5 (10)	20 (40)
cStage III	8 (16)	8 (16)	6 (12)	5 (10)	3 (6)	30 (60)
Total	11 (22)	9 (18)	10 (20)	12 (24)	8 (16)	50 (100)

Table 2 Histopathological results: according to UICC stage before and after CRT

Stage n (%)	ypStage 0	ypStage I	ypStage II	ypStage III	Total
cStage II	3 (6)	10 (20)	6 (12)	1 (2)	20 (40)
cStage III	7 (14)	5 (10)	5 (10)	13 (26)	30 (60)
Total	10 (20)	15 (30)	11 (22)	14 (28)	50 (100)

18F-FDG-PET/CT findings and pathological response

The correlation between SUV1, SUV2, DSUV, and RI values resp. with the UICC Stage, and the TRG score was only statistically significant for SUV2 values (Table 3 and Figure 3). Results of ROC analysis for SUV1, SUV2, DSUV, and RI adjusted to the group of responders are resumed in Table 4. To elaborate the informative value of PET with respect to predictability of specific pathological response the cohort was divided into two dichotomous groups: ypCR vs. no-ypCR (Table 5) and TRG1-2 vs. TRG3-5 (Table 6). Stratifying the patients in responders and non-responders relating to regression grade (TRG1-2 vs. TRG3-5), the RI values were somewhat higher in the first group (59,65 +16,13 vs. 49,03+26,55, $p = 0,116$). The SUV1 and SUV2 values differed statistically significant between responders and non-responders (Table 6). DSUV was lower in the responder group than in the non-responder. ROC analysis found SUV2 to be the best predictor of response. Using SUV2 value of 4,24 as the cut-off threshold for defining response to therapy (AUC = 0.773, $p < 0.001$), it is possible to discriminate between responders and non-responders with a sensitivity of 70%, specificity of 76,6%, and PPV and NPV of 66,7%, and 79,3% respectively. The overall accuracy was 74% (Table 4).

18F-FDG-PET/CT findings and ypCR

The SUV1 values were lower in the ypCR group than in the no-ypCR group (11,28 SD 4,02 vs.14,34 SD 6,54, ($p = 0,149$), on the contrary the RI values were higher comparing the same groups (59,10 SD 16,88 vs. 51,64 SD 24,82) (table 5). The SUV2 was significantly different in ypCR group vs. no-ypCR patients (Figure 3). ROC analysis identified a 4,07 (SUV2) as the cut-off value to predict ypCR (AUC = 0,748, $p = 0.001$); relative specificity and negative predictive value (NPV) were 74,4% and 87,9, respectively; whereas sensibility and positive predictive value (PPV) were 63% and 41,2, respectively; total accuracy was 72% (Table 4).

Discussion

Positron emission tomography using fluoro-deoxy-glucose has demonstrated added value in the clinical management of patients with colorectal cancer [6]. This

Table 3 Tumor 18F-FDG uptake before (SUV1) and after neoadjuvant CRT (SUV2) according to UICC and Mandard's criteria (Kruskal-Wallis test).

	n	SUV1		SUV2		DSUV		RI		p
		Mean	SD	Mean	SD	Mean	SD	Mean	SD	
UICC										0,130
0	10	11,7	3,8	4,2	2,0	7,4	3,5	60,9	16,5	0,10
1	15	15,7	7,1	6,4	2,7	9,3	8,1	53,1	23,1	0,825
2	11	15,9	7,3	7,7	3,7	8,2	7,6	43,6	35,0	
3	14	10,9	4,0	4,4	1,2	6,4	3,8	55,5	14,6	
TRG										0,678
1	11	11,2	4,0	4,2	1,9	7,0	3,7	59,1	16,8	0,02
2	9	12,2	3,8	4,5	1,5	7,6	3,4	60,3	16,1	0,967
3	10	14,0	6,4	5,6	1,9	8,4	6,9	53,1	20,7	
4	12	15,1	7,1	6,4	2,7	8,7	8,1	51,1	24,1	
5	8	13,6	6,1	8,1	4,3	7,6	8,2	40,7	36,6	0,676

includes primary staging, detection of recurrence, prediction of individual prognosis, therapy response, and evaluation of treatment response as assessed in this investigation [8].

The interest in FDG-PET to assess tumour response to CRT began in the early 1990 s. Rectal cancer is a disease model of particular interest, not only for its high incidence, but also because an accurate and non-invasive method to evaluate response to preoperative CRT could lead to patients' selection for minimally invasive surgical approaches or even selection of candidates for additional chemotherapy and observation without any kind of surgery [2,3].

Experts at the Memorial Sloan-Kettering Cancer Center reported a pioneer prospective assessment of LARC response to preoperative CRT using FDG-PET in 2000 [9]. Today, literature is mixed in regard to the ability of 18-FDG-PET to predict response to neoadjuvant treatment in patients with rectal cancer. The majority of studies have reported post-treatment SUV to be lower than pre-treatment scans, but post-treatment SUV was not found to correlate with pCR. Furthermore, combining PET and CT with fusing of function and morphologic data has increased the sensitivity and specificity in restaging of various malignant tumours including LARC after CRT.

Recently, *de Geus-Oei* [8] analysed in an outstanding review the difficulty in comparing the outcome of different studies because of the use of several methods to analyse i.e. visual FDG-PET response, SUVmax, SUV-mean, SUV ratio or even TLG (change in total lesion glycolysis) and that even at different intervals after CRT, varying from 12 days up to 7 weeks. It is interesting to note that all analysed papers found a significant relation of the investigated FDG-PET parameter to semiquantitative histological response [10-15]. Referring to response

criteria, predictive values of FDG-PET response (negative predictive value) ranged between 83 to 100%; predictive values of FDG-PET non-response (positive predictive value) varied from 77 to 100%. The authors addressed that the more rigorous criteria of treatment response were defined the worse results were obtained [10-15].

Our results using SUVmax and performing the analysis 5 to 7 weeks after completion of CRT are in accordance with those found in literature [8]. We noticed a statistically significant difference between responders and non-responders according to Mandard's criteria for SUV 1 and SUV2 with a specificity of 76,6% and a PPV of 66,7%. Furthermore, SUV2 values were able to differentiate patients with complete pathologic response with a sensitivity of 63% and a specificity of 74,4% (PPV 41,2% and NPV 87,9%); This rather low sensitivity and specificity determined that PET-CT was only able to distinguish 7 patients with confirmed pCR from a total of 11 (4 cases were false negative). In addition to that, further 10 patients were false positive for pCR upon PET-CT.

While there are substantial data regarding the relationship between pCR and improved oncologic outcome, the prognostic significance of responders without pCR has not been extensively evaluated [16]. In our investigation, sampling the histopathological results according to the UICC (TNM) and Mandard's criteria appear to be in accordance with daily practice in hospitals. Whether Mandard's 1 and 2 classes belong both unequivocally to the responders is still a matter of discussion, on the contrary pCR seems to represent one of the most important prognostic factors leading to a more conservative surgical therapy and even to a wait and see non-resection policy in some series [2,3]. It should be also underlined that several publications have focussed on

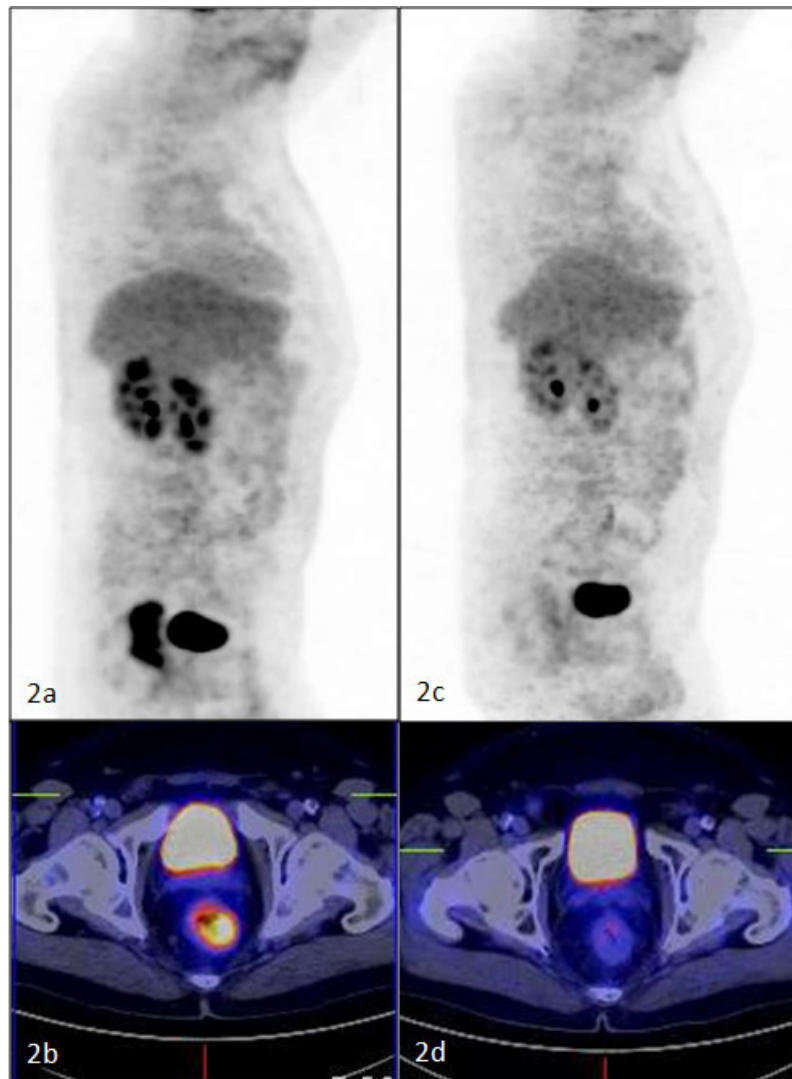

Figure 3 Complete metabolic response to CRT. 1A: Pre-CRT study - Intense rectal FDG uptake. 1B: Pre-CRT study - axial PET-CT images showing hypermetabolic rectal mass. 1C: Post-CRT study - Absence of rectal FDG uptake 1D: Axial PET-CT images showing rectal mass in CT images without FDG uptake.

Table 4 ROC analysis of 18F-FDG-PET findings for responders according to Mandard criteria (TRG1-2) and specifically to complete pathological response (ypCR).

Variable	End-point	Cutoff	AUC	p	Sens. %	Esp. %	PPV %	NPV %	Acc. %
SUV1	TRG1-2	≤10,07	0,618	0,160	45	70	50	65,6	60
	ypCR	≤10,14	0,615	0,243	45,5	74,4	33,3	82,9	68
SUV2	TRG1-2	≤ 4,24	0,773	0,001	70	76,7	66,7	79,3	74
	ypCR	≤ 4,07	0,748	0,013	63	74,4	41,2	87,9	72
DSUV	TRG1-2	≥8,90	0,545	0,593	45	70	50	65,6	60
	ypCR	≥9,735	0,508	0,935	36,4	71,8	26,7	80	64
RI	TRG1-2	≥62,75	0,623	0,14,3	55	70	55	70	64
	ypCR	≥69,67	0,585	0,393	45,5	74,4	33,3	82,8	68

Table 5 T test for ypCR vs. no ypCR

	Complete Pathologic Response	N	Mean	Std. Deviation	P value
SUV1	ypCR	11	11,2836	4,02432	0,149
	No ypCR	39	14,3403	6,54395	
SUV2	ypCR	11	4,2427	1,98688	0,013
	No ypCR	39	6,1492	2,93618	
RI	ypCR	11	59,1092	16,88429	0,354
	No ypCR	39	51,6421	24,82499	
DSUV	ypCR	11	7,0409	3,71728	0,594
	No ypCR	39	8,1910	6,78728	

the prognostic value of metabolic response assessed by PET, independent of the final pathology report [17-19].

Time interval between the end of CRT and surgery and time interval between the end of CRT and post-treatment PET-CT scan are two variables not previously investigated that could affect the ability of PET scans to predict response to CRT. Cascini [20] and Janssen [21], have described the increased predictive value of FDG-PET when performed at an earlier and perhaps more relevant clinical stage, i.e. 12 and 14 days (respectively) after CRT.

Our results are similar to those obtained using only PET for preoperative staging. Thus, the anatomical information obtained from the CT in a PET-CT scan does not seem to improve the detection rate of residual disease in our investigation. A drawback of post-CRT 18F-FDG PET is the radiation-induced inflammation that can accumulate approximately 25% of FDG uptake. On the other hand, direct effect of radiation may induce tumour cell dormancy ("stunning") that mimics response. Whether the different chemotherapeutic drugs used and combined with radiotherapy differentially affect the metabolism of the FDG at the tumour site is still unknown [22].

Our data are in accordance with literature that showed that PET-CT performed 5 to 7 weeks after completion of CRT can visualise functional tumour response

Table 6 T test for responders (TRG 1-2) vs. non-responders (TRG 3-5)

	Response	N	Mean	Std. Deviation	P value
SUV1	TRG 3-5	30	14,9740	7,08401	0,041
	TRG 1-2	20	11,7085	3,88062	
SUV2	TRG 3-5	30	6,6283	3,09551	0,001
	TRG 1-2	20	4,3820	1,77455	
RI	TRG 3-5	30	49,0374	26,55346	0,116
	TRG 1-2	20	59,6560	16,13640	
DSUV	TRG 3-5	30	8,3457	7,54783	0,524
	TRG 1-2	20	7,3265	3,52060	

in patients treated with neoadjuvant CRT. In contrast, metabolic imaging with FDG-PET is not able to predict pathologic complete response in LARC accurately.

Conclusions

Our investigation identified PET-CT scan response as a complementary diagnostic and prognostic method in patients with locally advanced rectal cancer treated with neoadjuvant chemoradiotherapy. On the contrary, our results indicate that due to the rather low sensitivity and specificity, it does not seem possible to select patients upon metabolic imaging by means of 18F-FDG PET-CT to whom radical surgery after neoadjuvant CRT could be avoided.

Acknowledgements

Preliminary data of this work were presented by RCM and awarded at the 2009 Annual Meeting of the Spanish Society of Coloproctology (AECOP) held in Barcelona. Funded by the Fundación Investigación Mutua Madrileña. We are indebted to M. Expósito Ruiz for statistical support, and to J-L. Marín Aznar for pathologic analysis.

Author details

¹Division of Colon & Rectal Surgery - Department of Surgery, HUVN Granada - Spain. ²Department of Nuclear Medicine, HUVN Granada - Spain.

Authors' contributions

PP was responsible for overall planning, execution and interpretation of the study. ARF, RSS and MGR performed all nuclear studies, recorded and maintained PET data records. RCM, ISJ and JMC were responsible for surgical workout, including pathologic and oncologic data records. JAF and JMLE contributed as senior members in planning and interpreting the study. All authors read and approved the manuscript.

Competing interests

The authors declare that they have no competing interests.

Received: 5 September 2010 Accepted: 15 December 2010

Published: 15 December 2010

References

- Glynn-Jones R, Dunst J, Sebag-Montefiore D: The integration of oral capecitabine into chemoradiation regimens for locally advanced rectal cancer: how successful have we been? *Ann Oncol* 2006, **17**:361-371.
- Habr-Gama A, Perez RO: Non-operative management of rectal cancer after neoadjuvant chemoradiation. *Br J Surg* 2009, **96**:127-127.
- Neuman HB, Elkin EB, Guillem JG, Paty PB, Weiser MR, Wong WD, Temple LK: Treatment for patients with rectal cancer and a clinical complete response to neoadjuvant therapy: A decision analysis. *Dis Colon Rectum* 2009, **52**:863-871.
- Kim SH, Lee JM, Hong SH, Kim GH, Lee JY, Han JK, Choi BI: Locally advanced rectal cancer: Added value of diffusion-weighted MR imaging in the evaluation of tumor response to neoadjuvant chemo- and radiation therapy. *Radiology* 2009, **253**:116-125.
- Ruhlmann J, Schomburg A, Bender H: Fluorodeoxyglucose whole-body positron emission tomography in colorectal cancer patients studied in routine daily practice. *Dis Colon Rectum* 1998, **40**:1195-1204.
- Llamas-Elvira JM, Rodríguez-Fernández A, Gutiérrez-Sáinz J, Gomez-Rio M, Bellón-Guardia M, Ramos-Font C, Rebollo-Aguirre AC, Cabello-García D, Ferrón Orihuela A: Fluorine-18 fluorodeoxyglucose PET in the preoperative staging of colorectal cancer. *Eur J Nucl Med Mol Imaging* 2007, **34**:859-867.
- Mandard AN, Dalibar DF, Mandard JC: Pathological assessment of tumor regression after preoperative chemotherapy of oesophageal carcinoma: clinic-pathological correlations. *Cancer* 1994, **73**:2680-2686.

8. de Geus-Oei LF, Vriens D, van Laarhoven HWM, van der Graaf WTA, Oyen WJG: **Monitoring and predicting response to therapy with 18F-FDG PET in colorectal cancer: a systematic review.** *J Nucl Med* 2009, **50**:43-54.
9. Guillem JG, Puig-La Calle J Jr, Akhurst T, Tickoo S, Ruo L, Minsky BD, Gollub MJ, Klimstra DS, Mazumdar M, Paty PB, Macapinlac H, Yeung H, Saltz L, Finn RD, Erdi Y, Humm J, Cohen AM, Larson S: **Prospective assessment of primary rectal cancer response to preoperative radiation and chemotherapy using 18-fluorodeoxyglucose positron emission tomography.** *Dis Colon Rectum* 2000, **43**:18-24.
10. Calvo FA, Domper M, Matute R, Martínez-Lázaro R, Arranz JA, Desco M, Alvarez E, Carreras JL: **18F-FDG positron emission tomography staging and restaging in rectal cancer treated with preoperative chemoradiation.** *Int J Radiat Oncol Biol Phys* 2004, **58**:528-535.
11. Denecke T, Rau B, Hoffmann KT, Hildebrandt B, Ruf J, Gutberlet M, Hünerbein M, Felix R, Wust P, Amthauer M: **Comparison of CT, MRI and FDG-PET in response prediction of patients with locally advanced rectal cancer after multimodal preoperative therapy: is there a benefit in using functional imaging?** *Eur Radiol* 2005, **15**:1658-1666.
12. Capirci C, Rampin L, Erba PA, Galeotti F, Crepaldi G, Banti E, Gava M, Fanti S, Mariani G, Muzzio PC, Rubello D: **Sequential FDG-PET/CT reliably predicts response of locally advanced rectal cancer to neo-adjuvant chemoradiation therapy.** *Eur J Nucl Med Mol Imaging* 2007, **34**:1583-1593.
13. Melton GB, Lavelly WC, Jacene HA, Schulick RD, Choti MA, Wahl RL, Gearhart S: **Efficacy of preoperative combined 18-fluorodeoxyglucose positron emission tomography and computed tomography for assessing primary rectal cancer response to neoadjuvant therapy.** *J Gastrointest Surg* 2007, **11**:961-969.
14. Kristiansen C, Loft A, Berthelsen AK, Graff J, Lindebjerg J, Bisgaard C, Jakobsen A: **PET/CT and histopathologic response to preoperative chemoradiation therapy in locally advanced rectal cancer.** *Dis Colon Rectum* 2008, **51**:21-25.
15. Konski A, Li T, Sigurdson E, Cohen SJ, Small W Jr, Spies S, Yu JQ, Wahl A, Stryker S, Meropol NJ: **Use of molecular imaging to predict clinical outcome in patients with rectal cancer after preoperative chemotherapy and radiation.** *Int J Radiat Oncol Biol Phys* 2009, **74**:55-59.
16. de Campos-Lobato LF, Stocchi L, da Luz Moreira A, Kalady MF, Geisler D, Dietz D, Lavery IC, Remzi FH, Fazio VW: **Downstaging without complete pathologic response after neoadjuvant treatment improves cancer outcomes for cIII but not cII rectal cancers.** *Ann Surg Oncol* 2010, **17**:1758-1766.
17. Capirci C, Rubello D, Chierichetti F, Crepaldi G, Fanti S, Mandoliti G, Salviato S, Boni G, Rampin L, Polico C, Mariani G: **Long-term prognostic value of 18FFDG PET in patients with locally advanced rectal cancer previously treated with neoadjuvant radiochemotherapy.** *AJR* 2006, **187**:202-208.
18. Guillem JG, Moore HG, Akhurst T, Klimstra DS, Ruo L, Mazumdar M, Minsky BD, Saltz L, Wong WD, Larson S: **Sequential preoperative fluorodeoxyglucose-positron emission tomography assessment of response to preoperative chemoradiation: a means for determining long-term outcomes of rectal cancer.** *J Am Coll Surg* 2004, **199**:1-7.
19. Nakagawa K, Yamashita H, Nakamura N, Igaki H, Tago M, Hosoi Y, Momose T, Ohtomo K, Muto T, Nagawa H: **Preoperative radiation response evaluated by 18-fluorodeoxyglucose positron emission tomography predicts survival in locally advanced rectal cancer.** *Dis Colon Rectum* 2008, **51**:1055-1060.
20. Cascini GL, Avallone A, Delrio P, Guida C, Tatangelo F, Marone P, Aloj L, De Martinis F, Comella P, Parisi V, Lastoria S: **18F-FDG PET is an early predictor of pathologic tumor response to preoperative radiochemotherapy in locally advanced rectal cancer.** *J Nucl Med* 2006, **47**:1241-1248.
21. Janssen MH, Ollers MC, Riedl RG, van der Bogaard J, Buijsen J, van Stiphout RGPM, Aerts HJWL, Lambin P, Lammering G: **Accurate prediction of pathological rectal tumor response after two weeks of preoperative radiochemotherapy using 18F-Fuorodeoxyglucose-positron emission tomography-computed tomography imaging.** *Int J Radiation Oncology* 2010, **77**:392-399.
22. Akhurst T, Kates TJ, Mazumdar M, Yeung H, Riedel ER, Burt BM, Blumgart L, Jarnagin W, Larson SM, Fong Y: **Recent chemotherapy reduces the sensitivity of 18F-fluorodeoxyglucose positron emission tomography in the detection of colorectal metastases.** *J Clin Oncol* 2005, **23**:8713-8716.

doi:10.1186/1748-717X-5-119

Cite this article as: Palma et al.: The value of metabolic imaging to predict tumour response after chemoradiation in locally advanced rectal cancer. *Radiation Oncology* 2010 5:119.

Submit your next manuscript to BioMed Central and take full advantage of:

- Convenient online submission
- Thorough peer review
- No space constraints or color figure charges
- Immediate publication on acceptance
- Inclusion in PubMed, CAS, Scopus and Google Scholar
- Research which is freely available for redistribution

Submit your manuscript at
www.biomedcentral.com/submit

