# Primary renal sinus tumor: Three case reports with a review of the literature

BO CHENG $^{1*}$ , QILIANG CAI $^{2*}$ , YUDONG WU $^{2*}$ , YAN ZHAO $^{3*}$ , QI GUO $^{4*}$ , GANG LI $^2$ , XUENING ZHANG $^4$ , AIMIN ZHANG $^1$  and YUANJIE NIU $^2$ 

<sup>1</sup>Department of Urology, Shengli Oil Field Central Hospital, Dongying, Shandong 257034; <sup>2</sup>Department of Urology,
 The Second Hospital of Tianjin Medical University, Tianjin Institute of Urology, Tianjin 300211; <sup>3</sup>Department of Infection,
 The Second Hospital of Tianjin Medical University, Tianjin Institute of Infectious Disease, Tianjin 300211;
 <sup>4</sup>Department of Radiology, The Second Hospital of Tianjin Medical University, Tianjin 300211, P.R. China

Received June 18, 2013; Accepted December 18, 2013

DOI: 10.3892/ol.2014.2729

Abstract. The aim of the present study was to investigate the clinical characteristics and management of primary renal sinus tumors. We retrospectively analyzed three cases of primary renal sinus tumors. The first patient was a 33-year-old man who presented with right flank pain for 6 months. Based on the imaging results, the patient was diagnosed with renal sinus tumor. The second case was a 34-year-old woman who presented with sudden lumbago in the right flank for 3 days. The imaging results confirmed the diagnosis of right renal angiomyolipoma. The third case was a 55-year-old woman with flank pain, which had persisted for 1 year. The imaging tests revealed lipoma of the left renal sinus. All three cases underwent surgical procedures. The first case was diagnosed with benign angioleiomyoma following pathological analysis. During surgery, the tumor was ablated and the kidney was spared. The second case was scheduled for tumor enucleating, but a nephrectomy was performed due to serious hemorrhaging and a damaged renal pelvis. Pathological analysis identified angiomyolipoma. The third case was scheduled for lipoma enucleating; however, nephrectomy was performed as the tumor encapsulated the renal vascular pedicle. Pathological analysis revealed lipoma. In the three cases, no relapse over 3 years, 10 months and 4 years of follow-up, respectively, was observed. In addition,

Correspondence to: Professor Aimin Zhang, Department of Urology, Shengli Oil Field Central Hospital, 38 Jinan Road, Dongying, Shandong 257034, P.R. China E-mail: aimingzhang\_dy@163.com

Professor Yuanjie Niu, Department of Urology, The Second Hospital of Tianjin Medical University, Tianjin Institute of Urology, 23 Pingjiang Road, Tianjin 300211, P.R. China E-mail: yuanjieniu\_doctor@163.com

\*Contributed equally

Key words: renal sinus, tumors, treatment

this review examined previous literature and concluded that the occurrence of tumors in the renal sinus is rare and the majority of such tumors are benign. Furthermore, cases are easily misdiagnosed as renal pelvic tumors. Computed tomography, magnetic resonance imaging and intravenous urography are the best imaging examination methods for differential diagnosis. In conclusion, surgery is the usual approach for the treatment of renal sinus tumors and radical nephrectomy should be performed for malignant tumors.

### Introduction

Tumors arising from the renal sinus are rare. To the best of our knowledge, only three cases of tumors arising from the renal sinus have been reported in the literature to date (1-3). In 1999, Amin *et al* (1) reported the first known case of a renal sinus tumor with pathologogy of a myelolipoma. Hemangiomas, liposarcomas and myelolipomas have been found originating from the renal sinus. This report presents three cases of renal sinus tumors: Angioleiomyoma, angiomyolipoma and lipoma, respectively. Currently they are difficult to diagnose using imaging alone when they originate in this location and biopsies may not yield a definitive answer. Management options include both conservative and surgical approaches depending upon the certainty of the diagnosis, the progression of the patient's symptoms and evidence of growth. Writted informed consent was obtained from all patients.

## Case reports

Case 1. A 33-year-old man presented to the Shengli Oilfield Central Hospital (Dongying, China) with right flank pain for 6 months. Ultrasonographic observation demonstrated a mass measuring ~3.5 cm in diameter in the right renal sinus. A computerized tomography (CT) scan of the abdomen revealed a non-enhancing, homogeneous, smooth and obvious mass, which measured ~3.5x3.7x3.0 cm in size (Fig. 1). Based on the results of the CT scan, the patient was diagnosed with a pelvic tumor. Intravenous urography (IVU) showed that the right renal pelvis and renal calyx were compressed, but the filling defect was not observed in the renal pelvis. All these changes

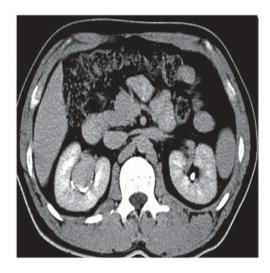

Figure 1. Case 1. Computerized tomography scan of the abdomen revealed a mild-enhancing, homogenous, smooth and evident mass, measuring ~3.5x3.7x3.0 cm.

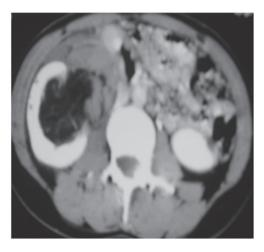

Figure 2. Case 2. Computed tomography (CT) scan of the kidney, demonstrating an oval and low-attenuation mass situated in the right renal sinus. The mass measured ~8x6x8 cm and had a CT value of -70 HU. Contrast-enhanced CT scan showed an enhanced heterogeneous mass in the right kidney.

suggested that the tumor mass may have arisen from the right renal pelvis. Surgical exploration of the renal sinus tumor was performed. An entity mass that was well-circumscribed and ~3.5 cm in diameter was situated in the renal sinus, and was adherent to the renal capsule and pelvis. Frozen tissue section examination revealed that the tumor was benign and originated from the mesenchymal tissue. Radical resection of the neoplasm was performed and normal renal tissues remained. Postoperative pathology results revealed that the tumor was well-circumscribed with well-differentiated smooth muscle cells and thick-walled vessels. Immunohistochemistry analysis showed positive staining for vimentin, smooth muscle actin, actin, CD34 and negative staining for Des, S-100 and neuron-specific enolase. The patient was diagnosed with angioleiomyoma due to the pathology results. The patient has been followed up for 3 years and has demonstrated no recurrences or any other problems associated with this lesion.

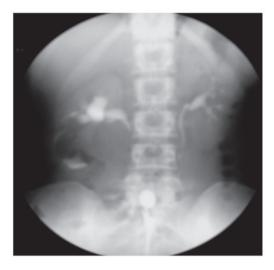

Figure 3. Case 2. Intravenous urography showed the lower collective system was compressed. It was without filling defects in the right renal pelvis.

Case 2. A 34-year-old woman was referred to Shengli Oilfield Central Hospital due to sudden lumbago in the right flank with gross hematuria for 3 days on July 25, 2007. Right upper flank tenderness and percussion pain in the right kidney were observed during physical examination. The ultrasonography results of the right kidney demonstrated a hyperechoic mass in the right renal sinus, which measured ~8.4x5.5x8.5 cm in size. An oval and low-attenuation mass with a CT value of -70 HU in the right kidney sinus was identified in the CT scans, which was ~8x6x8 cm in size. An enhancing heterogeneous mass situated in the right kidney (Fig. 2), right renal capsular thickening, low density and subcapsular mass were observed in the contrast-enhanced CT scans. IVU results showed the lower collective system was compressed without filling defects in the right renal pelvis (Fig. 3). The left renal function was good, although accompanied with delayed right kidney enhancement. The patient was diagnosed with renal angiomyolipoma of the right kidney and right renal tumor resection was performed. The tumor adherent to surrounding tissues was ~8 cm in diameter and was situated in the right renal sinus. The patient underwent right kidney excision due to uncontrolled diffuse hemorrhage, and damage to the right renal pelvis could not be repaired. Postoperative pathology reports confirmed the diagnosis of angiomyolipoma of the right kidney. The patient exhibited a good physical condition and left the hospital after 7 days. The patient has been followed up for 10 months and has shown no recurrences or metastases.

Case 3. A 55-year-old woman presented to the Second Hospital of Tianjin Medical University (Tianjin, China) with lumbago in the left flank, which had persisted for 1 year. Upon physical examination, tenderness in the left flank was observed. B-mode ultrasonography showed hyperechoic lesions in the left renal hilum. Contrast-enhanced CT scan of the abdomen showed a non-enhancing, homogenous and obvious mass in the left renal sinus, measuring 8x5x5 cm in size with a CT value ranging from -50 HU to -35 HU (Fig. 4). IVU results showed the collective system of the left kidney was compressed. Magnetic resonance imaging (MRI) showed a high signal on T1 weighted image (T1WI) and T2WI, but a low signal in fat suppression

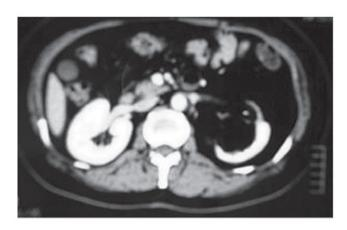

Figure 4. Case 3. Contrast-enhanced computed tomography (CT) scan of the abdomen showed a non-enhancing, homogenous and obvious mass measuring 8x5x5 cm in the left renal sinus with a CT value ranging from -50 HU to -35 HU.

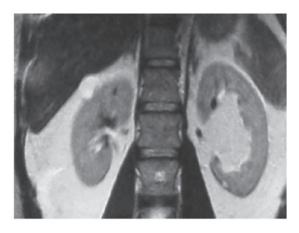

Figure 5. Case 3. Coronal magnetic resonance imaging examination of the kidney revealed an 8x5x5 cm lesion situated in the left renal sinus. Results showed a high signal on T1 weighted image (WI) and T2WI, but a low signal in fat suppression imaging.

imaging (Fig. 5). The patient was diagnosed with lipoma of the left renal sinus. A left radical nephrectomy was performed. The tumors all formed a solid, large, smooth and evident mass. The cut surface of the tumor was yellow. Postoperative pathological reports confirmed the diagnosis of lipoma of the left renal sinus. The patient has been followed up for 4 years and has shown no recurrences.

#### Discussion

The renal sinus is a cavity within the kidney containing the pelvis and calyces, adipose tissue, kidney vessels, nerves and lymphatic tissues, and is a continuation of the renal hilum. The types of tumor tissues in the renal sinus are extensive, including fat, lymphatic, nerve and vascular tissues. Lipomas and liposarcomas originate from fat tissue, Castleman's disease and lymphoma originate from lymphatic tissue, ganglion cell tumors originate from nerve tissue, and angioleiomyoma and hemangiopericytoma originate from vascular tissue (4,5).

Tumors arising from the renal sinus are rare and two-thirds of such tumors are benign (6). The most common type of

tumor arising from the renal sinus is lipoma (7,8). Previous studies have identified that the exclusive differential diagnosis of lesions or those involving the renal hilum includes hemangioma, angiomyolipomas, leiomyoma, myeloid lipoma, Castleman's disease and Masson's tumors (7,9-11). Malignant tumors, such as liposarcoma, non-Hodgkin's lymphoma and malignant paragangliomas have occasionally been reported (12-14).

By virtue of the association of adipose tissue, imaging techniques, such as CT and MRI, can exaggerate internal enhancing or low attenuation and therefore may strongly suggest the diagnosis of renal sinus tumors. Simultaneously, diagnosis of renal sinus tumors mainly depends on the imaging results. Ultrasonography reveals occupying lesions, or blood vessels. CT or MRI scans are used to evaluate the developing stage and invasive range of the neoplasm. Multidetector CT offers a faster analysis, due to a thinner layer of scanning and a higher spatial resolution (15). Furthermore, three-dimensional reconstructive CT scans can more accurately determine lesions in the scope of complex renal sinus lesions compared with other imaging methods. The CT features of primary renal sinus tumors are as follows: i) commonly located within the renal sinus, and the renal parenchyma and pelvis may be encroached by a malignant tumor; ii) an obvious boundary between tumors and the renal collective system, with frequently compressed pelvis and calyces, and a lighter renal seeper; iii) enhanced CT scanning demonstrates compressed vessels situated in the renal hilum and iv) the excretion period of the enhancing CT scan reveals compressed renal pelvis and calyceal without filling defects (16-18). MRI imaging has more advantages than CT in revealing the invasion of the renal vein and inferior vena cava. This technique may be used in patients with kidney failure and in those with allergies using contrast agents. IVU may also be used to assess whether the tumor has affected the kidney collecting system and kidney function. Primary renal sinus neoplasms are often accompanied by a compressed collecting system (19-21). The absence of filling defects in the pelvis and calyces can be used to distinguish a primary renal pelvis tumor. It has been suggested that malignant tumors accompany the renal pelvis infringement when the kidney collecting system is irregular (22,23). One patient in the present study was diagnosed with a renal pelvis tumor, which was thought to have originated from the renal sinus and without renal pelvis filling defect. The combined application of IVU, CT and MRI scans may improve the diagnosis rate (15). It is difficult to obtain a qualitative diagnosis of renal sinus tumors, while angioleiomyomas and angiomyolipomas are markedly enhanced (11). In the present study, two patients were diagnosed with renal sinus angiomyolipomas and one was diagnosed with lipoma based on the appearance of adipose tissues and the CT values (approximately -70 and -50 HU, respectively).

The clinical manifestations of renal sinus tumors are nonspecific; a number of patients present with lumbago and a few patients present with hematuria and urinary tract infections (24-26). Symptoms present when the diameter of the tumor is >4 cm. Hematuria was observed to be caused when the tumor was larger and accompanied with renal pelvis involvement. To the best of our knowledge, no symptoms for benign tumors have been observed when the diameter of the

tumor is <4 cm; therefore, surgery is unnecessary before the appearance of renal seeper. Tumors with apparent symptoms and a diameter >4 cm should be resected. In the present three cases, we preserved the kidney as far as possible during surgery of the three reported cases. Previously reported neoplasms required kidney resection when the diameter was >7 cm, particularly benign tumors that occupied the entire kidney sinus (27). In the present study, two cases demonstrated the same condition; the tumor diameter was >7 cm and occupied the entire kidney sinus, involving the renal pelvis or with serious adhesion. Therefore, nephrectomy was performed. Renal sinus tumors would remain undiagnosed unless the possibility of hemangioma via percutaneous or intraoperative biopsy is excluded (2). In the current study, one patient was diagnosed with a benign tumor based on the intraoperative biopsy results and underwent excision of the tumor, whilst simultaneously, preserving the kidney. Therefore, surgical exploration is advocated before excluding the possibility of a renal sinus tumor, in order to avoid unnecessary nephrectomy. Renal sinus malignant tumors, particularly those with renal parenchyma infringement, should undergo radical nephrectomy where the kidneys are removed simultaneously with the with tumor emboli (3).

In conclusion, primary tumors in the renal sinus are rare and the majority are benign, but are often misdiagnosed as renal pelvic carcinoma. The prognosis of renal sinus tumors is good. CT, MRI and IVU analysis have great value in orientation and qualitative diagnosis of renal sinus tumors. The treatment approaches, however, may be established by correlating the clinical symptoms, tumor size and nature. Preserving the kidney during surgery as far as possible is key for the treatment of patients with renal sinus tumors.

## References

- Amin MB, Tickoo SK and Schultz D: Myelolipoma of the renal sinus: an unusual site for a rare extra-adrenal lesion. Arch Pathol Lab Med 123: 631-634, 1999.
- 2. Gupta NP, Kumar P, Goel R and Dinda AK: Renal sinus hemangioma simulating renal mass: a diagnostic challenge. Int Urol Nephrol 36: 485-487, 2004.
- 3. Matsushita M, Ito A, Ishidoya S, Endoh M, Moriya T and Arai Y: Intravenous extended liposarcoma arising from renal sinus. Int J Urol 14: 769-770, 2007.
- 4. Akaza H, Koiso K and Niijima T: Clinical evaluation of urothelial tumors of the renal pelvis and ureter based on a new classification system. Cancer 59: 1369-1375, 1987.
- Mazairac AH and Joles JA: Renal sinus adiposity and hypertension. Hypertension 56: 814-815, 2010.
- Lopez-Beltran A, Scarpelli M, Montironi R and Kirkali Z: 2004 WHO classification of the renal tumors of the adults. Eur Urol 49: 798-805, 2006.
- Metro MJ, Ramchandani P, Banner MP, et al: Angiomyolipoma of the renal sinus: diagnosis by percutaneous biopsy. Urology 55: 286, 2000.
- Diamond A, Kodroff M and Ravitz G: Renal sinus angiomyolipoma. Urology 9: 221-223, 1977.

- 9. Carcamo Valor P, Martínez-Piñeiro JA, López-Tello J, Picazo García M and Contreras Rubio F: Hemangiopericytoma of the renal sinus: report of a case and review of the literature. Arch Esp Urol 49: 944-949, 1996 (In Spanish).
- Yoshida M, Inoue S, Yanagisawa R, Kishi H and Takahashi M: A case of multiple renal leiomyoma located at renal sinus and hilus. Hinyokika Kiyo 36: 937-940, 1990 (In Japanese).
- 11. Johraku A, Miyanaga N, Sekido N, *et al*: A case of intravascular papillary endothelial hyperplasia (Masson's tumor) arising from renal sinus. Jpn J Clin Oncol 27: 433-436, 1997.
- 12. Shimazui T, Nutahara K, Ishii Y and Horibe Y: A case of malignant paraganglioma within the renal sinus. Hinyokika Kiyo 31: 2027-2033, 1985 (In Japanese).
- Honda H, Lu CC, Franken EA Jr, Bonsib SM, Yuh WT and Williams RD: Renal sinus malignant lymphoma: a case report. J Comput Tomogr 12: 190-192, 1988.
- Yaman O, Soygür T, Ozer G, Arikan N and Yaman LS: Renal liposarcoma of the sinus renalis. Int Urol Nephrol 28: 477-480, 1996.
- 15. Chaabouni MN and Mhiri MN: Pseudotumoral lipomatosis of the renal sinus. Ann Urol (Paris) 27: 93-96, 1993 (In French).
- 16. Katabathina VS, Vikram R, Nagar AM, Tamboli P, Menias CO and Prasad SR: Mesenchymal neoplasms of the kidney in adults: imaging spectrum with radiologic-pathologic correlation. Radiographics 30: 1525-1540, 2010.
- Drewniak T, Rzepecki M, Juszczak K, Moczulski Z, Reczyńska K and Jakubowska M: Methodology and evaluation of the renal arterial system. Cent European J Urol 66: 152-157, 2013.
- Shetty A and Adiyat KT: Comparison between helical computed tomography angiography and intraoperative findings. Urol Ann 6: 192-197, 2014.
- 19. Carvalho JC, Thomas DG, McHugh JB, Shah RB and Kunju LP: p63, CK7, PAX8 and INI-1: an optimal immunohistochemical panel to distinguish poorly differentiated urothelial cell carcinoma from high-grade tumours of the renal collecting system. Histopathology 60: 597-608, 2012.
- 20. Kamath A, Rosenkrantz AB and Bosniak MA: MRI findings of angiomyolipoma of the renal sinus in 5 cases. J Comput Assist Tomogr 34: 915-920, 2010.
- Moch H, Artibani W, Delahunt B, Ficarra V, Knuechel R, Montorsi F, Patard JJ, Stief CG, Sulser T and Wild PJ: Reassessing the current UICC/AJCC TNM staging for renal cell carcinoma. Eur Urol 56: 636-643, 2009.
- 22. Kuzaka P, Pastewka K, Faryna J, Kuzaka B, Pypno W and Wejman J: Nested variant of urothelial carcinoma of renal pelvis-a case report. Pol J Pathol 65: 74-77, 2014.
- 23. Lin Z, Chng JK, Chong TT and Soo KC: Renal pelvis squamous cell carcinoma with inferior vena cava infiltration: Case report and review of the literature. Int J Surg Case Rep 5: 444-447, 2014.
- 24. He YF, Chen J, Xu WQ, Ji CS, Du JP, Luo HQ and Hu B: Case report. Metastatic renal cell carcinoma to the left maxillary sinus. Genet Mol Res 13: 7465-7469, 2014.
- 25. Ambrosio MR, Rocca BJ, Onorati M, Bellan C, Barbanti G, del Vecchio MT and Tripodi S: Renal sinus pseudolymphoma in a patient with multiple carcinomas: a case report and a brief review of the literature. Histol Histopathol 27: 1327-1332, 2012.
- 26. Shirotake S, Yoshimura I, Kosaka T and Matsuzaki S: A case of angiomyolipoma of the renal sinus. Clin Exp Nephrol 15: 953-956, 2011.
- 27. Choi YJ, Hwang TK, Kang SJ, Kim BK and Shim SI: Hemangiopericytoma of renal sinus expanding to the renal hilum: an unusual presentation causes misinterpretation as transitional cell carcinoma. J Korean Med Sci 11: 351-355, 1996.