A 33-year-old male farmer with progressive gingival swelling and bleeding

Editor: Husn Frayha

Authors: Taghi Azizi,* Alireza Sadeghipour,† Aliasghar Roohi,* Yalda Nilipour†

33-year-old male farmer from eastern Iran presented with progressive gingival swelling and bleeding of several months duration. His past medical history was unremarkable. Oral examination revealed gingival hypertrophy, especially of the upper jaw and several plaques and papules (cobblestone appearance) of the hard palate (Figures 1, 2). Systemic examination did not reveal any additional cutaneous lesions, enlarged lymph nodes, or hepatosplenomegaly. The complete blood count, serum electrolytes, urea, liver function tests and chest radiography were within normal limits.

- What is the likely cause of the oral lesions?
- How could the diagnosis be confirmed?

(Answer on page 268)

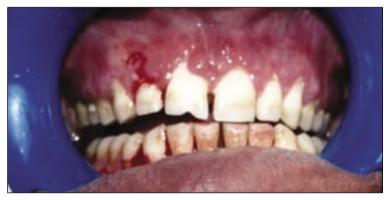

Figure 1. Gingival hypertrophy with bleeding.

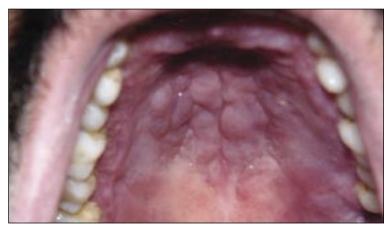

Figure 2. Cobblestone mucosa of the hard palate.

From the *Department of Pathology and Oral Medicine, Baghiatallah Hospital, †Department of Pathology, Iran University Medical Sciences, Tehran, Iran

Correspondence to: Alireza Sadeghipour, MD, Assistant Professor of Pathology Department of Pathology, Iran University Medical Sciences Rasool Akram Medical Complex Sattarkhan-Nyayesh Street P.O. Box: 14455-364 Tehran, Iran Tel: 9-821-984005 Fax: 9-821-987118 asadeghipour@yahoo.com

Accepted for publication: April 2005

Ann Saudi Med. 2005;25(3):262