

COVID-19, congenital heart disease, and pregnancy: dramatic conjunction—case report

Walkiria Samuel Avila*, Marcelo Kirschbaum , Marcela Santana Devido , and Lea Maria Macruz Ferreira Demarchi 

Instituto do Coração do Hospital das Clínicas da Faculdade de Medicina da Universidade de São Paulo, Rua Eneas Carvalho de Aguiar 44, Cerqueira Cesar, São Paulo, SP CEP 05403-000, Brazil

Received 18 February 2021; first decision 12 March 2021; accepted 5 July 2021; online publish-ahead-of-print 24 July 2021

Background

Epidemiological data from the COVID-19 pandemic report that patients with pre-existing cardiovascular disease have worse outcomes and higher mortality, and that pregnant women should be considered at high risk.

Case summary

A 25-year-old pregnant woman on the waiting list for a heart transplant, with a history of complete atrioventricular canal surgery, mitral mechanical prosthetic implant (St Jude-27), and cardiac resynchronization therapy (Boston Scientific) was hospitalized at 30 weeks of gestation for treatment of heart failure. After 7 days of hospitalization, she had a positive RT-PCR test for severe acute respiratory syndrome coronavirus 2 with progressive worsening of her clinical condition and acute foetal distress. Hence emergency caesarean section was performed. After the birth, the patient required mechanical ventilation, progressing to multiple organ system failures. Conventional inotropic drugs, antibiotics, and mechanical ventilation for 30 days in the intensive care unit provided significant clinical, haemodynamic, and respiratory improvement. However, on the 37th day, she suddenly experienced respiratory failure, gastrointestinal and airway bleeding, culminating in death.

Discussion

Progressive physiological changes during pregnancy cause cardiovascular complications in women with severe heart disease and higher susceptibility to viral infection and severe pneumonia. COVID-19 is known to incite an intense inflammatory and prothrombotic response with clinical expression of severe acute respiratory syndrome, heart failure, and thromboembolic events. The overlap of these COVID-19 events with those of pregnancy in this woman with underlying heart disease contributed to an unfortunate outcome and maternal death.

Keywords

COVID-19 • Congenital heart disease • Pregnancy • Maternal death • Heart failure • Case report

Learning points

- During pregnancy, immunological system changes increase susceptibility to the severe acute respiratory syndrome coronavirus 2 infection and can induce severe pneumonia COVID-19.
- Physiological changes in cardiovascular and coagulation systems usually cause complications in pregnant women with underlying heart diseases.
- The overlap of the COVID-19 inflammatory and prothrombotic response with those complications of heart disease during pregnancy can induce serious complications leading to maternal death.
- The management of ventilation, septic shock, and therapy for thrombosis, remain a great challenge in the third trimester of gestation.

* Corresponding author. Tel: 55 11 986354535, Email: walkiria@incor.usp.br

Handling Editor: Mohammed Al-Hijji

Peer-reviewers: Andriana Anagnostopoulou and Andreas Mitsis

Compliance Editor: Reshma Amin

Supplementary Material Editor: Katharine Kott

© The Author(s) 2021. Published by Oxford University Press on behalf of the European Society of Cardiology.

This is an Open Access article distributed under the terms of the Creative Commons Attribution License (<https://creativecommons.org/licenses/by/4.0/>), which permits unrestricted reuse, distribution, and reproduction in any medium, provided the original work is properly cited.

Introduction

Epidemiological data from severe acute respiratory syndrome coronavirus 2 (SARS-CoV-2) have documented a worse evolution of COVID-19 in pregnant women with previous heart disease.^{1–4} In fact, the physiological changes of pregnancy induce greater susceptibility to viral infections and severe COVID-19 pneumonia.^{5,6} Because of this, some are suggesting that protocols be based on the stratification of the risk of heart disease.^{7,8}

We report the case of a young woman with complex congenital heart disease who presented with COVID-19 in the third trimester of pregnancy with a catastrophic evolution.

Timeline

Data from 11 June to 20 July 2020

Day of admission—a pregnant woman in the 30th week of gestation with pre-existing heart disease was admitted for treatment of heart failure and control of non-sustained ventricular tachycardia

8th day—the patient had achieved a well-balanced clinical condition when she complained of sore throat and cough; by this time her COVID-19 test result was positive. A non-contrast chest computed tomography scan revealed bilateral ground-glass opacities in up to 25% of the lungs

12th–14th day—the patient had fever, pulse oximetry oscillating between 89% and 93% SaO₂ in room air, progressive reduction of arterial pressure, and foetal distress signs requiring emergency caesarean delivery at the 32nd week of gestation. The healthy premature baby was born with a negative RT-PCR test for severe acute respiratory syndrome coronavirus 2 infection

15th–29th day—after the delivery, the patient developed progressive multisystem organ failure, following septic shock with a significant increase in inflammatory and prothrombotic biomarkers and severe impairment of the pulmonary parenchyma. She underwent ventilation in volume control mode with standard intensive care unit ventilators followed by antibiotic therapy, amiodarone, methylprednisolone, therapeutic unfractionated heparin, and inotropic drugs

30th–36th day—the patient experienced a gradual clinical improvement in her overall condition, without fever. She was extubated and put onto non-invasive support; she remained conscious, breathing with nasal oxygen catheter and recovering physically.

37th–38th day—the patient rapidly deteriorated following massive bleeding from the digestive tract and airways. She developed tachypnoea, tachycardia, and respiratory failure requiring re-intubation; however, her condition progressed to cardiopulmonary arrest followed by death

tachycardia. She had a clinical history of complete atrioventricular canal repair at 2 years of age, which evolved with mitral regurgitation and left ventricular ejection fraction of 33% (Figure 1A and B). At 19 years of age, she underwent mechanical mitral prosthesis implantation (St Jude-27) and cardiac resynchronization therapy (Boston Scientific). Despite the cardiac interventions and optimized pharmacological treatment, she remained self-limited with New York Heart Association Class III.

In January 2020, she reported an unplanned pregnancy, in the 14th week of gestation. At that time, the multidisciplinary team recommended terminating the pregnancy, but she refused. She remained under strict obstetric and clinical care with reinforced comments about the risks of pregnancy and those inherent to anticoagulation. The therapy was maintained with carvedilol 25 mg/day, furosemide 40 mg/day, and warfarin with INR levels between 3.0 and 3.5.

However, the patient then evolved with worsening heart failure until the 30th week of gestation and required hospitalization. The initial management, which included non-invasive positive pressure ventilation, low-dose intravenous furosemide, morphine, adjusted dose of carvedilol to 75 mg/day, improved the patient's clinical condition. After a week of inpatient hospitalization, she developed a sore throat and cough, and her nasopharyngeal smear was positive for SARS-CoV-2. On examination, she had a temperature of 36°, blood pressure of 115/75 mmHg, heart rate of 85 b.p.m., and oxygen saturation of 97%. The physical examination revealed a decrease in respiratory sounds in the lung bases and a systolic murmur along the left sternal border. The laboratory values timeline, and echocardiographic and tomographic images are shown in Table 1 and Figures 1 and 2, respectively.

After 4 days of COVID-19 symptoms, the patient developed fever, myalgia, and hypotension, and she was referred to the COVID-19 intensive care unit (ICU) with a prescription for piperacillin and tazobactam, therapeutic unfractionated heparin, amiodarone, and supportive care with norepinephrine and dobutamine. The worsening of the clinical condition induced acute foetal distress and, consequently, the need for emergency caesarean delivery in the 32nd week of pregnancy. The healthy female baby weighed 1580 g, Apgar 5-7-9, and she tested negative for SARS-CoV-2 infection. The baby was discharged 15 days after birth, and at 6-month follow-up she did not have evidence of complications related to maternal COVID-19.

After delivery, the patient required mechanical ventilation, progressing to failure of multiple organs and septic shock, which were the diagnoses made by the intensive care team. A notable increase in biochemical markers (Table 1) and worsening of the lung tomographic scan were observed (Figure 2A and B). The peripheral cultures, blood cultures, and tracheal secretion were negative. The patient was sedated (midazolam, fentanyl), paralyzed with neuromuscular blockers (cisatracurium), and received lung-protective ventilation in volume control mode (low tidal volume and low driving pressure). Initially, the arterial oxygen partial pressure and fractionated oxygen concentration in the inspired ratio (PaO₂/FiO₂) was 167 with an FiO₂ of 45%, followed by titrated positive end-expiratory pressure of 8, and after a few days, she achieved PaO₂/FiO₂ of 240.

The adjusted daily prescriptions included furosemide, methylprednisolone, and antibiotic therapy with meropenem, fluconazole, polymyxin B, amikacin, and daptomycin. After being in the ICU for

Case presentation

A 25-year-old pregnant woman, on the waiting list for a heart transplant was admitted for treatment of heart failure and ventricular

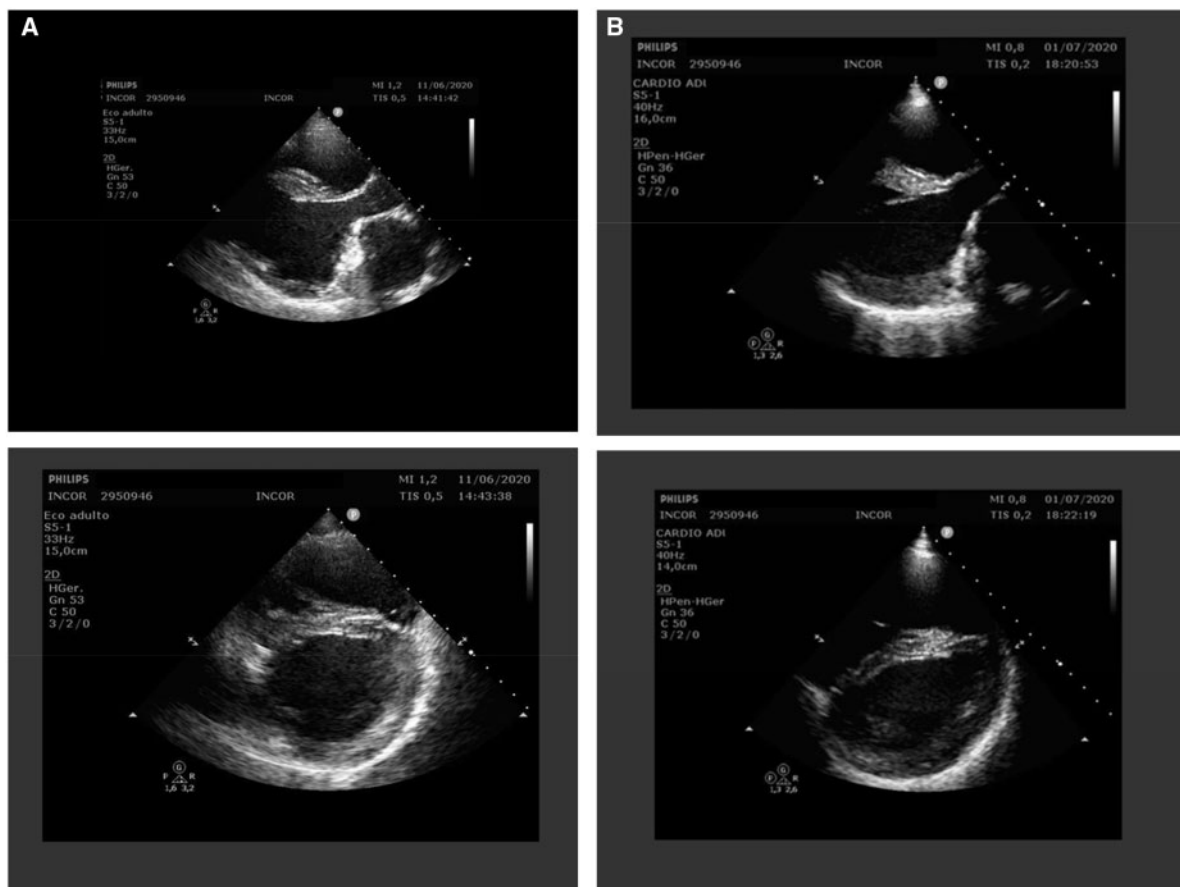

Figure 1 Transthoracic echocardiography two-dimensional images showed left ventricular diastolic diameter 58.0 mm and left ventricular ejection fraction 33.0%, right ventricle with slight dilation and moderate hypertrophy; left ventricle with marked dilation of significant systolic dysfunction with global hypokinesia (A); after 20 days of COVID-19, transthoracic echocardiography performed in an intensive care unit bed (limited window) showed no change in the measurements and left ventricular ejection fraction = 29%; (B) Simpson method.

30 days, the patient experienced significant clinical improvement and sustained haemodynamic and respiratory parameters. She was extubated with PaO₂/FiO₂ of 240, maintaining 94% oxygen saturation with a 2 L/min nasal catheter alternating with non-invasive ventilation with positive pressure. She was conscious and in good clinical condition, which allowed videoconferencing with her family. However, on the 37th day, she experienced a dramatic alteration, declining to acute respiratory failure, low cardiac output, major gastrointestinal and airway bleeding, progressing to death.

Minimally invasive necropsy guided by ultrasound (per Hospital protocol) confirmed COVID-19, showing diffuse alveolar damage, viral cytopathic effects, small pulmonary thrombi in pulmonary capillaries, acute tubular necrosis, and cerebral oedema. Placental pathological examination showed villous maturation appropriate for gestational age with frequent syncytial knots, mild fibrin depositions, and central and peripheral acute placental infarcts involving ~20% of the villous tissue. No chronic histiocytic inter villitis or deciduous acute inflammation were noted, as shown in Figure 3.

Discussion

This case illustrates the disastrous outcome of SARS-CoV-2 infection in a young woman with high-risk congenital heart disease who suffered the impact of COVID-19 during pregnancy. Usually, our approach for pregnant women with complex congenital heart disease that includes hospitalization, therapeutic optimization of heart failure, and strict control of anticoagulation, has enabled maternal survival and successful delivery.⁹ However, in this case, the maternal evolution was modified by the SARS-CoV-2 infection and its subsequent complications.

COVID-19's advance from mild-moderate to severe COVID-19 over 5 days observed in this patient was in agreement with a typical timeline reported in the literature for hospitalized patients.¹⁰ Moreover, a decrease in total lung capacity and thoracic compliance imposed by the third trimester of gestation contributed to the rapid evolution to diffuse and bilateral devastation of the lung parenchyma and severe respiratory failure (Figure 2A and B).

Another grave complication was septic shock. In fact, a cohort study showed that a group of COVID-19 non-survivors had a significant

Table 1 Laboratory results at various timepoints presentation

Days of disease	Hemoglobin	Leucogram	Platelets	Urea	Creatinine	D-Dimer	CRP	Troponin I	Troponin T	NT-proBNP
NR	12-15.5 mg/dL	(/mm ³)	(1000/mm ³)	(mg/dL)	(mg/dL)	(ng/mL)	(mg/L)	(ng/L)	(ng/L)	(pg/mL)
		3500-10500	150-450	15-39	0,55-1,02	<500	<5			NR<125
1		10940	246	12	0,47	711	20			
4								35		
6								43		
7								235		
8	6,5	45540	201	97	2,57	-	180,7	130		
10	7,3	36000	252	112	3,29	11585	206,7	106		
12	9,4	36810	390	160	4,63	17328	1259,7	141		
16	8,5	36700	704	264	2,09	17752	192,6			
17	7,6	39570	870	297	2,1	20000	130,9			17862
21	7,7	47840	588	222	1,76	7643	227		142	13312
22	7,9	45020	601	233	1,71	37317	221			10235
25	8,4	34160	468	154	1,44	20019	92			14394
26	7,7	32540	390	155	1,9	15224	140		135	16264
27	8,1	40780	409	173	2,04	16066	147		158	11043
28	7,7	34770	343	195	1,82	7537	222		143	
31	6,4	36910	203	206	1,49	4860	98			5061
33	7,6	25500	123	159	1,16	3902	492			

Troponin I and T by eletroquimioluminescence method.

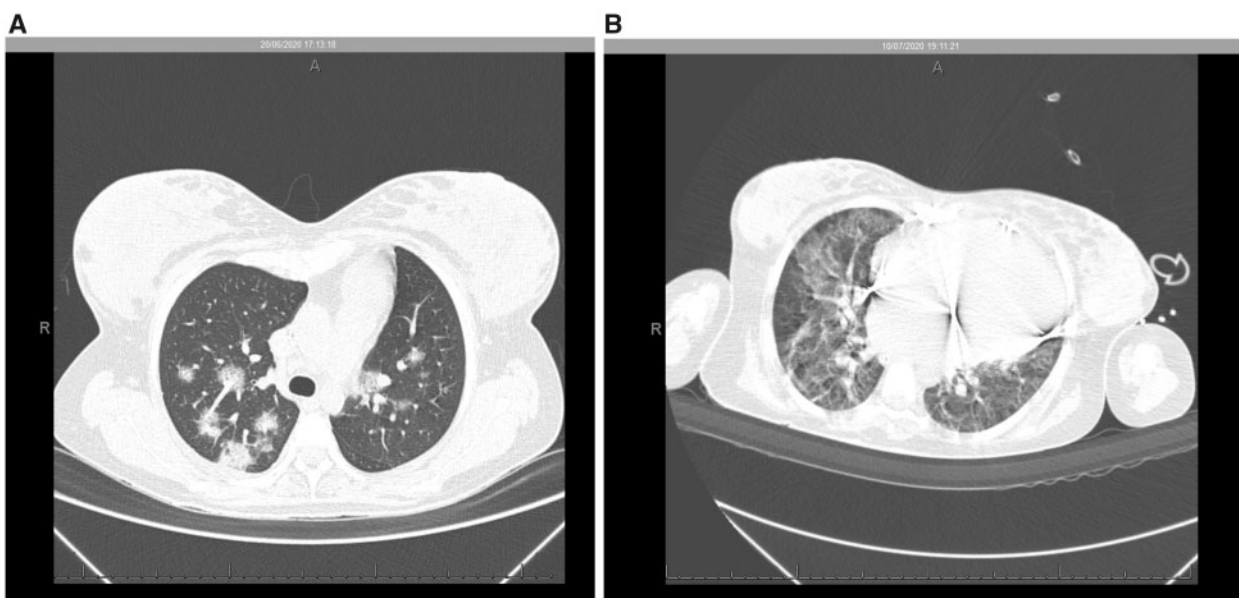

Figure 2 Non-contrast chest computed tomography scan demonstrated multiple ground-glass opacities associated with thickening of interlobular septal and thin interlaced reticulum, with bilateral multifocal distribution and peripheral and posterior predominance, with extent of lung involvement estimated visually of <50% (A). Nineteen days after a positive COVID-19 test, an increase was observed in multiple ground-glass pulmonary opacities, in addition to sparse foci of consolidation, with bilateral multifocal distribution, the extent of pulmonary involvement, estimated visually to be >50% (B).

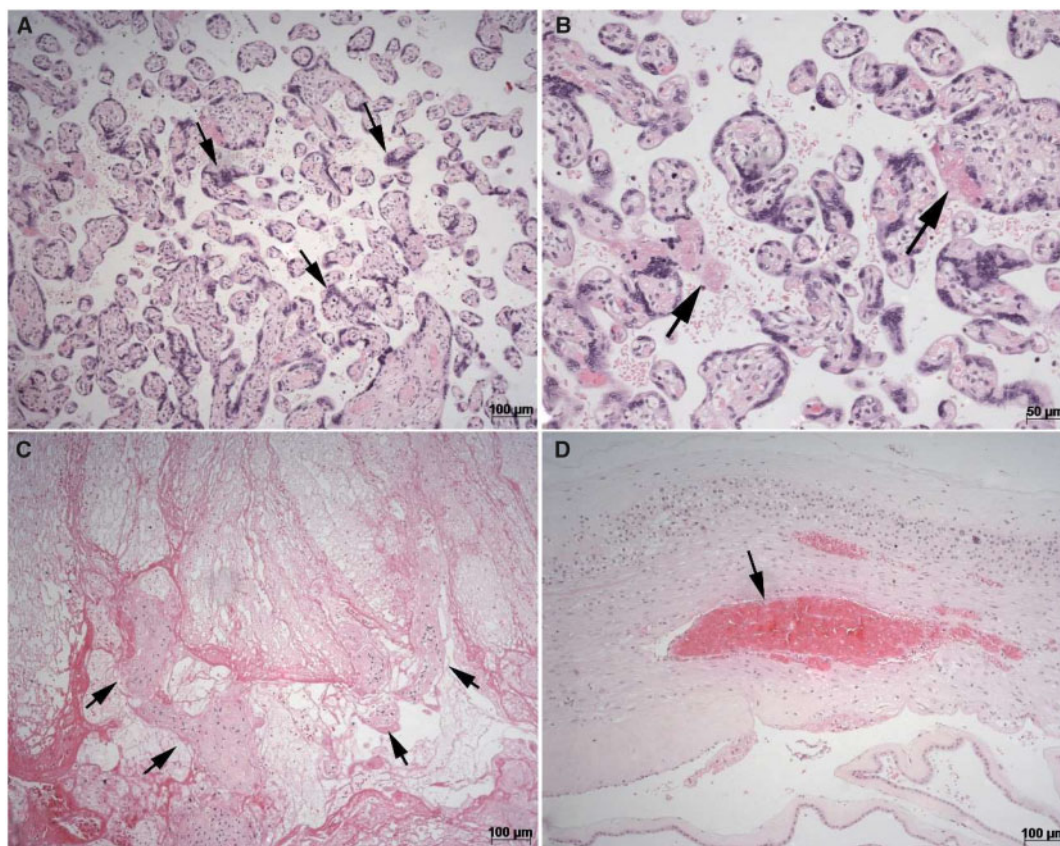

Figure 3 Photomicrographs of placenta histological sections stained by haematoxylin and eosin method: (A) chorionic villous showing increased syncytial knots (arrows) (magnification $\times 100$). (B) Focal and mild perivillous fibrin depositions (arrows) (magnification $\times 200$). (C) Central acute placental infarct showing necrotic villous (arrows) (magnification $\times 100$). (D) Acute thrombosis in chorionic membranes (arrows) (magnification $\times 100$).

prevalence of sepsis and septic shock.¹¹ In practice, antibiotic therapy is included in the basic treatment in most patients diagnosed with COVID-19. However, there is insufficient evidence for virus-induced septic shock in patients with COVID-19. This patient, for example, had high levels of white blood cells and PCR despite several negative cultures. Currently, there is an open question about the consumption of some antibiotics in the absence of bacterial infection leading to an inflammatory storm by direct and indirect routes. In fact, studies have supported the restrictive use of antibiotics, and stopping them in patients with culture tests showing no signs of bacterial pathogens.¹²

In this patient, three thrombogenic factors were combined, including the prothrombotic state of COVID-19, hypercoagulability of pregnancy, and thrombogenicity of mechanical valve prostheses, each contributing to the great risk of thromboembolic events.¹³ Actually, elevated D-dimer predicted a poor maternal prognosis; therefore, the continuous use of therapeutic unfractionated heparin was mandatory.¹⁴

The bleeding that preceded this maternal death is also described in severely ill patients. The coagulopathy mechanisms in COVID-19 are not fully understood, but the tendency to bleed is uncommon. Major bleeding was frequent in critically ill patients using therapeutic unfractionated heparin, particularly at the gastrointestinal site, as occurred in this case.¹⁵

The pathological findings in the placenta showed poor vascular perfusion without inflammatory signals of infection by SARS-CoV-2. Vertical transmission seems to be possible but occurs in a minority of cases of maternal COVID-19 infection in the third trimester.¹⁵

Women with high-risk heart disease should always be discouraged from becoming pregnant, which should be stressed in the COVID-19 era.⁸

Lead author biography



Walkiria Samuel Avila has completed PhD from the Faculdade de Medicina da Universidade de São Paulo (FMUSP). She is a Coordinator of the Heart Disease and Pregnancy Research at Instituto do Coração do Hospital das Clínicas-FMUSP. She is a Member of the Deliberative Council of the Department of Cardiology of Women of the

Brazilian Society of Cardiology. She is a Fellow of European Heart Society (FESC).

Supplementary material

Supplementary material is available at *European Heart Journal - Case Reports* online.

Slide sets: A fully edited slide set detailing this case and suitable for local presentation is available online as [Supplementary data](#).

Consent: The authors confirm that written consent for submission and publication of this case report including images and associated text has been obtained from the patient in line with COPE guidance.

Conflict of interest: None declared.

Funding: None declared.

Acknowledgements

Estela Azeka (MD, PhD) was involved in monitoring the patient since the patient's childhood; Ludhmila Abrahão Hajjar (MD, PhD) supervised and cared for the patient during her stay in the ICU; the obstetric team at the Hospital das Clínicas of the Faculty of Medicine of the University of São Paulo for obstetric care and delivery of the baby; Dr Protasio Lemos da Luz for reviewing the manuscript.

References

- Ssentongo P, Ssentongo AE, Heilbrunn ES, Ba DM, Chinchilli VM. Association of cardiovascular disease and 10 other pre-existing comorbidities with COVID-19 mortality: a systematic review and meta-analysis. *PLoS One* 2020;**15**:e0238215.
- World Health Organization (WHO). Coronavirus Disease (COVID-19) Pandemic. <https://www.who.int/emergencies/diseases/novel-coronavirus-2019> (23 April 2020).
- Schwartz DA, Graham AL. Potential maternal and infant outcomes from (Wuhan) Coronavirus 2019-nCoV infecting pregnant women: lessons from SARS, MERS, and other human coronavirus infections. *Viruses* 2020;**12**:194.
- Phoswa W, Khaliq OP. Is pregnancy a risk factor of COVID-19? *Eur J Obstet Gynecol Reprod Biol* 2020;**252**:605–609.
- Takemoto MLS, Menezes MO, Andreucci CB, Knobel R, Sousa LAR, Katz L. Maternal mortality and COVID-19. *J Matern Fetal Neonatal Med* 2020;**16**:1–7.
- Brasil. Ministério da Saúde/Secretaria de Vigilância em Saúde/Coordenação Geral do Programa Nacional de Imunizações/Grupo Técnico-Influenza. Brasília; Maio; 2020.
- Marques-Santos C, Avila WS, Carvalho RCM, Lucena AJG, Freire CMV, Alexandre ERG et al. Position statement on COVID-19 and pregnancy in women with heart disease department of women cardiology of the Brazilian Society of Cardiology—2020. *Arq Bras Cardiol* 2020;**115**:975–986.
- Diller GP, Gatzoulis MA, Broberg CS, Aboulhosn J, Brida M, Schwerzmann M et al. Coronavirus disease 2019 in adults with congenital heart disease: a position paper from the ESC working group of adult congenital heart disease, and the International Society for Adult Congenital Heart Disease. *Eur Heart J* 2021;**42**:1858–1865.
- Avila WS, Rossi EG, Ramires JA, Grinberg M, Bortolotto MR, Zugaib M et al. Pregnancy in patients with heart disease: experience with 1,000 cases. *Clin Cardiol* 2003;**26**:135–142.
- Wang F, Qu M, Zhou X, Zhao K, Lai C, Tang Q et al. The timeline and risk factors of clinical progression of COVID-19 in Shenzhen, China. *J Transl Med* 2020;**18**:270.
- Hantoushzadeh S, Norooznezhad AH. Possible cause of inflammatory storm and septic shock in patients diagnosed with (COVID-19). *Arch Med Res* 2020;**51**:347–348.
- Sieswerda E, de Boer MGJ, Bonten MMJ, Boersma WG, Jonkers RE, Aleva RM et al. Recommendations for antibacterial therapy in adults with COVID-19—an evidence based guideline. *Clin Microbiol Infect* 2021;**27**:61–66.
- Iba T, Levy JH, Levi M, Thachil J. Coagulopathy in COVID-19. *J Thromb Haemost* 2020;**18**:2103–2109.
- Nadkarni GN, Lala A, Bagiella E, Chang HL, Moreno PR, Pujadas E et al. Anticoagulation, bleeding, mortality, and pathology in hospitalized patients with COVID-19. *J Am Coll Cardiol* 2020;**76**:1815–1826.
- Kotlyar AM, Grechukhina O, Chen A, Popkhadze S, Grimshaw A, Tal O et al. Vertical transmission of coronavirus disease 2019: a systematic review and meta-analysis. *Am J Obstet Gynecol* 2021;**224**:35–53.e3.