

Objective image analysis of non-magnifying image-enhanced endoscopy for diagnosis of small depressed early gastric cancers



Authors

Jiro Watari¹, Masaya Kobayashi¹, Keisuke Nakai¹, Chiyomi Ito¹, Akio Tamura¹, Tomohiro Ogawa¹, Takahisa Yamasaki¹, Takuya Okugawa¹, Takashi Kondo¹, Tomoaki Kono¹, Katsuyuki Tozawa¹, Toshihiko Tomita¹, Tadayuki Oshima¹, Hirokazu Fukui¹, Takeshi Morimoto², Hiroto Miwa¹

Institutions

- 1 Division of Gastroenterology, Department of Internal Medicine, Hyogo College of Medicine, Nishinomiya, Japan
- 2 Department of Clinical Epidemiology, Hyogo College of Medicine, Nishinomiya, Japan

submitted 17.4.2018

accepted after revision 31.7.2018

Bibliography

DOI <https://doi.org/10.1055/a-0735-9317> |
Endoscopy International Open 2018; 06: E1445–E1453
© Georg Thieme Verlag KG Stuttgart · New York
ISSN 2364-3722

Corresponding author

Jiro Watari, MD PhD, Division of Gastroenterology,
Department of Internal Medicine, Hyogo College of
Medicine, 1-1, Mukogawa-cho, Nishinomiya, Hyogo 663-
8501, Japan
Fax: +81-798-456661
watarij@hyo-med.ac.jp

ABSTRACT

Background Gastric cancers (GC) after *H. pylori* eradication are difficult to diagnose even by magnifying narrow-band imaging (NBI) or blue laser imaging (BLI) endoscopy. Little is known with regard to non-magnifying (NM)-NBI/

BLI for early GC so we examined the efficacy of NM-NBI/BLI for early GC diagnosis.

Methods We retrospectively analyzed the images of 29 small (≤ 1 cm) intramucosal GC that had been treated with endoscopic submucosal dissection and 137 benign depressed lesions (BDLs). The brightness and shape of the GCs and BDLs by NM-NBI/BLI were assessed with ImageJ software.

Results The NBI/BLI-index, which indicates the brightness of NBI/BLI for visualization, was significantly higher in GC than BDLs in both the *H. pylori*-infected ($P=0.009$) and -eradicated group ($P<0.0001$), indicating that GC exhibited brighter colors than the normal surrounding mucosa. The C-index, which refers to the circularity of the lesion, was also significantly higher in GC than BDLs in both *H. pylori*-infected ($P=0.006$) and -eradicated cases ($P=0.004$). Based on receiver-operating characteristic curve analysis, cutoff values for the NBI/BLI- and C-indices for GC were 1.04 and 0.58 in the *H. pylori*-infected cases, and 0.98 and 0.64 in the *H. pylori*-eradicated cases. With the reference value of the NBI/BLI-index set at ≥ 0.69 with the C-index at ≥ 0.21 in the *H. pylori*-infected and the NBI/BLI-index at ≥ 0.80 with the C-index at ≥ 0.32 in the *H. pylori*-eradicated cases, both the sensitivity and negative predictive value for early GC were 100%. A high NBI/BLI-index tended to be associated with a wide length of the intervening part histologically in the *H. pylori*-eradicated cases ($P=0.09$).

Conclusions The small depressed-type early GC had brighter color and rounder shape compared to BDLs in both *H. pylori*-infected and -eradicated cases. The NBI/BLI- and C-indices calculated by the image analysis may facilitate identification of small depressed-type GC.

Introduction

It has been postulated that *Helicobacter pylori* (*H. pylori*) infection causes gastric cancer (GC) [1]. In 2013, in order to prevent the development of GC, the national health insurance program in Japan began to cover eradication therapy for patients with endoscopically diagnosed chronic gastritis caused by *H. pylori*

infection [2]. Similarly, in 2014 the International Agency for Research on Cancer Working Group Report recommended that all countries explore the possibility of introducing population-based *H. pylori* screening and treatment programs as a strategy for GC prevention [3]. However, long-term studies from Japan showed that eradication of *H. pylori* does not substantially alter the risk of development of GC [4, 5].

Based on many studies, it is evident that magnifying narrow-band imaging (NBI) is useful for the accurate diagnosis of GCs – even for small, depressed-type intramucosal GCs [6–9]. It was reported that the macroscopic appearance of gastric neoplasms, including GC and adenoma, was altered by *H. pylori* eradication therapy [10, 11]. Several research groups subsequently reported that GCs are difficult to diagnose after *H. pylori* eradication even by magnifying NBI endoscopy because of their indistinct borders and/or lack of obviously cancerous characteristics [12–15]. The reason for this may be because an epithelium with low grade atypia or a non-neoplastic epithelium on GC tissue frequently covers the surface; in addition, the surface structure was found to have a “gastritis-like” appearance in 44% of a series of GCs after *H. pylori* eradication [12]. The features of GC detected after successful eradication therapy were as follows: small lesion size, location in the non-cardiac part of the stomach, a depressed type, and differentiated histology [16].

It was reported recently that magnifying blue laser imaging (BLI), a novel image-enhanced endoscopy (IEE) modality, provided a better diagnostic performance for early GC than conventional endoscopy with white-light imaging, and the diagnostic effectiveness of magnifying BLI was described as similar to that of magnifying NBI [17]. However, although endoscopic systems equipped with NBI and BLI are widely used, only a limited number of cases are subjected to magnifying NBI/BLI endoscopy, even in hospitals specializing in gastroenterology. Therefore, many gastroenterologists and endoscopists may be using a conventional non-magnifying (NM)-NBI/BLI endoscope, which lacks a magnification function, to screen for early GC. There is unfortunately no reported research on the conventional NM-NBI/BLI of small (≤ 1 cm) early GC. Therefore, the primary end point of this study was to retrospectively investigate NM-NBI/BLI findings to discriminate depressed-type GCs from benign depressed lesions (BDLs) in *H. pylori*-infected and -eradicated cases using an image analysis system. Secondary end points were (1) to analyze cutoff indices of NM-NBI/BLI findings for GC diagnosis, and (2) to elucidate the association between NBI/BLI findings and histological architectures in GCs.

Materials and methods

This study complied with the Standards for the Reporting of Diagnostic Accuracy Studies (STARD) initiative [18] and the Declaration of Helsinki. The Ethics Committee of Hyogo College of Medicine approved this study protocol (No.2532). Written informed consent was obtained from all patients who underwent an endoscopic procedure.

Patients

Between April 2013 and March 2017, 346 consecutive patients with a total of 403 early GCs were treated with endoscopic submucosal dissection (ESD) at Hyogo College of Medicine Hospital. Among these patients, we enrolled those with images of (1) small (≤ 1 cm) depressed-type intramucosal GCs, (2) histologically differentiated-type GCs, and (3) patients whose *H. pylori* status had been confirmed. Patients with multiple GCs were excluded. ► **Fig. 1** shows a flow chart of the study patients. As can



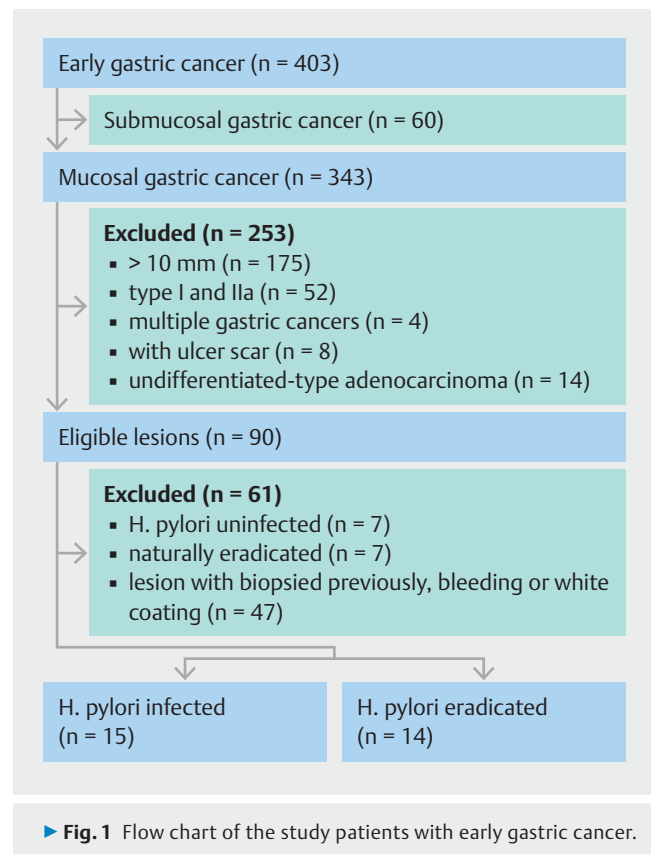

be seen, 29 consecutive GC cases (the GC group) were evaluated. In addition, among the 15 713 patients who had been endoscopically diagnosed as having chronic atrophic gastritis during the same period at the same hospital, 166 patients with BDLs (the BDL group, i. e. the control group) whose *H. pylori* status had been confirmed were selected.

In the BDL group, 47 lesions were positive for *H. pylori* and 90 were eradicated. The BDLs, i. e. depressed erosions, raised erosions, and areas of patchy redness, were endoscopically defined based on the Kyoto Classification of Gastritis [19] and were confirmed histologically as benign lesions. Lesions that underwent a biopsy before the detection of GC or BDLs were excluded because a biopsy causes morphological and color changes of the lesions due to the regenerative reaction. Lesions with bleeding or with a white coating were also excluded, because these conditions make the accurate judgment of IEE images difficult.

Endoscopy procedure and histology

All individuals underwent NBI or BLI endoscopy (endoscopes: GIF-Q260, H260, H260Z, H290, HQ290 or H290Z; EG-L590WR or -L600ZW) with an electronic endoscopic system (Elite CV-290: Olympus Medical Systems, Tokyo; LASEREO: Fujifilm Holdings, Tokyo). The histology, macroscopic type, and depth of invasion in the resected materials obtained by ESD and biopsy specimens fulfilled the gastric cancer criteria of the Japanese Gastric Cancer Association [20].

Image analysis

To assess the NM-NBI/BLI findings objectively, the NBI/BLI of the GCs and BDLs that underwent ESD or a biopsy was quantified with an image-analytical software program as described previously [21]. Briefly, NBI/BLI images were converted into Joint Photographic Expert Group images, and then the GC and BDL areas on the images were manually traced with an image-analytical software program (ImageJ, ver. 1.48; U.S. National Institutes of Health, Bethesda, MD, United States). Using the default method, i.e. the “Measure” tool in the “Analyze” menu, the mean gray value (MGV) of the lesion was calculated, and the MGV of the perilesional normal mucosa, which corresponds to the peripheral elevation surrounding the depressed area, was also measured. The ratio of the MGV of the GC or BDL areas against that of the perilesional areas was defined as the NBI/BLI index (► **Fig. 2**; note, a brighter image has a higher NBI/BLI-index).

In addition, the values for shape descriptors of the GCs and BDLs were also calculated for assessment of their shapes. Briefly, using the default tool “Measure” under the “Analyze” menu, “Circ.” was adopted as the circularity index (C-index). The C-index value of a perfect circle is 1; as the shape deviates from perfectly circular, the C-index value decreases (► **Fig. 2**). The C-index thus indicates an overall irregular shape for an entire lesion, but not local irregularities of the lesion edge. This quantification was performed by a laboratory assistant (C.I.) who did not have any medical knowledge about endoscopies or GC, and did not have any information on the patients’ original diagnosis or treatment.

Evaluation of histological architecture

The histopathological images of GCs resected by ESD were evaluated using cellSens Standard software, ver. 1.8.1 (Olympus, Tokyo). In accordance with a previous report [22], we analyzed the characteristics of the histopathological findings. Namely, an endoscopist who was not aware of the information on the NBI/BLI-index randomly selected three areas of the intervening parts and crypts in the cancerous area, and measured the length of the intervening part and the depth of the crypt in each lesion. Briefly, the length of the intervening part was defined as the distance between the crypt and adjacent crypt. The depth of the crypt was defined as the distance between the bottom of the crypt and the line that connects the top of the crypt structure (► **Fig. 3**).

Diagnosis of *H. pylori* status

The *H. pylori* status was analyzed in each patient by three methods: Giemsa staining, urea breath test, and measurement of the serum level of *H. pylori*-IgG antibodies with an enzyme-linked immunosorbent assay (ELISA) kit using the E plate test (Eiken Kagaku, Tokyo, Japan). A patient was regarded as positive for *H. pylori* if the result of at least one of these methods was positive.

We divided the patients into three groups by *H. pylori* status: current infection, past infection, and uninfected. We also subdivided the patients with past infection into two groups: those with successful *H. pylori* eradication and those with an unknown



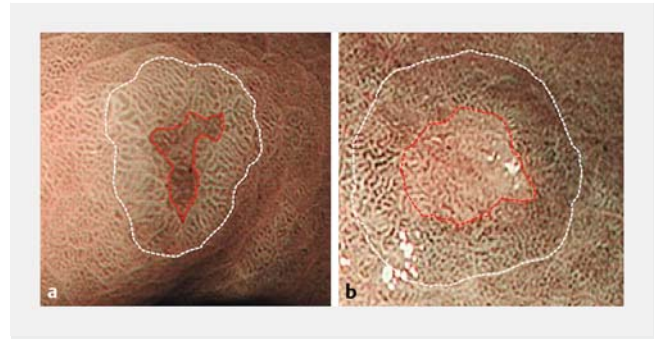

► **Fig. 2** Image analysis of NBI/BLI- and C-indices. The mean gray value (MGV) was calculated in the depressed area surrounded by the red dotted line, and the MGV of the perilesional area was also determined in the region between the red dotted line and the white dotted line. **a** In this lesion diagnosed as a benign depressed lesion (BDL) by biopsy, the NBI/BLI- and C-indices were 0.80 and 0.40, respectively. **b** In this gastric cancer case, the depressed area appears more brightly colored than the surrounding mucosa on magnifying endoscopy in the NBI/BLI mode. The NBI/BLI-index and C-index were 1.30 and 0.92, respectively, and thus higher than the values in the BDL.



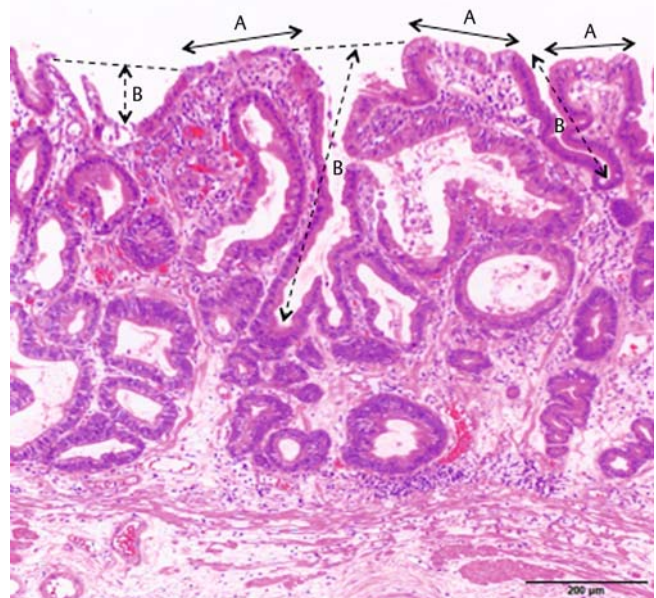

► **Fig. 3** Measurement of the histological architecture. A, intervening parts; B, crypt depth defined as the distance between the bottom of the crypt and the dotted line that connects the top of the crypt structures.

history of *H. pylori* eradication (naturally eradicated patients). *H. pylori*-uninfected patients were defined as those showing negative results in *H. pylori* examinations and having no atrophic findings on endoscopy based on the Kyoto Classification of Gastritis [19]. In this study, we excluded the *H. pylori*-uninfected patients and the patients who were suspected of naturally eradicated *H. pylori*, since other high-sensitivity and high-specificity tests for *H. pylori* such as biopsy PCR and fluorescence in situ hybridization [23] were not performed, and thus *H. pylori*

► **Table 1** Clinical characteristics of the *H. pylori*-infected and -eradicated cases.

	<i>H. pylori</i> -infected cases			<i>H. pylori</i> -eradicated cases		
	GC	BDLs	<i>P</i> value	GC	BDLs	<i>P</i> value
No. of lesions	15	47		14	90	
Age, mean ± SD, y	68.8 ± 11.1	63.9 ± 15.1	0.26	71.2 ± 6.5	67.6 ± 9.4	0.21
Female, no. (%)	3 (20.0)	11 (28.6)	0.74	3 (21.4)	26 (34.2)	0.37
Tumor size, mean ± SD, mm	7.2 ± 1.64	–		6.2 ± 2.71	–	0.84 ¹
Location						
▪ Upper third	2	7	0.92	2	11	0.74
▪ Middle third	6	16		7	54	
▪ Lower third	7	24		5	25	
▪ Lesser curvature	3	18	0.44	7	45	0.65
▪ Greater curvature	8	16		1	10	
▪ Anterior wall	2	4		2	5	
▪ Posterior wall	2	9		4	30	

GC, gastric cancer; BDLs, benign depressed lesions; SD, standard deviation.
¹ Indicates tumor size between *H. pylori*-infected and -eradicated cases.

► **Table 2** IEE indices in the *H. pylori*-infected and -eradicated cases.

	<i>H. pylori</i> -infected cases			<i>H. pylori</i> -eradicated cases		
	GC	BDLs	<i>P</i> value	GC	BDLs	<i>P</i> value
NBI/BLI-index	1.03 ± 0.19	0.89 ± 0.11	0.009	1.06 ± 0.13	0.87 ± 0.10	<0.0001
C-index	0.66 ± 0.18	0.52 ± 0.15	0.006	0.67 ± 0.19	0.49 ± 0.17	0.004

IEE, image-enhanced endoscopy; GC, gastric cancer; BDLs, benign depressed lesions.

infection could not be completely ruled out in these individuals. We analyzed the images of GC and BDLs only in patients with current infection of *H. pylori* or with successful eradication of *H. pylori*.

Statistical analysis

Continuous and categorical data were reported as means and standard deviations (SDs). The data were assessed by the Mann-Whitney *U* test for continuous variables and the chi-squared test or Fisher's exact test for categorical variables between two independent groups. To identify the NBI/BLI- and C-indices indicating the highest diagnostic performance for GC, we performed a receiver operating characteristic (ROC) curve analysis. The area under the ROC curve (AUC) was calculated, and the point with the largest AUC was defined as the point that had the greatest association with GC. Optimal cutoff points were determined on the basis of the maximum values of the Youden index, calculated as [sensitivity + specificity – 1], and the minimum values of the square root of [(1 – sensitivity)² + (1 – specificity)²], which indicates the minimum distance from the upper left corner to the point on the ROC curve [24]. In the current study, we used the ROC curve analysis to evaluate the

efficiency of the differential diagnosis between GC and BDLs by NBI/BLI- and C-indices in the *H. pylori*-infected and -eradicated cases. We used SPSS ver. 22.0 software (IBM Corp., Armonk, NY, United States) or GraphPad Prism5 (GraphPad Software, La Jolla, CA, United States) for all analyses. Two-tailed *P* values less than 0.05 were considered to be statistically significant.

Results

Patients

► **Table 1** summarizes the clinical characteristics of the cases. There were no statistically significant differences in the mean age, gender ratio, or lesion location of patients between GC and BDLs in either the *H. pylori*-infected or -eradicated cases.

NBI/BLI- and C-indices in the GC and BDL cases

The mean NBI/BLI- and C-indices were significantly higher in the GC group than in the BDL group, in both *H. pylori*-infected and -eradicated cases (*P* = 0.009 in GC and *P* < 0.0001 in BDLs for the NBI/BLI-index; *P* = 0.006 in GC and *P* = 0.004 in BDLs for the C-index) (► **Table 2**). These results indicate that GCs are brighter than the surrounding mucosa and rounder in shape



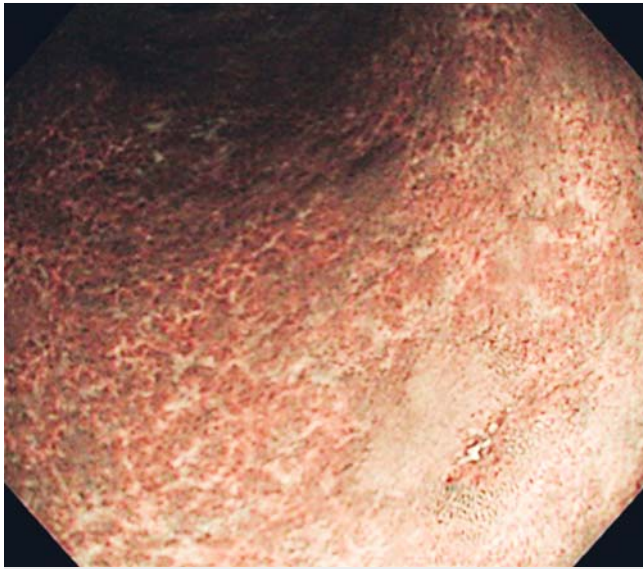

► **Fig. 4** Representative non-magnifying NBI image of *H. pylori*-infected gastric cancer. The depressed area is brighter than the surrounding area. The NBI/BLI-index and C-index were 1.11 and 0.81, respectively.



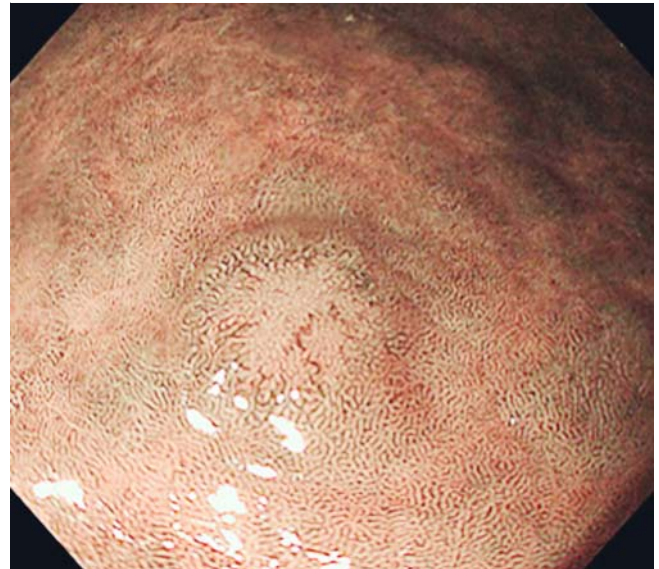

► **Fig. 5** Representative gastric cancer case after *H. pylori* eradication. The depressed area is a relatively bright area compared to the surrounding area. The NBI/BLI-index and C-index were 1.26 and 0.86, respectively.

than BDLs in both the *H. pylori*-infected and -eradicated cases (► **Fig. 1**, ► **Fig. 4**, and ► **Fig. 5**).

Association between the NBI/BLI-index or C-index and GC or BDLs

The ROC curve for the differential diagnosis between GC and BDLs by the NBI/BLI- and C-indices in the *H. pylori*-infected and -eradicated cases is shown in ► **Fig. 6**. The resulting cutoff value of the NBI/BLI-index was 1.04 (AUC=0.72, sensitivity 60.0%, specificity 89.4%, and $P=0.0001$) and that of the C-index was 0.58 (AUC=0.74, sensitivity 80.0%, and specificity 66.0%) for GC in the *H. pylori*-infected cases. In the *H. pylori*-eradicated cases, the thresholds for GC were 0.98 in the NBI/BLI-index (AUC=0.91, sensitivity 92.9%, and specificity 92.2%) and 0.64 in the C-index (AUC=0.74, sensitivity 71.4%, and specificity 77.8%) (► **Table 3**). The NBI/BLI and C-indices, which were ≥ 1.04 and ≥ 0.58 in the *H. pylori*-infected cases, and ≥ 0.98 and ≥ 0.64 in the *H. pylori*-eradicated cases, were significant predictors of GCs (odds ratio [OR]=69.0, 95% confidence interval [CI] 3.57–17.03, $P<0.0001$ in the *H. pylori*-infected cases; OR=52.2, 95%CI 5.54–34.39, $P<0.0001$ in the *H. pylori*-eradicated cases).

Diagnostic accuracy at various thresholds of the NBI/BLI- and C-indices in the *H. pylori*-infected and -eradicated cases

In 2012, the American Society for Gastrointestinal Endoscopy (ASGE) established recommended thresholds for the Preservation and Incorporation of Valuable Endoscopic Innovations (PIVI) to eliminate the need for random mucosal biopsies during the endoscopic surveillance of patients with a non-dysplastic Barrett's esophagus. According to the PIVI document released by the ASGE, the recommended performance thresholds

were as follows: imaging technology with targeted biopsies should have a per-patient sensitivity of $\geq 90\%$ and a negative predictive value (NPV) of $\geq 98\%$ for detecting high grade dysplasia or early esophageal adenocarcinoma, compared with the current standard protocol [25]. Thus, based on these thresholds—because there is no PIVI document with regard to GC—we analyzed the diagnostic accuracy of GC by applying a few useful cutoff points of the NBI/BLI- and C-indices as diagnostic parameters for GC (► **Table 4**). When we set the reference values of the NBI/BLI-index for GC at ≥ 0.69 with the C-index at ≥ 0.21 in the *H. pylori*-infected cases, and the values of the NBI/BLI-index at ≥ 0.80 with the C-index at ≥ 0.32 in the *H. pylori*-eradicated cases, the sensitivity and NPV for early GC were both 100%.

Relationship between NBI/BLI-index and histological architecture

From the group of patients with GC who underwent resection by ESD, we selected 20 resected specimens for which the histological architecture could be correctly examined in sagittal sections. The length of the intervening part and the depth of crypts (► **Fig. 3**) did not show a significant difference in cutoff points of the NBI/BLI-index between <1.04 and ≥ 1.04 in the *H. pylori*-infected cases (► **Table 5**). In the *H. pylori*-eradicated cases, however, the length of the intervening parts tended to be wider in lesions with ≥ 0.98 as the cutoff point compared to those with <0.98 as the cutoff point ($P=0.09$), but the depth of crypts was not significantly different.



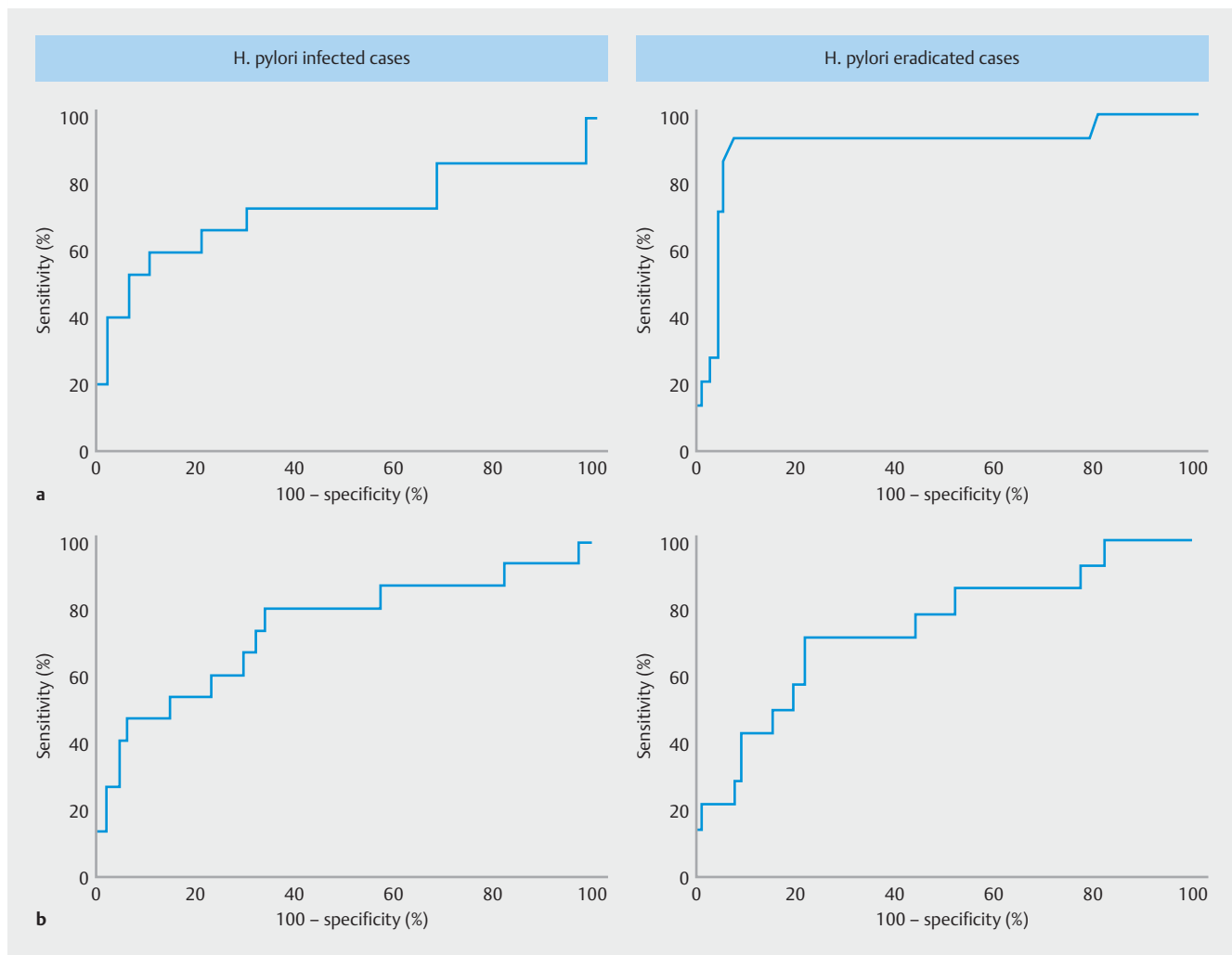

► **Fig. 6** Receiver operating characteristic curve of the NBI/BLI-index (a) and C-index (b) values of gastric cancer in the *H. pylori*-positive cases and *H. pylori*-eradicated cases. The curve is plotted as the sensitivity (y-axis) and (100 – specificity) (x-axis).

Discussion

GC after *H. pylori* eradication is often difficult to diagnose, even by magnifying NBI/BLI endoscopy [11–15]. However, the present study clearly demonstrated the possibility of detecting small depressed-type early GCs in both *H. pylori*-infected and -eradicated cases by NM-NBI/BLI endoscopy with objective indicators.

Several recent studies reported the potential quantitative diagnosis of early GC by computer-aided/computer-based diagnosis and deep learning [26–29]. However, those studies investigated the identification and delineation of early GCs using magnifying NBI or BLI, and they did not suggest a region of interest during NM-endoscopy, nor did they attempt to capture GCs during such screening NM-endoscopy using IEE [26–29].

Our present analyses revealed that both NBI/BLI- and C-indices calculated using NM-NBI/BLI images were significantly higher in the GC group than in the BDL group in both the *H. pylori*-infected and -eradicated cases, indicating that (1) the depressed area in GCs is a relatively bright color against the color

of the surrounding perilesional area, and (2) GCs are rounder in shape than BDLs. However, the AUC of the NBI/BLI-index was sufficiently higher in the *H. pylori*-eradicated cases (0.91) than in the *H. pylori*-infected cases (0.72). Like the NBI/BLI-index, the C-index also showed a high accuracy rate for GC diagnosis in the *H. pylori*-eradicated cases (76.9%) when the appropriate cutoff point was applied. Commonly, early depressed-type GC, especially differentiated-type adenocarcinoma, exhibits a reddish and irregularly shaped depression [30,31]. Although the irregularity, i.e. the spine-like appearance, at the edge of the depression is a predictive indicator of depressed GC, the C-index evaluated in our study indicates the irregular shape of the entire lesion rather than just its edge.

Based on the established PIVI thresholds for imaging in Barrett's esophagus [25], lesions with high sensitivity and a high NPV (such as the NBI/BLI-index of ≥ 0.69 with the C-index at ≥ 0.21 in the *H. pylori*-infected cases and the NBI/BLI-index of ≥ 0.80 with the C-index at ≥ 0.32 in the *H. pylori*-eradicated cases) should be biopsied in order to compensate for low specificity (4.3–34.4%) and accuracy (27.4–43.3%). Since the diag-

► **Table 3** Parameters of the ROC curves for gastric cancer diagnosis.

	<i>H. pylori</i> -infected cases		<i>H. pylori</i> -eradicated cases	
	NBI/BLI-index	C-index	NBI/BLI-index	C-index
Cutoff point	1.04	0.58	0.98	0.64
AUC	0.72	0.74	0.91	0.74
SE	0.09	0.08	0.05	0.08
95%CI	0.54 – 0.91	0.58 – 0.90	0.81 – 1.02	0.59 – 0.89
<i>P</i> value	0.009	0.006	<0.0001	0.004
Sensitivity (%)	60.0	80.0	92.9	71.4
Specificity (%)	89.4	66.0	92.2	77.8
PPV (%)	64.3	42.9	65.0	33.3
NPV (%)	87.5	91.2	98.8	94.6
Accuracy (%)	82.3	69.4	92.3	76.9
	OR 69.0, 95%CI 3.57 – 17.03, <i>P</i> <0.0001		OR 52.2, 95%CI 5.54 – 34.39, <i>P</i> <0.0001	

ROC, receiver operating characteristic; AUC, area under the ROC curve; SE, standard error; CI, confidence interval; PPV, positive predictive value; NPV, negative predictive value; OR, odds ratio.

► **Table 4** Diagnostic values for gastric cancer using the criteria of the NBI/BLI-index and C-index.

Diagnostic parameters for GC						
NBI/BLI-index	C-index	Sensitivity (%)	Specificity (%)	PPV (%)	NPV (%)	Accuracy (%)
<i>H. pylori</i> -infected cases						
(≥0.69)	(≥0.21)					
+	+	100	4.3	25.0	100	27.4
+	–	0	97.9	0	75.4	74.2
–	+	0	97.9	0	75.4	74.2
(≥0.69)	(≥0.38)					
+	+	86.7	19.1	25.5	81.8	35.5
+	–	6.7	83.0	11.1	73.6	64.5
–	+	6.7	97.9	50.0	76.7	75.8
<i>H. pylori</i> -eradicated cases						
(≥0.80)	(≥0.32)					
+	+	100	34.4	19.2	100	43.3
+	–	0	85.6	0	84.6	74.0
–	+	0	83.3	0	84.3	72.1
(≥0.98)	(≥0.64)					
+	+	64.3	96.7	75.0	94.6	92.3
+	–	28.6	95.6	50.0	89.6	86.5
–	+	7.1	81.1	5.6	84.9	71.2

GC, gastric cancer; PPV, positive predictive value; NPV, negative predictive value.

► **Table 5** Correspondence between the NBI/BLI-index and histological architecture in gastric cancer.

	<i>H. pylori</i> -infected case (n = 9)			<i>H. pylori</i> -eradicated case (n = 11)		
	Cutoff point			Cutoff point		
	<1.04	≥1.04	<i>P</i> value	<0.98	≥0.98	<i>P</i> value
Length of intervening parts	192.7 ± 153.0	183.9 ± 65.2	0.49	130.7 ± 93.4	197.3 ± 97.6	0.09
Depth of crypts	201.4 ± 110.2	195.9 ± 89.2	0.85	121.1 ± 37.8	120.7 ± 63.6	0.90

nosis of early GC after successful *H. pylori* eradication is not necessarily satisfactory even by magnifying endoscopy with NBI/BLI [12–15], our diagnostic strategy may be appropriate. Although it is undeniable that magnifying NBI/BLI is an important modality for finding the irregular microvascular and microsurface patterns in the diagnosis of GC [6–9], the NBI/BLI-index calculated by NM-NBI/BLI endoscopy reflects a “mixed whole image” of microvascular and microsurface features. In daily endoscopy, we often find depressed lesions, and occasionally multiple depressed lesions. Therefore, our objective data may provide useful information on the future use of artificial intelligence (AI), including computer-aided/computer-based diagnosis and deep learning, for the detection and diagnosis of GC.

Interestingly, the bright color image of the depressed area compared to the surrounding perilesional color, which corresponds to an NBI/BLI-index ≥ 0.98 derived from the ROC analysis, was associated with a greater length of the intervening part in the *H. pylori*-eradicated cases, although this relationship did not reach the level of statistical significance. This trend of association might be ascribed to the fact that, in cases of differentiated-type GC after *H. pylori* eradication, an epithelium with low grade atypia or non-neoplastic epithelium covers the GC tissue [11–15]. However, we observed no significant difference in the association between the length of the intervening part and the NBI/BLI-index in the *H. pylori*-infected cases in the present study. Therefore, the infiltration of inflammatory cells in the cancerous mucosa in the *H. pylori*-infected cases may have contributed to the difference in the NBI/BLI findings in addition to the length of the intervening part. In contrast, the depth of crypts was not involved in the color difference in either the *H. pylori*-infected or -eradicated cases.

The present study had a methodological advantage, as all NBI/BLI- and C-indices were evaluated by a single laboratory assistant (C.I.) who did not have endoscopy expertise and was unaware of the lesion groups. Therefore, the proposed method could lead to future AI research for early GC diagnosis. However, our investigation also had some limitations. First, this was a study from a single institution with a small number of cases. Second, because all BDLs could not be selected during the study period, the BDL group was vulnerable to selection bias, while there were no significant differences in the clinical characteristics, including the sex ratio, mean age, lesion location, and *H. pylori* status, between GC and BDLs. Third, it was not possible to examine all lesions by both modalities, i. e. NM-NBI and -BLI endoscopy. However, when we analyzed the “ratio” of the MGv of the GC or BDL areas against the perilesional areas

by NBI or BLI, the difference in modality did not appear to substantially affect the results of the NBI/BLI-index. Fourth, the endoscopic images of the GCs and BDLs were selected by experienced endoscopists and were reviewed retrospectively. To overcome these limitations, further investigations with larger sample sizes including differentiated-type early GCs and BDLs are needed to validate our endoscopic findings and the objective indicators, followed by a multicenter and prospective study to exclude selection bias.

In conclusion, the brighter color and rounder shape of small depressed lesions determined by the NBI/BLI- and C-indices in non-magnifying IEE images may increase the index of suspicion of early GC in both *H. pylori*-infected and -eradicated patients, thus these lesions should be biopsied for histological diagnosis.

Competing interests

None

References

- [1] Correa P. Helicobacter pylori and gastric carcinogenesis. *Am J Surg Pathol* 1995; 19: S37–S43
- [2] Asaka M, Kato M, Sakamoto N. Roadmap to eliminate gastric cancer with Helicobacter pylori eradication and consecutive surveillance in Japan. *J Gastroenterol* 2014; 49: 1–8
- [3] IARC Helicobacter pylori Working Group. Helicobacter pylori eradication as a strategy for preventing gastric cancer. IARC Working Group Reports, Vol. 8 Lyons, France: International Agency for Research on Cancer; 2014
- [4] Take S, Mizuno M, Ishiki K et al. The long-term risk of gastric cancer after the successful eradication of Helicobacter pylori. *J Gastroenterol* 2011; 46: 318–324
- [5] Kodama M, Murakami K, Okimoto T et al. Histological characteristics of gastric mucosa prior to Helicobacter pylori eradication may predict gastric cancer. *Scand J Gastroenterol* 2013; 48: 1249–1256
- [6] Nakayoshi T, Tajiri H, Matsuda K et al. Magnifying endoscopy combined with narrow band imaging system for early gastric cancer: correlation of vascular pattern with histopathology (including video). *Endoscopy* 2004; 36: 1080–1084
- [7] Yao K, Anagnostopoulos GK, Ragnath K. Magnifying endoscopy for diagnosing and delineating early gastric cancer. *Endoscopy* 2009; 41: 462–467
- [8] Ezoe Y, Muto M, Uedo N et al. Magnifying narrowband imaging is more accurate than conventional white-light imaging in diagnosis of gastric mucosal cancer. *Gastroenterology* 2011; 141: 2017–2025

- [9] Li HY, Dai J, Xue HB et al. Application of magnifying endoscopy with narrow-band imaging in diagnosing gastric lesions: a prospective study. *Gastrointest Endosc* 2012; 76: 1124–1132
- [10] Gotoda T, Saito D, Kondo H et al. Endoscopic and histological reversibility of gastric adenoma after eradication of *Helicobacter pylori*. *J Gastroenterol* 1999; 34: (Suppl. 11): 91–96
- [11] Ito M, Tanaka S, Takata S et al. Morphological changes in human gastric tumours after eradication therapy of *Helicobacter pylori* in a short-term follow-up. *Aliment Pharmacol Ther* 2005; 21: 559–566
- [12] Kobayashi M, Hashimoto S, Nishikura K et al. Magnifying narrow-band imaging of surface maturation in early differentiated-type gastric cancers after *Helicobacter pylori* eradication. *J Gastroenterol* 2013; 48: 1332–1342
- [13] Kitamura Y, Ito M, Matsuo T et al. Characteristic epithelium with low-grade atypia appears on the surface of gastric cancer after successful *Helicobacter pylori* eradication therapy. *Helicobacter* 2014; 19: 289–295
- [14] Hori K, Watari J, Yamasaki T et al. Morphological characteristics of early gastric neoplasms detected after *Helicobacter pylori* eradication. *Dig Dis Sci* 2016; 61: 1641–1651
- [15] Saka A, Yagi K, Nimura S. Endoscopic and histological features of gastric cancers after successful *Helicobacter pylori* eradication therapy. *Gastric Cancer* 2016; 19: 524–530
- [16] Kamada T, Hata J, Sugiu K et al. Clinical features of gastric cancer discovered after successful eradication of *Helicobacter pylori*: results from a 9-year prospective follow-up study in Japan. *Aliment Pharmacol Ther* 2005; 21: 1121–1126
- [17] Dohi O, Yagi N, Majima A et al. Diagnostic ability of magnifying endoscopy with blue laser imaging for early gastric cancer: a prospective study. *Gastric Cancer* 2017; 20: 297–303
- [18] Bossuyt PM, Reitsma JB, Bruns DE et al. STARD Group. STARD 2015: an updated list of essential items for reporting diagnostic accuracy studies. *BMJ* 2015; 351: h5527
- [19] Haruma K, Kato M, Inoue K et al. Kyoto classification of gastritis. Tokyo: Nihon Medical Center; 2014
- [20] Japanese Gastric Cancer Association. Japanese classification of gastric carcinoma – 3rd English edn. *Gastric Cancer* 2011; 14: 101–112
- [21] Watari J, Tomita T, Ikehara H et al. Diagnosis of small intramucosal signet ring cell carcinoma of the stomach by non-magnifying narrow-band imaging: A pilot study. *World J Gastrointest Endosc* 2015; 7: 1070–1077
- [22] Yagi K, Nozawa Y, Endou S et al. Diagnosis of early gastric cancer by magnifying endoscopy with NBI from viewpoint of histological imaging: mucosal patterning in terms of white zone visibility and its relationship to histology. *Diagn Ther Endosc* 2012; 2012: 954809
- [23] Aktepe OC, Ciftçi IH, Safak B et al. Five methods for detection of *Helicobacter pylori* in the Turkish population. *World J Gastroenterol* 2011; 17: 5172–5176
- [24] Akobeng AK. Understanding diagnostic tests 3: Receiver operating characteristic curves. *Acta Paediatr* 2007; 96: 644–647
- [25] Sharma P, Savides TJ, Canto MI et al. The American Society for Gastrointestinal Endoscopy PIVI (Preservation and Incorporation of Valuable Endoscopic Innovations) on imaging in Barrett’s esophagus. *Gastrointest Endosc* 2012; 76: 252–254
- [26] Miyaki R, Yoshida S, Tanaka S et al. A computer system to be used with laser-based endoscopy for quantitative diagnosis of early gastric cancer. *J Clin Gastroenterol* 2015; 49: 108–115
- [27] Liu X, Wang C, Bai J et al. Hue-texture-embedded region-based model for magnifying endoscopy with narrow-band imaging image segmentation based on visual features. *Comput Methods Programs Biomed* 2017; 145: 53–66
- [28] Kanesaka T, Lee TC, Uedo N et al. Computer-aided diagnosis for identifying and delineating early gastric cancers in magnifying narrow-band imaging. *Gastrointest Endosc* 2018; 87: 1339–1344
- [29] Hirasawa T, Aoyama K, Tanimoto T et al. Application of artificial intelligence using a convolutional neural network for detecting gastric cancer in endoscopic images. *Gastric Cancer* 2018; 21: 653–660
- [30] Nakamura K. Structure of the gastric cancer. 3rd edn. Tokyo: Igakushoin; 2005: (in Japanese)
- [31] Moriyama T, Akiyoshi D, Torisu T et al. Endoscopic findings of “former early gastric cancer” and “current early gastric cancer”. *Early Gastric Cancer* 2018. *Stomach Intestine* 2018; 53: 534–544. Tokyo: Igakushoin (in Japanese)