Case Rep Neurol 2018;10:108-111

DOI: 10.1159/000488476 Published online: April 17, 2018 © 2018 The Author(s) Published by S. Karger AG, Basel www.karger.com/crn



This article is licensed under the Creative Commons Attribution-NonCommercial 4.0 International License (CC BY-NC) (http://www.karger.com/Services/OpenAccessLicense). Usage and distribution for commercial purposes requires written permission.

Case Report

Autologous Bone Marrow Transplantation for Polymyositis Combined with Myasthenia Gravis and Aplastic Anemia: A Case Report

Sho Mitsumune^a Yasuhiro Manabe^a Taijun Yunoki^a Shyoichiro Kono^a Kazutoshi Aoyama^b Yoko Shinno^c Hisashi Narai^a Koji Abe^d

^aDepartment of Neurology, National Hospital Organization Okayama Medical Center, Okayama, Japan; ^bDepartment of Hematology, National Hospital Organization Okayama Medical Center, Okayama, Japan; ^cClinical Laboratory, National Hospital Organization Okayama Medical Center, Okayama, Japan; ^dDepartment of Neurology, Graduate School of Medicine, Dentistry, and Pharmaceutical Sciences, Okayama University, Okayama, Japan

Keywords

Polymyositis · Myasthenia gravis · Aplastic anemia · Bone marrow transplantation

Abstract

This is the first report about a patient with concomitant polymyositis (PM), myasthenia gravis (MG), and aplastic anemia (AA). A 54-year-old male developed myalgia and muscle weakness, which gradually progressed over 2 months. He was persistently affected by MG and AA. Brachium magnetic resonance imaging showed increased signal intensity in the left triceps and deltoid muscles on short tau inversion recovery images. A muscle biopsy examination revealed perifascicular atrophication and inflammatory myopathy. We diagnosed the patient with PM combined with MG and AA. He was successfully treated with an autologous bone marrow transplantation (BMT). The present case suggests that BMT is a therapeutic option for PM, MG, and AA.

Published by S. Karger AG, Basel

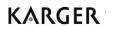

Yasuhiro Manabe, MD, PhD Department of Neurology, National Hospital Organization Okayama Medical Center 1711-1 Tamasu Kita-ku Okayama 701-1192 (Japan) E-Mail ymanabe@okayamamc.jp

Case Rep Neurol 2018;10:108–111		
DOI: 10.1159/000488476	© 2018 The Author(s). Published by S. Karger AG, Basel www.karger.com/crn	

Mitsumune et al.: Polymyositis with Myasthenia Gravis and Aplastic Anemia

Introduction

Polymyositis (PM) is an idiopathic type of inflammatory myopathy which causes symmetrical, proximal muscle weakness. Myasthenia gravis (MG) is another autoimmune neuromuscular disease which leads to varying degrees of skeletal muscle weakness. Patients with myositis may also have other autoimmune diseases, such as systemic lupus erythematosus, systemic sclerosis, Sjögren syndrome, or MG [1]. Aplastic anemia (AA) is a syndrome involving bone marrow failure characterized by peripheral pancytopenia and marrow hypoplasia, and it can occur concomitantly with MG [2]. Thymoma is associated with autoimmune disorders, including MG, PM, hypogammaglobulinemia, agranulocytosis, pure red cell aplasia, and AA [2]. It is important to detect concomitant conditions as they can influence the optimal management strategy. However, no cases of concomitant PM, MG, and AA have been reported previously. Here, we report a case in whom autologous bone marrow transplantation (BMT) for PM combined with MG and AA was performed.

Case Report

A 54-year-old male developed myalgia and muscle weakness which gradually progressed over 2 months. He had a history of MG from the age of 27 years. He had undergone resection of the thymus at the ages of 27 and 50 years because of malignant thymoma, followed by four courses of adjuvant chemotherapy. He had been treated with prednisolone (10 mg) every other day and daily cyclosporine (70 mg). He had also suffered from AA from the age of 50 years (since the adjuvant chemotherapy) and diabetes mellitus for 20 years. On admission, general physical examination obtained normal findings. Neurological examination showed that his cranial nerves were intact. He did not have dysarthria, ptosis, or dysphagia. Motor examination revealed strength scores of 3/5 for the bilateral deltoid muscles and 4/5 for the bilateral arm extensor and flexor muscles, hip extensor and flexor muscles, and knee extensor and flexor muscles, as delineated by the Medical Research Council of Great Britain (MRC). Gowers' sign was present. All deep tendon reflexes were normal. The bilateral Babinski reflexes were absent. Laboratory studies revealed reductions in the patient's red blood cell count (293 × $10^4/\mu$ L), hemoglobin level (8.4 g/dL), and platelet count $(4.6 \times 10^4/\mu L)$, a high anti-acetylcholine receptor antibody titer (150 nmol/L), and elevated creatine kinase (CK) (2,536 U/L; normal: 59-248 U/L) and myoglobin (2,722 ng/mL; normal: 0–70 ng/mL) levels. Tests for anti-Jo-1 and anti-aminoacyl-tRNA synthetase antibodies produced negative results. Brachium magnetic resonance imaging showed increased signal intensity in the left triceps and deltoid muscles on T2-weighted imaging and short tau inversion recovery imaging (Fig. 1a, b, arrows). Muscle biopsy examination of the left biceps brachii muscle revealed perifascicular atrophication and inflammatory myopathy (Fig. 1c, d). We diagnosed the patient with PM combined with MG and AA. He was treated with two courses of intravenous immunoglobulin therapy, prednisolone (20 mg) every other day, daily pyridostigmine (90 mg), and daily cyclophosphamide (40 mg). At 1 month after the diagnosis of PM, the patient's CK level had decreased to 705 U/L. Motor examination revealed strength scores of 4/5 for the right deltoid muscle, 3/5 for the left deltoid muscle, 5/5 for the right biceps brachii muscle, 4/5 for the left biceps brachii muscle, 4/5 for the bilateral triceps muscles, 4/5 for the bilateral hip extensor and flexor muscles, and 4/5 for the bilateral knee extensor and flexor muscles, as delineated by the MRC. The patient received a hu109



Case Rep Neurol 2018;10:108–111		
	© 2018 The Author(s). Published by S. Karger AG, Basel www.karger.com/crn	

Mitsumune et al.: Polymyositis with Myasthenia Gravis and Aplastic Anemia

man leukocyte antigen-mismatched BMT for AA (stage IV) 3 months after the diagnosis of PM. After the BMT, his CK level decreased to 38 U/L, and his muscle strength improved.

Discussion

We report a case of concomitant PM, MG, and AA. Patients with PM can also develop other autoimmune diseases, such as systemic lupus erythematosus, systemic sclerosis, Sjögren syndrome, or MG [1]. AA can also occur concomitantly with MG [2]. However, there have not been any reported cases of concomitant PM, MG, and AA. Thymoma is associated with autoimmune disorders, including MG, PM, hypogammaglobulinemia, agranulocytosis, pure red cell aplasia, and AA [2]. The thymus is an important organ in which T cells develop and mature with the help of epithelial cells. Thymomas usually contain various proportions of epithelial cells and T cells. Cytotoxic T cells play a major role in destroying abnormal stem cells in the bone marrow and damaged muscle tissue [3]. A common thymoma-mediated mechanism might have been responsible for the concomitant PM, MG, and AA seen in our case.

BMT is the standard treatment for AA and can be used to treat autoimmune diseases, such as systemic lupus erythematosus, rheumatoid arthritis, immune thrombocytopenic purpura, and chronic glomerulonephritis [4]. Although MG and PM are both rare manifestations of immune dysregulation in chronic graft-versus-host disease, which can occur after BMT [5], the use of autologous hematopoietic stem cell transplants to treat MG or autologous peripheral blood stem cell transplants to treat PM has rarely been reported [6, 7]. The complete recovery of broad T cell immunity after hematopoietic stem cell transplantation or BMT might require generation of new naïve T cells from the thymus [8]. Douek et al. [9] suggested that the aged thymus contributes substantially to immune reconstitution early after hematopoietic stem cell transplantation, resulting in increased naïve T cell reconstitution. Immunological self-tolerance, focusing on naïve T cells, is newly reconstituted during this process. Our case indicates that BMT is a therapeutic option for PM, MG, and AA.

Statement of Ethics

The authors have no ethical conflicts to disclose.

Disclosure Statement

The authors state that they have no conflicts of interest and that they have no financial disclosure to make.

References

- 1 Paik JJ, Corse AM, Mammen AL. The co-existence of myasthenia gravis in patients with myositis: a case series. Semin Arthritis Rheum. 2014 Jun;43(6):792–6.
- 2 Gaglia A, Bobota A, Pectasides E, Kosmas C, Papaxoinis G, Pectasides D. Successful treatment with cyclosporine of thymoma-related aplastic anemia. Anticancer Res. 2007 Jul-Aug;27(4C):3025–8.
- 3 Nagasawa K. Thymoma-associated dermatomyositis and polymyositis. Intern Med. 1999 Feb;38(2):81–2.
- 4 Ikehara S. Bone marrow transplantation for autoimmune diseases. Acta Haematol. 1998;99(3):116–32.



Case Rep Neurol 2018;10:108–111		
DOI: 10.1159/000488476	© 2018 The Author(s). Published by S. Karger AG, Basel www.karger.com/crn	

Mitsumune et al.: Polymyositis with Myasthenia Gravis and Aplastic Anemia

- 5 Tse S, Saunders EF, Silverman E, Vajsar J, Becker L, Meaney B. Myasthenia gravis and polymyositis as manifestations of chronic graft-versus-host-disease. Bone Marrow Transplant. 1999 Feb;23(4):397–9.
- 6 Bryant A, Atkins H, Pringle CE, Allan D, Anstee G, Bence-Bruckler I et al. Myasthenia gravis treated with autologous hematopoietic stem cell transplantation. JAMA Neurol. 2016 Jun;73(6):652–8.
- Baron F, Ribbens C, Kaye O, Fillet G, Malaise M, Beguin Y. Effective treatment of Jo-1-associated polymyositis with T-cell-depleted autologous peripheral blood stem cell transplantation. Br J Haematol. 2000 Aug;110(2): 339–42.
- 8 Heitger A, Neu N, Kern H, Panzer-Grümayer ER, Greinix H, Nachbaur D et al. Essential role of the thymus to reconstitute naive (CD45RA+) T-helper cells after human allogeneic bone marrow transplantation. Blood. 1997;90:850–9.
- 9 Douek DC, Vescio RA, Betts MR, Brenchiey JM, Hill BJ, Zhang L, Berenson JR, Collins RH, Koup RA. Assessment of thymic output in adults after haematopoietic stem-cell transplantation and prediction of T-cell reconstitution. Lancet. 2000;355:1875–81.

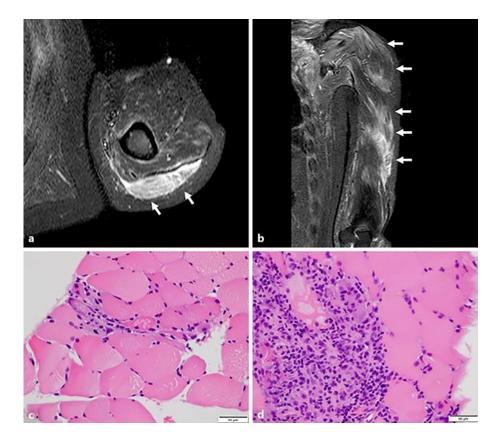

Fig. 1. a, **b** Brachium magnetic resonance imaging showed increased signal intensity in the left triceps and deltoid muscles on short tau inversion recovery imaging (arrows). **c**, **d** Muscle biopsy examination of the left biceps brachii muscle revealed perifascicular atrophication and inflammatory myopathy (hematoxylin and eosin staining).

KARGER

111