



Late-Onset OCD as a Potential Harbinger of Dementia With Lewy Bodies: A Report of Two Cases

Solène Frileux 1,2,3*, Bruno Millet 1,2,3 and Philippe Fossati 1,2,3

¹ Control-Interoception-Attention Team, Brain Institute of Paris, Paris, France, ² Faculty of Medicine, University of Sorbonne Universités UPMC, Paris, France, ³ Department of Psychiatry, University Hospital La Pitié Salpêtrière, Paris, France

Objectives: Obsessive-compulsive disorder usually begins in adolescence or young adulthood. OCD cases appearing after the age of 50 years are rare, most often associated with inflammatory, brain lesions, or neurodegenerative comorbidities. We describe two cases of late-onset obsessive compulsive disorder followed by the development of Dementia with Lewy Bodies and review the links between these two disorders.

Methods and Results: We describe the clinical history of two patients that first showed OCD symptoms at an atypical age (>60 years). After several failed treatment attempts, they were hospitalized in our unit. Both presented severe sensitivity to antipsychotic agents that led to a diagnosis of Dementia with Lewy Bodies. Administration of cholinesterase inhibitors was associated with decrease of psychiatric symptoms in both cases. In addition to those clinical observations, a systematic review of the literature suggests that, beyond prefrontal cortex, temporal lobe and putamen have important roles in OCD pathophysiology. Based on these findings, we discuss four hypotheses to explain the sequential appearance of OCD and DLB symptoms. First, we considered the possibility that comorbidity of OCD with DLB was coincidental. Second, we propose to interpret OCD symptoms as motor stereotypies. Third, we hypothesize that late-onset OCD might be a symptom of late-onset depression. Four, we hypothesize that through early deterioration of basal ganglia, DLB caused the onset of OCD.

Conclusion: In conclusion, we recommend that cases of late-onset treatment-resistant OCD should be carefully tested for possible organic etiologies, and for DLB in particular.

Keywords: late-onset, obsessive-compulsive disorder, dementia with Lewy bodies, behavioral psychological symptoms of dementia, neuropsychiatric disorders

OPEN ACCESS

Edited by:

Federica Piras, Santa Lucia Foundation (IRCCS), Italy

Reviewed by:

Janardhan YC Reddy, National Institute of Mental Health and Neurosciences (NIMHANS), India Hiroshige Fujishiro, Nagoya University, Japan

*Correspondence:

Solène Frileux solene.frileux@gmail.com

Specialty section:

This article was submitted to Aging Psychiatry, a section of the journal Frontiers in Psychiatry

Received: 20 March 2020 Accepted: 29 May 2020 Published: 30 June 2020

Citation:

Frileux S, Millet B and Fossati P (2020) Late-Onset OCD as a Potential Harbinger of Dementia With Lewy Bodies: A Report of Two Cases. Front. Psychiatry 11:554. doi: 10.3389/fpsyt.2020.00554

Abbreviations: BPSD, behavioral and psychological symptoms of dementia; DaT (dopamine transporter) – Scan; FTD, fronto-temporal dementia; DLB, Dementia with Lewy Bodies; MMSE, Mini-Mental State Examination; OCD, obsessive-compulsive disorder; RBD, Rapid eye movement sleep Behavior Disorder; SPECT, Single-photon emission computed tomography (SPECT).

INTRODUCTION

Almost all cases of obsessive compulsive disorder (OCD) begin before the age of 35 years (1, 2). Out of a cohort of 1000 OCD patients, Weiss et al. only reported 5 cases beginning after 50 years (3). Some authors have highlighted that early- and lateonset OCD show different profiles in terms of familial history, clinical picture, and comorbidity patterns (3, 4). Even though there is no clear consensus on the cutoff age to define early and late-onset OCD, age of onset might clearly influence clinical phenotype, and associated features of OCD.

For instance, late-onset OCD is often associated with neurological diseases—such as frontotemporal dementia, progressive supranuclear palsy, Huntington's disease, or focal cerebral lesions (5–8).

Dementia with Lewy Bodies is identified as the second most common type of dementia (9) and represents a major health challenge (9). Its diagnosis and accurate treatment are often delayed as many patients are first diagnosed with a psychiatric disorder. A recent review by McKeith et al. emphasized the current lack of information regarding psychiatric-onset types of DLB, while such information would help to diagnose DLB at a pre-dementia stage (10). In particular, there are few reports with detailed description of clinical courses observed in psychiatric practice (10). Here we present two clinical cases of late-onset OCD followed by the development of Dementia with Lewy Bodies (DLB). Symptomatic treatment of DLB resulted in OCD improvement. We then review the literature discussing the putative links between these two disorders in order to shed light on the pathophysiology of late-onset OCD in particular and OCD in general.

CASE REPORTS

First Case: Patient #1

A 60-year-old man, university professor with no past medical history, developed OCD symptoms. His father had suffered from hypochondriac delusions and one of his cousins had committed suicide. This patient had first excessive preoccupations of contamination and infection at age of 60 years. Behavioral alterations included cleaning compulsions, dishwashing rituals, and boiling forks and knives before every meal. He retired earlier than expected due to the impact of these symptoms. He consulted a psychiatrist at age 62 years and was treated for 9 years with three consecutive SSRI drugs, without improvement.

In August 2016, at age 74 and 14 years after onset of OCD symptoms, the patient was admitted to the psychiatry department of Pitié-Salpêtrière Hospital. At this point, he suffered from severe depression with delusional symptoms focused on his intestinal transit. Further, since the age of 71 years he showed an extrapyramidal syndrome characterized by bradykinesia, dysphonia, and occasional falls due to mild ataxia. During his stay at the hospital cognitive impairments were observed as well, namely memory and attention difficulties.

The patient was initially prescribed 150 mg of clomipramine. 5 days later, 7.5 mg of olanzapine was given added to the prior pharmacological treatment. However, shortly after

olanzapine introduction, he deteriorated with aggravation of the extrapyramidal syndrome, severe confusion, visual hallucinations (children passing by very quickly), sleep disorders, orthostatic hypotension, swallowing difficulties, and dyspraxia.

Magnetic resonance imaging (MRI) of the brain showed predominantly cortical atrophy (see **Supplementary Materials** for details). Single-photon emission computed tomography (SPECT) neuroimaging showed bilateral hypometabolism in associative and visual cortical regions. DaT (dopamine transporter)—scan imaging revealed a symmetric presynaptic putamen dopaminergic denervation (**Figure 1**).

Interruption of antipsychotic treatment led to a progressive improvement in temporo-spatial orientation, confirming neuroleptics hypersensitivity. Clomipramine was interrupted due to orthostatic hypotension and dysuria. Once psychiatric symptoms were improved, neuropsychological examination was run and showed a moderate cognitive deterioration: the patient had an impairment of verbal anterograde episodic memory and increased sensitivity to attentional interferences. Consolidation of long-term information was preserved, suggesting the absence of hippocampal amnesia. He also showed a severe deficit of sustained attention, a dysexecutive syndrome, and signs of apraxia. His Mini-Mental State Examination (MMSE) score was 24/30 (see **Supplementary Materials** for details). These signs hinted at a cortico-subcortical disease.

The diagnosis of probable DLB was confirmed according to the revised criteria for the clinical diagnosis of DLB. Dementia criteria were met. First, patient #1 probably retired earlier than expected because of impaired job performance. Over the last months, he showed severe attentional disorders interfering with daily functions (forgot to turn off the taps after use, left the front door open) and concentration problems that prevented him from reading

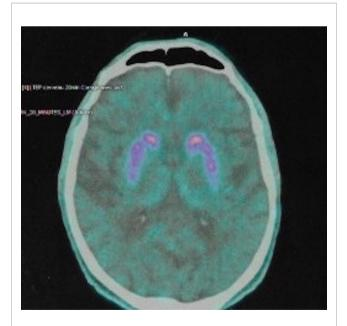

FIGURE 1 | DaT-SCAN SPECT from patient #1, showing reduced striatal uptake, asymmetric, predominant in putamen.

complex books as before. Measures of executive function and attention were impaired. Also, patient #1 presented two core clinical features (namely fluctuating cognition and parkinsonism), five supportive clinical features (namely sensitivity to antipsychotic agents, postural instability, repeated falls, autonomic dysfunction, and depression), one indicative biomarker (reduced dopamine transporter uptake in basal ganglia by SPECT), and two supportive biomarkers (relative preservation of medial temporal lobe structures on MRI scan, generalized low uptake on PET metabolism scan with reduced occipital activity) (9). Others DLB prodromal symptoms include dysautonomia, olfactory dysfunction, rapid eye movement sleep behavior disorder (RBD) (11). The patient suffered from resistant constipation and repeated falls when he was admitted, but no other DLB usual prodromes were found in his history.

After confirming the diagnosis, rivastigmine (1.5 mg bid) was introduced. Over the following two months, OCD symptoms abated: obsessions almost disappeared, with only few rituals remaining. Gait disorders improved, bradykinesia decreased, and hallucinations did not recur. However, high distractibility persisted and patient needed assistance with dressing and toileting. Depressive symptoms remained (feelings of uselessness and reduced self-esteem), thus justifying the introduction of venlafaxine, gradually increased up to 112.5 mg/day. The patient was discharged in November 2016 and remained under venlafaxine, rivastigmine, and benzodiazepines.

Over the following months, patient #1 clinically further improved: obsessions and attention deficits decreased, while motivation and euthymia reappeared. A neuropsychological assessment six months after discharge showed a global improvement, except for learning capacities and problem solving (see **Supplementary Materials** for more details). While such improvement in neuropsychological performance is rather unusual in DLB, one could hypothesize that initial poor performance was partly due to cognitive side effects of psychotropic drugs, especially clomipramine with its anticholinergic properties. Also, the introduction of cholinesterase inhibitor during hospital stay surely contributed to improve cognitive functions.

A treatment with venlafaxine (300 mg/day) led to further decrease of the remaining depression symptoms and the patient resumed euthymia with only few OCD signs remaining. Six months after discharge, the patient had regained interest in certain former hobbies (listening to the radio, going out). He was now able to shake hands, hug his entourage, and critically reflect on his obsessions with cleanliness. This improvement with regard to depression and OCD was tempered by DLB symptoms and persistent apathy. Indeed, patient #1 had not returned to pre-dementia cognitive level. He suffered severe attentional fluctuations. While he used to write books and to teach as a university professor, he was not able to work again. He avoided visits with friends because of inability to carry on a conversation with former colleagues. He showed difficulties in reading time on a clock and still needed daily home help for eating meals and bathing.

In July 2017, 8 months after discharge, obsessions and associated rituals were present less than one hour per day. His Y-BOCS score was 10 (4 + 6). The patient said that he was less

worried about dirt, but difficulties in dressing persisted due to contamination obsessions. On the other hand, hallucinations reappeared and increased progressively from 2018. Eighteen months after discharge, he complained of growing anxiety and fluctuating mood. This led to the prescription of mirtazapine 15 mg/day. He also reported that he was not sure whether he was in the real world or was abused by an hallucination. Two years after discharge, the patient was hospitalized with acute pneumonia from which he deceased.

Second Case: Patient #2

A 65-year-old man, executive director, with a medical history of high blood pressure, right cardiac ventricle insufficiency, and coronary bypass, came for the first time to our psychiatry unit with dysphagia obsessions and a constant feeling that his saliva was "too thick and impossible to swallow". These symptoms appeared shortly at age of 60 years after his family was financially ruined when his firm underwent fraudulent bankruptcy. Thirty years ago, the patient consulted a psychiatrist for anxiety—fearing that he might lose one of his children. There was no other history of psychiatric illness.

A few weeks after the bankruptcy and the early obsessive thoughts followed several other symptoms:

- compulsive and day-long spitting of saliva with decrease of nutritional intake, leading to a 50-kg weight loss within 3 years,
- suicidal thoughts,
- inability to socialize, self-neglect, home confinement.

He consulted several psychiatrists, with no improvement in symptoms, followed EMDR sessions, consulted a hypnotherapist, and took several SSRI drugs with poor treatment adherence and no benefit. Gastrointestinal endoscopy was normal. He was first admitted to psychiatric care at age 65 years with a diagnosis of depressive disorder with delusional symptoms, and he was prescribed paroxetine 50 mg/day. During this one-month stay, the patient's obsession with saliva was considered a delusional symptom. Introduction of paroxetine led to a transient improvement of depression, with no effects on compulsions. Depressive symptoms resumed and additional phobias appeared: fears of water and razors, fear of suffocation.

He returned to our psychiatry unit at age 69 years. Upon admission, he demonstrated anhedonia, negligence, attentional disorder, sleep problems, and morbid thoughts. He suffered from insomnia and fell asleep while seated in a chair, because he feared suffocating while in bed. He fractioned his oral intake into five meals a day. His subjects of conversation were focused on his saliva consistency and swallowing. The patient was given first sertraline 200 mg/day and later olanzapine 10 mg/day, followed by the development of these symptoms:

- extrapyramidal syndrome and reduced facial expression, dyskinesia, gait disorder, repeated falls,
- irritability, suicidal thoughts,
- pareidolia (visual hallucinations of human heads)

Medications were reduced to sertraline 100 mg and olanzapine 7.5 mg. The diagnosis of DLB was evoked. Blood samples and EKG were normal. Neuropsychological assessment at that time showed:

- preservation of overall cognitive efficiency (MMSE 28/30),
- efficiency of episodic verbal memory, with fragile consolidation,
- preservation of temporo-spatial orientation
- dysexecutive syndrome at the instrumental level
- alteration of visuospatial and visuo-perceptive abilities (see **Supplementary Materials** for precise scores).

A brain MRI scan showed cortico-subcortical atrophy and microbleeds. A DaT-scan (Figure 2) showed a bilateral presynaptic dopaminergic denervation. SPECT showed a bilateral striatal fixation decrease, centered on the putamen. According to the revised criteria for the clinical diagnosis of DLB, a diagnosis of probable DLB was retained. Dementia criteria were met. Patient #2 was no longer able to do normal social and occupational functions. He did not see his friends anymore. As early as 2014, impaired figure copying (overlapping pentagons) was observed, as well as troubles in clock drawing. Neuropsychological testing run in our unit showed deficiencies in tests of visuospatial and visuoperceptual ability. Also, patient #2 presented 1 core clinical feature (recurrent visual hallucinations), two supportive clinical features (severe sensitivity to antipsychotic agents and depression), one indicative biomarker (reduced dopamine transporter uptake in basal ganglia by SPECT) and one supportive biomarker (relative preservation of medial temporal lobe structures on MRI scan) (9). Rapid eye movement sleep behavior disorder (RBD) often precedes the clinical diagnosis of DLB as well (11). Here, RBD was suspected, since the patient's wife reported restless nights, during which the patient was agitated. However, we do not have any confirmatory tests for RBD in the medical records.

Cholinergic treatment was initiated with 9.5 mg of rivastigmine and gradual introduction of levodopa.

The mood status of the patient greatly improved. Sleep was normalized, even if early awakenings sometimes persisted. Eating behavior improved. Appetite remained modest but was improved compared to the beginning of his hospitalization. Compulsive spitting persisted, but became less frequent, especially when the patient's attention was focused elsewhere.

He was discharged after 6 months of stay with levodopa 62.5 mg bid, rivastigmine 9.5 mg, sertraline 100 mg, and anxiolytics.

Six months after discharge, he was brought to the emergency room by neighbors because of asthenia, self-neglect, and lack of home maintenance. Indeed, once alone at home, he was not carrying out the activities of daily life. He did not shop for food, could not complete everyday tasks, such as bathing, dressing appropriately, and preparing simple meals. Examination on admission revealed that he had stopped taking his medications, was time-disoriented, and had visual hallucinations. After a short stay, he agreed to resume his drug treatment. Home help was debuted to ensure that he was taking his medication on a daily basis, and to provide assistance with bathing, as he tended to neglect self-hygiene otherwise. Patient #2 remained stable and well as long as he was under the care of home nurses. Some feeling of dysphagia persisted. The last follow-up was at age 72 years: the patient remains concerned about saliva but does not have expectorating rituals anymore. DLB symptoms remain stable.

DISCUSSION

We have described two cases of treatment-resistant and lateonset OCD (i.e., onset after 50 years), followed by the development of DLB. The specific treatment of DLB allowed a partial improvement of obsessive-compulsive symptoms. Based on the observation of these cases, we suggest a possible link between these two disorders, through the following hypotheses. However, we have only observed a small number of cases, and this question needs to be further assessed in patients with lateonset OCD.

Comorbidity of OCD With DLB Might Be Incidental

The possibility that comorbidity of OCD with DLB was just coincidental should be considered. OCD existed for many years before DLB symptoms onset in both patients. They both had psychiatric family history or clinical history. In a large case series, Weiss et al. noticed that late-onset OCD often occurred in combination with brain lesions (3). Other reports have described cases in which dementia appeared several years after a diagnosis of late-onset OCD (12, 13). Neural basis might originally have an affinity for occurrence of psychiatric symptoms.

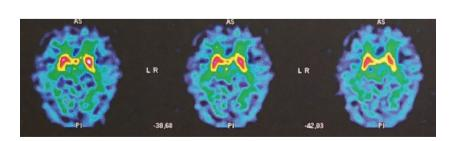

FIGURE 2 | DaT-SCAN SPECT from patient #2, showing bilateral reduced striatal uptake, predominant in putamen, in favor of presynaptic dopaminergic denervation.

Treating patients suffering late-onset psychiatric symptoms by cholinesterase inhibitors could still be discussed, even if they do not fulfill the criteria for DLB. Indeed, a decrease of cholinergic interneurons has been observed in OCD patients' striatum (14). In a recent study, suppression of cholinergic interneurons in rats striatum led to the development of repeated ritualized behavior (15). Several reports have pointed out the possible role of cholinergic disturbance in neuropsychiatric manifestations of dementia (16, 17). It appears that acetylcholinesterase inhibitors have psychotropic effects and might play a beneficial role in controlling behavioral and psychological symptoms of dementia (BPSD) such as agitation, apathy, and psychosis (18). Here we suggest exploring these effects to OCD symptoms in future studies.

Were Obsessive-Compulsive Symptoms Caused by DLB-Related Frontal Stereotypies?

The main difference between stereotypies and OCD lies in the function of the symptom: relief of distress caused by the obsessive fears for OCD, automaticity without goal for stereotypies.

DLB is associated with fronto-striatal lesions. Frontal lobe dysfunction has been associated with BPSD, including motor stereotypies (cluster "aberrant motor activity" in the Neuro Psychiatric Inventory questionnaire) (19). While their prevalence has never been specifically studied in DLB, they show the highest frequency/severity score in Alzheimer's disease (19). One could imagine that fronto-striatal lesions in DLB generate BPSD, such as repetitive impulsions. However, Moheb et al. made a distinction between stereotypies and OCD in their study on frontotemporal dementia: patients suffering from dementia showed a low frequency of cleaning and ordering behaviors, and repetitive impulsions were not associated with verbalized anxiety or obsessional ideation (20). In contrast, it was possible to discuss the obsessions underlying their compulsions with our patients, and they explained their compulsive behavior by trying to reduce their anxiety. Further, in fronto-temporal dementia, repetitive behaviors are often associated with disinhibition—especially in social domain (20), which we never observed in our patients.

Impulse Control Disorder could also be evoked as a differential diagnosis. This syndrome shares clinical features with OCD, namely « difficulties resisting the urge to engage in specific behaviors that interfere with functioning » (21). The underlying question is the distinction between impulsivity and compulsivity. Impulsive behaviors are often comorbid with cluster B personality disorders (22). Further, while compulsivity leads to accomplish an unpleasant ritual in an attempt to alleviate anxiety, impulsivity is generally driven by the desire to obtain pleasure (23). None of our patients had a B-type personality, although we did not use structured clinical interview to assess personality traits or disorders. In both cases, the rituals did not provide any pleasure but relieved negative affect.

Could the Observed Obsessive-Compulsive Symptoms Be Due to Late-Life Depression?

Depression is common in later life, affecting nearly 13% in adults 80 years and older (24–26). In DLB, up to 40% of patients show at least one depressive episode over the course of their illness (27). In our two cases, clinical diagnosis of depressive disorder with delusion could be considered, given the high frequency of somatic delusion in elderly depressed patients.

Late-onset depression often occurs in a context of disability, cognitive dysfunction, and psychosocial adversity (25). Prior to appearance of OCD symptoms, patient #1 had difficulties in his professional activities, and patient #2 faced a dismal professional situation impacting his family. In addition, the depressive symptoms observed in the two patients could be explained as a reaction to a perceived cognitive decline (26).

Depression among elderly patients is also known to feature different symptoms than in middle-aged patients, typically including more somatic symptoms (26, 28). From this viewpoint, the herein described obsessions about gastrointestinal transit and saliva, with consecutive compulsions, could be the consequence of severe depressive episodes among our patients.

However, we think that this interpretation is unlikely, since OCD is rarely observed in late-life depression (29). In a series of 336 elderly MDD patients, only 0.3% showed obsessive-compulsive symptoms (30). In addition, both patients had obsessions and compulsions long before the first depressive symptoms appeared.

Is Late-Onset OCD an Early Sign of DLB?

McKeith et al. recently emphasized the importance to diagnose DLB at the prodromal stage, when core features might still be absent and when biomarker evidence may be weaker (10). McKeith et al. aimed to characterize three kinds of prototypic prodromal DLB syndromes, including the "psychiatric disorder DLB": with primary presentation as late-onset affective disorder or psychosis, typically treatment refractory and showing high intolerance to neuroleptics (10). While late-onset major depressive disorder and late-onset psychosis are the most frequently reported presentations in these cases, OCD were not mentioned in this previous review.

However, several parallels exist between DLB and OCD. In both disorders, similar patterns of brain lesions can be found. DLB is associated with cortical atrophy involving frontal, temporal, parietal lobes (31), and the putamen (32, 33); nigrostriatal degeneration and subsequent dopamine transporter loss can be observed in putamen and caudate nucleus (34, 35).

Frontal regions and cortico-striatal-thalamic pathways are involved in the pathophysiology of OCD (36–38). Examples of putamen lesions followed by development of severe OCD suggest a role for this structure in OCD as well. Dopaminergic dysfunction is also part of OCD, with decreased D2- and D3-receptors availability observed in putamen (39). In our patients the dopaminergic dysfunction integral to DLB may have facilitated the emergence of OCD symptoms.

Patients' Perspective

Patient #1 was always able to criticize his symptoms, but was initially too depressed to be aware of the links between his two disorders. He was able to regain some autonomy once OCD decreased, which helped improve his mood. He was able to express satisfaction in exerting some of his previous activities again. Cognitive impairment was particularly difficult for him to accept, given his previous high intellectual level.

Patient #2 always demonstrated weak insight, despite OCD improvement. He was able to notice that his daily life improved, but without making a connection with the dementia treatment. Further, he remained poorly compliant with treatment in the absence of nurses.

CONCLUSION

We present two rare clinical pictures that raise questions about the physiopathological and anatomical bases of late-onset obsessive-compulsive disorder. We discuss several potential explanations of the sequential appearance of OCD and DLB symptoms in our patients.

First, we considered the possibility that comorbidity of OCD with DLB was coincidental. Second, we proposed to interpret OCD symptoms as motor stereotypies, which would be the consequences of the frontal damage inherent to DLB. Third, we hypothesized that late-onset OCD in our patients may be a symptom of late-onset depression. Four, we hypothesized that through early deterioration of basal ganglia, DLB leads to putamen dysfunction, causing the onset of OCD long before cardinal symptoms of dementia. We favor this last explanation.

We conclude that OCD that is treatment resistant and has started after the age of 50 years, should systematically lead the clinician to consider dementia, and more specifically to test for a potential Dementia with Lewy Bodies.

DATA AVAILABILITY STATEMENT

The original contributions presented in the study are included in the article/**Supplementary Material**; further inquiries can be directed to the corresponding author.

ETHICS STATEMENT

Written informed consent was obtained from the individual(s) for the publication of any potentially identifiable images or data included in this article.

REFERENCES

- Rasmussen SA, Eisen JL. The epidemiology and clinical features of obsessive compulsive disorder. *Psychiatr Clin North Am* (1992) 15:743–58. doi: 10.1016/S0193-953X(18)30205-3
- Fontenelle LF, Mendlowicz MV, Versiani M. The descriptive epidemiology of obsessive-compulsive disorder. Prog Neuropsychopharmacol Biol Psychiatry (2006) 30:327–37. doi: 10.1016/j.pnpbp.2005.11.001

AUTHOR CONTRIBUTIONS

SF: Formal analysis; Investigation; Roles/Writing—original draft; Writing—review and editing. BM: Conceptualization; Project administration; Visualization. PF: Conceptualization; Formal analysis; Methodology; Project administration; Supervision; Validation; Visualization; Roles/Writing—original draft; Writing—review and editing.

ACKNOWLEDGMENTS

We thank Dr. Leonie Koban for comments on a previous draft. We thank Chloé Robriquet for advice on neuropsychological testing. We thank our colleagues Dr. Anne Claret, Dr. Alexandra Colin, Dr. Fanny Levy, from the psychiatric unit - Pitié Salpêtrière Hospital, who provided insight and expertise that greatly assisted the research. We thank Redwan Maatoug for assistance with English language.

SUPPLEMENTARY MATERIAL

The Supplementary Material for this article can be found online at: https://www.frontiersin.org/articles/10.3389/fpsyt.2020. 00554/full#supplementary-material

IMAGE 1 | Patient #1 Timeline : historical and current information from this episode of care.

IMAGE 2 | Patient #2 Timeline: historical and current information from this episode of care

IMAGE 3 | Complementary sequences of DaT-SCAN SPECT from Patient #1, showing decreased dopamine concentrations in both putamen structures.

IMAGE 4 | Complementary sequences of DaT-SCAN SPECT from Patient #1, showing decreased dopamine concentrations in both putamen structures.

IMAGE 5 | Brain MRI from Patient #2 in 2014. Cerebral microbleed can be observed in left internal capsule.

IMAGE 6 | Brain MRI from Patient #2 in 2016, at time of admission, showing cortical and sub-cortical atrophy. Superficial and deep cerebral microbleeds are

IMAGE 7 | Complementary sequences of DaT-SCAN SPECT from Patient #2, showing significant bilateral reduction in putamen uptake

TABLE 1 | Patient#2 Neuropsychological Assessment in 2016. This assessment has been realized two months after patient's admission in psychiatry unit, once neuropsychiatric symptoms were stabilized (under rivastigmine 9 mg, olanzapine 5 mg and sertraline 100 mg daily).

- 3. Weiss AP, Jenike MA. Late-onset obsessive-compulsive disorder: a case series. *J Neuropsychiatry Clin Neurosci* (2000) 12:265–8. doi: 10.1176/jnp.12.2.265
- Sharma E, Sundar AS, Thennarasu K, Reddy YCJ. Is late-onset OCD a distinct phenotype? Findings from a comparative analysis of "age at onset" groups. CNS Spectr (2015) 20:508–14. doi: 10.1017/S1092852914000777
- Scicutella A. Late-life obsessive-compulsive disorder and Huntington's disease. J Neuropsychiatry Clin Neurosci (2000) 12:288–9. doi: 10.1176/jnp.12.2.288

- Grant JE, Mancebo MC, Pinto A, Williams KA, Eisen JL, Rasmussen SA. Lateonset obsessive compulsive disorder: clinical characteristics and psychiatric comorbidity. *Psychiatry Res* (2007) 152:21–7. doi: 10.1016/j.psychres.2006.09.015
- Porter AB, Healy L, Foster NL, Josephs KA. Compulsive urination as a presenting symptom of frontotemporal dementia. *Eur J Neurol* (2007) 14:e16– 17. doi: 10.1111/j.1468-1331.2007.01864.x
- Nakaaki S, Murata Y, Shinagawa Y, Hongo J, Furukawa TA, Sato J. Tatsumi H. A
 case of late-onset obsessive compulsive disorder developing frontotemporal lobar
 degeneration. J Neuropsychiatry Clin Neurosci (2007) 19:487–8. doi: 10.1176/
 jnp.2007.19.4.487
- McKeith IG, Boeve BF, Dickson DW, Halliday G, Taylor J-P, Weintraub D, et al. Diagnosis and management of dementia with Lewy bodies: Fourth consensus report of the DLB Consortium. *Neurology* (2017) 89:88–100. doi: 10.1212/WNI.000000000000004058
- McKeith IG, Ferman TJ, Thomas AJ, Blanc F, Boeve BF, Fujishiro H, et al. Research criteria for the diagnosis of prodromal dementia with Lewy bodies. Neurology (2020) 94:743–55. doi: 10.1212/WNL.0000000000009323
- 11. Fujishiro H, Okuda M, Iwamoto K, Miyata S, Torii Y, Iritani S, et al. Early diagnosis of Lewy body disease in patients with late-onset psychiatric disorders using clinical history of rapid eye movement sleep behavior disorder and [123 I]-metaiodobenzylguanidine cardiac scintigraphy. Psychiatry Clin Neurosci (2018) 72:423–34. doi: 10.1111/pcn.12651
- 12. Shutaro NDepartment of Psychiatry, Cognitive-Behavioral Medicine, Nagoya City University Graduate, School of Medical Sciences, Mizuho-cho, Mizuho-ku, Nagoya, Yoshie Murata, M.Sc, Department of Psychiatry and Cognitive-Behavioral Medicine, Nagoya City University Graduate, et al. A Case of Late-Onset Obsessive Compulsive Disorder Developing Frontotemporal Lobar Degeneration. J Neuropsychiatry Clin Neurosci Fall (2007) 19(4):487–8. doi: 10.1176/jnp.2007.19.4.487
- Frydman I, Ferreira-Garcia R, Borges MC, Velakoulis D, Walterfang M, Fontenelle LF. Dementia developing in late-onset and treatment-refractory obsessive-compulsive disorder. Cognit Behav Neurol Off J Soc Behav Cognit Neurol (2010) 23:205–8. doi: 10.1097/WNN.0b013e3181e61ce0
- Yankelevitch-Yahav R, Roni Y-Y, Joel D, Daphna J. The role of the cholinergic system in the signal attenuation rat model of obsessive-compulsive disorder. *Psychopharmacol (Berl)* (2013) 230:37–48. doi: 10.1007/s00213-013-3134-5
- Martos YV, Braz BY, Beccaria JP, Murer MG, Belforte JE. Compulsive Social Behavior Emerges after Selective Ablation of Striatal Cholinergic Interneurons. J Neurosci Off J Soc Neurosci (2017) 37:2849–58. doi: 10.1523/ JNEUROSCI.3460-16.2017
- Cummings JL. Cholinesterase inhibitors: A new class of psychotropic compounds. Am J Psychiatry (2000) 157:4–15. doi: 10.1176/ajp.157.1.4
- Masterman DL. Role of Cholinesterase Inhibitors in Managing Behavioral Problems in Alzheimer's Disease. Prim Care Companion J Clin Psychiatry (2004) 6:126–31. doi: 10.4088/PCC.v06n0304
- Pinto T, Lanctôt KL, Herrmann N. Revisiting the cholinergic hypothesis of behavioral and psychological symptoms in dementia of the Alzheimer's type. Ageing Res Rev (2011) 10:404–12. doi: 10.1016/j.arr.2011.01.003
- Piccininni M, Di Carlo A, Baldereschi M, Zaccara G, Inzitari D. Behavioral and psychological symptoms in Alzheimer's disease: frequency and relationship with duration and severity of the disease. *Dement Geriatr Cognit Disord* (2005) 19:276–81. doi: 10.1159/000084552
- Pompanin S, Jelcic N, Cecchin D , Cagnin A. Impulse control disorders in frontotemporal dementia: spectrum of symptoms and response to treatment. Gen Hosp Psychiatry (2014) 36:760.e5-7. doi: 10.1016/j.genhosppsych. 2014.06.005
- Potenza MN, Koran LM, Pallanti S. The relationship between impulse control disorders and obsessive-compulsive disorder: a current understanding and future research directions. *Psychiatry Res* (2009) 170:22–31. doi: 10.1016/ j.psychres.2008.06.036
- Turner D, Sebastian A, Tüscher O. Impulsivity and Cluster B Personality Disorders. Curr Psychiatry Rep (2017) 19:15. doi: 10.1007/s11920-017-0768-8
- 23. Fineberg NA, Potenza MN, Chamberlain SR, Berlin HA, Menzies L, Bechara A, et al. Probing Compulsive and Impulsive Behaviors, from Animal Models

- to Endophenotypes: A Narrative Review. Neuropsychopharmacology (2010) 35:591–604. doi: 10.1038/npp.2009.185
- Blazer DG. Depression in late life: review and commentary. J Gerontol A Biol Sci Med Sci (2003) 58:249–65. doi: 10.1093/gerona/58.3.m249
- Harvath TA, McKenzie GL. Depression in older adults. In: Evidence-based geriatric nursing protocols for best practice, 4th ed. New York, NY, US: Springer Publishing Co. (2003, revised 2012) p. 135–62.
- Brailean A, Comijs HC, Aartsen MJ, Prince M, Prina AM, Beekman A, et al. Late-life depression symptom dimensions and cognitive functioning in the Longitudinal Aging Study Amsterdam (LASA). J Affect Disord (2016) 201:171–8. doi: 10.1016/j.jad.2016.05.027
- Stefanova N, Seppi K, Scherfler C, Puschban Z, Wenning GK. Depression in alpha-synucleinopathies: prevalence, pathophysiology and treatment. *J Neural Transm Suppl* (2000) 60:335–43. doi: 10.1007/978-3-7091-6301-6_23
- Hegeman JM, de Waal MWM, Comijs HC, Kok RM, van der Mast RC. Depression in later life: a more somatic presentation? J Affect Disord (2015) 170:196–202. doi: 10.1016/j.jad.2014.08.032
- Devanand DP. Comorbid psychiatric disorders in late life depression. Biol Psychiatry (2002) 52:236–42. doi: 10.1016/S0006-3223(02)01336-7
- Mulsant BH, Reynolds CF, Shear MK, Sweet RA, Miller M. Comorbid anxiety disorders in late-life depression. *Anxiety* (1996) 2:242–7. doi: 10.1002/(SICI) 1522-7154(1996)2:5<242::AID-ANXI6>3.0.CO;2-O
- Lowe J. Neuropathology of dementia with Lewy bodies. Handb Clin Neurol (2008) 89:321–30. doi: 10.1016/S0072-9752(07)01231-6
- Cousins DA, Burton EJ, Burn D, Gholkar A, McKeith IG, O'Brien JT. Atrophy of the putamen in dementia with Lewy bodies but not Alzheimer's disease: an MRI study. Neurology (2003) 61:1191–5. doi: 10.1212/01.WNL.0000091889.20347.30
- Kantarci K, Ferman TJ, Boeve BF, Weigand SD, Przybelski S, Vemuri P, et al. Focal atrophy on MRI and neuropathologic classification of dementia with Lewy bodies. Neurology (2012) 79:553–60. doi: 10.1212/WNL. 0b013e31826357a5
- Piggott MA, Marshall EF, Thomas N, Lloyd S, Court JA, Jaros E, et al. Striatal dopaminergic markers in dementia with Lewy bodies, Alzheimer's and Parkinson's diseases: rostrocaudal distribution. *Brain J Neurol* (1999) 122(Pt 8):1449–68. doi: 10.1093/brain/122.8.1449
- Gilman S, Koeppe RA, Little R, An H, Junck L, Giordani B, et al. Striatal monoamine terminals in Lewy body dementia and Alzheimer's disease. *Ann Neurol* (2004) 55:774–80. doi: 10.1002/ana.20088
- Burguière E, Monteiro P, Mallet L, Feng G, Graybiel AM. Striatal circuits, habits, and implications for obsessive-compulsive disorder. Curr Opin Neurobiol (2015) 0:59–65. doi: 10.1016/j.conb.2014.08.008
- Jung WH, Yücel M, Yun J-Y, Yoon YB, Cho KIK, Parkes L, et al. Altered functional network architecture in orbitofronto-striato-thalamic circuit of unmedicated patients with obsessive-compulsive disorder. *Hum Brain Mapp* (2017) 38:109–19. doi: 10.1002/hbm.23347
- Harrison BJ, Pujol J, Cardoner N, Deus J, Alonso P, López-Solà M, et al. Brain corticostriatal systems and the major clinical symptom dimensions of obsessivecompulsive disorder. *Biol Psychiatry* (2013) 73:321–8. doi: 10.1016/j.biopsych. 2012.10.006
- Denys D, de Vries F, Cath D, Figee M, Vulink N, Veltman DJ, et al. Dopaminergic activity in Tourette syndrome and obsessive-compulsive disorder. Eur Neuropsychopharmacol (2013) 23:1423–31. doi: 10.1016/j.euroneuro.2013.05.012

Conflict of Interest: The authors declare that the research was conducted in the absence of any commercial or financial relationships that could be construed as a potential conflict of interest.

Copyright © 2020 Frileux, Millet and Fossati. This is an open-access article distributed under the terms of the Creative Commons Attribution License (CC BY). The use, distribution or reproduction in other forums is permitted, provided the original author(s) and the copyright owner(s) are credited and that the original publication in this journal is cited, in accordance with accepted academic practice. No use, distribution or reproduction is permitted which does not comply with these terms.