### CASE REPORT



# A rare case of thymoma with CA 19-9 production

Mitsumasa Kawago | Yoshimitsu Hirai | Takuya Ohashi 🗅 Megumi Kiyoi Miwako Miyasaka Yumi Yata Mari Kawaji Aya Fusamoto Hideto Iguchi Hitomi Nakanishi Yoshiharu Nishimura

Department of Thoracic and Cardiovascular Surgery, Wakayama Medical University, Wakayama, Japan

### Correspondence

Takuya Ohashi, Department of Thoracic and Cardiovascular Surgery, Wakayama Medical University, 811-1 Kimiidera, Wakayama City, Wakayama 641-8509, Japan. Email: t-ohashi@wakayama-med.ac.jp

Associate Editor: Phan Nguyen

### **Abstract**

A 72-year-old man was diagnosed as having myasthenia gravis (MG). He underwent computed tomography which revealed an anterior mediastinal tumour. Laboratory examination revealed elevated levels (106.3 U/ml) of carbohydrate antigen (CA) 19-9 in serum. However, no malignant disease was detected on fluorodeoxyglucosepositron emission tomography. A diagnosis of thymoma associated with MG was considered and an extended thymectomy was performed. Histopathologically, thymoma was categorized as stage I based on the Masaoka classification, and as type AB according to the World Health Organization classification. Immunohistochemistry was positive for CA 19-9. The serum levels returned to the normal range postoperatively (16.7 U/ml). Herein, we report an extremely rare case of thymoma with raised levels of CA 19-9.

### KEYWORDS

CA 19-9, myasthenia gravis, thymoma

# INTRODUCTION

Myasthenia gravis (MG) with thymoma is associated with a high rate of malignancy. 1-3 Therefore, imaging examination and tumour markers are performed to rule out malignant disease. Herein, we have reported the case of a patient diagnosed as having thymoma with preoperative elevation of serum carbohydrate antigen (CA) 19-9. However, the serum CA 19-9 levels normalized after excision. Histopathological examination confirmed the production of CA 19-9 in the tumour.

# CASE REPORT

A 72-year-old man was diagnosed as having MG after he was evaluated for fatigue, which gradually worsened approximately 3 years ago. He was treated with 60 mg pyridostigmine bromide and 5 mg prednisolone. The patient was referred to our department for further management after an abnormal shadow was noted on chest computed tomography (CT) performed as

part of a full-body examination. Chest CT showed a  $20 \times 15$  mm well-defined nodule in the anterior mediastinum. Additionally, fluorodeoxyglucose-positron emission tomography/CT showed that the lesion had an accumulated maximum standardized uptake value (SUVmax) of 1.94 in the same area with no abnormal accumulation in other areas (Figure 1). Laboratory studies revealed that the serum CA 19-9 levels were elevated (106.3 U/ml). There were no abnormal findings on upper and lower endoscopy. After high-dose immunoglobulin therapy, an extended thymectomy was performed through a midline sternal incision. The operation time was 2 h and 9 min, and the total blood loss was 40 ml. The patient was extubated and did not require admission to the intensive care unit in the absence of post-operative decrease in respiratory function. The drain was removed the next day, and the patient was discharged unaided 7 days after the surgery.

Histopathological findings were as follows. Macroscopically, a white ampullated mass with clear borders was observed to be covered by a membrane. Microscopic findings included areas of spindle-shaped and small round cells with lymphocytes. There were no mitotic figures or necrosis (Figure 2A).

This is an open access article under the terms of the Creative Commons Attribution-NonCommercial-NoDerivs License, which permits use and distribution in any medium, provided the original work is properly cited, the use is non-commercial and no modifications or adaptations are made.

© 2021 The Authors. Respirology Case Reports published by John Wiley & Sons Australia, Ltd on behalf of The Asian Pacific Society of Respirology.

2 of 3 OHASHI ET AL.

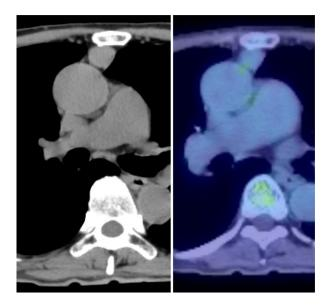

**FIGURE 1** (A) Chest computed tomography (CT) scan reveals a mass, 20 mm in diameter, located in the anterior mediastinum. (B) Positron emission tomography/CT shows a weak accumulation of fluorodeoxyglucose in the anterior mediastinum tumour

On the basis of these findings, a diagnosis of thymoma was made and further categorized as Masaoka stage I and World Health Organization type AB. Immunostaining showed scattered presence of CA 19-9 (Figure 2B), suggestive of a CA 19-9-producing thymoma.

Serum CA 19-9 levels, which were elevated preoperatively (106.3 U/ml), normalized to 45.1 U/ml 14 days after surgery and to 16.7 U/ml on the 40th day post-surgery. The fatigue has gradually lightened. Anti-acetylcholine receptor antibodies also gradually decreased from a maximum of 119.5 to 89.3 nmol/L.

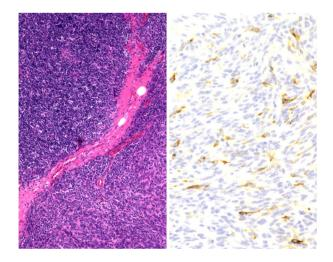

FIGURE 2 (A) Histopathology shows a biphasic mixture of type A with spindle-shaped cells and type B with oval cells rich in lymphocytes (haematoxylin and eosin stain  $\times 40$ ). (B) Immunohistochemical staining is positive for carbohydrate antigen (CA) 19-9 (CA 19-9 stain  $\times 200$ )

# **DISCUSSION**

A thymoma is a tumour originating from the epithelial cells of the thymus that is rarely malignant. Few thymomas have a clinical course like malignant tumours, including invasion, dissemination and metastasis.<sup>4</sup> Therefore, regular follow-up after surgery is essential, but there are no useful tumour markers for early detection of recurrence, and only imaging is performed.<sup>5</sup>

CA 19-9 is known as a tumour marker that was identified in 1979 by Koprowski et al. as a CA recognized by the monoclonal antibody (NS 19-9) produced from the colorectal cancer culture strain (SW1116) as an immune antigen. Serum CA 19-9 levels are high in gastrointestinal cancers (pancreatic, gallbladder and bile duct cancers). Thus, they are effective in the diagnosis, treatment and monitoring recurrence of these cancers. The strain of the cancers of these cancers.

CA 19-9 is synthesized in the normal pancreatic parenchyma and biliary tract. It is also produced by epithelial cells of bronchial glands, salivary glands, gastric mucosa, colon mucosa and uterine mucosa.<sup>8</sup> It is believed that infection and inflammation cause excessive production of CA 19-9 from normal tissues, resulting in elevation of CA 19-9 in the blood.<sup>9-11</sup> In addition, it has been reported that CA 19-9 is secreted into the cyst by endothelial cells that are released into the bloodstream due to increased intracystic pressure.<sup>12,13</sup>

There are several reports about the relationship between elevated CA 19-9 levels in the blood and mediastinal tumours, but most of them are related to that in normal glandular tissue or cysts. Fujishima et al. reported cases of elevated serum CA 19-9 levels in thymic cysts, <sup>14</sup> Yamazaki et al. in bronchogenic cysts<sup>15</sup> and Kitada et al. in teratomas. <sup>16</sup> Although the above are reports of thymic epithelial tumours, Sakai et al. reported a case of thymoma with thymic cyst. The elevation of serum CA 19-9 levels was due to the production of CA 19-9 from the cyst. <sup>17</sup>

These reports are of cases where CA 19-9 was produced from normal glandular tissue or where CA 19-9 was stored in cysts, and not of cases where CA 19-9 was produced from tumour tissue. There are very limited reports of CA 19-9 production from tumour tissue. In thymic epithelial tumours, only one case of CA 19-9-producing thymic carcinoma was reported by Misao et al. They reported that the CA 19-9 levels, which had normalized after surgery, had increased again due to recurrence.

In our case, the patient did not have any obvious benign comorbidities that could cause CA 19-9 elevation. The preoperative serum CA 19-9 level was high at 106.3 U/ml, but the post-operative serum CA 19-9 level had normalized to 16.7 U/ml. Pathologically, macroscopic findings showed no cystic lesions, and immunostaining of CA 19-9 showed scattered staining in the thymic tissue. In conclusion, we consider that this thymoma is a CA 19-9-producing lesion. This case is very useful because reports of CA 19-9-producing thymomas without underlying cystic lesions are very rare. The significance of serum CA 19-9 in thymoma needs further investigation, but it may be an

indicator of thymoma recurrence requiring monitoring for early detection.

## **CONFLICT OF INTEREST**

None declared.

### AUTHOR CONTRIBUTION

Takuya Ohashi and Mitsumasa Kawago were involved in study design and data interpretation. Yoshimitsu Hirai, Megumi Kiyoi, Miwako Miyasaka, Yumi Yata, Mari Kawaji, Aya Fusamoto, Hideto Iguchi, Hitomi Nakanishi and Yoshiharu Nishimura were involved in data analysis. All authors critically revised the report, commented on drafts of the manuscript and approved the final report.

### ETHICS STATEMENT

Appropriate written informed consent was obtained for publication of this case report and accompanying images.

### ORCID

Takuya Ohashi https://orcid.org/0000-0002-1880-4790 Hideto Iguchi https://orcid.org/0000-0002-9643-1475

### REFERENCES

- Papatestas AE, Osserman KE, Kark AE. The relationship between thymus and oncogenesis. A study of the incidence of non thymic malignancy in myasthenia gravis. Cancer. 1971;25:635–45. https://doi.org/10.1038/bjc.1971.79
- 2. Monden Y, Uyama T, Kimura S, Taniki T. Extrathymic malignancy in patients with myasthenia gravis. Eur J Cancer. 1991;27:745–7.
- Masaoka A, Yamakawa Y, Niwa H, Fukai I, Saito Y, Tokudome S, et al. Thymectomy and malignancy. Eur J Cardiothorac Surg. 1994;8: 251–3
- Travis WD, Brambilla E, Burke AP, Marx A, Nicholson AG. World Health Organization classification of tumors of the lung, pleura, thymus and heart. Lyon: IARC Press; 2015.
- Falkson CB, Bezjak A, Darling G, Gregg R, Malthaner R, Maziak DE, et al. The management of thymoma: a systematic review and practice guideline. J Thorac Oncol. 2009;4(7):911–9.
- Koprowski H, Steplewski Z, Mitchell K, Herlyn M, Herlyn D, Fuhrer P. Colorectal carcinoma antigens detected by hybridoma antibodies. Somatic Cell Genet. 1979;5:957–71. https://doi.org/10.1007/ BF01542654
- Perkins GL, Slater ED, Sanders GK, Prichard JG. Serum tumor markers. Am Fam Physician. 2003;68(6):1075–82.

- Kim HR, Lee CH, Kim YW, Han SK, Shim YS, Yim JJ. Increased CA 19-9 level in patients without malignant disease. Clin Chem Lab Med. 2009;47(6):750–4. https://doi.org/10.1515/CCLM.2009.152
- Kodama T, Satoh H, Ishikawa H, Ohtsuka M. Serum levels of CA19-9 in patients with nonmalignant respiratory diseases. J Clin Lab Anal. 2007;21(2):103-6. https://doi.org/10.1002/jcla.20136
- Yamamoto M, Tsuji M, Yamada K, Taniguchi H, Kim YH, Fukuda K, et al. Cyst fluid levels of carcinoembryonic antigen, carbohydrate antigen 19-9, squamous cell carcinoma antigen, and amylase in thyroglossal duct and branchial cleft cyst. Surg Today. 2001;31(6):477–81. https://doi.org/10.1007/s005950170104
- Mikhail P, Le K, Bui C, Mansberg R. Bronchiectasis as a cause of elevated CA-19-9 demonstrated on 18F-FDG PET/CT. Clin Nucl Med. 2018 Mar;43(3):207–8.
- Shimada K, Kiriyama S, Yamashita Y, Karaki Y, Tazawa K, Fujimaki M, et al. Epidermal cyst of the spleen associated with elevated serum and intracystic CA19-9 levels: a rare case report. Jpn J Gastroenterol Surg. 1993;26:942–6. https://doi.org/10.5833/jigs.26.942
- Fujita Y, Tani M, Terasawa H, Kawai M, Ina S, Hirono S, et al. A case of CA19—9 producing splenic cyst. Jpn J Gastroenterol Surg. 2007;40: 1700–5. https://doi.org/10.5833/jjgs.40.1700
- Fujishima N, Matsuoka H, Hokimoto N, Yamai H, Tanida N, Hamaguchi N, et al. A case of a thymic cyst with elevated CA19-9 level in the cystic fluid and serum. Nihon Rinsho Geka Gakkai Zasshi. 2017;78(3):462-6. https://doi.org/10.3919/jjsa.78.462
- Yamazaki Y, Miyamoto H, Anami Y, Morio A, Oh T, Futagawa T, et al. A case of mediastinal esophago-bronchogenic cyst associated with high serum level of CA 19-9. Kyobu Geka. 2001;54(9):805–8.
- Kitada M, Ozawa K, Sato K, Matsuda Y, Hayashi S, Sasajima T. Resection of a mediastinal mature teratoma diagnosed owing to sudden chest pain with elevated preoperative serum CA 19-9. Gen Thorac Cardiovasc Surg. 2010;58:298–301. https://doi.org/10.1007/s11748-009-0523-0
- Sakai S, Kokubo M, Mizutani N, Ishikawa M, Azuma K, Hirose H. A case of thymoma with thymic cyst. Nihon Kyobu Geka Gakkai Zasshi. 1992;40(10):1889–92.
- Misao T, Yamamoto Y, Nakano H, Toyooka S, Yamane M, Satoh K. Primary thymic adenocarcinoma with production of carbohydrate antigen 19-9 and carcinoembryonic antigen. Jpn J Thorac Cardiovasc Surg. 2004;52(1):30–2.

How to cite this article: Ohashi T, Kawago M, Hirai Y, Kiyoi M, Miyasaka M, Yata Y, et al. A rare case of thymoma with CA 19-9 production. Respirology Case Reports. 2021;9:e0844. <a href="https://doi.org/10.1002/rcr2.844">https://doi.org/10.1002/rcr2.844</a>