DOI: 10.1002/cnr2.1589

Revised: 21 September 2021

CASE REPORT

Complete and durable response of pulmonary large-cell neuroendocrine carcinoma to pembrolizumab

Naoki Kadota ¹ Nobuo Hatakey	/ama ¹ Hiroyuki Hino ² Michihiro Kunishige ¹	
Yoshihiro Kondo ¹ Yoshio Okar	10 ¹ Hisanori Machida ¹ Keishi Naruse ³	
Tsutomu Shinohara ⁴ Shoji Saki	yama ² Fumitaka Ogushi ¹ Eiji Takeuchi ⁵ 💿	

¹Department of Respiratory Medicine, National Hospital Organization Kochi Hospital, Kochi, Japan

²Department of Thoracic Surgery, National Hospital Organization Kochi Hospital, Kochi, Japan

³Department of Pathology, National Hospital Organization Kochi Hospital, Kochi, Japan

⁴Department of Community Medicine for Respirology, Graduate School of Biomedical Sciences, Tokushima University, Tokushima, Japan

⁵Department of Clinical Investigation, National Hospital Organization Kochi Hospital, Kochi, Japan

Correspondence

Eiji Takeuchi, Department of Clinical Investigation, National Hospital Organization Kochi Hospital, 1-2-25 Asakuranishimachi, Kochi City, Kochi 780-8077, Japan. Email: eijitake1964@icloud.com

Abstract

Background: Pulmonary large cell neuroendocrine carcinoma (LCNEC) is a rare and aggressive tumor with a poor prognosis and standard therapy has not yet been established.

Cancer Reports

Case: A 65-year-old male with a cough for 2 months presented to our hospital. He was clinically diagnosed with non small cell lung cancer cT3N1M0 stage IIIA and underwent right pneumonectomy. The final diagnosis was pulmonary LCNEC pT3N1M0 stage IIIA. Multiple subcutaneous masses were detected 4 months after surgery, and biopsy revealed postoperative recurrence and metastasis. Chemotherapy with carboplatin plus etoposide was initiated. Subcutaneous masses increased and multiple new brain metastases developed after two cycles. Additional tests revealed that epidermal growth factor receptor and anaplastic lymphoma kinase were negative, and the programmed death ligand 1 (PD-L1) expression rate in tumor cells was 40% (22C3 clones). The primary cells infiltrating the tumor were CD3-positive T cells and CD138-positive plasma cells. Second-line treatment with pembrolizumab was started. The shrinkage of subcutaneous masses was observed after one cycle, and the tumor had completely disappeared after six cycles. Treatment was continued for approximately 2 years. This response has been maintained for 4 years and is still ongoing.

Conclusion: Pembrolizumab may be used as a treatment option for pulmonary LCNEC.

KEYWORDS

complete response, immune checkpoint inhibitor, pembrolizumab, plasma cell, pulmonary large cell neuroendocrine carcinoma

1 | INTRODUCTION

Pulmonary large cell neuroendocrine carcinoma (LCNEC) is a rare and aggressive tumor that is diagnosed based on the high-grade features of more than 10 mitotic figures in 2 mm^2

and the presence of neuroendocrine markers, with characteristics of both small cell lung carcinoma (SCLC) and non small cell lung carcinoma (NSCLC).¹ The prognosis of pulmonary LCNEC is poor and standard therapy has not yet been established.

This is an open access article under the terms of the Creative Commons Attribution License, which permits use, distribution and reproduction in any medium, provided the original work is properly cited.

© 2021 The Authors. Cancer Reports published by Wiley Periodicals LLC.

• WILEY

^{2 of 5} WILEY Cancer Reports

Pembrolizumab is a humanized monoclonal antibody against programmed death 1 (PD-1) with antitumor activity for advanced NSCLC.^{2,3} However, limited information is currently available on the effectiveness of pembrolizumab for pulmonary LCNEC.⁴

We herein report a rare case of the complete response (CR) of pulmonary LCNEC to pembrolizumab.

2 | CASE

A 65-year-old male presented to our hospital with a cough for 2 months. Chest X-ray revealed a tumor shadow in the right middle lung field. He had smoked two packets of cigarettes a day for 47 years and was diagnosed with prostatic cancer at 56 years. The Eastern Cooperative Oncology Group Performance Status was 1. Blood tests

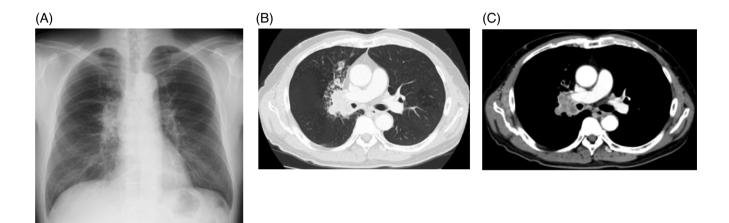

FIGURE 1 (A) Chest X-ray and (B, C) contrast-enhanced CT at the first admission. Chest X-ray and contrast-enhanced CT showed a tumor in the right upper lobe

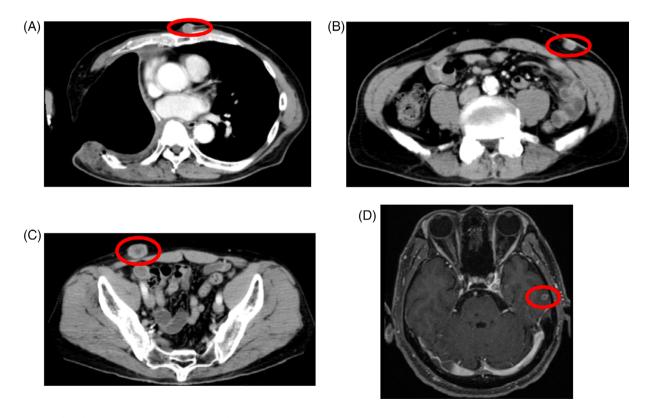

FIGURE 2 (A-C) Contrast-enhanced CT and (D) MRI at the time of postoperative recurrence. Thoracoplasty had been performed due to postoperative empyema. A subcutaneous mass in the precordium and multiple subcutaneous metastases were observed on chest and abdominal CT. MRI showed brain metastasis

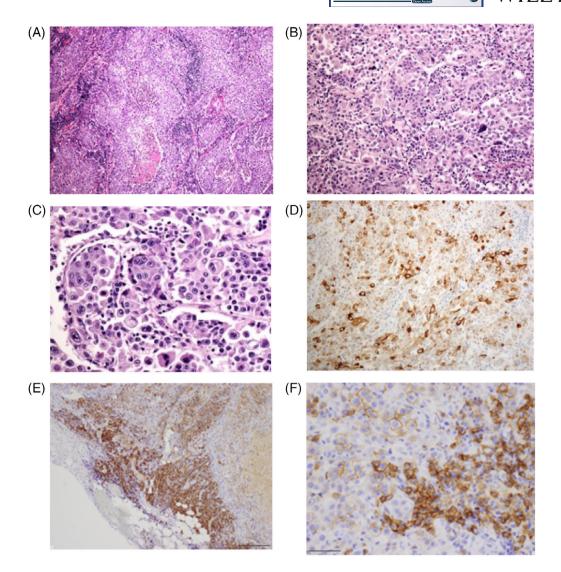

FIGURE 3 (A–C) Hematoxylin and eosin staining showed that tumor cells included atypical large cells and prominent nucleoli. Tumor cells also exhibited neuroendocrine architectural features, such as palisading features and necrotic areas (A, magnification ×40; B, magnification ×200; C, magnification ×400). (D–F) Immunostaining showed that tumor cells were diffusely positive for (D) chromogranin (magnification ×200), (E) CD138 (magnification ×400)

showed normal ranges for white blood cells (8020/µL), red blood cells (540×10^4 /µL), platelets (23.9×10^4 /µL), carcinoembryonic antigen (1.5 ng/mL), cytokeratin 19 fragments (5.7 ng/mL), squamous cell carcinoma-associated antigen (0.9 ng/mL), pro-gastrin-releasing peptide (36.3 pg/mL), and prostate-specific antigen (1.88 ng/mL). A tumor was observed in the right upper lobe on chest X-ray (Figure 1(A)) and contrast-enhanced computed tomography (CT) (Figure 1(B), (C)). No other distant metastases were detected and, thus, the patient underwent right pneumonectomy. The diagnosis was right upper lobe LCNEC pT3N1MO stage IIIA. He underwent thoracoplasty due to postoperative empyema. Four months after right pneumonectomy, a subcutaneous mass in the precordium and multiple subcutaneous metastases were observed on chest and abdominal CT (Figure 2(A)–(C)). Furthermore, magnetic resonance imaging (MRI) showed brain metastasis (Figure 2(D)).

Histopathological imaging revealed that tumor cells had sheets and nests of atypical large cells with prominent nucleoli. Tumor cells exhibited neuroendocrine architectural features (Figure 3(A)-(C)). Immunostaining was negative for CD56 and synaptophysin, but positive for chromogranin, and the final diagnosis was LCNEC (Figure 3 (D)). The primary cells infiltrating the subcutaneous tumor were CD3-positive T cells and CD138-positive plasma cells (Figure 3(E), (F)).

Chemotherapy with carboplatin plus etoposide was initiated. Subcutaneous tumors had increased and new brain metastatic lesions had developed after two cycles. A genetic analysis of the original tumors revealed that epidermal growth factor receptor and anaplastic lymphoma kinase were negative, and the PD-L1 expression rate in tumor cells was 40% (22C3 clones). Pembrolizumab was initiated as a second-line treatment. The shrinkage of subcutaneous masses was noted after one cycle, and the tumor had completely disappeared after six cycles (Figure 4). Treatment was continued for approximately 2 years. This response has been maintained for 4 years and is still ongoing.

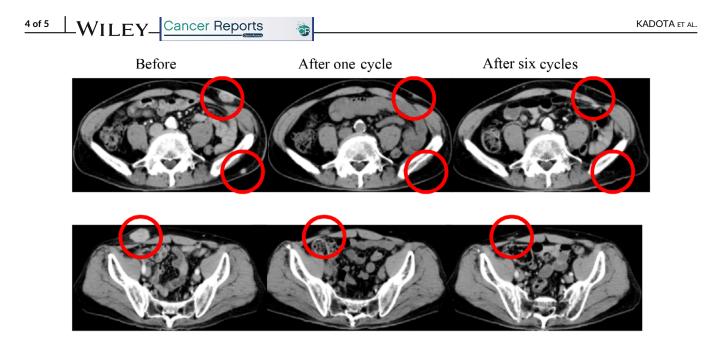

FIGURE 4 CT after pembrolizumab monotherapy. The tumor had completely disappeared after six cycles

No	Author [Ref.]	Age (years)	Sex	Stage	Smoking history (peck-years)	PD- L1: TPS	Chemotherapy	ICIs	Response
1	Wang [<mark>4</mark>]	64	М	Recurrence	40	<1%	3rd line	Pembrolizumab	PR
2	Mauclet [5]	41	F	IIIB	Current smoker	1-5%	2nd line	Nivolumab	pCR
3	Chauhan [6]	57	Unknown	IV	Unknown	Unknown	3rd line	Nivolumab	CR
4	Chauhan [<mark>6</mark>]	39	F	IV	Unknown	Possitive	2nd line	Nivolumab	SD
5	Zhang [<mark>7</mark>]	54	М	Recurrence	40	<1%	1st line	Nivolumab	CR
6	Takimoto [<mark>8</mark>]	62	М	IV	80	<1%	3rd line	Nivolumab	SD
7	Oda [<mark>9</mark>]	60	М	Recurrence	100	Unknown	3rd line	Nivolumab	PR
8	Qin [10]	49	М	IV	Unknown	<1%	2nd line	Nivolumab and ipilimumab	PR
9	Our case	65	М	Recurrence	94	40%	2nd line	Pembrolizumab	CR

TABLE 1 LCNEC patients who responded to immune checkpoint inhibitors

Abbreviations: CR, complete response; PD-L1, programmed death ligand 1; PR, partial response; pCR, pathological complete response; SD, stable disease; TPS, tumor proportion score.

3 | DISCUSSION

We encountered a rare case showing the CR of pulmonary LCNEC to pembrolizumab monotherapy. This response has been maintained for 4 years and is still ongoing. To the best of our knowledge, the CR of pulmonary LCNEC to immune checkpoint inhibitors (ICI) is extremely rare, with only three case reports in the literature.^{5–7}

LCNEC is classified as pulmonary neuroendocrine carcinoma by the 2015 World Health Organization classification. The prognosis of pulmonary LCNEC is poor and standard therapy has not yet been established. However, ICI were effective in several cases of pulmonary LCNEC.^{4,8–10} Our case and previous case reports are summarized in Table 1. The mean age of patients was 55 years, and only two cases were women. Many cases were heavy smokers and PD-L1 expression levels were not high. Two cases were treated with pembrolizumab, six with nivolumab, and one with nivolumab plus ipilimumab. The effects of ICI were CR in four patients, a partial response (PR) in three, and stable disease (SD) in two. In a retrospective cohort of 11 patients with LCNEC treated with ICI, the response rate was 9.1% (one patient) and median progression-free survival was 2.7 months.¹¹

PD-L1 was previously reported to be expressed in approximately 10%–20% of pulmonary LCNEC cases.^{12,13} However, no correlation has been reported between PD-L1 expression levels and OS with ICI. On the other hand, although it was not measured in the present study, pulmonary LCNEC harbors a high mutation burden.¹³ Immune cell infiltration is more frequent in pulmonary LCNEC versus SCLC (58% vs. 23%), as is the expression of PD-L1 on immune cells (46% vs. 23%).¹³ In the present case, the primary cells infiltrating the tumor were CD138-positive plasma cells. A similar case report was published for lung cancer.¹⁴ Tumor-infiltrating plasma cells are regarded as a favorable prognostic factor in lung

cancer.^{15,16} However, this is merely suggestive. In various cancer types, the presence of tertiary lymphoid structures has been associated with longer disease-free and overall survival in patients treated with ICI.¹⁷ In contrast, the suppression of antitumor effects by plasma cell subgroups has been demonstrated.¹⁸ Further studies are needed to identify predictive biomarkers of ICI for LCNEC.

Immunotherapy is expected to improve the prognosis of patients with pulmonary LCNEC.¹⁹ According to the findings of several phase II studies, ICI are a promising therapeutic option for pulmonary LCNEC.²⁰ Therefore, ICI may be used to treat patients with pulmonary LCNEC.

4 | CONCLUSION

We encountered a rare case showing the CR of pulmonary LCNEC to pembrolizumab monotherapy. ICI are a promising treatment option for pulmonary LCNEC.

CONFLICT OF INTEREST

The authors have stated explicitly that there are no conflicts of interest in connection with this article.

AUTHOR CONTRIBUTIONS

All authors had full access to the data in the study and take responsibility for the integrity of the data and the accuracy of the data analysis. Conceptualization, N.H., E.T.; Methodology, M.K., Y.O.; Investigation, Y.K.; Formal Analysis, H.M.; Resources, N.H., H.H.; Writing&Original Draft, N.K.; Writing&Review Editing, E.T.; Visualization, K.N.; Supervision, T.S., S.S., F.O.

DATA AVAILABILITY STATEMENT

The data that support the results of this study are available from the corresponding author upon reasonable request.

ETHICS STATEMENT

Informed consent was obtained to publish this report.

ORCID

Eiji Takeuchi 🕩 https://orcid.org/0000-0003-1541-9747

REFERENCES

- Naidoo J, Santos-Zabala ML, lyriboz T, et al. Large cell neuroendocrine carcinoma of the lung: clinico-pathologic features, treatment, and outcomes. *Clin Lung Cancer*. 2016;17(5):e121-e129.
- Garon EB, Rizvi NA, Hui R, et al. Pembrolizumab for the treatment of non-small-cell lung cancer. N Engl J Med. 2015; 372(21):2018-2028.
- Herbst RS, Baas P, Kim DW, et al. Pembrolizumab versus docetaxel for previously treated, PD-L1-positive, advanced non-small-cell lung cancer (KEYNOTE-010): a randomised controlled trial. *Lancet*. 2016; 387(10027):1540-1550.
- Wang VE, Urisman A, Albacker L, et al. Checkpoint inhibitor is active against large cell neuroendocrine carcinoma with high tumor mutation burden. J Immunother Cancer. 2017;5(1):75.

 Mauclet C, Duplaquet F, Pirard L, et al. Complete tumor response of a locally advanced lung large-cell neuroendocrine carcinoma after palliative thoracic radiotherapy and immunotherapy with nivolumab. *Lung Cancer*. 2019;128:53-56.

Cancer Reports

- Chauhan A, Arnold SM, Kolesar J, Thomas HE, Evers M, Anthony L. Immune checkpoint inhibitors in large cell neuroendocrine carcinoma: current status. *Oncotarget*. 2018;9(18):14738-14740.
- Zhang X, Sun Y, Miao Y, Xu S. Immune checkpoint inhibitor therapy achieved complete response for drug-sensitive EGFR/ALK mutationnegative metastatic pulmonary large-cell neuroendocrine carcinoma with high tumor mutation burden: a case report. *Onco Targets Ther.* 2020;13:8245-8250.
- Takimoto Sato M, Ikezawa Y, Sato M, Suzuki A, Kawai Y. Large cell neuroendocrine carcinoma of the lung that responded to nivolumab: a case report. *Mol Clin Oncol.* 2020;13(1):43-47.
- Oda R, Okuda K, Yamashita Y, et al. Long-term survivor of pulmonary combined large cell neuroendocrine carcinoma treated with nivolumab. *Thorac Cancer*. 2020;11(7):2036-2039.
- Qin Y, Yu M, Zhou L, Jiang L, Huang M. Durable response to combination radiotherapy and immunotherapy in EP-resistant lung largecell neuroendocrine carcinoma with B2M and STK11 mutations: a case report. *Immunotherapy*. 2020;12(4):223-227.
- Naganuma K, Imai H, Yamaguchi O, et al. Efficacy and safety of anti-programed death-1 blockade in previously treated large-cell neuroendocrine carcinoma. *Chemotherapy*. 2021;66(3):65-71.
- Tsuruoka K, Horinouchi H, Goto Y, et al. PD-L1 expression in neuroendocrine tumors of the lung. *Lung Cancer*. 2017;108: 115-120.
- Kim HS, Lee JH, Nam SJ, et al. Association of PD-L1 expression with tumor-infiltrating immune cells and mutation burden in high-grade neuroendocrine carcinoma of the lung. J Thorac Oncol. 2018;13(5): 636-648.
- Suyama T, Fukuda Y, Soda H, et al. Successful treatment with nivolumab for lung cancer with low expression of PD-L1 and prominent tumor-infiltrating B cells and immunoglobulin G. *Thorac Cancer*. 2018;9(6):750-753.
- Lohr M, Edlund K, Botling J, et al. The prognostic relevance of tumour-infiltrating plasma cells and immunoglobulin kappa C indicates an important role of the humoral immune response in non-small cell lung cancer. *Cancer Lett.* 2013;333(2):222-228.
- Gentles AJ, Newman AM, Liu CL, et al. The prognostic landscape of genes and infiltrating immune cells across human cancers. *Nat Med.* 2015;21(8):938-945.
- 17. Jacquelot N, Tellier J, Nutt S, Belz G. Tertiary lymphoid structures and B lymphocytes in cancer prognosis and response to immunotherapies. *Onco Targets Ther.* 2021;10(1):1900508.
- Sun X, Zhang T, Li M, Yin L, Xue J. Immunosuppressive B cells expressing PD-1/PD-L1 in solid tumors: a mini review. QJM. 2019: hcz162. https://doi.org/10.1093/qjmed/hcz162
- Dudnik E, Kareff S, Moskovitz M, et al. Real-world survival outcomes with immune checkpoint inhibitors in large-cell neuroendocrine tumors of lung. J Immunother Cancer. 2021;9(2):e001999.
- Weber MM, Fottner C. Immune checkpoint inhibitors in the treatment of patients with neuroendocrine neoplasia. Oncol Res Treat. 2018;41(5):306-312.

How to cite this article: Kadota N, Hatakeyama N, Hino H, et al. Complete and durable response of pulmonary large-cell neuroendocrine carcinoma to pembrolizumab. *Cancer Reports*. 2022;5(8):e1589. doi:10.1002/cnr2.1589

WILEY