Parasitic infestation of lung: An unusual cause of interstitial pneumonitis

Parth Shah^{1,2}, Arvind H Kate^{1,2}, Nora Nester^{1,2}, Kamlakar Patole³, Joerg D Leuppi¹, Prashant N Chhajed^{1,2}

¹Institute of Pulmonology, Medical Research and Development, ³Department of Pathology, SRL Diagnostics Institute, Mumbai, ²Department of Lung Care and Sleep Centre, Fortis Hiranandani Hospital, Vashi, Maharashtra, India

ABSTRACT

Parasite infections are increasing worldwide due to increasing migration and traveling. Parasitic infections can affect lungs and present as a focal or diffuse lung diseases. High index of suspicion and detailed history are most important. We present a case of interstitial pneumonitis caused by parasite infestation, which was diagnosed on transbronchial lung biopsy.

KEY WORDS: Interstitial pneumonitis, parasitic infestation, transbronchial lung biopsy

Address for correspondence: Dr. Prashant N Chhajed, Institute of Pulmonology, Medical Research and Development, A/405, Sangam, S V Road, Opp Surya Hospital, Above Kotak Mahindra Bank, Santacruz West, Mumbai 400 - 054, India. E-mail: pchhajed@gmail.com

INTRODUCTION

Parasitic infections are increasing worldwide due to rapid urbanization of cities, global warming, and international traveling.^[1] It can affect respiratory system in a variety of ways. The diagnosis of parasitic diseases of the respiratory system is challenging because clinical manifestation and radiological findings are not specific. Thus high index of suspicion and detailed history including traveling history are critical. Parasite can affect airways during both larval and mature adult phases. The larvae can cause airway inflammation, whereas migration of the mature adult worm may cause mechanical obstruction.^[2] We present a case of interstitial pneumonitis caused by parasitic infestation, which was diagnosed on transbronchial lung biopsy (TBLB).

CASE REPORT

A 54-year-old female presented with a history of exertional breathlessness and dry cough for two months.

Access this article online	
Quick Response Code:	Website: www.lungindia.com
	DOI: 10.4103/0970-2113.177456

She was afebrile with SpO₂ of 91% on room air and bilateral crepitations on respiratory examination. Chest radiography showed bilateral reticular nodular opacities in upper and mid zones. Lung function test revealed severe restrictive abnormality with FEV1 of 1.2 L (46.4%), FVC of 1.45 L (45.2%), and FEV1/FVC 83% with reduction in DLCO 1.46 mmol/min/kPa (18%) and corrected value with alveolar volume 0.49 mmol/min/kPa (30%). Six-minute walk distance was 170 m and lowest oxygen saturation was 74%. High-resolution computed tomography (HRCT) of chest showed multiple ill-defined nodular opacities in both lung fields showing centrilobular distribution associated with ground glass opacities bilaterally. Fine reticular densities were seen at places with segments of traction bronchiectasis [Figure 1]. Provisional clinical diagnosis was interstitial lung disease and possible hypersensitivity pneumonitis. Routine complete blood count and biochemistry were normal. Connective tissue markers were negative (RA, Anti-CCP, ANA). Total serum IgE was 145 IU/mL and specific IgE for pigeon droppings (<0.10 k/U) was negative. TBLB showed thickened

This is an open access article distributed under the terms of the Creative Commons Attribution-NonCommercial-ShareAlike 3.0 License, which allows others to remix, tweak, and build upon the work non-commercially, as long as the author is credited and the new creations are licensed under the identical terms.

For reprints contact: reprints@medknow.com

How to cite this article: Shah P, Kate AH, Nester N, Patole K, Leuppi JD, Chhajed PN. Parasitic infestation of lung: An unusual cause of interstitial pneumonitis. Lung India 2016;33:222-4.

alveolar septa with mild lymphoplasmacytic inflammatory infiltrate in the interstitium with cross-sections of calcified parasitic larvae with foreign body giant cell reaction around it [Figure 2]. Travel history revealed frequent travels in the Himalayan belts yearly for 20 years during which she had frequent episodes of diarrhea. Stool examination did not show any ova or cyst or trophozoites. She was given albendazole 400 mg for three days and oral corticosteroids for 12 weeks. Bronchoalveolar lavage (BAL) for tuberculosis culture at 6 weeks was negative. At 6 weeks follow up, she had remarkable clinical improvement with SpO₂ 95% at rest. HRCT chest also showed remarkable improvement after 4 months [Figure 3].

DISCUSSION

Nematodes, trematodes, nd cestodes all can affect respiratory system in different ways. Parasitic infections can present as focal or diffuse lung diseases. Diffuse lung diseases can be further divided into transient pulmonary infiltrates and alveolar or interstitial lung diseases.^[3] Ascariasis, Anchylostomiasis, and Toxocariasis usually cause transient pulmonary infiltrates, whereas Schistosomiasis, Strongyloidiasis, and Tropical pulmonary eosinophilia can cause diffuse interstitial changes, as in the current case.^[3]

Strongyloidiasis causes reticulonodular opacities because of secondary infection, hemorrhage, inflammatory pneumonitis, and bacterial abscess formation.^[4,5] A rare manifestation of pulmonary strongyloidiasis includes granulomatous changes leading to pulmonary fibrosis.^[6] Schistosomiasis eggs that are not passed into bladder or intestinal lumen are the main cause of chronic lung diseases causing granulomatous reaction and fibrosis.^[3] Tropical pulmonary eosinophilia typically results from a hypersensitivity reaction to *Wuchereria bancrofti* and *Brugia malayi*. Tropical pulmonary eosinophilia is an immunological response to microfilariae rather than acute infection, which usually present as reticulonodular opacities.^[3]

The diagnosis of parasitic infections is difficult on chest radiography or HRCT of chest because of nonspecific presentations. It requires high index of suspicion and detailed history including traveling. Bronchoscopy may be helpful for diagnosis of parasitic infestation by variety of ways like direct visualization, BAL, brushing, and TBLB. BAL fluid may reveal eosinophilia with or without parasites.^[2] TBLB or brushing can also identify parasitic larvae in the lung.^[2] Parasitic lung diseases can also show microscopic pulmonary calcification on lung biopsy.^[7] In the current report, transbronchial lung biopsy revealed showed thickened alveolar septa with mild lymphoplasmacytic inflammatory infiltrate in the interstitium with cross-sections of calcified

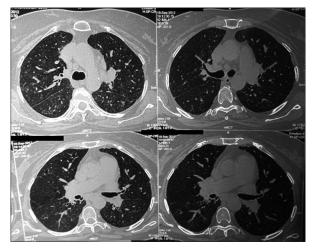

Figure 1: High-resolution computed tomography chest showing multiple ill-defined centrilobular opacities with ground glass opacities bilaterally before treatment

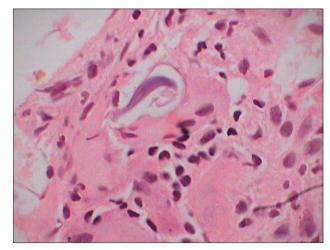

Figure 2: Histopathology image of transbronchial lung biopsy showing calcified larva with thickened alveolar septa with mild lymphoplasmacytic inflammatory infiltrate in the interstitium

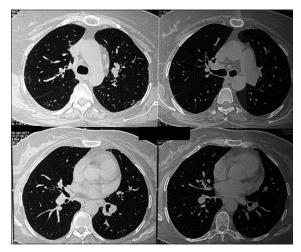

Figure 3: High-resolution computed tomography chest showing remarkable improvement after treatment

parasitic larvae. Thus, highlighting the utility of TBLB in undiagnosed diffuse lung infiltrates.

TBLB is performed for obtaining tissue specimen from peripheral lung masses and focal or diffuse lung infiltrates. The technique is useful in patients with suspected lung cancer, fungal and mycobacterial lung infections, unexplained infiltrates in immunocompromised hosts and in patients with suspected pulmonary sarcoidosis, lymphangitic carcinomatosis, and in selected cases of pulmonary Langerhan's cell histiocytosis, lymphangioleiomyomatosis, and cryptogenic organizing pneumonia.^[8]

CONCLUSION

With increasing travels and worldwide migration, parasitic infections should be considered in differential diagnosis of interstitial lung diseases particularly in the evaluation of diffuse lung infiltrates. Bronchoscopy and transbronchial lung biopsy can be useful in the diagnosis of diffuse lung infiltrates.

Financial support and sponsorship Nil.

Conflicts of interest

There are no conflicts of interest.

REFERENCES

- Martínez S, Restrepo CS, Carrillo JA, Betancourt SL, Franquet T, Varón C, et al. Thoracic manifestation of tropical parasitic infections: A pictorial review. Radiographics 2005;25:135-55.
- Khemasuwan D, Farver CF, Mehta AC. Parasites of the air passages. Chest 2014;145:883-95.
- Kunst H, Mack D, Kon OM, Banerjee AK, Chiodini P, Grant A. Parasitic infections of the lung: A guide for the respiratory physician. Thorax 2011;66:528-36.
- Amstrong P, Wilson A, Dee P, Hansell D. Imaging of Diseases of the Chest. 3rd ed. St. Louis: Mosby; 2000. p. 1039
- Woodring JH, Halfhill H 2nd, Reed JC. Pulmonary strongyloidiasis: Clinical and imaging features. AJR Am J Roentgenol 1994;162:537-42.
- 6. Lin AL, Kessimian N, Benditt JO. Restrictive pulmonary disease due to interlobular septal fibrosis associated with disseminated infection by *Strongyloides stercoralis*. Am J Respir Crit Care Med 1995;151:205-9.
- Barrios R, Martinez-Giron R, Pina-Oviedo S. Interpretation of Lung biopsies with parasitic versus pseudoparasitic structures: Artifacts that resemble parasites and parasites that resembles artifacts. In: Barrios R, Haque AK, editors. Parasitic diseases of the lungs.Springer Berlin Heidelberg; 2013. p. 95-107.
- Jain P, Hadique S, Mehta AC. Transbronchial lung biopsy. In: Jain P, Mehta AC, editors. Interventional Bronchoscopy A Clinical Guide. New York: Springer Science + Business Media; 2013. p. 15-44.