An unusual case of hyalohyphomycosis due to *Purpureocillium lilacinum* in a patient with myasthenia gravis

Ramya Raghavan¹, Gomathi Chithra¹, Sanal Fernandez², Bettadpura Shamana Suryanarayana², Rakesh Singh^{1*}

Article Info ABSTRACT Article type: Background and Purpose: Purpureocillium lilacinum (previously known as Case report Paecilomyces lilacinus) and Paecilomyces variotii cause hyalohyphomycosis. Case report: In this study, we present a case of multiple subcutaneous abscesses of the lower limbs due to Purpureocillium lilacinum in a patient with myasthenia gravis and uncontrolled diabetes. Subcutaneous involvement of the lower limbs with this fungus is an unusual presentation. Pus aspirate collected on multiple occasions revealed hyaline septate hyphae under microscopic examination and Purpureocillium lilacinum grew on Article History: Sabouraud Dextrose Agar. The patient was initially treated by surgical excision and Received: 25 April 2018 itraconazole therapy. Swelling regressed but discharge was noticed from the excision site Revised: 04 September 2018 after three months of itraconazole therapy. Culture from the discharge material yielded Accepted: 09 September 2018 the same fungal growth. Treatment was changed to ketoconazole and he responded. Conclusion: This case report emphasizes the importance of identifying *Purpureocillium* lilacinum at an unusual site like the lower limbs in an immunocompromised patient. * Corresponding author: Ketoconazole may be used as an alternative treatment option for hyalohyphomycosis Rakesh Singh caused by Purpureocillium lilacinum.

Department of Microbiology, Jawaharlal Institute of Postgraduate Medical Education and Research, Puducherry, India.

Email: drrakesh1976@yahoo.com

cal Education and Research, Paecilomyces lilacinus, Purpureocillium lilacinum cherry, India.

> How to cite this paper

Raghavan R, Chithra G, Fernandez S, Shamana Suryanarayana B, Singh R. An unusual case of hyalohyphomycosis due to *Purpureocillium lilacinum* in a patient with myasthenia gravis. Curr Med Mycol. 2018; 4(2): 36-39. DOI: 10.18502/cmm.4.2.62

Introduction

Paecilomyces lilacinum (earlier known as Paecilomyces lilacinus) and Paecilomyces variotii cause hyalohyphomycosis. Other species occasionally associated with the disease are Paecilomyces marquandii and Paecilomyces javanicus [1]. Purpureocillium lilacinum is a saprophytic fungus with ubiquitous distribution [2]. It causes oculomycosis or skin and soft tissue infections and sometimes deep-seated infection [2].

Purpureocillium lilacinum is reported to be resistant to the most commonly used antifungals like fluconazole, itraconazole, and terbinafine. Voriconazole and posaconazole are effective antifungals used for treating this infection. Species identification of the causative agent is crucial as Paecilomyces variotii is resistant to voriconazole [3]. Ketoconazole is rarely used in the treatment of hyalohyphomycosis caused by Purpureocillium lilacinum. Wessolossky et al. treated a patient of olecranon bursitis caused by Purpureocillium lilacinum by ketoconazole and surgical debridement [4]. Herein, we described a case of subcutaneous soft tissue abscess of the lower limbs caused by *Purpureocillium lilacinum* in an immunocompromised patient treated with ketoconazole.

Case report

Keywords: Hyalohyphomycosis, Immunocompromised patient, Myasthenia gravis,

A 34-year-old male driver who was suffering from myasthenia gravis presented to the medical emergency department of Jawaharlal Institute of Postgraduate Medical Education and Research, Puducherry, India, with increasing fatigability, ptosis, and diplopia for seven days. The patient was a native from the same city. Informed consent was obtained from the patient for using his clinical information and images for the academic and research purposes.

The patient had undergone thymectomy four years ago for myasthenia gravis and was on tablet prednisolone 40 mg once daily, tablet pyridostigmine 90 mg six-hourly for five years, and tablet cyclosporine 200 mg twice daily for the last one year. The patient had also developed steroid-induced diabetes mellitus one year ago and had received insulin therapy. His vitals were stable. There were

Copyright© 2018, Published by Mazandaran University of Medical Sciences on behalf of Iranian Society of Medical Mycology and Invasive Fungi Research Center. This is an open-access article distributed under the terms of the Creative Commons Attribution 4.0 International (CC BY) License (http://creativecommons.org/) which permits unrestricted use, distribution and reproduction in any medium, provided appropriate credit to the original author(s) and the source, provide a link to the Creative Commons license, and indicate if changes were made.

¹ Department of Microbiology, Jawaharlal Institute of Postgraduate Medical Education and Research, Puducherry, India

² Department of Medicine, Jawaharlal Institute of Postgraduate Medical Education and Research, Puducherry, India

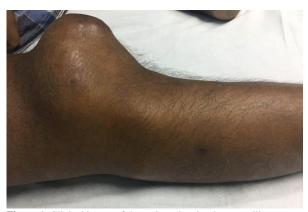

Figure 1. Clinical image of the patient showing knee swelling

multiple painless swellings in the right leg region for the preceding one month; the biggest swelling measured 10×7 cm near the knee region (Figure 1) and multiple small swellings were noticed between the knee and ankle. There was no history of previous similar swellings. His random blood sugar at the time of admission was 345 mg/dl and HbA1c 10.7%. Insulin dose was adjusted and it reduced to 135 mg/ml on the fifth day of admission.

Ultrasound of the swelling near the right knee showed multiloculated collections with moving echoes in the knee joint. The pus was yellowish, not foul smelling and not blood stained. The 10% potassium hydroxide (KOH) mount showed thin, septate, hyaline, and branched hyphae (Figure 2). The pus was inoculated on Sabouraud Dextrose Agar (SDA) and incubated at 25°C in multiple tubes. All the culture tubes grew flat, densely floccose, and velvety lilac colour colonies and the reverse was offwhite within seven days of incubation (Figure 3). Lactophenol cotton blue stain (LPCB) preparation of the growth revealed thin hyaline septate hyphae with irregularly branching conidiophores. Phialides were more elongated and densely clustered and had a tapering end. The conidia were elliptical, in long

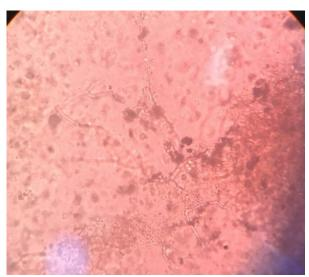

Figure 2. 10% potassium hydroxide mount showing thin, septate, hyaline and branched hyphae (400X magnification)



Figure 3. Culture on Sabouraud Dextrose Agar (SDA) showing flat and velvety lilac colour colonies

unbranched chains, and phenotypically identified as *Purpureocillium lilacinum* (Figure 4).

Purpureocillium lilacinum was again isolated from two more pus aspirates, which were sent at varied intervals over the next one week. Antifungal susceptibility testing could not be performed because of logistic reasons. The fungal culture was confirmed by National Culture Collection of Pathogenic Fungi, Centre of Advance Research in Medical Mycology, WHO Collaborating Centre, Chandigarh, India (ID no. IL2892) by sequencing of internal transcribed spacer (ITS) region. The sequence was submitted to the gene bank database with the accession number MH714911.

The patient was started on antifungal tablet itraconazole 300 mg once daily. The swellings were surgically excised and histopathological examination of the excised tissue revealed thin septate hyaline hyphae. After three months of itraconazole therapy, the patient had no new swellings but complained of a

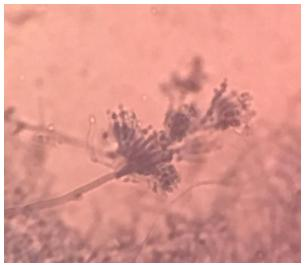

Figure 4. Lactophenol cotton blue showing thin hyaline septate hyphae with irregularly branching conidiophores, elongated phialides, which have a tapering end and are densely clustered (400X magnification)

serous discharge at one of the excision sites. The discharge was collected and 10% KOH mount of the discharge was negative for fungal elements, but the culture grew *Purpureocillium lilacinum* again. Itraconazole therapy was extended for another month at the same dose, but the patient had recurrence of small swellings. Treatment was changed to tablet ketoconazole 200 mg once a day for three months. The swellings responded well to ketoconazole. He remained asymptomatic and swelling regressed after one month of ketoconazole therapy.

Discussion

Purpureocillium lilacinum is one of the emerging fungal pathogens [2]. The incidence of hyalohyphomycosis due to this organism is on the rise and is associated with a mortality of around 25% [4]. It causes sinusitis, keratitis, wound infections, as well as skin and nail infections like onychomycosis, vaginitis, and endophthalmitis [5-7]. Deep infections are rare, though a case of osteomyelitis [2] and a case of disseminated disease [7] have been reported. Though toe nail onychomycosis has been described previously [6], subcutaneous involvement of the lower limbs has not been reported to the best of our knowledge. Hence, the present case is an unusual presentation of Purpureocillium lilacinum. This patient was having two recognized risk factors for opportunistic infections, namely long-term immunosuppresive therapy and poorly controlled diabetes mellitus.

The mode of entry of the fungus usually involves traumatic inoculation, inhalation, and rarely through indwelling catheters [8] and fluids contaminated with conidia of *Purpureocillium lilacinum* [8, 9]. This organism has been found to be useful as a bio-pesticide to control nematodes that attack plant roots [10]. There was no known exposure to such bio-pesticides for the patient. He might have acquired the fungi through traumatic inoculation of the conidia, but the exact source is highly uncertain in this patient.

Identification of *Purpureocillium lilacinum* was made by its lilac obverse colour, and penicillus type of culture morphology, which differentiated it from *Penicillium* spp. and *Paecilomyces* spp. The ability to sporulate in tissue is one of the characteristic features of this fungus, which may be used for its identification in biopsy specimen [11]. Molecular techniques such as ribosomal DNA sequencing may be utilized to confirm its identity [12].

It is essential to differentiate *Purpureocillium lilacinum* and *Paecilomyces variotii* as causative agents of hyalohyphomycosis because *Purpureocillium lilacinum* responds poorly to itraconazole, amphotericin B, and echinocandins but responds well to voriconazole [13]. In contrast, *Paecilomyces variotii* is susceptible to most antifungal drugs, except voriconazole. This patient did not respond to itraconazole therapy and voriconazole could not be started due to economic constraints. Ketoconazole was tried and the patient responded. This finding is in

accordance with the case reports by Sharma et al. [14] and Wessolossky et al. [4]. The present case is the third case who responded to ketoconazole. Accordingly, ketoconazole may be used as an alternative treatment for *Purpureocillium lilacinum* infections in resource-limited settings. More studies are required to establish this observation.

Conclusion

This case highlights the possibility of hyalohyphomycosis due to *Purpureocillium lilacinum* at an unusual site like the lower limbs. In resource-limited settings, ketoconazole may be used as an alternative treatment option.

Acknowledgments

We are thankful to the National Culture Collection of Pathogenic Fungi, Centre of Advance Research in Medical Mycology, WHO Collaborating Centre for research and reference on fungi of medical importance, Postgraduate Institute of Medical Education and Research (PGIMER), Chandigarh for the sequencing of our isolate.

Author's contribution

R. R. wrote the initial draft under the guidance of Rakesh Singh. S. F. and B. S. S. provided the clinical and treatment details. R. R. and G. C. performed the laboratory tests. R. S. provided the laboratory support and edited the final manuscript.

Conflicts of interest

None declared.

Financial disclosure

None declared.

References

- Luangsa-Ard J, Houbraken J, van Doorn T, Hong SB, Borman AM, Hywel-Jones NL, et al. Purpureocillium, a new genus for the medically important *Paecilomyces lilacinus*. FEMS Microbiol Lett. 2011; 321(2):141-9.
- Pastor FJ, Guarro J. Clinical manifestations, treatment and outcome of *Paecilomyces lilacinus* infections. Clin Microbiol Infect. 2006; 12(10):948-60.
- 3. Antas PR, Brito MM, Peixoto É, Ponte CG, Borba CM. Neglected and emerging fungal infections: review of hyalohyphomycosis by *Paecilomyces lilacinus* focusing in disease burden, *in vitro* antifungal susceptibility and management. Microbes Infect. 2012; 14(1):1-8.
- 4. Wessolossky M, Haran JP, Bagchi K. *Paecilomyces lilacinus* olecranon bursitis in an immunocompromised host: case report and review. Diagn Microbiol Infect Dis. 2008; 61(3):354-7.
- Saberhagen C, Klotz SA, Bartholomew W, Drews D, Dixon A. Infection due to *Paecilomyces lilacinus*: a challenging clinical identification. Clin Infect Dis. 1997; 25(6):1411-3.
- Naik AU, Gadewar SB. Paecilomyces Keratitis in Western India: a case report. J Clin Diagn Res. 2017; 11(2):ND01-2.
- 7. Evans JM, Wang AL, Elewski BE. Successful treatment

- of *Paecilomyces lilacinus* onychomycosis with Efinaconazole and tavaborole. Skin Appendage Disord. 2016; 1(4):169-71.
- 8. Carey J, D'Amico R, Sutton DA, Rinaldi MG. *Paecilomyces lilacinus* vaginitis in an immunocompetent patient. Emerg Infect Dis. 2003; 9(9):1155-8.
- 9. Orth B, Frei R, Itin PH, Rinaldi MG, Speck B, Gratwohl A, et al. Outbreak of invasive mycoses caused by *Paecilomyces lilacinus* from a contaminated skin lotion. Ann Intern Med. 1996; 125(10):799-806.
- 10. Crow WT. Effects of a commercial formulation of Paecilomyces lilacinus Strain 251 on overseeded Bermudagrass infested with Belonolaimus longicaudatus. J Nematol. 2013; 45(3):223-7.
- 11. Liu K, Howell DN, Perfect JR, Schell WA. Morphologic

- criteria for the preliminary identification of *Fusarium*, *Paecilomyces*, and *Acremonium* species by histopathology. Am J Clin Pathol. 1998; 109(1):45-54.
- 12. Iwen PC, Hinrichs SH, Rupp ME. Utilization of the internal transcribed spacer regions as molecular targets to detect and identify human fungal pathogens. Med Mycol. 2002; 40(1):87-109.
- 13. Castelli MV, Alastruey-Izquierdo A, Cuesta I, Monzon A, Mellado E, Rodriguez-Tudela JL, et al. Susceptibility testing and molecular classification of *Paecilomyces* spp. Antimicrob Agents Chemother. 2008; 52(8):2926-8.
- Sharma V, Angrup A, Panwar P, Verma S, Singh D, Kanga A. Keratitis by *Paecilomyces lilacinus*: a case report from Sub-Himalayan region. Indian J Med Microbiol. 2015; 33(4):585-7.