









CORRECTION

Open Access



# Correction to: Malaria causes long-term effects on markers of iron status in children: a critical assessment of existing clinical and epidemiological tools

Filip C. Castberg<sup>1,2</sup> , Edem W. Sarbah<sup>3</sup> , Kwadwo A. Koram<sup>3</sup> , Nicholas Opoku<sup>4,5</sup> , Michael F. Ofori<sup>3</sup> , Bjarne Styrisshave<sup>6</sup> , Lars Hviid<sup>1,7</sup>  and Jørgen A. L. Kurtzhals<sup>1,2\*</sup> 

## Correction to: *Malar J* (2018) 17:464

<https://doi.org/10.1186/s12936-018-2609-6>

Following publication of the original article [1], the authors flagged that the article had published with an incorrect version of Fig. 7, and that in the 'Laboratory methods' subsection of the Methods the unit for hepcidin ('nmol/L') had been miswritten as 'mmol/L'.

These errors have now been corrected in the original article and the corrected figure may be found in this correction. Regarding the figure, the authors would like to highlight to the reader that the N values for hepcidin in Fig. 7 have been corrected and that at hepcidin Day 7, the p-value symbol has been corrected from "\*" to "\*\*".

The original article can be found online at <https://doi.org/10.1186/s12936-018-2609-6>.

\*Correspondence: [joku@sund.ku.dk](mailto:joku@sund.ku.dk)

<sup>1</sup> Department of Immunology and Microbiology, Faculty of Health and Medical Sciences, Centre for Medical Parasitology, University of Copenhagen, Copenhagen, Denmark  
Full list of author information is available at the end of the article



© The Author(s) 2022. **Open Access** This article is licensed under a Creative Commons Attribution 4.0 International License, which permits use, sharing, adaptation, distribution and reproduction in any medium or format, as long as you give appropriate credit to the original author(s) and the source, provide a link to the Creative Commons licence, and indicate if changes were made. The images or other third party material in this article are included in the article's Creative Commons licence, unless indicated otherwise in a credit line to the material. If material is not included in the article's Creative Commons licence and your intended use is not permitted by statutory regulation or exceeds the permitted use, you will need to obtain permission directly from the copyright holder. To view a copy of this licence, visit <http://creativecommons.org/licenses/by/4.0/>. The Creative Commons Public Domain Dedication waiver (<http://creativecommons.org/publicdomain/zero/1.0/>) applies to the data made available in this article, unless otherwise stated in a credit line to the data.



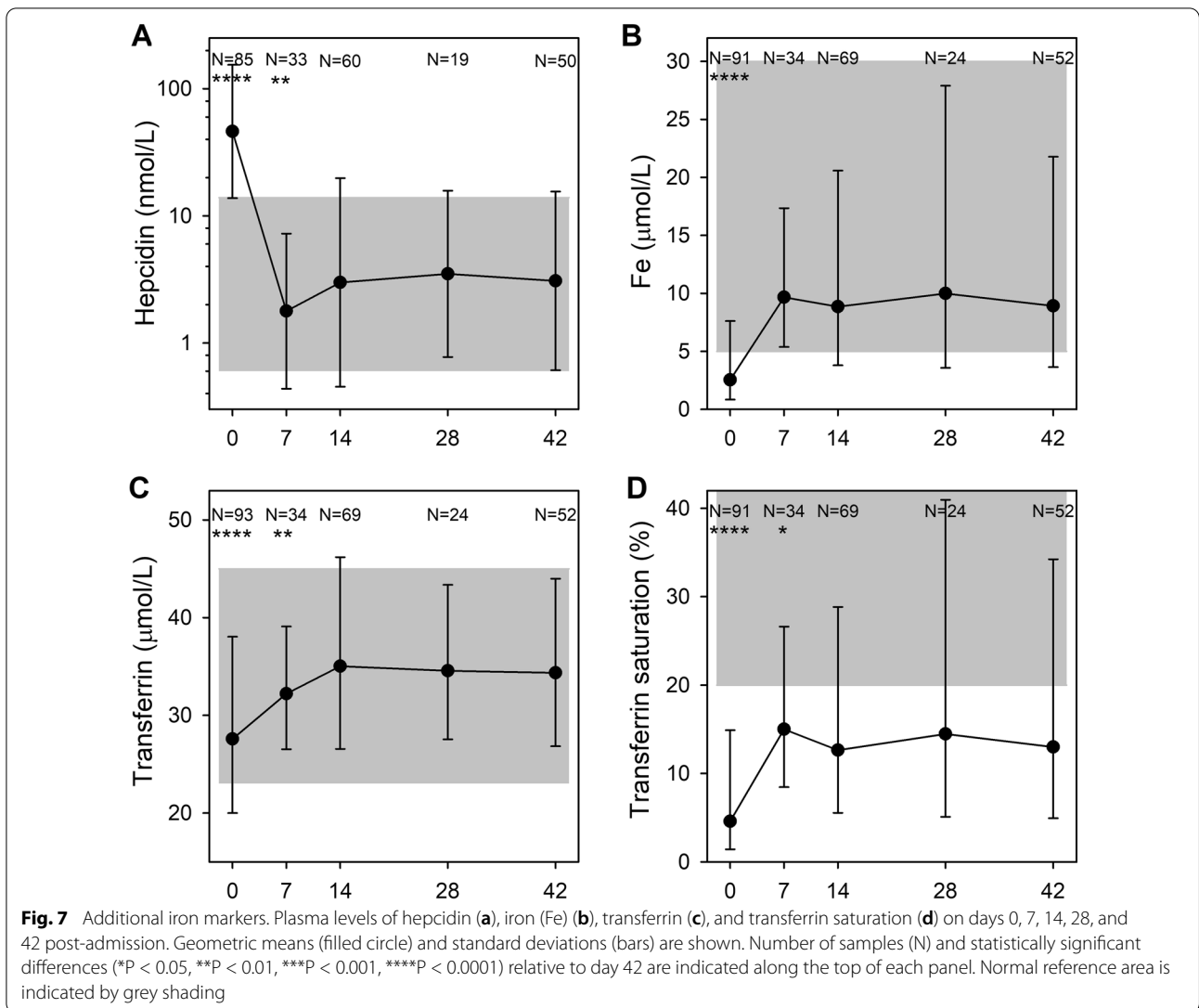

**Author details**

<sup>1</sup>Department of Immunology and Microbiology, Faculty of Health and Medical Sciences, Centre for Medical Parasitology, University of Copenhagen, Copenhagen, Denmark. <sup>2</sup>Department of Clinical Microbiology, Centre for Medical Parasitology, Copenhagen University Hospital (Rigshospitalet), Copenhagen, Denmark. <sup>3</sup>Noguchi Memorial Institute for Medical Research, Accra, Ghana. <sup>4</sup>Hohoe Municipality Hospital, Hohoe, Ghana. <sup>5</sup>Present Address: School of Public Health, University of Health and Allied Sciences, Ho, Ghana. <sup>6</sup>Toxicology and Drug Metabolism Group, Department of Pharmacy, Faculty of Health and Medical Sciences, University of Copenhagen, Copenhagen, Denmark. <sup>7</sup>Centre for Medical Parasitology, Department of Infectious Diseases, Copenhagen University Hospital (Rigshospitalet), Copenhagen, Denmark.

epidemiological tools. *Malar J.* 2018;17:464. <https://doi.org/10.1186/s12936-018-2609-6>

**Publisher's Note**

Springer Nature remains neutral with regard to jurisdictional claims in published maps and institutional affiliations.

Published online: 07 April 2022

**Reference**

1. Castberg FC, Sarbah EW, Koram KA, Opoku N, Ofori MF, Stylishave B, Hviid L, Kurtzhals JAL. Malaria causes long-term effects on markers of iron status in children: a critical assessment of existing clinical and