An unusual finding of the pectoralis major muscle: decussation of sternal fibers across the midline

Halle Burley¹, Georgi P. Georgiev², Joe Iwanaga³, Aaron S. Dumont³, R. Shane Tubbs^{3,4,5,6}

¹Western University of Health Sciences, College of Osteopathic Medicine of the Pacific Northwest, Lebanon, OR, USA, ²Department of Orthopedics and Traumatology, University Hospital Queen Giovanna-ISUL, Medical University of Sofia, Sofia, Bulgaria, ³Department of Neurosurgery, Tulane Center for Clinical Neurosciences, Tulane University School of Medicine, New Orleans, LA, ⁴Department of Structural and Cellular Biology, Tulane University School of Medicine, New Orleans, LA, ⁵Department of Neurosurgery and Ochsner Neuroscience Institute, Ochsner Health System, New Orleans, LA, USA, ⁶Department of Anatomical Sciences, St. George's University, St. George's, Grenada, West Indies

Abstract: Variations of the pectoralis major muscle are commonly seen. However, during the routine dissection of an adult male cadaver, an apparently uncommon muscular variant was identified. In this cadaver, the sternal heads of the left and right pectoralis muscles crossed the midline and interdigitated with one another. In addition, the clavicular heads of both pectoralis major muscles were separated from the remaining parts of the muscles. Such anatomical variants such be kept in mind by clinicians and surgeons during patient evaluation and treatment.

Key words: Pectorais muscles, Anatomic variation, Anatomy, Cadaver

Received March 16, 2020; Revised April 23, 2020; Accepted April 29, 2020

Introduction

The pectoralis major is composed of three heads: a clavicular head originating from the anterior border of the medial clavicle, a sternocostal head originating from the anterior surface of the sternum and second-sixth costal cartilages, and an abdominal head originating from the aponeurosis of the external oblique [1]. These three heads insert together as the pectoralis major tendon in the bicipital groove. Variations to this general organization are common, occurring six times more frequently than any other muscle or muscle group in the body [1, 2]. Herein, we present a case with bilaterally separated clavicular heads and sternal fibers

Corresponding author:

Joe Iwanaga 🙃

Department of Neurosurgery, Tulane Center for Clinical Neurosciences, Tulane University School of Medicine, New Orleans, LA 70112, USA E-mail: iwanagajoeca@gmail.com

Copyright © 2020. Anatomy & Cell Biology

that decussate across the midline. Variation in the degree of separation between the left and right sternocostal heads as well as interdigitation of the fibers has been described, but complete decussation remains rare [1, 2]. Many muscles surrounding the pectoralis major are capable of compensation, so anatomical variations usually produce only minor functional deficits, if they manifest clinically at all [3, 4]. However, awareness of potential variation has important surgical implications for flap reconstructions, breast surgeries, and other chest wall operations.

Case Report

During the routine dissection of an elderly adult male aged 92 years at death, two unusual findings involving the pectoralis major muscles were noted. First, the upper fibers of the sternal heads of the left and right pectoralis major muscles decussated across the sternum to join the muscle fibers of the contralateral pectorialis major muscle (Fig. 1). These decussating fibers crossed primarily over the manu-

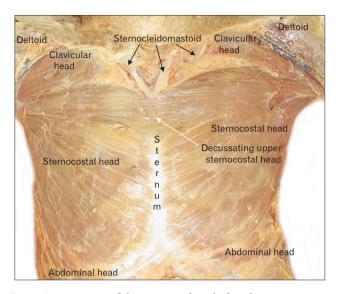

Fig. 1. Anterior view of the specimen described in the present report. Note the bilaterally separated clavicular heads of the pectoralis major muscle. Also, the sternocostl fibers are seen decussating across the midline over the sternum.

brium of the sternum and began just inferior to the sternal attachment of the sternocleidomastoid muscles. Inferior to this unusual decussation, the remainder of the sternocostal heads of the left and right pectoralis major attached ipsilaterally in normal fashion. Secondly, the clavicular parts of the left and right pectorialis major muscles were separated from the remaining parts of these muscles and only united laterally at the insertion of the muscles (Fig. 1). The gap between the clavicular and sternal heads was filled with normal adipose tissues. Both pectoralis muscles and all of their parts were innervated by the medial and lateral pectoral nerves. No other anatomical variations were noted in this specimen.

Discussion

The pectoralis major is one of the most highly variable muscles in the human body. Upward of a dozen atypical configurations have been documented in reports in the literature, including the absence of one or more heads or the entire muscle, unusual groupings of heads within the muscle or with surrounding muscles, and the presence of one or more accessory muscles. Absence of the sternocostal head with accompanying hypertrophy of the clavicular head and an absent pectoralis minor is relatively common among aberrations, as is the absence of the entire pectoralis major as a feature of Poland syndrome [1-3, 5, 6]. Absence or variation of the abdominal head of the pectoralis major has been well documented [1]. Plentiful examples of additional muscles can be found in the literature, for example, an accessory head of the pectoralis major, one or more sternalis muscles, various slips of muscle originating or inserting at unusual locations, and even a double pectoralis major [1-3, 6-8]. Separated clavicular heads are the most common variation in the grouping of the pectoralis major and may or may not be fused with the deltoid muscle [3-5, 9].

While the separated clavicular heads seen in this particular case are not unheard of, decussation of the sternal fibers is rare. A study by Haladaj et al. [4] of 80 cadaveric specimens found that separation of the clavicular head from the sternocostal head occurred in 27.5% of cases. However, aside from a brief mention of decussating clavicular fibers by Bergman et al., other reports of decussation of the sternocostal fibers is difficult to find in the literature [2].

Unsurprisingly, with a wide range of morphological variation comes a wide range of clinical presentations. Patients with atypical pectoralis major musculature usually do not notice any functional deficits [3-5]. A study by Lee and Chun [5] in 1991 found some decrease in peak torque and horizontal adduction power in the setting of congenital absence of the pectoralis major, but aside from difficulty with specific actions like throwing and climbing the patient was not significantly affected. Atypical insertions of the pectoralis major and presence of certain accessory muscles, especially those in the axillary region, can potentially entrap the nearby axillary artery or branches of the brachial plexus [3, 6, 9]. Often the symptoms of this kind of neurovascular entrapment resemble thoracic outlet syndrome [3].

Structural effects of pectoralis major variations do not always manifest clinically. Dissections by Soni et al. [10] and Venieratos et al. [3] demonstrated that fusion of the clavicular head with the deltoid may displace the cephalic vein superficially or abort it altogether, presumably without significant symptoms during the patient's life. In cases of atypical musculature, patterns of innervation are generally conserved, although of course independently formed variations of innervation have been documented [4, 11]. In addition to their local associations, pectoralis major variations are correlated with greater incidence of skull anomalies, adrenal anomalies, and anencephaly [12].

Knowledge of anatomy and possible variations is critical to successful chest wall surgeries, especially breast augmentations or reconstructions and pectoralis major flaps [3, 13, 14]. In breast augmentations or reconstructions, accessory mus-

culature can shift the pocket for the implant, prolong tissue expansion, or lead to excess scarring unless the surgical plan is adjusted accordingly [6]. If the pectoralis major is entirely absent it can prevent successful implant placement altogether [3]. In flap surgeries, the pectoralis major has been used locally for coverage of postoperative sternal wound infections and mediastinal wounds, and in head and neck surgery for oromandibular and pharyngoesophageal reconstructions [3]. Awareness of the anatomy of the pectoral region in its many forms is critical to the creation and placement of a successful flap.

Although pectoralis major variations are not usually detected on imaging, anatomical abnormalities may present a challenge for radiologists [6]. In the event that a muscular variation does produce symptoms, it can be difficult to differentiate baseline atypical anatomy from a soft tissue tumor [3]. Even determining the presence or absence of an accessory muscle can be problematic, for example, studies assessing sternalis muscle prevalence using various imaging modalities have reported anywhere from a 0.018% prevalence (mammography, n=105,860 specimens) to a 10.5% prevalence (computed tomography, n=1,896 specimens) [2, 7, 8].

In conclusion, as many detailed descriptions focused on the variations of the human muscles have not mentioned interdigitating fibers between the left and right pectoralis major muscles [15], we believe our cadaveric finding is very uncommon as we could not find any previous literature. However, such variants such be kept in mind by clinicians and surgeons during patient evaluation and treatment.

ORCID

Halle Burley: https://orcid.org/0000-0001-5837-1566 Georgi P. Georgiev: https://orcid.org/0000-0001-8343-0337 Joe Iwanaga: https://orcid.org/0000-0002-8502-7952 Aaron S. Dumont: https://orcid.org/0000-0002-8077-8992 R. Shane Tubbs: https://orcid.org/0000-0003-1317-1047

Author Contributions

Conceptualization: JI, ASD, RST. Data acquisition: JI, GPG. Data analysis or interpretation: HB, JI. Drafting of the manuscript: HB, GPG, JI. Critical revision of the manuscript: ASD, RST. Approval of the final version of the manuscript: all authors.

Conflicts of Interest

No potential conflict of interest relevant to this article was reported.

Acknowledgements

The authors wish to thank the individuals who donated their bodies for the advancement of education and research.

References

- 1. Snosek M, Loukas M. Thoracic wall muscles. In: Tubbs RS, Shoja MM, Loukas M, editors. Bergman's comprehensive encyclopedia of human anatomic variation. Hoboken: John Wiley & Sons, Inc; 2016. p.335-68.
- 2. Tubbs RS, Shoja MM, Loukas M. Bergman's comprehensive encyclopedia of human anatomic variation. Hoboken: John Wiley & Sons; 2016.
- 3. Venieratos D, Samolis A, Piagkou M, Douvetzemis S, Kourotzoglou A, Natsis K. The chondrocoracoideus muscle: a rare anatomical variant of the pectoral area. Acta Med Acad 2017;46:155-61.
- 4. Haładaj R, Wysiadecki G, Clarke E, Polguj M, Topol M. Anatomical variations of the pectoralis major muscle: notes on their impact on pectoral nerve innervation patterns and discussion on their clinical relevance. Biomed Res Int 2019;2019:6212039.
- 5. Lee YH, Chun SI. Congenital absence of pectoralis major: a case report and isokinetic analysis of shoulder motion. Yonsei Med J 1991;32:87-90.
- 6. Huber KM, Boyd TG, Quillo AR, Wilhelmi BJ. Implications of anomalous pectoralis muscle in reconstructive breast surgery: the oblique pectoralis anterior. Eplasty 2012;12:e44.
- 7. Katara P, Chauhan S, Arora R, Saini P. A unilateral rectus sternalis muscle: rare but normal anatomical variant of anterior chest wall musculature. J Clin Diagn Res 2013;7:2665-7.
- 8. Shiotani M, Higuchi T, Yoshimura N, Kiguchi T, Takahashi N, Maeda H, Aoyama H. The sternalis muscle: radiologic findings on MDCT. Jpn J Radiol 2012;30:729-34.
- 9. Klaassen Z, Sorenson E, Tubbs RS, Arya R, Meloy P, Shah R, Shirk S, Loukas M. Thoracic outlet syndrome: a neurological and vascular disorder. Clin Anat 2014;27:724-32.
- 10. Soni S, Rath G, Suri R, Kumar H. Anomalous pectoral musculature. Anat Sci Int 2008;83:310-3.
- 11. Loukas M, Louis RG Jr, Fogg QA, Hallner B, Gupta AA. An unusual innervation of pectoralis minor and major muscles from a branch of the intercostobrachial nerve. Clin Anat 2006;19:347-9.
- 12. Schulman MR, Chun JK. The conjoined sternalis-pectoralis muscle flap in immediate tissue expander reconstruction after mastectomy. Ann Plast Surg 2005;55:672-5.
- 13. Baek WY, Byun IH, Seok Kim Y, Jung BK, Yun IS, Roh TS.

- - Variance of the pectoralis major in relation to the inframammary fold and the pectoralis minor and its application to breast surgery. Clin Anat 2017;30:357-61.
- 14. Solari F, Bracken B. Anatomy, Thorax, Pectoralis Major Major. [Internet]. Treasure Island (FL), StatPearls Publishing, 2018 [cited
- 2019 Jun 20]. Available from: https://www.ncbi.nlm.nih.gov/ books/NBK525991/
- 15. Mori M. Statistics on the musculature of the Japanese. Okajimas Folia Anat Jpn 1964;40:195-300.