

Journal section: Oral Medicine and Pathology
 Publication Types: Case Report

doi:10.4317/jced.55134
<http://dx.doi.org/10.4317/jced.55134>

Pigmented odontogenic keratocyst: Report of a rare case and review of the literature

**Carla-Isabelly Rodrigues-Fernandes ¹, Paulo-Rogério-Ferreti Bonan ², Elaine-Judite-de Amorim Carvalho ³,
 Celeste Sánchez-Romero ⁴, Oslei-Paes de Almeida ⁵, Danyel-Elias-da Cruz Perez ³**

¹ DDS, MSc student, Piracicaba Dental School, Oral Pathology Area, State University of Campinas, Piracicaba, São Paulo, Brazil

² DDS, PhD, School of Dentistry, Stomatology Unit, Universidade Federal da Paraíba, João Pessoa, Paraíba, Brazil

³ DDS, PhD, Professor, School of Dentistry, Oral Pathology Unit, Universidade Federal de Pernambuco, Recife, Pernambuco, Brazil

⁴ DDS, PhD student, Piracicaba Dental School, Oral Pathology Area, State University of Campinas, Piracicaba, São Paulo, Brazil

⁵ DDS, PhD, Professor, Piracicaba Dental School, Oral Pathology Area, State University of Campinas, Piracicaba, São Paulo, Brazil

Correspondence:

Universidade Federal de Pernambuco.
 Departamento de Clínica e Odontologia Preventiva
 4a Travessa Professor Artur de Sá, s/n
 Cidade Universitária.CEP: 50740-521. Recife/PE, Brazil
danyel.perez@ufpe.br

Rodrigues-Fernandes CI, Bonan PRF, Carvalho EJA, Sánchez-Romero C, de Almeida OP, Perez DEC. Pigmented odontogenic keratocyst: Report of a rare case and review of the literature. J Clin Exp Dent. 2018;10(12):e1230-4.
<http://www.medicinaoral.com/odo/volumenes/v10i12/jcedv10i12p1230.pdf>

Received: 10/07/2018
 Accepted: 15/10/2018

Article Number: 55134 <http://www.medicinaoral.com/odo/indice.htm>
 © Medicina Oral S. L. C.I.F. B 96689336 - eISSN: 1989-5488
 eMail: jced@jced.es
Indexed in:
 Pubmed
 Pubmed Central® (PMC)
 Scopus
 DOI® System

Abstract

Pigmented odontogenic keratocyst (OKC) is very rare and its etiology remains uncertain. To the best of our knowledge, only 9 cases of pigmented OKC have been published in English-language literature. This report describes a pigmented OKC in a 14-year-old black male patient. Radiographically, the lesion appeared as a well-circumscribed, unilocular, and radiolucent image. A surgical excision was performed. Histopathological examination revealed an OKC. Additionally, a brownish, sparsed, intracytoplasmic pigmentation was observed in the basal cell layer, which was positive for Fontana-Masson staining. Immunohistochemistry reactions revealed positive dendritic cells for S-100 protein, HMB45 and Melan A. No clinical and imaging signs of recurrence were observed after 24 months. In conclusion, melanin apparently does not represent a factor for distinct biological behavior in OKC.

Key words: Melanin, melanocytes, odontogenic cyst, odontogenic keratocyst, pigmented.

Introduction

The odontogenic keratocyst (OKC) is an odontogenic cyst with potential to reach a large size, and presents high recurrence rates. Radiographic findings of OKC include uni- or multilocular radiolucency, surrounded by smooth or scalloped margins, usually with sclerotic borders. Microscopically, OKC presents a regular thin cystic epithelial lining composed of stratified squamous epithelium, with a corrugated parakeratinized surface, a

well-defined palisading columnar or cuboidal basal cell layer, and subepithelial clefts (1-3).

Pigmented odontogenic lesions are rare and their etiology remains uncertain. In these lesions, melanin is observed within the cytoplasm of the cystic lining epithelium or tumor cells. Calcifying odontogenic cyst is the odontogenic lesion most commonly associated with pigmentation (4). Pigmented OKC is very rare, with only 9 cases previously published in the English-language literature.

rature (4-9). Thus, the purpose of this study was to report a case of pigmented OKC and discuss the hypotheses for this uncommon manifestation.

Case Report

The patient, a 14-year-old black male was referred for diagnosis of a painless lesion located in the anterior mandibular region. His family could not determine the duration of the lesion. The patient had good general health and absence of extraoral changes. Intraoral examination revealed a painless swelling in the mandibular incisor region, which was covered by intact mucosa with normal color (Fig. 1).

Radiographically, the lesion appeared as an unilocular, radiolucent image, with well-defined borders and sclerotic margins. The lesion also caused divergence of the roots of the mandibular left lateral incisor and canine, which was non-erupted (Fig.1). OKC and central giant cell lesion were the main diagnostic hypotheses.

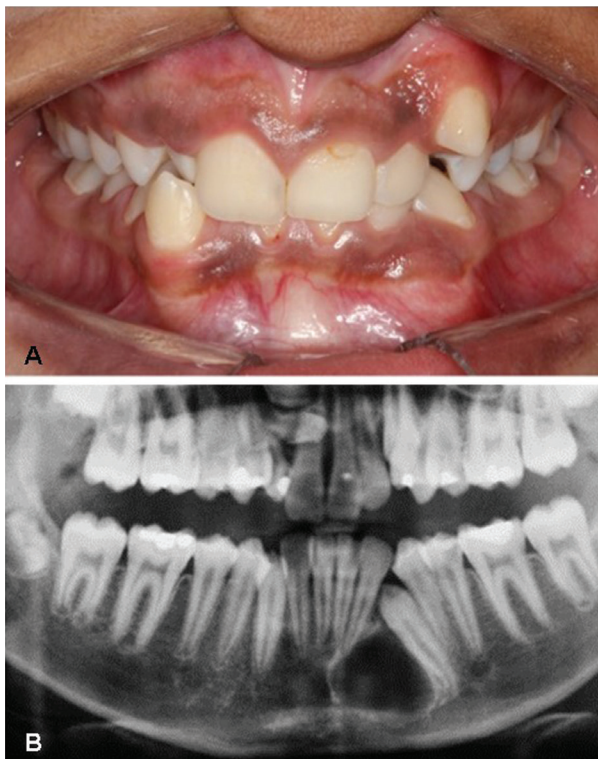

Fig. 1: A, Intraoral examination revealed a slight swelling in the left mandibular body, which was covered by normal mucosa. B, Panoramic radiograph showing a well-circumscribed radiolucent lesion displacing the roots of the mandibular left lateral incisor and non-erupted canine.

Under local anesthesia, an excision was performed, due to the notable plane of cleavage when the whole lesion was detached from mandibular bone by means of vigorous curettage. During the surgical procedure, a white-colored material, similar to keratin, was noted, stron-

gly suggestive of OKC. The left mandibular canine was also removed. Histopathological examination revealed a cystic lesion, lined with parakeratinised, stratified, squamous epithelium. The parakeratin appeared corrugated and the basal cell layer showed a palisade arrangement. The fibrous capsule did not present any inflammatory reaction. Additionally, a sparse, brownish, intracytoplasmic pigmentation was observed in the epithelial cells, mainly in the basal layer (Fig. 2). The histopathological diagnosis was OKC. However, the intracytoplasmic pigmentation was further investigated.

The intracytoplasmic pigment was positive for Fontana-Masson staining. Immunohistochemistry reactions showed dendritic cells positive for S-100 protein (polyclonal, dilution 1:10,000), HMB45 (clone HMB45, dilution 1:200), and Melan A (clone A103, dilution 1:800), all localized in the basal cell layer. These findings confirmed the presence of melanocytes and melanin in the cystic epithelial lining. Thus, the final diagnosis was pigmented OKC.

Currently, the patient is under periodic follow up, and no clinical and imaging signs of recurrence have been observed 24 months after the surgical procedure, with complete bone repair.

Discussion

Pigmented odontogenic lesions are rare but this finding has been observed in a wide variety of lesions, such as calcifying odontogenic cyst, odontogenic keratocyst, adenomatoid odontogenic tumor, ameloblastic fibro-odontoma, complex odontoma, odonto-ameloblastoma, ameloblastic fibroma, odontogenic fibroma, ameloblastic fibro-dentinoma, dentigerous cyst, lateral periodontal cyst, botryoid odontogenic cyst, malignant ameloblastoma, ameloblastic carcinoma, and intraosseous primary carcinoma (4-16).

From a total of 50 cases of pigmented odontogenic lesions published in the English-language literature, only 9 were OKC, which included 6 Japanese patients, 1 white British, 1 black American and 1 West Indian patient (6,7,9,14,15). The pigmented OKCs, including the current case, apparently showed a higher predilection for young patients, with a mean age of 17.5 years (ranging from 11 to 26 years). Six cases occurred in females and 4 in male patients. Two cases presented non-syndromic multiple OKCs (6,15) and one reported the case of a patient with nevoid basal cell carcinoma syndrome (6). The main clinical features of pigmented OKCs are summarized in Table 1.

Relative to the special staining, two studies used Fontana-Masson staining to determine the presence of melanin (6,7), similar to the present case. A case series concluded that the intracytoplasmic pigmentation in an OKC was melanin based on hematoxylin-eosin staining only, and no additional procedure to determine the pre-

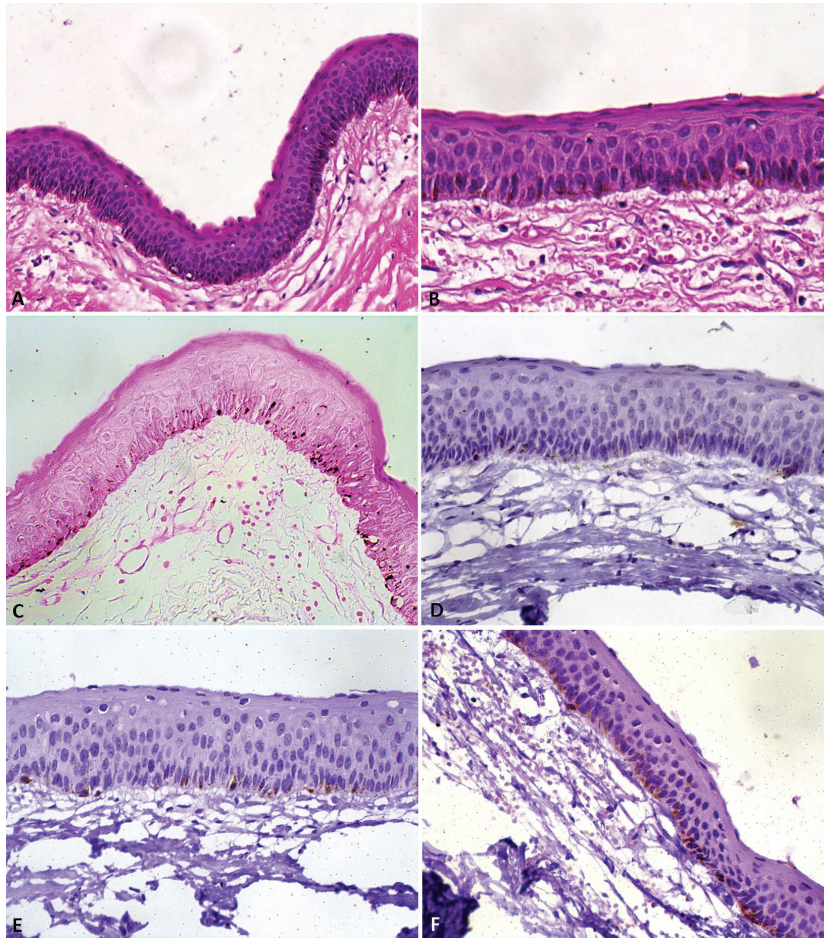

Fig. 2: A, Epithelial lining showing corrugated parakeratin, palisading basal cell layer and intracytoplasmic dark brown pigment mainly in basal keratinocytes (hematoxylin-eosin, x100). B, Intracytoplasmic pigment in high-power field (hematoxylin-eosin, x200). C, Intracytoplasmic pigment positive for Fontana-Masson staining (Fontana-Masson, x200). D, Dendritic cells in basal layer positive for S-100 protein (x200). E, Dendritic cells positive for Melan-A, localized in basal cell layer (x200). F, Dendritic cells positive for HMB-45 in basal cell layer (x200).

sence of melanocytes was performed (14). Another case utilized electron microscopy to identify melanocytes (7). Only one study, apart from the present study, performed immunochemistry reactions, in which positive dendritic cells for S100, HMB45 and Melan A were observed in the cystic epithelial lining (9), mainly in basal cell layer. This immunohistochemical profile was also observed in our case.

Several authors have discussed the occurrence of melanin and melanocytes in odontogenic lesions, whose origin remains speculative. The neural crest comprises a diversity of cells, which includes ganglion cells, melanocytes, odontoblasts, and choroidal cells. The movement of these cells has been demonstrated as a balance of active movement and passive displacement, and their subsequent course of differentiation is a product of the synchrony between molecular activity and interactions with the surrounding cells and the environment (17).

The dental lamina originates from the primitive oral lining and the neural crest cells play an important role in odontogenesis as reflected in the reciprocal induction that occurs between inner enamel epithelium and cells of the dental papilla, which originate from ectomesenchyme. Differentiation of melanocytes in this neural crest cell-rich zone is thus possible (18). Moreover, Lawson *et al.* (19) observed the presence of melanocytes within the dental lamina and tooth buds of human fetuses, with 12 to 18 weeks, and showed that mucosal melanocytes have a tendency to accumulate around the attachment zone of the dental lamina to the oral epithelium. This suggested the dual role of neural crest cells in melanocyte differentiation, as well as in the formation of the tooth anlage (18-20). Thus, it is considered that melanocytes are present at the base of the dental lamina, and occasionally, may become part of some odontogenic lesions (4-7,20,21), including the OKC.

Table 1: Clinical features of pigmented odontogenic keratocysts reported in the English-language literature.

Authors	Gender	Age	Ethnicity/Nationality	Site	Radiographic features
Browne (1971) (15)	Female	Not available	West Indian, British	Not available	Not available
Brannon (1977) (14)	Male	Not available	Black, American	Not available	Not available
Macleod <i>et al.</i> (1985) (7)	Female	20	White, British	Mandibular right third molar region	Radiolucent image with well-defined margins, extending posteriorly from the molar region into the ascending ramus
Takeda <i>et al.</i> (1985) (6)	Male	16	Japanese	Mandibular right third molar region	Not available
	Female	26	Japanese	Mandibular left third molar region	Not available
	Female	15	Japanese	Mandibular right third molar region	Not available
	Male	15	Japanese	Mandibular left third molar region*	Not available
	Female	11	Japanese	Mandibular anterior region** Mandibular left premolar region** Maxillary left molar region**	Not available
Ishida <i>et al.</i> (2013) (9)	Female	23	Japanese	Mandibular right third molar region	Well-circumscribed unilocular radiolucency associated with impacted right mandibular third molar
Current case (2018)	Male	14	Black, Brazilian	Mandibular anterior region	Well-circumscribed radiolucent image causing divergence of the roots of the affected teeth

* Patient with non-syndromic multiple cysts.

** Patient with nevoid basal cell carcinoma syndrome.

Other authors discussed that tumor or cystic odontogenic tissue could have potential for neuroectodermal differentiation and then stimulate the formation of melanocytes (4,5). Particularly in OKC, these inactive melanocytes present in the cystic epithelial lining could be activated under unknown circumstances and produce melanin (4-6). Another study also considered that the presence of melanocytes in odontogenic lesions was due to the migration of such cells through the mesenchyme rather than the ectoderm (12). Additionally, some studies considered the association between ethnicity and pigmented OKC, especially due to the number of cases reported in Japanese patients (6,9,18).

Information with regard to treatment, prognosis and follow up of pigmented OKC was mentioned in one previous case only, in which surgical enucleation was performed. The recovery was uneventful and postoperative radiographs demonstrated bone regeneration (7), as demonstrated in this present case. The absence of detailed clinical and follow up information in previous cases does not permit an accurate evaluation about clinical behavior of pigmented OKCs (6,9,14,15). Thus, apart from

the few cases previously reported, it remains difficult to assert whether there are behavioral differences between pigmented and non-pigmented OKC.

In conclusion, pigmented OKC is a rare finding and based on this case, the presence of melanocytes apparently did not represent a factor for distinct biological behavior. However, given this peculiar presentation, further investigation about etiology and behavior is necessary to elucidate the theories involving pigmented OKC and other pigmented odontogenic lesions.

References

1. Azevedo RS, Cabral MG, dos Santos TC, de Oliveira AV, de Almeida OP, Pires FR. Histopathological features of keratocyst odontogenic tumor: a descriptive study of 177 cases from a Brazilian population. *Int J Surg Pathol.* 2012;20:154-60.
2. Boffano P, Ruga E, Gallesio C. Keratocystic odontogenic tumor (odontogenic keratocyst): preliminary retrospective review of epidemiologic, clinical, and radiologic features of 261 lesions from University of Turin. *J Oral Maxillofac Surg.* 2010;68:2994-9.
3. Meara JG, Shah S, Li KK, Cunningham MJ. The odontogenic keratocyst: a 20-year clinicopathologic review. *Laryngoscope.* 1998;108:280-3.
4. Han PP, Nagatsuka H, Siar CH, Tsujigiwa H, Gunduz M, Tamamura R, et al. A pigmented calcifying cystic odontogenic tumor associated

with compound odontoma: a case report and review of literature. *Head Face Med.* 2007;3:35.

5. Buchner A, David R, Carpenter W, Leider J. Pigmented lateral periodontal cyst and other pigmented odontogenic lesions. *Oral Dis.* 1996;2:299-302.
6. Takeda Y, Kuroda M, Suzuki A, Fujioka Y. Melanocytes in odontogenic keratocyst. *Acta Pathol Jpn.* 1985;35:899-903.
7. Macleod RI, Fanibunda KB, Soames JV. A pigmented odontogenic keratocyst. *Br J Oral Maxillofac Surg.* 1985;23:216-9.
8. Aldred MJ, Gray AR. A pigmented adenomatoid odontogenic tumor. *Oral Surg Oral Med Oral Pathol.* 1990;70:86-9.
9. Ishida M, Koshinuma S, Oue K, Higo T, Yamamoto G, Okabe H. Pigmented keratocystic odontogenic tumor: A case report with review of the literature. *Mol Clin Oncol.* 2013;1:430-2.
10. Parrini S, Chisci G, Capuano A. Pigmented dentigerous cyst. *J Craniofac Surg.* 2013;24:2212-3.
11. Takeda Y. Melanocytes in malignant ameloblastoma. *Pathol Int.* 1996;46:777-81.
12. Takeda Y, Sato H, Satoh M, Nakamura S, Yamamoto H. Pigmented ameloblastic fibrodentinoma: a novel melanin-pigmented intraosseous odontogenic lesion. *Virchows Arch.* 2000;437:454-8.
13. Takeda Y, Yamamoto H. Case report of a pigmented dentigerous cyst and a review of the literature on pigmented odontogenic cysts. *J Oral Sci.* 2000;42:43-6.
14. Brannon RB. The odontogenic keratocyst: A clinicopathologic study of 312 cases, Part II. Histologic features. *Oral Surg Oral Med Oral Pathol.* 1977;43:233-55.
15. Browne RM. The odontogenic keratocyst. Histological features and their correlation with clinical behaviour. *Br Dent J.* 1971;131:249-59.
16. Ijiri R, Onuma K, Ikeda M, Kato K, Toyoda Y, Nagashima Y, et al. Pigmented intraosseous odontogenic carcinoma of the maxilla: a pediatric case report and differential diagnosis. *Hum Pathol.* 2001;32:880-4.
17. Bhanu U, Kulkarni R, Boaz K, Srikant N. Pigmented odontogenic tumors: Adding color to diagnosis? *J Oral Maxillofac Pathol.* 2014;18:398-402.
18. Manaktala N, Boaz K, Soni KM, Natarajan S, Ahmed J, Bhat K, Kottieth Pallam N, Lewis Aj. Odontogenic Cyst with Verrucous Proliferation Exhibiting Melanin Pigmentation. *Case Rep Pathol.* 2017;2017:1-6.
19. Lawson W, Abacil IF, Zak FG. Studies on melanocytes. V. The presence of melanocytes in the human dental primordium: an explanation for pigmented lesions of the jaws. *Oral Surg Oral Med Oral Pathol.* 1976;42:375-80.
20. Warter A, George-Diolombi G, Chazal M, Ango A. Melanin in a dentigerous cyst and associated adenomatoid odontogenic tumor. *Cancer.* 1990;66:786-8.
21. Barrett AW, Scully C. Human oral mucosal melanocytes: a review. *J Oral Pathol Med.* 1994;23:97-103.

Conflict of Interest

The authors declare no conflict of interest.