



# Perspective FLAIRectomy: Resecting beyond the Contrast Margin for Glioblastoma

Alexander F. Haddad 🗅, Jacob S. Young, Ramin A. Morshed and Mitchel S. Berger \*

Department of Neurological Surgery, University of California San Francisco, 505 Parnassus Ave, M-779, San Francisco, CA 94143, USA; alexander.haddad@ucsf.edu (A.F.H.); jacob.young@ucsf.edu (J.S.Y.); ramin.morshed@ucsf.edu (R.A.M.)

\* Correspondence: mitchel.berger@ucsf.edu; Tel.: +1-0112-(415)-514-9820

**Abstract:** The standard of care for isocitrate dehydrogenase (IDH)-wildtype glioblastoma (GBM) is maximal resection followed by chemotherapy and radiation. Studies investigating the resection of GBM have primarily focused on the contrast enhancing portion of the tumor on magnetic resonance imaging. Histopathological studies, however, have demonstrated tumor infiltration within peritumoral fluid-attenuated inversion recovery (FLAIR) abnormalities, which is often not resected. The histopathology of FLAIR and local recurrence patterns of GBM have prompted interest in the resection of peri-tumoral FLAIR, or FLAIRectomy. To this point, recent studies have suggested a significant survival benefit associated with safe peri-tumoral FLAIR resection. In this review, we discuss the evidence surrounding the composition of peri-tumoral FLAIR, outcomes associated with FLAIRectomy, future directions of the field, and potential implications for patients.

Keywords: glioblastoma; resection; extent of resection; flair



Citation: Haddad, A.F.; Young, J.S.; Morshed, R.A.; Berger, M.S. FLAIRectomy: Resecting beyond the Contrast Margin for Glioblastoma. *Brain Sci.* 2022, *12*, 544. https:// doi.org/10.3390/brainsci12050544

Academic Editors: Antonino Raco and Roberto Altieri

Received: 30 March 2022 Accepted: 21 April 2022 Published: 25 April 2022

**Publisher's Note:** MDPI stays neutral with regard to jurisdictional claims in published maps and institutional affiliations.



**Copyright:** © 2022 by the authors. Licensee MDPI, Basel, Switzerland. This article is an open access article distributed under the terms and conditions of the Creative Commons Attribution (CC BY) license (https:// creativecommons.org/licenses/by/ 4.0/).

## 1. Introduction

IDH (isocitrate dehydrogenase)-wildtype glioblastoma (GBM) is the most common primary malignant brain tumor and is highly aggressive, with a dismal prognosis despite standard of care treatment including surgical resection, radiation, and chemotherapy [1,2]. Surgical resection for GBM has primarily focused on maximal resection of the contrastenhancing tumor and subsequent survival benefits [3]. Yet despite gross total resection of the contrast enhancing tumor, most patients experience recurrence near the resection bed (Figure 1). This has sparked recent investigation into whether resecting the non-contrast enhancing FLAIR positive tumor, or FLAIRectomy, is of benefit. In this article, we discuss the composition of peri-tumoral FLAIR in the context of GBM, studies investigating the role of FLAIR resection, and the future of FLAIRectomy.

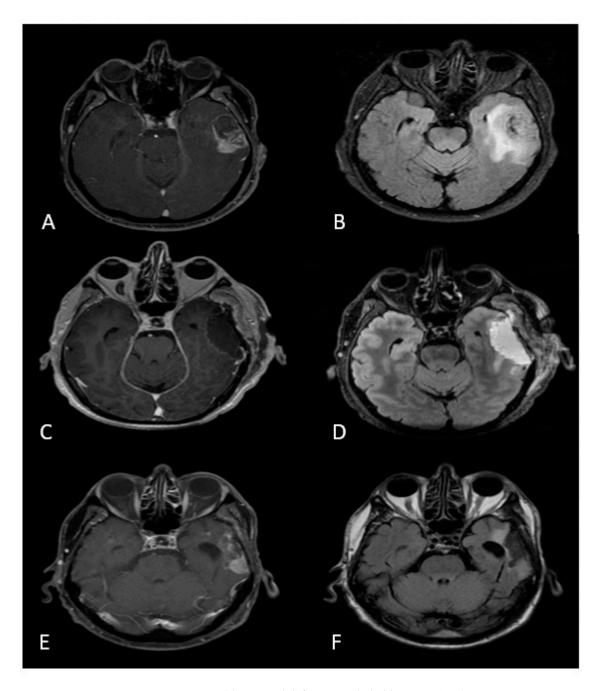

**Figure 1.** 71-year-old man with left temporal glioblastoma. (**A**,**B**) Preoperative T1 post-contrast and T2 FLAIR MRI demonstrating large ring enhancing left temporal lesion. (**C**,**D**) Postoperative T1 post-contrast and T2 FLAIR MRI highlighting gross total resection of the contrast enhancing lesion, with some minimal residual FLAIR signal. (**E**,**F**) 11-month postoperative T1 post-contrast and T2 FLAIR MRI showing a contrast enhancing lesion in the left temporal lobe near the resection cavity consistent with recurrence.

### 2. What Is FLAIR?

Magnetic resonance imaging (MRI) is a crucial tool utilized by neurosurgeons and neuro-oncologists to assess GBM tumors, including in the preoperative, postoperative, and even intraoperative settings [4,5]. Contrast enhanced T1- weighted imaging can aid in providing insight into the presence of blood brain barrier breakdown, with contrast enhancement potentially suggesting a higher grade lesion. However, T2- weighted sequences are much more sensitive to differences the water content of the brain [4]. Fluid-attenuated inversion recovery (FLAIR) T2 weighted images involve the suppression of T2 signal

from cerebrospinal fluid (CSF) in order to better highlight pathologic processes. FLAIR changes on imaging have been suggested to have an increased sensitivity in detecting leptomeningeal spread of tumors and non-contrast enhancing lesions [4]. FLAIR hyperintensity on imaging often extends beyond the contrast-enhancing portion of a GBM tumor, and there is growing interest into the tumor microenvironment composition within areas of FLAIR change [6–8].

There is a relative paucity of studies comparing regional microscopic histopathological tumor invasion with preoperative MRI features. A 2010 study by Yamahara et al. evaluated seven autopsy brains of GBM patients, finding that significant tumor cell infiltration was detected up to 14 mm from the tumor border as defined by the contrast enhancing area on MRI [9]. This finding was further supported in a study of 119 GBM tissue specimens by Barajas et al. who found that >80% of non-enhancing samples contained evidence of tumor cells on histopathologic analysis [10]. Most studies have demonstrated higher cellularity within areas of enhancing regions compared to non-enhancing regions [10,11]. In contrast, a recent study of 37 patients with GBM by Eidel et al. using stereotactic biopsy specimens of tumor tissue found that non-enhancing tissue had the highest content of viable tumor cells with a similar average cell density to contrast enhancing tissue [12].

One limitation of these prior studies is that a comprehensive microenvironment evaluation of the FLAIR region was not performed. Focus has been given to the non-enhancing tumor area just beyond the enhancing edge of the tumor. Yet, FLAIR signal also represents edema and inflammatory milieu, and it is still unclear to what degree tumor invasion versus inflammation account for these imaging changes. Wurtemberger et al. compared the histopathologic features of T2 hyperintense regions on MRI between GBM and metastasis, specifically evaluating edema pattern and tumor infiltration; they found that perilesional T2 hyperintensities in GBM contained additional tumor infiltration while perimetastatic T2 hyperintensities were more likely composed of increased free water and vasogenic edema [13]. The FLAIR characteristics of tumor infiltration and edema also differ significantly. Edema is more commonly found in the white matter and respects the cortical ribbon while FLAIR associated with gliomas and tumor infiltration frequently involves gray matter and can cause some parenchymal expansion [14–16]. In addition, FLAIR signal associated with edema can be more hyperintense than when it is associated with glioma tumor infiltration [17].

Unsurprisingly perhaps, in light of the aforementioned studies, the extent of noncontrast enhancing tumor associated with a GBM has also been correlated with patient survival in specific circumstances. Jain et al. found that the presence of non-enhancing GBM signal crossing the midline was associated with worse survival [18]. Similarly, in a study of 151 GBM patients, Lasocki et al. demonstrated that increased non-enhancing cortical signal abnormality was associated with worse survival, albeit in peripherally located lesions [19].

In summary, FLAIR signal in GBM contains infiltrative tumor cells and the amount of FLAIR signal abnormality surrounding a GBM is correlated with survival in specific circumstances. In addition, the peri-resection cavity location of most recurrences suggests that the infiltrative tumor cells present in FLAIR play a key role in the progression and recurrence of GBM, even those with gross total resection of the contrast-enhancing lesion. These findings support additional consideration surrounding the resection of GBM associated FLAIR signal and even normal appearing tissue.

#### 3. FLAIRectomy

Most studies in GBM thus far have focused on the resection of contrast-enhancing tumor with regards to patient survival and outcomes. Early evidence of the benefit of aggressive surgical resection for glioblastoma was established in a landmark paper from Lacroix et al. in 2001 demonstrating that removal of over 98% of the enhancing tumor was an independent predictor of longer overall survival [3]. Although this data was interpreted by some surgeons to indicate an "all-or-nothing" strategy was appropriate when considering resection of lesions concerning for glioblastoma, the benefit of surgical

resection appeared to demonstrate a "dose-dependent" effect beginning at 89% resection within the entire cohort. Sanai et al. built upon these findings by demonstrating that a stepwise increase in survival was observed for patients with newly diagnosed GBM with increasing volumetric extent of resection [20]. This observed benefit held true when greater than 78% of the enhancing tissue was resected. These prior retrospective studies are further supported by prospective data from the recent fluorescence-guided surgery trials using 5-aminolevulinic acid (5-ALA) [21]. The use of 5-ALA increased the extent of resection from 36% to 65% in the trial, and accordingly there was an improvement in the 6-month progression free survival (41% vs. 21%) and overall survival (16.7 months vs. 11.8 months), again highlighting the benefit of maximal resection of contrast-enhancing tissue.

While these studies provided strong evidence for the benefit of removal of the contrast enhancing tumor, they neglect to evaluate the removal of non-contrast enhancing tumor on patient outcomes. One key aspect of supratotal resections is they aim to reduce the residual tumor burden for the enhancing and non-enhancing tumor, which is critical as the smallest residual tumor volumes for both have been found to be a key predictor of the best patient outcomes. In a retrospective review of 128 GBM patients, Grabowski et al. found that contrast enhancing residual tumor volume, T2 FLAIR residual tumor volume, and overall extent of resection were significant predictors of survival when controlling for age and KPS [22]. The impact of residual non-enhancing tumor on overall survival was further supported in a subsequent multicenter study of 134 GBM patients by Kotrotsou et al.; they found that patients with low residual non-enhancing tumor volume after surgical resection (<70.2 cm<sup>3</sup>) had a significant survival benefit of 5.6 months [23]. The amount of FLAIR abnormality resection for optimizing outcomes for patients with GBM varies between groups. In a study of 1229 patients, the MD Anderson team reported resection of over 53% of the FLAIR abnormality, along with complete resection of the contrast enhancing tumor, as being associated with the best outcomes [24]. Others groups have reported that resection of 20–45% of the FLAIR signal beyond the contrast-enhancing tumor was associated with improved overall survival, suggesting the threshold of resection of FLAIR tumor necessary to improve survival may not be as high as previously thought [25,26].

Many of these studies do not consider the underlying molecular subgroups of patients with GBM. Molinaro et al. examined the impact of supratotal resections that extend into the non-enhancing, FLAIR abnormality for 761 patients with GBM in the molecular era [27]. In this cohort, patients younger than 65 years of age with newly diagnosed IDH-wildtype GBM who had resections resulting in less than 5.4 mL of residual non-enhancing FLAIR disease had outcomes that were the same as patients diagnosed with IDH-mutant glioblastoma, an entity that would no longer be considered GBM in the latest World Health Organization classification schema [28]. Interestingly, Molinaro et al. also found that older patients with IDH-wild type tumors primarily benefit from aggressive reduction of contrast enhancing tumor. These findings highlight the necessity of integrating molecular data into decisions surrounding tumor resection. While this data can be difficult to obtain preoperatively, novel techniques are currently being evaluated that might provide neurosurgeon oncologists with information on underlying tumor molecular characteristics pre- or intraoperatively [29–32].

Finally, some groups have even reported performing lobectomies when feasible in non-eloquent cortex such as the right frontal or temporal lobe to ensure removal of all the enhancing and non-enhancing tumor, as well as some normal appearing brain on MRI scan, and found significantly improved progression free (11.5 vs. 30.7 months) and overall survival (18.7 and 44.1 months) when compared to traditional gross total resection of the contrast enhancing tumor [33].

The benefits of maximal resection have to be weighed against the risks of new postoperative neurological deficit, which can also have a significant impact on overall survival. A number of studies have demonstrated reduced overall survival in patients with GBM who suffered from a new neurologic deficit in the postoperative setting [34,35]. Indeed, a study of 115 GBM patients by Rahman et al. demonstrated that the survival benefit of 95% extent of resection was offset by a new postoperative neurological deficit [34]. However, previous studies have been limited by a lack of molecular tumor characteristics and information surrounding non-contrast enhancing tumor resection. Aabedi et al. sought to further investigate the relationship between new postoperative neurological deficit and overall survival in a homogenous group of 228 patients with IDH wild-type GBM with detailed clinical and surgical data, including extent of non-contrast enhancing tumor resection [36]. Similarly to Rahman et al., they found that a new postoperative neurological deficit was a key mediator of overall survival, especially motor deficits; elderly patients over the age of 60 were also the most susceptible to the negative prognostic impact of a new postoperative deficit with a median survival of 11.6 months with one or more deficits regardless of extent of resection [36]. These findings further support the role of maximal safe resection when possible and the limitation of new postoperative deficits through the use of technologies such as intraoperative navigation and mapping techniques [37]. In addition, overall patient functional outcome, including but not limited to postoperative neurological deficit, should be carefully considered, with a need for improved standardized methods to measure and report postoperative clinician and patient reported outcomes [38].

#### 4. Future Directions

A limitation of studies evaluating the benefit of non-contrast enhancing tumor or T2 FLAIR tumor resection is inconsistent definitions of these volumes, potentially contributing to variability in outcomes in the literature (Figure 2). It can also be difficult to distinguish between tumor associated edema and non-contrast enhancing tumor on conventional MRI; there is certainly overlap between the two entities. Advanced imaging techniques may potentially be able to provide more detailed information regarding the extension of non-contrast enhancing tumor. MR perfusion imaging may aid in the identification of non-contrast enhancing tumor by assessing relative cerebral blood volume (CBV) elevations outside of the contrast enhancing tumor. CBV has been correlated with tumor vascularity and cell density [39,40]. In addition, the combination of elevated CBV and restricted diffusion of tissue has been shown to correlate with the eventual development of contrast-enhancement [41]. There has also been some thought surrounding the use of MR spectroscopy to evaluate the presence of non-contrast enhancing tumor (increased choline corresponding to increased cell membrane turnover and reduced N-acetylaspartate). However, the utility of MR spectroscopy in the postoperative setting to quantify extent of resection is unclear. Positron emission tomography-computed tomography (PET CT) with amino acid tracers such as [<sup>18</sup>F]-fluoroethyl-L-tyrosine (FET) or L-( methyl-[<sup>11</sup>C]) methionine (C-MET) have also shown some promise in identifying non-contrast enhancing tumor, albeit in a limited number of studies [42,43]. Finally, machine learning techniques have also been evaluated as potential aids in the determination of non-contrast enhancing tumor [19,44,45]. Artzi et al. demonstrated the ability of a support-vector-machine algorithm to correctly identify infiltrative tumor vs. vasogenic edema (based on senior neuroradiologist read) with an accuracy of 87%, highlighting the potential promise of these techniques, but also the need for histologic validation of imaging findings [45].

Technologies also exist for the identification of non-contrast enhancing tumor tissue intraoperatively. This includes Raman-based intraoperative imaging methods which provide detailed information regarding tumor infiltration and pathology in the operating room [46–49]. Raman-based imaging methods may also potentially allow for the rapid intraoperative determination of ideal resection margins, with a recent study showing the ability of Stimulated Raman scattering (SRS) to provide a brain tumor diagnosis in under 150 s [50]. Intraoperative flow cytometry and desorption electrospray ionization (DESI) have also shown some preliminary promise in the intraoperative identification of tumor cells and may potentially contribute to the identification of infiltrating tumor cells and tumor margins [51–55]. These tools may aid in the maximal safe resection of GBM in the future.

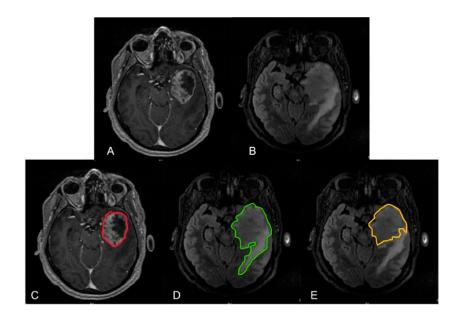

Figure 2. Preoperative magnetic resonance imaging highlighting left temporal lobe glioblastoma.
(A) T1 post-contrast MRI. (B) T2 FLAIR MRI. (C) Red line highlighting contrast-enhancing tumor.
(D) Green line demonstrating extent of tumor associated FLAIR. (E) Gold line outlining potential extent of non-contrast enhancing tumor or mass-like FLAIR signal.

While primarily utilized to identify contrast enhancing tumor, 5-ALA may also be of use in the intraoperative identification of infiltrating tumor cells beyond the contrast enhancing tumor edge [56,57]. Studies have shown that 5-ALA fluorescence can include non-contrast enhancing tumor and, unsurprisingly, that tumor resections guided by 5-ALA go past contrast enhancing tumor identified on preoperative MRI [58,59]. Indeed, in a study of 34 patients with high grade glioma by Coburger et al. 5-ALA was found to have a higher sensitivity and specificity for detecting infiltrating tumor at the edge of a resection cavity than intraoperative MRI [60]. However, the negative predictive value of 5-ALA fluorescence varies significantly in the literature and likely decreases with an increasing distance from the majority of the tumor, limiting the full identification of non-contrast enhancing tumor [56]. To potentially partially counteract this, the sensitivity of 5-ALA for infiltrating tumor may be enhanced by the concurrent use of spectroscopy or confocal microscopy [61–63]. Novel tumor specific fluorescent tags, such as labeled antibodies against EGFR, [64,65] labeled chlorotoxin, [66] and labeled proteoglycan glypican-1 (GPC-1) antibodies [67] may contribute to the identification of infiltrating tumor in the future, but still require additional investigation.

Novel techniques to identify infiltrating tumor cells should also be paired with technologies, such as intraoperative mapping, that allow surgeons to push the boundaries of safe tumor resection in eloquent regions of the brain. Indeed, in a meta-analysis including 8091 patients with a supratentorial glioma, De Witt Hamer et al. showed that patients with their tumors resected using intraoperative mapping had reduced neurological deficits and increased incidence of gross total resection [37]. Intraoperative mapping also continues to improve, with new techniques, including asleep triple motor mapping, in development to enhance the ability for surgeons to carry out maximal safe resections [68].

Outside of surgery, the clear benefit of peritumoral FLAIR resection also raises the question of radiation to these lesions. The 2016 European Organization for Research and Treatment of Cancer (EORTC) guidelines for postoperative radiation treatment following GBM resection describes a target area that is 2 cm from the contrast enhancing lesion, based on GBM recurrence patterns [69]. However this may be inadequate and undertreat a significant number of infiltrating tumor cells depending on the amount, and pattern, of FLAIR abnormality present in a specific patient. There is a paucity of literature evaluating the potential benefit of radiosurgery to the peri-tumoral FLAIR in GBM. Duma et al.

reported a study of 174 patients with glioblastoma over 15 years where radiosurgery was used to treat the leading edge of the tumor (defined as the volume of tissue with FLAIR abnormality leading away from the contrast-enhancing tumor or resection cavity) They demonstrated a median survival of 23 months, which is higher than historical controls, suggesting some potential benefit to their treatment protocol and supporting consideration of additional investigation [1,70].

#### 5. Conclusions

In summary, peri-tumoral FLAIR signal in patients with GBM contains infiltrating tumor cells that likely contribute to disease recurrence even after the resection of contrast enhancing tumor. Maximal safe resection of both contrast enhancing tumor and non-contrast enhancing FLAIR has been shown to provide a survival benefit in patients with GBM, although variability exists in how peri-lesional non-contrast enhancing tumor is defined in the literature. In addition, the benefit of FLAIR resection should be weighed against the negative prognostic impact of a new postoperative neurologic deficit. Additional investigation in the form of larger multicenter studies with a standardized definition of non-contrast enhancing tumor is required to further define and identify the patient subgroups that most benefit the most from FLAIR resection. Finally, intraoperative brain mapping and novel intraoperative tools for improving tumor resection will play an increasing role in maximal safe resection for patients with GBM.

**Author Contributions:** Conceptualization, M.S.B., A.F.H., J.S.Y., R.A.M.; writing—original draft preparation, A.F.H., J.S.Y., R.A.M.; writing—review and editing, M.S.B., A.F.H., J.S.Y., R.A.M.; supervision, M.S.B. All authors have read and agreed to the published version of the manuscript.

Funding: No funding was provided for this article.

Institutional Review Board Statement: Not applicable.

Informed Consent Statement: Not applicable.

Data Availability Statement: Not applicable.

**Conflicts of Interest:** The authors declare no conflict of interest concerning the materials or methods used in this article or the findings specified in this paper.

#### References

- Stupp, R.; Mason, W.P.; van den Bent, M.J.; Weller, M.; Fisher, B.; Taphoorn, M.J.B.; Belanger, K.; Brandes, A.A.; Marosi, C.; Bogdahn, U.; et al. Radiotherapy plus Concomitant and Adjuvant Temozolomide for Glioblastoma. *N. Engl. J. Med.* 2005, 352, 987–996. [CrossRef] [PubMed]
- Ostrom, Q.T.; Cioffi, G.; Gittleman, H.; Patil, N.; Waite, K.; Kruchko, C.; Barnholtz-Sloan, J.S. CBTRUS Statistical Report: Primary Brain and Other Central Nervous System Tumors Diagnosed in the United States in 2012–2016. *Neuro Oncol.* 2019, 21, v1–v100. [CrossRef] [PubMed]
- Lacroix, M.; Abi-Said, D.; Fourney, D.R.; Gokaslan, Z.L.; Shi, W.; DeMonte, F.; Lang, F.F.; McCutcheon, I.E.; Hassenbusch, S.J.; Holland, E.; et al. A multivariate analysis of 416 patients with glioblastoma multiforme: Prognosis, extent of resection, and survival. J. Neurosurg. 2001, 95, 190–198. [CrossRef] [PubMed]
- 4. Cha, S. Neuroimaging in Neuro-Oncology. Neurotherapeutics 2009, 6, 465–477. [CrossRef]
- Black, P.M.L.; Moriarty, T.; Alexander, E.; Stieg, P.; Woodard, E.J.; Gleason, P.L.; Martin, C.H.; Kikinis, R.; Schwartz, R.B.; Jolesz, F.A. Development and Implementation of Intraoperative Magnetic Resonance Imaging and Its Neurosurgical Applications. *Neurosurgery* 1997, 41, 831–845. [CrossRef] [PubMed]
- Brandes, A.A.; Tosoni, A.; Franceschi, E.; Sotti, G.; Frezza, G.; Amistà, P.; Morandi, L.; Spagnolli, F.; Ermani, M. Recurrence pattern after temozolomide concomitant with and adjuvant to radiotherapy in newly diagnosed patients with glioblastoma: Correlation With MGMT promoter methylation status. J. Clin. Oncol. 2009, 27, 1275–1279. [CrossRef] [PubMed]
- Rapp, M.; Baernreuther, J.; Turowski, B.; Steiger, H.J.; Sabel, M.; Kamp, M.A. Recurrence Pattern Analysis of Primary Glioblastoma. World Neurosurg. 2017, 103, 733–740. [CrossRef]
- Aydin, H.; Sillenberg, I.; Von Lieven, H. Patterns of failure following CT-based 3-D irradiation for malignant glioma. *Strahlenther.* Onkol. 2001, 177, 424–431. [CrossRef]
- Yamahara, T.; Numa, Y.; Oishi, T.; Kawaguchi, T.; Seno, T.; Asai, A.; Kawamoto, K. Morphological and flow cytometric analysis of cell infiltration in glioblastoma: A comparison of autopsy brain and neuroimaging. *Brain Tumor Pathol.* 2010, 27, 81–87. [CrossRef]

- Barajas, R.F.; Phillips, J.J.; Parvataneni, R.; Molinaro, A.; Essock-Burns, E.; Bourne, G.; Parsa, A.T.; Aghi, M.K.; McDermott, M.W.; Berger, M.S.; et al. Regional variation in histopathologic features of tumor specimens from treatment-naive glioblastoma correlates with anatomic and physiologic MR Imaging. *Neuro Oncol.* 2012, 14, 942–954. [CrossRef] [PubMed]
- Gill, B.J.; Pisapia, D.J.; Malone, H.R.; Goldstein, H.; Lei, L.; Sonabend, A.; Yun, J.; Samanamud, J.; Sims, J.S.; Banu, M.; et al. MRI-localized biopsies reveal subtype-specific differences in molecular and cellular composition at the margins of glioblastoma. *Proc. Natl. Acad. Sci. USA* 2014, 111, 12550–12555. [CrossRef] [PubMed]
- 12. Eidel, O.; Burth, S.; Neumann, J.O.; Kieslich, P.J.; Sahm, F.; Jungk, C.; Kickingereder, P.; Bickelhaupt, S.; Mundiyanapurath, S.; Bäumer, P.; et al. Tumor Infiltration in Enhancing and Non-Enhancing Parts of Glioblastoma: A Correlation with Histopathology. *PLoS ONE* **2017**, *12*, e0169292. [CrossRef] [PubMed]
- Würtemberger, U.; Diebold, M.; Erny, D.; Hosp, J.A.; Schnell, O.; Reinacher, P.C.; Rau, A.; Kellner, E.; Reisert, M.; Urbach, H.; et al. Diffusion Microstructure Imaging to Analyze Perilesional T2 Signal Changes in Brain Metastases and Glioblastomas. *Cancers* 2022, 14, 1155. [CrossRef] [PubMed]
- 14. Muccio, C.F.; Tarantino, A.; Esposito, G.; Cerase, A. Differential diagnosis by unenhanced FLAIR T2-weighted magnetic resonance images between solitary high grade gliomas and cerebral metastases appearing as contrast-enhancing cortico-subcortical lesions. *J. Neurooncol.* **2011**, *103*, 713–717. [CrossRef]
- 15. Tang, Y.M.; Ngai, S.; Stuckey, S. The Solitary Enhancing Cerebral Lesion: Can FLAIR Aid the Differentiation between Glioma and Metastasis? *Am. J. Neuroradiol.* **2006**, *27*, 609–611.
- 16. Lasocki, A.; Gaillard, F. Non-Contrast-Enhancing Tumor: A New Frontier in Glioblastoma Research. *Am. J. Neuroradiol.* **2019**, *40*, 758–765. [CrossRef] [PubMed]
- 17. Pope, W.B.; Sayre, J.; Perlina, A.; Villablanca, J.P.; Mischel, P.S.; Cloughesy, T.F. MR imaging correlates of survival in patients with high-grade gliomas. *Am. J. Neuroradiol.* 2005, *26*, 2466–2474. [PubMed]
- Jain, R.; Poisson, L.M.; Gutman, D.; Scarpace, L.; Hwang, S.N.; Holder, C.A.; Wintermark, M.; Rao, A.; Colen, R.R.; Kirby, J.; et al. Outcome prediction in patients with glioblastoma by using imaging, clinical, and genomic biomarkers: Focus on the nonenhancing component of the tumor. *Radiology* 2014, 272, 484–493. [CrossRef]
- 19. Lasocki, A.; Gaillard, F.; Tacey, M.; Drummond, K.; Stuckey, S. Incidence and prognostic significance of non-enhancing cortical signal abnormality in glioblastoma. *J. Med. Imaging Radiat. Oncol.* **2016**, *60*, 66–73. [CrossRef] [PubMed]
- Sanai, N.; Polley, M.Y.; McDermott, M.W.; Parsa, A.T.; Berger, M.S. An extent of resection threshold for newly diagnosed glioblastomas. J. Neurosurg. 2011, 115, 3–8. [CrossRef] [PubMed]
- Stummer, W.; Pichlmeier, U.; Meinel, T.; Wiestler, O.D.; Zanella, F.; Reulen, H.J. Fluorescence-guided surgery with 5-aminolevulinic acid for resection of malignant glioma: A randomised controlled multicentre phase III trial. *Lancet. Oncol.* 2006, 7, 392–401. [CrossRef]
- Grabowski, M.M.; Recinos, P.F.; Nowacki, A.S.; Schroeder, J.L.; Angelov, L.; Barnett, G.H.; Vogelbaum, M.A. Residual tumor volume versus extent of resection: Predictors of survival after surgery for glioblastoma: Clinical article. *J. Neurosurg.* 2014, 121, 1115–1123. [CrossRef] [PubMed]
- Kotrotsou, A.; Elakkad, A.; Sun, J.; Thomas, G.A.; Yang, D.; Abrol, S.; Wei, W.; Weinberg, J.S.; Bakhtiari, A.S.; Kircher, M.F.; et al. Multi-center study finds postoperative residual non-enhancing component of glioblastoma as a new determinant of patient outcome. J. Neurooncol. 2018, 139, 125–133. [CrossRef] [PubMed]
- Li, Y.M.; Suki, D.; Hess, K.; Sawaya, R. The influence of maximum safe resection of glioblastoma on survival in 1229 patients: Can we do better than gross-total resection? *J. Neurosurg.* 2016, 124, 977–988. [CrossRef] [PubMed]
- Vivas-Buitrago, T.; Domingo, R.A.; Tripathi, S.; De Biase, G.; Brown, D.; Akinduro, O.O.; Ramos-Fresnedo, A.; Sabsevitz, D.S.; Bendok, B.R.; Sherman, W.; et al. Influence of supramarginal resection on survival outcomes after gross-total resection of IDH-wild-type glioblastoma. *J. Neurosurg.* 2021, 136, 1–8. [CrossRef]
- Pessina, F.; Navarria, P.; Cozzi, L.; Ascolese, A.M.; Simonelli, M.; Santoro, A.; Clerici, E.; Rossi, M.; Scorsetti, M.; Bello, L. Maximize surgical resection beyond contrast-enhancing boundaries in newly diagnosed glioblastoma multiforme: Is it useful and safe? A single institution retrospective experience. J. Neurooncol. 2017, 135, 129–139. [CrossRef]
- Molinaro, A.M.; Hervey-Jumper, S.; Morshed, R.A.; Young, J.; Han, S.J.; Chunduru, P.; Zhang, Y.; Phillips, J.J.; Shai, A.; Lafontaine, M.; et al. Association of Maximal Extent of Resection of Contrast-Enhanced and Non–Contrast-Enhanced Tumor with Survival within Molecular Subgroups of Patients with Newly Diagnosed Glioblastoma. *JAMA Oncol.* 2020, *6*, 495–503. [CrossRef]
- Louis, D.N.; Perry, A.; Wesseling, P.; Brat, D.J.; Cree, I.A.; Figarella-Branger, D.; Hawkins, C.; Ng, H.K.; Pfister, S.M.; Reifenberger, G.; et al. The 2021 WHO Classification of Tumors of the Central Nervous System: A summary. *Neuro Oncol.* 2021, 23, 1231–1251. [CrossRef]
- 29. Shankar, G.M.; Francis, J.M.; Rinne, M.L.; Ramkissoon, S.H.; Huang, F.W.; Venteicher, A.S.; Akama-Garren, E.H.; Kang, Y.J.; Lelic, N.; Kim, J.C.; et al. Rapid Intraoperative Molecular Characterization of Glioma. *JAMA Oncol.* 2015, 1, 662–667. [CrossRef]
- Kanamori, M.; Kikuchi, A.; Watanabe, M.; Shibahara, I.; Saito, R.; Yamashita, Y.; Sonoda, Y.; Kumabe, T.; Kure, S.; Tominaga, T. Rapid and sensitive intraoperative detection of mutations in the isocitrate dehydrogenase 1 and 2 genes during surgery for glioma: Laboratory investigation. *J. Neurosurg.* 2014, 120, 1288–1297. [CrossRef] [PubMed]
- Diplas, B.H.; Liu, H.; Yang, R.; Hansen, L.J.; Zachem, A.L.; Zhao, F.; Bigner, D.D.; Mclendon, R.E.; Jiao, Y.; He, Y.; et al. Sensitive and rapid detection of TERT promoter and IDH mutations in diffuse gliomas. *Neuro Oncol.* 2019, 21, 440–450. [CrossRef] [PubMed]

- Santagata, S.; Eberlin, L.S.; Norton, I.; Calligaris, D.; Feldman, D.R.; Ide, J.L.; Liu, X.; Wiley, J.S.; Vestal, M.L.; Ramkissoon, S.H.; et al. Intraoperative mass spectrometry mapping of an onco-metabolite to guide brain tumor surgery. *Proc. Natl. Acad. Sci. USA* 2014, 111, 11121–11126. [CrossRef] [PubMed]
- Roh, T.H.; Kang, S.G.; Moon, J.H.; Sung, K.S.; Park, H.H.; Kim, S.H.; Kim, E.H.; Hong, C.K.; Suh, C.O.; Chang, J.H. Survival benefit of lobectomy over gross-total resection without lobectomy in cases of glioblastoma in the noneloquent area: A retrospective study. J. Neurosurg. 2019, 132, 895–901. [CrossRef] [PubMed]
- Rahman, M.; Abbatematteo, J.; De Leo, E.K.; Kubilis, P.S.; Vaziri, S.; Bova, F.; Sayour, E.; Mitchell, D.; Quinones-Hinojosa, A. The effects of new or worsened postoperative neurological deficits on survival of patients with glioblastoma. *J. Neurosurg.* 2017, 127, 123–131. [CrossRef] [PubMed]
- 35. Jakola, A.S.; Gulati, S.; Weber, C.; Unsgård, G.; Solheim, O. Postoperative deterioration in health related quality of life as predictor for survival in patients with glioblastoma: A prospective study. *PLoS ONE* **2011**, *6*, e28592. [CrossRef] [PubMed]
- Aabedi, A.A.; Young, J.S.; Zhang, Y.; Ammanuel, S.; Morshed, R.A.; Dalle Ore, C.; Brown, D.; Phillips, J.J.; Oberheim Bush, N.A.; Taylor, J.W.; et al. Association of Neurological Impairment on the Relative Benefit of Maximal Extent of Resection in Chemoradiation-Treated Newly Diagnosed Isocitrate Dehydrogenase Wild-Type Glioblastoma. *Neurosurgery* 2022, 90, 124–130. [CrossRef]
- De Witt Hamer, P.C.; Robles, S.G.; Zwinderman, A.H.; Duffau, H.; Berger, M.S. Impact of intraoperative stimulation brain mapping on glioma surgery outcome: A meta-analysis. J. Clin. Oncol. 2012, 30, 2559–2565. [CrossRef] [PubMed]
- De Witt Hamer, P.C.; Klein, M.; Hervey-Jumper, S.L.; Wefel, J.S.; Berger, M.S. Functional Outcomes and Health-Related Quality of Life Following Glioma Surgery. *Neurosurgery* 2021, *88*, 720. [CrossRef] [PubMed]
- Sadeghi, N.; D'Haene, N.; Decaestecker, C.; Levivier, M.; Metens, T.; Maris, C.; Wikler, D.; Baleriaux, D.; Salmon, I.; Goldman, S. Apparent Diffusion Coefficient and Cerebral Blood Volume in Brain Gliomas: Relation to Tumor Cell Density and Tumor Microvessel Density Based on Stereotactic Biopsies. Am. J. Neuroradiol. 2008, 29, 476–482. [CrossRef]
- Price, S.J.; Green, H.A.L.; Dean, A.F.; Joseph, J.; Hutchinson, P.J.; Gillard, J.H. Correlation of MR Relative Cerebral Blood Volume Measurements with Cellular Density and Proliferation in High-Grade Gliomas: An Image-Guided Biopsy Study. *Am. J. Neuroradiol.* 2011, 32, 501–506. [CrossRef]
- Gupta, A.; Young, R.J.; Karimi, S.; Sood, S.; Zhang, Z.; Mo, Q.; Gutin, P.H.; Holodny, A.I.; Lassman, A.B. Isolated Diffusion Restriction Precedes the Development of Enhancing Tumor in a Subset of Patients with Glioblastoma. *Am. J. Neuroradiol.* 2011, 32, 1301–1306. [CrossRef] [PubMed]
- Nowosielski, M.; DiFranco, M.D.; Putzer, D.; Seiz, M.; Recheis, W.; Jacobs, A.H.; Stockhammer, G.; Hutterer, M. An intraindividual comparison of MRI, [<sup>18</sup>F]-FET and [<sup>18</sup>F]-FLT PET in patients with high-grade gliomas. *PLoS ONE* 2014, 9, e95830. [CrossRef]
- Laukamp, K.R.; Lindemann, F.; Weckesser, M.; Hesselmann, V.; Ligges, S.; Wölfer, J.; Jeibmann, A.; Zinnhardt, B.; Viel, T.; Schäfers, M.; et al. Multimodal Imaging of Patients with Gliomas Confirms 11 C-MET PET as a Complementary Marker to MRI for Noninvasive Tumor Grading and Intraindividual Follow-Up after Therapy. *Mol. Imaging* 2017, *16*, 1536012116687651. [CrossRef] [PubMed]
- Hu, L.S.; Ning, S.; Eschbacher, J.M.; Gaw, N.; Dueck, A.C.; Smith, K.A.; Nakaji, P.; Plasencia, J.; Ranjbar, S.; Price, S.J.; et al. Multi-Parametric MRI and Texture Analysis to Visualize Spatial Histologic Heterogeneity and Tumor Extent in Glioblastoma. *PLoS ONE* 2015, 10, e0141506. [CrossRef] [PubMed]
- Artzi, M.; Liberman, G.; Blumenthal, D.T.; Aizenstein, O.; Bokstein, F.; Ben Bashat, D. Differentiation between vasogenic edema and infiltrative tumor in patients with high-grade gliomas using texture patch-based analysis. *J. Magn. Reson. Imaging* 2018, 48, 729–736. [CrossRef] [PubMed]
- Hollon, T.; Orringer, D.A. Label-free brain tumor imaging using Raman-based methods. J. Neurooncol. 2021, 151, 393–402. [CrossRef] [PubMed]
- Kalkanis, S.; Kast, R.; Rosenblum, M.; Mikkelsen, T.; Yurgelevic, S.; Nelson, K.; Raghunathan, A.; Poisson, L.; Auner, G. Raman spectroscopy to distinguish grey matter, necrosis, and glioblastoma multiforme in frozen tissue sections. *J. Neurooncol.* 2014, 116, 477–485. [CrossRef] [PubMed]
- Uckermann, O.; Yao, W.; Juratli, T.A.; Galli, R.; Leipnitz, E.; Meinhardt, M.; Koch, E.; Schackert, G.; Steiner, G.; Kirsch, M. IDH1 mutation in human glioma induces chemical alterations that are amenable to optical Raman spectroscopy. *J. Neurooncol.* 2018, 139, 261–268. [CrossRef]
- Ji, M.; Lewis, S.; Camelo-Piragua, S.; Ramkissoon, S.H.; Snuderl, M.; Venneti, S.; Fisher-Hubbard, A.; Garrard, M.; Fu, D.; Wang, A.C.; et al. Detection of human brain tumor infiltration with quantitative stimulated Raman scattering microscopy. *Sci. Transl. Med.* 2015, 7, 309ra163. [CrossRef]
- Hollon, T.; Pandian, B.; Adapa, A.; Urias, E.; Save, A.; Khalsa, S.; Eichberg, D.; D'Amico, R.; Farooq, Z.; Lewis, S.; et al. Near real-time intraoperative brain tumor diagnosis using stimulated Raman histology and deep neural networks. *Nat. Med.* 2020, 26, 52–58. [CrossRef] [PubMed]
- 51. Eberlin, L.S.; Norton, I.; Dill, A.L.; Golby, A.J.; Ligon, K.L.; Santagata, S.; Graham Cooks, R.; Agar, N.Y.R. Classifying human brain tumors by lipid imaging with mass spectrometry. *Cancer Res.* **2012**, *72*, 645–654. [CrossRef] [PubMed]

- 52. Eberlin, L.S.; Norton, I.; Orringer, D.; Dunn, I.F.; Liu, X.; Ide, J.L.; Jarmusch, A.K.; Ligon, K.L.; Jolesz, F.A.; Golby, A.J.; et al. Ambient mass spectrometry for the intraoperative molecular diagnosis of human brain tumors. *Proc. Natl. Acad. Sci. USA* 2013, 110, 1611–1616. [CrossRef] [PubMed]
- 53. Calligaris, D.; Norton, I.; Feldman, D.R.; Ide, J.L.; Dunn, I.F.; Eberlin, L.S.; Graham Cooks, R.; Jolesz, F.A.; Golby, A.J.; Santagata, S.; et al. Mass spectrometry imaging as a tool for surgical decision-making. *J. Mass Spectrom.* **2013**, *48*, 1178–1187. [CrossRef]
- Alexiou, G.A.; Vartholomatos, G.; Goussia, A.; Batistatou, A.; Tsamis, K.; Voulgaris, S.; Kyritsis, A.P. Fast cell cycle analysis for intraoperative characterization of brain tumor margins and malignancy. J. Clin. Neurosci. 2015, 22, 129–132. [CrossRef] [PubMed]
- 55. Vartholomatos, G.; Alexiou, G.; Batistatou, A.; Kyritsis, A.P. Intraoperative cell-cycle analysis to guide brain tumor removal. *Proc. Natl. Acad. Sci. USA* **2014**, *111*, E3755. [CrossRef] [PubMed]
- Hadjipanayis, C.G.; Widhalm, G.; Stummer, W. What is the Surgical Benefit of Utilizing 5-ALA for Fluorescence-Guided Surgery of Malignant Gliomas? *Neurosurgery* 2015, 77, 663. [CrossRef]
- 57. Berger, M.S. Use of 5-aminolevulinic acid helps see the way beyond MRI. Neurosurg. Focus 2014, 36, E4. [CrossRef] [PubMed]
- Roessler, K.; Becherer, A.; Donat, M.; Cejna, M.; Zachenhofer, I. Intraoperative tissue fluorescence using 5-aminolevolinic acid (5-ALA) is more sensitive than contrast MRI or amino acid positron emission tomography ((18)F-FET PET) in glioblastoma surgery. *Neurol. Res.* 2012, 34, 314–317. [CrossRef]
- Schucht, P.; Knittel, S.; Slotboom, J.; Seidel, K.; Murek, M.; Jilch, A.; Raabe, A.; Beck, J. 5-ALA complete resections go beyond MR contrast enhancement: Shift corrected volumetric analysis of the extent of resection in surgery for glioblastoma. *Acta Neurochir.* 2014, 156, 305–312. [CrossRef] [PubMed]
- Coburger, J.; Engelke, J.; Scheuerle, A.; Thal, D.R.; Hlavac, M.; Wirtz, C.R.; König, R. Tumor detection with 5-aminolevulinic acid fluorescence and Gd-DTPA-enhanced intraoperative MRI at the border of contrast-enhancing lesions: A prospective study based on histopathological assessment. *Neurosurg. Focus* 2014, *36*, E3. [CrossRef]
- 61. Sanai, N.; Snyder, L.A.; Honea, N.J.; Coons, S.W.; Eschbacher, J.M.; Smith, K.A.; Spetzler, R.F. Intraoperative confocal microscopy in the visualization of 5-aminolevulinic acid fluorescence in low-grade gliomas. *J. Neurosurg.* **2011**, *115*, 740–748. [CrossRef]
- 62. Sanai, N.; Eschbacher, J.; Hattendorf, G.; Coons, S.W.; Preul, M.C.; Smith, K.A.; Nakaji, P.; Spetzler, R.F. Intraoperative confocal microscopy for brain tumors: A feasibility analysis in humans. *Neurosurgery* **2011**, *68*, 282–289. [CrossRef]
- 63. Utsuki, S.; Oka, H.; Sato, S.; Suzuki, S.; Shimizu, S.; Tanaka, S.; Fujii, K. Possibility of using laser spectroscopy for the intraoperative detection of nonfluorescing brain tumors and the boundaries of brain tumor infiltrates. Technical note. *J. Neurosurg.* **2006**, *104*, 618–620. [CrossRef] [PubMed]
- Miller, S.E.; Tummers, W.S.; Teraphongphom, N.; van den Berg, N.S.; Hasan, A.; Ertsey, R.D.; Nagpal, S.; Recht, L.D.; Plowey, E.D.; Vogel, H.; et al. First-in-human intraoperative near-infrared fluorescence imaging of glioblastoma using cetuximab-IRDye800. J. Neurooncol. 2018, 139, 135–143. [CrossRef] [PubMed]
- Zhou, Q.; Vega Leonel, J.C.M.; Santoso, M.R.; Wilson, C.; van den Berg, N.S.; Chan, C.T.; Aryal, M.; Vogel, H.; Cayrol, R.; Mandella, M.J.; et al. Molecular imaging of a fluorescent antibody against epidermal growth factor receptor detects high-grade glioma. *Sci. Rep.* 2021, *11*, 5710. [CrossRef]
- Patil, C.G.; Walker, D.G.; Miller, D.M.; Butte, P.; Morrison, B.; Kittle, D.S.; Hansen, S.J.; Nufer, K.L.; Byrnes-Blake, K.A.; Yamada, M.; et al. Phase 1 Safety, Pharmacokinetics, and Fluorescence Imaging Study of Tozuleristide (BLZ-100) in Adults with Newly Diagnosed or Recurrent Gliomas. *Neurosurgery* 2019, *85*, E641–E649. [CrossRef] [PubMed]
- Polikarpov, D.M.; Campbell, D.H.; McRobb, L.S.; Wu, J.; Lund, M.E.; Lu, Y.; Deyev, S.M.; Davidson, A.S.; Walsh, B.J.; Zvyagin, A.V.; et al. Near-Infrared Molecular Imaging of Glioblastoma by Miltuximab<sup>®</sup>-IRDye800CW as a Potential Tool for Fluorescence-Guided Surgery. *Cancers* 2020, *12*, 984. [CrossRef]
- Gogos, A.J.; Young, J.S.; Morshed, R.A.; Avalos, L.N.; Noss, R.S.; Villanueva-Meyer, J.E.; Hervey-Jumper, S.L.; Berger, M.S. Triple motor mapping: Transcranial, bipolar, and monopolar mapping for supratentorial glioma resection adjacent to motor pathways. J. Neurosurg. 2020, 134, 1728–1737. [CrossRef]
- Niyazi, M.; Brada, M.; Chalmers, A.J.; Combs, S.E.; Erridge, S.C.; Fiorentino, A.; Grosu, A.L.; Lagerwaard, F.J.; Minniti, G.; Mirimanoff, R.O.; et al. ESTRO-ACROP guideline "target delineation of glioblastomas". *Radiother. Oncol.* 2016, 118, 35–42. [CrossRef] [PubMed]
- Duma, C.M.; Kim, B.S.; Chen, P.V.; Plunkett, M.E.; Mackintosh, R.; Mathews, M.S.; Casserly, R.M.; Mendez, G.A.; Furman, D.J.; Smith, G.; et al. Upfront boost Gamma Knife "leading-edge" radiosurgery to FLAIR MRI-defined tumor migration pathways in 174 patients with glioblastoma multiforme: A 15-year assessment of a novel therapy. J. Neurosurg. 2016, 125, 40–49. [CrossRef] [PubMed]