OPEN

Gastrointestinal bleeding due to jejunal metastasis of pleomorphic lung carcinoma: a case report

Hazem Beji, MD^{a,d,*}, Ghazi Laamiri, MD^{a,d}, Mohamed F. Chtourou, MD^{a,d}, Slim Zribi, MD^{a,d}, Siwar Sbaihi, MD^{a,b}, Salwa Nechi, MD^{a,c}, Mahdi Bouassida, MD^{a,d}, Hassen Touinsi, MD^{a,d}

Introduction and importance: Gastrointestinal metastasis of pleomorphic lung cancer presents with nonspecific manifestations, leading to delayed diagnosis. Herein, the authors report the case of a 56-year-old patient who presented with gastrointestinal bleeding due to pleomorphic lung carcinoma.

Case presentation: A 56-year-old patient presented to the emergency department with melena. On examination, he was hemodynamically stable. He had a sensitive and mobile mass in the periumbilical region. A thoracoabdominal computed tomography scan showed a mass of the right apical superior lobe measuring 4 cm and a lobulated jejunal mass measuring 10 cm. A percutaneous biopsy of the lung tumor revealed primary pleomorphic lung carcinoma. The authors performed a midline laparotomy and made a bowel resection with an end-to-end anastomosis. The postoperative course was marked by severe nosocomial pneumonia, leading to septic shock and death. The histopathologic examination concluded with a metastatic lesion of pleomorphic lung carcinoma. **Clinical discussion:** The authors reported a rare case of jejunal metastasis of pleomorphic lung cancer. Pleomorphic carcinoma of the lung is a rare pathology that accounts for 0.1–0.4% of nonsmall-cell lung cancer. The prognosis is poor. In the presence of gastrointestinal bleeding caused by small bowel metastases of pleomorphic lung cancer, surgery is the treatment of choice. **Conclusions:** Small bowel metastasis of pleomorphic lung cancer is rare. Surgical treatment is the treatment of choice. The authors highlight the importance of suspecting gastrointestinal metastases in patients with pleomorphic lung cancer in the presence of nonspecific digestive symptoms.

Keywords: pleomorphic lung cancer, jejunal metastasis, gastrointestinal bleeding, case report

Background

Pleomorphic carcinoma of the lung is defined as a poorly differentiated nonsmall-cell carcinoma^[1]. It is rare and represents less than 1% of all lung malignancies^[2]. Gastrointestinal metastasis of pleomorphic lung cancer presents with nonspecific manifestations, leading to delayed diagnosis. Thus, those metastases are recognized at an important size or at the stage of complications. Symptomatic gastrointestinal metastasis of lung cancer is rare and accounts for 0.17–2% of nonsmall-cell lung cancer cases^[3–5].

Herein, we report the case of a 56-year-old patient who presented with gastrointestinal bleeding due to pleomorphic lung carcinoma.

Departments of ^aGeneral Surgery, ^bRadiology, ^cPathology, Hospital Mohamed Taher Maamouri, Nabeul and ^dUniversity of Tunis El Manar, Tunis, Tunisia

Sponsorships or competing interests that may be relevant to content are disclosed at the end of this article.

*Corresponding authorHazem Beji. Address: Department of General Surgery, Faculty of Medicine of Tunis, University of Tunis El Manar, Nabeul 8000, Tunisia. Tel.: 0021626348312; fax: N/A. E-mail address: hazembj@gmail.com (H. Beji).

Copyright © 2023 The Author(s). Published by Wolters Kluwer Health, Inc. This is an open access article distributed under the terms of the Creative Commons Attribution-Non Commercial-No Derivatives License 4.0 (CCBY-NC-ND), where it is permissible to download and share the work provided it is properly cited. The work cannot be changed in any way or used commercially without permission from the journal.

Received 8 December 2022; Accepted 21 February 2023

Published online 28 March 2023

http://dx.doi.org/10.1097/MS9.000000000000364

HIGHLIGHTS

- Jejunal metastases of pleomorphic carcinoma of the lung are rare.
- The clinical presentation is not specific.
- Surgical treatment is the best option in the presence of gastrointestinal bleeding.
- The prognosis is poor.

This work has been reported in line with the SCARE 2020 criteria^[6].

Case presentation

A 56-year-old patient, nonsmoker, having a chronic cough and weight loss for 8 months presented to the emergency department with melena.

On examination, the patient had a poor general status. He had restricted physical activity, spending less than 50% of the day in bed (World Health Organization performance status score = 2). He was hemodynamically stable. He had a sensitive and mobile mass in the periumbilical region. On rectal examination, he had melena.

Laboratory studies revealed a hemoglobin of 7.2 g/dl, urea of 11 mmol/l, creatinine of 89 μ mol/l, platelet count of 344 000/ μ l, prothrombin time of 98%, white blood cell count of 9800/ μ l, and C-reactive protein of 32 mg/l.

Initially, the patient had fluid resuscitation and required two units of packed red blood cells during the initial 3 days of hospitalization.

Annals of Medicine & Surgery (2023) 85:1119-1122

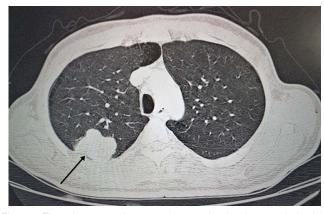

Figure 1. Thoracic computed tomography scan showing the tumor in the right apical superior lobe (arrow).

The esogastroduodenal fibroscopy showed no evidence of bleeding. A total colonoscopy showed melena in the colon but failed to reveal the bleeding site.

A thoracoabdominal computed tomography scan showed an irregular mass of the right apical superior lobe measuring 4 cm (Fig. 1) and a lobulated heterogeneous jejunal mass with a necrotic center measuring 10 cm (Fig. 2).

We performed a percutaneous biopsy of the thoracic tumor. Histopathology concluded with a primary pleomorphic lung carcinoma.

At the multidisciplinary meeting, we decided to operate on the jejunal tumor first due to the persistence of bleeding.

We performed a midline laparotomy. We found a large jejunal mass (Fig. 3). We performed bowel resection with end-to-end anastomosis. The postoperative course was marked by severe nosocomial pneumonia, leading to septic shock and death. The histopathologic examination concluded with a metastatic lesion of the pleomorphic lung carcinoma (Fig. 4).

Discussion

We reported a rare case of jejunal metastasis of pleomorphic lung cancer. The main strength of our work is the rarity of this pathology and its presentation with gastrointestinal bleeding. The main weakness is the impossibility of performing a long

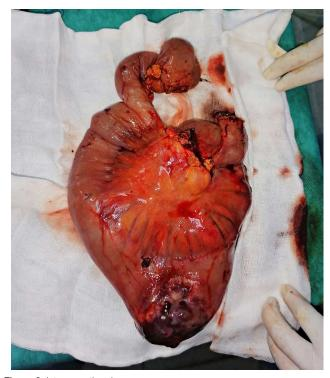

Figure 3. Intraoperative view.

follow-up to assess the importance of surgical treatment for bowel metastases due to the death of the patient.

Pleomorphic carcinoma of the lung is a rare pathology that accounts for 0.1–0.4% of nonsmall-cell lung cancer^[7]. The prognosis of pleomorphic carcinoma is poor compared to that of adenocarcinoma or squamous cell carcinoma. It is characterized by the presence of malignant epithelial and homologous sarcomatoid cell components with coexpression of cytokeratin and vimentin in different proportions^[8,9]. It is associated with smoking and occurs more frequently in men^[10]. This tumor is more aggressive due to its rapid progression and the higher risk of distant metastases^[11,12]. Yoshimoto *et al.*^[13] found that pleomorphic carcinoma is significantly more associated with gastrointestinal metastases compared to the other types of nonsmall-cell lung carcinomas. Previous observational studies showed that the nonsmall-cell lung carcinoma that caused intestinal metastases presented prominent PD-L1

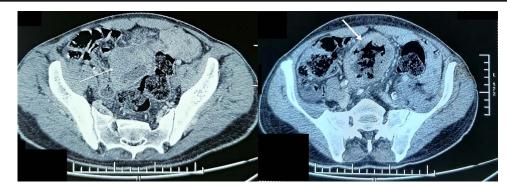

Figure 2. Abdominal computed tomography scan showing the jejunal mass (arrow).

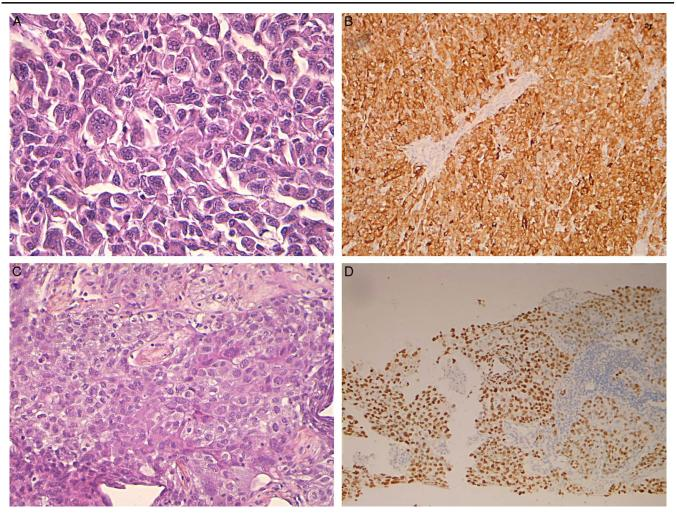

Figure 4. Histopathology findings. (A) Small bowel wall infiltration by poorly differentiated malignant proliferation with large fusiform or polyhedral cells and pleomorphic nuclei (hematoxylin and eosin, × 400). (B) Small bowel tumor cells intensely and diffusely express cytokeratin marker in immunohistochemistry. (C) Primary pleomorphic lung carcinoma similar in appearance to that described in the small bowel (hematoxylin and eosin, × 200). (D) Intense and diffuse expression of TTF1 in the lung tumor. TTF1, Thyroid transcription factor.

expression^[14,15]. Small bowel metastases do not present with specific manifestations, leading to a late diagnosis. It can manifest with tarry stools, gastrointestinal bleeding, abdominal pain, and rarely intussusception^[8]. In our case, the jejunal metastasis was symptomatic with gastrointestinal bleeding. Preoperatively, differential diagnoses were evoked: gastrointestinal stromal tumor, lymphoma, adenocarcinoma, and leiomyosarcoma of the small bowel^[16–19]. Routine endoscopy cannot detect those metastases. In an autopsy analysis, it was found that 11.9% of lung cancer patients had gastrointestinal metastases^[13].

An enhanced computed tomography scan is essential to reveal the lesion. However, the definitive diagnosis can only be confirmed postoperatively via histopathology examination.

In the presence of gastrointestinal bleeding caused by small bowel metastases of pleomorphic lung cancer, surgery is the treatment of choice. Ikushima *et al.*^[20] reported successful control of intestinal bleeding from ileal metastasis of pleomorphic lung cancer with pembrolizumab. This can be an efficient therapeutic option to control the tumor and its metastases. It permits to prepare the patient for surgery under better conditions. In summary, we reported a rare case of jejunal metastasis of pleomorphic lung cancer that presented with gastrointestinal bleeding. An enterectomy was performed to treat the complication. The poor general status of the patient was the main cause of severe postoperative pneumonia and death.

Conclusions

Small bowel metastasis of pleomorphic lung cancer is rare. Gastrointestinal bleeding is one of the clinical presentations of those metastases. Surgical treatment is the treatment of choice. We highlight the importance of suspecting gastrointestinal metastases in patients with pleomorphic lung cancer in the presence of nonspecific digestive symptoms.

Ethical approval

Ethical approval for this study was obtained from the ethical committee of the hospital.

Patient consent

Written informed consent was obtained from the patient's next of kin for the publication of this case report and accompanying images. A copy of the written consent is available for review by the Editor-in-Chief of this journal on request.

Sources of funding

This research did not receive any specific grant from funding agencies in the public, commercial, or not-for-profit sectors.

Author contribution

H.B. and G.L. did the conception and design of the work, the data collection, the data analysis and interpretation, and the writing of the manuscript. M.F.C., S.Z., S.S., and S.N. participated in the writing of the manuscript. M.B. and H.T. did the critical revision of the article and the final approval of the version to be published.

Conflicts of interest disclosure

No conflicts of interest.

Research registration unique identifying number (UIN)

None.

Guarantor

Dr Hazem Beji.

Provenance and peer review

Not commissioned, externally peer reviewed.

References

 Travis WD, Brambilla E, Nicholson AG, *et al.* The 2015 World Health Organization Classification of Lung Tumors: Impact of Genetic, Clinical and Radiologic Advances Since the 2004 Classification. J Thorac Oncol 2015;10:1243–60.

- [2] Ito K, Oizumi S, Fukumoto S, *et al.* Clinical characteristics of pleomorphic carcinoma of the lung. Lung Cancer 2010;68:204–10.
- [3] Nishizawa Y, Kobayashi A, Saito N, et al. Surgical management of small bowel metastases from primary carcinoma of the lung. Surg Today 2012;42:233–7.
- [4] Lee PC, Lo C, Lin MT, et al. Role of surgical intervention in managing gastrointestinal metastases from lung cancer. World J Gastroenterol 2011;17:4314–20.
- [5] Yang CJ, Hwang JJ, Kang WY, et al. Gastro-intestinal metastasis of primary lung carcinoma: clinical presentations and outcome. Lung Cancer 2006;54:319–23.
- [6] Agha RA, Franchi T, Sohrabi C, et al. SCARE Group. The SCARE 2020 Guideline: Updating Consensus Surgical CAse REport (SCARE) Guidelines. Int J Surg 2020;84:226–30.
- [7] Kaira K, Horie Y, Ayabe E, et al. Pulmonary pleomorphic carcinoma: a clinicopathological study including EGFR mutation analysis. J Thorac Oncol 2010;5:460–5.
- [8] Lin MW, Wu CT, Chang YL. Intussusception caused by intestinal metastasis from lung pleomorphic carcinoma. Ann Thorac Cardiovasc Surg 2014;20(Suppl):635–8.
- [9] Shi B, Gaebelein G, Hildebrandt B, *et al.* Adult jejunojejunal intussusception caused by metastasized pleomorphic carcinoma of the lung: report of a case. Surg Today 2009;39:984–9.
- [10] Raveglia F, Mezzetti M, Panigalli T, et al. Personal experience in surgical management of pulmonary pleomorphic carcinoma. Ann Thorac Surg 2004;78:1742–7.
- [11] Chen M, Yang Q, Xu Z, et al. Survival analysis and prediction model for pulmonary sarcomatoid carcinoma based on SEER Database. Front Oncol 2021;11:630885.
- [12] Xiao C, Yang X, Hao J, et al. Clinicopathological features and prognostic analysis of metastatic pulmonary sarcomatoid carcinoma: a SEER analysis. J Thorac Dis 2021;13:893–905.
- [13] Yoshimoto A, Kasahara K, Kawashima A. Gastrointestinal metastases from primary lung cancer. Eur J Cancer 2006;42:3157–60.
- [14] Suzuki T, Noda M, Yamamura A, *et al.* Persistent fecal occult blood due to the small intestinal metastasis of pleomorphic lung carcinoma. J Surg Case Rep 2022;2022:rjac043.
- [15] Ishikawa E, Nakaguro M, Nakamura M, et al. Gastrointestinal tract metastasis of lung cancer: the PD-L1 expression and correlated clinicopathological variables. Pathol Int 2021;71:33–41.
- [16] Beji H, Zribi S, Bouassida M, et al. Snapshots quiz. Br J Surg 2022;109: 390.
- [17] Beji H, Bouassida M, Zribi S, et al. Ileal gastrointestinal stromal tumor causing mesenteric gangrene. Clin Case Rep 2022;10:e05772.
- [18] Bouassida M, Beji H, Chtourou MF, et al. Leiomyosarcoma of the small bowel: a case report and literature review. Int J Surg Case Rep 2022;97: 107456.
- [19] Ma JLG, Strauss PN. The elusive small bowel adenocarcinoma in the terminal ileum – a case report. Int J Surg Case Rep 2018;47:97–9.
- [20] Ikushima H, Asaga R, Sakatani T, et al. Successful control of intestinal bleeding from metastasis of pulmonary pleomorphic carcinoma with pembrolizumab: a case report. Medicine (Baltimore) 2022;101:e31220.