



Case report

Multiple myeloma remission following COVID-19: an observation in search of a mechanism (a case report)

ம Daniel Antwi-Amoabeng, Mark Bilinyi Ulanja, ம Bryce David Beutler, Suresh Vodur Reddy

Corresponding author: Bryce David Beutler, University of Southern California, Keck School of Medicine, Los Angeles, CA, United States of America. jonathanazel@hotmail.com

Received: 24 May 2021 - Accepted: 30 May 2021 - Published: 10 Jun 2021

Keywords: Cancer, coronavirus, COVID-19, hematologic malignancy, case report

Copyright: Daniel Antwi-Amoabeng et al. Pan African Medical Journal (ISSN: 1937-8688). This is an Open Access article distributed under the terms of the Creative Commons Attribution International 4.0 License (https://creativecommons.org/licenses/by/4.0/), which permits unrestricted use, distribution, and reproduction in any medium, provided the original work is properly cited.

Cite this article: Daniel Antwi-Amoabeng et al. Multiple myeloma remission following COVID-19: an observation in search of a mechanism (a case report). Pan African Medical Journal. 2021;39(117). 10.11604/pamj.2021.39.117.30000

Available online at: https://www.panafrican-med-journal.com/content/article/39/117/full

Multiple myeloma remission following COVID-19: an observation in search of a mechanism (a case report)

Daniel Antwi-Amoabeng¹, Mark Bilinyi Ulanja¹, Bryce David Beutler^{2,&}, Suresh Vodur Reddy^{1,3}

¹Department of Internal Medicine, University of Nevada, Reno School of Medicine, Reno, Nevada, United States of America, ²University of Southern California, Keck School of Medicine, Los Angeles, CA, United States of America, ³Cancer Care Specialists, Reno, Nevada, United States of America

[&]Corresponding author

Bryce David Beutler, University of Southern California, Keck School of Medicine, Los Angeles, CA, United States of America



Abstract

Coronavirus disease 2019 (COVID-19) represents a major challenge in the management of patients with hematologic malignancies. Individuals with plasma cell dyscrasias, including multiple myeloma, are at increased risk of developing severe disease. Furthermore, immunosuppressant agents, which represent an important component of multiple myeloma treatment, may increase the risk of serious infection; thus, treatment regimens may need to be modified in some patients. The pathogenesis of COVID-19 is incompletely understood and much remains to be established regarding cancer care in the setting of this new global health threat. We report a case of multiple myeloma remission that occurred after a single cycle of chemotherapy in a patient with COVID-19. In addition, we discuss possible mechanisms underlying this surprising observation. The findings warrant further investigation and may have important implications for the management of multiple myeloma and other plasma cell dyscrasias in the age of COVID-19.

Introduction

The COVID-19 pandemic, caused by the novel severe acute respiratory syndrome coronavirus-2 (SARS-CoV-2), has had a major impact on the care of cancer patients. Cancer patients tend to have higher rates of COVID-19 [1] and cancer-related immunodeficiency is a known risk factor for severe disease [2]. Indeed, individuals with malignancy who develop COVID-19 frequently face prolonged hospitalization or death [3]. The underlying cause of poor outcomes among cancer patients who develop COVID-19 is thought to be two-fold: malignancy induces an aberrant immune response and chemotherapy further compromises host defense. However, although COVID-19 is often fatal in the setting of cancer, it is also conceivable that therapies administered for COVID-19 affect or enhance the response chemotherapy. to Furthermore, the intrinsic properties of SARS-CoV-2 may influence the behavior of an

underlying neoplasm. The full spectrum of COVID-19 sequelae remains to be fully characterized and its effect on acute and chronic disease states-including cancer-warrants further investigation [4]. Here, we report a case of humoral and histologic resolution of multiple myeloma (MM) in a patient after a single cycle of MM therapy followed by SARS-CoV-2 infection.

Patient and observation

Patient information: a 76-year-old female was referred to the oncology clinic for further evaluation of abnormal laboratory studies, including serum protein electrophoresis with M-spike elevated at 1.65 g/dL and elevated IgG-type kappa monoclonal protein on immunofixation. She was noted by her primary care physician to have progressively worsening renal function and elevated serum globulin levels over the previous year (Figure 1). She was a life-long nonsmoker, but she drank a glass of wine with dinner most nights. She denied illicit drug use. Family history was negative for hematopoietic malignancies.

Clinical findings: physical examination was significant only for obesity (body mass index: 41 kg/m²). There was no significant lymphadenopathy.

Diagnostic assessment: a positron emission tomography scan was negative for extramedullary sites of activity or bone disease. Peripheral blood smear showed mild absolute neutropenia. There was no laboratory evidence of anemia or hypercalcemia. Total 24-hour urine protein was 1475 milligrams per day (reference range: 40 - 150 milligrams per day). Serum free light chains were markedly elevated (Figure 2). Bone marrow aspirate and core biopsy showed mildly hypercellular marrow (50%) with trilineage hematopoiesis and 80% monoclonal plasma cells; CD138 + by immunohistochemical studies; and background normal hematopoietic cells (Figure 3, Figure 4). Cytogenetic studies showed 13q and 17p deletions, conferring high risk features. The patient was diagnosed with multiple myeloma and



started on a cyclophosphamide-bortezomibdexamethasone (CyBorD) regimen due to her significant renal impairment

Three davs after the last dose of cyclophosphamide, the patient presented to the emergency department with complaints of intermittent fevers, chills, sore throat, and a dry Polymerase cough. chain reaction of nasopharyngeal swab was positive for SARS-CoV-2. The patient was hospitalized overnight for observation. She had mild neutropenia (absolute neutrophil count [ANC]: 1200 K/µL [reference range: 2-7.15 K/µL], white blood cell count [WBC]: 1.9 K/µL [reference range: 4.8-10.8 K/µL]). A single dose of filgrastim 480 mcg was administered. The fevers resolved and the patient was discharged home the following day with a five-day course of levofloxacin 500 mg per os once daily and acyclovir 400 mg per os twice daily and asked to self-quarantine.

The patient returned to the emergency department seven days later, now with dyspnea and fatigue in addition to a persistent dry cough, chills, and sore throat. Vital signs were significant for fever (temperature: 101.8° F) and hypoxia (oxygen saturation: 88% on room air, requiring 4 liters of supplemental oxygen per minute to maintain oxygen saturation of 95%). Laboratory studies again showed neutropenia (ANC: 1160 K/µL, WBC: 1.6 K/µL).

Therapeutic intervention: she was hospitalized and started on a ten-day course of dexamethasone 6 mg per os daily as well as remdesivir (200 mg once and 100 mg daily for 4 days). In addition, a single unit of convalescent plasma was administered. She was discharged eleven days later after improvement in her respiratory status.

Follow-up and outcomes: the patient was seen in the teleoncology clinic seven weeks later, where follow-up laboratory studies showed dramatic improvement in myeloma disease markers (Figure 2). She underwent another bone marrow biopsy, which showed normocellular bone marrow with the usual trilineage hematopoiesis (Figure 5, Figure 6). There was no increase in blasts or plasma cells nor significant dysplasia. Plasma cells were polyclonal by flow cytometry and fluorescence in situ hybridization. Indeed, there was no evidence of multiple myeloma. The patient continues to follow up in the oncology clinic and plans to resume chemotherapy if there is evidence of relapse. As of this writing, two months since laboratory studies showed improvement in disease markers, she remains in remission.

Patient perspective: the patient was delighted with the care received in the hospital and optimistic about the prospect of complete and sustained remission.

Informed consent: the patient was informed about the case report and willingly gave informed consent for publication of case details.

Discussion

In this report, we describe a case of multiple myeloma (MM) remission in a patient who received a single cycle of CyBorD and subsequent developed COVID-19. The treatment response was confirmed with repeat bone marrow studies and laboratory studies demonstrating improvement in renal function and serum monoclonal protein levels. The kappa/lambda ratio began to decrease to less than 4: 1 after a single cycle of CyBorD and continued to decrease following the diagnosis of COVID-19 (Figure 2). According to the National Comprehensive Cancer Network (NCCN) guidelines and International Myeloma Working Group (IMWG) criteria, the patient met stringent criteria for complete response after just one cycle of therapy [5, 6].

The treatment response demonstrated by our patient is typically observed after four complete cycles of CyBorD therapy [7]. In a randomized phase II clinical trial by Reeder *et al.* successful treatment was defined as \geq 40% of patients achieving a very good partial response or better





after four cycles of CyBorD. The Reeder group found an 80% reduction in major protein components after two cycles (eight weeks) of CyBorD therapy. In our patient, a comparable but deep treatment response was seen after only one cycle of CyBorD and subsequent COVID-19. It is therefore conceivable that treatment of the infection and/or the infection itself altered the course of the underlying malignancy.

We postulate that one or several of the pharmacologic agents used in the COVID-19 treatment regimen-including dexamethasone, remdesivir, and convalescent plasma-may have interrupted signaling pathways needed to maintain myeloma cell production and augmented the cytotoxic effects of CyBorD, resulting in dramatic clearance of myeloma cells from the bone marrow. Secretion of IL-6 by bone marrow stromal cells is required for the growth of multiple myeloma cells [8]; this inflammatory cytokine is inhibited by dexamethasone. The dose of dexamethasone used in the CyBorD regimen is 40 milligrams daily for days 1-4, 9-12, and 17-20 on a 28-day cycle. Our patient received 6 milligrams of dexamethasone daily for ten days as part of her routine COVID-19 treatment. It is possible that these extra dexamethasone doses, which followed the first cycle of CyBorD, affected the behavior or progression of our patient's malignancy.

An additional component of the COVID-19 treatment regimen that may have affected the behavior of MM in our patient is convalescent plasma, which is used to increase humoral immunity against structural COVID-19 proteins. MM is characterized by dysfunction in both humoral and cellular immunity, which affects immune surveillance and allows for advancement and escape of clonal cells [9]. In our patient, humoral immunity conferred by convalescent plasma may somehow have impaired MM progression.

Augmentation of MM treatment with nonchemotherapeutic agents is not without precedent. Other medications not used in

traditional MM therapy have been shown to enhance clearance of myeloma cells from the bone marrow. Examples include metformin, which has been reported to decrease IL-6 expression in MM cell lines when used synergistically with dexamethasone, bortezomib, and pomalidomide [10]. In addition, tocilizumaban anti-IL-6 monoclonal antibody-has been used in patients with COVID-19 [11], including those with MM; in one case report, authors speculated that tocilizumab may not only improve symptoms of COVID-19, but also prevent myeloma cell growth by inhibiting IL-6 signaling [12]. An alternative hypothesis to explain our patient's dramatic improvement may be related to intrinsic properties of SARS-CoV-2. Several virusesincluding parvovirus B19, hepatitis viruses, and human immunodeficiency virus (HIV)-are known cause myelosuppression with profound to cytopenia. In patients with HIV, for example, viral proteins can induce B-cell apoptosis [13]. Oncolytic viruses are also being studied. Coxsackievirus A21 (CVA21) is one such oncolytic virus that has been shown to induce lysis of MM and CD138+ plasma cells in vitro by exploiting intercellular adhesion molecule 1 (ICAM-1) [14]. Interestingly, SARS-CoV-2 shares many properties with CVA21: both are positive-sense singlestranded RNA viruses that are spread by aerosol transmission and exhibit multi-tissue tropism. In addition, patients with COVID-19 demonstrate increased serum ICAM-1 [15]. It therefore appears possible that the interplay between SARS-CoV-2 proteins, ICAM-1, and MM cells may have contributed to our patient's rapid and unexpected remission.

Finally, despite the dramatic response, the above factors may not have played a major role at all. It is reasonable to suggest that our patient's MM was very sensitive to the chemotherapy regimen and thus her remission was unrelated to COVID-19. Larger observational studies are warranted to clearly define this relationship.



Conclusion

The effect of COVID-19 and/or COVID-19 treatment on MM remains to be definitively established. Although COVID-19 outcomes among patients with malignancy are generally poor, we describe an unusual case in which MM remission was achieved following a single cycle of CyBorD and subsequent development of COVID-19. The underlying cause of this surprising finding may be related to the COVID-19 treatment regimen-which included dexamethasone and convalescent plasma-or to intrinsic properties of SARS-CoV-2. Modification of dexamethasone dosing in patients with MM may prove beneficial. Furthermore, proteins produced by SARS-CoV-2 may have yet undiscovered oncolytic properties. Future investigation may help to clarify the relationship between COVID-19 and hematologic malignancies.

Competing interests

The authors declare no competing interests.

Authors' contributions

DAA: conceptualization; MBU: writing-initial draft; BDB: writing-initial draft, review and editing; SVR: conceptualization, supervision. All authors read and approved the final version of the manuscript.

Figures

Figure 1: trend in renal function relative to initiation of myeloma chemotherapy and COVID-19 infection; BM= bone marrow, Bx = biopsy **Figure 2**: trend in serum free light chain levels and kappa-lambda free light chain (KL) ratios relative to initiation of myeloma chemotherapy and COVID-19 infection; KL ratios are shown above the bars; BM= bone marrow, Bx = biopsy

Figure 3: initial bone marrow biopsy at 20x magnification shows sheets of plasma cells highlighted with CD138 immunohistochemistry staining

Figure 4: initial bone marrow biopsy at 40x magnification showing sheets of plasma cells with hematoxylin and eosin staining

Figure 5: bone marrow biopsy after a single cycle of CyBorD and COVID-19 infection at 20X magnification demonstrating only scattered plasma cells on CD138 immunohistochemistry staining

Figure 6: bone marrow biopsy after a single cycle of CyBorD and COVID-19 infection at 20X magnification demonstrating trilineage hematopoiesis with hematoxylin and eosin staining

References

- Bi J, Lin Y, Zhong R, Jiang G, Verma V, Shi H *et al*. Prevalence and clinical characterization of cancer patients with asymptomatic SARS-CoV-2 infection history. J Infect. 2020;81(6): e22-e24. PubMed| Google Scholar
- Gao Y, Chen Y, Liu M, Shi S, Tian J. Impacts of immunosuppression and immunodeficiency on COVID-19: A systematic review and metaanalysis. J Infect. 2020;81(2): e93-e95.
 PubMed | Google Scholar
- Razanamahery J, Soumagne T, Humbert S, Brunel AS, Lepiller Q, Daguindau E *et al*. Does type of immunosupression influence the course of Covid-19 infection? J Infect. 2020;81(2): e132-e135. Google Scholar
- Kubota T, Kuroda N. Exacerbation of neurological symptoms and COVID-19 severity in patients with preexisting neurological disorders and COVID-19: a systematic review. Clin Neurol Neurosurg. 2021;200: 106349.
 PubMed | Google Scholar
- Kumar SK, Callander NS, Adekola K, Anderson L, Baljevic M, Campagnaro E *et al*. Multiple Myeloma, Version 3.2021, NCCN Clinical Practice Guidelines in Oncology. J Natl Compr Canc Netw. 2020;18(12): 1685-1717. PubMed| Google Scholar

Article 👌



- Kumar S, Paiva B, Anderson KC, Durie B, Landgren O, Moreau P *et al*. International Myeloma Working Group consensus criteria for response and minimal residual disease assessment in multiple myeloma. Lancet Oncol. 2016;17(8): e328-e34. PubMed| Google Scholar
- Reeder CB, Reece DE, Kukreti V, Chen C, Trudel S, Hentz J *et al*. Cyclophosphamide, bortezomib and dexamethasone induction for newly diagnosed multiple myeloma: high response rates in a phase II clinical trial. Leukemia. 2009;23(7): 1337-41. PubMed| Google Scholar
- Uchiyama H, Barut BA, Mohrbacher AF, Chauhan D, Anderson KC. Adhesion of human myeloma-derived cell lines to bone marrow stromal cells stimulates interleukin-6 secretion. Blood. 1993;82(12): 3712-20.
 PubMed | Google Scholar
- Caserta S, Innao V, Musolino C, Allegra A. Immune checkpoint inhibitors in multiple myeloma: A review of the literature. Pathol Res Pract. 2020;216(10): 153114. PubMed| Google Scholar
- Mishra AK, Dingli D. Metformin inhibits IL-6 signaling by decreasing IL-6R expression on multiple myeloma cells. Leukemia. 2019;33(11): 2695-2709. PubMed| Google Scholar

- Antwi-Amoabeng D, Kanji Z, Ford B, Beutler BD, Riddle MS, Siddiqui F. Clinical outcomes in COVID-19 patients treated with tocilizumab: An individual patient data systematic review. J Med Virol. 2020;92(11): 2516-2522. PubMed| Google Scholar
- Zhang X, Song K, Tong F, Fei M, Guo H, Zhaohui L *et al*. First case of COVID-19 in a patient with multiple myeloma successfully treated with tocilizumab. Blood Adv. 2020;4(7): 1307-1310.
 PubMed | Google Scholar
- Oballah P, Flach B, Eller LA, Eller MA, Ouma B, De Souza M et al. B cell depletion in HIV-1 subtype A infected Ugandan adults: relationship to CD4 T cell count, viral load and humoral immune responses. PLoS One. 2011;6(8): e22653. PubMed| Google Scholar
- Calton CM, Kelly KR, Anwer F, Carew JS, Nawrocki ST. Oncolytic Viruses for Multiple Myeloma Therapy. Cancers (Basel). 2018;10(6): 198. PubMed | Google Scholar
- 15. Tong M, Jiang Y, Xia D, Xiong Y, Zheng Q, Chen F et al. Elevated Expression of Serum Endothelial Cell Adhesion Molecules in COVID-19 Patients. J Infect Dis. 2020;222(6): 894-898.
 PubMed | Google Scholar



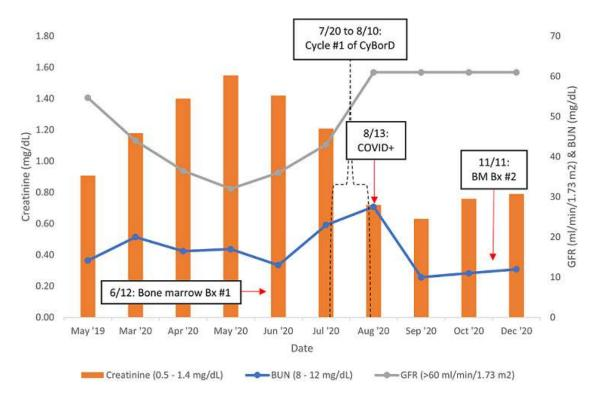

Figure 1: trend in renal function relative to initiation of myeloma chemotherapy and COVID-19 infection; BM= bone marrow, Bx = biopsy

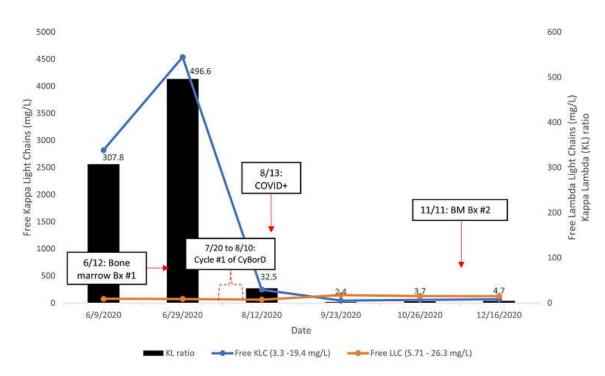

Figure 2: trend in serum free light chain levels and kappa-lambda free light chain (KL) ratios relative to initiation of myeloma chemotherapy and COVID-19 infection; KL ratios are shown above the bars; BM= bone marrow, Bx = biopsy

Article 👌



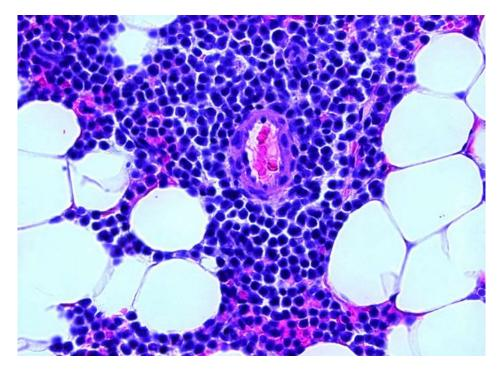

Figure 3: initial bone marrow biopsy at 20x magnification shows sheets of plasma cells highlighted with CD138 immunohistochemistry staining

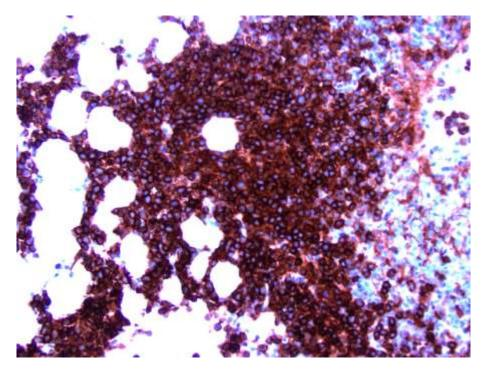

Figure 4: initial bone marrow biopsy at 40x magnification showing sheets of plasma cells with hematoxylin and eosin staining

Article 👌



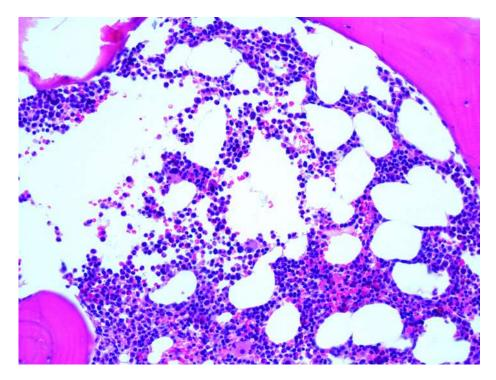

Figure 5: bone marrow biopsy after a single cycle of CyBorD and COVID-19 infection at 20X magnification demonstrating only scattered plasma cells on CD138 immunohistochemistry staining

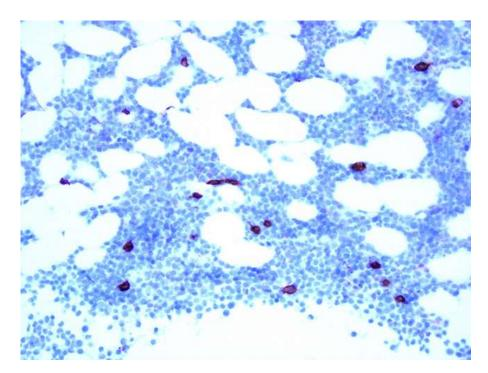

Figure 6: bone marrow biopsy after a single cycle of CyBorD and COVID-19 infection at 20X magnification demonstrating trilineage hematopoiesis with hematoxylin and eosin staining