

Chemotherapy-induced posterior reversible encephalopathy syndrome

Three case reports

Bernardo Cacho-Díaz, MD^{a,*}, Nydia A. Lorenzana-Mendoza, MD^a, Karen Salmerón-Moreno, MD^a, Gervith Reyes-Soto, MD^a, Carlos Castillo-Rangel, MD^b, Roberto Corona-Cedillo, MD^c, Salvador Escobar-Ceballos, MD^d, Jaime G. de la Garza-Salazar, MD, PhD^e

Abstract

Rationale: Posterior reversible encephalopathy syndrome (PRES) has been associated with the use of several medications, including chemotherapeutic agents.

Patient concerns: A 65-year-old woman was diagnosed with adenocarcinoma of the ovary, after sixth-line treatment with topotecan, at the beginning of the fourth cycle, she was admitted to the emergency room for presenting tonic-clonic seizures, visual disturbance, and hypertension. A 66-year-old woman was diagnosed with bilateral breast cancer; due to disease progression, treatment with paclitaxel and gemcitabine was started, 1 month after the last dose of chemotherapy, she was admitted to the emergency room for suffering severe headache, altered mental status, tonic-clonic seizures, and hypertension. A 60-year-old patient diagnosed with breast cancer on the left side, underwent second-line chemotherapy with gemcitabine, carboplatin, and bevacizumab, and 1 month after the last dose of chemotherapy, she was also admitted to the emergency room due to altered mental status, vomiting, tonic-clonic seizures, and hypertension.

Diagnosis: They were diagnosed as PRES based on physical examination, laboratory findings, and imaging techniques that revealed diffuse lesions and edema within the parieto-occipital regions.

Interventions: They received support treatment with blood pressure (BP) control, seizures were controlled with a single antiepileptic agent, and chemotherapeutic agents from the onset of PRES to its resolution were discontinued.

Outcomes: All these patients improved after medical treatment was started.

Lessons: Medical personnel and therapeutic establishments need to be made aware about this chemotherapy-induced neurologic complication.

Abbreviations: BP = blood pressure, Ch = chemotherapy, CNS = central nervous system, FAC = cyclophosphamide, LDH = lactate dehydrogenase, MRI = magnetic resonance imaging, NVB = vinorelbine, PET-CT = positron emission tomography-computed tomography, PRES = posterior reversible encephalopathy syndrome.

Keywords: cancer, chemotherapy, neuro-oncology, posterior reversible encephalopathy syndrome

1. Introduction

Posterior reversible encephalopathy syndrome (PRES) was first described in 1996 by Hinchey et al based on observations in 15 patients with a consistent and reversible pattern of neurological

symptoms and neuroimaging findings.^[1] PRES represents a clinical radiographic disorder characterized by the presence of subcortical vasogenic edema and white matter predominance lesions in most cases involving the parieto-occipital regions; these

Editor: N/A.

This research did not receive any specific grant from funding agencies in the public, commercial, or not-for-profit sectors.

Institutional ethics and scientific committee approved this research (INCAN/CI/837/17).

All procedures performed in studies involving humans were in accordance with the ethical standards of the institutional and/or national research committee and with the 1964 Helsinki Declaration and its later amendments or comparable ethical standards.

Informed and written consent was obtained from the patients for publication of this case report and accompanying images.

This article does not contain any studies with animals performed by any of the authors.

The authors have no conflicts of interest to disclose.

^a Neuro-oncology Unit, Instituto Nacional de Cancerología, ^b Neurosurgery ISSSTE Hospital Regional 1° de Octubre, ^c Imaging Department, ^d Internal Medicine Fundación Clínica Médica Sur, ^e Research Unit, Instituto Nacional de Cancerología, Mexico City, Mexico.

* Correspondence: Bernardo Cacho-Díaz, Neuro-oncology Unit, Instituto Nacional de Cancerología, San Fernando 22 Col, Sección XVI, Mexico City 14080, Mexico (e-mail: bernardocacho@doctor.com).

Copyright © 2019 the Author(s). Published by Wolters Kluwer Health, Inc.

This is an open access article distributed under the Creative Commons Attribution License 4.0 (CCBY), which permits unrestricted use, distribution, and reproduction in any medium, provided the original work is properly cited.

Medicine (2019) 98:19(e15691)

Received: 7 December 2018 / Received in final form: 10 April 2019 / Accepted: 22 April 2019 http://dx.doi.org/10.1097/MD.000000000015691 symptoms are commonly reversible.^[2,3] Although there are no guidelines to direct the assessment, literature indicates that clinical judgement is essential.^[2] Diagnosis might be considered in the presence of: transient neurological symptoms with a clinical context of hypertensive crisis, autoimmune disorders, pregnancy-related complications, renal failure, and the use of cytotoxic drugs; along with fully reversible brain edema.^[2,4] Clinical manifestations and signs are not specific, however, leading symptoms described are: headache, seizures, altered mental status, and visual impairment; that are usually accompanied by the presence of hypertension.^[2,5]

We present 3 cases of chemotherapy-associated PRES.

1.1. Case 1

A 65-year-old woman was diagnosed with disseminated endometrioid adenocarcinoma of the ovary. Her past medical history was unremarkable. She was initially treated with right hemicolectomy and oophorectomy followed by 3 cycles of paclitaxel and carboplatin (Taxol/Carbo). Three months later, she underwent interval laparotomy and treatment with 3 more cycles of Taxol/Carbo. After a disease-free period of 23 months, progression localized to the pancreas led to the administration of 3 cycles of Taxol/Carbo. One month later, she relapsed with portal vein and celiac trunk metastatic lesions and was shifted to third-line chemotherapy with 8 cycles of liposomal Adriamycin and underwent cytoreductive laparotomy, achieving a diseasefree period of 11 months. Then, she received fourth-line chemotherapy with methotrexate because of disease progression to the liver. She received fifth-line chemotherapy with gemcitabine. Positron emission tomography-computed tomography (PET-CT) demonstrated disease progression, leading to the administration of sixth-line treatment with topotecan (4 mg, total dose). Two days after beginning the fourth cycle, the patient was admitted to the emergency room because of tonic-clonic seizures

and visual disturbance. Her blood pressure (BP) was 162/73 mm Hg, and blood tests showed no abnormal findings other than hyperglycemia (174 mg/dL). Physical examination revealed no abnormal findings. She had no medical history of hypertension or diabetes. Brain magnetic resonance imaging (MRI) revealed parieto-occipital hyperintensities on T2-WI and fluid-attenuated inversion recovery as well as restricted diffusion (Fig. 1). Seizures were treated with diazepam and phenytoin (690 mg/d) and strict metabolic and BP control. She was discharged on the 2nd day because of clinical resolution of her symptoms. A new brain MRI was taken 9 days later showing disappearance of the lesions (Fig. 2) leading to the diagnosis of PRES. Although no antihypertensive was prescribed, she did receive levetiracetam (1g/12h) for the next 16 months without any report of new seizures; also, she underwent another 3 cycles of topotecan without recurrence of PRES, and finally, eighth-line chemotherapy with Taxol/Carbo was administered with partial response. After 24 months of the diagnosis, she continues treatment under vigilant monitoring by the neuro-oncology unit.

1.2. Case 2

A 66-year-old woman was diagnosed with bilateral breast cancer classified as infiltrating ductal carcinoma hormone sensitive (Luminal A). Her past medical history was unremarkable. She received first-line treatment with neoadjuvant fluorouracil, doxorubicin (Adriamycin), and cyclophosphamide (FAC) prior to surgery; she was, subsequently, consolidated with 4 cycles of vinorelbine (NVB) plus Adriamycin, followed by adjuvant radiotherapy and tamoxifen. One month later, she was diagnosed with uterine cervix carcinoma 1B1, for which she underwent radical hysterectomy. Two years later, she presented with a new mass in the right breast. Core needle biopsy showed infiltrating ductal carcinoma that was treated with neoadjuvant docetaxel plus carboplatin prior to surgery and radiotherapy, and at that

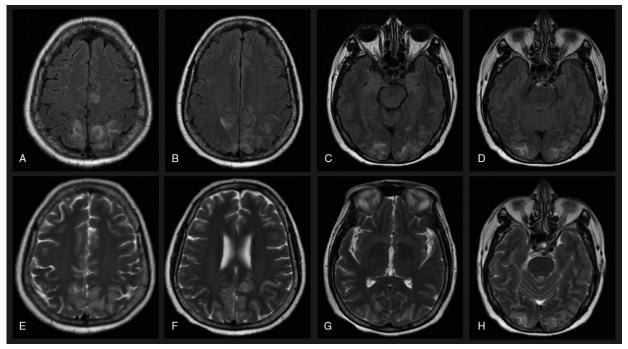

Figure 1. Case 1, MRI showed parieto-occipital hyperintensities on FLAIR (A-D) and T2-WI (E-H).

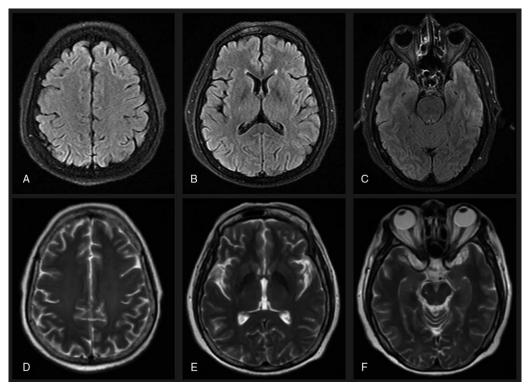

Figure 2. Case 1, 10 days later after treatment initiation, MRI showed resolution of parieto-occipital lesions on FLAIR (A-C) and T2-WI (D-F).

time, she received anastrozole treatment. Three years later, her treatment was changed to capecitabine and exemestane because of liver metastases. Four months later, new liver metastases were documented, and NVB was added to capecitabine for another 4 months. Her treatment was changed to docetaxel plus capecitabine leading to partial response. As the patient showed progressive disease, treatment with paclitaxel (120 mg, total dose) and gemcitabine (1200 mg, total dose) was started. One month after the last dose of chemotherapy, she was admitted to the emergency room because of severe headache, altered mental status, tonic-clonic seizures (2 episodes), and hypertension (150/ 90 mm Hg). Physical examination revealed no abnormal findings. Blood tests showed a lactate dehydrogenase level (LDH) of 819, serum creatinine level of 2.47, and hyperglycemia (184 mg/dL). CT revealed diffuse hypodensities and edema within the parieto-occipital regions (Fig. 3). During hospitalization, she was treated with 840 mg of phenytoin, IV steroids, hydration, and the antihypertensive drug nicardipine (20 mg/12 h). Two days after the event, she remained asymptomatic and was discharged on the 6th day with prescription for long-active nifedipine (20 mg/12 h) and phenytoin (100 mg/8 h); 2 weeks later, MRI and blood tests showed resolution of the abnormalities (Fig. 3), leading to the diagnosis of PRES. Because of development of rash, phenytoin was stopped after 1 month. The patient died after 3 months of diagnosis due to cancer progression (outside the CNS).

1.3. Case 3

A 60-year-old patient diagnosed with breast cancer on the left side, classified as infiltrating ductal carcinoma triple negative, was treated with 4 cycles of FAC Ch. Then, she received placlitaxel prior to radical mastectomy. Her past medical history was unremarkable. Eight months later, she presented with headache and nominal aphasia leading to the diagnosis of brain metastasis. The patient underwent radiosurgery and second-line chemotherapy with gemcitabine (1000 mg, total dose), carboplatin (350 mg, total dose), and bevacizumab (1320 mg, total dose). She required steroid to ameliorate the gemcitabine-induced rash, after the last dose of chemotherapy, she presented with altered mental status, vomiting (10 episodes), and tonic–clonic seizure (1 episode) and was admitted to the emergency room.

Her BP was 150/100 mm Hg. Blood test showed metabolic acidosis, lactate levels of 4.8 mmol/L, platelet count of 106,000 per mL, and hyperglycemia (198 mg/dL). Physical examination revealed no abnormal findings. She was treated with 5 mg of diazepam, IV steroid, hydration, diuretic (20 mg/24 h of furosemide), and antihypertensive drugs. MRI revealed diffuse hyperintensities and edema within the parieto-occipital regions, leading to the diagnosis of PRES probably secondary to bevacizumab treatment (Fig. 4). Diazepam was changed to levetiracetam (1g/ 12h) and after the 2nd day of the event, she showed complete resolution of symptoms and was discharged. Because the patient had completed the last chemotherapy regimen, she received thirdline chemotherapy with ixabepilone and underwent radiosurgery to treat brain metastasis progression. The patient died 1 year after the diagnosis of PRES because of complications caused by liver, brain, and soft tissue metastases.

2. Discussion

PRES has been increasingly recognized within the cancer population. Chemotherapeutic agents that have previously been described to be associated with PRES include taxanes, platinum

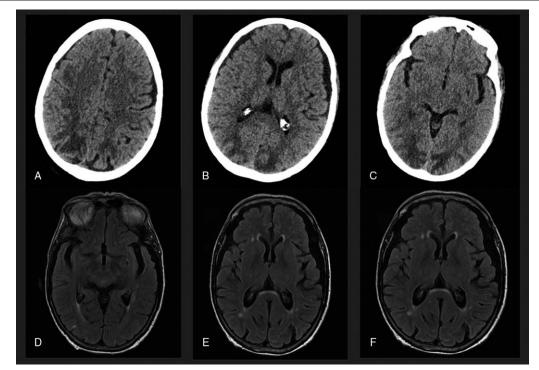

Figure 3. Case 2, CT showed hypodensities in the subcortical parieto-occipital white matter (A–C). Two weeks after treatment initiation, MRI FLAIR showed resolution of the lesions (D–F).

derivatives, vinca alkaloids, antimetabolites, anthracyclines, angiogenic inhibitors, folate antagonists, and immunosuppressants.^[6–8] Leading theory of the pathophysiological changes in PRES states that rapidly developing hypertension exceeds the upper limit of cerebral blood flow autoregulation and causes hyperperfusion, breaking the blood–brain barrier and allowing the interstitial extravasation of plasma and macromolecules.^[2] On the grounds that patients with cancer are exposed to several treatment regimens that include a combination of various cytotoxic agents, it is difficult to identify a direct association between PRES and any of the chemotherapeutic agents in these cases; nonetheless, it has been noted that an intense treatment can increase the risk of PRES as well as the mortality rates.^[9]

On hospital admission, our patients presented with common symptoms of PRES, including high BP, altered mental status, and

seizures. Their neuroimaging findings involving both the hemispheres at parieto-occipital regions were documented as well. Chemotherapeutic agents from the onset of PRES to its resolution were discontinued. All patients showed complete clinical and radiologic resolution of PRES. Despite the risk of PRES recurrence, the potential causative agent was reintroduced to one of the patients who was carefully monitored, as suggested previously.^[10]

PRES in case 1 was associated with topotecan, an alkaloid derivative of camptothecin commonly used in the treatment of ovarian, cervical, and recurrent lung cancer, which works through the inhibition of the topoisomerase I complex.^[11] One of the main toxic effects of topotecan is the depletion of bone marrow, resulting in neutropenia, thrombocytopenia, and anemia.^[12] Topotecan can cross the blood–brain barrier;

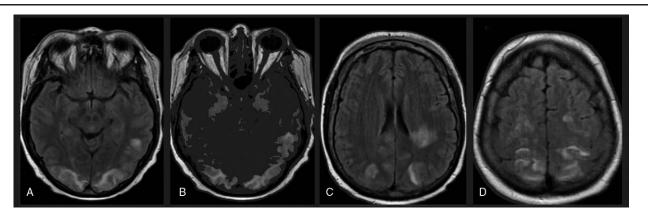

Figure 4. Case 3, MRI showed parieto-occipital hyperintensities on FLAIR (A-D). These were completely resolved a few days after treatment.

therefore, its use as brain metastases treatment was studied in a phase III trial, but the drug did not show any survival advantage.^[13] Topotecan has been associated with aseptic meningitis, seizures, and chronic encephalopathy when administered intrathecally.^[14] We are not aware of any previous report describing topotecan as an agent associated with PRES; however, the association of PRES with another inhibitor of topoisomerase I has been reported (irinotecan 180 mg/m²).^[15]

Cases 2 and 3 received agents that are more frequently described in the setting of PRES. Although rare, PRES with paclitaxel (80 to 135 mg/m²), an agent that arrests cells in G2 and M phases of the cell cycle,^[16,17] and gemcitabine (1000 mg/m²), an analogue of cytarabine,^[18] has been described, even though these drugs do not cross the blood–brain barrier. Combination with other drugs, such as cisplatin, or cancer brain damage may facilitate the penetration of paclitaxel within the endothelium.^[16–18] In case 2, the gemcitabine–paclitaxel regimen was associated with PRES. The underlying mechanism is unclear, but acute kidney injury-induced hypertension might cause and/or facilitate endothelial damage.^[19] This patient had transient elevation in LDH levels. LDH is an enzyme frequently used as a marker of tissue damage and its elevation has been proposed as a prognostic factor of PRES.^[20]

Finally, endothelial alteration induced by the inhibition of vascular endothelial growth factor suggests an important role of bevacizumab as a cause of PRES. The most common reported side effect of bevacizumab is hypertension resulting from nitric oxide release, which disrupts the blood–brain barrier and leads to PRES. A favorable prognosis in patients with bevacizumab-induced PRES has been suggested, and some have proposed the term benign reversible encephalopathy syndrome instead of PRES. ^[21,22]

In conclusion, PRES is a reversible disorder that can be induced by several chemotherapeutic agents. There is no specific treatment for PRES other than eliminate or treat the precipitating cause. Prognosis is usually favorable; most patients achieved clinical recovery in 2 to 8 days.10% to 20% of patients are reported with persistent neurological sequelae.^[2]

Acknowledgments

The authors thank Enago (www.enago.com) for the English language review.

Author contributions

- Conceptualization: Bernardo Cacho-Díaz.
- Data curation: Nydia A Lorenzana-Mendoza, Roberto Corona-Cedillo, Salvador Escobar-Ceballos.
- Methodology: Bernardo Cacho-Díaz.
- Resources: Nydia A Lorenzana-Mendoza, Carlos Castillo-Rangel.
- Supervision: Bernardo Cacho-Díaz, Carlos Castillo-Rangel.
- Validation: Bernardo Cacho-Díaz, Gervith Reyes-Soto, Jaime G de la Garza-Salazar.
- Visualization: Roberto Corona-Cedillo.
- Writing original draft: Nydia A Lorenzana-Mendoza, Salvador Escobar-Ceballos.

Writing – review & editing: Karen Salmerón-Moreno, Gervith Reves-Soto, Jaime G de la Garza-Salazar.

Bernardo Cacho-Díaz orcid: 0000-0001-9289-5312.

Nydia A. Lorenzana-Mendoza orcid: 0000-0001-5456-6999.

References

- Hinchey J, Chaves C, Appignani B, et al. A reversible posterior leukoencephalopathy syndrome. N Engl J Med 1996;334:494–500.
- [2] Fugate JE, Rabinstein AA. Posterior reversible encephalopathy syndrome: clinical and radiological manifestations, pathophysiology, and outstanding questions. Lancet Neurol 2015;14:914–25.
- [3] Singer S, Grommes C, Reiner AS, et al. Posterior reversible encephalopathy syndrome in patients with cancer. Oncologist 2015;20:806–11.
- [4] Bartynski WS. Posterior reversible encephalopathy syndrome, part 2: controversies surrounding pathophysiology of vasogenic edema. AJNR Am J Neuroradiol 2008;29:1043–9.
- [5] Hefzy HM, Bartynski WS, Boardman JF, et al. Hemorrhage in posterior reversible encephalopathy syndrome: imaging and clinical features. AJNR Am J Neuroradiol 2009;30:1371–9.
- [6] Bhatt A, Farooq MU, Majid A, et al. Chemotherapy related posterior reversible leukoencephalopathy syndrome. Nat Clin Pract 2009;5: 163–9.
- [7] Chen YH, Huang CH. Reversible posterior leukoencephalopathy syndrome induced by vinorelbine. Clin Breast Cancer 2012;12:222–5.
- [8] Ozcan C, Wong SJ, Hari P. Reversible posterior leukoencephalopathy syndrome and bevacizumab. N Engl J Med 2006;354:980–2.
- [9] Kamiya-Matsuoka C, Paker AM, Chi L, et al. Posterior reversible encephalopathy syndrome in cancer patients: a single institution retrospective study. J Neuroonco 2016;128:75–84.
- [10] Taillibert S, Le Rhun E, Chamberlain MC. Chemotherapy-related neurotoxicity. Curr Neurol Neurosci Rep 2016;16:81.
- [11] Lorusso D, Pietragalla A, Mainenti S, et al. Review role of topotecan in gynaecological cancers: current indications and perspectives. Crit Rev Oncol Hematol 2010;74:163–74.
- [12] Dunton CJ. Management of treatment-related toxicity in advanced ovarian cancer. Oncologist 2002;7(suppl 5):11–9.
- [13] Neuhaus T, Ko Y, Muller RP, et al. A phase III trial of topotecan and whole brain radiation therapy for patients with CNS-metastases due to lung cancer. Br J Cancer 2009;100:291–7.
- [14] Stone JB, DeAngelis LM. Cancer-treatment-induced neurotoxicity focus on newer treatments. Nat Rev Clin Oncol 2016;13:92–105.
- [15] Plavetić ND, Rakušić Z, Ozretić D, et al. Fatal outcome of posterior "reversible" encephalopathy syndrome in metastatic colorectal carcinoma after irinotecan and fluoropyrimidine chemotherapy regimen. World J Surg Oncol 2014;12:264.
- [16] Onujiogu N, Lengyel E, Yamada SD. Reversible posterior leukoencephalopathy syndrome following intravenous paclitaxel and intraperitoneal cisplatin chemotherapy for fallopian tube cancer. Gynecol Oncol 2008;111:537–9.
- [17] Muallaoğlu S, Koçer M, Güler N. Acute transient encephalopathy after weekly paclitaxel infusion. Med Oncol 2012;29:1297–9.
- [18] Larsen FO, Hansen SW. Severe neurotoxicity caused by gemcitabine treatment. Acta Oncol 2004;43:590–1.
- [19] Canney M, Kelly D, Clarkson M. Posterior reversible encephalopathy syndrome in end-stage kidney disease: not strictly posterior or reversible. Am J Nephrol 2015;41:177–82.
- [20] Gao B, Liu FL, Zhao B. Association of degree and type of edema in posterior reversible encephalopathy syndrome with serum lactate dehydrogenase level: initial experience. Eur J Radiol 2012;81:2844–7.
- [21] Sawaya R, Radwan W, Hammoud S. Benign reversible encephalopathy syndrome after bevacizumab therapy for metastatic ovarian cancer. Med Oncol 2014;31:831.
- [22] Seet RCS, Rabinstein AA. Clinical features and outcomes of posterior reversible encephalopathy syndrome following bevacizumab treatment. QJM 2012;105:69–75.