

### **OPEN ACCESS**

EDITED BY Raffaele Ratta, Hôpital Foch, France

REVIEWED BY
Syed S. Islam,
King Faisal Specialist Hospital and
Research Centre, Saudi Arabia
Elizabeth Handorf,
Fox Chase Cancer Center,
United States
Antonio Rozzi,
CHIC Compiégne-Noyon, France

\*CORRESPONDENCE Mimma Rizzo rizzo.mimma@gmail.com

### SPECIALTY SECTION

This article was submitted to Genitourinary Oncology, a section of the journal Frontiers in Oncology

RECEIVED 09 May 2022 ACCEPTED 30 August 2022 PUBLISHED 18 October 2022

### CITATION

Rizzo M, Chiellino S, Gernone A and Porta C (2022) Cisplatin-based chemotherapy for the treatment of metastatic collecting duct carcinomas: A real-world, retrospective analysis. *Front. Oncol.* 12:939953. doi: 10.3389/fonc.2022.939953

### COPYRIGHT

© 2022 Rizzo, Chiellino, Gernone and Porta. This is an open-access article distributed under the terms of the Creative Commons Attribution License (CC BY). The use, distribution or reproduction in other forums is permitted, provided the original author(s) and the copyright owner(s) are credited and that the original publication in this journal is cited, in accordance with accepted academic practice. No use, distribution or reproduction is permitted which does not comply with these terms.

# Cisplatin-based chemotherapy for the treatment of metastatic collecting duct carcinomas: A real-world, retrospective analysis

Mimma Rizzo 601\*, Silvia Chiellino², Angela Gernone¹ and Camillo Porta 601.3

<sup>1</sup>Division of Medical Oncology, Azienda Ospedaliero Universitaria (A.O.U.) Consorziale Policlinico di Bari, Bari, Italy, <sup>2</sup>Division of Medical Oncology, Istituto di Ricovero e Cura a Carattere Scientifico (I.R.C.C.S.) San Matteo University Hospital, Pavia, Italy, <sup>3</sup>Chair of Oncology, Interdisciplinary Department of Medicine, University of Bari "A. Moro", Bari, Italy

Collecting duct carcinomas (CDCs) are a particularly rare subtype of kidney cancer, endowed by a particularly poor prognosis. Since no active treatments have been established for CDCs, due to similarities with upper tract urothelial carcinomas, the use of the cisplatin-gemcitabine doublet is usually recommended. Here we report a retrospective analysis of 36 metastatic CDCs treated, as everyday clinical practice, with either cisplatin-gemcitabine or cisplatin-gemcitabine-paclitaxel from 2005 to 2021. Thirty-three patients received gemcitabine (1000 mg/m<sup>2</sup>, days 1 and 8) and cisplatin (70 mg/m<sup>2</sup>, day 1), while 3 were treated with paclitaxel (80 mg/m<sup>2</sup>, days 1 and 8), gemcitabine (1000 mg/m<sup>2</sup>, days 1 and 8) and cisplatin (70 mg/m<sup>2</sup>, day 1), every 21 days for a maximum of 6 cycles. Eight out of 36 patients (22.2%) experienced a partial response, while 9 others (25%) had a disease stabilization. No benefit was observed in the only 3 patients treated with the triplet. Median PFS was just 6 months, while median OS was 8 months. The commonest grade ≥3 treatmentrelated adverse events were: neutropenia (75%, 11.1% of febrile neutropenia), anemia (50%), thrombocytopenia (38.8%), and vomiting (8.3%). Dose omissions and dose reductions were common, and few frail patients started the treatment with a 25% dose reduction. In conclusion, our real-world experience confirmed the modest activity and relevant toxicity of cisplatin-based chemotherapy for the treatment of CDCs. More translational studies and novel study designs are thus badly needed in these still orphan tumors.

### KEYWORDS

collecting duct carcinomas, non clear cell renal cell carcinoma, kidney cancer, cisplatin, chemotherapy, retrospective study

### Introduction

Bellini duct carcinomas, or collecting duct carcinomas (CDCs), are a particularly rare subtype of the already rare non-clear cell renal cell carcinomas, accounting for about 1% of all malignant epithelial tumors of the kidney; they arise from the renal collecting duct epithelium, and are endowed by a very poor prognosis, often presenting with a locally advanced, or frankly metastatic, disease (1).

In the United States, a relationship with African American descent, and with male sex, has been reported (2), while across different continents (America, Europe and Asia) 1- and 3-year survival rates remain constantly disheartening (2–4).

So far, no standard treatment has been established for CDCs, almost all tested agents having yielded poor results, both in terms of antitumor activity, as well as of efficacy. Due to their anatomical origin (and other biologic and morphologic features), which they do share with upper tract urothelial carcinomas, most international guidelines recommend the cisplatin-gemcitabine doublet for the treatment of metastatic CDCs (5).

In 2013 a systematic review was conducted to evaluate management options for CDCs (1); included studies had to have enrolled at least 10 subjects with histologically proven CDCs. In the same manuscript, the retrospective experience of the Mc Master University was also reported.

As a whole, a gemcitabine-cisplatin or -carboplatin regimen resulted in a 26% objective response rate (in 23 patients only), while the methotrexate-vinblastine-doxorubicin-cisplatin (MVAC) combination yielded no responses at all; similarly, old-fashion, cytokines-based, immunotherapy failed to provide any benefit (1).

Despite the conduction of a limited number of other, small, prospective studies in more recent years, CDCs remain an orphan disease, still being constantly endowed by a very poor prognosis.

Here we report a retrospective analysis of metastatic CDCs treated with cisplatin (CDDP)-based chemotherapy (either CDDP-gemcitabine or CDDP-gemcitabine-paclitaxel) at three large institutions, two from Northern, and one from Southern, Italy.

# Patients and methods

### **Patients**

Data from 36 previously untreated, metastatic CDC patients, treated from December 2005 to December 2021, were retrieved from original source documents (clinical charts) of the three participating centers.

As expected, there was a predominance of male patients (26/36, 72.2%), with a median age of 66.5 years (average: 65.6, range:

51-77); main metastatic sites were lymphnodes (30/36, 83.3%), lung (25/36, 69.4%), liver (22/30, 73.3%), and bones (19/30, 52.7%), more than 3 metastatic sites having been observed in all patients.

Notably, two patients only previously underwent cytoreductive nephrectomy, one having been initially misdiagnosed with a parenchymal renal cell carcinoma, and the second due to persistent macrohematuria.

Main patients' characteristics are summarized in Table 1.

### **Treatment**

Thirty-three of the patients considered received a combination of CDDP and gemcitabine, while 3 patients only were treated with a triplet of CDDP, gemcitabine and paclitaxel, as used in the EORTC Intergroup Study 30987 for urothelial cancer patients (6).

Patients treated with the doublet were given 1000 mg/m<sup>2</sup> gemcitabine on days 1 and 8, plus 70 mg/m<sup>2</sup> CDDP on day 1; the two drugs were repeated every 21 days for a maximum of 6 cycles according to toxicity and efficacy.

As far as the triplet, patients were treated with paclitaxel 80 mg/m<sup>2</sup>, before the same doses of gemcitabine and CDDP as above; both paclitaxel and gemcitabine were administered also on day 8. Again, treatment cycles were repeated every 21 days for a maximum of 6 cycles. The use of the triplet therapy was abandoned after the implementation of local guidelines recommending the use of the cisplatin/gemcitabine doublet.

Patients had adequate hematologic, hepatic, and renal function; in particular, creatinine clearance had to be  $\geq$ 60 mL/min to allow the administration of CDDP. However, since this was a retrospective analysis of real-world data, no specific inclusion/exclusion criteria were established, and co-morbid patients have been also treated.

However, all patients gave their written informed consent to treatment, according to institutional rules for everyday clinical practice.

### Activity, efficacy, and safety assessment

Response to treatment was checked after the third, and then the sixth treatment cycle (for those who completed the scheduled treatment) according to commonly used RECIST criteria. For those surviving after the end of the scheduled 6 cycles, disease status was evaluated at regular intervals (1 to 3 months). Disease evaluation was performed in all cases by means of a contrastenhanced CT scan of thorax and abdomen; in the vast majority of patients (28/36, 77.7%), before treatment start CT scan was extended to the brain, which was not studied at 3 and 6 months unless the appearance of neurological symptoms. Bone scan was

TABLE 1 Patients' characteristics.

N. of patients	36		
Age (years)			
median	6	6.6	
average	65.6		
range	51	.–77	
	N.	%	
Sex			
males	26	72.2	
females	10	27.8	
Concomitant diseases			
hypertension	30	83.3	
type II diabetes	10	27.7	
chronic heart disease	10	27.7	
COPD	8	22.2	
chronic cerebral vasculopathy more than 3 comorbid conditions	5 29	13.8 80.5	
Previous nephrectomy	29	80.3	
•	2	5.5	
yes no	34	94.5	
Baseline IMDC prognostic group	31	71.5	
good	2	5.5	
intermediate	12	33.3	
poor	16	44.4	
not evaluable	6	16.7	
Number of metastatic sites at baseline			
3	36	100	
>5	11	30.5	
Main metastatic sites at baseline			
lymphnodes	30	83.3	
lungs	25	69.4	
liver	22	73.3	
bones	19	52.7	
Concomitant treatments			
palliative radiotherapy	13	36.1	
bisphosphonates/denosumab	17	47.2	
embolization	1	2.7	

N., number; COPD, chronic obstructive pulmonary disease; IMDC, International Metastatic RCC Database Consortium.

performed at baseline only in symptomatic patients, but not subsequently controlled unless considered clinically indicated.

Progression-free survival (PFS) was computed from the first day of treatment to the day of documented progression, or to the day of death from underlying cancer, whichever first, while overall survival (OS) was computed from the first day of study treatment to the day of death from any cause. PFS and OS were estimated and the relative curves plotted according to Kaplan-Meier.

As far as safety, commonest treatment-related adverse events (AEs), as well as laboratory abnormalities, were recorded and described in each patient's source documents, from which they were retrieved, and are here summarized within Table 2. In light of the wide observation period considered, different versions of the National Cancer Institute Common Terminology Criteria for Adverse Events (NCI-CTCAE) were used for constitutional

symptoms, whilst NCI-CTCAE version 5.0 were used to grade laboratory abnormalities, including hematological toxicities.

# Results

# Treatment activity and efficacy

Eight out of 36 patients (22.2%) experienced a partial response, while 9 others (25%) had a disease stabilization as their best response to treatment; an exemplificative case of response (in the liver and in a nodal lesion) from cisplatin and gemcitabine chemotherapy is reported in Figure 1.

As a whole, disease control rate was 47.2%. Notably, none of the three patients treated with the triplet experienced any benefit (either a response or, at least, a disease stabilization).

Despite the above decent antitumor activity, median PFS was just 6 months (95% confidence interval [CI]: 4.95-6.80, average: 5.88, range: 3-15), while median OS was 8 months (95% CI: 7.40-9.89, average: 8.65, range: 3-20).

Activity and efficacy are summarized in Table 3, while PFS and OS curves are shown in Figure 2.

# Safety

The safety profile of the two platinum-based combinations used is summarized in Table 2.

The most common grade  $\geq 3$  treatment-related AEs, observed in at least 5% of the treated patients, were: neutropenia (observed in 75% of the cases, with 11.1% of febrile neutropenia), anemia (50%), thrombocytopenia (38.8%), and vomiting (8.3%).

In 10 patients (27.7%), all from the CDDP/gemcitabine group, the dose of gemcitabine scheduled for the eighth day of each cycle had to be omitted, in at least one cycle, mainly due to haematological toxicity (neutropenia, febrile neutropenia, or thrombocytopenia).

As far as haematological toxicity, 8 anaemic patients (22.2%) and 14 neutropenic patients (38.8%) needed hematopoietic growth factor support with erythropoietin and granulocyte colony-stimulating factor, respectively.

All three patients treated with the triplet, as well as 2 patients treated with the doublet (5.5%) were dose reduced due to AEs; in the case of the triplet, the dose of all three agents were reduced by 25% (in one case after the first cycle, in the other two after the second), while in the case of the doublet, only the dose of CDDP was reduced (again by 25%), in both cases after the first cycle. Three patients (8.3%) from the CDDP-gemcitabine group started the treatment with a 25% dose reduction, having been considered frail; in these patients, chemotherapy dose was neither increased, nor further reduced.

TABLE 2 Most common adverse events, G2 or more.

Adverse events  Hematological	Grade 1 and 2		Grade 3 and 4	
	No. of patients	%	No. of patients	%
Anemia	19	52.7	18	50.0
Neutropenia	9	25.0	27	75.0
Febrile neutropenia			4	11.1
Thrombocytopenia	16	44.4	14	38.8
Renal				
Creatinine increase	10	27.7	0	0
Gastrointestinal				
Diarrhea	10	27.7	1	2.7
Stomatitis				
Nausea	26	72.2	0	0
Vomiting	8	22.2	3	8.3
Other				
Fatigue	20	55.5	1	2.7
Anorexia	18	50.0	0	0
Constipation	13	36.1	0	0
Weight loss	16	44.4	0	0
Alopecia	6	16.6		
Peripheral neuropathy	15	41.6	0	0
Hearing impairment	2	5.5	0	0
Subileus	0	0	1	2.7
Hyperglycemia	7	19.4	0	0
ALT increase	4	11.1	0	0
AST increase	3	8.3	0	0
Hyperbilirubinemia	1	2.7	1	2.7

 $\label{eq:ALT} ALT, \ alanine \ aminotransferase; \ AST, \ as partate \ aminotransferase.$ 

### Discussion

CDCs are a particularly aggressive subset of renal malignancies, typically resistant to almost all treatments proposed so far, having nothing in common with kidney cancer's commonest histotypes, i.e. clear cell, papillary, or chromophobe carcinomas.

The fact that CDCs are quite rare (not to take into account the difficulty in their morpho-histological diagnosis), justify why the therapeutic experiences reported in the Literature are scarce and characterized by small numbers.

CDCs are usually treated with cytotoxic chemotherapy, similarly to urothelial cancers, CDDP-gemcitabine being the most commonly used combination.

However, the results achievable by means of this combination, both in terms of activity and efficacy, are modest, at best.

In a single-arm phase II study from the French Groupe d'Etudes des Tumeurs Uro-Génitales (GETUG), the combination of gemcitabine plus either CDDP or carboplatin yielded, on 25 patients, an overall response rate (ORR) of 26%,

and a median PFS and OS of 7.1, and 10.5 months, respectively (7).

More recently, in a retrospective report of 35 CDC and 22 renal medullary carcinoma patients, the three combinations of CDDP-gemcitabine, CDDP-gemcitabine and bevacizumab, or dose-dense methotrexate, vinblastine, doxorubicin and CDDP (MVAC), yielded an ORR of 26%, 41% and 56%, respectively, with a time to progression [TTP] and an OS for the whole patient population of 7.27 and 12 months, respectively (8); notably, the majority of patients (63%) received more than on line of treatment. In both cases, the platinum-based combinations proved to be feasible, being endowed by a relatively safe and easy to manage toxicity profile.

Our above experience is in line with what has been reported above. Indeed, CDDP-based combinations proved to be of limited activity and efficacy, yielding an ORR of just 22% and a median OS of 8 months only. Furthermore, this treatment proved to be fairly toxic, although feasible, in a real-world, unselected, patient population like ours, where frail and comorbid patients were well represented, and tumor bulk was huge.

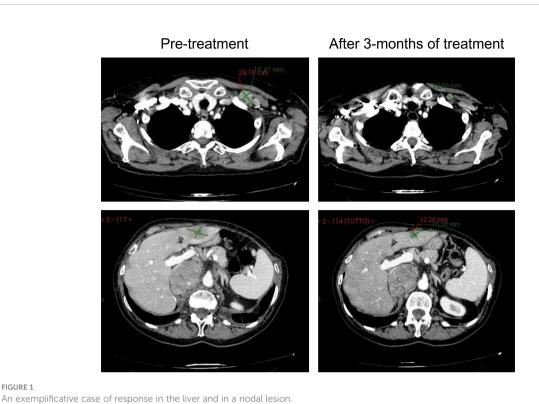

And indeed the real world nature of our report is, at the same time, the major strength and one of the weaknesses of our case series. Other limitations are the lack of a centralized review of the histological diagnosis of CDCs, the huge time span in which patients were treated (with changing attitudes towards supportive measures such as the use of haemopoietic growth factors, and unstandardized stopping rules in case of toxicity), and the possible under-reporting of treatment-related adverse events (AEs).

Cytotoxic chemotherapy has been also combined with antiangiogenics; within a single-arm phase II trial, the CDDPgemcitabine-sorafenib combination yielded, on 26 CDC patients, an ORR of 30.8%, a disease control rate (DCR) of 84.6%, a median PFS of 8.8 months, and a median OS of 12.5 months (9). Given the good safety profile, Authors concluded that this combination "... may be a suitable option for patients who have low Eastern Cooperative Oncology Group performance status ..." (9).

A striking median OS of 27.8 months, and a median PFS of 15.1 months were reported with the combination of gemcitabine plus CDDP (or carboplatin) and bevacizumab, but the severe toxicity observed (including two cases of pulmonary embolism), and especially the extremely low number of patients treated (only 5) represent a huge limitation of this study (10).

TABLE 3 Summary of treatment activity and efficacy.

FIGURE 1

1	N.	%	95% CI
	8	22.2	11.5-37.8
	0	0	-
	8	22.2	11.5-37.8
	9	25	13.7-41.0
	19	52.8	37.2-68.2
	17	47.2	31.7-62.7
Median	95% CI	Average	Range
6	4.95-6.80	5.88	3-15
8	7.40-9.89	8.65	3-20
	Median 6	0 8 9 19 17 Median 95% CI 6 4.95-6.80	8 22.2 0 0 8 22.2 9 25 19 52.8 17 47.2 Median 95% CI Average 6 4.95-6.80 5.88

N., number; ORR, overall response rate; CR, complete response; PR, partial response; SD, stable disease; PD, progressive disease; DCR, disease control rate; CI, confidence interval; PFS, progression-free survival; OS, overall survival.

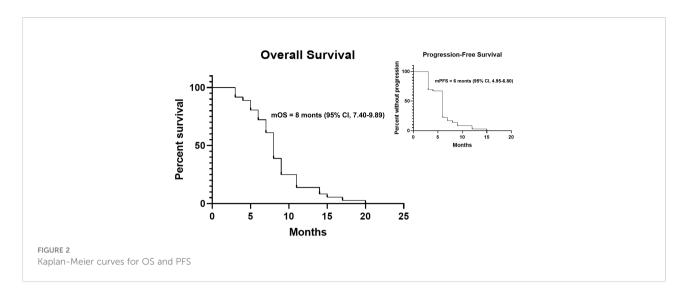

Beyond single case-reports or, on the other hand, large expanded access programs like the one of sunitinib (where it is difficult to extrapolate activity and efficacy of the tested agents on the few CDCs included), published data on the activity and efficacy of targeted agents are even scarcer, and – with few exceptions – not exciting in terms of results overall.

Indeed, although some Authors reported sporadic long disease stabilizations with sorafenib (11), temsirolimus (11), other (larger) studies evidenced no responses at all, and just few short-lasting disease stabilizations, mainly with sunitinib (12–14). Only recently, Procopio et al. reported the overall positive results of the prospective BONSAI phase II study in which 23 patients were treated with single-agent cabozantinib; as best overall response, 3 patients presented a SD, 1 patient achieved a CR, and 7 a PR, for an ORR of 35%; median PFS and OS were 4 and 7 months, respectively (15).

Considering that, beyond few case reports, to date immune checkpoint inhibitors have been seldom used in CDCs, it is clear that, despite the improvements achieved over the years for the treatment of metastatic RCC as a whole, these rare malignancies still remain orphan of active treatments.

Although it is reasonable to hope for some improvement with a larger use of the immune checkpoint inhibitors, given either alone or in combination, it is clear that it is necessary to invest more in translational approaches to drug development, in order to find more active treatments for these tumors. Furthermore, besides trying to rely on biomarkers, which may or may not be identified soon (realistically not so easily), CDCs – as all rare cancers – would greatly benefit from international cooperations, as well as new trial designs (e.g. adaptive or Bayesian), as already advocated (16).

As a whole, as far as the treatment of CDCs is concerned, the road ahead of us is not only still long, but also full of hurdles.

# Data availability statement

The datasets presented in this article are not readily available because of data confidentiality. Requests to access the datasets should be directed to CP.

### **Author contributions**

MR and CP contributed to conception and design of the study, organized the database, performed the statistical analysis, and wrote the first draft of the manuscript. All authors contributed to manuscript revision, read, and approved the submitted version.

### Conflict of interest

The authors declare that the research was conducted in the absence of any commercial or financial relationships that could be construed as a potential conflict of interest.

# Publisher's note

All claims expressed in this article are solely those of the authors and do not necessarily represent those of their affiliated organizations, or those of the publisher, the editors and the reviewers. Any product that may be evaluated in this article, or claim that may be made by its manufacturer, is not guaranteed or endorsed by the publisher.

### References

- 1. Dason S, Allard C, Sheridan-Jonah A, Gill J, Jamshaid H, Aziz T, et al. Management of renal collecting duct carcinoma: A systematic review and the McMaster experience. *Curr Oncol* (2013) 20:e223–32. doi: 10.3747/co.20.1230
- 2. Wright JL, Risk MC, Hotaling J, Lin DW. Effect of collecting duct histology on renal cell cancer outcome. *J Urol* (2009) 182:2595–9. doi: 10.1016/j.juro.2009.08.049
- 3. Karakiewicz PI, Trinh QD, Rioux-Leclercq N, de la Taille A, Novara G, Tostain J, et al. Collecting duct renal cell carcinoma: A matched analysis of 41 cases. *Eur Urol* (2007) 52:1140–5. doi: 10.1016/j.eururo.2007.01.070
- 4. Tokuda N, Naito S, Matsusaki O, Nagashima Y, Ozono S. Igarashi T on behalf of the Japanese society of renal cancer. Collecting duct (Bellini duct) renal cell carcinoma: A nationwide survey in Japan. *J Urol* (2006) 176:40–3. doi: 10.1016/S0022-5347(06)00502-7
- 5. Motzer RJ, Jonasch E, Agarwal N, Alva A, Baine M, Beckermann K, et al. Kidney cancer, version 3.2022, NCCN clinical practice guidelines in oncology. *J Natl Compr Cancer Netw* (2022) 20:71–90. doi: 10.6004/jnccn.2022.0001
- 6. Bellmunt J, von der Maase H, Mead GM, Skoneczna I, De Santis M, Daugaard G, et al. Randomized phase III study comparing paclitaxel/cisplatin/gemcitabine and gemcitabine/cisplatin in patients with locally advanced or metastatic urothelial cancer without prior systemic therapy: EORTC intergroup study 30987. *J Clin Oncol* (2012) 30:1107–13. doi: 10.1200/JCO.2011.38.6979
- 7. Oudard S, Banu E, Vieillefond A, Fournier L, Priou F, Medioni J, et al. Prospective multicenter phase II study of gemcitabine plus platinum salt for metastatic collecting duct carcinoma: Results of a GETUG (Groupe d'Etudes des tumeurs uro-génitales) study. *J Urol* (2007) 177:1698–702. doi: 10.1016/j.juro.2007.01.063
- 8. Guillaume Z, Colomba E, Thouvenin J, Saldana C, Campedel L, Dumont C, et al. Metastatic renal medullary and collecting duct carcinoma in the era of antiangiogenic and immune checkpoint inhibitors: A multicentric retrospective study. *Cancers (Basel)* (2022) 14:1678. doi: 10.3390/cancers14071678

- 9. Sheng X, Cao D, Yuan J, Zhou F, Wei Q, Xie X, et al. Sorafenib in combination with gemcitabine plus cisplatin chemotherapy in metastatic renal collecting duct carcinoma: A prospective, multicentre, single-arm, phase 2 study. *Eur J Cancer* (2018) 100:1–7. doi: 10.1016/j.ejca.2018.04.007
- 10. Pécuchet N, Bigot F, Gachet J, Massard C, Albiges L, Teghom C, et al. Triple combination of bevacizumab, gemcitabine and platinum salt in metastatic collecting duct carcinoma. *Ann Oncol* (2013) 24:2963–7. doi: 10.1093/annonc/mdt423
- 11. Procopio G, Verzoni E, Iacovelli R, Colecchia M, Torelli T, Mariani L. Is there a role for targeted therapies in the collecting ducts of Bellini carcinoma? Efficacy data from a retrospective analysis of 7 cases. *Clin Exp Nephrol* (2012) 16:464–7. doi: 10.1007/s10157-012-0589-3
- 12. Tannir NM, Plimack E, Ng C, Tamboli P, Bekele NB, Xiao L, et al. A phase 2 trial of sunitinib in patients with advanced non-clear cell renal cell carcinoma. *Eur Urol* (2012) 62:1013–9. doi: 10.1016/j.eururo.2012.06.043
- 13. Paglino C, Imarisio I, Ganini C, Vercelli A, Bregant C, Porta C, et al. Sunitinib in advanced metastatic non-clear cell renal cell carcinoma: A single institution retrospective study. *Future Oncol* (2012) 8:1605–12. doi: 10.2217/fon.12.145
- 14. Soto Delgado M, Pedrero Márquez G, Arroyo Maestre JM, Beardo Villar P. Collecting duct carcinoma of the kidney. A contribution of 4 new cases. *Arch Esp Urol* (2014) 67:714–7.
- 15. Procopio G, Sepe P, Claps M, Buti S, Colecchia M, Giannatempo P, et al. Cabozantinib as first-line treatment in patients with metastatic collecting duct renal cell carcinoma: Results of the BONSAI trial for the Italian network for research in urologic-oncology (Meet-URO 2 study). *JAMA Oncol* (2022) 8(6):910–3. doi: 10.1001/jamaoncol.2022.0238
- 16. Porta C. How to identify active novel agents in rare cancers and then make them available: A need for a paradigm shift. *Eur Urol* (2012) 62:1020–2. doi: 10.1016/j.eururo.2012.07.035