## Treatment of *Bacillus cereus* endophthalmitis with endoscopy-assisted vitrectomy

Qintuo Pan, MD<sup>a</sup>, Yanhua Liu, MD<sup>a</sup>, Ruixi Wang, MOptom<sup>b</sup>, Tianyu Chen, MD,OD<sup>a</sup>, Zhengwei Yang, MD<sup>a</sup>, Yuxuan Deng, MD<sup>a</sup>, Zhenquan Zhao, MD<sup>a</sup>, Xuting Hu, MD, PhD<sup>a</sup>, Xiaomeng Chen, MD<sup>a</sup>, Wenlong Wei, MD<sup>a</sup>, Zongduan Zhang, MD, PhD<sup>a</sup>, Yuqin Wang, MD, PhD<sup>a</sup>, Jingwei Zheng, MD<sup>a</sup>, Zhisheng Ke, MD<sup>a,\*</sup>

## Abstract

To evaluate the use of endoscopy-assisted vitrectomy in patients with sight-threatening Bacillus cereus endophthalmitis.

A retrospective analysis was conducted in 15 eyes with *Bacillus cereus* endophthalmitis. Patients were divided into 2 groups: endoscopy-assisted vitrectomy (5 eyes) and conventional vitrectomy (10 eyes). The following clinical data were recorded and analyzed: sex, age, latent period, symptom duration, follow-up time, visual acuity pre- and postsurgery, recurrence of endophthalmitis, incidence of phithisis bulbi, and incidence of enucleation.

In the conventional vitrectomy group, postoperative visual acuity ranged from no light perception in 5 patients (50%), light perception in 3 patients (30%), 20/1000 in 1 patient (10%), and 20/50 in 1 patient (10%). In the endoscopy-assisted vitrectomy group, postoperative visual acuity ranged from no light perception in 2 patients (40%), light perception in 1 patient (20%), and hand movements in 2 patients (40%). There was no statistically significant difference between the 2 groups in terms of the final postoperative visual acuity (F=0.006, P=.937). There is no difference between the 2 groups in terms of the incidence of enucleation. The median symptom duration was 4 hours (range: 2–6 hours) in the conventional group and 9 hours (range: 7–11 hours) in the endoscopy-assisted vitrectomy group. The difference in the symptom duration between the 2 groups was statistically significant (P=.002).

There is no statistical significant difference between the 2 groups in terms of visual acuity and incidence of enucleation. Therefore, endoscopy-assisted vitrectomy can be considered as an alternative treatment for treatment of *B cereus* endophthalmitis particularly for cases when symptom duration was more than 6 hours.

**Abbreviations:** *B. cereus* = *Bacillus cereus*, BSS = balanced salt solution, CV = conventional vitrectomy, EAV = endoscopyassisted vitrectomy, IOFB = intraocular foreign bodies, IOP = intraocular pressure, PVR = proliferative vitreoretinopathy.

Keywords: Bacillus cereus, endophthalmitis, endoscope, vitrectomy

## 1. Introduction

Endophthalmitis is defined as inflammation within the anterior or posterior segment, often involving the vitreous and/or the aqueous humour. Endophthalmitis is commonly caused by bacterial or

Editor: Choul Yong Park.

QP and YL contributed equally to this work.

Summary Statement: The following study examines the use of endoscopyassisted vitrectomy as an alternative treatment of B cereus endophthalmitis. This surgical technique offers the advantage of enhanced visualization of the posterior segment of the eye in sight-threatening B cereus endophthalmitis, especially when symptom duration is greater than 6 hours.

This study was supported by research grants from the Zhejiang Provincial Natural Science Foundation of China (No. LY15H120003).

The authors have no funding and conflicts of interest to disclose.

<sup>a</sup> The Eye Hospital of Wenzhou Medical University, Wenzhou, China, <sup>b</sup> Australian College Of Optometry Melbourne, Victoria, Australia.

\* Correspondence: Zhisheng Ke, The Eye Hospital of Wenzhou Medical University, Wenzhou, 325027 China (e-mail: kzsysg@sina.com).

Copyright © 2017 the Author(s). Published by Wolters Kluwer Health, Inc. This is an open access article distributed under the Creative Commons Attribution-ShareAlike License 4.0, which allows others to remix, tweak, and build upon the work, even for commercial purposes, as long as the author is credited and the new creations are licensed under the identical terms.

Medicine (2017) 96:50(e8701)

Received: 17 April 2017 / Received in final form: 29 September 2017 / Accepted: 18 October 2017

http://dx.doi.org/10.1097/MD.00000000008701

fungal infections, which often leads to partial or complete loss of vision. Bacterial endophthalmitis usually results from infection of the posterior segment following intraocular surgery (postoperative), penetrating eye injury (post-traumatic), or from septic spread of infection (endogenous).<sup>[1,2]</sup> The incidence of endophthalmitis</sup> following a penetrating eye injury varies from 2 to 17%.<sup>[3,4]</sup> Patients with endophthalmitis often present with severe ocular pain, periorbital swelling, corneal ring abscess, proptosis, and fever.<sup>[5-7]</sup> Although Bacillus cereus (B cereus) endophthalmitis is rare, it is the second most frequent causes of post-traumatic bacterial endophthalmitis. B cereus endophthalmitis is unique in its rapid time course and delays in treatment will result in permanent vision loss. In severe cases of endophthalmitis with longer symptom duration, it can lead to the devastating consequence of phthisis bulbi. Phthisis bulbi represents an ocular end-stage disease characterized by atrophy, shrinkage, and disorganization of the eye and intraocular contents.<sup>[8]</sup>

The most important aspect of treatment is intravitreal injection of antibiotics, along with vitrectomy in severe cases. However, conventional vitrectomy can be difficult to perform in some cases of *B cereus* endophthalmitis, which are complicated by poor visibility through the anterior segment with the potential for damaging intraocular structures during the surgery. An ophthalmic endoscope has the potential to overcome the limitations of poor visualization.<sup>[9–11]</sup> It can enhance the visualization of the posterior segment, permitting direct assessment of retinal integrity and allowing the surgeon to perform vitrectomy safely and completely. It is also possible to handle postoperative The purpose of this study is to investigate the use of an endoscopic approach in the treatment of *B cereus* endophthalmitis. To our knowledge, this is the first study to investigate the ocular endoscope approach in the treatment of *B cereus* endophthalmitis.

## 2. Materials and methods

Fifteen eyes of 15 patients with *B cereus* endophthalmitis were admitted to the Eye Hospital of Wenzhou Medical University, China from December 2010 to January 2016. The minimum follow-up time was 6 months. This study followed the Declaration of Helsinki and ethical approval was obtained from the Ethics Committees in Eye Hospital of Wenzhou Medical University. Inclusion criteria were infective endophthalmitis caused by penetrating wounds, and evidence of *B cereus* growth on the culture of vitreous or aqueous humor. Exclusion criteria were the presence of a pre-existing retinal detachment extending into the central visual axis, any history of other ocular injury, severe systemic diseases, and other infective diseases.

Patients received 1 out of the 2 possible procedures: conventional vitrectomy (CV) or endoscopy-assisted vitrectomy (EAV). The decision to perform EAV is based on the presence and degree of corneal opacification (Fig. 1), in which visualization through the anterior segment was compromised for CV to be performed successfully, completely, and safely. Ten out of 15 patients underwent conventional vitrectomy and 5 patients underwent endoscopy-assisted vitrectomy.

All patients had not received any previous intraocular surgery for the treatment of their ocular trauma except 1 patient, who had received suture debridement and vitreous injection with vancomycin (0.1 mL of 1 mg/0.1 mL) and ceftazidime (0.1 mL of 1 mg/0.1 mL) prior vitrectomy.

The following patient characteristics were recorded: sex, age, mode and time of trauma, species, latent period (interval between

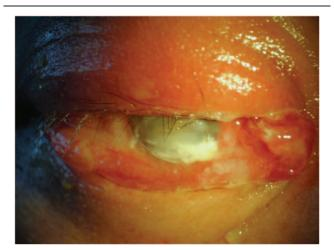

Figure 1. Colored photograph of the external eye in a 48-year-old male patient who has developed *B cereus* endophthalmitis after penetrating trauma. The figure demonstrates the following clinical signs: corneal opacification, chemosis, periorbital swelling, corneal ring abscess, and proptosis. This patient had preoperative visual acuity of light perception and his infection was controlled with endoscopy-assisted vitrectomy combined with silicon oil tamponade. His visual acuity was hand movements at the final follow-up of 59 months postoperatively.

the initial trauma and onset of symptoms of endophthalmitis), symptom duration (interval between onset of symptoms of endophthalmitis and when vitrectomy was conducted), follow-up time, visual acuity before surgery and at the last follow-up, surgical procedures and ocular outcomes. All patients had slit lamp examinations, and B-scan ultrasonography pre- and postoperatively.

The decision to have general versus topical anesthesia was based solely on the patient's preference and their pain tolerance.

#### 3. Conventional vitrectomy (CV) procedures

After the administration of general or topical anesthesia, all patients underwent standard three-port pars plana vitrectomy. Three incisions were created at the pars plana and the infusion cannula was inserted into the inferotemporal cannula. Before opening the infusion catheter, a small core sample of the vitreous (0.2 mL) and aqueous humor (0.1 mL) was extracted for bacterial/fungal culture and bacteria/fungus sensitivity test and smear. The lens and capsule were removed during the surgery. All of the visible vitreous gel and inflammatory debris were removed as complete as possible using the Millennium 23-gauge high-speed vitrector, while continually supplying balanced salt solution (BSS) as irrigating solution to maintain the intraocular pressure. Silicone oil was used as the tamponade agent after laser treatment or cryotherapy in 8 cases with co-existing retinal detachment or retinal tear which did not extend to the central visual axis.

# 4. Endoscopy-assisted vitrectomy (EAV) procedures

After the administration of general or topical anesthesia, all patients underwent standard three-port pars plana vitrectomy. The endoscope probe (Endognost CS200, POLYDIAGNOST GMBH, Germany) was inserted into the eve through the pars plana by an operating microscope. Under endoscopic visualization with manual suction and the infusion catheter closed, the lens and capsule were removed and a small sample of the vitreous (0.2 mL) and aqueous humor (0.1 mL) was extracted for bacterial/fungal culture and sensitivity test and smear. After the infusion catheter was turned on, a vitrectomy cutter was inserted through another sclerotomy site as in the conventional pars plana vitrectomy. The vitreoretinal procedures were performed as usual with the sole difference being that the retina is viewed on the monitor near the surgeon instead of through the microscope. Silicone oil was used as the tamponade agent after laser treatment or cryotherapy in 4 cases with co-existing retinal detachment or retinal tear.

At the end of CV and EAV procedures, the vitreous was infused with vancomycin (0.1 mL of 1 mg/0.1 mL) and ceftazidime (0.1 mL of 1 mg/0.1 mL).

We have defined the treatment of endophthalmitis as "successfully controlled" when there was no recurrence of endophthalmitis, and ocular structures were preserved without the need of enucleation.

Statistical analysis was performed using SPSS 19.0 software (SPSS Inc.). Data that departed from a Normal distribution were described and analyzed using nonparametric statistics. The difference between the 2 groups was assessed using the nonparametric Mann–Whitney *U* test. Covariance analysis and Fisher's exact test were used to evaluate the difference in visual and ocular prognosis between the 2 groups. In all analyses, P < .05 was considered to be statistically significant.

Table	e 1			
Data fo	or patients with <i>B</i> cereus endophth	almitis treated with conver	ntional or endoscopy-assisted	l vitrectomv.

					Duration of							Postoperative		Final IOP	
Patient no. S		Age, years	Cause of endophthalmitis		IOFB in the eye, hours	,	, ,		Intraocular tamponade		Preoperative VA	VA of the last follow-up	Follow-up time, m	(OD/ OS mm Hg)	Outcome
1	М	22	Trauma	Metal	31	28	3	CV	BSS	General	LP	NLP	33		Phthisis bulb
2	Μ	62	Trauma	Metal	27	22	5	CV	Silicon oil	Topical	NLP	NLP	22	$12.6 / 7.2^{\Delta}$	Controlled*
3	Μ	52	Trauma	Metal	28	24	4	CV	Silicon oil	General	FC	NLP	19		Phthisis bulb
4	Μ	43	Trauma	Metal	29	24	5	CV	Silicon oil	General	NLP	NLP	18	$2.6^{\Delta}$ / 13.0	Controlled*
5	М	59	Trauma	Metal	38	34	4	CV	Silicon oil	General	NLP	NLP	13	$8.5^{\Delta}$ / 11.5	Controlled*
6	Μ	70	Trauma	Nonmetal	31	27	4	CV	Silicon oil	Topical	HM	20/1000	18	$8.7^{\Delta}$ / $9.5$	Controlled*
7	F	43	Trauma	-		26	5	CV	BSS	Topical	LP	20/50	15	$11.5 \; / \; 10.5^\Delta$	Controlled
3	М	54	Trauma	Metal	22	19	3	CV	Silicon oil	Topical	HM	LP	26	$7.4^{\Delta}$ / 10.6	Controlled*
9	Μ	49	Trauma	Metal	46	40	6	CV	Silicon oil	Topical	LP	LP	6	$5.0^{\Delta}$ / 7.9	Controlled*
10	Μ	45	Trauma	Metal	27	25	2	CV	Silicon oil	Topical	LP	LP	10	$9.9 / 9.1^{\Delta}$	Controlled*
11	М	43	Trauma	Metal	31	23	8	EAV	Silicon oil	General	LP	LP	20		Phthisis bulb
12	Μ	48	Trauma	-		23	9	EAV	BSS	Topical	LP	HM	59	11.8 / 6.7 $^{\Delta}$	Controlled*
13	М	50	Trauma	Metal	27	17	10	EAV	Silicon oil	General	LP	NLP	8		Phthisis bulb
14	М	55	Trauma	Nonmetal	29	22	7	EAV	Silicon oil	General	LP	HM	19	18.5 / 7.5 $^{\Delta}$	Controlled*
15	Μ	46	Trauma	-		66	11	EAV	Silicon oil	General	NLP	NLP	8	15.5 / 5.4 $^{\Delta}$	Controlled*

*B. cereus*=*Bacillus cereus*; BSS=balanced salt solution, CV=conventional vitrectomy, EAV=endoscopy-assisted vitrectomy, F=female, FC=fingers counting, h=hours, HM=hand motions, IOFB= intraocular foreign bodies, IOP=intraocular pressure, latent period=interval between trauma and onset of symptom of endophthalmitis, LP=light perception, M=male, m=months, NLP=no light perception, symptom duration=interval between onset of symptoms of endophthalmitis and vitrectomy, VA=visual acuity, y=years old; -, no foreign body.

\* Patients without infection recurrence and ocular preservation;  $^{\Delta}$ , operative eye.

### 5. Results

Fifteen patients (14 males, 1 female) were included in the study. Table 1 displays the clinical data recorded for each patient. Cultures were positive of *B cereus* in 15 patients. Table 2 demonstrates the clinical data when compared between the 2 treatment groups. Ten patients underwent conventional pars plana vitrectomy (CV group), and 5 patients underwent endoscopy-assisted vitrectomy (EAV group). There were no intraoperative complications.

In the CV group, four patients (40%) underwent general anesthesia and 6 patients (60%) underwent topical anesthesia. Preoperative visual acuity ranged from no light perception to count fingers. Postoperative visual acuities were no light perception in 5 patients (50%), light perception in 3 patients (30%), 20/1000 in 1 patient (10%), and 20/50 in 1 patient (10%). The symptom duration ranged from 2 hours to 6 hours (median, 4 hours). The infection is described as successfully controlled in 8 patients (80%) with a median intraocular pressure (IOP) of 7.95 mm Hg (range: 2.6-10.5 mm Hg) at the final follow-up. The remaining 2 patients (20%) had

phthisis bulbi which required enucleation for better cosmetic appearance.

In the CV group, 8 patients had silicon oil tamponade at the end of the surgery. One of the 8 patients developed proliferative vitreoretinopathy (PVR) postoperatively and had a secondary vitrectomy surgery with silicon oil refilled. The other 7 patients did not undergo silicon oil removal, three patients refused silicon oil removal due to poor visual outcome, 2 patients with partial retinal detachment refused further treatment, and 2 patients with low IOP kept silicon oil in the vitreous to maintain the shape of the eye. Two patients did not have silicone oil tamponade at the end of the surgery, one of these 2 patients required enucleation and the other one retained the best vision of 20/50.

In the EAV group, 4 patients (80%) underwent general anesthesia and 1 patient (20%) underwent topical anesthesia. Preoperative visual acuity ranged from light perception to count fingers. Postoperative visual acuity ranged from no light perception in 2 patients (40%), light perception in 1 patient (20%), and hand movements in 2 patients (40%). The symptom duration varied from 7 hours to 11 hours (median, 9 hours). The

Table 2

Characteristics of (	aroune treated with	conventional vitrectom	or endoscopy-assisted vitrectomy.

	Total	CV group	EAV group	Р
Sex (M/F)	14/1	9/1	5/0	.480
Age, years	22-70 (median, 49)	22–70 (median, 50.5)	43-55 (median, 48)	.712
Latent period, hours	17-66 (median, 24)	19-40 (median, 25.5)	17-66 (median, 23)	.243
Symptom duration, hours	2-11 (median, 5)	2-6 (median, 4)	7-11 (median, 9)	.002
Preoperative VA (logMAR)	2.7-5 (median, 4)	2.7-5 (median, 4)	4-5 (median, 4)	.647
Postoperative VA of the last follow-up (log MAR)	0.4-5 (median, 4)	0.4-5 (median, 4.5)	3–5 (median, 4)	.937
Follow-up time, m	6-59 (median, 18)	6-33 (median, 18)	8-59 (median, 19)	.953
Number of patients who had enucleation/total	4/15	2/10	2/5	.560‡
Number of patients with IOFB/total	12/15	9/10	3/5	.242

CV = conventional vitrectomy, EAV = endoscopy-assisted vitrectomy, F = female, h = hour, IOFB = intraocular foreign body, latent period = interval between trauma and onset of symptoms, M = male, m = month, symptom duration = interval between onset of symptoms and surgery.

\* Mann–Whitney U test.

<sup>†</sup> Covariance analysis.

<sup>‡</sup> Fisher's exact test.

infection is described as successfully controlled in 3 patients (60%) with silicon oil tamponade with a median IOP of 6.7 mm Hg (range: 5.4–7.5 mm Hg) at the final follow-up. The other 2 patients (40%) had outcome of phthisis bulbi which required enucleation for better cosmetic appearance.

In the EAV group, 4 patients had silicon oil tamponade at the end of the surgery. Two out of the 4 patients refused silicon oil removal due to poor visual outcome and 1 out of the 4 patients with low IOP kept silicon oil in the vitreous to maintain the shape of the eye. The other patient had complication of proliferative vitreoretinopathy and had a secondary vitrectomy surgery with silicon oil refilled.

There was a statistically significant difference between the 2 groups in symptom duration (P=.002). There was no statistically significant difference between the 2 groups in terms of patient's sex (P=.480), patient age (P=.712), patient period (P=.243), preoperative (P=.647), and postoperative visual acuity (P=.937), follow-up time (P=.953), the number of patients with intraocular foreign bodies (P=.242), and the incidence of enucleation (P=.560).

#### 6. Discussion

*B cereus* has been implicated as a major pathogen responsible for post-traumatic endophthalmitis, and has the potential to cause a fulminant infection with devastating visual consequences.<sup>[14]</sup> Previous studies have shown that *B cereus* endophthalmitis develops faster than endophthalmitis caused by other grampositive pathogens such as *Streptococcus pneumoniae*,<sup>[15,16]</sup>*Staphylococcus aureus*,<sup>[17,18]</sup> or *Enterococcus faecalis*.<sup>[19,20]</sup> This is attributed to the virulence of the organism. In cases of posttraumatic endophthalmitis caused by *B cereus*, patients may begin to experience sudden onset of severe ocular pain within 18 to 24 hours after ocular trauma and may demonstrate clinical signs including chemosis, periorbital edema, proptosis, and peripheral corneal edema.<sup>[7]</sup> This is consistent with our study where the onset of symptoms for *B cereus* endophthalmitis is between 17 and 66 hours (median, 24 hours) post-trauma and 66.67% (10/15) patients had a latent period within 24 hours.

Many previous reports have shown that the outcomes are poor for cases with post-traumatic B cereus endophthalmitis, often leading to complete vision loss with limited potential for restoration of useful vision. Some cases require enucleation of the eye as a result of phthisis bulbi.<sup>[7,21,22]</sup> In our study, at the final postoperative follow-up, 46.7% of patients (7/15) had no light perception, only 6.7% (1/15) had a visual acuity of 20/50 and the rest of patients had visual acuity ranging from light perception to 20/1000. Despite appropriate surgical intervention, 2 patients (20%) in CV group and 2 patients (40%) in EAV group had phthisis bulbi which required enucleation for better cosmetic appearance. This highlights the importance of extensive research for improved treatment strategies for ocular condition. The patient with the best postoperative visual acuity of 20/50 may be explained by relatively early surgical intervention and timely administration of intravitreal antibiotics prior to vitrectomy.

In an experimental model of *B cereus* endophthalmitis in rabbit eyes, intravitreal injection of vancomycin achieved complete sterilization in infected eyes when it was administered as late as 6 hours postinfection.<sup>[23]</sup> However, time courses of these infections may not have been similar to that seen in human infections.<sup>[24,25]</sup> In another experimental model of *B cereus* endophthalmitis,<sup>[26]</sup> the efficacy of vitrectomy combined with vancomycin was more effective than that of vancomycin alone for limiting inflammation and salvaging vision. In this model, 4 hours postinfection was the critical time within which intravitreal vancomycin must be initiated to salvage useful vision.

The Endophthalmitis Vitrectomy Study recommended vitrectomy as the best therapeutic option for cases with visual acuity of hand motion or worse.<sup>[27]</sup> Vitrectomy can remove potentially harmful contents and pathogens from the inside of the eye to minimize inflammation and salvage vision for many types of ocular infections.<sup>[28–30]</sup> However, conventional vitrectomy is difficult to perform for cases with evidence of anterior segment opacification. This is particularly relevant for *B cereus* endophthalmitis due to the rapid progression of the disease and higher risk of corneal opacification.

In addition, vitrectomy should be administered in a timely manner when there is limited improvement in vision with intravitreal antibiotics alone. However, delay in vitrectomy may become inevitable in certain cases. Due to the severity of ocular manifestations of B cereus endophthalmitis, some patients need to have general anesthesia as topical anesthesia cannot be tolerated. However, general anesthesia requires fasting which prolongs surgical preparation time and may lead to a delay in the administration of vitrectomy in a timely manner. This is evident by our study, where patients who could not tolerate topical anesthesia had a longer duration of symptoms prior to the intervention. In the EAV group, most cases (80%) had general anesthesia with a symptom duration that ranges between 7 and 11 hours (median, 9 hours), which is longer than the CV group. The difference between the 2 groups is statistically significant (P=.002). Therefore, the use of general anesthesia will inevitably delay vitrectomy and indirectly worsens the ocular condition, predisposing patients to sight-threatening consequences including corneal opacification or disorganized structures of the anterior segment. It also adds difficulty to vitrectomy using the conventional viewing system with an operating microscope due to impeded visualization of the posterior segment.

In cases with dense corneal opacification that impedes the visualization of the posterior segment with conventional vitreoretinal intervention, there are several treatment approaches, including observation of the posterior segment until the cornea clears with medical management, performing a conventional vitrectomy combined with keratoprosthesis,<sup>[31]</sup> or endoscopic-assisted vitrectomy.<sup>[32]</sup> The selection of the approach depends on the urgency of the intervention and availability of corneal grafts. In patients with post-traumatic endophthalmitis, there is a higher risk of graft failure, and regrafting also carries a higher risk of graft rejection.<sup>[11]</sup> In addition, placing and removing the keratoprosthesis increases the duration of surgery.<sup>[31,33]</sup> Therefore, endoscopy-guided vitrectomy can be considered to improve visual and anatomical outcome in patients with *B cereus* endophthalmitis.

Despite the significantly longer symptom duration of EAV group when compared to the CV group (P=.002), visual outcome measures were not significantly different between the 2 groups (F=0.006, P=.937). This is attributed to some unique advantages of EAV when compared to conventional microscopic vitrectomy units. The advantages of the endoscopic system in vitreoretinal surgery are based on 2 principles: (1) bypassing opacities of the anterior segment; and (2) enhance the visualization of anterior structures, such as the ciliary bodies, posterior iris surface, pars plana, and peripheral retina.<sup>[34]</sup> Endoscopy-assisted vitrectomy allows more controlled core vitrectomy and provides direct visualization of the ocular structures. This encourages the removal of the offending toxic

contents in the central vitreous and inflammatory membranes under the iris and over the ciliary body,<sup>[11]</sup> which leads to improved visual outcome. It can also distinguish normal retina from necrotic retina. Fibrous exudation on the posterior retina can simulate necrosis due to its firm attachment and white appearance.<sup>[10]</sup>

It is important to note that there is no statistically significant difference between the EAV and CV group in terms of the incidence of enucleation (P = .560). Even though the incidence of patients in the EAV group who had enucleation is double than the CV group, there is still no statistically significant difference between the 2 groups. There is a higher incidence of patients that required enucleation in the EAV group, this may be attributed to longer symptom duration of the condition, poorer preoperative visual acuity and hence guided postoperative prognosis.

In our study, most cases required silicone oil tamponade for retinal detachment or retinal tear which resulted from *B cereus* infection. Silicone oil tamponade is beneficial for maintaining the shape of intraocular structures and is known to possess antimicrobial activities,<sup>[35]</sup> including eliminating *B cereus*.<sup>[36]</sup>

It is also important to note that endoscopy-assisted vitrectomy is a new surgical procedure which creates a learning curve that needs to be overcome. Due to the difference in the viewing systems between the conventional vitrectomy and endoscopic vitrectomy, endoscopic vitrectomy can be challenging, because surgeons will need to view a remote monitor while performing the operation. In addition, there is loss of stereopsis, therefore, awareness of the location of the instrument within the globe therefore relies on monocular clues such as the size of landmarks, intensity of illumination and changes in focus.<sup>[11,37]</sup>

There are several limitations in our study. For example, the sample size of the study is small with a relatively short follow-up time. The small sample size of the study is due to several factors. *B cereus* endophthalmitis is a relatively rare ocular condition in nature. The study has restricted in the inclusion criteria to only include *B cereus* endophthalmitis caused by penetrating wounds. In addition, we have carried out a retrospective analysis but not a prospective randomized controlled trial, which is the gold standard trial for evaluating the effectiveness of therapy. Therefore, we cannot conclude from this study that endoscopy-assisted vitrectomy is superior in efficacy when compared to conventional vitrectomy. In the future, prospective studies should be conducted to evaluate the effectiveness of endoscopy-assisted vitrectomy in a larger population.

In conclusion, EAV surgery can be considered as an alternative therapy for the treatment of sight-threatening *B* cereus endophthalmitis. It can enhance the visualization of the posterior segment of the eye in some cases of *B* cereus endophthalmitis, especially when symptom duration is more than 6 hours.

#### References

- Callegan MC, Gilmore MS, Gregory M, et al. Bacterial endophthalmitis: therapeutic challenges and host–pathogen interactions. Prog Retin Eye Res 2007;26:189–203.
- [2] Sadaka A, Durand ML, Gilmore MS. Bacterial endophthalmitis in the age of outpatient intravitreal therapies and cataract surgeries: hostmicrobe interactions in intraocular infection. Prog Retin Eye Res 2012;31:316–31.
- [3] Meredith TA. Posttraumatic endophthalmitis. Arch Ophthalmol 1999; 117:520–1.
- [4] Thompson JT, Parver LM, Enger CL, et al. Infectious endophthalmitis after penetrating injuries with retained intraocular foreign bodies. National Eye Trauma System. Ophthalmology 1993;100:1468–74.

- [5] Davey RTJr, Tauber WB. Posttraumatic endophthalmitis: the emerging role of *Bacillus cereus* infection. Rev Infect Dis 1987;9:110–23.
- [6] David DB, Kirkby GR, Noble BA. Bacillus cereus endophthalmitis. Brit J Ophthalmol 1994;78:577–80.
- [7] O'Day DM, Smith RS, Gregg CR, et al. The problem of bacillus species infection with special emphasis on the virulence of *Bacillus cereus*. Ophthalmology 1981;88:833–8.
- [8] Taha H, Amer HZ, El-Zomor H, et al. Phthisis bulbi: clinical and pathologic findings in retinoblastoma. Fetal Pediatr Pathol 2015;34: 176–84.
- [9] Lee GD, Goldberg RA, Heier JS. Endoscopy-assisted vitrectomy and membrane dissection of anterior proliferative vitreoretinopathy for chronic hypotony after previous retinal detachment repair. Retina 2016;36:1058–63.
- [10] Ren H, Jiang R, Xu G, et al. Endoscopy-assisted vitrectomy for treatment of severe endophthalmitis with retinal detachment. Graefes Arch Clin Exp Ophthalmol 2013;251:1797–800.
- [11] Sabti KA, Raizada S. Endoscope-assisted pars plana vitrectomy in severe ocular trauma. Br J Ophthalmol 2012;96:1399–403.
- [12] Ben-nun J. Cornea sparing by endoscopically guided vitreoretinal surgery. Ophthalmology 2001;108:1465–70.
- [13] Boscher C, Lebuisson DA, Lean JS, et al. Vitrectomy with endoscopy for management of retained lens fragments and/or posteriorly dislocated intraocular lens. Graefes Arch Clin Exp Ophthalmol 1998;236:115–21.
- [14] Miller JJ, Scott IU, Flynn HWJr, et al. Endophthalmitis caused by Bacillus species. Am J Ophthalmol 2008;145:883–8.
- [15] Sanders ME, Norcross EW, Moore QC, et al. A comparison of pneumolysin activity and concentration in vitro and in vivo in a rabbit endophthalmitis model. Clin Ophthalmol (Auckland, NZ) 2008;2: 793–800.
- [16] Sanders ME, Norcross EW, Robertson ZM, et al. The *Streptococcus pneumoniae* capsule is required for full virulence in pneumococcal endophthalmitis. Invest Ophthalmol Vis Sci 2011;52:865–72.
- [17] Booth MC, Atkuri RV, Nanda SK, et al. Accessory gene regulator controls *Staphylococcus aureus* virulence in endophthalmitis. Invest Ophthalmol Vis Sci 1995;36:1828–36.
- [18] Booth MC, Cheung AL, Hatter KL, et al. Staphylococcal accessory regulator (sar) in conjunction with agr contributes to *Staphylococcus aureus* virulence in endophthalmitis. Infect Immun 1997;65:1550–6.
- [19] Jett BD, Jensen HG, Atkuri RV, et al. Evaluation of therapeutic measures for treating endophthalmitis caused by isogenic toxin-producing and toxin-nonproducing Enterococcus faecalis strains. Invest Ophthalmol Vis Sci 1995;36:9–15.
- [20] Jett BD, Jensen HG, Nordquist RE, et al. Contribution of the pAD1encoded cytolysin to the severity of experimental Enterococcus faecalis endophthalmitis. Infect Immun 1992;60:2445–52.
- [21] Drobniewski FA. Bacillus cereus and related species. Clin Microbiol Rev 1993;6:324–38.
- [22] Vahey JB, Flynn HWJr. Results in the management of Bacillus endophthalmitis. Ophthalmic Surg 1991;22:681–6.
- [23] Wiskur BJ, Robinson ML, Farrand AJ, et al. Toward improving therapeutic regimens for Bacillus endophthalmitis. Invest Ophthalmol Vis Sci 2008;49:1480–7.
- [24] Liu F, Kwok AK, Cheung BM. The efficacy of intravitreal vancomycin and dexamethasone in the treatment of experimental bacillus cereus endophthalmitis. Curr Eye Res 2008;33:761–8.
- [25] Liu SM, Way T, Rodrigues M, et al. Effects of intravitreal corticosteroids in the treatment of *Bacillus cereus* endophthalmitis. Arch Ophthalmol 2000;118:803–6.
- [26] Callegan MC, Guess S, Wheatley NR, et al. Efficacy of vitrectomy in improving the outcome of *Bacillus cereus* endophthalmitis. Retina 2011;31:1518–24.
- [27] Results of the Endophthalmitis Vitrectomy StudyA randomized trial of immediate vitrectomy and of intravenous antibiotics for the treatment of postoperative bacterial endophthalmitis. Endophthalmitis Vitrectomy Study Group. Arch Ophthalmol 1995;113:1479–96.
- [28] Conway BP, Campochiaro PA. Macular infarction after endophthalmitis treated with vitrectomy and intravitreal gentamicin. Arch Ophthalmol 1986;104:367–71.
- [29] Cottingham AJJr, Forster RK. Vitrectomy in endophthalmitis. Results of study using vitrectomy, intraocular antibiotics, or a combination of both. Arch Ophthalmol 1976;94:2078–81.
- [30] Verbraeken H, Geeroms B, Karemera A. Treatment of endophthalmitis by pars plana vitrectomy. Ophthalmologica 1988;197:19–25.
- [31] Chun DW, Colyer MH, Wroblewski KJ. Visual and anatomic outcomes of vitrectomy with temporary keratoprosthesis or endoscopy in ocular

trauma with opaque cornea. Ophthalmic Surg Lasers Imaging 2012; 43:302-10.

- [32] De Smet MD, Carlborg EA. Managing severe endophthalmitis with the use of an endoscope. Retina 2005;25:976–80.
- [33] de Smet MD, Mura M. Minimally invasive surgery-endoscopic retinal detachment repair in patients with media opacities. Eye 2008;22:662–5.
- [34] Arroyo JG. The role of endoscopy in vitreoretinal surgery today. Retina Today 2013;54–6.
- [35] Chrapek O, Vecerova R, Koukalova D, et al. The in vitro antimicrobial activity of silicone oils used in ophthalmic surgery. Biomed Pap 2012;156:7–13.
- [36] Ornek N, Apan T, Ornek K, et al. Antimicrobial effectiveness of silicone oil, heavy silicone oil and perfluorodecaline against *Bacillus cereus*. Int Ophthalmol 2014;34:859–63.
- [37] Wong SC, Lee TC, Heier JS, et al. Endoscopic vitrectomy. Curr Opin Ophthalmol 2014;25:195–206.