



Iatrogenic Pleural Effusion Due to Extravasation of Parenteral Nutrition via an Epicutaneo Cava Catheter in Neonates: A Prospective Cohort Study

Xinying Yu¹, Xuejun Wang², Ling Fan², Na Cao¹, Fan Yang¹, Jiujun Li^{3*} and Hong Jiang^{1*}

¹ Department of Pediatrics, Shengjing Hospital of China Medical University, Shenyang, China, ² Department of Nursing, Shengjing Hospital of China Medical University, Shenyang, China, ³ Department of Pediatrics, Plateau Medical Research Center of China Medical University, Shengjing Hospital of China Medical University, Shenyang, China

OPEN ACCESS

Edited by:

Karel Allegaert, University Hospitals Leuven, Belgium

Reviewed by:

Mauro Pittiruti, Catholic University of the Sacred Heart, Italy Ming-Chou Chiang, Linkou Chang Gung Memorial Hospital, Taiwan

*Correspondence:

Jiujun Li lijj@sj-hospital.org Hong Jiang jiangh1102@163.com

Specialty section:

This article was submitted to Neonatology, a section of the journal Frontiers in Pediatrics

Received: 09 June 2020 Accepted: 03 September 2020 Published: 02 October 2020

Citation:

Yu X, Wang X, Fan L, Cao N, Yang F, Li J and Jiang H (2020) latrogenic Pleural Effusion Due to Extravasation of Parenteral Nutrition via an Epicutaneo Cava Catheter in Neonates: A Prospective Cohort Study. Front. Pediatr. 8:570978. doi: 10.3389/fped.2020.570978 **Background:** Although Epicutaneo cava catheters (ECCs) are being routinely used for intravenous access for long-term parenteral nutrition and prolonged medication administration in neonates, ECC use can be associated with rare but acute life-threatening events such as pleural effusion (PE). It is important to identify and maintain the ECC tip in a central location for preventing complications. Recently, intracavitary electrocardiogram (IC-ECG) has been developed for the real-time monitoring and verification of ECC tip position.

Objective: To investigate the causes and preventive measures of ECC-related PE in neonates.

Methods: This prospective cohort study was conducted between January 2013 and December 2017. We observed and analyzed the clinical characteristics and causes of ECC-related PE. From January to December 2017, all ECCs were guided by IC-ECG. The incidence of ECC-related PE and first-attempt success rates were analyzed before and after the introduction of IC-ECG. Additionally, the sensitivity and specificity of IC-ECG were evaluated.

Results: ECC-related PE was identified in 14 infants. Catheters were malpositioned in three cases; in the other 11 cases, catheters were located centrally on insertion but had migrated to non-central locations at the time of PE. After the introduction of IC-ECG, the incidence of PE was zero (P < 0.05). The incidence of ECC-related PE was lower when veins of the lower extremities were selected as the insertion site (P < 0.05). The first-attempt success rate was significantly higher in the group with IC-ECG-guided ECC placement than in the group without (P < 0.05). The sensitivity and specificity of IC-ECG were 97.9 and 84.6%, respectively.

Conclusion: ECC-related PE can be associated with either primary malposition or migration of the catheter tip. IC-ECG can help detect malposition and migration

1

of catheter tips and improve the first-attempt success rate. Choosing a lower extremity insertion site may help decrease the rate of ECC-related PE. In neonates, IC-ECG is a reliable positioning method for ECCs with superior sensitivity and specificity.

Keywords: neonate, Epicutaneo cava catheter, pleural effusion, parenteral nutrition, intracavitary electrocardiogram

INTRODUCTION

Epicutaneo cava catheters (ECCs) are essential in neonatal intensive care units (NICUs), especially for the delivery of parenteral nutrition (PN). Extravasation of PN into the pleural space can cause serious pleural effusion (PE). ECC-related PE can cause acute respiratory distress and may be life-threatening without timely diagnosis and adequate interventions (1–5). Early identification and correct treatment are necessary to improve the prognosis of this devastating complication.

Previous studies have identified non-central ECC tip position as the main reason for ECC-related PE in neonates (1-6), but reports from China are rare. It is well-known that the ECC tip position is dynamic with arm movements in neonates (7). Monitoring the migration and malposition of ECCs is especially important to prevent catheter complications. Sertic et al. showed that routine radiographs were helpful for early recognition and treatment (5). Blackwood et al. recommended a low threshold for chest X-rays in neonates with even mild respiratory symptoms and transfused PN via upper extremity ECCs (2). Bashir et al. found that a large proportion of ECC-related PE occurred at ≥ 1 week after insertion, and they concluded that serial followup X-rays beginning 1 week after insertion would help to detect and identify this potentially serious adverse event (1). Given the concerns regarding excessive radiation exposure in neonates, Pezzati et al. encouraged intracavitary electrocardiogram (IC-ECG) for ECC placement monitoring (8). Recently, IC-ECG has been widely used in ECC placement. However, there are no published studies which have observed and evaluated ECC-related PE before and after the introduction of IC-ECG in neonates.

With the aim of identifying a potential strategy for decreasing ECC-related PE, IC-ECG-guided ECC tip localization was adopted at our institution. We evaluated the incidence of PE due to the extravasation of PN via ECCs in neonates before and after the implementation of IC-ECG and summarized the characteristics and causes of ECC-related PE.

MATERIALS AND METHODS

Subjects

This prospective cohort study was conducted between January 2013 and December 2017 and included two observation periods, with data analysis completed in September 2019. In the first period (Non-IC-ECG-guided group), we prospectively observed and analyzed the clinical characteristics and causes of ECC-related PE in neonates who underwent treatment in the Level III NICU in Shengjing Hospital of China Medical University from January 2013 through December 2016 (**Figure 1**). Central

positioning was defined as an upper extremity ECC tip in the superior vena cava (SVC) at T5–T7 or a lower extremity ECC tip in the inferior vena cava (IVC) at T9–T10. All catheters (UNI-ECC [1.9F, single cavity, and polyurethane]; Haolang Technology [Foshan] Co., Ltd) were inserted at bedside by certified ECC nurses, according to the ECC insertion protocol, using direct vein visualization.

In the second period (IC-ECG-guided group), we prospectively observed and summarized the incidence of PE in neonates who received ECC lines from January to December 2017. All ECCs were guided by IC-ECG using a bedside monitor COMEN C100B (Shenzhen Comen Medical Instruments Co., Ltd, Shenzhen, China). In addition, we also analyzed the first-attempt success rate before and after the introduction of IC-ECG as well as the sensitivity and specificity of IC-ECG guidance for ECC placement in neonates. The definitions for central positioning were the same as those used in the first period.

The study was approved by the Ethics Committee of Shengjing Hospital of China Medical University (approval number: 2017PS092K). IC-ECG is a non-invasive examination technique that can be performed at bedside with an electrocardiogram monitor. This study did not require patients to undergo additional tests, had no effect on the routine diagnosis and treatment of patients, and fully protected the patients' privacy. Informed consent was not required for this study according to national legislation and institutional requirements.

ECC Placement and IC-ECG Guidelines

Traditional ECC operation steps included a measurement of the catheter length based on a surface landmark, sterilization, puncture, catheterization, fixation, and postprocedural chest Xray examination. In the IC-ECG group, prior to ECC insertion, patients were positioned in the supine position for a baseline surface lead-II ECG recording. When the catheter was advanced to the expected length, surface ECG was switched to intracavitary ECG (Figure 2) to detect dynamic changes in the P-wave with the bedside ECG monitor. The P-wave increased in magnitude as the catheter entered the SVC, reaching a maximal peak when the tip reached the correct placement at the cavo-atrial junction (CAJ; Figure 3). If the catheter was correctly placed in the IVC, the QRS waves increased in amplitude with the catheter approaching the heart (9) (Figure 4). Once correct placement was determined, the catheter was fastened, and a postprocedural chest X-ray was obtained to verify the ECC tip position as soon as possible.

In our study, most patients were preterm infants; thus, to limit X-ray exposure of neonates, in the first period of the study, we did not monitor the catheter tip locations by routine chest X-rays, but when patients developed even mild respiratory symptoms,

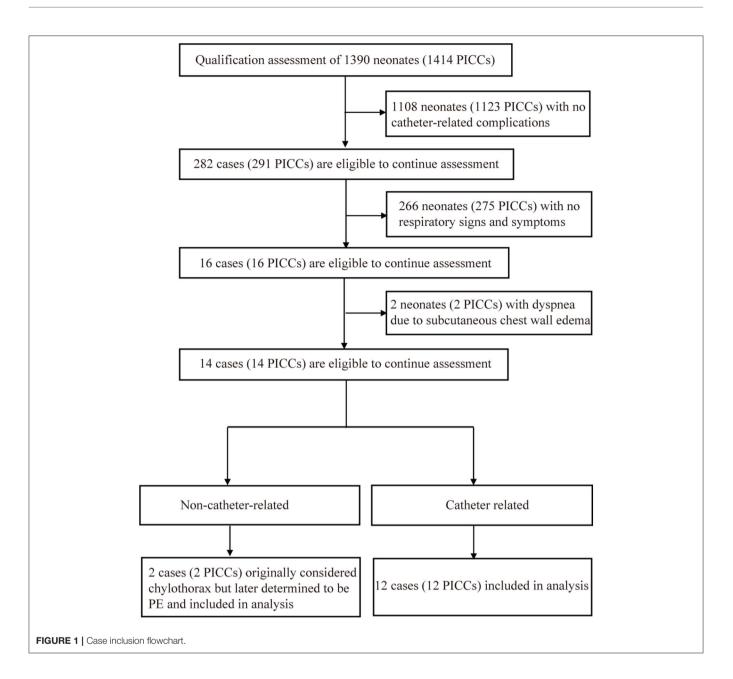

we immediately performed bedside chest X-rays. In the second period of the study, we implemented routine weekly IC-ECG to monitor the migration of ECCs. Once a non-central position was detected by IC-ECG, a chest X-ray was needed for verification, and we adopted a proactive approach to remove the catheter or correct its malposition rather than wait for the infants to develop ECC-related PE.

Statistical Analysis

Data analysis was performed with SPSS version 21.0 (IBM Corporation, Armonk, New York). Measurement data are expressed as means \pm standard deviations, whereas count data are described as percentages. Between-group comparisons were completed using two-sided *t*-tests and χ^2 tests for quantitative

and qualitative variables, respectively. A P < 0.05 was considered statistically significant.

RESULTS

During the first study period, 1,390 neonates received 1,414 ECCs, 395 of which were inserted via the lower extremities, accounting for a total of 23,203 catheter days. ECC-related PE was identified in 14 neonates (**Table 1**), with an incidence of 0.6 per 1,000 catheter days (1.0% of ECCs). PE samples from 10 neonates were sent for laboratory testing (**Table 2**). Catheter tips were in primary malposition in three cases. In the remaining 11 cases, catheter tips were centrally located at the time of insertion but had migrated to non-central positions at the time

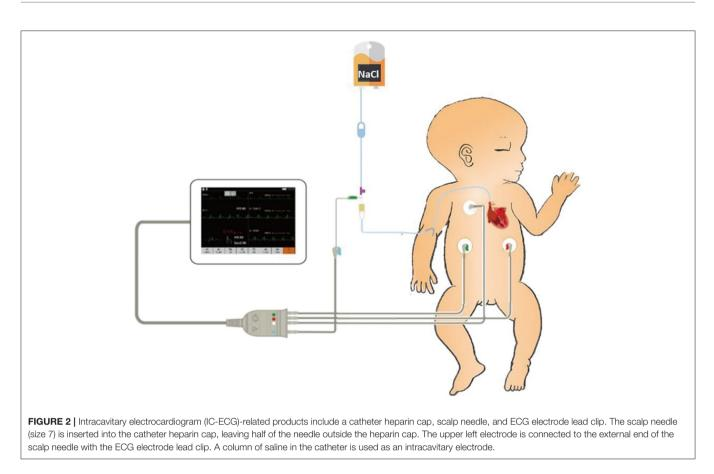

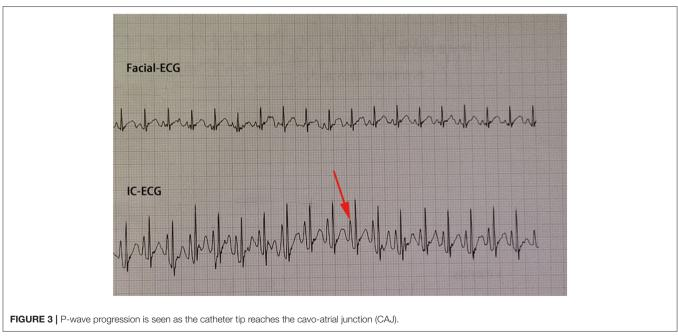

of PE detection. All 14 patients eventually recovered and were discharged. The first-attempt success rate was 85.0%.

In the second period of the study, IC-ECG was routinely used for ECC guidance in all 595 neonates. Demographic

characteristics between IC-ECG-guided group and Non-IC-ECG-guided group were not statistically significant (P > 0.05; **Table 3**). The incidence of ECC-related PE was zero (P < 0.05). The first-attempt success rate was 97.8%, significantly higher than

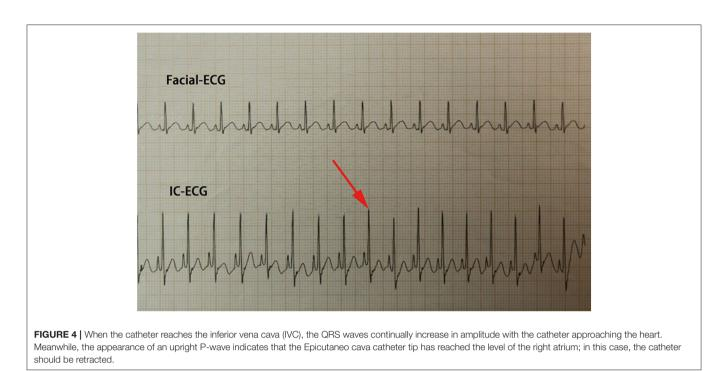

that in the first period (P < 0.05). The incidence of ECC-related PE was lower when veins of the lower extremities were selected as the insertion site (P < 0.05; **Table 4**). When chest X-ray was used as the standard method for determining ECC tip location, the sensitivity and specificity of IC-ECG were 97.9 and 84.6%, respectively, with a false negative rate of 2.1% and a false positive

rate of 15.4%. The crude agreement rate was 97.7% (Table 5).

DISCUSSION

As ECCs are more stable than short peripheral cannulae, they are increasingly being used in NICUs in China to reduce the risk of extravasation injury from hyperosmolar PN solutions and medications. However, they can occasionally cause deadly extravasations, such as PE (1, 5, 10). Placing the catheter tips as close to the right atrium as possible and ensuring that they remain there are very important, because the wall of the vena cava is much thicker there and will be less likely to erode, in addition, this position provides increased volume and turbulence to help dilute the hyperosmolar fluid, which seems to be a factor in ECCrelated PE (2). Failure to achieve or maintain optimal catheter tip placement may result in PE, which can result in death if it is associated with sudden clinical deterioration or if the cause of PE cannot be rapidly identified. In our cases, ECC-related PE was originally misdiagnosed as chylothorax in two patients (A, B). Both patients had recurrent PE due to PN infusion via ECCs, and chest tube insertions were needed until the ECCs were removed. The pleura is one of the most common sites of PN extravasation (1). The presence of high levels of glucose and low cell counts in the drained fluid suggests ECC-related PE (11, 12). An accurate diagnosis is the cornerstone of effective treatment planning and therapy.

To avoid catheter-related complications and achieve maximum benefits from ECCs, the catheter tip should be centrally located (6, 13). In our study, locations of an upper extremity ECC tip in the SVC at T5-T7 and a lower extremity ECC tip in the IVC at T9-T10 were defined as the central positions. Based on the findings of our serial cases and published reports, the root cause of ECC-related PE was non-central position of the catheter tip, including a primary or secondary malposition (tip migration). Only three cases (patients C, E, and N) involved primary malposition (Figures 5-7). In the remaining 11 cases, the catheters were centrally located at insertion, but at the time of PE, they had migrated to the subclavian vein (patients B, F, H, J, L, and M), brachiocephalic vein (patients A, G, I, and K), or upper SVC (patient D). More than half of the migrations (6/11) were to the subclavian vein. Jain et al. suggested that the use of ECCs with the tip in the subclavian vein should be discouraged in neonates because of the higher rate of infiltration (14). It is important to limit ECC movement after placement and to maintain its central tip position.

In reports of ECC-related PE, most catheters were inserted from an upper extremity vein (1–4, 6, 13, 15) but few were inserted from a lower extremity vein. Kua et al. reported a case of ECC-related PE, in which the catheter was inserted from a lower extremity vein and located in the right iliac vein before migration to one of the tributaries of the azygous vein (12). The azygous vein is a low-flow system, that is at an increased risk of erosion, especially when hyperosmolar fluid is administered, such as in PN. This leads to hyperosmotic endothelial damage and increased vascular permeability, which may result in ECC-related TABLE 1 | Characteristics of neonates in the NICU who developed ECC-related PE.

Characteristics		Patient												
	А	В	С	D	Е	F	G	н	I	J	К	L	М	Ν
Sex	Male	Male	Male	Male	Female	Male	Male	Male	Female	Male	Male	Male	Male	Male
Delivery Mode	CS	ND	ND	ND	CS	CS	ND	CS	CS	ND	ND	CS	ND	CS
GA, weeks	33+6/7	25+6/7	36+2/7	28	30+5/7	29+5/7	29+6/7	31+1/7	32	28+6/7	28+6/7	27+3/7	27	28
BW, g	1,620	818	2,700	1,098	1,560	963	1,211	1,333	1,405	987	1,166	900	1,143	1,189
Age at ECC insertion, days	2	3	2	2	10	3	1	2	1	2	2	5	2	4
Site of insertion	Upper limb	Upper limb	Scalp	Upper limb	EJV	Upper limb	Scalp	Upper limb	Upper limb	Upper limb	Upper limb	Upper limb	Upper limb	Lower limb
Location of the ECC tip at PE	T3	T2–T3	T1	T4	T10	T1	Τ4	T2-T3	T3–T4	T2-T3	T3	T1-T2	T2-T3	T10
Interval between ECC insertion and PE, days	3	37	11	8	1	16	28	5	4	14	8	2	18	7
Presenting symptoms and therapy	Apnea, ARD, NV	Apnea, ARD, NV	IVS	Apnea IOR, NV	Apnea, IOR	Apnea, ARD, NV	Apnea, ARD, NV	Apnea, ARD, NV	IOR, ARD, NV	' Apnea, ARD, NV	Apnea, ARD, NV	IVS	Tachypnea ARD, NV	IVS
PE interventions	TOP, CTI	TOP, CTI	TOP, T	TOP, T	Withdraw ECC 2 cm	TOP, T	TOP, T	TOP, T	TOP, T	TOP, T	TOP, T	Withdraw ECC 2.5 cm, T	TOP, T	TOP
Days to effusion disappearance	9	10	3	1	1	1	3	1	1	1	1	1	2	1

ARD, acute respiratory distress; BW, birth weight; CS, cesarean section; CTI, chest tube insertion; ECC, Epicutaneo cava catheters; EJV, external jugular vein; GA, gestational age; IVS, increasing ventilator settings; IOR, increased oxygen requirement; ND, natural delivery; NV, needing ventilation; PE, pleural effusion; TOP, taking out ECC; T, thoracentesis.

6

TABLE 2 | Details of pleural effusion in patients who underwent laboratory testing.

Pleural effusion	Patient									
	Α	В	С	D	F	G	н	I	к	L
Location	Bilateral	Bilateral	Bilateral	Bilateral	Right	Right	Bilateral	Bilateral	Bilateral	Right
Depth, cm	Right: 3.5; Left: 2.5	Right: 3.2; Left: 0.7	Right: 3.1; Left: 3.2	Right: 2.6; Left: 0.8	2.7	3.6	Right, 2.1; Left, 0.6	Right, 3.2; Left, 1.7	Right, 2.3; Left, 2.4	1.8
Color	Milky yellow	Milky white	Milky white	Milky white	Milky yellow	Milky white	Milky white	Milky yellow	Milky white	Milky white
Total protein, g/L	28.1	49.0	126.4	54.7	28.9	37.9	48.9	46.7	-	29.1
Glucose, mmol/L	49.1	38.6	7.1	13.9	29.3	43.3	4.6	7.0	-	25.4
White blood cell count, / μ L	50	374	100	65	8	175	157	204	175	104
Lymphocyte percentage, %	30	22	54	66	28	53	36	53	5	40

TABLE 3 | Comparison of baseline demographics between the two groups.

	IC-ECG-guided $n = 595$	Non-IC-ECG-guided $N = 1,390$	t/X ²	Р
Sex, n (%)			3.299	0.069
Male	254 (42.7)	735 (52.9)		
Female	341 (57.3)	655 (47.1)		
Gestational age, weeks	30.94 ± 2.71	30.97 ± 2.80	0.285	0.776
Birth weight, g	1358.81 ± 581.76	1375.42 ± 632.38	0.549	0.583
Primary diagnosis on admission, n (%)			3.297	0.192
Prematurity <37 weeks, n (%)	539 (90.6)	1220 (87.8)		
Medical	18 (3.0)	53 (3.8)		
Surgical	38 (6.4)	117 (8.4)		

IC-ECG, intracavitary electrocardiogram.

PE (15). Based on this, we speculated that patient N's catheter had initially been located in one of the tributaries of the azygous vein rather than in the IVC, which was indistinguishable on plain X-ray. In summary, a non-central tip position was more likely to result in complications and non-selective ECC removal (6, 13).

Limb movement, neck position, forceful flushing, and neonatal growth during insertion and the dwell period may change the tip position of a peripherally inserted central catheter (PICC) line (3, 5). Despite best efforts, catheter tips may not start or stay in a central location. It is crucial to monitor the position of the ECC tip with a safe, accurate, easy, and inexpensive method, such as IC-ECG or echocardiography, to avoid malpositioning. In this study, most patients were preterm infants; thus, serial chest X-rays were not recommended to limit the X-ray exposure of neonates (8). Recently, IC-ECG-guided tip positioning has been widely used for real-time monitoring and verification of ECC tip placement via the upper extremities (9, 16-26), but there are only a few published studies on IC-ECG with ECCs inserted from the lower extremities in neonates (9). The latest multicenter study and meta-analysis both showed that IC-ECG had a more favorable positioning accuracy than the traditional X-ray method for PICC placement in adult patients (27, 28). Weber et al. also reported that IC-ECG could be used to confirm proper PICC tip repositioning, thereby reducing the need for serial radiographs (29). Repeated post-procedural monitoring of tip position by radiology is unsafe and expensive, while repeated post-procedural monitoring of tip position by IC-ECG is safe but less accurate than echocardiography. Some previous studies have regarded real-time ultrasound as the most accurate method (30, 31), but ultrasound equipment is not as widely used as bedside ECG monitor; furthermore, there is no bedside echocardiogram available in our NICU. Additionally, the use of ultrasound for tip location requires training. IC-ECG is easier in terms of operation and interpretation as it can usually be performed by a certified ECC nurse alone; thus, it is more commonly used in clinical settings in China.

After the application of IC-ECG-guided ECC tip localization, the incidence of PE decreased from 1.0 to 0% (P < 0.05). The first-attempt success rates before and after IC-ECG were 85.0 and 97.8%, respectively (P < 0.05). IC-ECG can help to improve the first-attempt success rate, avoid repeated adjustment, and save time. IC-ECG had a high sensitivity and specificity (97.9 and 84.6%, respectively), and was helpful in clinical practice. Overall, IC-ECG is a safe, accurate, efficient, cost-effective, easy to use, and replicable way of correctly confirming ECC tip position (19, 20, 25, 26). There was a significant difference in the catheterization site before and after implementation of IC-ECG (P < 0.05). After the implementation of IC-ECG, lower extremity insertion sites were more frequently chosen, which may have contributed to the decreased PE rate (1, 5, 6, 12). This shift occurred due to changes in cognition and experience. In the initial training, staff were advised that the upper extremity veins were preferred for TABLE 4 | Comparison of the insertion site, first-attempt success rate, and rate of PE between the groups.

	IC-ECG-guided n	Non-IC-ECG-guided	t/X ²	P
	= 595	n = 1,414	•	
Site: lower limb, n (%)	346 (58.2)	395 (27.9)	164.245	0.000
First-attempt success rate, n (%)	582 (97.8)	1202 (85.0)	69.077	0.000
Rate of PE, n (%)	O (O)	14 (1.0)	5.932	0.015
Age at ECC insertion, days	6.56 ± 12.45	6.04 ± 11.59	-0.898	0.369
ECC dwell time, days	16.73 ± 6.50	16.41 ± 6.88	-0.973	0.331

ECC, Epicutaneo cava catheters; IC-ECG, intracavitary electrocardiogram; PE, pleural effusion.

TABLE 5 The sensitivity and specificity of intracavitary electrocardiogram	TABLE 5 The sensitivity a	nd specificity of intracavitar	y electrocardiogram.
--	-----------------------------	--------------------------------	----------------------

IC-ECG	Chest	Sum	
	+ n (%)	– n (%)	
+	570 (95.8)	2 (0.3)	572 (96.1)
-	12 (2.0)	11 (1.9)	23 (3.9)
Sum	582 (97.8)	13 (2.2)	595 (100)

(+) indicates the detection of correct positioning and (-) indicates the detection of incorrect positioning.

IC-ECG, intracavitary electrocardiogram.

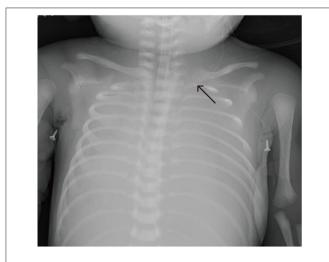

FIGURE 5 Patient C was transferred from a local hospital because of acute respiratory distress. Continuous parenteral nutrition infusion via a non-central Epicutaneo cava catheter (ECC) resulted in PE, with the chest X-ray showing bilateral "white lung".

ECC insertion while the lower extremity veins should be avoided as much as possible. However, in long-term clinical practice, certified ECC nurses gradually found that ECC placement was smoother when done through the lower extremity veins, with a lower incidence of ECC-related PE.

In this study, all catheters were made of polyurethane. Yu et al. reported that polyurethane catheters were stiffer and less flexible, and thus could more easily damage the vascular wall when placed in the upper extremity veins due to the curve of the aortic arch;

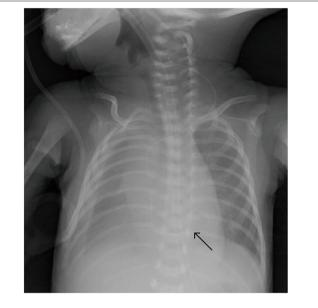

FIGURE 6 | Patient E underwent uneventful Epicutaneo cava catheter (ECC) insertion, but several hours after ECC infusion, the routine postoperative chest X-ray showed that the tip was too deep.

therefore, they recommended choosing lower extremity veins (e.g., the saphenous approach) to avoid the aortic curve (12). Srinivasan et al. reported that upper limb ECCs had the highest rate of migration 24 h post-insertion compared to lower limb ECCs which showed no migration (32). When feasible, the use of a lower extremity site could help avoid ECC-related PE (2). The IVC is straighter, less branched, and has fewer influencing variables, and the accuracy of IC-ECG guidance is higher in the lower extremities than in the upper extremities (26). However, more large-scale, prospective, randomized studies are required to evaluate the incidence of PE in neonates with upper vs. lower extremity insertion sites.

LIMITATION

There are some limitations in our study. Firstly, we used radiology as the standard method for assessing the ECC tip position. It would have been more appropriate to compare IC-ECG to echocardiography. Secondly, the choice of ECC site was

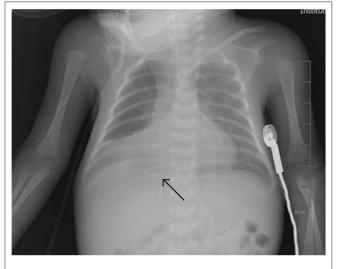

FIGURE 7 | In patient N, the catheter was inserted in the great saphenous vein, and chest X-ray shows that it had reflexed. After correction, it was located at T10, and X-ray revealed pleural effusion (PE) 7 days later.

not random, especially in the second period of the study, when lower limbs were more frequently chosen as the insertion sites. Thirdly, this was not a concurrent controlled trial but a longer historical controlled study, and the evaluation periods were not equal (4 years vs. 1 year). Finally, this study was a single center study with a relatively small sample size, and further multicenter and large-scale studies are needed.

CONCLUSION

High-osmolarity PN administered via ECC can cause PE. ECCrelated PE is a rare but devastating complication that can occur at any time after insertion due to primary malpositioning or migration of a central catheter tip to a non-central location; furthermore, ECC-related PE should be differentiated from chylothorax. It is crucial to monitor ECC tip position in the

REFERENCES

- Bashir RA, Callejas AM, Osiovich HC, Ting JY. Percutaneously inserted central catheter-related pleural effusion in a level III neonatal intensive care unit: a 5-year review (2008-2012). J Parenter Enteral Nutr. (2017) 41:1234– 9. doi: 10.1177/0148607116644714
- Blackwood BP, Farrow KN, Kim S, Hunter CJ. Peripherally inserted central catheters complicated by vascular erosion in neonates. *J Parenter Enteral Nutr.* (2016) 40:8905. doi: 10.1177/0148607115574000
- Kumar J, KC, Mukhopadhyay K, Ray S. A misplaced peripherally inserted central catheter presenting as contralateral pleural effusion. *BMJ Case Rep.* (2018) 2018:bcr2018224471. doi: 10.1136/bcr-2018-224471
- Sancak S, Tuten A, Yildirim TG, Karatekin G. Massive pleural effusion on the contralateral side of a venous peripherally inserted central catheter. *J Clin Ultrasound.* (2018) 46:140–4. doi: 10.1002/jcu.22493
- Sertic AJ, Connolly BL, Temple MJ, Parra DA, Amaral JG, Lee KS. Perforations associated with peripherally inserted central catheters in a neonatal population. *Pediatr Radiol.* (2018) 48:109–19. doi: 10.1007/s00247-017-3983-x

dwell period. Based on our case series, IC-ECG-guided ECC tip localization should be considered to detect the malposition and migration of catheter tips. In addition, choosing lower limb veins as the insertion site may help decrease the incidence of ECC-related PE.

DATA AVAILABILITY STATEMENT

All datasets presented in this study are included in the article/supplementary material.

ETHICS STATEMENT

The studies involving human participants were reviewed and approved by Ethics Committee of Shengjing Hospital of China Medical University. Written informed consent for participation was not provided by the participants' legal guardians/next of kin because: IC-ECG is a non-invasive examination technique that can be performed at the bedside with an electrocardiogram monitor. The study did not require patients to undergo additional tests, had no effect on routine diagnosis and treatment of patients, and fully protected patients' privacy. Informed consent was not required for this study according to national legislation and institutional requirements.

AUTHOR CONTRIBUTIONS

XY and HJ were responsible for study conception and the design of the project. XY obtained funding and drafted the manuscript. XW, LF, NC, and FY performed acquisition of data, statistical analysis, and interpretation of data. HJ supervised the project. JL revised the manuscript. All authors reviewed and approved the final manuscript.

FUNDING

This study was supported by Research Project of Shengjing Hospital of China Medical University (M0001).

- Wrightson DD. Peripherally inserted central catheter complications in neonates with upper versus lower extremity insertion sites. Adv Neonatal Care. (2013) 13:198–204. doi: 10.1097/ANC.0b013e31827e1d01
- Nadroo AM, Glass RB, Lin J, Green RS, Holzman IR. Changes in upper extremity position cause migration of peripherally inserted central catheters in neonates. *Pediatrics*. (2002) 110:131–6. doi: 10.1542/peds.110.1.131
- Pezzati M, Filippi L, Chiti G, Dani C, Rossi S, Bertini G, et al. Central venous catheters and cardiac tamponadein preterm infants. *Intensive Care Med.* (2004) 30:2253–6. doi: 10.1007/s00134-004-2472-5
- Zhou LJ, Xua HZ, Xu MF, Hu Y, Lou XF. An accuracy study of the intracavitary electrocardiogram (IC-ECG) guided peripherally inserted central catheter tip placement among neonates. *Open Med.* (2017) 12:125– 30. doi: 10.1515/med-2017-0019
- Currarino G. Migration of jugular or subclavian venous catheters into inferior tributaries of the brachiocephalic veins or into the azygos vein, with possible complications. *Pediatr Radiol.* (1996) 26:439–49. doi: 10.1007/BF01377198
- 11. Johnson TJ, Jamous FG, Kooistra A, Zawada ET. Iatrogenic chylothorax due to pleural cavity extravasation of total parenteral nutrition in two adults

receiving nutrition through a peripherallyinserted catheter. *Hosp Pract.* (2010) 38:50–2. doi: 10.3810/hp.2010.02.278

- Kua KL, Whitehurst RM Jr, Alrifai W, Standley TB, Zayek MM. Pleural effusion as a complication of a remotely placed catheter in a preterm infant. J Perinatol. (2013) 33:982–4. doi: 10.1038/jp.2013.76
- Yu XH, Yue SJ, Wang MJ, Cao CD, Liao ZC, Ding Y, et al. Risk factors related to peripherally inserted central venous catheter nonselective removal in neonates. *Biomed Res Int.* (2018) 2018:3769376. doi: 10.1155/2018/3769376
- Jain A, Deshpande P, Shah P. Peripherally inserted central catheter tip position and risk of associated complications in neonates. J Perinatol. (2013) 33:307– 12. doi: 10.1038/jp.2012.112
- Alhatem A, Estrella Y, Jones A, Algarrahi K, Fofah O, Heller DS. Percutaneous route of life: chylothorax or total parenteral nutrition-related bilateral pleural effusion in a neonate? *Fetal and Pediatr Pathol.* (2020). doi: 10.1080/15513815.2020.1716897. [Epub ahead of print].
- Baldinelli F, Capozzoli G, Pedrazzoli R, Marzano N. Evaluation of the correct position of peripherally inserted central catheters: anatomical landmark vs. electrocardiographic technique. J Vasc Access. (2015) 16:394– 8. doi: 10.5301/jva.5000431
- 17. Gao Y, Liu Y, Zhang H, Fang F, Song L. The safety and accuracy of ECG-guided ECC tip position verification applied in patients with atrial fibrillation. *Ther Clin Risk Manag.* (2018) 14:1075–81. doi: 10.2147/TCRM.S156468
- Li AM, JiaoJG, Zhang Y, Tian L, Miao JH, Hao XL, et al. A randomized controlled study of bedside electrocardiograph-guided tip location technique &the traditional chest radiography tip location technique for peripherally inserted central venous catheter in cancer patients. *Indian J Med Res.* (2018) 147:477–83. doi: 10.4103/ijmr.IJMR_1120_16
- Li WF, Xu RC, Fan D. Clinical application of electrocardiogram-guided tip positioning in peripheral inserted central catheters placement. J Cancer Res Ther. (2018) 14:887–91. doi: 10.4103/jcrt.JCRT_46_18
- Ling QY, Chen H, Tang M, Qu Y, Tang BZ. Accuracy and safety study of intracavitary electrocardiographic guidance for peripherally inserted central catheter placement in neonates. *J Perinat Neonatal Nurs*. (2019) 33:89– 95. doi: 10.1097/JPN.00000000000389
- Oliver G, Jones M. ECG-based ECC tip verification system: an evaluation 5 years on. Br J Nurs. (2016) 25:S4–10. doi: 10.12968/bjon.2016. 25.19.S4
- 22. Rosche N, Stehr W. Evaluation of a magnetic tracking and electrocardiogram-based tip confirmation system for peripherally inserted central catheters in pediatric patients. *J Infus Nurs.* (2018) 41:301–8. doi: 10.1097/NAN.0000000000293
- Rossetti F, Pittiruti M, Lamperti M, Graziano U, Celentano D, Capozzoli G. The intracavitary ECG method for positioning the tip of central venous access devices in pediatric patients: results of an Italian multicenter study. J Vasc Access. (2015) 16:137–43. doi: 10.5301/jva.5000281
- 24. Wang GR, Guo L, Jiang B, Huang M, Zhang J, Qin Y. Factors influencing intracavitary electrocardiographic p-wave changes

during central venous catheter placement. *PLoS ONE.* (2015) 10:e0124846. doi: 10.1371/journal.pone.0124846

- 25. Yuan L, Li RM, Meng AF, Feng YL, Wu XC, Yang YQ, et al. Superior success rate of intracavitary electrocardiogram guidance for peripherally inserted central catheter placement in patients with cancer: a randomized open-label controlled multicenter study. *PLoS ONE.* (2017) 12:e0171630. doi: 10.1371/journal.pone.0171630
- Zhou LJ, Xu HZ, Liang JF, Xu MF, Yu J. Effectiveness of intracavitary electrocardiogram guidance in peripherally inserted central catheter tip placement in neonates. *J Perinat Neonatal Nurs.* (2017) 31:326–31. doi: 10.1097/JPN.000000000000264
- Liu G, Hou WB, Zhou C, Yin YX, LU ST, Duan CH et al. Meta-analysis of intracavitary electrocardiogram guidance for peripherally inserted central catheter placement. J Vasc Access. (2019) 20:577–82. doi: 10.1177/1129729819826028
- Yin YX, Gao W, Li XY, Lu W, Deng QH, Zhao CY, et al. Insertion of peripherally inserted central catheters with intracavitary electrocardiogram guidance: a randomized multicenter study in China. J Vasc Access. (2019) 20:524–9. doi: 10.1177/1129729818819732
- 29. Weber MD, Himebauch AS, Conlon T. Repositioning of malpositioned peripherally inserted central catheter lines with the use of intracavitary electrocardiogram: a pediatric case series. *J Vasc Access.* (2019) 21:259–64. doi: 10.1177/1129729819865812
- KatheriaAC, Fleming SE, Kim JH. A randomized controlled trial of ultrasound-guided peripherally inserted central catheters compared with standard radiograph in neonates. *J Perinatol.* (2013) 33:791–4. doi: 10.1038/jp.2013.58
- Telang N, Sharma D, Pratap OT, Kandraju H, Murki S. Use of real-time ultrasound for locating tip position in neonates undergoing peripherally inserted central catheter insertion: a pilot study. *Indian J Med Res.* (2017) 145:373–6. doi: 10.4103/ijmr.IJMR_1542_14
- 32. Srinivasan HB, Tjin-A-Tam A, Galang R, Hecht A, Srinivasan G. Migration patterns of peripherally inserted central venous catheters at 24hours postinsertion in neonates. *Am J Perinatol.* (2013) 30:871– 4. doi: 10.1055/s-0033-1333672

Conflict of Interest: The authors declare that the research was conducted in the absence of any commercial or financial relationships that could be construed as a potential conflict of interest.

Copyright © 2020 Yu, Wang, Fan, Cao, Yang, Li and Jiang. This is an open-access article distributed under the terms of the Creative Commons Attribution License (CC BY). The use, distribution or reproduction in other forums is permitted, provided the original author(s) and the copyright owner(s) are credited and that the original publication in this journal is cited, in accordance with accepted academic practice. No use, distribution or reproduction is permitted which does not comply with these terms.