# A 12 year old boy with recurrent episodes of pneumonia: triple A syndrome

Baran Parhizkar<sup>1</sup>, Nakisa Maghsoodi<sup>1</sup>, Mojgan Forootan<sup>1</sup>, AmirHosein Entezari<sup>2</sup>

<sup>1</sup> Research Institute for Gastroenterology and Liver Diseases, Shahid Beheshti University of Medical Sciences, Tehran, Iran <sup>2</sup> Department of Gastroenterology, Rasool Akram Hospital, Tehran, Iran

#### ABSTRACT

Triple A syndrome (Allgrove syndrome) is a rare inherited autosomal recessive disease with a typical triad including adrenocorticotrophic-hormone-resistant glucocorticoid insufficiency, reduced or absent tearing (alacrima) and achalasia and a wide range of symptoms can be detected due to multi organ involvement. This report describes the case of a Triple Asyndrome, a12 year-old boy with a history of recurrent episodes of pneumonia and growth retardation due to failure to timely diagnosis of his problem.

Keywords: Allgrove syndrome, AAA-gene, Achalasia, Alacrima, Adrenal insufficiency.

(Please cite as: Parhizkar B, Maghsoodi N, Forootan M, Entezari AH. A 12 year old boy with recurrent episodes of pneumonia: triple A syndrome. Gastroenterol Hepatol Bed Bench 2012;5(2):112-115).

### Introduction

Triple A syndrome is a very rare inherited autosomal recessive disease with a typical triad including adrenal insufficiency, reduced or absent tearing (alacrima) and achalasia (1). Patients suffer from a wide range of clinical manifestations due to multi organ involvement (2-4). Prominent manifestations can vary in different cases e.g., ophthalmic features reported by Brian P Brooks et al. (5), and neurological abnormalities which were well described by Etemadyfar Μ and Khodabandehlou R (6).

Some cases of patients with Triple A syndrome have been reported in Iran (6-10) Because of the rarity and life-threatening complication of this syndrome we describe the case of a 12 year-old Iranian boy with Triple A delay in diagnosis and led to severe complications.

#### **Case Presentation**

The patient is a 12-year-old boy admitted at internal medicine wards of our hospital for evaluation of recurrent episodes of pneumonia. He had a history of several admissions at other hospitals and recurrent episodes of aspiration pneumonia were documented for him (Figures 1 and 2). His parents were cousins and he has one healthy sibling. He was born by natural vaginal delivery after a full-term pregnancy and his birth weight was 2750 g. He was not able to produce tears since his infancy. Since he was 4-year-old, he had a history of halitosis and vomiting contained retained food materials. It was noticed that he had difficulty swallowing. He subsequently developed recurrent episodes of pneumonia

*Received:* 29 January 2012 *Accepted:* 29 February 2012 **Reprint or Correspondence**: Baran Parhizkar, MD. Research Institute for Gastroenterology and Liver Diseases, Shahid Beheshti University of Medical Sciences, Iran **E-mail**: baran\_parhizkar@yahoo.com

episodes started and he had some evidence of growth retardation.

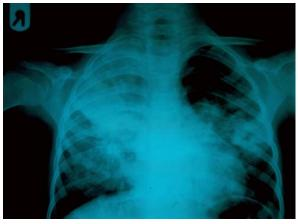

Figure 1. Bilateral alveolar pattern in lung fields

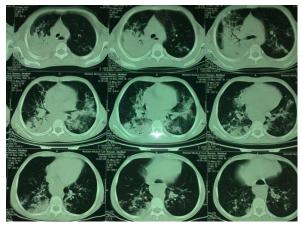

**Figure 2.** Chest CT scan showed bilateral infiltration with air bronchogram

At the age of eight, a barium swallow test was performed for evaluation of dysphagia. It showed dilated esophagus with distal narrowing that was typical for achalasia (Figure 3). Following his diagnosis of achalsia underwent esophagocardiomyotomy surgery. He was symptom free for about two years, but later dysphagia started again and he experienced some episodes of pneumonia.

He was referred to us and admitted for further evaluations at the age of 12 years. His weight was 34 kg and his height was 104 cm on admission. His Blood pressure was 80/60 on his left arm and 85/60 mmHg in on his right arm.

We performed an esophageal Esophagogastroduodenoscopy (EGD), a barium swallow study and a high resolution esophageal manometry for evaluating the esophagus. EGD showed a dilated esophagus with lots of retained food and scope was passed with force via lower esophageal sphincter (LES). Barium swallow showed a dilated esophagus with distal narrowing and barium stasis (Figure 4). High resolution manometry showed normal LES resting pressure (23 mmHg) with incomplete relaxation (23%), prolonged IRP (integrated relaxation pressure) (18 mmHg) and raised intrabolus pressure in free drinking maneuver (figure 4). These studies displayed ineffective response to previous treatment for ashalasia in our patient.

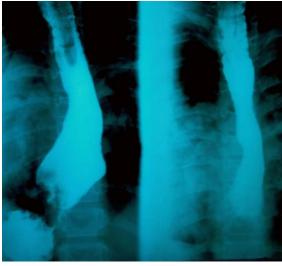

**Figure 3.** First barium swallow at the age of 8 showed dilated esophagus with distal narrowing.

He was noticed to have slight nail plate pigmentation. Therefore we evaluate the pituitaryadrenal axis function. At 8 AM, his baseline serum cortisol was 6  $\mu$ g/dl (NL: 10-20 ( $\mu$ g/dl) and base line serum ACTH level (8 A.M.) was 126 pg/ml) (NL:10-60 pg/ml). ACTH stimulation test using 250 micrograms cortrosyn was performed for him. Cortisol level one hour later was measured. It was low (12  $\mu$ g/dl) (NI $\geq$ 18  $\mu$ g/dl or elevation more than 7-10  $\mu$ g/dl to base line cortisol. So, adrenal insufficiency was established for him. Interestingly, except short stature, light hyper pigmentation in bed nails and easy fatigability, there was no other clinical indicator of adrenal insufficiency in this patient such as hypoglycemic shock, hypotension or seizure.

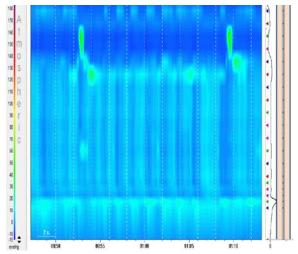

**Figure 4.** Manometrical study (HRM) four years after previous ineffective myotomy.

Definitive diagnosis of alacrima established with Schirmer's test. The result was positive and wetting was 3 mm in right eye and 2.5 mm in left eye during 5 minutes (NL > 5 mm wetting in 5 minutes).

According to achalasia, alacrima, and adrenal insufficiency, diagnosis of triple A syndrome was recognized for him and he received proper treatment for adrenal insufficiency. Also he went through cardiomyotomy and fundoplication for esophageal achalasia.

## Discussion

The most important clue for diagnosis of Triple A syndrome, is clinical suspicion of Allgrove (Triple A) syndrome should be considered in any child with achalasia. Delay in diagnosis and treatment of this syndrome can lead to severe

problems while proper and early intervention can prevent these undesirable consequences.

In our case because of the low socioeconomic status of the family, despite the early onset of symptoms in his early childhood, this patient was only brought to hospital when he was 8 years old. Delays in diagnosis led to severe complications.

Unfortunately the first esophageal myotomy was performed for him without any manometric assessment, and it led to ineffective response to treatment and worsening of his condition. In spite of the recurrent episodes of aspiration pneumonia after the surgery, reevaluation was only performed after a significant delay. It is advisable to consider Allgrove syndrome in all children with possible achalasia and to perform a manometric study before esophago-cardiomyotomy.

# Acknowledgments

We would like to thank the parents of the patient for the permission for publication of this article

#### **References**=

1. Allgrove J, Clayden GS, Grant DB, et al. Familial glucocorticoid deficiency with achalasia of the cardia and deficient tear production. Lancet 1978; 1: 1284–86.

2. Stratakis CA, Lin JP, Pras E, Rennert OM, Bourdony CJ, Chan WY. Segregation of Allgrove (triple-A) syndrome in Puerto Rican kindreds with chromosome 12 (12q13) polymorphic markers. Proc Assoc Am Physicians 1997; 109: 478 – 82.

3. Hübschmann K. Achalasia, alacrimia and cortisol deficiency—Allgrove syndrome. Klin Padiatr 1995; 207: 126–29.

4. Clark AJL, Weber A. Adrenocorticotropin insensitivity syndromes. Endocr Rev 1998; 19: 828–43.

5. Brooks BP, Kleta R, Caruso RC, Stuart C, Ludlow J, Stratakis CA. Triple-A syndrome with prominent ophthalmic features and a novel mutation in the AAAS gene: a case report. BMC Ophthalmol 2004; 4:7.

6. Etemadi Far M, Khodabandeh Lou R. Neurological manifestations of Allgrove syndrome. Arch Iranian Med 2004; 7: 225–27.

7. Khodadad A, Najafi-Sani M, Famouri F, Modaresi V. Triple-A syndrome (Allgrove syndrome) in Iranian children: report of 4 cases. Govaresh 2010; 15: 77-80. [In Persian]

8. Razavi R, Taghdiri M, Eghbalian F, Bazzazi N. Premature loss of permanent teeth in Allgrove (4A) syndrome in two related families. Iran J Pediatr 2010; 20: 101-106.

9. Hasanzadeh A, Mikaeli J, Elahi E, Mehrabi N, Etemadi A, Malekzadeh R. Demographic, clinical features and treatment outcomes in 700 achalasia

patients in Iran. Middle East Journal of Digestive Diseases 2010; 2: 91-95.

10. Yassaee VR, Soltani Z, Ardakani BM. Mutation spectra of the AAAS gene in Iranian families with Allgrove Syndrome. Arch Med Res 2011; 42: 163-68.

11. Haghighi AB, Houlden H, Lankarani KB, Taghavi A, Masnadi K, Ashraf AR, et al. A novel DNA sequence variation in the first genetically confirmed Allgrove syndrome in Iran. J Clin Neuromuscul Dis 2006; 7: 123-27.