



# Retroperitoneal Lymphatic Malformations as First Presentation of Lymphangi leiomyomatosis

CHRISTINE LENFANT 

CRISTINA ANCA DRAGEAN

*\*Author affiliations can be found in the back matter of this article*

IMAGES IN CLINICAL  
RADIOLOGY

]u[ubiquity press

## ABSTRACT

**Teaching Point:** This case highlights the extrapulmonary lymphatic abnormalities that may be associated with pulmonary lymphangi leiomyomatosis.

CORRESPONDING AUTHOR:

**Christine Lenfant**

Cliniques universitaires Saint-Luc, BE

[christine.lenfant@student.uclouvain.be](mailto:christine.lenfant@student.uclouvain.be)

KEYWORDS:

lymphangi leiomyomatosis; retroperitoneum; cystic abdominal mass; lymphatic malformation; mediastinum

TO CITE THIS ARTICLE:

Lenfant C, Dragean CA. Retroperitoneal Lymphatic Malformations as First Presentation of Lymphangi leiomyomatosis. *Journal of the Belgian Society of Radiology*. 2021; 105(1): 32, 1–4. DOI: <https://doi.org/10.5334/jbsr.2468>

### CASE STUDY

A 37-year-old woman consulted in our hospital for an increase in the size of her left thigh and abdominal discomfort. Ultrasound excluded venous thrombosis the lower limb.

Contrast-enhanced body computed tomography (CT) was performed to exclude obstruction on the venous return. It showed two large retroperitoneal well-defined multi-locular cystic masses with homogeneous fluid content and enhancement of the cyst walls and septa (*Figure 1*), suggestive of lymphatic malformations.

The proximal mass surrounded the aorta and the inferior vena cava, spreading along the common iliac axes (*Figure 1A, B*, arrows). The left extraperitoneal pelvic mass (*Figure 1C*, arrows) pressed against the bladder and extended in the inguinal canal, likely causing the left thigh enlargement.

There was a similar low-attenuating mass in the posterior mediastinum (*Figure 2A, B*, arrows) and thin-walled cysts of uniform distribution and variable sizes in both lungs (*Figure 2C*, arrows) compatible with pulmonary lymphangioleiomyomatosis (LAM).

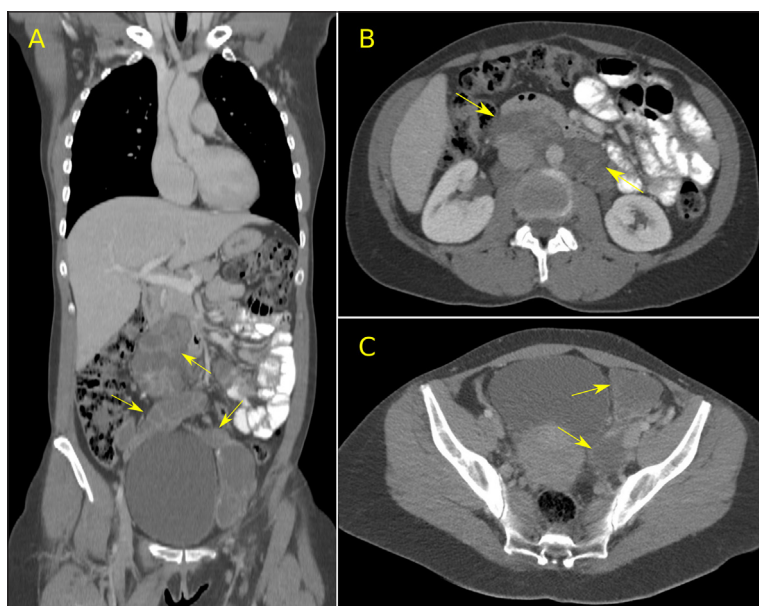

Figure 1.

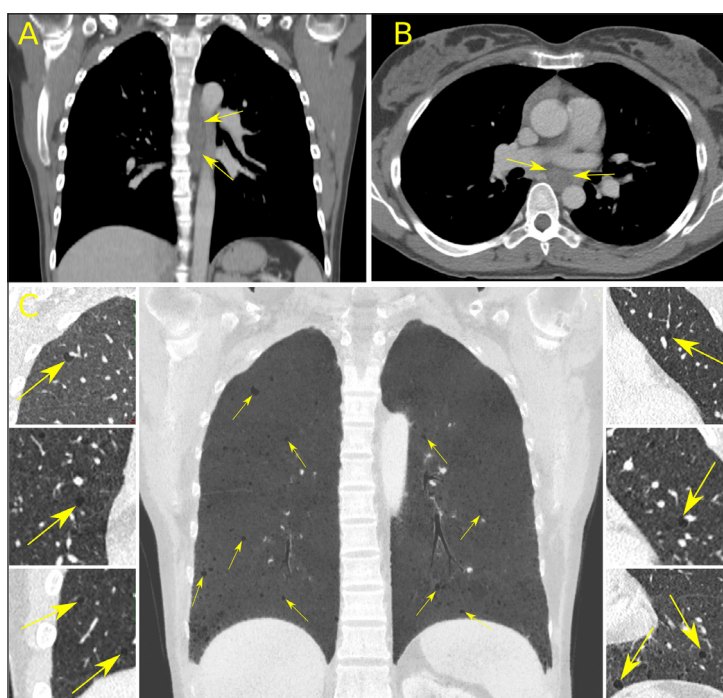

Figure 2.



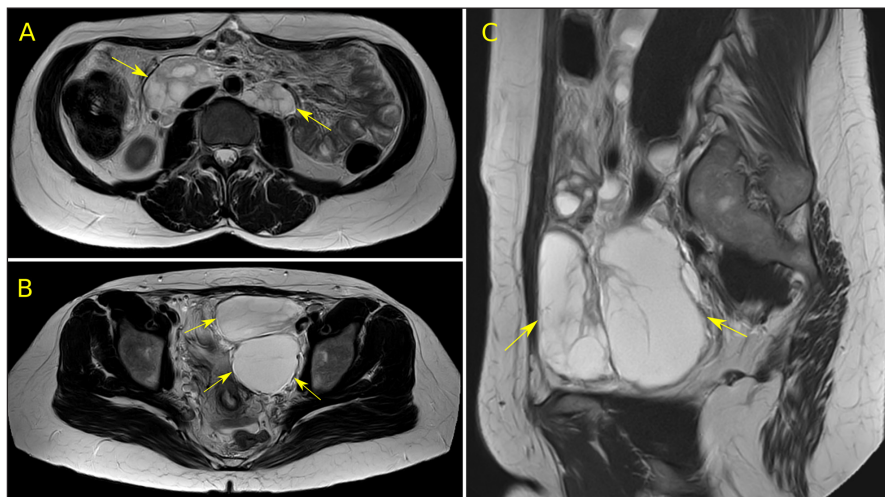

**Figure 3.**

The abdominal lymphatic malformations were considered as lymphangioliomyomas, an extra-pulmonary manifestation of LAM.

We further investigated the patient history. An MRI was actually performed previously in another hospital for abdominal pain which we had no knowledge of at the time of the CT. It showed the same retroperitoneal (*Figure 3A*) and pelvic (*Figure 3B, C*) masses.

After our diagnosis, our patient was treated with Sirolimus, stabilizing her lymphangioliomyomas. However, they increased after a following pregnancy and sclerotherapy was recently proposed for the symptomatic pelvic lymphangioliomyoma.

## COMMENT

LAM is a rare multisystem disorder that usually affects adult women, associated with cystic destruction of the lungs, abdominal neoplasm, and lymphatic thoraco-abdominal involvement. It can be associated with tuberous sclerosis complex.

Lymphatic involvement in LAM includes lymphangioliomyomas and adenopathy, chylous ascites, and chylothorax. The lymphangioliomyomas are oestrogen-dependant benign cystic masses, sometimes causing incomfort. Since LAM is a rare disease usually first presenting with dyspnea, there are no established guidelines concerning first lymphatic abdominal presentation. However, LAM diagnosis and accurate management is crucial since its prognosis is variable and can lead to pulmonary transplant [1].

Abdominal lymphatic malformations should therefore raise attention for a pulmonary LAM and should be discussed with the internist. A way of proceeding could be a referral for lung function testing or serum Vascular Endothelial Growth Factor-D (VEGF-D) testing which is usually elevated in case of LAM [1]. Based on these results, an High-Resolution Computed Tomography (HRCT) of the chest could be performed. Diagnosis of LAM can be based on adenopathy biopsy but biopsy is not necessary in case of characteristic or compatible lung HRCT combined with abdominal lymphatic manifestation [1].

## COMPETING INTERESTS

The authors have no competing interests to declare.

## AUTHOR AFFILIATIONS

**Christine Lenfant**  [orcid.org/0000-0002-8847-8169](https://orcid.org/0000-0002-8847-8169)  
Cliniques universitaires Saint-Luc, BE

**Cristina Anca Dragean**  
Cliniques universitaires Saint-Luc, BE

## REFERENCE

1. **McCormack FX, Gupta N, Finlay GR**, et al. Official American Thoracic Society/Japanese Respiratory Society Clinical Practice Guidelines: Lymphangioliomyomatosis Diagnosis and Management. *Am J Respir Crit Care Med*. 2016; 194(6): 748–761. DOI: <https://doi.org/10.1164/rccm.201607-1384ST>

---

TO CITE THIS ARTICLE:

Lenfant C, Dragean CA. Retroperitoneal Lymphatic Malformations as First Presentation of Lymphangioliomyomatosis. *Journal of the Belgian Society of Radiology*. 2021; 105(1): 32, 1–4. DOI: <https://doi.org/10.5334/jbsr.2468>

Submitted: 06 March 2021 Accepted: 16 May 2021 Published: 03 June 2021

COPYRIGHT:

© 2021 The Author(s). This is an open-access article distributed under the terms of the Creative Commons Attribution 4.0 International License (CC-BY 4.0), which permits unrestricted use, distribution, and reproduction in any medium, provided the original author and source are credited. See <http://creativecommons.org/licenses/by/4.0/>.

*Journal of the Belgian Society of Radiology* is a peer-reviewed open access journal published by Ubiquity Press.