DOI: 10.1002/brb3.1440

### REVIEW

WILEY

# Reversible lesion in the splenium of the corpus callosum

# Syuichi Tetsuka 回

Department of Neurology, International University of Health and Welfare Hospital, Nasushiobara, Japan

#### Correspondence

Syuichi Tetsuka, Department of Neurology, International University of Health and Welfare Hospital, 537-3, Iguchi, Nasushiobara, Tochigi 329-2763, Japan. Email: syuichi@jichi.ac.jp

### Abstract

Aim of Review: The presence of isolated, reversible lesions in the splenium of the corpus callosum (SCC) is essential to confirm the diagnosis of mild encephalitis/encephalopathy. The lesions usually heal within a month after the onset of neurological symptoms. Magnetic resonance imaging (MRI) has increasingly been used as a diagnostic tool, which has led to the publication of an increasing number of case reports. These have highlighted some inconsistencies about encephalitis/encephalopathy. First, the condition is not always mild and may be severe. Second, reversible lesions in the SCC have been identified in various diseases and conditions other than viral encephalitis/encephalopathy. Third, lesions in SCC are not always completely reversible. On this note, this review describes the specific clinical and radiological features of encephalitis/encephalopathy.

**Findings:** The reversible lesion in SCC is an MRI finding observable in a wide variety of diseases and conditions. Thus, it should be considered as a secondary change rather than a peculiar feature associated with mild encephalitis/encephalopathy. If reversible lesions are present in the SCC, the symptoms and prognosis are not necessarily favorable, with manifestations of encephalitis/encephalopathy varying from absent to severe. Neuroradiological features that appear as isolated high-intensity signals on diffusion-weighted images and a decreased apparent diffusion coefficient of the lesion might indicate a diagnosis of cytotoxic edema. Findings of previous studies suggest that cytokine-mediated cytotoxic edema of the SCC may be an important pathophysiological manifestation of this condition.

**Conclusion:** The reversible lesions in the SCC found on MRI are not exclusive to encephalitis/encephalopathy but may be secondary to other disorders.

### KEYWORDS

apparent diffusion coefficient, cytokine, cytotoxic edema, reversible, splenium of the corpus callosum

### 1 | INTRODUCTION

Clinically mild encephalitis/encephalopathy with a reversible splenial lesion (MERS) is a clinical and radiological syndrome first proposed by Tada et al. in 2004. This phenomenon has come to be described more broadly as a clinical and radiological spectrum disorder called "reversible splenial lesion syndrome." The clinical features of MERS are mild central nervous system disturbances such as seizure, confusion, and delirium. Affected patients usually recover completely without any sequelae within a month after

This is an open access article under the terms of the Creative Commons Attribution License, which permits use, distribution and reproduction in any medium, provided the original work is properly cited.

 $\ensuremath{\mathbb{C}}$  2019 The Authors. Brain and Behavior published by Wiley Periodicals, Inc.

WILEY\_Brain and Behavior \_

the onset of neurological symptoms (Fang, Chen, Chen, Lin, & Yang, 2017; Tada et al., 2004; Takanashi, 2009). The radiological features of MERS include an appearance on magnetic resonance imaging (MRI) of an ovoid reversible lesion in the central portion of the splenium of the corpus callosum (SCC) in the acute phase. Sometimes, the lesion spreads throughout the whole corpus callosum and into the adjacent white matter without additional lesions, disappearing within approximately two weeks with neither residual signal changes on MRI nor atrophy (Hoshino et al., 2012; Tada et al., 2004; Takanashi et al., 2006). Because the use of MRI has become widespread, many cases of various conditions accompanied by MERS have been reported. One such condition is encephalitis/ encephalopathy in which a reversible lesion is present in the SCC. Although MERS occurs in the context of mild encephalitis originally described in children, MERS as a terminology has been recently used in more adult reports and studies. As these case reports have increased in number, some inconsistencies about the associated disease concept have emerged. First, encephalitis/encephalopathy is not always mild but can be severe and isolated reversible lesions in the SCC are not always a good prognostic marker for a benign disease course in patients with MERS. However, in some cases, central nervous system disturbances are absent (Doherty, Jayadev, Watson, Konchada, & Hallam, 2005; Tetsuka & Ogawa, 2016; Zhang, Ma, & Feng, 2015). Second, a reversible lesion in the SCC has been recognized in patients with various diseases and conditions other than viral encephalitis/encephalopathy (Qing et al., 2019; Zhang et al., 2015). Third, the lesions are not always completely reversible (Doherty et al., 2005). In view of these three facts, a lesion in the SCC found on MRI might be secondary to other disorders. A similarity in neuroimaging features may suggest that there are common mechanisms that have different causes but lead to the same result. Thus, in this review, the clinical and radiological features that help clinically define the encephalitis/ encephalopathy are described. The potential pathophysiological mechanisms of MERS and the associated pathological conditions are also discussed.

### 2 | ANATOMY AND DEVELOPMENT

The corpus callosum is the major commissural area of the brain, consisting of white matter tracts of approximately 200 million myelinated nerve fibers that connect the left and right cerebral hemispheres. Anatomically from the anterior to the posterior, the corpus callosum comprises four parts: the rostrum, genu, body, and splenium, each connecting the bilateral cerebral hemispheres (Figure 1). The size of the fibers of the SCC that connect the posterior cortex varies: Those in the anterior part are thin, late-myelinating fibers that mainly connect the parietal and temporal areas and those in the posterior part are thick, early-myelinating fibers that link primary and secondary visual areas (Knyazeva, 2013). The function of the posterior fibers in the SCC is to connect the occipital lobes, enabling the processing of visual cues. During brain development, at twelve to thirteen weeks of gestation, nerve fibers begin to cross the midline, giving rise to connections that later become the corpus callosum. During infancy, the corpus callosum expands rapidly as a result of an increase in the number of axons and myelin, and the development of the corpus callosum is complete by the age of four. Axonal myelination—the elaboration of myelin surrounding neuronal axons that is essential for normal brain function—begins at the age of 3–4 months in the SCC (Deoni et al., 2011). With regard to vascular distribution, the internal carotid artery network provides arterial blood supply to most of the corpus callosum, but the splenium receives arterial blood by the anterior pericallosal artery from the anterior circulation, and by the posterior pericallosal artery and posterior accessory pericallosal artery from the posterior circulation (Kahilogullari et al., 2013; Kakou, Velut, & Destrieux, 1998).

# 3 | CAUSES OF LESIONS IN THE SPLENIUM OF THE CORPUS CALLOSUM AND INCIDENCE

Splenium of the corpus callosum lesions demonstrated on MRI in patients with viral encephalitis/encephalopathy were thought to be findings specific to MERS and MRI splenial lesions have been a good prognostic radiological marker for patients with encephalitis/ encephalopathy (Hoshino et al., 2012; Takanashi, 2009). However, as increasing numbers of cases of MERS have been reported, the lesion has been found to be associated with various other diseases and conditions. Previously, this was often reported in children but

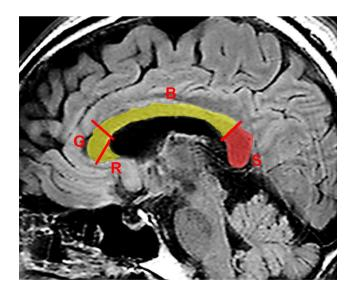

**FIGURE 1** Midsagittal view of the splenium. Midsagittal fluidattenuated inversion recovery—weighted magnetic resonance image shows the corpus callosum and the splenium (S, in red). According to the conventional partitioning scheme, the splenium corresponds to the posterior 20% of the corpus callosum, which is separated by the border line perpendicular to the line linking the most anterior and posterior points of the corpus callosum. B, body; G, genu; R, rostrum

-WILEY

it has become more recognized recently in adults that a reversible lesion in the SCC may no longer be a specific MRI finding in children with mild encephalitis. According to some case reports, MERS could have been triggered by (a) viral infection, including those caused by the influenza virus (Takanashi, Barkovich, Yamaguchi, & Kohno, 2004; Takatsu, Ishimaru, Ito, & Kinami, 2017), rotavirus (Fuchigami et al., 2013), measles virus (Melenotte, Craighero, Girard, Brouqui, & Botelho-Nevers, 2013), adenovirus (Hibino et al., 2014), human parvovirus B19 (Suzuki, Kusaka, & Okada, 2014), and cytomegalovirus (Feraco, Porretti, Marchiò, Bellizzi, & Recla, 2018) and (b) other types of infectious pathogens including *Mycoplasma pneumoniae* (Yuan et al., 2016), *Legionella pneumophila* (Tomizawa et al., 2015), *Streptococcus pneumoniae* (Avcu, Kilinc, Eraslan, Karapinar, & Vardar, 2017), and malaria parasites (Mawatari, Kobayashi, & Yamamoto, 2018).

In addition to infection, MERS has also been reported to be associated with epilepsy and the use of antiepileptic drugs (Maeda et al., 2003; Mirsattari, Lee, Jones, & Blume, 2003). Extant literature has reported the other potential causes including substance withdrawal, metabolic disturbance, drug-related toxicity, malignancies, cerebrovascular diseases, traumatic brain injury, status migrainosus, and high-altitude disease (altitude sickness) (Al Brashdi & Albayram, 2015; Bin & Lee, 2011; Garcia-Monco et al., 2011; Kallenberg et al., 2007; Kim & Gean, 2011; Maeda et al., 2006; Park et al., 2017; Renard, Bonafe, & Heroum, 2007; Samanta, 2015; Starkey, Kobayashi, Numaguchi, & Moritani, 2017; Takanashi et al., 2009; Takayama, Kobayashi, Sugishita, & Mihara, 2000; Tha et al., 2002; Yamaguchi et al., 2019). A listing is provided in Table 1. Regarding the frequency of etiologies, Garcia-Monco et al. reported the etiology for 113 cases with lesions in SCC. The common associated conditions in their order of magnitude were epilepsy and related-disease (43.36%), infection (33.63%), other uncommon reasons (10.62%), metabolism-related conditions (5.31%), and high-altitude edema (7.80%) (Garcia-Monco et al., 2011). A recent retrospective study identified the etiologies for 30 cases including cerebral infarction (50%), trauma (13.3%), tumor (10%), alcohol abuse (6.7%), seizure (6.7%), heat stroke (3.3%), multiple sclerosis (3.3%), drug intoxication (3.3%), and panhypopituitarism (3.3%). In all of these, cerebral infarction was the most common etiology (Park, Hwang, Jung, Hong, & Kwon, 2014).

The reversible lesion in the SCC is caused by various and numerous diseases and conditions. According to a study of brain MRI scans of 450 patients with various medical conditions, the estimated prevalence of lesions in the SCC was approximately 3% (McLeod, Williams, Machen, & Lum, 1987). Park et al. retrospectively reviewed 5,078 consecutive brain MRIs showing abnormal lesions. In a 42month study period, 30 consecutive patients with SCC lesions on their brain MRI were identified (Park et al., 2014). With regard to epilepsy, it has been reported that of preoperatively evaluated patients with drug-resistant epilepsy in whom rapid reduction of their antiepileptic drugs led to seizures or ictal electroencephalographic discharges, 0.7% had a reversible lesion in the SCC (Nelles, Bien, Kurthen, Falkenhausen, & Urbach, 2006). In addition, splenial lesions **TABLE 1** Causative factors that lead to reversible lesion in the splenium of the corpus callosum

#### Infection

Viral: influenza, rotavirus, measles, adenovirus, human parvovirus B19, cytomegalovirus, varicella-zoster, adenovirus, rubella, human herpesvirus-6, human herpesvirus-7, human immunodeficiency virus, mumps, parainfluenza, enterovirus, Epstein-Barr virus

Bacterial: Legionella pneumophila, Streptococcus pneumoniae, Salmonella enteritidis, Escherichia coli, Enterococcus faecalis, Klebsiella pneumoniae (febrile urinary tract infection), Campylobacter jejuni

Other types of infection: Mycoplasma pneumoniae, malaria, dengue fever

### Antiepileptic drug related

Antiepileptic drugs (e.g., carbamazepine, phenytoin, valproate, and lamotrigine)

Withdrawal (antiepileptic drugs)

Other pharmacological agents and toxic substances

Methyl bromide exposure, anticancer agent (5-fluorouracil, cisplatin, and carboplatin), corticosteroids, metronidazole, tetracycline, intravenous immunoglobulin, alcoholism, carbon monoxide poisoning

Metabolic disturbance and associated disease

Hypoglycemia, hypernatremia, hyponatremia, Marchiafava-Bignami disease, hemolytic-uremic syndrome, thyroid storm, Wernicke encephalopathy, vitamin B12 deficiency

Functional brain diseases

Epilepsy (partial, secondarily, and generalized), status migrainosus, high-altitude disease (altitude sickness), transient global amnesia

#### Malignancies

Lymphocytic leukemia, glioblastoma, spinal meningeal melanocytoma

Cerebrovascular diseases or vasculitis

Subarachnoid hemorrhage, ischemic stroke, Kawasaki disease

Traumatic brain injury; diffuse axonal injury

Autoimmune encephalitis, N-methyl-D-aspartate receptor encephalitis, autoimmune thyroid disease, antivoltage-gated potassium channel autoantibody syndrome, systemic lupus erythematosus

**Miscellaneous Conditions** 

Mumps vaccine, radiation therapy, renal failure, preeclampsia, anorexia nervosa, malnutrition, sympathomimetic-induced kaleidoscopic visual illusion syndrome, Charcot-Marie-Tooth disease

found on MRI were reported in 6 of 1,200 patients with epilepsy (Kim et al., 1999). These lesions account for approximately 16% of all cases of acute encephalopathy and are reported to be second only to acute encephalopathy as the cause of biphasic seizures and late reduced diffusion in Japan.

It is difficult to ascertain the precise frequency of this syndrome. However, it may be underestimated because MRI examination is not being performed in all patients with many of the different etiologic conditions. Greater MRI availability and an increasing awareness of reversible lesions in the SCC might cause more cases to be diagnosed WILEY\_Brain and Behavior

incidentally. Thus, it may be better to think of the reversible lesion as secondary to those causes rather than a specific MRI finding of mild viral encephalitis. However, the splenium is specifically involved in many cases of encephalitis/encephalopathy, particularly with influenza virus infection, in comparison with other causes.

### 4 | CLINICAL SPECTRUM AND MANIFESTATIONS

The clinical symptoms of the conditions accompanying the reversible lesion in the SCC are nonspecific and diverse, mainly because they reflect a wide spectrum of conditions that are suggestive of encephalopathy or encephalitis. A fever that precedes or accompanies neurological symptoms is the most common prodromal manifestation. Other general clinical symptoms include headache and digestive tract disturbances (vomiting and diarrhea) (Chen et al., 2016; Takanashi, 2009). Cognitive impairment, seizures, behavior changes, drowsiness, confusion, acute urinary retention, and delirium are common neurological symptoms associated with reversible lesions in the SCC, as reported in previous clinical studies (Chen et al., 2016; Tada et al., 2004; Yuan et al., 2017; Zhang et al., 2015). Other neurological symptoms include motor deterioration, slurred speech, neck stiffness, coma, tremor, ataxia, somnolence, dysarthria, visual disturbance, and dizziness (Chen et al., 2016; Tada et al., 2004; Yuan et al., 2017; Zhang et al., 2015).

In the disease concept of MERS, neurological symptoms are expected to disappear completely within a month and isolated reversible lesions in the SCC are considered to be a good prognostic marker for a benign disease course in affected patients (Tada et al., 2004; Takanashi, 2009). However, reversible lesions in the SCC do not necessarily indicate a favorable prognosis in cases of encephalitis/encephalopathy. Indeed, the prognosis for patients with a severe disturbance of consciousness is unfavorable, including death as a probable outcome (Doherty et al., 2005; Zhang et al., 2015). In contrast, there have been case reports of patients who presented with only fever or headache and without neurological symptoms (Doherty et al., 2005; Tetsuka & Ogawa, 2016; Tsuji, Yoshida, Miyakoshi, & Haruta, 2009). This variation in clinical symptoms raises the question of whether reversible lesions in the SCC do indeed represent a specific marker for mild encephalitis/encephalopathy. In addition, these results may suggest that physicians should not diagnose or initiate treatment for encephalitis/encephalopathy based merely on a lesion in the SCC revealed by MRI.

Direct brain damage in the SCC, for example, that results from splenium infection, is also manifested by variable neurological signs and symptoms such as confusion, ataxia, dysarthria, seizure, hemiparesis, sensory abnormality, and aphasia. Most patients with SCC

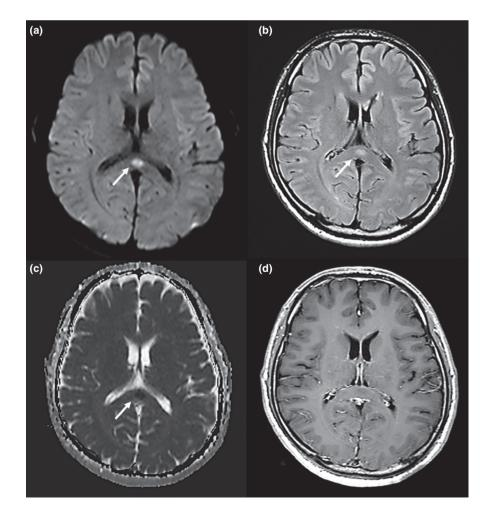

FIGURE 2 A 41-year-old man was admitted with fever, headache, and fatigue. He received a diagnosis of clinically mild encephalitis. Magnetic resonance imaging was performed on day 1 hospitalization. Diffusion-weighted (a) and fluid-attenuated inversion recovery (b) imaging showed a marked hyperintense signal (arrows) on the splenium of the corpus callosum (SCC). The apparent diffusion coefficient (c) showed a hypointense signal (arrow). T1-weighted imaging with contrast material (d) showed an isointense signal that was not enhanced by the contrast material. Arrows indicate the SCC

-WILEY

infarctions, however, show nonspecific symptoms that, in some cases, are restricted to vertigo or headache (Doherty et al., 2005; Li et al., 2015). However, these neurological signs and symptoms are almost consistent with those caused by MERS; thus, the clinical manifestations of MERS, though nonspecific, may represent a transient dysfunction of the SCC.

# 5 | NEURORADIOLOGICAL FEATURES

Typical MRI features are reversible hyperintense signals on T2weighted images, fluid-attenuated inversion recovery images (FLAIR), and diffusion-weighted images (DWI). In addition, the apparent diffusion coefficient (ADC) of the lesion is decreased on ADC maps, and hyperisointense signals may appear on T1-weighted imaging sequences without contrast enhancement (Figure 2; Tada et al., 2004; Takanashi, 2009; Takanashi et al., 2006). The most characteristic MRI finding is reversible restricted diffusion, which after onset indicate the complete disappearance of the lesion or a clear reduction without atrophy in the lesion size and signal intensity within approximately 2 weeks (Figure 3; Hoshino et al., 2012; Tada et al., 2004; Takanashi et al., 2006; Zhang et al., 2015). In addition, the lesion of the corpus callosum is typically classified as having one of two patterns: (a) a small round or oval lesion, isolated in the center of the SCC in some patients with encephalitis/encephalopathy (clinically regarded as type 1 MERS) and (b) a lesion in the SCC expanding to the callosal fibers and into the adjacent cerebral white matter or a lesion in the SCC extending into the anterior portion of the corpus callosum (type 2 MERS) (Starkey et al., 2017; Takanashi et al., 2006; Takanashi, Imamura, Hayakawa, & Terada, 2010). Yang et al. used a quantifying ADC values method to study the extended range of type I MERS lesions. Their results showed that in the acute stage of MERS, not only the SCC but also the genu of the corpus callosum (GCC) region showed mild diffusion restriction. GCC diffusion restriction showed a recovery as it does in the SCC after a period. This suggests that the lesions in type I MERS may be more widespread than previously thought (Qing et al., 2019).

These MRI findings, however, are not specific to encephalitis/ encephalopathy as they are seen in other diseases and conditions (Table 1). Both vasogenic and cytotoxic edema show signal hyperintensity on T2-weighted images and on FLAIR sequences. However, DWI shows only markedly high density for cytotoxic edema and can show image contrast, which is dependent on the molecular movement of water. DWI is most useful for detecting conditions that are related to relative restriction of water diffusion such as increased cellularity, ischemia, viscous or mucinous degeneration, and intramyelinic sheath edema. It is also often used to diagnose acute cerebral infarction that results in cytotoxic edema that is considered to lead to an irreversible lesion and cellular death (Baehring & Fulbright, 2012). ADC maps display only the diffusion component; the SCC appears hypointense, and the low-signal area in ADC generally indicates cytotoxic edema secondary to ischemia, which could lead to neurological sequelae (Starkey et al., 2017). However, in these disease conditions, the reversible lesions in the SCC usually disappear completely without sequelae. In contrast, hyperintensity on ADC maps generally indicates vasogenic edema that causes central nervous system vasculitis (Table 2; White, Hadley, Zhang, & Dogar, 2007).

# 6 | PATHOPHYSIOLOGICAL HYPOTHESIS

The exact pathophysiological mechanism underlying the reversible lesion in the SCC is still obscure. There are several hypotheses about entities such as intramyelinic edema (Tada et al., 2004), inflammatory infiltrates (Tada et al., 2004), hyponatemia (Takanashi et al., 2009), oxidative stress (Miyata et al., 2012), neuroaxonal damage (Motobayashi et al., 2017), autoimmune processes (Kaminski & Prüss, 2019), and cytotoxic edema (Garcia-Monco et al., 2011; Starkey et al., 2017). Cytotoxic edema is characterized by the swelling of the cellular elements in neurons and glial cells with a subsequent reduction in the extracellular space in the gray matter. Cytotoxic edema can also occur in glial cells, axons, and myelin sheaths of the white matter, the edema being localized in either the myelin sheath itself

**FIGURE 3** Magnetic resonance images on day 10 of hospitalization of the patient described in Figure 2. Axial diffusionweighted image (a) and fluid-attenuated inversion recovery image (b) showed either disappearance or remarkable shrinking of the previously observed abnormalities. The patient was discharged without sequelae or medication

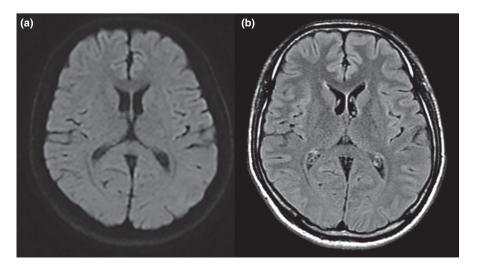

6 of 10 WILEY Brain and Behavior	TETSUKA

<b>TABLE 2</b> Characteristics of the reversible lesion	in splenium of the corpus callosum
---	------------------------------------

Image conditions (MRI)	Vasogenic edema	Cytotoxic edema	Reversible lesion in the SCC	Cerebral infarction (acute stage)
FLAIR	↑	↑	↑	N, then ↑
DWI	Ν	↑	↑	N, then <b>↑</b>
ADC	↑	$\downarrow$	$\downarrow$	$\downarrow$

Abbreviations:  $\uparrow$ , hyperintense signal;  $\downarrow$ , hypointense signal; ADC, apparent diffusion coefficient; FLAIR, fluid-attenuated inversion recovery imaging; MRI, magnetic resonance imaging; N, normal; SCC, splenium of the corpus callosum.

or the intramyelinic cleft. Thus, intramyelinic edema is a form of cytotoxic edema that is seen in the acute phase of multiple sclerosis, toxic or metabolic leukoencephalopathy, and osmotic myelinolysis. It has been proposed that intramyelinic edema may occur transiently in the SCC, where myelinated nerve fibers are dense rather than cytotoxic edema because intramyelinic edema causes a reduction in the ADC, does not lead to neuronal damage and is usually reversible. DWI abnormalities, however, resolve after the causative pathological factors are removed (Tada et al., 2004). In neonates with mild encephalopathy/encephalitis who do not have myelination in the SCC as mentioned previously, reversible lesions occur. As such, intramyelinic edema cannot provide a unified explanation (Sun et al., 2017). On the other hand, most cases of reversible lesions in the SCC demonstrate the evidence that cytotoxic edema of the SCC is an important mechanism in the condition (Garcia-Monco et al., 2011; Starkey et al., 2017). Cytotoxic edema in the neurons, astrocytes, and oligodendrocytes of the SCC, caused by cytokines, may offer the best explanation. Recently, these lesions have been called "cyto-toxic lesions of the corpus callosum" or "CLOCC" lesions (Galnares-Olalde et al., 2019; Starkey et al., 2017).

The pathophysiological hypothesis about the reversible lesion in the SCC that leads to cytotoxic edema through cytokines is as

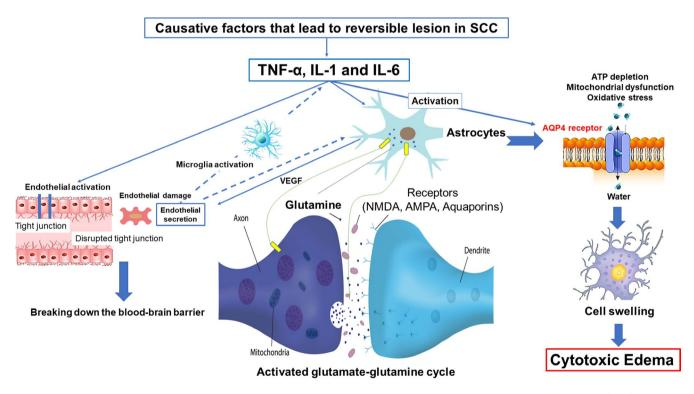

**FIGURE 4** Depiction of the pathophysiological hypothesis of the reversible lesion in the splenium of the corpus callosum (SCC) that leads to cytotoxic edema. Cytokines, such as tumor necrosis factor alpha (TNF- $\alpha$ ), interleukin-1 (IL-1), and interleukin-6 (IL-6), are released. Endothelial damage causes activation of microglia that further accelerates the release of these cytokines. IL-1 can also induce astrocytes to take up glutamate, which reacts with ammonia to form glutamine, and then glutamine is transported to the extracellular fluid, where it is again taken up by neurons; then the glutamate synthesis process restarts, thus increasing extracellular glutamine. Intracellular ATP depletion, resulting in mitochondrial dysfunction and oxidative stress, is induced by activated glutamate-glutamine cycle. The excitotoxic action of receptors, such as *N*-methyl-D-aspartate (NMDA),  $\alpha$ -amino-3- hydroxy-5-methyl-4-isoxazole propionic acid (AMPA), and aquaporin 4 (AQP4) receptors activation, is triggered through a complex cell-cytokine, that results in an influx of water into both astrocytes and neurons, which leads to cytotoxic edema, characterized by intracellular accumulation of fluid and Na<sup>+</sup> and resulting in cell swelling. VEGF, vascular endothelial growth factor

WILEY

follows: At first, cytokines such as tumor necrosis factor alpha, interleukin-1, and interleukin-6 are released under causative conditions that lead to reversible lesions in the SCC. These cytokines induce the expression of adhesion molecules (intercellular adhesion molecule 1 and vascular cell adhesion molecule) that interact with leukocytes. Next, the adhesion molecules make leukocytes produce reactive oxygen species and proteases that cause endothelial damage. Endothelial damage causes the activation of microglia, which accelerates the further release of these cytokines (Xing, Li, Deng, Ning, & Lo, 2018). Tumor necrosis factor alpha and interleukin-1 can also induce astrocytes to produce vascular endothelial growth factor, which weakens the tight junction of the brain vasculature and results in the breaking down of the blood-brain barrier. In addition, interleukin-1 can induce astrocytes to take up glutamate, which reacts with ammonia to form glutamine as influenced by the activity of glutamine synthetase. After that, glutamine is transported to the extracellular fluid where it is taken up by neurons and the glutamate synthesis process resumes. This sequence is referred to as the glutamate-glutamine cycle and it increases levels of extracellular glutamine (Zhou & Danbolt, 2014).

Intracellular ATP depletion that leads to mitochondrial dysfunction and oxidative stress is induced by activated the glutamate-glutamine cycle (Haldipur et al., 2014; Rodrigo & Felipo, 2007). The excitotoxic action of receptors such as metabotropic glutamate receptors, glutamate on *N*-methyl-D-aspartate,  $\alpha$ -amino-3- hydroxy-5methyl-4-isoxazole propionic acid receptors, and aquaporins results in an influx of water into both astrocytes and neurons. These events cause a disturbance of the intra-extracellular ion balance. As a result, an excessive inflow of extracellular fluid and Na+ into cells is induced, leading to cellular swelling. These mechanisms ultimately result in cytotoxic edema (Figure 4; Liang, Bhatta, Gerzanich, & Simard, 2007).

Cytotoxic edema is characterized by the intracellular accumulation of fluid and Na<sup>+</sup>, which results in cell swelling. However, cytotoxic edema is thought to lead to an irreversible lesion and cellular death. While this is contrary to the most notable characteristics of reversible lesions in the SCC, the lesions are not always completely reversible (Doherty et al., 2005; McLeod et al., 1987). In the case of ischemia, neurons in the penumbra undergo cytotoxic edema that are potentially reversible if perfusion is restored within the first few hours but with cytotoxic edema caused by cytokine release, the margin of time to recovery is longer than that for ischemia. In addition, the lesion in SCC tends to show signs of recovery on MRI findings but there may be inflammatory tissue damage histopathologically (Starkey et al., 2017).

The SCC may have more abundant blood flow and be susceptible to cytotoxic edema caused by cytokine release in the blood than are other brain areas because the SCC is supplied not only by the anterior circulation but also from the posterior circulation, unlike the rest of the corpus callosum that is solely supplied by the internal carotid artery network (Kahilogullari et al., 2013; Kakou et al., 1998). In the neurons, astrocytes, and oligodendrocytes of the corpus callosum, there is also a higher density of receptors including cytokine receptors and glutamate (Hassel, Boldingh, Narvesen, Iversen, & Skrede, 2003). This higher density may be more likely to cause cytotoxic edema in the corpus callosum when cytokines release occurs. This has been experimentally proven that as follows: N-methyl-Daspartate receptors are expressed in the CC and are involved in excitotoxic activity in CC slices in vitro (Zhang, Liu, Fox, & Xiong, 2013). Moreover, there is also a higher density of aquaporin 4 (AQP4) receptors in the SCC that can lead to the development of cytotoxic edema (Badaut, Fukuda, Jullienne, & Petry, 2014). Recently, Yu et al. propose pathogenic mechanism for the reversible lesion in the SCC as related to AOP4 receptors as follows (Oing et al., 2019; Yang, Chang, Liu, & Yu, 2019): Various of conditions which have been reported to trigger the reversible lesion in the SCC (Table 1) can also affect the AQP4 protein expression, leading to an increased expression levels through a complex cell-cytokine interaction. As the basis for that mechanism, there are previous animal experiments that cytokine (interleukin-1 $\beta$ ) induces the activation of AQP4 through a the nuclear factor-kB pathway in the rat brain (Ito et al., 2006), accelerated progression of cytotoxic brain edema was recognized in transgenic mice (AQP4- overexpressing) (Yang, Zador, & Verkman, 2008), and the absence of AQP4 was associated with decreased mortality and increased motor recovery after transient cerebral ischemia in AQP4-knockout mice (Hirt et al., 2017). AQP4 receptors activation will result in an influx of water into astrocytes, leading to cytotoxic edema (Figure 4).

# 7 | CONCLUSIONS

A reversible lesion in the SCC is recognized on MRI in a wide variety of disease conditions. Thus, it may be better to consider it as a secondary change rather than a characteristic finding associated with mild encephalitis/encephalopathy. If there are reversible lesions in the SCC, the symptoms and prognosis are not necessarily favorable, inasmuch as the neurological symptoms of encephalitis/ encephalopathy can vary from absent to severe. These results may suggest that physicians should not diagnose or initiate treatment for encephalitis/encephalopathy merely because of the finding of a lesion in the SCC on MRI. This is because neuroradiological features such as isolated high-intensity signals on DWI and decreased ADC value of the lesion may be indicative of cytotoxic edema. Findings of previous studies suggest that cytokine-mediated cytotoxic edema of the SCC through cytokines may be an important pathophysiological mechanism underlying this condition.

### ACKNOWLEDGMENTS

The author would like to thank Enago (www.enago.jp) for the English language review.

### CONFLICT OF INTEREST

The author declares no conflict of interest.

WILEY\_Brain and Behavior

# DATA AVAILABILITY STATEMENT

The data that support the findings of this study were derived from the following resources available in the public domain: Science Direct at https://www.sciencedirect.com/, Wiley Online Library at https://onlinelibrary.wiley.com/, and PubMed at https://www.ncbi. nlm.nih.gov/pubmed. Additional datasets generated and analyzed during the current study are available from the corresponding author on reasonable request.

### ORCID

Syuichi Tetsuka Dhttps://orcid.org/0000-0003-2654-368X

#### REFERENCES

- Al Brashdi, Y. H., & Albayram, M. S. (2015). Reversible restricted-diffusion lesion representing transient intramyelinic cytotoxic edema in a patient with traumatic brain injury. *The Neuroradiology Journal*, 28(4), 409–412. https://doi.org/10.1177/1971400915598071
- Avcu, G., Kilinc, M. A., Eraslan, C., Karapinar, B., & Vardar, F. (2017). Mild encephalitis/encephalopathy with reversible splenial lesion (MERS) associated with *Streptococcus pneumoniae* bacteraemia. *Journal of Infection and Public Health*, 10(4), 479–482. https://doi.org/10.1016/j. jiph.2016.08.019
- Badaut, J., Fukuda, A. M., Jullienne, A., & Petry, K. G. (2014). Aquaporin and brain diseases. *Biochimica et Biophysica Acta*, 1840(5), 1554– 1565. https://doi.org/10.1016/j.bbagen.2013.10.032
- Baehring, J. M., & Fulbright, R. K. (2012). Diffusion-weighted MRI in neuro-oncology. CNS Oncology, 1(2), 155–167. https://doi. org/10.2217/cns.12.28
- Bin, C. H., & Lee, S. J. (2011). Teaching neuroImages: Reversible splenial cytotoxic edema in acute mountain sickness. *Neurology*, 77(16), e94. https://doi.org/10.1212/WNL.0b013e318233b326
- Chen, W. X., Liu, H. S., Yang, S. D., Zeng, S.-H., Gao, Y.-Y., Du, Z.-H., ... Mai, J.-N. (2016). Reversible splenial lesion syndrome in children: Retrospective study and summary of case series. *Brain and Development*, 38(10), 915–927. https://doi.org/10.1016/j.braindev.2016.04.011
- Deoni, S. C., Mercure, E., Blasi, A., Gasston, D., Thomson, A., Johnson, M., ... Murphy, D. G. M. (2011). Mapping infant brain myelination with magnetic resonance imaging. *Journal of Neuroscience*, 31(2), 784–791. https://doi.org/10.1523/JNEUROSCI.2106-10.2011
- Doherty, M. J., Jayadev, S., Watson, N. F., Konchada, R. S., & Hallam, D. K. (2005). Clinical implications of splenium magnetic resonance imaging signal changes. *Archives of Neurology*, 62(3), 433–437. https://doi.org/10.1001/archneur.62.3.433
- Fang, Q., Chen, L., Chen, Q., Lin, Z., & Yang, F. (2017). Clinically mild encephalitis/encephalopathy with a reversible splenial lesion of corpus callosum in Chinese children. *Brain and Development*, 39(4), 321–326. https://doi.org/10.1016/j.braindev.2016.10.009
- Feraco, P., Porretti, G., Marchiò, G., Bellizzi, M., & Recla, M. (2018). Mild encephalitis/encephalopathy with reversible splenial lesion (MERS) due to cytomegalovirus: Case report and review of the literature. *Neuropediatrics*, 49(1), 68–71. https://doi. org/10.1055/s-0037-1608779
- Fuchigami, T., Goto, K., Hasegawa, M., Saito, K., Kida, T., Hashimoto, K., .... Kuzuya, M. (2013). A 4-year-old girl with clinically mild encephalopathy with a reversible splenial lesion associated with rotavirus infection. Journal of Infection and Chemotherapy: Official Journal of the Japan Society of Chemotherapy, 19(1), 149–153. https://doi. org/10.1007/s10156-012-0421-8

- Galnares-Olalde, J. A., Vázquez-Mézquita, A. J., Gómez-Garza, G., Reyes-Vázquez, D., Higuera-Ortiz, V., Alegría-Loyola, M. A., & Mendez-Dominguez, A. (2019). Cytotoxic lesions of the corpus callosum caused by thermogenic dietary supplements. *American Journal of Neuroradiology*, 40(8), 1304–1308. https://doi.org/10.3174/ajnr. A6116
- Garcia-Monco, J. C., Cortina, I. E., Ferreira, E., Martínez, A., Ruiz, L., Cabrera, A., & Beldarrain, M. G. (2011). Reversible splenial lesion syndrome (RESLES): What's in a name? *Journal of Neuroimaging*, 21(2), e1–e14. https://doi.org/10.1111/j.1552-6569.2008.00279.x
- Haldipur, P., Dupuis, N., Degos, V., Moniaux, N., Chhor, V., Rasika, S., ... Gressens, P. (2014). HIP/PAP prevents excitotoxic neuronal death and promotes plasticity. *Annals of Clinical and Translational Neurology*, 1(10), 739–754. https://doi.org/10.1002/acn3.127
- Hassel, B., Boldingh, K. A., Narvesen, C., Iversen, E. G., & Skrede, K. K. (2003). Glutamate transport, glutamine synthetase and phosphate-activated glutaminase in rat CNS white matter. A quantitative study. *Journal of Neurochemistry*, 87(1), 230–237. https://doi. org/10.1046/j.1471-4159.2003.01984.x
- Hibino, M., Horiuchi, S., Okubo, Y., Kakutani, T., Ohe, M., & Kondo, T. (2014). Transient hemiparesis and hemianesthesia in an atypical case of adult-onset clinically mild encephalitis/encephalopathy with a reversible splenial lesion associated with adenovirus infection. *Internal Medicine*, 53(11), 1183–5118. https://doi.org/10.2169/internalme dicine.53.1966
- Hirt, L., Fukuda, A. M., Ambadipudi, K., Rashid, F., Binder, D., Verkman, A., ... Badaut, J. (2017). Improved long-term outcome after transient cerebral ischemia in aquaporin-4 knockout mice. *Journal of Cerebral Blood Flow and Metabolism*, 37(1), 277–290. https://doi. org/10.1177/0271678X15623290
- Hoshino, A., Saitoh, M., Oka, A., Okumura, A., Kubota, M., Saito, Y., ... Mizuguchi, M. (2012). Epidemiology of acute encephalopathy in Japan, with emphasis on the association of viruses and syndromes. *Brain and Development*, 34(5), 337–343. https://doi.org/10.1016/j. braindev.2011.07.012
- Ito, H., Yamamoto, N., Arima, H., Hirate, H., Morishima, T., Umenishi, F., ... Sobue, K. (2006). Interleukin-1beta induces the expression of aquaporin-4 through a nuclear factor-kappaB pathway in rat astrocytes. *Journal of Neurochemistry*, 99(1), 107–118.
- Kahilogullari, G., Comert, A., Ozdemir, M., Brohi, R. A., Ozgural, O., Esmer, A. F., ... Karahan, S. T. (2013). Arterial vascularization patterns of the splenium: An anatomical study. *Clinical Anatomy*, 26(6), 675– 681. https://doi.org/10.1002/ca.22114

Kakou, M., Velut, S., & Destrieux, C. (1998). Arterial and venous vascularization of the corpus callosum. *Neuro-Chirurgie*, 44(1 Suppl), 31–37.

- Kallenberg, K., Bailey, D. M., Christ, S., Mohr, A., Roukens, R., Menold, E., ... Knauth, M. (2007). Magnetic resonance imaging evidence of cytotoxic cerebral edema in acute mountain sickness. *Journal of Cerebral Blood Flow and Metabolism*, 27(5), 1064–1071. https://doi. org/10.1038/sj.jcbfm.9600404
- Kaminski, J. A., & Prüss, H. (2019). N-methyl-d-aspartate receptor encephalitis with a reversible splenial lesion. *European Journal of Neurology*, 26(6), e68–e69.
- Kim, J. J., & Gean, A. D. (2011). Imaging for the diagnosis and management of traumatic brain injury. Neurotherapeutics: The Journal of the American Society for Experimental NeuroTherapeutics, 8(1), 39–53. https://doi.org/10.1007/s13311-010-0003-3
- Kim, S. S., Chang, K. H., Kim, S. T., Suh, D. C., Cheon, J. E., Jeong, S. W., ... Lee, S. K. (1999). Focal lesion in the splenium of the corpus callosum in epileptic patients: Antiepileptic drug toxicity? *American Journal of Neuroradiology*, 20(1), 125–129.
- Knyazeva, M. G. (2013). Splenium of corpus callosum: Patterns of interhemispheric interaction in children and adults. *Neural Plasticity*, 2013, 639430. https://doi.org/10.1155/2013/639430

/ILEY

- Li, S., Sun, X., Bai, Y. M., Qin, H.-M., Wu, X.-M., Zhang, X., ... Wang, S.-P. (2015). Infarction of the corpus callosum: A retrospective clinical investigation. *PLoS ONE*, 10(3), e0120409. https://doi.org/10.1371/ journal.pone.0120409
- Liang, D., Bhatta, S., Gerzanich, V., & Simard, J. M. (2007). Cytotoxic edema: Mechanisms of pathological cell swelling. *Neurosurgical Focus*, 22(5), 1–9. https://doi.org/10.3171/foc.2007.22.5.3
- Maeda, M., Shiroyama, T., Tsukahara, H., Shimono, T., Aoki, S., & Takeda, K. (2003). Transient splenial lesion of the corpus callosum associated with antiepileptic drugs: Evaluation by diffusion-weighted MR imaging. *European Radiology*, 13(8), 1902–1906. https://doi.org/10.1007/ s00330-002-1679-5
- Maeda, M., Tsukahara, H., Terada, H., Nakaji, S., Nakamura, H., Oba, H., ... Takanashi, J. I. (2006). Reversible splenial lesion with restricted diffusion in a wide spectrum of diseases and conditions. *Journal of Neuroradiology*, 33(4), 229–236. https://doi.org/10.1016/ S0150-9861(06)77268-6
- Mawatari, M., Kobayashi, T., Yamamoto, S., Takeshita, N., Hayakawa, K., Kutsuna, S., ... Kato, Y. (2018). Mild encephalitis/encephalopathy with a reversible splenial lesion due to *Plasmodium falciparum* malaria: A case report. *Tropical Medicine and Health*, 6(46), 37. https:// doi.org/10.1186/s41182-018-0119-4
- McLeod, N. A., Williams, J. P., Machen, B., & Lum, G. B. (1987). Normal and abnormal morphology of the corpus callosum. *Neurology*, 37(7), 1240–1242. https://doi.org/10.1212/WNL.37.7.1240
- Melenotte, C., Craighero, F., Girard, N., Brouqui, P., & Botelho-Nevers, E. (2013). Measles encephalitis the return: Mild encephalitis with reversible splenial lesion. *International Journal of Infectious Diseases*, 17(1), e72–e73. https://doi.org/10.1016/j.ijid.2012.11.003
- Mirsattari, S. M., Lee, D. H., Jones, M. W., & Blume, W. T. (2003). Transient lesion in the splenium of the corpus callosum in an epileptic patient. *Neurology*, 60(11), 1838–1841. https://doi.org/10.1212/01. WNL.0000058754.99940.11
- Miyata, R., Tanuma, N., Hayashi, M., Imamura, T., Takanashi, J.-I., Nagata, R., ... Kubota, M. (2012). Oxidative stress in patients with clinically mild encephalitis/encephalopathy with a reversible splenial lesion (MERS). *Brain and Development*, 34(2), 124–127. https://doi. org/10.1016/j.braindev.2011.04.004
- Motobayashi, M., Fukuyama, T., Okuno-Yuguchi, J., Tsukahara, K., Nagaharu, S., Hagimoto, R., ... Inaba, Y. (2017). Subclinical neuroaxonal damage in patients with clinically mild encephalitis/encephalopathy with a reversible splenial lesion. *Pediatric Neurology*, 74, e3–e4. https:// doi.org/10.1016/j.pediatrneurol.2017.05.026
- Nelles, M., Bien, C. G., Kurthen, M., von Falkenhausen, M., & Urbach, H. (2006). Transient splenium lesions in presurgical epilepsy patients: Incidence and pathogenesis. *Neuroradiology*, 48(7), 443–448. https ://doi.org/10.1007/s00234-006-0080-5
- Park, M. K., Hwang, S. H., Jung, S., Hong, S. S., & Kwon, S. B. (2014). Lesions in the splenium of the corpus callosum: Clinical and radiological implications. *Neurol Asia*, 19(1), 79–88.
- Park, S. E., Choi, D. S., Shin, H. S., Baek, H. J., Choi, H. C., Kim, J. E., ... Park, M. J. (2017). Splenial lesions of the corpus callosum: disease spectrum and MRI findings. *Korean Journal of Radiology*, 18(4), 710– 721. https://doi.org/10.3348/kjr.2017.18.4.710
- Qing, Y., Xiong, W., Da-Xiang, H., Juan, Z., Fei, W., & Yong-Qiang, Y. (2019). Statistical analysis of the apparent diffusion coefficient in patients with clinically mild encephalitis/encephalopathy with a reversible splenial lesion indicates that the pathology extends well beyond the visible lesions. *Magnetic Resonance in Medical Sciences*. https://doi.org/10.2463/ mrms.mp.2018-0097
- Renard, D., Bonafe, A., & Heroum, C. (2007). Transient lesion in the splenium of the corpus callosum after oral corticoid therapy. *European Journal of Neurology*, 14(8), e19-e20. https://doi. org/10.1111/j.1468-1331.2007.01872.x

- Rodrigo, R., & Felipo, V. (2007). Control of brain glutamine synthesis by NMDA receptors. Frontiers in Bioscience, 12, 883–890. https://doi. org/10.2741/2110
- Samanta, D. (2015). Transient lesion in the splenium of the corpus callosum in status migrainosus. Acta Neurologica Belgica, 115(3), 397–398. https://doi.org/10.1007/s13760-014-0355-2
- Starkey, J., Kobayashi, N., Numaguchi, Y., & Moritani, T. (2017). Cytotoxic lesions of the corpus callosum that show restricted diffusion: Mechanisms, causes, and manifestations. *Radiographics*, 37(2), 562– 576. https://doi.org/10.1148/rg.2017160085
- Sun, D., Chen, W. H., Baralc, S., Wang, J., Liu, Z.-S., Xia, Y.-P., & Chen, L. (2017). Mild encephalopathy/encephalitis with a reversible splenial lesion (MERS): A report of five neonatal cases. *Journal of Huazhong University of Science and Technology* [medical Sciences], 37(3), 433– 438. https://doi.org/10.1007/s11596-017-1753-5
- Suzuki, H., Kusaka, T., & Okada, H. (2014). Clinically mild encephalitis/ encephalopathy with a reversible splenial lesion caused by human parvovirus b19 infection: A case of two brothers with hereditary spherocytosis. *Pediatric Neurology*, 51(3), 470–472.
- Tada, H., Takanashi, J., Barkovich, A. J., Oba, H., Maeda, M., Tsukahara, H., ... Kohno, Y. (2004). Clinically mild encephalitis/encephalopathy with a reversible splenial lesion. *Neurology*, 63(10), 1854–1858. https ://doi.org/10.1212/01.WNL.0000144274.12174.CB
- Takanashi, J.-I. (2009). Two newly proposed infectious encephalitis/encephalopathy syndromes. *Brain and Development*, *31*, 521–528. https ://doi.org/10.1016/j.braindev.2009.02.012
- Takanashi, J., Barkovich, A. J., Shiihara, T., Tada, H., Kawatani, M., Tsukahara, H., ... Maeda, M. (2006). Widening spectrum of a reversible splenial lesion with transiently reduced diffusion. *American Journal of Neuroradiology*, 27(4), 836–838.
- Takanashi, J., Barkovich, A. J., Yamaguchi, K., & Kohno, Y. (2004). Influenza-associated encephalitis/encephalopathy with a reversible lesion in the splenium of the corpus callosum: A case report and literature review. American Journal of Neuroradiology, 25(5), 798-802.
- Takanashi, J., Imamura, A., Hayakawa, F., & Terada, H. (2010). Differences in the time course of splenial and white matter lesions in clinically mild encephalitis/encephalopathy with a reversible splenial lesion (MERS). Journal of the Neurological Sciences, 292(1–2), 24–27. https:// doi.org/10.1016/j.jns.2010.02.013
- Takanashi, J., Tada, H., Maeda, M., Suzuki, M., Terada, H., & Barkovich, A. J. (2009). Encephalopathy with a reversible splenial lesion is associated with hyponatremia. *Brain and Development*, 31(3), 217–220. https://doi.org/10.1016/j.braindev.2008.04.002
- Takatsu, H., Ishimaru, N., Ito, M., & Kinami, S. (2017). Mild encephalitis/ encephalopathy with a reversible splenial lesion in an adult patient with influenza. *Internal Medicine*, 56(22), 3093–3095. https://doi. org/10.2169/internalmedicine.8997-17
- Takayama, H., Kobayashi, M., Sugishita, M., & Mihara, B. (2000). Diffusion-weighted imaging demonstrates transient cytotoxic edema involving the corpus callosum in a patient with diffuse brain injury. *Clinical Neurology and Neurosurgery*, 102(3), 135–139. https:// doi.org/10.1016/S0303-8467(00)00079-2
- Tetsuka, S., & Ogawa, T. (2016). Clinically mild encephalitis/encephalopathy with a reversible splenial lesion without central nervous system disturbances: A case report. *Journal of General and Family Medicine*, 17(4), 319–322. https://doi.org/10.14442/jgfm.17.4\_319
- Tha, K. K., Terae, S., Sugiura, M., Nishioka, T., Oka, M., Kudoh, K., ... Miyasaka, K. (2002). Diffusion-weighted magnetic resonance imaging in early stage of 5-fluorouracil-induced leukoencephalopathy. Acta Neurologica Scandinavica, 106(6), 379–386. https://doi. org/10.1034/j.1600-0404.2002.01253.x
- Tomizawa, Y., Hoshino, Y., Sasaki, F., Kurita, N., Kawajiri, S., Noda, K., ... Okuma, Y. (2015). Diagnostic utility of splenial lesions in a case

of Legionnaires' disease due to legionella Pneumophila Serogroup 2. Internal Medicine, 54(23), 3079–3082.

- Tsuji, M., Yoshida, T., Miyakoshi, C., & Haruta, T. (2009). Is a reversible splenial lesion a sign of encephalopathy? *Pediatric Neurology*, 41(2), 143–145. https://doi.org/10.1016/j.pediatrneurol.2009.02.019
- White, M. L., Hadley, W. L., Zhang, Y., & Dogar, M. A. (2007). Analysis of central nervous system vasculitis with diffusion-weighted imaging and apparent diffusion coefficient mapping of the normal-appearing brain. American Journal of Neuroradiology, 28(5), 933–997.
- Xing, C., Li, W., Deng, W., Ning, M., & Lo, E. H. (2018). A potential gliovascular mechanism for microglial activation: Differential phenotypic switching of microglia by endothelium versus astrocytes. *Journal of Neuroinflammation*, 15(1), 143. https://doi.org/10.1186/ s12974-018-1189-2
- Yamaguchi, Y., Iwasaki, Y., Wada, M., Makita, N., Nagasawa, H., Yamakawa, T., & Toyoda, K. (2019). Transient lesion of the splenium of the corpus callosum after acute ischemic stroke. *Internal Medicine*, 58(7), 1011– 1015. https://doi.org/10.2169/internalmedicine.1010-18
- Yang, B., Zador, Z., & Verkman, A. S. (2008). Glial cell aquaporin-4 overexpression in transgenic mice accelerates cytotoxic brain swelling. *Journal of Biological Chemistry*, 283(22), 15280–15286. https://doi. org/10.1074/jbc.M801425200
- Yang, Q., Chang, C. C., Liu, M., & Yu, Y. Q. (2019). Sequential occurrence of eclampsia-associated posterior reversible encephalopathy syndrome and reversible splenial lesion syndrome (a case report): Proposal of a novel pathogenesis for reversible splenial lesion syndrome. *BMC Medical Imaging*, 19(1), 35. https://doi.org/10.1186/s12880-019-0323-7

- Yuan, J., Yang, S., Wang, S., Qin, W., Yang, L., & Hu, W. (2017). Mild encephalitis/encephalopathy with reversible splenial lesion (MERS) in adults-a case report and literature review. *BMC Neurology*, 17(1), 103. https://doi.org/10.1186/s12883-017-0875-5
- Yuan, Z. F., Shen, J., Mao, S. S., Yu, Y.-L., Xu, L., Jiang, P.-F., ... Xia, Z.-Z. (2016). Clinically mild encephalitis/encephalopathy with a reversible splenial lesion associated with *Mycoplasma pneumoniae* infection. *BMC Infectious Diseases*, 26(16), 230. https://doi.org/10.1186/ s12879-016-1556-5
- Zhang, J., Liu, J., Fox, H. S., & Xiong, H. (2013). N-methyl-D-aspartate receptor-mediated axonal injury in adult rat corpus callosum. *Journal* of Neuroscience Research, 91(2), 240–248.
- Zhang, S., Ma, Y., & Feng, J. (2015). Clinicoradiological spectrum of reversible splenial lesion syndrome (RESLES) in adults: A retrospective study of a rare entity. *Medicine (Baltimore)*, 94(6), e512. https://doi. org/10.1097/MD.00000000000512
- Zhou, Y., & Danbolt, N. C. (2014). Glutamate as a neurotransmitter in the healthy brain. Journal of Neural Transmission, 121(8), 799–817. https ://doi.org/10.1007/s00702-014-1180-8

How to cite this article: Tetsuka S. Reversible lesion in the splenium of the corpus callosum. *Brain Behav.* 2019;9:e01440. https://doi.org/10.1002/brb3.1440