

## Images in Cardiovascular Medicine



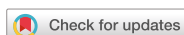

# Successful Medical Management of a Rare Loeffler Endocarditis Case

Okan Gulel , MD<sup>1</sup>, Ilkay Camlidag , MD<sup>2</sup>, and Muzaffer Elmali , MD<sup>2</sup>

<sup>1</sup>Department of Cardiology, Faculty of Medicine, Ondokuz Mayıs University, Samsun, Turkey

<sup>2</sup>Department of Radiology, Faculty of Medicine, Ondokuz Mayıs University, Samsun, Turkey

### OPEN ACCESS

**Received:** Nov 12, 2017

**Revised:** Feb 20, 2018

**Accepted:** Mar 14, 2018

#### Correspondence to

Okan Gulel, MD

Department of Cardiology, Faculty of Medicine, Ondokuz Mayıs University, Samsun 55139, Turkey.

E-mail: okangulel@hotmail.com

Copyright © 2018. The Korean Society of Cardiology

This is an Open Access article distributed under the terms of the Creative Commons Attribution Non-Commercial License (<https://creativecommons.org/licenses/by-nc/4.0>) which permits unrestricted noncommercial use, distribution, and reproduction in any medium, provided the original work is properly cited.

#### ORCID iDs

Okan Gulel

<https://orcid.org/0000-0002-7932-6227>

Ilkay Camlidag

<https://orcid.org/0000-0001-6151-1312>

Muzaffer Elmali

<https://orcid.org/0000-0003-3485-9254>

#### Conflict of Interest

The authors have no financial conflicts of interest.

#### Author Contributions

Conceptualization: Gulel O, Camlidag I; Data curation: Gulel O, Camlidag I; Formal analysis: Gulel O; Investigation: Gulel O; Supervision: Gulel O, Elmali M; Writing - original draft: Gulel O; Writing - review & editing: Gulel O, Elmali M.

A 65-year-old man was admitted to the cardiology department with increasing dyspnea, orthopnea, and fatigue over the last month. Transthoracic echocardiography (TTE) revealed an ejection fraction of 60%, immobile thrombus in left ventricular (LV) apex, E/A ratio >2, biatrial dilatation, moderate mitral and tricuspid regurgitation, systolic pulmonary arterial pressure of 70 mmHg, and dilated inferior vena cava without respiratory variation (Supplementary Video 1). Blood tests were remarkable only for mild eosinophilia (1,000 cells/microliter). Similar to TTE findings, cardiac magnetic resonance imaging (MRI) showed a hypointense thrombus adjacent to LV apex with bilateral pleural effusion (**Figure 1**). Although only mild peripheral eosinophilia was present, bone marrow biopsy showed 25% infiltration of bone marrow with eosinophils. Based on these clinical, imaging and laboratory findings, the patient was diagnosed as having idiopathic hypereosinophilic syndrome (HES) and Loeffler endocarditis. He was administered 1 mg/kg/day methylprednisolon for three months, warfarin with a target international normalized ratio of 2 to 3, and 20 mg/day furosemide. At follow-up, his symptoms improved significantly. Control TTE performed 4 months after diagnosis showed complete resolution of thrombus with hypokinesia of LV apex (Supplementary Video 2). In addition, there was a decrease in systolic pulmonary arterial pressure by 15 mmHg without any change in E/A ratio. Control cardiac MRI confirmed TTE findings (**Figure 2**).



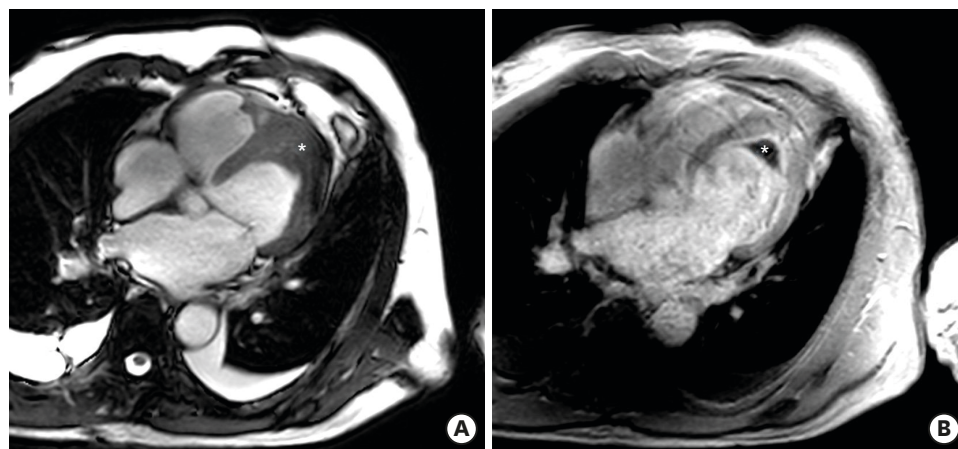

**Figure 1.** Pretreatment images. (A) T2-weighted cardiac MRI showing LV apical thickening marked with white asterisk. (B) Hypointense thrombus (marked with white asterisk) adjacent to LV apex on T1-weighted image after contrast administration.

LV = left ventricular; MRI = magnetic resonance imaging.



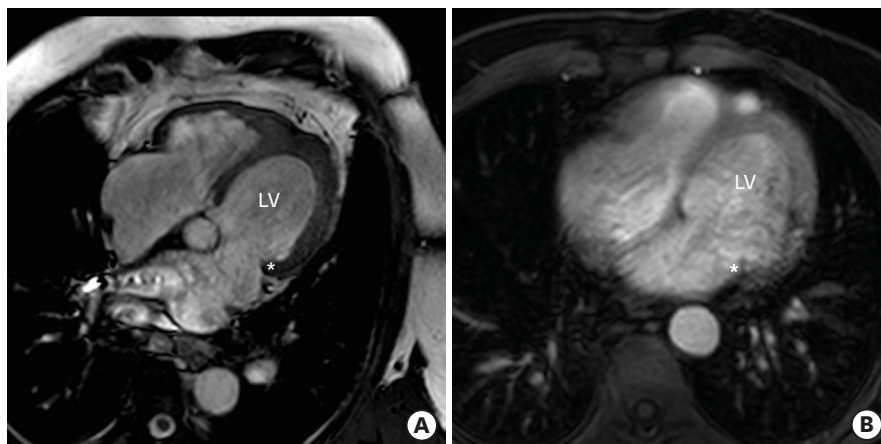

**Figure 2.** Posttreatment images. (A) T2-weighted cardiac MRI showing disappearance of LV apical thickening and thrombus (left ventricle). (B) Fat-saturated T1-weighted cardiac MRI after contrast administration showing disappearance of LV apical thickening and thrombus (left ventricle). LV = left ventricular; MRI = magnetic resonance imaging.

HES is characterized by excessive production of eosinophils that subsequently involve and damage multiple organs.<sup>1)</sup> HES can involve almost any organ system, but cardiac involvement is a serious cause of morbidity and mortality.<sup>2)</sup> This rare Loeffler endocarditis case in an idiopathic HES patient is interesting in a way that typical cardiac imaging findings and bone marrow hyper eosinophilia were present in the presence of mild peripheral eosinophilia. There are very few cases of Loeffler endocarditis without prominent peripheral eosinophilia in the literature.<sup>3)</sup> Furthermore, complete resolution of LV apical thrombus was provided by medical treatment in this rare case.

## SUPPLEMENTARY MATERIALS

### Supplementary Video 1

Pretreatment apical 4-chamber TTE view showing LV apical thrombus (left ventricle and atrium on the left side).

[Click here to view](#)

### Supplementary Video 2

Posttreatment disappearance of LV apical thrombus at apical 4-chamber TTE view (left ventricle and atrium on the left side).

[Click here to view](#)

## REFERENCES

1. Valent P, Klion AD, Horny HP, et al. Contemporary consensus proposal on criteria and classification of eosinophilic disorders and related syndromes. *J Allergy Clin Immunol* 2012;130:607-612.e9.  
[PUBMED](#) | [CROSSREF](#)

2. Podjasek JC, Butterfield JH. Mortality in hypereosinophilic syndrome: 19 years of experience at Mayo Clinic with a review of the literature. *Leuk Res* 2013;37:392-5.  
[PUBMED](#) | [CROSSREF](#)
3. Priglinger U, Drach J, Ullrich R, et al. Idiopathic eosinophilic endomyocarditis in the absence of peripheral eosinophilia. *Leuk Lymphoma* 2002;43:215-8.  
[PUBMED](#) | [CROSSREF](#)